



**University of
Zurich**^{UZH}

**Zurich Open Repository and
Archive**

University of Zurich
University Library
Strickhofstrasse 39
CH-8057 Zurich
www.zora.uzh.ch

Year: 2020

The Monocle Sign in FDG-PET: A Sign of Contralateral Facial Nerve Palsy

Orita, Erika ; Meerwein, Christian M ; Pizzuto, Daniele A ; Stolzmann, Paul ; Huellner, Martin W

Abstract: We report three cases of unilateral F-FDG uptake in the orbicularis oculi muscle in subjects with contralateral peripheral facial nerve palsy. We argue that this asymmetric uptake pattern in fact reflects lack of metabolism on the side affected by facial nerve palsy, owing to denervation. Since the unilateral periorbital uptake resembles a monocle, we chose to call this finding the monocle sign. The monocle sign should not be confused with inflammation or tumor, but should prompt a neurological assessment for facial nerve palsy and a potential underlying disease.

DOI: <https://doi.org/10.1097/RLU.0000000000002787>

Posted at the Zurich Open Repository and Archive, University of Zurich

ZORA URL: <https://doi.org/10.5167/uzh-180908>

Journal Article

Published Version

Originally published at:

Orita, Erika; Meerwein, Christian M; Pizzuto, Daniele A; Stolzmann, Paul; Huellner, Martin W (2020). The Monocle Sign in FDG-PET: A Sign of Contralateral Facial Nerve Palsy. *Clinical Nuclear Medicine*, 45(2):e94-e95.

DOI: <https://doi.org/10.1097/RLU.0000000000002787>

The Monocle Sign in FDG-PET

A Sign of Contralateral Facial Nerve Palsy

Erika Orita, MD, PhD,* Christian M. Meerwein, MD,† Daniele A. Pizzuto, MD,*
Paul Stolzmann, MD,* and Martin W. Huellner, MD*

Abstract: We report three cases of unilateral ^{18}F -FDG uptake in the orbicularis oculi muscle in subjects with contralateral peripheral facial nerve palsy. We argue that this asymmetric uptake pattern in fact reflects lack of metabolism on the side affected by facial nerve palsy, owing to denervation. Since the unilateral periorbital uptake resembles a monocle, we chose to call this finding the monocle sign. The monocle sign should not be confused with inflammation or tumor, but should prompt a neurological assessment for facial nerve palsy and a potential underlying disease.

Key Words: monocle sign, facial nerve palsy, orbicularis oculi muscle, ^{18}F -FDG, PET/CT

(*Clin Nucl Med* 2020;45: e94–e95)

REFERENCES

- Choi Y, Kang HG, Nam YS, et al. Facial nerve supply to the orbicularis oculi around the lower eyelid: anatomy and its clinical implications. *Plast Reconstr Surg*. 2017;140:261–271.
- Bergeron CM, Moe KS. The evaluation and treatment of upper eyelid paralysis. *Facial Plast Surg*. 2008;24:220–230.
- Takezawa K, Townsend G, Ghabriel M. The facial nerve: anatomy and associated disorders for oral health professionals. *Odontology*. 2018;106:103–116.
- Ekmekcioglu O, Vatankulu B, Akyel R, et al. FDG PET/CT imaging of an isolated recurrence in the eyelid of a patient with follicular lymphoma. *Clin Nucl Med*. 2015;40:871–872.
- Hui KH, Pfeiffer ML, Esmali B. Value of positron emission tomography/computed tomography in diagnosis and staging of primary ocular and orbital tumors. *Saudi J Ophthalmol*. 2012;26:365–371.
- Matsuo T, Ichimura K, Tanaka T, et al. Conjunctival lymphoma can be detected by FDG PET. *Clin Nucl Med*. 2012;37:516–519.
- Miyamoto J, Tatsuzawa K, Owada K, et al. Usefulness and limitations of fluorine-18-fluorodeoxyglucose positron emission tomography for the detection of malignancy of orbital tumors. *Neurol Med Chir*. 2008;48:495–499; discussion 499.
- Muzaffar R, Shousha MA, Sarajlic L, et al. Ophthalmologic abnormalities on FDG-PET/CT: a pictorial essay. *Cancer Imaging*. 2013;13:100–112.
- Wang WH, Zhan FH, Li YJ, et al. (18F)-FDG PET/CT in primary right eyelid lymphoma. *Clin Nucl Med*. 2013;38:280–282.
- Zanni M, Moulin-Romsee G, Servois V, et al. Value of 18FDG PET scan in staging of ocular adnexal lymphomas: a large single-center experience. *Hematology (Amsterdam, Netherlands)*. 2012;17:76–84.
- Zhou W, Hua F, Qian J, et al. MRI and FDG PET/CT findings of primary orbit leiomyosarcoma. *Clin Nucl Med*. 2017;42:e71–e74.
- Tsuchiya M, Masui T, Otsuki Y, et al. 18F-FDG PET/CT findings of mesenchymal chondrosarcoma of the orbit. *Clin Nucl Med*. 2018;43:e43–e45.
- Jain TK, Parihar AS, Sood A, et al. Orbital metastasis: rare initial presentation of an occult gall bladder carcinoma. *Clin Nucl Med*. 2018;43:188–189.
- Dirlik Serim B, Gurleyen Eren T, Oz Puyan F, et al. 18F-FDG PET/CT imaging of Burkitt lymphoma presenting with unusual muscle involvement. *Clin Nucl Med*. 2016;41:643–645.
- Martins F, Stalder G, Van Der Gucht A, et al. Intramuscular follicular lymphoma. *Clin Nucl Med*. 2018;43:682–684.
- Mahajan S, Dunphy MP, Haque S, et al. Solitary orbital metastasis in carcinoma esophagus: findings on serial 18F-FDG PET/CT scans. *Clin Nucl Med*. 2018;43:19–22.
- Li ZG. Solitary choroidal metastasis from lung adenocarcinoma on FDG PET/CT. *Clin Nucl Med*. 2017;42:714–716.
- Gómez León N, Delgado-Bolton RC, Del Campo Del Val L, et al. Multi-center comparison of contrast-enhanced FDG PET/CT and 64-slice multi-detector-row CT for initial staging and response evaluation at the end of treatment in patients with lymphoma. *Clin Nucl Med*. 2017;42:595–602.
- Lee DH, Yoon JK, Yoon SH, et al. Physiologic facial muscle uptake on 18F-FDG PET/CT by chewing-like habitual movement in patient with Sjogren syndrome. *Clin Nucl Med*. 2015;40:268–269.
- Liu J, Wang W, Yuan L, et al. Intense FDG uptake in the muscles due to severe vomiting. *Clin Nucl Med*. 2018;43:e363–e365.
- Kamel EM, Goerres GW, Burger C, et al. Recurrent laryngeal nerve palsy in patients with lung cancer: detection with PET-CT image fusion—report of six cases. *Radiology*. 2002;224:153–156.
- Davis E, Solis V, Rosenberg RJ, et al. Asymmetric tongue muscle uptake of F-18 FDG: possible marker for cranial nerve XII paralysis. *Clin Nucl Med*. 2004;29:531–533.
- Yilmaz M, Adli M, Celen Z. Asymmetric FDG uptake in the extraocular muscles resulting from oculomotor nerve paralysis. *Clin Nucl Med*. 2009;34:321–322.

Received for publication May 21, 2019; revision accepted July 21, 2019.
From the *Departments of Nuclear Medicine and †Otorhinolaryngology, Head and Neck Surgery, University Hospital Zurich/University of Zurich, Zurich Switzerland.

Conflicts of interest and sources of funding: none declared.

Correspondence to: Erika Orita, MD, PhD, Department of Nuclear Medicine, University Hospital Zurich/University of Zurich, Rämistrasse 100, 8091 Zurich, Switzerland. E-mail: Erika.Orita@usz.ch.

Copyright © 2019 Wolters Kluwer Health, Inc. All rights reserved.

ISSN: 0363-9762/20/4502-0e94

DOI: 10.1097/RLU.0000000000002787

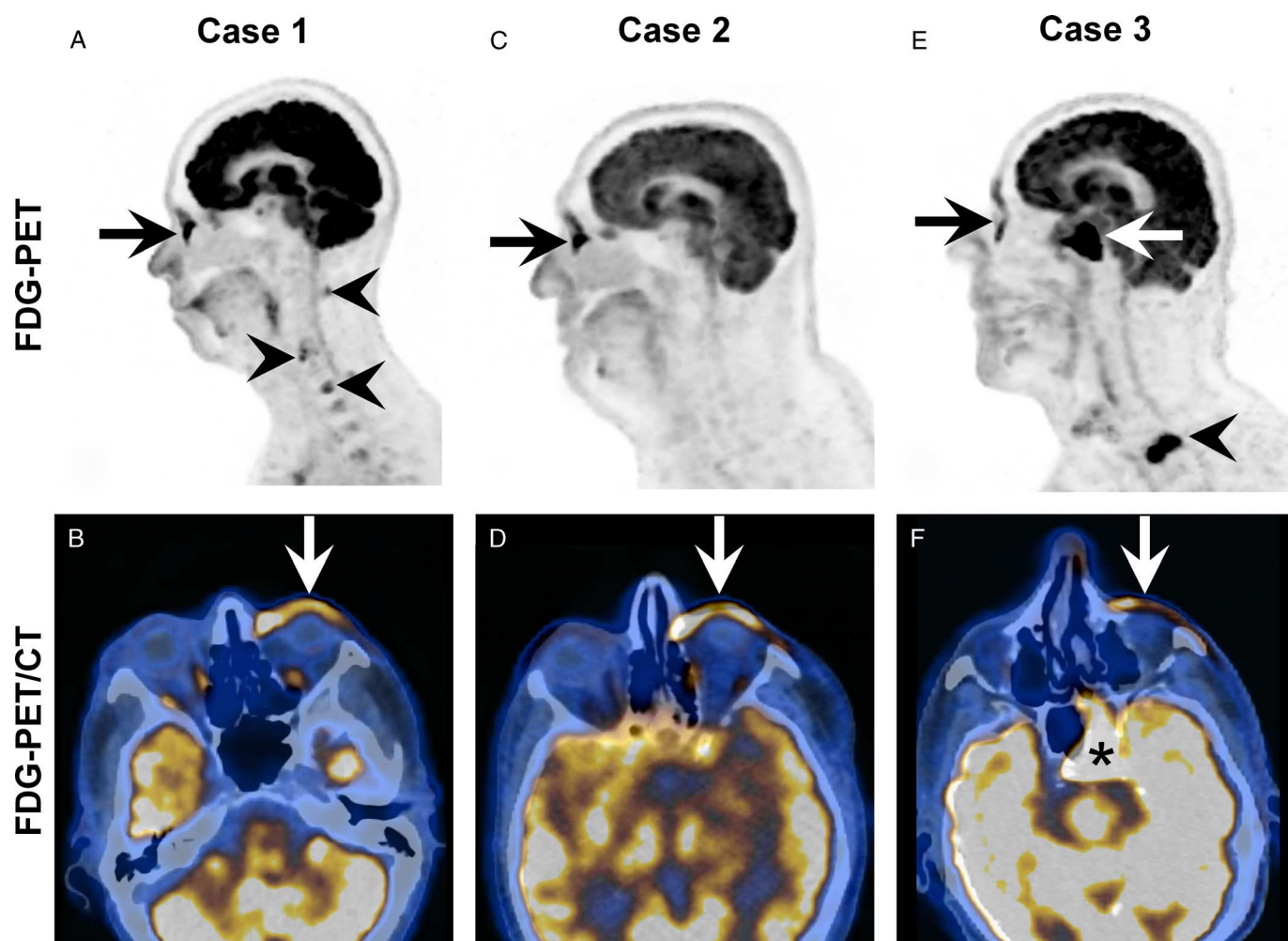

FIGURE 1. Case 1: ^{18}F -FDG PET/CT of a 69-year-old man with right-sided parotid gland cancer. The sagittal FDG-PET image (A) reconstructed with 27 mm slice thickness shows increased FDG uptake in the left-sided orbicularis oculi muscle (OOM; arrow). Several FDG-avid bone metastases (arrowheads) are seen as well. The axial fused PET/CT image (B) shows unilateral FDG uptake in the left-sided OOM (arrow; SUV_{max} 9.0). Clinically the patient presented with right-sided peripheral facial nerve palsy owing to nerve infiltration by the primary tumor. Case 2: 62-year-old man with bladder cancer. Unilaterally increased FDG uptake is seen in left-sided OOM (arrow; SUV_{max} 16.0) on the sagittal FDG-PET image (C) and on the axial fused PET/CT image (D; arrow). The patient had right-sided peripheral facial nerve palsy and vestibulocochlear nerve palsy caused by meningeal metastases in the internal auditory canal. Case 3: 72-year-old man with lung cancer. The sagittal FDG-PET image (E) shows increased FDG uptake in the left-sided OOM (arrow). FDG-avid bone metastases are seen in the thoracic spine (arrowhead) and in the clivus (white arrow). Axial fused PET/CT image (F) also displays unilaterally increased FDG uptake in the left-sided OOM (arrow; SUV_{max} 4.5), and a metastasis in the clivus (asterisk; SUV_{max} 12.9) infiltrating the sphenoid sinus. The patient suffered from right-sided peripheral facial nerve palsy caused by meningeal carcinomatosis. All three subjects had unilateral facial nerve palsy and increased FDG uptake in the contralateral OOM. The facial nerve innervates the mimic muscles, including the OOM.¹ This muscle is responsible for closing the eyelids and blinking.^{2,3} Normal physiological uptake of the OOM is seen occasionally, however, uptake is typically bilaterally symmetric. During the resting phase before the PET scan, patients are advised to keep their eyes closed, in order to reduce uptake of the extraocular muscles. "Forced" closure of the eyelids may contribute to increased OOM uptake. The monocle-like FDG uptake pattern is presumably explained by missing uptake on the side affected by facial nerve palsy. In our experience, only a minority of patients with facial nerve palsy shows increased OOM uptake. However, if asymmetric or unilateral uptake is seen, facial nerve palsy should be suspected and prompt a neurological assessment and a search for a potential underlying disease. The monocle sign should be differentiated from focal unilateral FDG uptake seen in various malignant tumors (e.g., eyelid cancer, lymphoma, metastases) and periorbital cellulitis, which usually involves not the muscle but periorbital adipose tissue.⁴⁻¹⁸ In general, periorbital FDG uptake due to overuse or physiological changes is typically diffuse and symmetric,^{9,19,20} while FDG uptake due pathological causes is commonly focal and asymmetric.⁴⁻¹⁸ Several cranial nerve palsies exhibit contralateral (often compensatory) increased FDG uptake of musculature. The most common finding is probably asymmetric FDG uptake in the vocal cord with recurrent laryngeal nerve palsy or vagal nerve palsy.²¹ Asymmetric FDG uptake was also reported in extraocular muscles and tongue muscles in subjects with different contralateral cranial nerve palsies.^{22,23} The monocle-like uptake pattern in patients with contralateral facial palsy is another such sign.