



**University of  
Zurich**<sup>UZH</sup>

**Zurich Open Repository and  
Archive**

University of Zurich  
University Library  
Strickhofstrasse 39  
CH-8057 Zurich  
[www.zora.uzh.ch](http://www.zora.uzh.ch)

---

Year: 2020

---

## **Modified full-thickness resection of a small subepithelial tumor with the help of a corkscrew**

Morell, Bernhard ; Murray, Fritz Ruprecht ; The, Frans Olivier ; Bütikofer, Simon ; Gubler, Christoph

**Abstract:** With the advent of endoscopic full-thickness resection (EFTR), small subepithelial tumors (SETs) became easily resectable both in upper and lower gastrointestinal tract. Several studies have suggested that complete resection of SETs is achievable in the vast majority of cases and severe complications occur only rarely [1]. Whereas technical success in the case of mucosal or submucosal lesions is easy to accomplish, for tumors arising from the muscularis propria, an R0 resection is more difficult to achieve by EFTR [1]. Grasping these lesions with the Twin Grasper may lead to tenting of the mucosa and submucosa, which in turn leads to incomplete removal of the SET. To overcome this technical problem, we herein present the feasibility of EFTR using a tissue-retracting helix device that was originally designed as part of the OverStitch endoscopic suturing system (Apollo Endosurgery Inc., Austin, Texas, USA). We describe the case of a 75-year-old patient who was referred for removal of an incidental SET in the proximal gastric corpus. Endosonography suggested a small gastrointestinal stromal tumor (GIST) ([Fig. 1]). After the lesion had been marked ([Fig. 2 a]), the gastroduodenal EFTR device (Ovesco, Tübingen, Germany) was mounted onto the endoscope and the helix device was advanced through the working channel. Once the endoscope was centered over the lesion, it was gradually punctured with the helix; the device was then manually rotated (like a corkscrew), resulting in tissue approximation. After this “fixation” procedure, it was easy to retract the lesion into the cap using gentle suction. The SET was then resected in the usual fashion, with adequate closure of the resection site ([Fig. 2 b]; [Video 1]). The resected specimen ([Fig. 3]) was shown histologically to be a completely resected leiomyoma.

DOI: <https://doi.org/10.1055/a-1073-7344>

Posted at the Zurich Open Repository and Archive, University of Zurich

ZORA URL: <https://doi.org/10.5167/uzh-181112>

Journal Article

Updated Version

Originally published at:

Morell, Bernhard; Murray, Fritz Ruprecht; The, Frans Olivier; Bütikofer, Simon; Gubler, Christoph (2020). Modified full-thickness resection of a small subepithelial tumor with the help of a corkscrew. *Endoscopy*, 52(06):E217-E218.

DOI: <https://doi.org/10.1055/a-1073-7344>



### Modified Full Thickness Resection with the help of a Cork-Screw

Journal:	<i>Endoscopy E-Videos</i>
Manuscript ID	Draft
Manuscript Type:	E-Video
Date Submitted by the Author:	n/a
Complete List of Authors:	Morell, Bernhard; Division of Gastroenterology and Hepatology, Department of Internal Medicine, University Hospital of Zurich Murray, Fritz; University Hospital Zurich, Department of Gastroenterology and Hepatology The, Frans; Division of Gastroenterology and Hepatology, Department of Internal Medicine, University Hospital of Zurich Buetikofer, Simon; University Hospital Zurich, Department of Gastroenterology and Hepatology Gubler, Christoph; Division of Gastroenterology and Hepatology, Department of Internal Medicine, University Hospital of Zurich
Keywords:	Endoscopy Upper GI Tract, Endoscopic resection (ESD, EMRc, ...) < Endoscopy Upper GI Tract, Endoscopic resection (polypectomy, ESD, EMRc, ...) < Endoscopy Lower GI Tract, Gastric cancer < Endoscopic ultrasonography, GI surgery < Other focus (of reviewers)
Abstract:	n/a
Note: The following files were submitted by the author for peer review, but cannot be converted to PDF. You must view these files (e.g. movies) online.	
FTR with helix device.avi	

SCHOLARONE™  
Manuscripts

1  
2  
3  
4  
5  
6  
7  
8  
9  
10  
11  
12  
13  
14  
15  
16  
17  
18  
19  
20  
21  
22  
23  
24  
25  
26  
27  
28  
29  
30  
31  
32  
33  
34  
35  
36  
37  
38  
39  
40  
41  
42  
43  
44  
45  
46  
47  
48  
49  
50  
51  
52  
53  
54  
55  
56  
57  
58  
59  
60

# Modified Full Thickness Resection with the help of a cork-screw

Bernhard Morell\*<sup>1</sup>, Fritz Ruprecht Murray<sup>1</sup>, Oliver Frans The<sup>1</sup>, Simon Bütikofer<sup>1</sup>,  
Christoph Gubler<sup>1</sup>

<sup>1</sup>Department of Gastroenterology and Hepatology, University Hospital Zurich, Zurich,  
Switzerland

Running Title: Modified full thickness resection using helix for tumors arising from  
muscularis propria

## Correspondence:

Christoph Gubler, MD  
Department of Gastroenterology and Hepatology, University Hospital Zurich, Zurich,  
Switzerland  
Raemistrasse 100, 8091 Zurich, Switzerland  
christoph.gubler@usz.ch  
Phone: +41 44 255 1111

The authors have no conflict of interest to declare.

**Main Text:**

With the advent of endoscopic full thickness resection (EFTR) small subepithelial tumors (SET) became easily resectable both in upper and lower GI tract. Several studies have suggested that complete resection of SETs is achievable in the vast majority of the cases and severe complications only rarely occur (1). Whereas technical success in the case of mucosal or submucosal lesions is easy to accomplish tumors arising from muscularis propria are more difficult to be R0-resected by EFTR (1). Grasping these lesions with the twin grasper may lead to tenting of the mucosa and submucosa which in turn leads to incomplete removal of the SET. To overcome this technical problem we herein present the feasibility of full thickness resection using a tissue-retracting helix device, originally designed as part of the OverStitch endoscopic suturing system (Apollo Endosurgery Inc., Austin, TX, USA).

We describe a case of a 75 year old patient who was referred for removal of an incidental SET in the proximal gastric corpus. Endosonography suggested a small GIST (fig. A). After marking of the lesion (fig. B), the gastroduodenal full thickness resection device (OVESCO, Tübingen, Germany) was mounted to the endoscope and the helix device advanced through the working channel. Once centered, the lesion was gradually punctuated with the helix, followed by a manual rotation of the device (in accordance to a cork-screw) resulting in a tissue approximation. After this "fixation", the lesion could be easily retracted into the cap using gentle suction. The SET was resected in the usual fashion with adequate closure of the resection site (fig. C/D). Histology showed a completely resected leiomyoma. In summary, resection of SET arising from the M. propria using the helix device is technically feasible and may overcome the risk of incomplete resection. Studies, however, are needed to support this hypothesis.

1  
2  
3  
4  
5  
6  
7  
8  
9  
10  
11  
12  
13  
14  
15  
16  
17  
18  
19  
20  
21  
22  
23  
24  
25  
26  
27  
28  
29  
30  
31  
32  
33  
34  
35  
36  
37  
38  
39  
40  
41  
42  
43  
44  
45  
46  
47  
48  
49  
50  
51  
52  
53  
54  
55  
56  
57  
58  
59  
60

**Video legend:**

Modified Full Thickness Resection with the help of a cork-screw

**Video text:**

Introduction and demonstration of helix device; Positioning of helix in center of the lesion; Punctuation followed by manual rotation of device (tissue approximation); Retraction of lesion into cap

**References**

1. Meyer B, Schmidt A, Glaser N, Meining A et al. Endoscopic full-thickness resection of gastric subepithelial tumors with the gFTRD-system: a prospective pilot study (RESET trial). Surg Endosc 2019 Jun 11. doi: 10.1007/s00464-019-06839-2. [Epub ahead of print]

1  
2  
3  
4  
5  
6  
7  
8  
9  
10  
11  
12  
13  
14  
15  
16  
17  
18  
19  
20  
21  
22  
23  
24  
25  
26  
27  
28  
29  
30  
31  
32  
33  
34  
35  
36  
37  
38  
39  
40  
41  
42  
43  
44  
45  
46  
47  
48  
49  
50  
51  
52  
53  
54  
55  
56  
57  
58  
59  
60

For Peer Review

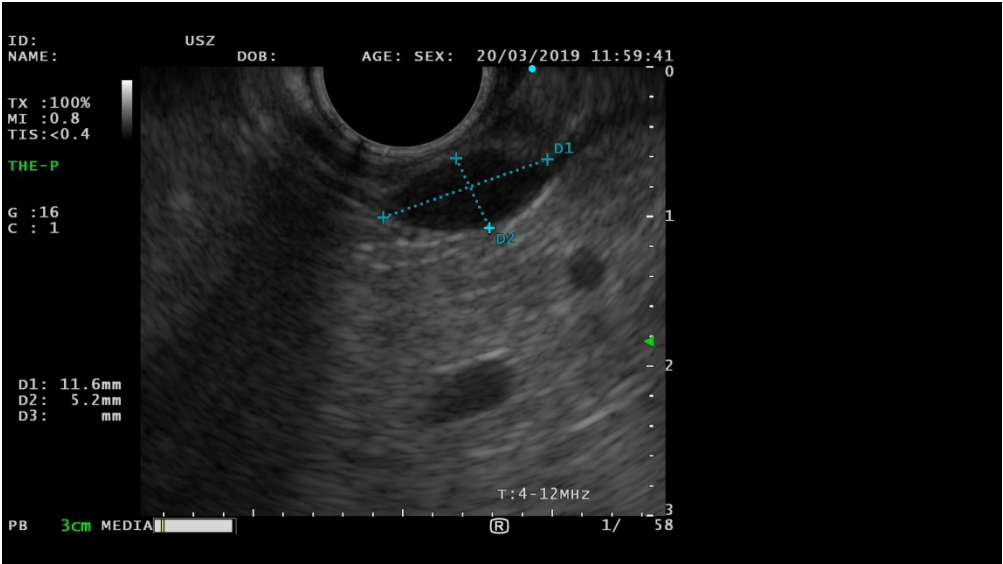

Fig. A: Endosonographic image of lesion

508x285mm (300 x 300 DPI)



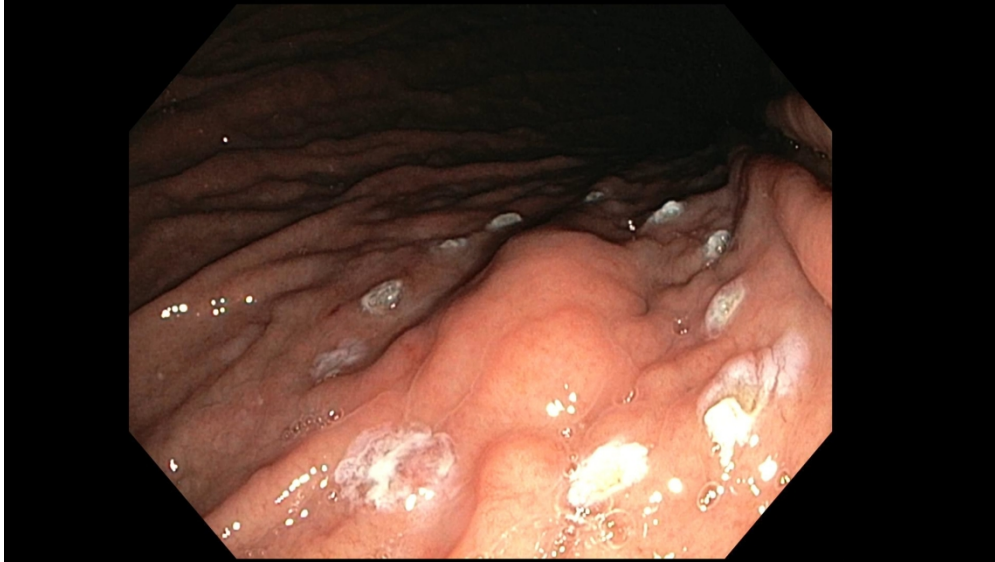

Fig. B: Endoscopic image of lesion after marking

508x285mm (300 x 300 DPI)



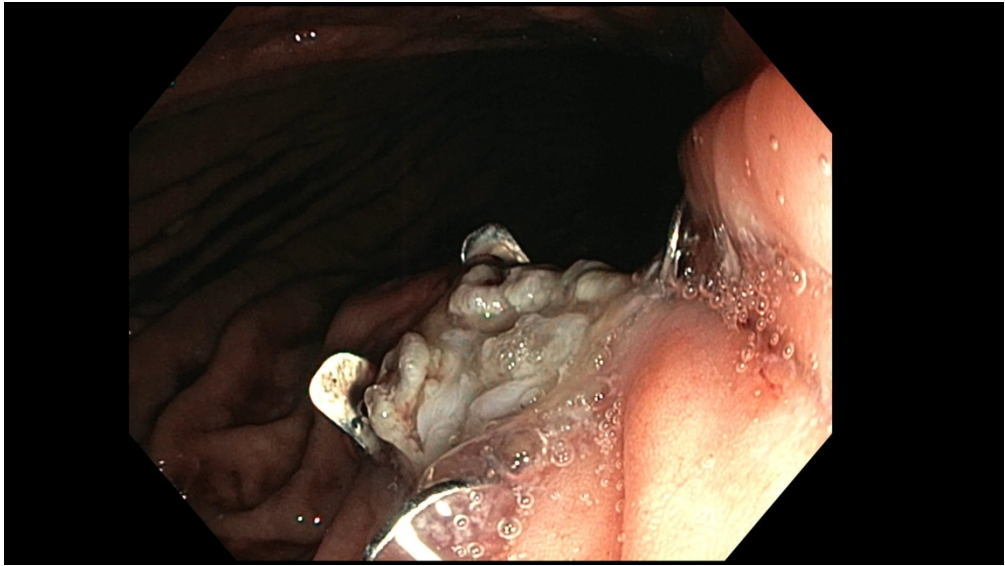

Fig. C: Resection site after placement of over the scope clip  
508x285mm (300 x 300 DPI)

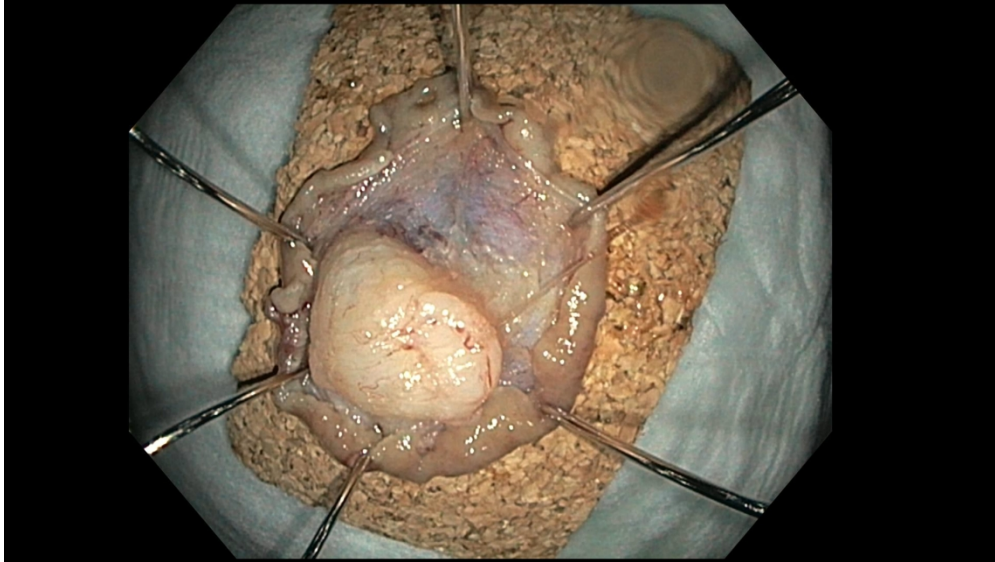

Fig. D: Resected lesion

508x285mm (300 x 300 DPI)

1  
2  
3  
4  
5  
6  
7  
8  
9  
10  
11  
12  
13  
14  
15  
16  
17  
18  
19  
20  
21  
22  
23  
24  
25  
26  
27  
28  
29  
30  
31  
32  
33  
34  
35  
36  
37  
38  
39  
40  
41  
42  
43  
44  
45  
46  
47  
48  
49  
50  
51  
52  
53  
54  
55  
56  
57  
58  
59  
60



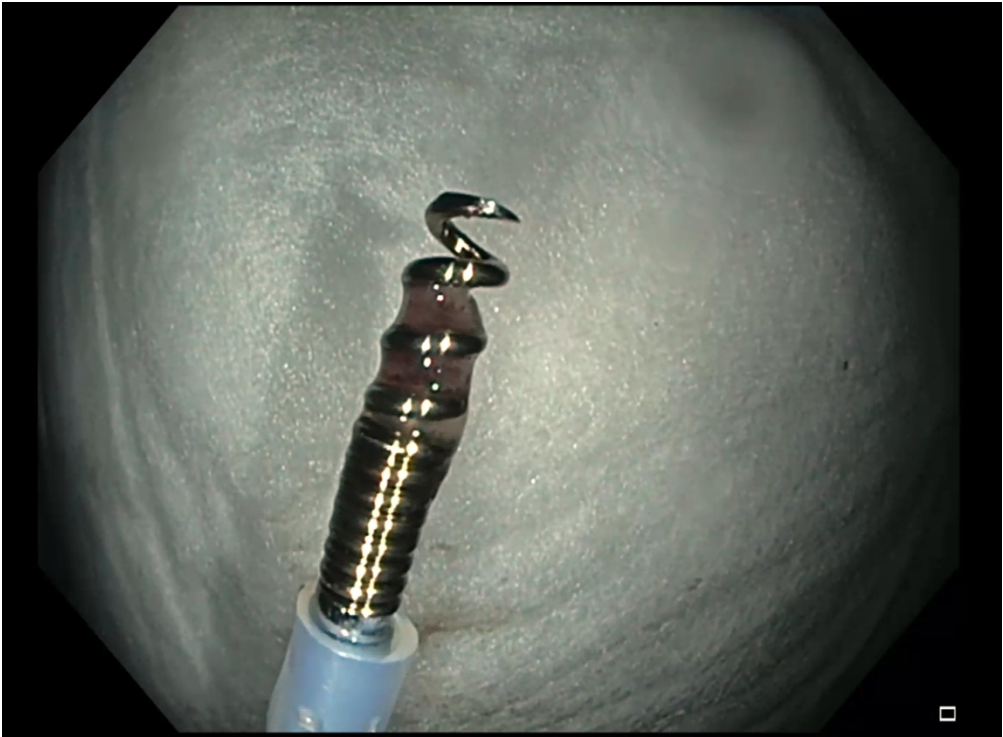

Video\_Image

267x196mm (300 x 300 DPI)