



Year: 2020

Reference values of physiological ¹⁸F-FET uptake: Implications for brain tumor discrimination

Fuenfgeld, Brigitte ; Mächler, Philipp ; Fischer, Dorothee R ; Esposito, Giuseppe ; Rushing, Elisabeth Jane ; Kaufmann, Philipp A ; Stolzmann, Paul ; Huellner, Martin W

Abstract: **PURPOSE** The aim of this study was to derive reference values of ¹⁸F-fluoro-ethyl-L-tyrosine positron emission tomography (¹⁸F-FET-PET) uptake in normal brain and head structures to allow for differentiation from tumor tissue. **MATERIALS AND METHODS** We examined the datasets of 70 patients (median age 53 years, range 15-79), whose dynamic ¹⁸F-FET-PET was acquired between January 2016 and October 2017. Maximum standardized uptake value (SUVmax), target-to-background standardized uptake value ratio (TBR), and time activity curve (TAC) of the ¹⁸F-FET-PET were assessed in tumor tissue and in eight normal anatomic structures and compared using the t-test and Mann-Whitney U-test. Correlation analyses were performed using Pearson or Spearman coefficients, and comparisons between several variables with Pearson's chi-squared tests and Kruskal-Wallis tests as well as the Benjamini-Hochberg correction. **RESULTS** All analyzed structures showed an ¹⁸F-FET uptake higher than background (threshold: TBR > 1.5). The venous sinuses and cranial muscles exhibited a TBR of 2.03 ± 0.46 (confidence interval (CI) 1.92-2.14), higher than the uptake of caudate nucleus, pineal gland, putamen, and thalamus (TBR 1.42 ± 0.17 , CI 1.38-1.47). SUVmax, TBR, and TAC showed no difference in the analyzed structures between subjects with high-grade gliomas and subjects with low-grade gliomas, except the SUVmax of the pineal gland (t-tests of the pineal gland: SUVmax: $p = 0.022$; TBR: $p = 0.411$). No significant differences were found for gender and age. **CONCLUSION** Normal brain tissue demonstrates increased ¹⁸F-FET uptake compared to background tissue. Two distinct clusters have been identified, comprising venous structures and gray matter with a reference uptake of up to SUVmax of 2.99 and 2.33, respectively.

DOI: <https://doi.org/10.1371/journal.pone.0230618>

Posted at the Zurich Open Repository and Archive, University of Zurich

ZORA URL: <https://doi.org/10.5167/uzh-187318>

Journal Article

Published Version



The following work is licensed under a Creative Commons: Attribution 4.0 International (CC BY 4.0) License.

Originally published at:

Fuenfgeld, Brigitte; Mächler, Philipp; Fischer, Dorothee R; Esposito, Giuseppe; Rushing, Elisabeth Jane; Kaufmann, Philipp A; Stolzmann, Paul; Huellner, Martin W (2020). Reference values of physiological

¹⁸F-FET uptake: Implications for brain tumor discrimination. PLoS ONE, 15(4):e0230618.
DOI: <https://doi.org/10.1371/journal.pone.0230618>

RESEARCH ARTICLE

Reference values of physiological ^{18}F -FET uptake: Implications for brain tumor discrimination

Brigitte Fuenfgeld^{1,2}, Philipp Mächler¹, Dorothee R. Fischer³, Giuseppe Esposito⁴, Elisabeth Jane Rushing^{2,5}, Philipp A. Kaufmann^{1,2}, Paul Stolzmann^{1,2}, Martin W. Huellner^{1,2*}

1 Department of Nuclear Medicine, University Hospital Zurich, Zurich, Switzerland, **2** University of Zurich, Zurich, Switzerland, **3** Department of Radiology and Nuclear Medicine, Hospital St. Anna, Lucerne, Switzerland, **4** Department of Neurosurgery, University Hospital Zurich, Zurich, Switzerland, **5** Institute of Neuropathology, University Hospital Zurich, Zurich, Switzerland

* martin.huellner@usz.ch



Abstract

OPEN ACCESS

Citation: Fuenfgeld B, Mächler P, Fischer DR, Esposito G, Rushing EJ, Kaufmann PA, et al. (2020) Reference values of physiological ^{18}F -FET uptake: Implications for brain tumor discrimination. PLoS ONE 15(4): e0230618. <https://doi.org/10.1371/journal.pone.0230618>

Editor: Pradeep K. Garg, Biomedical Research Foundation, UNITED STATES

Received: August 29, 2019

Accepted: February 28, 2020

Published: April 17, 2020

Copyright: © 2020 Fuenfgeld et al. This is an open access article distributed under the terms of the [Creative Commons Attribution License](https://creativecommons.org/licenses/by/4.0/), which permits unrestricted use, distribution, and reproduction in any medium, provided the original author and source are credited.

Data Availability Statement: All relevant data are within the manuscript and its Supporting Information files.

Funding: The authors received no specific funding for this work. The institution of the authors has received grants from GE Healthcare. MH is a recipient of the Alfred and Annemarie von Sick translational grant in oncology, and IIS grants by GE Healthcare.

Competing interests: The authors have declared that no competing interests exist.

Purpose

The aim of this study was to derive reference values of ^{18}F -fluoro-ethyl-L-tyrosine positron emission tomography (^{18}F -FET-PET) uptake in normal brain and head structures to allow for differentiation from tumor tissue.

Materials and methods

We examined the datasets of 70 patients (median age 53 years, range 15–79), whose dynamic ^{18}F -FET-PET was acquired between January 2016 and October 2017. Maximum standardized uptake value (SUV_{max}), target-to-background standardized uptake value ratio (TBR), and time activity curve (TAC) of the ^{18}F -FET-PET were assessed in tumor tissue and in eight normal anatomic structures and compared using the t-test and Mann-Whitney U-test. Correlation analyses were performed using Pearson or Spearman coefficients, and comparisons between several variables with Pearson's chi-squared tests and Kruskal-Wallis tests as well as the Benjamini-Hochberg correction.

Results

All analyzed structures showed an ^{18}F -FET uptake higher than background (threshold: TBR > 1.5). The venous sinuses and cranial muscles exhibited a TBR of 2.03 ± 0.46 (confidence interval (CI) 1.92–2.14), higher than the uptake of caudate nucleus, pineal gland, putamen, and thalamus (TBR 1.42 ± 0.17 , CI 1.38–1.47). SUV_{max}, TBR, and TAC showed no difference in the analyzed structures between subjects with high-grade gliomas and subjects with low-grade gliomas, except the SUV_{max} of the pineal gland (t-tests of the pineal gland: SUV_{max}: $p = 0.022$; TBR: $p = 0.411$). No significant differences were found for gender and age.

Conclusion

Normal brain tissue demonstrates increased 18F-FET uptake compared to background tissue. Two distinct clusters have been identified, comprising venous structures and gray matter with a reference uptake of up to SUV_{max} of 2.99 and 2.33, respectively.

Introduction

Positron emission tomography (PET) using the radiotracer 18F-fluoro-ethyl-L-tyrosine (18F-FET), an amino acid analogue, is becoming increasingly relevant in the initial assessment of primary brain tumors, and for differentiating tumor recurrences from post-therapeutic changes [1, 2]. In addition, 18F-FET-PET provides valuable input for treatment planning and therapy response assessment in patients, e.g. targeted tumor biopsy, surgery, and radiation therapy planning [3–5]. Several studies have documented the clinical feasibility and impact of 18F-FET, but its use is still limited to specialized centers [6–8].

Proton MR spectroscopy (MRS) has also been shown to be of value for grading and therapy response assessment of supratentorial gliomas [8–10]. Nevertheless, methodical challenges such as high susceptibility to artifacts in tumors close to air-filled spaces, variable acquisition techniques, volume averaging caused by voxel size and deviations in the calculation of metabolite ratios have limited widespread clinical implementation of MRS [8, 11].

Anatomical magnetic resonance imaging (MRI) currently serves as the imaging standard of reference for the non-invasive assessment and follow-up of brain tumors [12, 13]. However, combined 18F-FET-PET and MRI allows a more accurate delineation of tumor margins, along with a simultaneous identification of the region with the highest amino acid uptake, and hence a more accurate grading of brain tumors than MRI alone [14–17]. 18F-FET-PET was shown to aid the differentiation of low-grade gliomas (LGG) and high-grade gliomas (HGG). Several cut-off values of the target-to-background (TBR) ratio were established for this purpose [18, 19]. 18F-FET-PET uptake of inflammatory lesions appeared negligible in several studies, which is particularly useful when MRI results are equivocal [20–22].

However, normal anatomic brain structures such as deep grey matter, glandular structures, and venous vessels may exhibit 18F-FET uptake higher than normal parietal lobe, which serves as background reference tissue [6, 7, 15]. Currently, systematic data on 18F-FET characteristics of such normal cerebral structures and their relation to brain tumors is lacking in the literature. On the other hand, knowledge about normal morphological structures becomes even more important with the event of PET/MRI, which renders 18F-FET-PET imaging “more anatomical”. Without such knowledge, physiological uptake may be confounded with tumor-associated uptake. This can be the case in several brain tumors, particularly in those affecting the midline, such as corpora quadrigemina or basal ganglia tumors (i.e., papillary tumors of the pineal region, lymphomas, glioblastomas or oligodendrogliomas).

In our study, we aimed to derive reference values of 18F-FET uptake of normal brain and head structures in subjects in order to facilitate differentiation from tumor tissue.

Materials and methods

All procedures performed were in accordance with the ethical standards of the institutional research committee and with the 1964 Helsinki declaration and its later amendments. Informed consent was obtained from all patients included in the study. This study was

approved by the relevant ethical authorities (Kantonale Ethikkommission Zurich). Written consent was obtained with the approval number 2017–00152. Since September 2014, all patients are asked upon admission to give signed informed consent to allow the use of their health-related data for research. Patients who refused consent were not included in our study.

Inclusion and exclusion criteria

For this retrospective study on subjects with brain tumors, data were collected from the picture archiving and communication system (PACS) and the clinical information system of our institution. All patients had received an 18F-FET-PET scan and an MRI scan between January 2016 and October 2017. The MRI exam was required to contain a minimum pulse sequence set T1-weighted (T1w) with and without contrast, T2-weighted (T2w), fluid-attenuated inversion recovery (FLAIR)-weighted image datasets. Exclusion criteria were incomplete 18F-FET-PET exam (e.g., incomplete dynamic acquisition or incomplete coverage of the brain), and any intervention between 18F-FET-PET and MRI scan.

Image acquisition

All 18F-FET-PET were acquired using a Discovery VCT scanner (GE Healthcare, Waukesha, WI) or a Discovery 690 Standard scanner (GE Healthcare). According to the standardized protocol at our institution, all subjects were injected intravenously with 130 MBq of 18F-FET (mean 133 MBq, range 121–143 MBq) after a minimum of four hours of fasting to ensure standardized metabolic conditions. 18F-FET-PET data was acquired 20–40 minutes (min) after injection, using four 5 min frames. Emission data were corrected for randoms, dead time, scatter, and attenuation. Iterative reconstructions of the attenuation-corrected axial 18F-FET-PET datasets were done using a 128×128 pixels matrix (voxel spacing: $2.3438 \times 2.3438 \times 3.27$).

Eight anatomic brain and head structures were analyzed, and the following 18F-FET-PET parameters were measured: standardized uptake value (SUV), target to background ratio (TBR), and time activity curve (TAC) pattern. SUV_{max} was defined as the average of the five hottest voxels of a particular structure. Five voxels were chosen since studies showed that averaging SUV from several voxel results in significantly lower variability between different measurements and therefore improves the accuracy and repeatability of SUV [23, 24].

TBR is the quotient of the SUV_{max} of a structure and the SUV_{mean} of normal contralateral parietal lobe [25]. The mean 18F-FET uptake was measured using a crescent-shaped background VOI in the parietal lobe, including grey and white matter, as suggested by the joint EANM/EANO/RANO practice guidelines/SNMIMI procedure standards [26].

Furthermore, the dynamic parameter TACs of 18F-FET uptake in the regions of interest were generated using a spherical VOI. For each VOI, the SUV_{max} of all four frames was measured. These values define three different slope patterns of the TAC: 1) wash-in, 2) plateau, and 3) wash-out. A plateau pattern was defined as a maximum change of $\pm 10\%$. A wash-in pattern refers to an increase by more than 10% during the aforementioned four 5 min frames, while a wash-out pattern refers to a decrease by more than 10% [19]. Symmetric brain structures were measured on the side with the higher 18F-FET uptake, to address potential confusion with tumor tissue. An exception was when tumor abutted this location. In this case, the contralateral structure was measured.

Data from ten patients was independently re-analyzed by a second reader, who used the same criteria, to test the inter-reader reliability of SUV, TBR, and TAC measurements. In addition, the first reader re-analyzed twenty datasets after a time interval of six weeks to assess intra-reader concordance. For all re-analyses, patients were selected using a random generator (<https://www.ultimatesolver.com>) in order to avoid selection bias.

Correlation with MRI was used to identify the aforementioned brain and head structures and to anatomically define the location of the brain tumor. MRI exams were conducted using different 3 Tesla MRI scanners at our institution.

Image analysis

The MRI scan closest to the included 18F-FET-PET scan were analyzed for this study. Eight normal brain and head structures (caudate nucleus, cavernous sinus, pineal gland, putamen, sigmoid sinuses, superior sagittal sinus, temporal muscles, and thalamus) were investigated in each patient. Clinical pilot tests have shown that these structures have a high physiological 18F-FET uptake; examples are provided in Fig 1. In our study cohort, four tumors were located in the pineal gland region and three close to the superior sagittal sinus, hence no values were recorded from these structures in these subjects.

Analysis of 18F-FET-PET and MRI data were done using PMOD[®] software (Version 3.8, PMOD technologies LLC, Zurich, Switzerland), which allows for separate, combined, and fused review of image datasets and a voxel-wise analysis.

Statistical analysis

Descriptive analyses of patient characteristics and 18F-FET characteristics of tumors and anatomical structures were based on mean (with standard deviation), median (with range), and mode score (with percentage), depending on the particular scale of measurement. The distributions were inspected visually using histograms and boxplots; and if acceptable, the t-test was used for statistical comparison of ratio variables such as SUV_{max} and TBR. When the normal distribution was equivocal, the non-parametric U-test of Mann and Whitney was applied. A two-tailed p -value of less than 0.05 was defined as statistically significant. A possible connection between tumoral SUV_{max} and SUV_{max} of the eight analyzed structures was examined in two ways: First, the average tumoral SUV_{max} (2.9) was used as threshold in order to define two groups for the comparison of tumor and normal structures. In addition, six groups were binned by increasing tumoral SUV_{max} .

Reference values were determined by a 95% reference interval using the mean (M) and two standard deviations (SD) of the 18F-FET uptake values (precisely, $M \pm 1.96$ SD). This calculation yields the 2.5th and 97.5th percentiles of the distribution, which serves as reference [27].

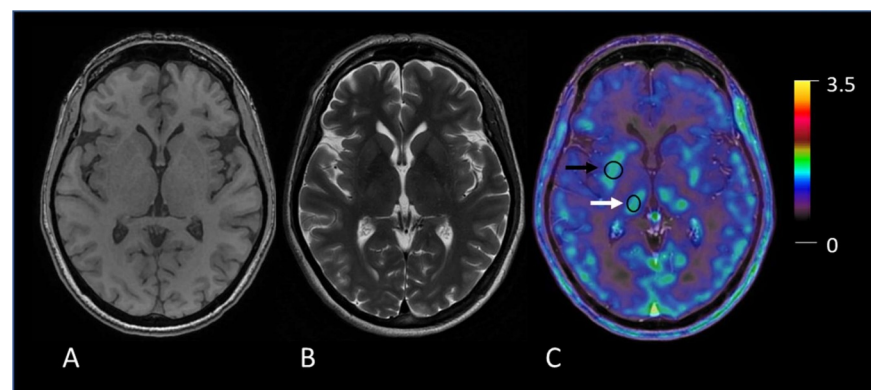

Fig 1. Example of measurement of 18F-FET uptake in anatomic brain structures. A T1-weighted (T1w) MR image, B T2-weighted (T2w) MR image, C fused image PET/MR image. Examples of two volumes-of-interest (VOI) for 18F-FET uptake calculation in physiological structures: putamen (black arrow) and thalamus (white arrow).

<https://doi.org/10.1371/journal.pone.0230618.g001>

Statistical analyses were undertaken using the ‘Statistical Package for the Social Sciences’ (SPSS®, version 25, IBM, Armonk, NY). Differences among several variables were tested via crosstabulation with Pearson’s chi-squared test (χ^2). The Kruskal-Wallis test served as a non-parametric alternative test for the one-way analysis of variance (ANOVA). Statistical multiplicity, which is based on a set of simultaneous statistical inferences due to multiple comparisons (also known as the problem of multiple comparisons), was minimized with the Benjamini-Hochberg correction method [28].

Results

Seventy brain tumor patients were included who were between 15 and 79 years-old ($M \pm SD$ 49.8 ± 16.2) and 42 were male (60.0%). 24 of 70 (34.3%) brain tumors were initial diagnoses, 46 (65.7%) were from follow-up examinations, e.g. suspected recurrence, of previously known and, partly, pretreated tumors. Primary brain tumors (65 of 70 patients, 92.8%) were classified according to the World Health Organization (WHO) 2016 system: 41 HGG (58.6%) and 24 LGG (34.3%) were verified histologically [29]. 12 of 70 patients (17.1%) patients had glioma suspected by MRI, but without histopathological confirmation before the 18F-FET PET scan. Subsequent clinical and radiologic follow-up with MRI and histopathology revealed LGG in all cases. Five of 70 patients (7.2%) had brain metastases. Demographic details, rationale for 18F-FET-PET scan, and tumor characteristics are given in Table 1.

The median time interval between the 18F-FET-PET scan and the MRI scan was 29.5 days. Our analyses demonstrated low inter- and intra-reader reliability (with deviation of less than 10%).

The 18F-FET uptake (measured as SUV_{max}) and the TBR of the eight examined structures and of the tumors are given in Table 2. SUV_{max} ranged from 0.72 in the caudate nucleus and 3.81 in the superior sagittal sinus, with a mean of 1.93 across all eight structures. The mean SUV_{max} of tumor tissue was 2.95 ± 1.77 (median 2.67, range 0.85 to 9.40). Four tumors showed no 18F-FET uptake but were histologically classified as WHO grade II ($n = 1$), WHO grade III ($n = 2$) gliomas and metastasis ($n = 1$). The mean SUV_{max} of metastases ($n = 5$) was 2.57 ± 1.7 (median 2.67, range 2.3 to 4.6). The mean TBR was 2.08 ± 1.3 (median 2.14, range 0.6 to 3.3).

Reference values for the eight brain and head structures, derived as described above, ranged from 1.15 to 2.03 (caudate nucleus) and 1.99 to 2.81 (superior sagittal sinus). All values are given in Table 3.

HGG had a mean of SUV_{max} in the tumor tissue of 3.53 ± 1.8 (median 3.77, range 1.5 to 9.4), with a maximum of 9.4 found in a case of glioblastoma in a 61-year-old man. The mean TBR of HGG tumor tissue was 2.98 ± 1.1 (median 2.99, range 1.2 to 5.9), while TBR of two lesions was below 1.5. LGG exhibited a mean SUV_{max} of 1.97 ± 1.5 (median 2.25, range 0.85 to 4.6) with a maximum of 4.6 in a low grade glioma from a 51-year-old woman. The mean TBR of tumor tissue in LGG was 2.23 ± 0.9 (median 2.03, range 0.92 to 4.0). Notably, SUV_{max} and TBR of the tumor tissue differed significantly between HGG and LGG (independent samples t-test (SUV_{max} : $t(60) = -3.613$, $p = .001$; TBR: $t(54) = -2.512$, $p = .01$). SUV_{max} of the pineal gland was significantly lower in LGG subjects than in HGG subjects (independent samples t-test, $t(59) = -2.357$, $p = 0.022$). However, no significant differences were found between HGG and LGG subjects in the seven remaining brain structures. Details are given in Table 4.

In addition, it was found that the higher the tumoral SUV_{max} , the higher the SUV_{max} of the eight normal structures in our study. Mean SUV_{max} and TBR values showed no significant differences according to age (univariate analysis over 7 age decades (Table 1) as well as non-parametric rank Kruskal-Wallis test) or gender (independent samples t-test).

Table 1. Patient demographics, tumors, and reason for 18F-FET-PET.

Total patients (n)		70
Males (n (%))		42 (60%)
Females (n (%))		28 (40%)
Age [years] (mean (range))		49.8 (15–79)
10–19 years (n (%))		3 (4.3%)
20–29 years (n (%))		6 (8.6%)
30–39 years (n (%))		11 (15.7%)
40–49 years (n (%))		12 (17.1%)
50–59 years (n (%))		15 (21.4%)
60–69 years (n (%))		16 (22.9%)
70–79 years (n (%))		7 (10.0%)
Histological diagnosis (n (%))		
Gliomas according to WHO grading		65 (92.8%)
• WHO grade I		9 (12.9%)
	• low grade glioma (n = 9)	
• WHO grade II		15 (21.4%)
	• low grade astrocytoma (n = 7)	
	• oligodendroglioma (n = 4)	
	• oligoastrocytoma (n = 2)	
	• pleomorphic xanthoastrocytoma (n = 1)	
	• ependymoma (n = 1)	
• WHO grade III		19 (27.1%)
	• anaplastic astrocytoma (n = 12)	
	• anaplastic oligodendroglioma (n = 5)	
	• anaplastic oligoastrocytoma (n = 2)	
• WHO grade IV		22 (31.4%)
	• primary glioblastoma (n = 20)	
	• secondary glioblastoma (n = 2)	
Metastases		5 (7.2%)
Indication for 18F-FET-PET scan (n (%))		
Initial diagnosis/grading of the tumor		16 (22.9%)
Therapy planning/assessment of therapy response		18 (25.7%)
Recurrence assessment		36 (51.4%)

18F-FET, 18F-fluoro-ethyl-L-tyrosine; WHO, World Health Organization (here: WHO classification of tumors of the central nervous system (27)).

<https://doi.org/10.1371/journal.pone.0230618.t001>

Comparison of SUV_{max} (Fig 2) and the TBR (Fig 3) of the eight investigated structures revealed two clusters, each consisting of four structures: The first cluster comprised the three venous sinuses and the temporal muscles (hereafter referred to as the “venous cluster”) had a group mean of 2.25 (95% confidence interval [CI], 2.16–2.33; SD = 0.37). The second cluster consisted of the pineal gland, putamen, caudate nucleus, and thalamus (hereafter referred to as the “deep gray matter cluster”) had a group mean of 1.61 (95% CI, 1.52–1.70; SD = 0.36). The differences in SUV_{max} of the two clusters were significant following a paired sample t-test ($t(69) = 15.869, p < .001$).

The venous cluster showed a group TBR mean of 2.03 (95% CI, 1.92–2.14; SD = 0.46) and deep gray matter cluster, a group mean of 1.42 (95% CI, 1.38–1.47; SD = 0.17). Differences in the TBR values for the venous cluster and deep gray matter cluster were significant (paired

Table 2. 18F-FET-PET parameters in tumor tissue and normal brain and head structures.

18F-FET-PET parameter	SUV _{max}			TBR			TAC (n (%))			
	Mean	Min	Max	Mean	Min	Max	Mean	1 wash-in	2 plateau	3 wash-out
Superior sagittal sinus	2.40	1.30	3.81	2.20	1.52	4.89	2.46	2 (2.9%)	32 (45.7%)	33 (47.1%)
Sigmoid sinuses	2.27	1.38	3.51	2.05	1.33	4.36	2.39	7 (10.0%)	29 (41.4%)	34 (48.6%)
Cavernous sinus	2.13	0.95	3.49	1.92	0.95	3.80	2.39	3 (4.3%)	37 (52.9%)	30 (42.9%)
Temporal muscles	2.18	1.32	3.52	1.97	1.03	3.45	2.11	5 (7.1%)	52 (74.3%)	13 (18.6%)
Pineal gland	1.64	0.93	3.24	1.47	0.73	2.31	1.85	21 (30.0%)	34 (48.6%)	11 (15.7%)
Putamen	1.61	0.74	3.01	1.41	1.07	1.85	1.67	28 (40.0%)	37 (52.9%)	5 (7.1%)
Caudate nucleus	1.59	0.72	3.39	1.40	0.97	1.86	1.56	33 (47.1%)	35 (50.0%)	2 (2.9%)
Thalamus	1.61	0.94	2.60	1.43	1.03	2.18	1.67	26 (37.1%)	41 (58.6%)	3 (4.3%)

N = 70; tumor tissue: n = 58, superior sagittal sinus: n = 67, pineal gland: n = 66 (If tumors were abutting the pineal gland or the superior sagittal sinus, no values were recorded from these structures.)

18F-FET, 18F-fluoro-ethyl-L-tyrosine; Max, maximum; Min, minimum; SUV_{max}, maximum standardized uptake value; TAC, time activity curve; TBR tumor-to-brain or target-to-background standardized uptake value ratio.

<https://doi.org/10.1371/journal.pone.0230618.t002>

sample t-test: $t(69) = 12.221$, $p < .001$). The CIs for both—SUV_{max} and TBR mean of the clusters—were mutually exclusive and narrow with less than 5% deviation from the mean of venous cluster and slightly above a 5% from the mean of deep gray matter cluster. Intra-cluster correlations (Pearson r or Spearman Rho with a non-parametric distribution in the scatter plot) were all highly significant with $p < .01$. Details are given in Fig 4.

All eight structures exhibited three predefined TAC patterns (wash-in, plateau, and wash-out), however, with differing distribution of the patterns: The share of wash-in varied from 3% (superior sagittal sinus) to 47.1% (caudate nucleus), the plateau from 41.4% (sigmoid sinuses) to 74.3% (temporal muscles), whereas the proportion of wash-out reached from 2.9% (caudate nucleus) to 49.3% (superior sagittal sinus). There was no significant difference in the distribution of TAC between patients with HGG versus LGG (Mann-Whitney U-test, details in Table 3). In addition, the distribution of the TAC patterns reflected the two clusters. Crosstabulation Pearson's chi-squared test showed that the clusters differ significantly regarding TAC ($\chi^2(2) = 126.74$, $p < .001$). Details are given in Fig 5.

Table 3. 18F-FET-PET reference values for normal brain and head structures.

18F-FET-PET parameter	SUV _{max}		reference values (M \pm 2 SD)	
	Mean	SD	lower limit	upper limit
Superior sagittal sinus	2.40	0.41	1.99	2.81
Sigmoid sinuses	2.27	0.48	1.79	2.75
Cavernous sinus	2.13	0.49	1.64	2.62
Temporal muscles	2.18	0.42	1.76	2.60
Pineal gland	1.64	0.47	1.17	2.11
Putamen	1.61	0.43	1.18	2.04
Caudate nucleus	1.59	0.44	1.15	2.03
Thalamus	1.61	0.36	1.25	1.97

N = 70; tumor tissue: n = 58, superior sagittal sinus: n = 67, pineal gland: n = 66 (If tumors were abutting the pineal gland or the superior sagittal sinus, no values were recorded from these structures.)

18F-FET, 18F-fluoro-ethyl-L-tyrosine; M, mean; SD, standard deviation; SUV_{max}, maximum standardized uptake value.

<https://doi.org/10.1371/journal.pone.0230618.t003>

Table 4. 18F-FET-PET parameters in high-grade and low-grade gliomas.

	18F-FET-PET parameter	HGG (n = 41)	LGG (n = 24)	p-value
Tumor tissue	SUV _{max} (mean ± SD)	3.53±1.8	1.97±1.5	0.001**
	TBR _{max} (mean ± SD)	2.98±1.1	2.23±0.9	0.015*
	TAC (mean rank)	11.00	9.20	0.441
Superior sagittal sinus	SUV _{max} (mean ± SD)	2.42±0.4	2.41±0.41	0.881
	TBR _{max} (mean ± SD)	2.12±0.4	2.39±0.7	0.077
	TAC (mean rank)	32.36	30.15	0.589
Sigmoid sinuses	SUV _{max} (mean ± SD)	2.32±0.5	2.24±0.5	0.548
	TBR _{max} (mean ± SD)	1.99±0.4	2.21±0.7	0.104
	TAC (mean rank)	34.50	30.44	0.356
Cavernous sinus	SUV _{max} (mean ± SD)	2.13±0.6	2.12±0.5	0.948
	TBR _{max} (mean ± SD)	1.83±0.5	2.09±0.6	0.056
	TAC (mean rank)	31.98	34.75	0.518
Temporal muscles	SUV _{max} (mean ± SD)	2.25±0.4	2.13±0.4	0.255
	TBR _{max} (mean ± SD)	1.93±4.2	2.09±0.5	0.210
	TAC (mean rank)	32.12	34.50	0.532
Pineal gland	SUV _{max} (mean ± SD)	1.77±0.5	1.48±0.3	0.022*
	TBR _{max} (mean ± SD)	1.52±0.4	1.43±0.4	0.411
	TAC (mean rank)	31.08	30.86	0.961
Putamen	SUV _{max} (mean ± SD)	1.66±0.4	1.53±0.5	0.292
	TBR _{max} (mean ± SD)	1.40±0.2	1.52±0.2	0.690
	TAC (mean rank)	33.48	32.19	0.766
Caudate nucleus	SUV _{max} (mean ± SD)	1.63±0.4	1.53±0.5	0.409
	TBR _{max} (mean ± SD)	1.38±0.3	1.42±0.3	0.459
	TAC (mean rank)	32.55	33.77	0.775
Thalamus	SUV _{max} (mean ± SD)	1.63±0.3	1.55±0.4	0.383
	TBR _{max} (mean ± SD)	1.39±0.2	1.47±0.2	0.158
	TAC (mean rank)	35.90	28.04	0.63

N = 70; tumor tissue: n = 58, superior sagittal sinus: n = 67, pineal gland: n = 66 (If tumors were abutting the superior sagittal sinus or the pineal gland, no values were recorded from these structures.). SUV_{max} and TBR: independent samples t-test, TAC: Mann-Whitney U-test

Sig. (two-tailed): *p < .05, **p < .01.

18F-FET, 18F-fluoro-ethyl-L-tyrosine; HGG, high-grade glioma; LGG, low-grade glioma; SD, standard deviation; SUV_{max}, maximum standardized uptake value; TBR_{max}, maximum tumor-to-brain or target-to-background standardized uptake value ratio.

<https://doi.org/10.1371/journal.pone.0230618.t004>

Discussion

18F-radiolabeled amino acid FET has become a valuable and clinically established tracer for PET imaging in patients with brain tumors [2, 31, 32]. Sensitivity of 18F-FET-PET for neoplastic brain tissue is high, while specificity is low, because 18F-FET also accumulates in non-tumoral tissue [33–37]. In our study, we systematically characterized 18F-FET-PET features in eight anatomic brain and head structures (caudate nucleus, cavernous sinus, pineal gland, putamen, sigmoid sinuses, superior sagittal sinus, temporal muscles, and thalamus) that showed prominent accumulation in clinical pilot tests in tumor patients, owing to their comparably high physiological 18F-FET uptake.

Literature on 18F-FET-PET uptake of non-neoplastic lesions is limited and mainly describes incidental findings such as aneurysms and abscesses, while some retrospective data exists on demyelinating lesions [21, 38–40]. Little is known about 18F-FET imaging characteristics of normal brain structures. Some studies have investigated normal brain tissue, reporting

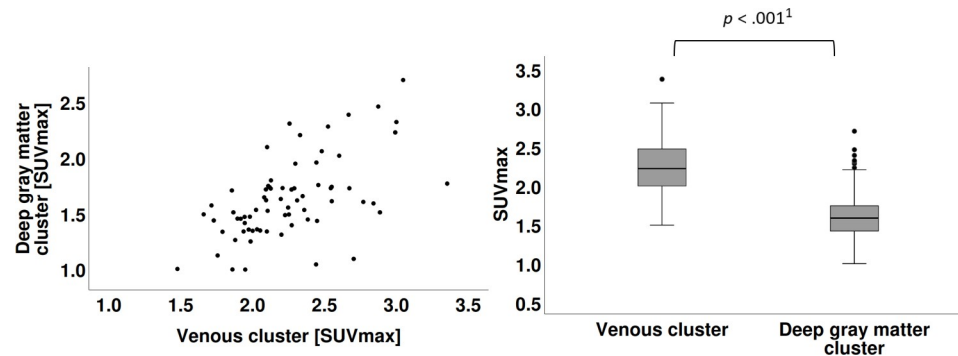

Fig 2. Scatterplots of SUV_{max}. A Scatterplot of SUV_{max} of venous cluster with SUV_{max} of deep gray matter cluster. B Significant difference in the SUV_{max} were found for venous cluster (M = 2.25, SD = 0.37) and deep gray matter cluster (M = 1.61, SD = 0.36), paired sample t-test, ¹*p* = 1.0129E-24.

<https://doi.org/10.1371/journal.pone.0230618.g002>

rather homogenous results within white matter and superficial gray matter. Separate brain regions or distinct structures were not analyzed [41, 42].

We found that all eight normal structures exhibited SUV_{max} and TBR values considerably above background. For TBR in our study, a threshold value of 1.5 was considered indicative of increased 18F-FET uptake. This threshold is based on several former studies, in particular, a biopsy-controlled study from Pauleit et al. (2005), where a TBR above 1.5 discriminated neoplastic from normal brain tissue [38, 42, 43]. Our study population exhibited values both over and under the TBR threshold values of 1.5 in seven structures and only the superior sagittal sinus exhibited a TBR consistently above this threshold.

On average, 18F-FET uptake in anatomic structures was lower than in tumor tissue. However, the range of 18F-FET uptake from tumor and non-tumor overlapped to a great extent, precluding reliable discrimination based on TBR alone [44]. These findings indicate that 18F-FET-PET sensitivity for tumor tissue is high, but not strongly specific. In addition, blood brain barrier breakdown may not be required for exhibiting 'pathological' 18F-FET uptake [7, 33, 45, 46]. Admittedly, the highest TBR in our study was found in the superior sagittal sinus, which is outside the blood brain barrier. Future reference validation might take into account such vascular brain structures that provide information on the blood pool, in addition to the established parietal lobe brain tissue.

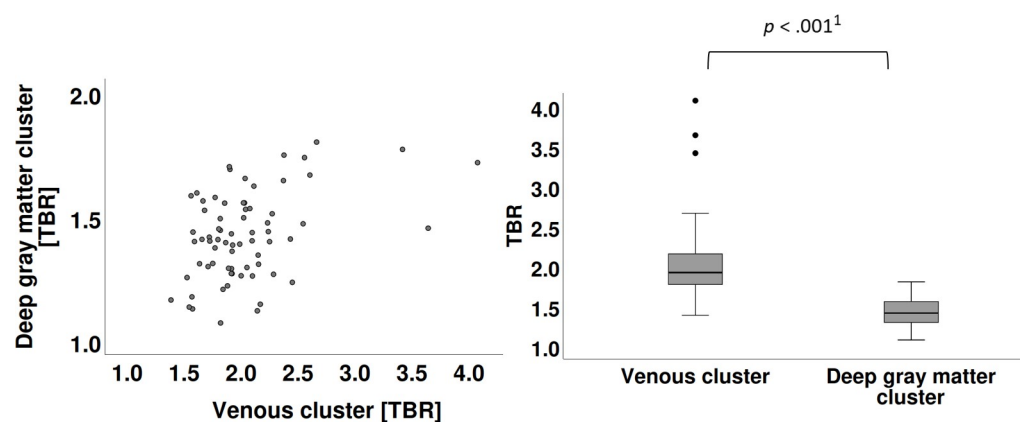

Fig 3. Scatterplots of TBR. A Scatterplot of TBR of venous cluster with TBR of deep gray matter cluster. B Significant difference in the TBR values were identified for venous cluster (M = 2.03, SD = 0.46) and deep gray matter cluster (M = 1.42, SD = 0.17), paired sample t-test, ¹*p* = 6.312E-19.

<https://doi.org/10.1371/journal.pone.0230618.g003>



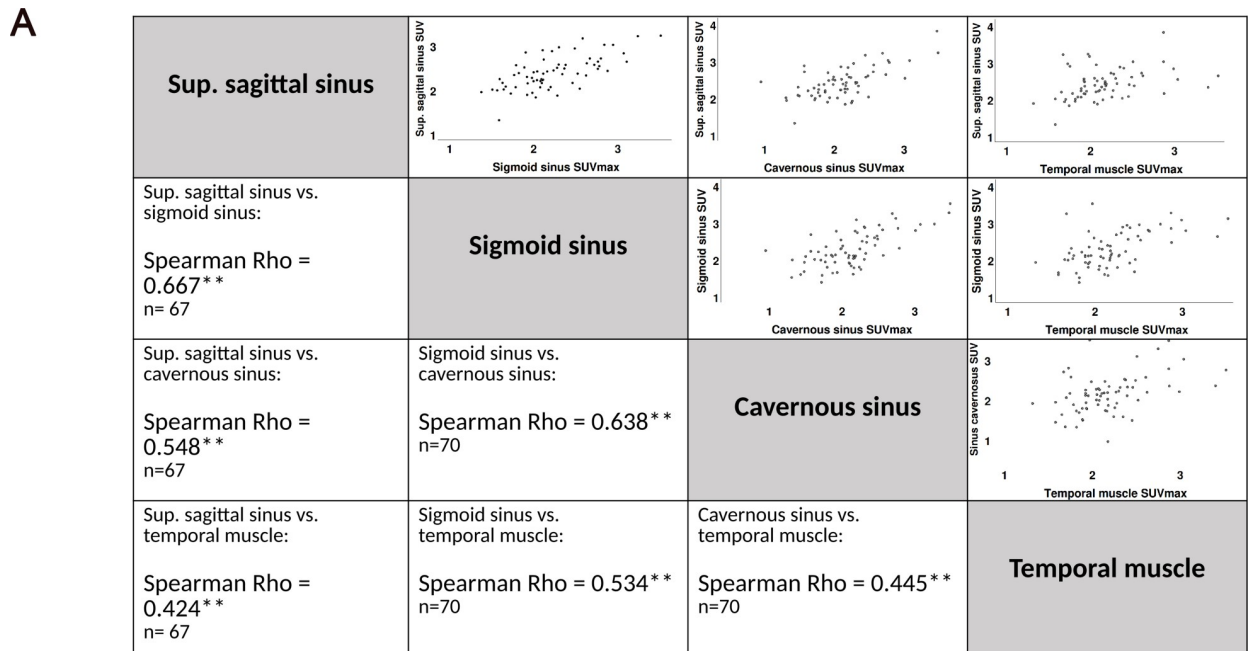

Sig. (two-tailed): *p <.05, **p <.01



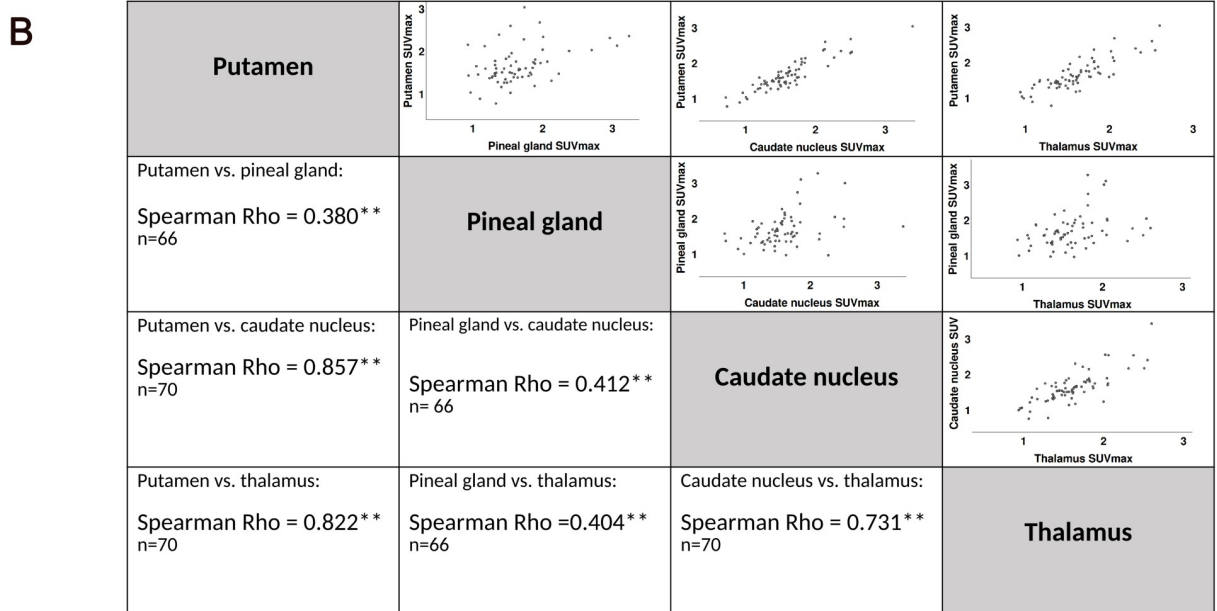

Sig. (two-tailed): *p <.05, **p <.01

Fig 4. Intra-cluster correlations. **A** Intra-cluster correlations of the venous cluster vary between 0.42 and 0.67, all highly significant. **B** Intra-cluster correlations of the deep gray matter cluster vary between 0.38 and 0.82, all highly significant. Sig. (two-tailed): **p < .01. Spearman Rho rank correlation applicable for non-parametric distribution in the scatter plot. Strength of correlation < 0.3 = no correlation, 0.3–0.5 weak, 0.5–0.8 moderate, > 0.8 strong correlation [30].

<https://doi.org/10.1371/journal.pone.0230618.g004>

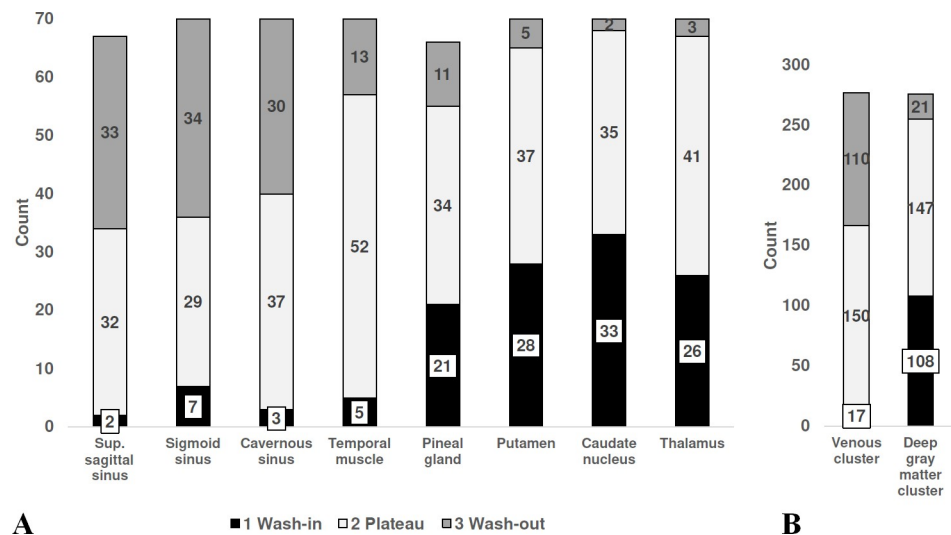

Fig 5. Time activity curves. **A** The three different patterns of the TAC of 18F-FET uptake (1 wash-in, 2 plateau, and 3 wash-out) were unequally distributed among the eight structures. **B** Distribution of the TAC pattern reflects the two clusters venous cluster and deep gray matter cluster. The crosstabulation Pearson's chi-squared test suggests that the two clusters are not related regarding TAC ($\chi^2(2) = 126.74$, $p < .001$). $N = 70$; superior sagittal sinus: $n = 67$, pineal gland: $n = 66$ (If tumors were in the superior sagittal sinus or in the pineal gland, no values were recorded from these structures).

<https://doi.org/10.1371/journal.pone.0230618.g005>

In addition, our study provides some evidence that 18F-FET uptake in normal structures is actually linked to tumoral 18F-FET uptake. The higher the tumoral SUV_{max} , the higher was the SUV_{max} of the eight normal structures. Results of both analyses on this issue were consistent, with the course of SUV_{max} in the subgroups comparable to our entire sample, thus confirming the robustness of our data. However, the increase from group to group is small and is based on a limited number of patients per group. In addition, the size of the groups is unequally distributed, especially the lowest and highest groups are small, so that the outliers affect the mean. Therefore, this result warrants further substantiation by studies with a larger number of patients, including stratification according to different types of primary and secondary tumors. Additional research might illuminate if there is a possible interrelation influenced by tumoral SUV_{max} , either related to overall higher SUV_{max} in a particular patient's brain or another factor. Nevertheless, the finding that the uptake of certain normal structures was high, with higher uptake in brain tumors substantiates the assumption that blood pool may play an important role in the degree of tumoral uptake. Tumoral 18F-FET uptake may be consistently overestimated if only combined parietal lobe grey and white matter is considered as the reference [26]. Future studies are encouraged to investigate the use of other referential tissues such as basal ganglia.

We have found no significant difference of 18F-FET-PET parameters between HGG and LGG cases except for the pineal gland and the intrinsic tumors values. These findings are in line with the large overlap of HGG and LGG regarding SUV_{max} and TBR in different studies [42, 44]. No significant differences were found for gender and age. Patients are not equally distributed among age groups, e.g., a few patients were in age range of 10–30 years and above 70 years. Therefore, conclusions about age groups need to be drawn with caution.

Another major result of our study is that the eight analyzed structures constitute two clusters by SUV_{max} , TBR, and TAC. The composition of the two clusters is similar in all of the above parameters: The first cluster (i.e., venous cluster) contains the three sinuses and temporal muscles, which are extraaxial structures not subject to the blood brain barrier. The second

cluster (i.e., deep gray matter cluster) is composed of the caudate nucleus, pineal gland, putamen, and thalamus, which are intraaxial structures isolated by the blood brain barrier, except for the pineal gland. There was a marked difference between the mean and range of the two clusters. The CI of the means were mutually exclusive and with narrow ranges, both being indicators for a relevant statistical approximation. The two clusters suggest reference values for SUV_{max} (venous cluster: 2.25 ± 0.08 , deep gray matter cluster: 1.61 ± 0.09) and for TBR (2.03 ± 0.11 and 1.42 ± 0.05 , respectively) (Figs 2 and 3).

The composition of the clusters indicates that the difference in 18F-FET uptake is influenced by blood flow. The sinuses and the muscles show a comparably high 18F-FET uptake, in line with the common finding of positive correlation between cerebral blood volume and amino 18F-FET uptake with 11C-methyl-L-methionine (11C-MET) [47]. The amino acid 18F-FET is not metabolized or incorporated into proteins, but its accumulation in tissue is due to the transport mediated by the L-type amino acid transport system [6, 48, 49]. Moreover, the distribution of TAC patterns among the two clusters, with a higher portion of wash-out in the cluster of the sinuses and muscles, is in line with findings in the literature, although only a part of the variance of 18F-FET wash-out may be explained by perfusion [50, 51].

The low specificity of 18F-FET-PET can present challenges such as inability to discriminate between tumoral and normal tissue in specific brain structures. 18F-FET uptake values of the eight brain and head structures acquired by the $M \pm 2$ SD approach may serve as reference values in a clinical setting. Two clearly distinct clusters were identified and comprise venous structure and gray matter. The reference uptake of the two clusters reaches 2.99 and 2.33, respectively.

In clinical practice, it is recommended that uptake values and imaging characteristics reported for gliomas should take into account the background activity of individual adjacent tissue for standardization [52]. Further studies may repeat our analysis with PET/MRI, which is increasingly available. PET/MRI allows for multiparametric imaging at the same time by combining conventional MRI, advanced MRI, and PET imaging, all images acquired under the same physiological conditions and the same iso-center for optimal realignment. However, the issue of attenuation correction is not fully solved [53–55].

Limitations

We acknowledge that our study involved only patients with brain tumors; there was no normal control group. It might have been beneficial to study healthy subjects in order to avoid potential confounding factors. However, we refrained from this option because of ethical considerations. Additionally, relevant structures in our analysis were thoroughly verified on MRI to confirm the absence of tumor tissue there and in their vicinity. Another limitation of our study is that most patients had undergone surgery and/or biopsy (some repeatedly), together with different types of radiotherapy and chemotherapy, which may have altered 18F-FET uptake.

Conclusion

This study aimed to examine the uptake characteristics of 18F-FET measured by SUV_{max} , TBR, and TAC within normal structures of the brain and head in tumor patients. We found that the investigated eight structures exhibit a systematic 18F-FET uptake within the range of tumor tissue and form two distinct clusters: the cluster with well-perfused structures sinuses and muscles show higher 18F-FET uptake than the cluster comprising intraaxial structures. Reference values for 18F-FET uptake of the two clusters reach SUV_{max} of 2.99 and 2.33, respectively.

To our knowledge, this is the first study to systematically evaluate normal brain and head structures. Our findings confirm that the specificity of 18F-FET-PET is limited by the inability to differentiate tumor tissue from normal structures, based only on their uptake characteristics [7, 33]. Future work is indicated to examine the additional use of blood pool for reference purposes in order to standardize 18F-FET uptake.

Supporting information

S1 Data.

(XLSX)

Author Contributions

Conceptualization: Paul Stolzmann, Martin W. Huellner.

Data curation: Brigitte Fuenfgeld, Philipp Mächler, Dorothee R. Fischer, Paul Stolzmann, Martin W. Huellner.

Formal analysis: Brigitte Fuenfgeld, Paul Stolzmann, Martin W. Huellner.

Investigation: Brigitte Fuenfgeld.

Methodology: Brigitte Fuenfgeld, Paul Stolzmann, Martin W. Huellner.

Project administration: Martin W. Huellner.

Resources: Philipp A. Kaufmann.

Supervision: Philipp A. Kaufmann, Martin W. Huellner.

Validation: Philipp Mächler, Dorothee R. Fischer, Giuseppe Esposito, Elisabeth Jane Rushing, Philipp A. Kaufmann, Paul Stolzmann, Martin W. Huellner.

Visualization: Brigitte Fuenfgeld, Philipp Mächler, Dorothee R. Fischer, Giuseppe Esposito, Elisabeth Jane Rushing.

Writing – original draft: Brigitte Fuenfgeld.

Writing – review & editing: Philipp Mächler, Dorothee R. Fischer, Giuseppe Esposito, Elisabeth Jane Rushing, Philipp A. Kaufmann, Paul Stolzmann, Martin W. Huellner.

References

1. Buck A, Warnock G. The Normal Brain Scan: Appearance and Data Analysis. In: von Schulthess GK, editor. *Molecular Anatomic Imaging: PET/CT, PET/MR, and SPECT/CT*. 3rd ed. Philadelphia, Baltimore, New York: Wolters Kluwer; 2016. p. 143–8.
2. Nandu H, Wen PY, Huang RY. Imaging in neuro-oncology. *Ther Adv Neurol Disord*. 2018; 11:1–19. <https://doi.org/10.1177/1756286418759865> PubMed Central PMCID: PMC5833173. PMID: 29511385
3. Dunet V, Prior JO. FET PET in Neuro-oncology and in Evaluation of Treatment Response. *PET Clin*. 2013; 8(2):147–62. <https://doi.org/10.1016/j.cpet.2012.09.005> PMID: 27157945.
4. Götz I, Grosu A-L. [(18)F]FET-PET Imaging for Treatment and Response Monitoring of Radiation Therapy in Malignant Glioma Patients—A Review. *Front Oncol*. 2013; 3(104). <https://doi.org/10.3389/fonc.2013.00104> PMID: 23630666; PubMed Central PMCID: PMC3635015.
5. Misch M, Guggemos A, Driever PH, Koch A, Grosse F, Steffen IG, et al. (18)F-FET-PET guided surgical biopsy and resection in children and adolescence with brain tumors. *Childs Nerv Syst*. 2015; 31(2):261–7. <https://doi.org/10.1007/s00381-014-2552-y> PMID: 25231277.
6. Langen K-J, Stoffels G, Filss C, Heinzel A, Stegmayr C, Lohmann P, et al. Imaging of amino acid transport in brain tumours: Positron emission tomography with O-(2-[18F]fluoroethyl)-L-tyrosine (FET). *Methods*. 2017; 130:124–34. <https://doi.org/10.1016/j.ymeth.2017.05.019> PMID: 28552264

7. Hutterer M, Nowosielski M, Putzer D, Jansen NL, Seiz M, Schocke M, et al. [18F]-fluoro-ethyl-L-tyrosine PET: a valuable diagnostic tool in neuro-oncology, but not all that glitters is glioma. *Neuro Oncol*. 2013; 15(3):341–51. <https://doi.org/10.1093/neuonc/nos300> PMID: 23335162; PubMed Central PMCID: PMC3578481.
8. Pyka T, Gempt J, Bette S, Ringel F, Förster S. Positron emission tomography and magnetic resonance spectroscopy in cerebral gliomas. *Clin Transl Imaging*. 2017; 5(2):151–8. <https://doi.org/10.1007/s40336-017-0222-2>
9. Verma N, Cowperthwaite MC, Burnett MG, Markey MK. Differentiating tumor recurrence from treatment necrosis: a review of neuro-oncologic imaging strategies. *Neuro Oncol*. 2013; 15(5):515–34. <https://doi.org/10.1093/neuonc/nos307> PMID: 23325863; PubMed Central PMCID: PMC3635510.
10. Gujar SK, Maheshwari S, Bjorkman-Burtscher I, Sundgren PC. Magnetic Resonance Spectroscopy. *J Neuro-Ophthalmol*. 2005; 25(3):217–26. <https://doi.org/10.1097/01.wno.0000177307.21081.81> PMID: 16148633
11. Villanueva-Meyer JE, Mabray MC, Cha S. Current Clinical Brain Tumor Imaging. *Neurosurgery*. 2017; 81(3):397–415. <https://doi.org/10.1093/neuros/nyx103> PubMed Central PMCID: PMC5581219. PMID: 28486641
12. Cha S. Neuroimaging in neuro-oncology. *Neurotherapeutics*. 2009; 6(3):465–77. <https://doi.org/10.1016/j.nurt.2009.05.002> PMID: 19560737; PubMed Central PMCID: PMC5084183.
13. Albert NL, Weller M, Suchorska B, Galldiks N, Soffietti R, Kim MM, et al. Response Assessment in Neuro-Oncology working group and European Association for Neuro-Oncology recommendations for the clinical use of PET imaging in gliomas. *Neuro Oncol*. 2016; 18(9):1199–208. <https://doi.org/10.1093/neuonc/now058> PMID: 27106405
14. Floeth FW, Pauleit D, Sabel M, Stoffels G, Reifenberger G, Riemenschneider MJ, et al. Prognostic Value of O-(2-18F-Fluoroethyl)-L-Tyrosine PET and MRI in Low-Grade Glioma. *J Nucl Med*. 2007; 48(4):519–27. <https://doi.org/10.2967/jnumed.106.037895> PMID: 17401087
15. Pauleit D, Floeth F, Tellmann L, Hamacher K, Hautzel H, Müller H-W, et al. Comparison of O-(2-18F-Fluoroethyl)-L-Tyrosine PET and 3-123I-Iodo- α -Methyl-L-Tyrosine SPECT in Brain Tumors. *J Nucl Med*. 2004; 45(3):374–81. PMID: 15001676.
16. Pauleit D, Stoffels G, Bachofner A, Floeth FW, Sabel M, Herzog H, et al. Comparison of (18)F-FET and (18)F-FDG PET in brain tumors. *Nucl Med Biol*. 2009; 36(7):779–87. <https://doi.org/10.1016/j.nucmedbio.2009.05.005> PMID: 19720290.
17. la Fougère C, Suchorska B, Bartenstein P, Kreth F-W, Tonn J-C. Molecular imaging of gliomas with PET: Opportunities and limitations. *Neuro Oncol*. 2011; 13(8):806–19. <https://doi.org/10.1093/neuonc/nor054> PMC3145468. PMID: 21757446
18. Galldiks N, Stoffels G, Ruge MI, Rapp M, Sabel M, Reifenberger G, et al. Role of O-(2-18F-fluoroethyl)-L-tyrosine PET as a diagnostic tool for detection of malignant progression in patients with low-grade glioma. *J Nucl Med*. 2013; 54(12):2046–54. <https://doi.org/10.2967/jnumed.113.123836> PMID: 24159047.
19. Calcagni ML, Galli G, Giordano A, Taralli S, Anile C, Niesen A, et al. Dynamic O-(2-[18F]fluoroethyl)-L-tyrosine (F-18 FET) PET for glioma grading: assessment of individual probability of malignancy. *Clin Nucl Med*. 2011; 36(10):841–7. <https://doi.org/10.1097/RLU.0b013e3182291b40> PMID: 21892031.
20. Kebir S, Gaertner FC, Mueller M, Nelles M, Simon M, Schafer N, et al. 18F-fluoroethyl-L-tyrosine positron emission tomography for the differential diagnosis of tumefactive multiple sclerosis versus glioma: A case report. *Oncol Lett*. 2016; 11(3):2195–8. <https://doi.org/10.3892/ol.2016.4189> PMID: 26998148; PubMed Central PMCID: PMC4774557.
21. Salber D, Stoffels G, Pauleit D, Oros-Peusquens A-M, Shah NJ, Klauth P, et al. Differential Uptake of O-(2-18F-Fluoroethyl)-L-Tyrosine, L-3H-Methionine, and 3H-Deoxyglucose in Brain Abscesses. *J Nucl Med*. 2007; 48(12):2056–62. <https://doi.org/10.2967/jnumed.107.046615> PMID: 18006612
22. Barbagallo M, Albatly AA, Schreiner S, Hayward-Könnecke HK, Buck A, Kollias SS, et al. Value of 18F-FET PET in Patients With Suspected Tumefactive Demyelinating Disease—Preliminary Experience From a Retrospective Analysis. *Clin Nucl Med*. 2018; 43(11):e385–e91. <https://doi.org/10.1097/RLU.0000000000002244> PMID: 30153143.
23. Burger IA, Huser DM, Burger C, von Schulthess GK, Buck A. Repeatability of FDG quantification in tumor imaging: averaged SUVs are superior to SUVmax. *Nucl Med Biol*. 2012; 39(5):666–70. <https://doi.org/10.1016/j.nucmedbio.2011.11.002> PMID: 22381783
24. Laffon E, Lamare F, de Clermont H, Burger IA, Marthan R. Variability of average SUV from several hot-test voxels is lower than that of SUVmax and SUVpeak. *Eur Radiol*. 2014; 24(8):1964–70. <https://doi.org/10.1007/s00330-014-3222-x> PMID: 24895030

25. Pöpperl G, Götz C, Rachinger W, Gildehaus F-J, Tonn J-C, Tatsch K. Value of O-(2-[18F]fluoroethyl)-L-tyrosine PET for the diagnosis of recurrent glioma. *Eur J Nucl Med Mol Imaging*. 2004; 31(11):1464–70. <https://doi.org/10.1007/s00259-004-1590-1> PMID: 15248032
26. Law I, Albert NL, Arbizu J, Boellaard R, Drzezga A, Galldiks N, et al. Joint EANM/EANO/RANO practice guidelines/SNMMI procedure standards for imaging of gliomas using PET with radiolabelled amino acids and [18F]FDG: version 1.0. *Eur J Nucl Med Mol Imaging*. 2018;1–18. <https://doi.org/10.1007/s00259-018-4207-9> PMID: 30519867
27. Horn PS, Pesce AJ. Reference intervals: an update. *Clin Chim Acta*. 2003; 334(1):5–23. [https://doi.org/10.1016/S0009-8981\(03\)00133-5](https://doi.org/10.1016/S0009-8981(03)00133-5)
28. Benjamini Y, Hochberg Y. Controlling the False Discovery Rate: A Practical and Powerful Approach to Multiple Testing. *J Royal Stat Soc*. 1995; 57(1):289–300. <https://doi.org/10.1111/j.2517-6161.1995.tb02031.x>
29. Louis DN, Perry A, Reifenberger G, von Deimling A, Figarella-Branger D, Cavenee WK, et al. The 2016 World Health Organization Classification of Tumors of the Central Nervous System: a summary. *Acta Neuropathol*. 2016; 131(6):803–20. <https://doi.org/10.1007/s00401-016-1545-1> PMID: 27157931.
30. Cohen J. Set Correlation and Contingency Tables. *Appl Psychol Meas*. 1988; 12(4):425–34. <https://doi.org/10.1177/014662168801200410>
31. Albatly AA, Alsamarah AT, Alhawas A, Veit-Haibach P, Buck A, Stolzmann P, et al. Value of 18F-FET PET in adult brainstem glioma. *Clin Imaging*. 2018; 51:68–75. <https://doi.org/10.1016/j.clinimag.2018.01.015> PMID: 29448122
32. Muoio B, Giovannella L, Treglia G. Recent Developments of 18F-FET PET in Neuro-oncology. *Curr Med Chem*. 2018; 25:1–13. <https://doi.org/10.2174/0929867325666171123202644> PMID: 29173147
33. Dunet V, Rossier C, Buck A, Stupp R, Prior JO. Performance of 18F-fluoro-ethyl-tyrosine (18F-FET) PET for the differential diagnosis of primary brain tumor: a systematic review and Metaanalysis. *J Nucl Med*. 2012; 53(2):207–14. <https://doi.org/10.2967/jnumed.111.096859> PMID: 22302961.
34. Unterrainer M, Diekmann C, Dorostkar M, Vettermann FJ, Kumpfel T, Tonn J-C, et al. Neurosarcoidosis Mimics High-Grade Glioma in Dynamic 18F-FET PET Due to LAT Expression. *Clin Nucl Med*. 2018; 43(11):840–1. <https://doi.org/10.1097/RLU.0000000000002266> PMID: 30179915
35. Burghaus L, Kabbasch C, Deckert M, Ruge MI, Fink GR, Langen K-J, et al. FET PET in Primary Central Nervous System Vasculitis. *Clin Nucl Med*. 2018; 43(9):e322–e3. <https://doi.org/10.1097/RLU.0000000000002197> PMID: 30080188
36. Hutterer M, Burnes E, Riemenschneider MJ, Grosse J, Hellwig D, Galldiks N, et al. AIDS-Related Central Nervous System Toxoplasmosis With Increased 18F-Fluoroethyl-L-Tyrosine Amino Acid PET Uptake Due to LAT1/2 Expression of Inflammatory Cells. *Clin Nucl Med*. 2017; 42(12):e506–e8. <https://doi.org/10.1097/RLU.0000000000001873> PMID: 29076908.
37. Chan M, Hsiao E. Neurosarcoidosis on FET and FDG PET/CT. *Clin Nucl Med*. 2017; 42(3):197–9. <https://doi.org/10.1097/RLU.0000000000001516> PMID: 28045730.
38. Weckesser M, Langen K-J, Rickert CH, Kloska S, Straeter R, Hamacher K, et al. O-(2-[18F]fluoroethyl)-L-tyrosine PET in the clinical evaluation of primary brain tumours. *Eur J Nucl Med Mol Imaging*. 2005; 32(4):422–9. <https://doi.org/10.1007/s00259-004-1705-8> PMID: 15650870.
39. Floeth FW, Pauleit D, Sabel M, Reifenberger G, Stoffels G, Stummer W, et al. 18F-FET PET differentiation of ring-enhancing brain lesions. *J Nucl Med*. 2006; 47(5):776–82. PMID: 16644747.
40. Floeth FW, Sabel M, Stoffels G, Pauleit D, Hamacher K, Steiger H-J, et al. Prognostic Value of 18F-Fluoroethyl-L-Tyrosine PET and MRI in Small Nonspecific Incidental Brain Lesions. *J Nucl Med*. 2008; 49(5):730–7. <https://doi.org/10.2967/jnumed.107.050005> PMID: 18413396
41. Weber WA, Wester H-J, Grosu AL, Herz M, Dzewas B, Feldmann H-J, et al. O-(2-[18F]Fluoroethyl)-L-tyrosine and L-[methyl-11C]methionine uptake in brain tumours: initial results of a comparative study. *Eur J Nucl Med*. 2000; 27(5):542–9. <https://doi.org/10.1007/s002590050541> PMID: 10853810
42. Pauleit D, Floeth FW, Hamacher K, Riemenschneider MJ, Reifenberger G, Muller H-W, et al. O-(2-[18F]fluoroethyl)-L-tyrosine PET combined with MRI improves the diagnostic assessment of cerebral gliomas. *Brain*. 2005; 128(3):678–87. <https://doi.org/10.1093/brain/awh399> PMID: 15689365.
43. Gempt J, Bette S, Buchmann N, Ryang YM, Forschler A, Pyka T, et al. Volumetric Analysis of F-18-FET-PET Imaging for Brain Metastases. *World Neurosurg*. 2015; 84(6):1790–7. <https://doi.org/10.1016/j.wneu.2015.07.067> PMID: 26255241.
44. Pichler R, Dunzinger A, Wurm G, Pichler J, Weis S, Nussbaumer K, et al. Is there a place for FET PET in the initial evaluation of brain lesions with unknown significance? *Eur J Nucl Med Mol Imaging*. 2010; 37(8):1521–8. <https://doi.org/10.1007/s00259-010-1457-6> PMID: 20396883.

45. Salber D, Stoffels G, Oros-Peusquens A-M, Shah NJ, Reifenberger G, Hamacher K, et al. Comparison of O-(2-18F-Fluoroethyl)-L-Tyrosine and L-3H-Methionine Uptake in Cerebral Hematomas. *J Nucl Med*. 2010; 51(5):790–7. <https://doi.org/10.2967/jnumed.109.071423> PMID: [20395334](#)
46. Nowosielski M, DiFranco MD, Putzer D, Seiz M, Recheis W, Jacobs AH, et al. An intra-individual comparison of MRI, [18F]-FET and [18F]-FLT PET in patients with high-grade gliomas. *PLoS One*. 2014; 9(4):e95830. <https://doi.org/10.1371/journal.pone.0095830> PMID: [24759867](#); PubMed Central PMCID: PMC3997484.
47. Sadeghi N, Salmon I, Decaestecker C, Levivier M, Metens T, Wikler D, et al. Stereotactic Comparison among Cerebral Blood Volume, Methionine Uptake, and Histopathology in Brain Glioma. *Am J Neuro-radiol*. 2007; 28(3):455–61. PMID: [17353312](#).
48. Grosu A-L, Astner ST, Riedel E, Nieder C, Wiedenmann N, Heinemann F, et al. An interindividual comparison of O-(2-[18F]fluoroethyl)-L-tyrosine (FET)- and L-[methyl-11C]methionine (MET)-PET in patients with brain gliomas and metastases. *Int J Radiat Oncol Biol Phys*. 2011; 81(4):1049–58. <https://doi.org/10.1016/j.ijrobp.2010.07.002> PMID: [21570201](#).
49. Heiss P, Mayer S, Herz M, Wester HJ, Schwaiger M, Senekowitsch Schmidtke R. Investigation of transport mechanism and uptake kinetics of O-(2-[18F]fluoroethyl)-L-tyrosine in vitro and in vivo. *J Nucl Med*. 1999; 40(8):1367–73. PMID: [10450690](#).
50. Gottler J, Lukas M, Kluge A, Kaczmarz S, Gempt J, Ringel F, et al. Intra-lesional spatial correlation of static and dynamic FET-PET parameters with MRI-based cerebral blood volume in patients with untreated glioma. *Eur J Nucl Med Mol Imaging*. 2017; 44(3):392–7. <https://doi.org/10.1007/s00259-016-3585-0> PMID: [27913827](#).
51. Blanc-Durand P, Van Der Gucht A, Verger A, Langen K-J, Dunet V, Bloch J, et al. Voxel-based 18F-FET PET segmentation and automatic clustering of tumor voxels: A significant association with IDH1 mutation status and survival in patients with gliomas. *PLOS ONE*. 2018; 13(6):e0199379. <https://doi.org/10.1371/journal.pone.0199379> PMID: [29953478](#)
52. Unterrainer M, Vettermann F, Brendel M, Holzgreve A, Lifschitz M, Zähringer M, et al. Towards standardization of 18F-FET PET imaging: do we need a consistent method of background activity assessment? *EJNMMI Research*. 2017; 7(1):1–8. <https://doi.org/10.1186/s13550-016-0252-1> PMID: [28058659](#)
53. Marner L, Henriksen OM, Lundemann M, Larsen VA, Law I. Clinical PET/MRI in neurooncology: opportunities and challenges from a single-institution perspective. *Clin Transl Imaging*. 2017; 5(2):135–49. <https://doi.org/10.1007/s40336-016-0213-8> PMID: [28936429](#).
54. Galldiks N, Langen K-J. Amino acid PET in neuro-oncology: applications in the clinic. *Expert Rev Anti-cancer Ther*. 2017; 17(5):395–7. <https://doi.org/10.1080/14737140.2017.1302799> PMID: [28277832](#)
55. Jadvar H, Colletti PM. Competitive advantage of PET/MRI. *Eur J Radiol*. 2014; 83(1):84–94. <https://doi.org/10.1016/j.ejrad.2013.05.028> PMID: [23791129](#)