



**University of  
Zurich**<sup>UZH</sup>

**Zurich Open Repository and  
Archive**

University of Zurich  
University Library  
Strickhofstrasse 39  
CH-8057 Zurich  
[www.zora.uzh.ch](http://www.zora.uzh.ch)

---

Year: 2021

---

## **3D whole heart imaging in severe funnel chest and non-compaction cardiomyopathy**

Polacin, Malgorzata ; Biaggi, Patric ; Alkadhi, Hatem ; Kozerke, Sebastian ; Manka, R

DOI: <https://doi.org/10.1007/s10554-020-02030-0>

Posted at the Zurich Open Repository and Archive, University of Zurich

ZORA URL: <https://doi.org/10.5167/uzh-190337>

Journal Article

Published Version



The following work is licensed under a Creative Commons: Attribution 4.0 International (CC BY 4.0) License.

Originally published at:

Polacin, Malgorzata; Biaggi, Patric; Alkadhi, Hatem; Kozerke, Sebastian; Manka, R (2021). 3D whole heart imaging in severe funnel chest and non-compaction cardiomyopathy. *International Journal of Cardiovascular Imaging*, 37(2):633-634.

DOI: <https://doi.org/10.1007/s10554-020-02030-0>



## 3D whole heart imaging in severe funnel chest and non-compaction cardiomyopathy

M. Polacin<sup>1,3</sup> · P. Biaggi<sup>2</sup> · H. Alkadhi<sup>3</sup> · S. Kozerke<sup>1</sup> · R. Manka<sup>1,3</sup>

Received: 11 September 2020 / Accepted: 14 September 2020 / Published online: 22 September 2020  
© The Author(s) 2020

A 24-year-old female patient without cardiac symptoms underwent preoperative echocardiography before correction of severe pectus excavatum.

Echocardiography was difficult to perform because of the funnel chest, nevertheless, hypertrabeculated apical segments were diagnosed. To confirm the suspicion of non-compaction cardiomyopathy (NCCM) cardiac magnetic resonance imaging (MRI) was performed. For better visualization of non-compacted and compacted myocardium of the left ventricle (LV) a 3-dimensional (3D) whole heart sequence (0.9 mm slice thickness, isotropic resolution) covering the entire heart and adjacent thoracic structures was performed. The 3D whole heart sequence revealed a severe funnel chest (Fig. 1a) with Haller-Index of 48 (transverse diameter of the chest divided by the distance between the anterior surface of the vertebral body and the posterior surface of the sternum, normal ratio < 2). Mediastinal

structures were shifted into the left hemithorax. The ratio of non-compacted/compacted (NC/C; normal ratio < 2.3) LV myocardium was up to 3.0 in inferolateral midventricular-apical segments (Fig. 1b). Localized pericardial effusion was detected adjacent to the inferobasal right ventricular wall (Fig. 1b, asterisk). In reconstructed maximum intensity projections from the 3D whole heart sequence the sinuses were clearly visible with normal origin of the right coronary artery (RCA) and the left main coronary artery (LM) (Fig. 1c). With only one whole heart sequence we were able to diagnose several cardiac and non-cardiac pathologies at the same time (funnel chest with quantification of the Haller Index, non-compaction cardiomyopathy with calculation of the NC/C ratio, pericardial effusion) and we visualized a normal origin of the RCA and the LM, since coronary anomalies have been described in NCCM [1].

---

✉ M. Polacin  
Malgorzata.Polacin@usz.ch

<sup>1</sup> University of Zurich, Zurich, Switzerland

<sup>2</sup> HeartClinic Hirslanden, Zurich, Switzerland

<sup>3</sup> University Hospital Zurich, Zurich, Switzerland



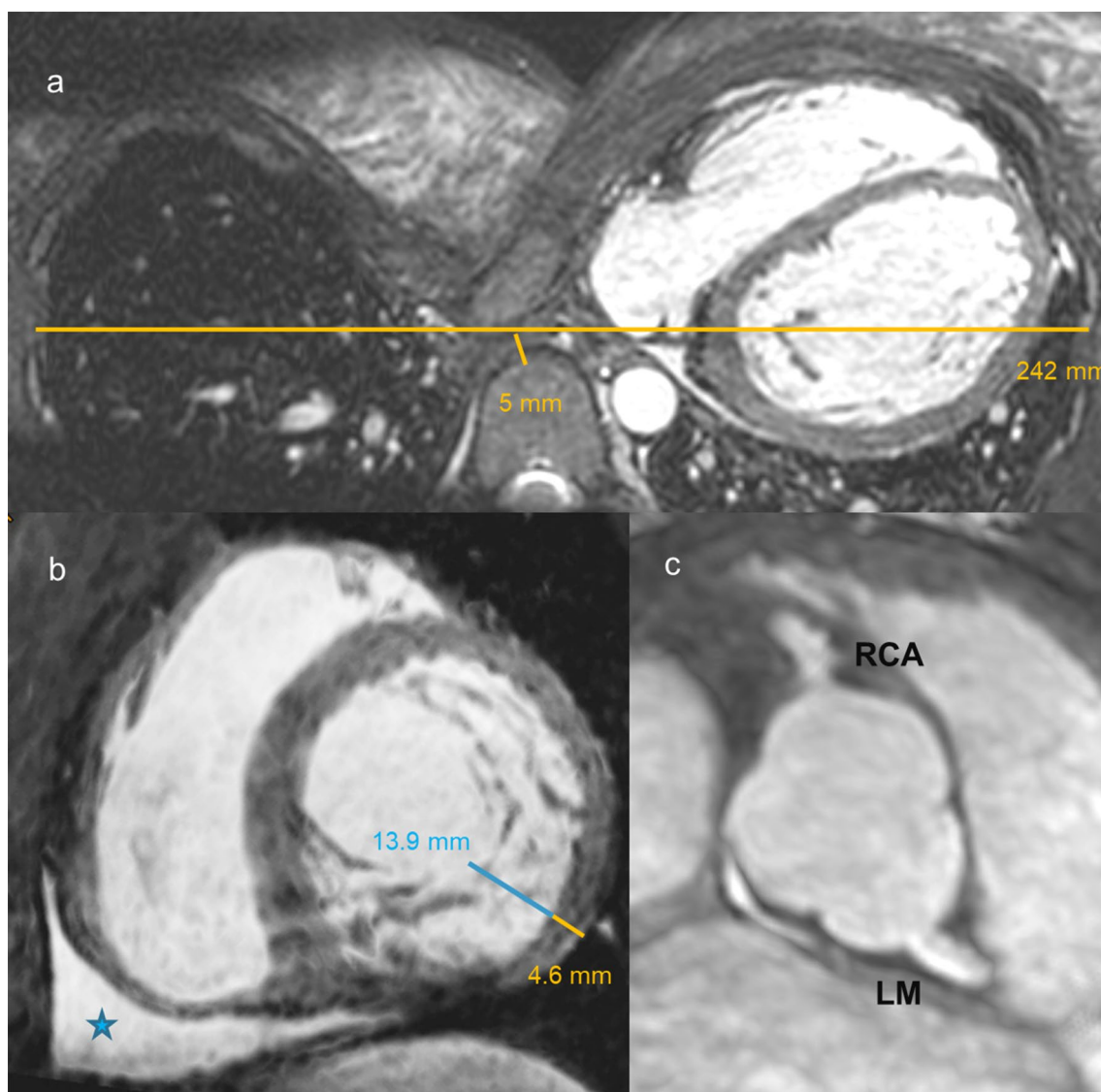

**Fig. 1** **a** Axial reconstruction of the 3D whole heart sequence demonstrating a severe funnel chest (Haller Index = 48) with mediastinal structures displaced into the left hemithorax. **b** Short-axis stack reconstruction from the 3D whole heart sequence with markedly hypertrabeculated left ventricular wall (ratio of non-compacted/compacted myocardium

max. 3.0 in inferolateral midventricular-apical segments). Localized pericardial effusion was detected adjacent to the right ventricular wall (asterisk). **c** In reconstructed maximum intensity projections from the 3D whole heart sequence the sinuses were clearly visible with normal origin of the right (RCA) and left (LM) coronary artery

**Funding** Open access funding provided by University of Zurich.

**Open Access** This article is licensed under a Creative Commons Attribution 4.0 International License, which permits use, sharing, adaptation, distribution and reproduction in any medium or format, as long as you give appropriate credit to the original author(s) and the source, provide a link to the Creative Commons licence, and indicate if changes were made. The images or other third party material in this article are included in the article's Creative Commons licence, unless indicated otherwise in a credit line to the material. If material is not included in the article's Creative Commons licence and your intended use is not permitted by statutory regulation or exceeds the permitted use, you will need to obtain permission directly from the copyright

holder. To view a copy of this licence, visit <http://creativecommons.org/licenses/by/4.0/>.

## Reference

1. Iacovelli F, Pepe M, Contegiacomo G, Alberotanza V, Masi F, Bortone AS et al (2016) A striking coronary artery pattern in a grown-up congenital heart disease patient. *Case Rep Cardiol.* <https://doi.org/10.1155/2016/5482578>

**Publisher's Note** Springer Nature remains neutral with regard to jurisdictional claims in published maps and institutional affiliations.