



Year: 2020

Case report of sequential bilateral spontaneous pneumothorax in a never-ventilated, lung-healthy COVID-19-patient

Caviezel, Claudio ; Weiss, Lina ; Haessig, Gabriela ; Alfaré, Christian ; Haberecker, Martina ; Varga, Zsuzsanna ; Frauenfelder, Thomas ; Opitz, Isabelle

Abstract: Introduction: Patients with COVID-19 infection and severe lung parenchyma alterations may need mechanical ventilation with subsequent pneumothorax and eventually persistent air leak in case of pre-existing lung disease. Presentation of case: This report presents the case of a never-ventilated 58 years old male patient without pre-existing, underlying lung disease demonstrating severe lung parenchyma changes due to COVID-19-pneumonia. He suffered from recurrent bilateral spontaneous pneumothoraces, which were successfully treated with bilateral thoracoscopy and resections of the destroyed lung areas. Notably, he has already been under treatment with anticoagulation due to portal thrombosis 8 years ago. Discussion: Although especially known from patients under mechanical ventilation, this patient suffered from spontaneous pneumothorax without ever been ventilated. Probably due to the severe vascular inflammatory changes and focal endothelitis like also seen in other organs of COVID-19 patients, the pneumothorax may lead to a prolonged air leak, which needs surgical therapy. The patients pre-existing anticoagulation therapy may prevented him from a mere severe course. Conclusion: Early surgical therapy may be considered in COVID-19 patients with persistent air leak, even if not mechanically ventilated. Simultaneously, the role of early anticoagulation needs further investigation.

DOI: <https://doi.org/10.1016/j.ijscr.2020.09.148>

Posted at the Zurich Open Repository and Archive, University of Zurich

ZORA URL: <https://doi.org/10.5167/uzh-190725>

Journal Article

Published Version



The following work is licensed under a Creative Commons: Attribution-NonCommercial-NoDerivatives 4.0 International (CC BY-NC-ND 4.0) License.

Originally published at:

Caviezel, Claudio; Weiss, Lina; Haessig, Gabriela; Alfaré, Christian; Haberecker, Martina; Varga, Zsuzsanna; Frauenfelder, Thomas; Opitz, Isabelle (2020). Case report of sequential bilateral spontaneous pneumothorax in a never-ventilated, lung-healthy COVID-19-patient. *International Journal of Surgery Case Reports*, 75:441-445.

DOI: <https://doi.org/10.1016/j.ijscr.2020.09.148>



Contents lists available at ScienceDirect

International Journal of Surgery Case Reports

journal homepage: www.casereports.com

Case report of sequential bilateral spontaneous pneumothorax in a never-ventilated, lung-healthy COVID-19-patient

Claudio Caviezel^{a,*}, Lina Weiss^{a,1}, Gabriela Haessig^a, Christian Alfaré^b,
Martina Haberecker^c, Zsuzsanna Varga^c, Thomas Frauenfelder^d, Isabelle Opitz^a

^a Department of Thoracic Surgery, University Hospital Zurich, Switzerland^b Department of Internal Medicine, Section for Pulmonology, Regional Hospital Uster, Switzerland^c Institute of Pathology and Molecular Pathology, University Hospital Zurich, Switzerland^d Institute of Diagnostic and Interventional Radiology, University Hospital Zurich, Switzerland

ARTICLE INFO

Article history:

Received 23 August 2020

Received in revised form

21 September 2020

Accepted 21 September 2020

Available online 24 September 2020

Keywords:

COVID-19

Pneumothorax

Thoracoscopy

ABSTRACT

INTRODUCTION: Patients with COVID-19 infection and severe lung parenchyma alterations may need mechanical ventilation with subsequent pneumothorax and eventually persistent air leak in case of pre-existing lung disease.

PRESENTATION OF CASE: This report presents the case of a never-ventilated 58 years old male patient without pre-existing, underlying lung disease demonstrating severe lung parenchyma changes due to COVID-19-pneumonia. He suffered from recurrent bilateral spontaneous pneumothoraces, which were successfully treated with bilateral thoracoscopy and resections of the destroyed lung areas. Notably, he has already been under treatment with anticoagulation due to portal thrombosis 8 years ago.

DISCUSSION: Although especially known from patients under mechanical ventilation, this patient suffered from spontaneous pneumothorax without ever been ventilated. Probably due to the severe vascular inflammatory changes and focal endothelitis like also seen in other organs of COVID-19 patients, the pneumothorax may lead to a prolonged air leak, which needs surgical therapy. The patient's pre-existing anticoagulation therapy may have prevented him from a more severe course.

CONCLUSION: Early surgical therapy may be considered in COVID-19 patients with persistent air leak, even if not mechanically ventilated. Simultaneously, the role of early anticoagulation needs further investigation.

© 2020 The Author(s). Published by Elsevier Ltd on behalf of IJS Publishing Group Ltd. This is an open access article under the CC BY-NC-ND license (<http://creativecommons.org/licenses/by-nc-nd/4.0/>).

1. Introduction

Increasing reports about lung parenchyma alterations in SARS-CoV-2 patients are emerging [1–5]. Radiological and histological findings suggest inflammatory interstitial changes as seen in cryptogenic organizing pneumonia (COP [4,5]). In case of mechanical ventilation, iatrogenic pneumothorax with chest tube management might occur [2]. A recent report describes two cases of COVID-19 patients with persistent air leak under mechanical ventilation, where thorascopic bleb resection was performed [6]. While pneumothorax has been described as rare clinical manifestation in COVID-19 patients [1–3], to our knowledge no reports about persistent air leaks in non-ventilated patients with no pre-existing underlying lung disease like emphysema or blebs have

been presented yet. According to our observations in these cases, early thoracoscopy might be indicated.

2. Presentation of case

A 58 year-old police officer was admitted to a regional hospital for a severe dry cough and progressive discomfort. Besides arterial hypertension, adipositas (BMI 30.7 kg/m²) and portal vein thrombosis 8 years ago treated with consecutive oral anticoagulation, the patient was otherwise healthy. This never-smoker had no underlying symptomatic lung disease. Subsequently, he was diagnosed with COVID-19 after a CT scan (Fig. 1a) showed typical COVID-19 associated findings including ground-glass consolidation and crazy-paving pattern although two nasopharyngeal swabs showed negative PCR results. An antibody and nasopharyngeal swab test on day 3 after hospitalization confirmed the diagnosis. The patient had a prolonged course of disease with recurrent sub-febrile temperatures, fluctuating inflammatory blood parameters, anosmia and dysgeusia, constant oxygen dependency and increasing inflammatory changes on CT scan (Fig. 1b). 22 days later a singular dose

* Corresponding author at: Department of Thoracic Surgery, University Hospital Zurich, Rämistrasse 100, CH-8091 Zurich, Switzerland.

E-mail address: claudio.caviezel@usz.ch (C. Caviezel).

¹ Shared first authorship.

<https://doi.org/10.1016/j.ijscr.2020.09.148>

2210-2612/© 2020 The Author(s). Published by Elsevier Ltd on behalf of IJS Publishing Group Ltd. This is an open access article under the CC BY-NC-ND license (<http://creativecommons.org/licenses/by-nc-nd/4.0/>).

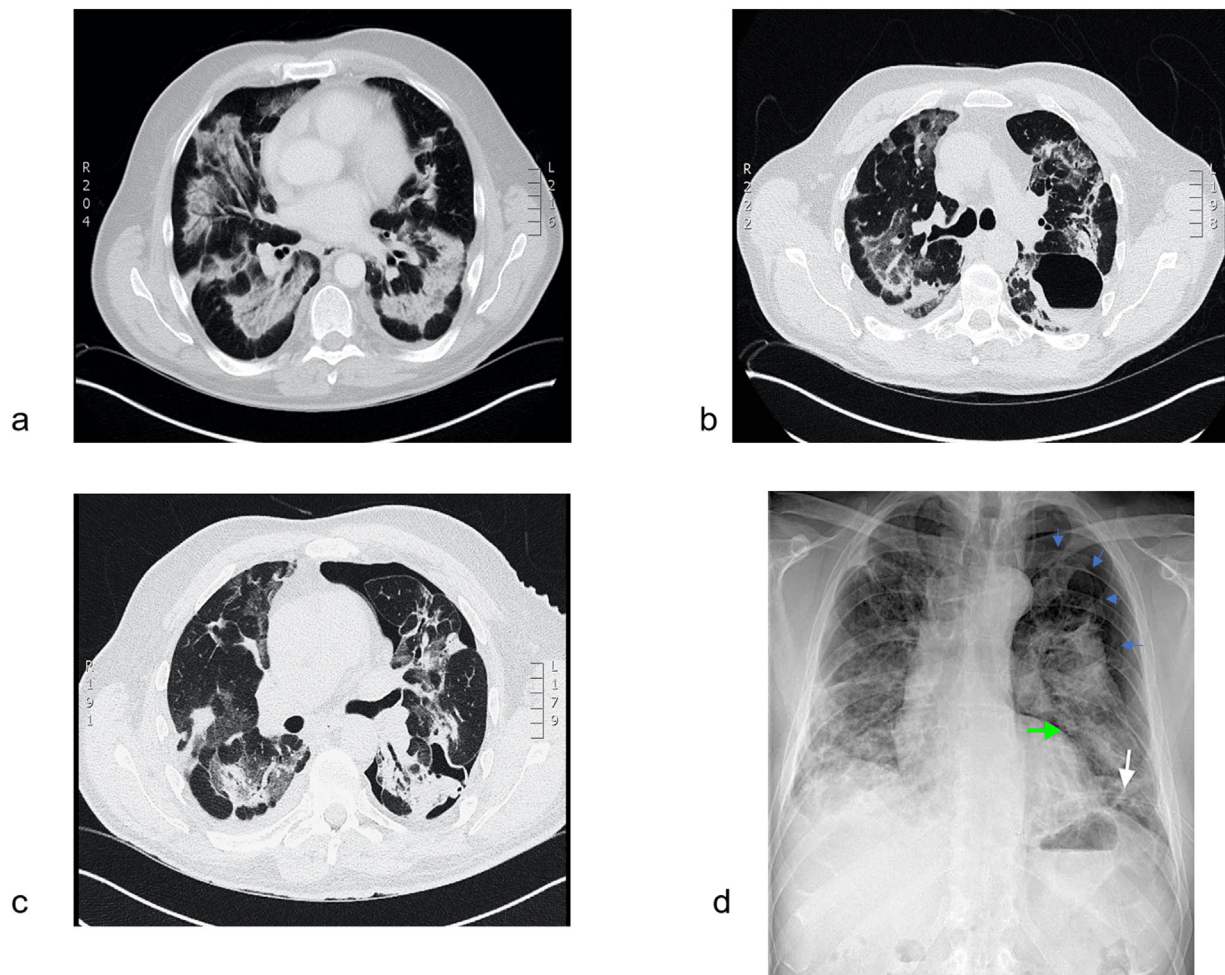

Fig. 1. The progression of SARS-CoV2 previous to being transferred to our department. a) CT-scan showing focal consolidation with ground-glass peribronchovascular changes. b) CT-scan 1 month later showing peribulbar consolidation and reverse Halo-sign, similar to organizing pneumonia and newly appeared cystic lesions. c) CT-scan showing spontaneous pneumothorax. d) X-ray image showing the extend of pneumothorax (blue arrows) and two chest tubes (green and white arrow). (For interpretation of the references to colour in this figure legend, the reader is referred to the web version of this article).

of tocilizumab 800 mg was administered followed by a fast subjective improvement of the patient's clinical condition. However, on day 26 he developed a spontaneous pneumothorax on his left side (Fig. 1c), which was initially drained with a 12-French chest tube. Four days later a second tube was placed due to an inadequately expanded lung. After initial re-expansion, the patient suffered from recurrent pneumothorax 5 days later (Fig. 1d). With recurrent episodes of air leak, the patient was transferred to us. We inserted a larger chest tube (28 French), leading to pulmonary re-expansion which, however, lasted only for 24 h. We performed an exploratory thoracoscopy on the left side (10 days after initial pneumothorax). A bulla-like lesion filled with hematoma on segment 6 (Fig. 2a) was observed. The entire lung was covered with a thin layer of fibrin deposits and showed several cauliflower-like scarred lesions, possibly corresponding to the COP like lesions seen on CT (Fig. 2b). The hematoma was resected with reinforced stapling devices and two chest tubes were placed. Six days later the patient developed a spontaneous pneumothorax on the right side (Fig. 3c) and was directly scheduled for thoracoscopy. No active air leak was found, but the lower lobe showed again a bulla-like hematoma (Fig. 2c). Scarred lesions were found on the lower and middle lobe (Fig. 2d). The hematoma was resected. The histology

of the resected material from both sides showed fibrotic tissue, fibrinous inflammatory changes, intra-alveolar hemorrhage and reactive mesothelial changes as well as endothelitis (Fig. 3a and b).

Left-sided redo-thoracoscopy with wedge resection and implantation of an indwelling permanent pleura catheter was performed 18 days after surgery due to persisting air leak. The patient was dismissed into rehabilitation in an improved general state of health after almost 2 months of hospitalization in total, without significant air leak indicated by the attached drainage system.

The indwelling permanent pleura catheter was removed in an outpatient setting 30 days after dismissal from the hospital and after successful rehabilitation. He had almost fully recovered and was about to start working again. The final X-ray after removal of the permanent pleural catheter showed a fully expanded lung (Fig. 3d). This case presentation is performed following the SCARE guidelines [6].

3. Discussion

To our knowledge, this is the first reported case of SARS-CoV-2 related pneumothorax treated by thoracoscopic wedge-resection

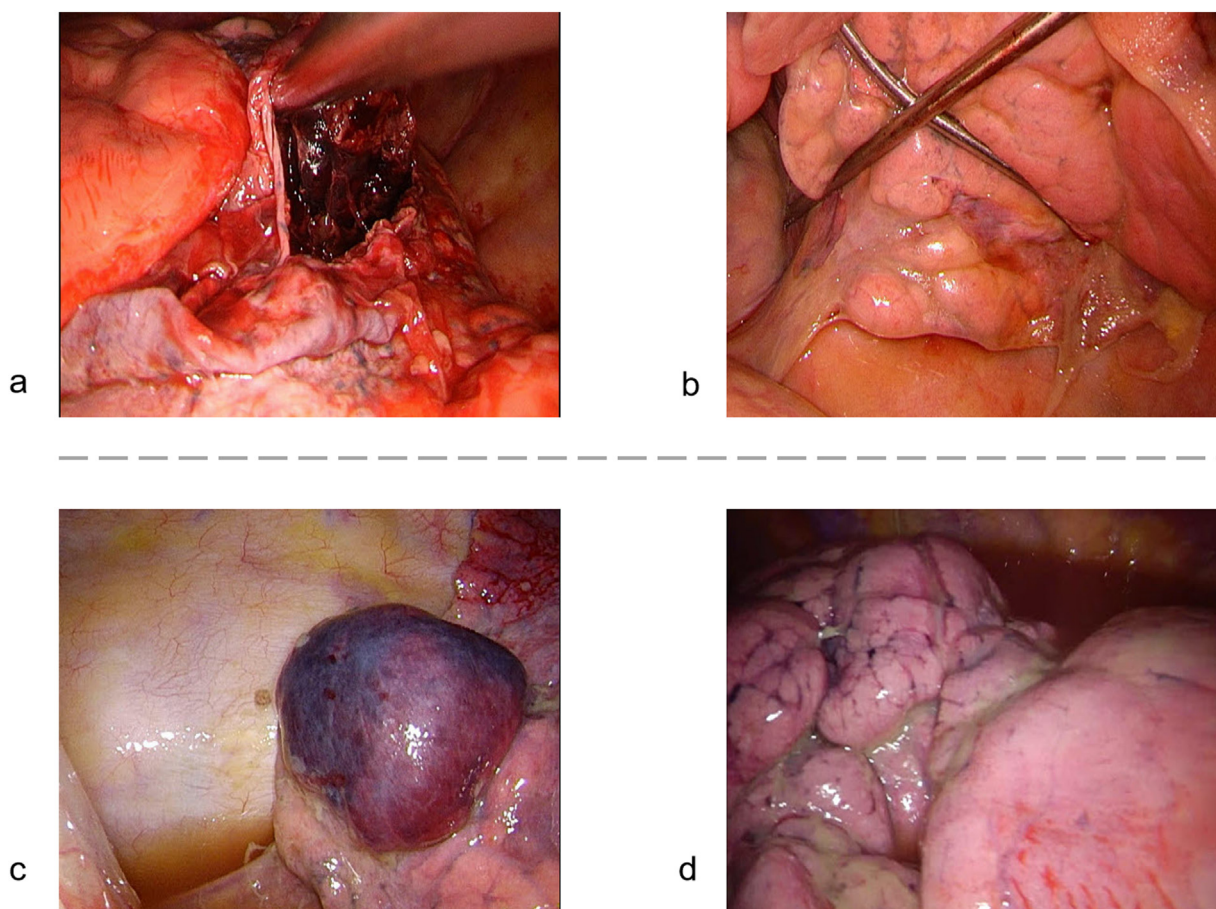

Fig. 2. Intraoperative images from the two first thorascopies. On the left side: a) prominent ruptured bulla (consecutively resected). b) adhesions and cauliflower like rearrangement of lung tissue. Procedure 2 on the right side: c) blood filled bulla (consecutively resected). d) cauliflower like rearrangement of lung tissue.

in a patient without pre-existing lung disease or history of mechanical ventilation. Pneumothorax is a rare COVID-19 associated complication with only a few descriptions in current literature [1–3]. Aiolfi et al. have published two cases of thoracoscopic wedge-resection in intubated patients who suffered from pneumothorax as successful surgical intervention after persistent air leakage. Long-term outcome of these cases is unknown [7]. Our case shows a prolonged recovery after delayed wedge resection due to spontaneous pneumothorax directly in contrast to quick recovery after almost immediate surgical intervention to treat pneumothorax on the opposite side.

Histological changes of the resected lung wedge demonstrated typical signs as vascular inflammatory changes, focal endothelitis and signs of an organizing pneumonia with intra-alveolar hemorrhagic areas, which have been previously described in association with COVID-19 infection [4,5]. Whether the phenomenon of the intra-alveolar hemorrhages represents a morphological picture of the viral induced disturbed pulmonary microvasculature or is a result of the necessary anticoagulation therapy, needs to be addressed in further studies [4,5]. As suggested in the literature, and based on the intraoperative images of chronic cauliflower-like lesions in this patient, we assume that the viral-induced pulmonary changes lead to a consequent increased frailty of tissue [1]. In CT scans, lesions are often seen subpleurally and in peripheral location [8], much in accordance with our intraoperative findings.

Notable in our patient is that at no point mechanical ventilation was necessary despite the severe lung tissue alterations. Given the recent findings that SARS-CoV-2's adhesion to the ACE2 receptor also in endothelia can cause micro-embolism [4], the patient's continuous therapeutic anticoagulation might have prevented him from suffering a more serious course. Improved outcome in patients who received anticoagulation when showing signs of disseminated intravascular coagulopathy was reported [9].

4. Conclusion

Early surgical intervention as well as early use of anticoagulation in patients deserve further investigation.

Disclosure

All authors report no conflict of interest.

Funding

This research did not receive any specific grant from funding agencies in the public, commercial, or not-for-profit sectors.

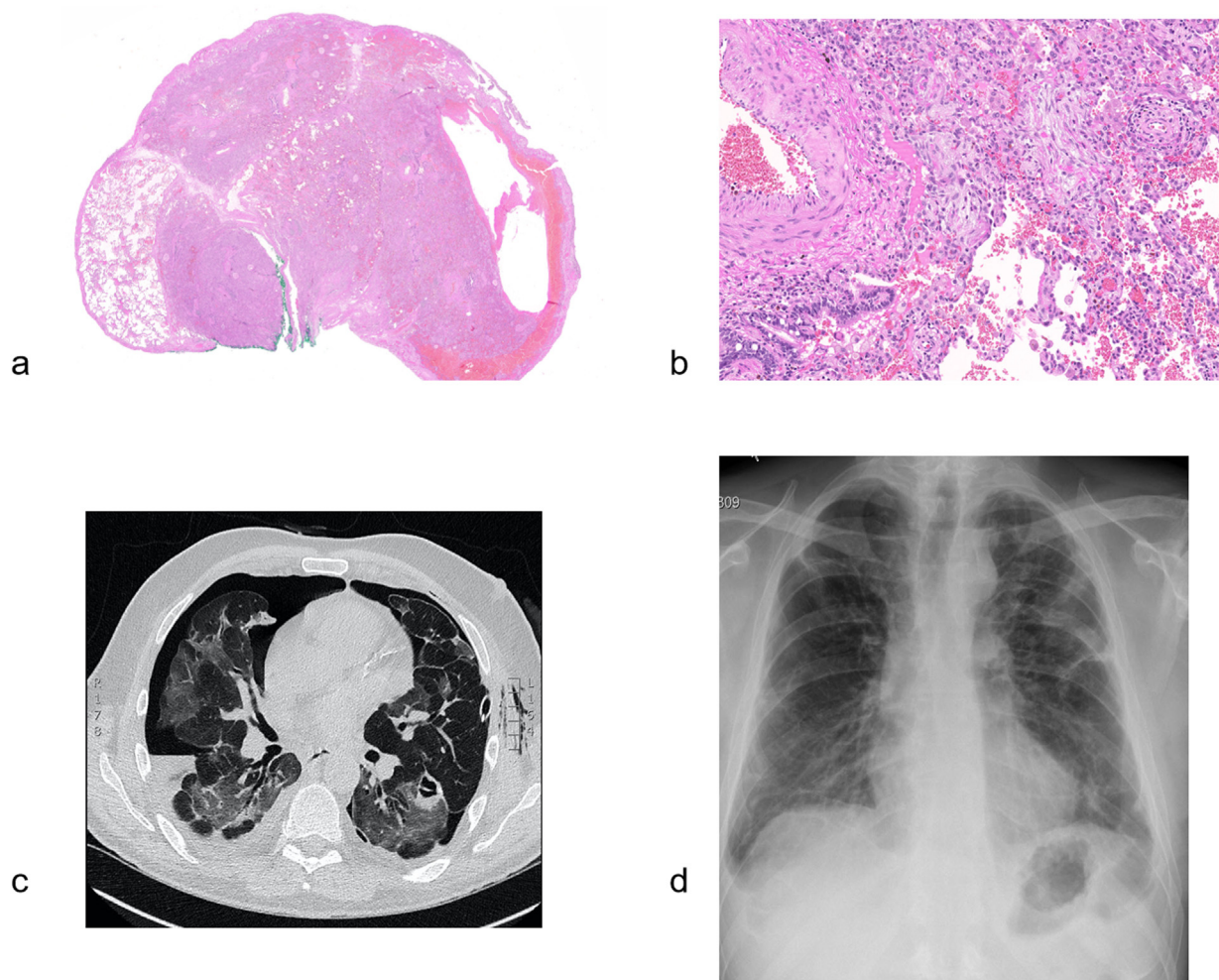

Fig. 3. a) Microscopic picture of the resected lung tissue with defined area of atelectatic lung with intra-alveolar hemorrhage and subpleural hematoma. (Hematoxylin Eosin staining (HE), 50× magnification). b) residual endotheliitis in small and medium sized vessel and intra-alveolar polypoid fibroblast plugs specifying organizing pneumonia (HE, 200× magnification). c) CT-scan showing spontaneous pneumothorax on the right side and residual ground-glass opacities. d) final X-ray about 5 weeks after hospitalization showing a fully re-expanded lung.

Ethical approval

In Switzerland, case reports are not required to be voted by the Swiss Ethics. If required, this specific confirmation can be given later. See Informed Consent below.

Informed consent

Written informed consent was obtained from the patient for publication of this case report and accompanying images. A copy of the written consent is available for review by the Editor-in-Chief of this journal on request.

Author contribution

1. Conceptualization: CC, LW, IO.
2. Data curation: CC, LW, GH, CA, MH, ZV, TF, IO.
3. Formal analysis: CC, LW, GH, CA, MH, ZV, TF, IO.
4. Funding acquisition: n/a.
5. Investigation & Methodology: CC, LW, GH, CA, MH, ZV, TF, IO.
6. Project administration: CC, IO.
7. Resources: CC, LW, GH, CA, MH, ZV, TF, IO.
8. Software: n/a.
9. Supervision: IO.

10. Validation: CC, LW, IO.

11. Visualization: CC, LW, IO.

12. Writing - original draft: CC, LW.

13. Writing - review & editing: CC, LW, GH, CA, MH, ZV, TF, IO.

Registration of research studies

N/A.

Guarantor

Claudio Caviezel & Isabelle Opitz.

Provenance and peer review

Not commissioned, externally peer-reviewed.

References

- [1] R. Sun, H. Liu, X. Wang, Mediastinal emphysema, giant bulla, and pneumothorax developed during the course of COVID-19 pneumonia, Korean J. Radiol. 21 (5) (2020) 541–544, <http://dx.doi.org/10.3348/kjr.2020.0180>.
- [2] S. Rohailla, N. Ahmed, K. Gough, SARS-CoV-2 infection associated with spontaneous pneumothorax, Can. Med. Assoc. J. (2020), <http://dx.doi.org/10.1503/cmaj.200609>, cmaj.200609.

- [3] W. Wang, R. Gao, Y. Zheng, L. Jiang, COVID-19 with spontaneous pneumothorax, pneumomediastinum and subcutaneous emphysema, *J. Travel Med.* 27 (5) (2020).
- [4] Z. Varga, A.J. Flammer, P. Steiger, et al., Endothelial cell infection and endotheliitis in COVID-19, *Lancet* 395 (10234) (2020) 1417–1418, [http://dx.doi.org/10.1016/S0140-6736\(20\)30937-5](http://dx.doi.org/10.1016/S0140-6736(20)30937-5).
- [5] S. Tian, W. Hu, L. Niu, H. Liu, H. Xu, S.Y. Xiao, Pulmonary pathology of early-phase 2019 novel coronavirus (COVID-19) pneumonia in two patients with lung cancer, *J. Thorac. Oncol.* 15 (5) (2020) 700–704, <http://dx.doi.org/10.1016/j.jtho.2020.02.010>.
- [6] R.A. Agha, M.R. Borrelli, R. Farwana, K. Koshy, A. Fowler, D.P. Orgill, For the SCARE Group, The SCARE 2018 statement: updating consensus surgical CAse REport (SCARE) Guidelines, *Int. J. Surg.* (60) (2018) 132–136.
- [7] A. Aiolfi, T. Biraghi, A. Montisci, et al., Management of persistent pneumothorax with thoracoscopy and blebs resection in Covid-19 patients, *Ann. Thorac. Surg.* (2020), <http://dx.doi.org/10.1016/j.athoracsur.2020.04.011>.
- [8] Q. Hu, H. Guan, Z. Sun, et al., Early CT features and temporal lung changes in COVID-19 pneumonia in Wuhan, China, *Eur. J. Radiol.* (January) (2020).
- [9] N. Tang, H. Bai, X. Chen, J. Gong, D. Li, Z. Sun, Anticoagulant treatment is associated with decreased mortality in severe coronavirus disease 2019 patients with coagulopathy, *J. Thromb. Haemost.* (March) (2020) 1094–1099, <http://dx.doi.org/10.1111/jth.14817>.

Open Access

This article is published Open Access at [sciencedirect.com](https://www.sciencedirect.com). It is distributed under the [IJSCR Supplemental terms and conditions](#), which permits unrestricted non commercial use, distribution, and reproduction in any medium, provided the original authors and source are credited.