



**University of
Zurich^{UZH}**

**Zurich Open Repository and
Archive**

University of Zurich
University Library
Strickhofstrasse 39
CH-8057 Zurich
www.zora.uzh.ch

Year: 2021

Human CD34+ Hematopoietic Stem Cell–Engrafted NSG Mice: Morphological and Immunophenotypic Features

Blümich, Sandra ; Zdimerova, Hana ; Münz, Christian ; Kipar, Anja ; Pellegrini, Giovanni

Abstract: Immunodeficient mice engrafted with human immune cells represent an innovative tool to improve translatability of animal models for the study of human diseases. Immunophenotyping in these mice focuses on engraftment rates and cellular differentiation in blood and secondary lymphoid organs, and is predominantly carried out by FACS (fluorescent activated cell sorting) analysis; information on the morphological aspects of engraftment and the prevalence of histologic lesions is limited. We histologically examined 3- to 6-month-old NSG mice, naïve or engrafted with CD34+ human hemopoietic stem cells (HSC), and employed a quantitative immunohistochemical approach to identify human and murine cell compartments, comparing the results with the FACS data. NSG mice mainly exhibited incidental findings in lungs, kidneys, testes, and adrenal glands. A 6-month-old NSG mouse had a mediastinal lymphoblastic lymphoma. The lymphoid organs of NSG mice lacked typical lymphoid tissue architecture but frequently exhibited small periarteriolar leukocyte clusters in the spleen. Mice engrafted with human HSC frequently showed nephropathy, ovarian atrophy, cataract, and abnormal retinal development, lesions considered secondary to irradiation. In addition, 20% exhibited multisystemic granulomatous inflammatory infiltrates, dominated by human macrophages and T cells, leading to the observed 7% mortality and morbidity. Immunophenotypic data revealed variable repopulation of lymphoid organs with hCD45+ human cells, which did not always parallel the engraftment levels measured via FACS. The study describes the most common pathological features in young NSG mice after human HSC engraftment. As some of these lesions contribute to morbidity, morphological assessment of the engraftment at tissue level might help improve immunophenotypic evaluations of this animal model.

DOI: <https://doi.org/10.1177/0300985820948822>

Posted at the Zurich Open Repository and Archive, University of Zurich

ZORA URL: <https://doi.org/10.5167/uzh-192411>

Journal Article

Accepted Version

Originally published at:

Blümich, Sandra; Zdimerova, Hana; Münz, Christian; Kipar, Anja; Pellegrini, Giovanni (2021). Human CD34+ Hematopoietic Stem Cell–Engrafted NSG Mice: Morphological and Immunophenotypic Features. *Veterinary Pathology*, 58(1):161-180.

DOI: <https://doi.org/10.1177/0300985820948822>

Veterinary Pathology

Human CD34+ hematopoietic stem cell-engrafted NSG mice: Morphological and immunophenotypic features

Journal:	<i>Veterinary Pathology</i>
Manuscript ID	VET-19-FLM-0283.R3
Manuscript Type:	Full Length Manuscript
Date Submitted by the Author:	n/a
Complete List of Authors:	Blümich, Sandra; University of Zurich, Institute of Veterinary Pathology Zdimerova, Hana; University of Zurich, Institute of Experimental Immunology Münz, Christian; University of Zurich, Institute of Experimental Immunology Kipar, Anja; University of Zurich, Institute of Veterinary Pathology; University of Liverpool, Institute of Global Health Pellegrini, Giovanni; University of Zurich, Institute of Veterinary Pathology
Keywords:	NSG mice, CD34+ stem cells, engraftment, humanized mice, graft versus host disease, lymphoma, non-obese diabetic mice, granulomatous inflammation
Abstract:	<p>Immunodeficient mice engrafted with human immune cells represent an innovative tool to improve translatability of animal models for the study of human diseases. Immunophenotyping in these mice focuses on engraftment rates and cellular differentiation in blood and secondary lymphoid organs, and is predominantly carried out by FACS analysis; information on the morphological aspects of engraftment and the prevalence of histologic lesions is limited.</p> <p>We histologically examined 3-6-month-old NSG mice, naïve or engrafted with CD34+ human hemopoietic stem cells (HSC), and employed a quantitative immunohistochemical approach to identify human and murine cell compartments, comparing the results with the FACS data. NSG mice mainly exhibited incidental findings in lungs, kidneys, testes and adrenal glands. A 6-month-old NSG mouse had a mediastinal lymphoblastic lymphoma. The lymphoid organs of NSG mice lacked typical lymphoid tissue architecture but frequently exhibited small periarteriolar leukocyte clusters in the spleen. Mice engrafted with human HSC frequently showed nephropathy, ovarian atrophy, cataract and abnormal retinal development, lesions considered secondary to irradiation. In addition, 20% exhibited multisystemic granulomatous inflammatory infiltrates, dominated by human macrophages and T cells, leading to the observed 7% mortality and morbidity. Immunophenotypic data revealed variable repopulation of lymphoid organs with hCD45+ human cells, which did not always parallel the engraftment levels measured via FACS.</p> <p>The study describes the most common pathological features in young</p>

	NSG mice after human HSC engraftment. As some of these lesions contribute to morbidity, morphological assessment of the engraftment at tissue level might help improve immunophenotypic evaluations of this animal model.



Human CD34⁺ hematopoietic stem cell-engrafted NSG mice: Morphological and immunophenotypic features

Sandra Blümich, Hana Zdimerova, Christian Münz, Anja Kipar, Giovanni Pellegrini

Laboratory for Animal Model Pathology (LAMP), Institute of Veterinary Pathology,

Vetsuisse Faculty, University of Zurich, Zurich, Switzerland (SB, AK, GP)

Viral Immunobiology, Institute of Experimental Immunology, University of Zurich, Zurich, Switzerland (HZ, CM)

Corresponding author:

Anja Kipar

Institute of Veterinary Pathology

Vetsuisse Faculty

University of Zurich

Winterthurerstrasse 268

CH - 8057 Zurich

Switzerland

Phone: 41 44 635 85 51

Fax: +41 44 6358934

E-mail address: anja.kipar@uzh.ch

Abstract

Immunodeficient mice engrafted with human immune cells represent an innovative tool to improve translatability of animal models for the study of human diseases. Immunophenotyping in these mice focuses on engraftment rates and cellular differentiation in blood and secondary lymphoid organs, and is predominantly carried out by FACS analysis; information on the morphological aspects of engraftment and the prevalence of histologic lesions is limited.

We histologically examined 3-6-month-old NSG mice, naïve or engrafted with CD34⁺ human hemopoietic stem cells (HSC), and employed a quantitative immunohistochemical approach to identify human and murine cell compartments, comparing the results with the FACS data.

NSG mice mainly exhibited incidental findings in lungs, kidneys, testes and adrenal glands. A 6-month-old NSG mouse had a mediastinal lymphoblastic lymphoma. The lymphoid organs of NSG mice lacked typical lymphoid tissue architecture but frequently exhibited small periaarteriolar leukocyte clusters in the spleen. Mice engrafted with human HSC frequently showed nephropathy, ovarian atrophy, cataract and abnormal retinal development, lesions considered secondary to irradiation. In addition, 20% exhibited multisystemic granulomatous inflammatory infiltrates, dominated by human macrophages and T cells, leading to the observed 7% mortality and morbidity. Immunophenotypic data revealed variable repopulation of lymphoid organs with hCD45⁺ human cells, which did not always parallel the engraftment levels measured via FACS.

The study describes the most common pathological features in young NSG mice after human HSC engraftment. As some of these lesions contribute to morbidity, morphological assessment of the engraftment at tissue level might help improve immunophenotypic evaluations of this animal model.

51

52

53 **Keywords:** NSG mice, non-obese diabetic mice, Prkdc^{scid}, IL-2R^γ^{null}, CD34⁺ stem
54 cells, engraftment, humanized mice, granulomatous inflammation, graft versus host
55 disease, lymphoma, radiation nephropathy.

56

For Peer Review

Recent advances in the generation of humanized murine models, featuring immunodeficient mice engrafted with human immune system cells, have brought tangible breakthroughs in numerous research fields, such as the preclinical development of immunotherapeutic agents and the study of infectious, metabolic and autoimmune diseases. Progress has been facilitated by the optimisation of immunodeficient mouse models, which, being deprived of acquired and innate immunity, can be transplanted with human cells that eventually develop into a variably functional immune system in the model.^{9,45,57,61}

Among the numerous immunodeficient mouse strains available, the NOD-scid IL-2R γ^{null} (NSG) mouse is currently the most widely used for successful humanization of the immune system, showing one of the highest engraftment rates among the various strains.^{29,64} NSG mice are non-obese diabetic (NOD) mice bearing the Prkdc^{scid} mutation and a genetic deletion of the common γ chain of the IL-2 receptor. Accordingly, they exhibit defects in lymphoid cell development, lacking both innate and adaptive lymphocytes, and have diminished complement activity due to C5 deficiency.^{9,24,52} In contrast to their NOD/scid predecessors, NSG mice are not prone to develop thymic lymphoma; they have a long life span of about two years.^{9,23}

Functional immune system abnormalities in immunodeficient mice are associated with abnormal development of the primary and secondary lymphoid organs; however, the morphological equivalents of the latter vary across the available models.⁴⁹ NSG mice, for example, exhibit a small spleen, thymus and lymph nodes that lack lymphoid structures and are composed almost exclusively of reticular stromal cells.^{47,51,52}

Immunodeficient mice can be transiently or stably humanized by administration of human mature lymphoid or CD34⁺ hematopoietic stem cells (HSC), respectively.⁶¹

Most models allow multi-lineage human immune cell engraftment and both the

acquired and innate human immune system components develop to variable degrees. The present study focuses on CD34⁺ HSC humanized NSG (hu-NSG) mice, a model in which T and B cell engraftment is generally successful, though without consistent immunoglobulin (Ig) class switching and mostly IgM production by B cells.^{19,45,56} Hu-NSG mice have human dendritic cells, NK cells and myeloid cells including neutrophils.^{25,35,60} However, the latter two are generally seen at low numbers, and seem to be defective in their maturation and function.^{19,23,45,57} It has been shown that the transplanted human leukocytes form variably sized aggregates in the lymphoid organs of these mice, which in general do not exhibit distinctive secondary lymphoid structures such as lymphoid follicles in spleen and lymph nodes.^{23,57,60} In the thymus, repopulation appears to be more efficient in immunodeficient mice transplanted shortly after birth, whilst in mice engrafted at adult age the thymus is less prone to support human cell engraftment.^{7,62} In the bone marrow the proportion of lymphoid and myeloid cells varies, as different published studies indicate.^{60,62}

Effective engraftment in hu-NSG mice is generally determined by fluorescent activated cell sorting (FACS) analysis of the blood, usually at 12-16 weeks post-engraftment. The FACS data suggest that the extent of engraftment can vary substantially depending on the age of the mice, the source and manipulation of the HSC, and the administration route.^{23,26} So far, most of the immunophenotyping data that are available for these mice are based on FACS analyses, carried out on circulating and organ-specific immune cells at different endpoints.^{7,26,39,56}

Accordingly, there is very limited information concerning the *in situ* aspects of engraftment, in particular in the hemolymphatic tissues and, specifically, how these correlate with the engraftment rates and cellular differentiation determined by FACS. Furthermore, little is known about the incidence of spontaneous diseases and

common histopathological lesions in hu-NSG mice, and even in NSG mice. Information about the spectrum of histopathological lesions occurring spontaneously in NSG mice is mainly limited to the prevalence of neoplastic findings in the NOD background strain²² or a few reports on the most common causes of mortality and morbidity and age-related lesions in old NSG mice housed in conventional mouse facilities.^{16,47} In the few reports available about hu-NSG mice, spontaneous changes were generally mentioned alongside the findings relevant to the study instead of being a focus of investigation.^{8,32,47,62} However, a recent study reported histological lesions that provide evidence of the occurrence of graft versus host disease (GvHD) in HSC hu-NSG mice.¹¹ Considering the increasing use of humanized mice in efficacy and safety studies, including regulatory safety assessment, this knowledge gap needs to be addressed and better characterization of the model is warranted to consolidate its translatability.

The present study aimed to characterize the morphological phenotype of NSG mice and their humanized counterpart, the CD34⁺ hu-NSG murine model generated via perinatal intrahepatic injection of human CD34⁺ fetal liver cells into NSG mice after preconditioning irradiation. We found high variability in the levels of human cell engraftment in the blood of hu-NSG mice within the same experiment and hypothesized that this is reflected by a similarly variable reconstitution in the lymphoid organs. Another purpose of this study was to assess the spectrum of histopathological lesions and identify the main causes of morbidity and mortality in young NSG and CD34⁺ HSC hu-NSG mice, since, despite the increased popularity of these animal models in nonclinical testing, the published data on this topic is very sparse.

Materials and Methods

Animals

The study was undertaken on NOD-scid IL-2R γ^{null} (NSG) mice from a breeding colony established in a research facility at the Institute of Experimental Immunology, University of Zurich, Switzerland from animals originally purchased from Jackson Laboratories (Bar Harbor, USA). Animals were housed in groups of up to five males or females respectively and fed *ad libitum* with conventional diet (M/R Haltung Extrudat, Alleinfuttermittel für Mäuse und Ratten, 3436; Granovit AG, Kaiseraugst, Switzerland). Water was provided *ad libitum*, the day and night cycle included 12 hours of light, from 6 am to 6 pm. The colony was maintained under specific pathogen-free conditions and sentinel animals were confirmed to be free of viral, bacterial, and parasitic pathogens listed in the FELASA recommendations,³⁷ except for mouse norovirus (MNV) and *Helicobacter*.

The study cohort comprised a total of 109 mice. Among these were 48 NSG mice (31 males, 17 females) that did not receive any treatment. Of these, 10 (6 males, 4 females) were culled at 1-3 months of age, representing animals bred for, but not used in humanization experiments. Thirty-eight (25 males, 13 females) were breeding animals that were culled at 6 months of age, at the end of their breeding career. The second cohort of 61 hu-NSG mice (31 males, 30 females) were subjected to human cell engraftment (inefficiently humanized mice at 3 months of age ($n = 22$; $<15\%$ hCD45⁺ cells in peripheral blood after reconstitution), and efficiently humanized mice at 4-5 months of age ($n = 39$)). These animals had served as the non-infected control group in an experiment to investigate the effects of Epstein-Barr virus infection on the immune system and were culled at the age of 3-5 months, at termination of the experiment. As part of the above-mentioned experiment on Epstein-Barr virus infection, the animals were injected intraperitoneally with 100 μ l PBS at 12 to 14

weeks after irradiation. At the age of 4 months, 4 of these animals, 2 males and 2 females, developed progressive weight loss and signs of unease such as hunched posture, rough coat and reddened skin, and had to be euthanized. After reconstitution, mice were clinically checked daily for three days, and then three times a week until weaning. A weekly check was performed on mice four weeks and older, including naïve NSG mice.

Human Tissue Engraftment

CD34⁺ HSC were isolated from fetal livers (Advanced Bioscience Resources, CA, USA) following established protocols.⁵⁴ Cells originated from 13 different donors and were frozen in liquid nitrogen prior to their use in the engraftment experiments. At the age of 1-6 days, NSG mice (n=61) were each irradiated with 1Gy (preconditioning), using a “Rad Source 2000” equipped with an X-ray source, and injected intrahepatically 5-7 hours later with 1-3x10⁵ CD34⁺ human HSC. After 10-12 weeks, blood was collected via the tail vein and analyzed by FACS. In addition to the above reported morbidity after 4 months, 6% of irradiated and reconstituted hu-NSG pups were lost prior to weaning due to neglect or cannibalism by the mother. It remains unclear if this was connected to irradiation and/or reconstitution.

Ethics Statement

All animal protocols were in accordance with the Swiss Animal Welfare Act, Tierschutzgesetz (TSchG) and were approved by the veterinary office of the canton of Zurich, Switzerland (protocols 148/2011, 209/2014 and 159/17). The studies involving human samples were reviewed and approved by the cantonal ethics committee of Zurich, Switzerland (protocol KEK-StV-Nr.19/08, KEK-ZH-Nr. 2010-0057 and 2019-00837).

187

188 *Macroscopic and Histological Examination*

189 Mice were euthanized by 100% carbon dioxide asphyxiation, followed by
190 exsanguination and creation of a pneumothorax. A full necropsy was conducted on
191 each mouse and a standard selection of organs, hemolymphatic tissues, as well as
192 bones and joints were sampled and fixed in 10% neutral buffered formalin for 48-120
193 hours, then trimmed and routinely embedded in paraffin wax following a predefined
194 blocking pattern. Consecutive sections (3-5 μ m) were prepared and routinely stained
195 with hematoxylin and eosin (HE), special stains (when appropriate) or subjected to
196 immunohistochemistry. Examined tissues were adrenal glands, brain, eyes, female
197 genital tract (mammary gland, ovaries, uterus, vagina), gastrointestinal tract
198 (stomach, duodenum, jejunum, ileum, cecum, colon and rectum), Harderian gland,
199 heart, kidneys, liver with gall bladder, lungs, male genital tract (epididymis, prostate,
200 testes, seminal vesicles), pancreas, salivary glands, skeletal muscle (*Musculus*
201 *quadriceps femoris*), skin, spinal cord, tongue, and urinary bladder. Examined
202 hemolymphatic tissues were bone marrow from several locations (see bones), lymph
203 nodes [cervical (one lymph node of the cervical chain: mandibular, accessory
204 mandibular or superficial parotid), mesenteric (colic or jejunal), proper axillary] (in
205 most animals, not all three lymph nodes were successfully sampled as these could
206 not be identified grossly), spleen (1-2 cross sections), and thymus. Since thymus and
207 lymph nodes were difficult to grossly identify especially in NSG mice, tissue in the
208 corresponding area was collected and included in the paraffin block. Bones (sternum,
209 femur and tibia with femorotibial joint, spinal column) as well as the head with nasal
210 and oral cavities and teeth were also collected. After fixation, these were decalcified
211 for 3-5 days in a mild decalcifying solution (RDF, Mild Decalcifier, CellPath, Newtown,
212 UK), followed by paraffin embedding. Special stains were applied when considered

necessary and comprised the Gram, Giemsa, Grocott, and Ziehl-Neelsen stains as well as the periodic acid-Schiff reaction).

Immunohistochemistry

Immunohistochemistry was applied to detect cells of human origin (Ku80⁺), human and mouse leukocytes (hCD45⁺, mCD45⁺), T cells (CD3⁺, CD4⁺, CD8⁺), human and mouse B cells (CD20⁺ and CD45R-B220⁺, respectively, monocytes/macrophages (calprotectin⁺, Iba1⁺, F4/80⁺, lysozyme⁺) and MHC II expression. Antibodies and detection methods are listed in Tables 1 and 2.

Histological Scoring and Histomorphometry

All tissues/organs were examined for histopathological changes which were diagnosed following the International Harmonization of Nomenclature and Diagnostic Criteria (INHAND), Society of Toxicological Pathology (www.toxpath.org/inhand.asp). When appropriate, lesions were graded semi-quantitatively using a score from 1 to 5. Granulomatous inflammation scores were primarily determined by the amount of tissue involvement (1 = minimal [$< 1\%$]; 2 = mild [$1-25\%$]; 3 = moderate [$26-50\%$]; 4 = marked [$51-75\%$]; 5 = severe [$76-100\%$]) as described.⁵⁰

For morphometric evaluation, slides with hemolymphatic tissue sections stained by immunohistochemistry were scanned using a digital slide scanner (NanoZoomer-XR C12000, Hamamatsu Photonics K.K., Iwata City, Japan), the Visiopharm Integrator System (Visiopharm, Hoersholm, Denmark) was used for the subsequent quantitative analysis. The mCD45 and hCD45 positive cell fraction areas and the number of Ku80 (nuclear marker) positive nuclei per high power field were calculated on consecutive sections. The mCD45 positive cell fraction area in hemolymphatic organs

repopulated by human cells was calculated following subtraction of the hCD45 positive area from the total tissue area.

FACS Analysis

FACS served to identify hCD45⁺, CD3⁺, CD4⁺, CD8⁺, CD19⁺, NKp46⁺, CD4/DR⁺, CD8/DR⁺ populations and followed previously described protocols.²

Peripheral blood was collected from hu-NSG mice 3 months after human cell engraftment by tail vein bleeding into heparin-containing tubes (Heparin-Na, Braun).

After two rounds of red blood cell lysis, peripheral blood mononuclear cells (PBMCs) were washed with PBS and stained with fluorescence coupled antibodies for 20 minutes at 4 °C. Antibodies are listed in Table 2. Subsequently, cells were fixed in 4% paraformaldehyde diluted in phosphate buffered saline (PBS) for 0 to 24 hours.

Data was acquired on the BD FACSCanto II using DIVA software and analysed using FlowJo software Version 10.2. The cells were first gated for singlets, followed by hCD45.

Statistical Analysis

Statistical analysis was conducted using a Statistics Software (SPSS, 23).

Correlation between FACS results and abundance of hCD45 positive cells in the lymphoid organ tissue sections was tested using Pearson test. Spearman's

correlation analysis was used to study the relationship between granulomatous inflammation and activated T cells. For this analysis, granulomatous inflammation

was divided in three categories as 0 = not present; 1 = mild, occurring with low

severity and limited distribution; and 2 = severe , occurring with high severity and

broad distribution. Statistical significance was evaluated using Mann-Whitney-U-Test

and t-test. p values <0.05 were considered statistically significant.

264

265

266 **Results**267 *Background lesions and radiation-induced changes*

268 The NSG mouse cohort (n = 48) remained healthy during the examination period and
269 exhibited only a limited selection of histological lesions, with generally low severity
270 (Table 3). The most frequently encountered changes were minimal or mild multifocal
271 alveolar macrophage accumulation with pleural thickening in the lungs; minimal focal
272 tubular basophilia and tubular dilation with epithelial cell hypertrophy in the kidneys;
273 minimal or mild patchy degeneration and dystrophic mineralization of seminiferous
274 tubules in the testes; and minimal to moderate multifocal subcapsular cell hyperplasia
275 in the adrenal glands.⁵⁰ The latter occurred with higher frequency in females.

276 Sporadically, minimal or mild focal degenerative changes in the intersternebral and
277 intervertebral joints as well as cortical thickening of the femoral diaphysis were noted.

278 Individual animals exhibited inflammatory processes, such as minimal focal
279 neutrophilic myositis in retro-orbital and masticatory muscles, focal neutrophilic
280 folliculitis in the skin of the muzzle, and a moderate diffuse chronic sialoadenitis. The
281 latter appeared to be the consequence of an obstruction of the main excretory duct
282 by a hair. Also, one mouse showed marked chronic pancreatitis, characterized by
283 diffuse fibrosis, moderate mononuclear cell inflammation and lobular acinar atrophy.
284 Apart from occasional dilation of endometrial glands, the female reproductive tract
285 was free of histopathological changes. Ovaries exhibited numerous follicles at
286 different stages of maturation and corpora lutea. The vagina showed normal cyclic
287 changes consistent with all four phases of the rodent reproductive cycle.

288 The hu-NSG mice exhibited the same type of background lesions as the NSG mice,
289 and with similar frequency and severity (Table 3). In addition, hu-NSG mice showed

histological changes consistent with exposure to radiation in the early postnatal period, i.e. radiation nephropathy, cataract and impaired retinal development,⁴ and ovarian atrophy.^{1,6} Radiation nephropathy was characterized as deposition of proteinaceous material and reduced number of capillaries in glomeruli, cortical tubular collapse⁴⁰, and was observed in relatively few mice (13% of males, 17% of females) and with minimal severity (Fig. 1). Impaired retinal development was more frequent (more than 70% of animals), and ranged from a thinning of the outer nuclear layer and the outer segment layer, to a lack of distinction between outer and inner nuclear layer, leading to a very thin retina composed of a single row of nuclei (Fig. 2). Changes were more severe in the peripheral portion of the retina. Cataract occurred in fewer mice (Table 3) with low severity and consisted of rupture of the posterior lens capsule with lens fibre fragmentation and focal liquefaction. Almost all female animals exhibited ovarian atrophy of varying degree. In more severe cases, the ovaries were reduced in size and exhibited a marked reduction to complete absence of oocytes, follicles and corpora lutea (Fig. 3). Such animals appeared to be in persistent anestrus, as there was no evidence of estrus cycling in uterus and vagina.

Hemolymphatic tissues

Spleens, lymph node, thymus and bone marrow were compared in both groups of mice, in particular to comparatively assess the murine and human leukocyte component in hu-NSG mice. Based on previous experience of the group, hu-NSG mice were classified as inefficiently humanized (hu-NSG(i) mice), when they exhibited less than 15% hCD45⁺ cells in the blood (determined by FACS). This applied to 22/61 (40%) of the animals in the present study.

Spleen. In the NSG mice, spleens were generally small, less than 12 x 2 x 1 mm in size, with rare, randomly distributed leukocytes (mCD45⁺) and no morphological

evidence of lymphocytes populating follicles and T cell zones. In 27/48 of the NSG mice, small aggregates of mCD45⁺ cells were found around one or two arterioles, reminiscent of periarteriolar lymphoid sheaths (PALS; Fig. 4a, b). The aggregates were composed of round to polygonal cells of approximately 15 µm diameter, with scant cytoplasm and a large round to slightly elongated nucleus with finely stippled chromatin and no evident nucleolus. These cells were consistently negative for T cell (CD3), B cell (CD45R-B220) and macrophage (F4/80, calprotectin and lysozyme) markers. The red pulp was mainly populated by erythroid progenitors and some megakaryocytes, representing minimal to moderate extramedullary hematopoiesis (Fig. 4a), and scattered leukocytes; some animals also exhibited minimal hemosiderosis.

In all hu-NSG mice, the spleens were substantially larger, approximately 15 x 5 x 2 mm on average. Histologically, this was due to the much higher cellularity of the organ secondary to human cell repopulation. While there was no evidence of follicular structures, human cells tended to cluster around splenic arterioles, forming PALS-like structures (Fig. 5) similar to but generally much larger than those formed occasionally by mCD45⁺ cells in the spleen of NSG mice. In the latter, due to the PALS-like aggregates, the proportion of the area in the spleen covered by mCD45⁺ cells averaged 6% (n = 6; mean = 6.3; SD = ±7.8), but exceeded 10% in individual animals (Fig. 6), whereas murine leukocytes (mCD45⁺) were extremely rare in hu-NSG mice (Figs. 5b, 6). In contrast, they carried numerous hCD45⁺ cells (Fig. 5c). In efficiently humanized (hu-NSG(e)) mice, the hCD45-positive cell fraction area was 21.0% on average, though the proportion varied considerably between animals (Table 4). In hu-NSG(i) mice, the hCD45 positive cell fraction area had a mean of 8.8% (Table 4); however, the difference between the two groups was not significant. The white pulp in hu-NSG mice consisted of B cells (CD20⁺) and T cells (CD3⁺) in

equal proportions. The T cells were mostly found in the center of the reconstituted white pulp, in the PALS-like structures around the arteries (Fig. 7a). B cells tended to occupy the periphery of the white pulp but did not arrange in clear follicular structures (Fig. 7b). Immunolabeling for CD4 and CD8 identified mainly CD4⁺ T cells whereas only random individual cells scattered throughout the parenchyma were CD8⁺. In all animals, the remaining area (red pulp) was mainly occupied by erythroid progenitor cells, intermingled with megakaryocytes (moderate extramedullary hematopoiesis) and scattered hCD45⁺ leukocytes with the morphology of lymphocytes; these appeared to be represented by B cells and T cells in equal proportions (Fig. 7).

Lymph nodes. In NSG mice, lymph nodes were generally very small and difficult to identify grossly. However, in the majority of animals, the mesenteric and mandibular lymph nodes were successfully sampled. They were composed predominantly of connective tissue, i.e. the reticular stroma (Fig. 8a). Leukocytes (mCD45⁺) were present in low numbers, scattered throughout the fibrous scaffold (Fig. 8b). When sampled successfully, axillary and inguinal lymph nodes exhibited the same morphological features.

In hu-NSG mice, lymph nodes were in general larger and therefore easier to identify grossly. Histologically, most lymph nodes were abundantly populated by lymphoid round cells (Fig. 9). They contained only few murine leukocytes (mCD45⁺; n = 33, mean \pm SD = 0.86 ± 1.8 %), and on average less than the lymph nodes of NSG mice (n = 11; 2.8 ± 4.1 %) (Fig. 10). Instead, human leukocytes (hCD45⁺) repopulated the fibrous stroma (n = 33; 42.1 ± 22.4 %) (Fig. 9d). In efficiently humanized mice, the hCD45-positive cell fraction area had a mean of 54.1%, whereas in inefficiently humanized mice, the mean was 18.6% (Table 4). In some of the latter animals, no human cells were identified at all; these lymph nodes had morphological features identical to those of the NSG mice. However, also in the efficiently humanized mice,

repopulating hCD45⁺ cells appeared to distribute randomly across the lymph node, did not aggregate to form appreciable lymphoid follicles or paracortical structures, and did not allow distinction of the cortex and medulla. Accordingly, CD20⁺ B cells which were present in moderate to high numbers, and CD3⁺ T cells which were slightly less numerous, were seen randomly distributed throughout the stroma. Overall, the periphery had a higher proportion of B cells (Fig. 9b) while T cells tended to be more numerous in the center (Fig. 9c). Most T cells appeared to be CD4⁺, whereas CD8⁺ cells were only present in very small numbers.

Thymus. In NSG mice, the thymus was generally barely visible and composed of hypoplastic lobules that lacked a defined cortex and medulla and often contained cysts, as previously reported (Fig. 11).⁷ Again, leukocytes (mCD45⁺) were rare (Fig. 12).

In hu-NSG mice, the thymus generally appeared slightly larger, with an approximate size of 2 x 1 x 1 mm. Lobules were more cellular and exhibited moderate numbers of lymphoid cells (Fig. 13), but still lacked the typical corticomedullary distinction. Murine leukocytes were rare (Fig. 13b): the mCD45 positive cell fraction area had a mean of 0.4% (Fig. 14). Still, mCD45⁺ cells were sometimes more numerous than in NSG mice, where the area covered by mCD45⁺ cells did not exceed 0.3% (n = 9; mean \pm SD = 0.09 \pm 0.1 %) (Fig. 14). Repopulation with hCD45⁺ leukocytes was variable in hu-NSG mice. In efficiently humanized mice (Fig. 13c), the mean of the hCD45 positive cell fraction area reached 46.1%, whereas it was 16.5% in inefficiently humanized mice (Table 3). The majority of these cells were CD3⁺. Of this subpopulation, most cells were CD4⁺ whereas CD8⁺ cells were only visible in very small numbers. CD20⁺ cells were barely present.

One 6-month-old female breeding NSG mouse exhibited a white-tan, firm mass of approximately 0.4 cm in diameter in the thoracic cavity. Histologically, it was

composed of dense sheets of large round neoplastic cells which also infiltrated the adjacent adipose tissue (Supplemental Fig. S1). The cells exhibited scant amphophilic cytoplasm and round nuclei with coarsely arranged chromatin. There was moderate anisocytosis and a mitotic rate of 2-4/HPF; a moderate number of apoptotic cells was observed (Supplemental Fig. S2a). The vast majority of cells were found to express CD3 and CD4 (Supplemental Fig. S2b, c), whereas B cells (CD45R⁺) were seen in low numbers and randomly distributed. This led to the diagnosis of a precursor T cell lymphoblastic lymphoma.³⁸ It was not possible to determine whether the neoplasia originated from the thymus or the mediastinal lymph nodes. The mouse did not exhibit any additional histopathological changes.

Bone marrow. In NSG mice, the bone marrow (sternal and femoral) generally exhibited a high cellularity, represented by erythroid, mCD45⁺ myeloid and megakaryocytic hematopoietic precursors (Fig. 15). Mild to moderate hemosiderosis as well as fatty infiltration (femur only) was occasionally seen (Table 2A).

In hu-NSG mice, the morphology of the bone marrow was similar, with high to very high cellularity (Fig. 16). While mCD45⁺ cells were very rare, making up a significantly lower proportion of area than in the NSG mice (Fig. 16b, 17), hCD45⁺ cells were the dominant cell population (Figs. 16c). The number of human cells (Ku80⁺) was significantly higher in efficiently humanized vs inefficiently humanized mice (Table 4).

Granulomatous inflammation in CD34⁺ hu-NSG mice

Two male and two female hu-NSG mice developed poor health before study completion and were electively euthanized, the females at 28 weeks after HSC transplantation due to severe progressive weight loss, and the males at 30 weeks. Both males were thin and exhibited clinical signs, i.e. hunched posture, rough coat

420 and reddened skin. All four mice exhibited grossly enlarged lymph nodes and spleen,
421 diffusely pale bone marrow, and a red and white mottled liver. Histological
422 examination revealed extensive granulomatous inflammatory infiltrates in these
423 tissues as well as in the kidneys (Figs. 18-24). There was no evidence of bacterial or
424 fungal organisms within the inflammatory infiltrates, as confirmed by various special
425 stains (Gram, Giemsa, periodic acid-Schiff, Grocott, and Ziehl-Neelsen).

426 ^{11,53}Granulomatous infiltrates were represented by multifocal to coalescing, partly
427 nodular aggregates of macrophages and epithelioid cells, admixed with numerous
428 lymphocytes and multinucleated giant cells (Figs. 18-24). In the infiltrates, cells were
429 often found to proliferate, which was reflected by the presence of 1-3 mitotic figures
430 per high power field. The vast majority of cells were human leukocytes (Ku80⁺ (Fig.
431 19b), hCD45⁺), with only very few intermingled murine (mCD45⁺) leukocytes.

432 Macrophages and T cells (CD3⁺) dominated in the infiltrates which also contained a
433 variable portion of B cells and a few viable neutrophils (Fig. 19c, d). Combined
434 immunohistochemistry for CD4 and CD8 antigens revealed a striking predominance
435 of CD4⁺ T cells, with only rare CD8 or double-positive cells. In the liver, lesions
436 consisted of lymphohistiocytic or granulomatous infiltrates that were mainly located in
437 periportal areas (Figs. 18, 19a) and were associated with minimal to moderate
438 deposition of fibrous connective tissue as well as scattered hemosiderin-laden
439 macrophages. Bile ducts were often embedded within the inflammatory reaction, but
440 were neither altered nor infiltrated, suggesting that they were not targeted by the
441 inflammatory cells at this stage. Bone marrow changes presented as scattered
442 nodules randomly distributed in the hematopoietic tissue (Fig. 20a) to subtotal
443 replacement of the hematopoietic cell component by, in the majority, MHC II positive
444 cells (Fig. 20b), with concurrent bone marrow necrosis and hemorrhage as well as
445 trabecular bone resorption (data not shown). Affected spleens and lymph nodes

(Figs. 21-24) showed scattered focal infiltrates or severe disruption of the architecture by the inflammatory infiltrates. When affected, kidneys exhibited only mild changes, represented by scattered granulomatous foci randomly distributed throughout the cortical interstitium. In individual cases, pancreas, ovaries, serosae, Harderian glands, nose and/or oral cavity also showed granulomatous infiltrates.

Some animals with the above-described lesions also exhibited inflammatory infiltrates in lungs and skin. In the lungs, these represented peribronchiolar and perivascular aggregates of Ku80-positive cells, which were predominantly T cells and B cells, with fewer macrophages, occasionally containing golden brown pigment, and no evident giant cells. Infiltrates occasionally extended into the bronchiolar and alveolar lumina. In the skin, minimal or mild infiltration of Ku80-positive, predominantly CD4⁺ and fewer CD8⁺ T cells and rare B cells was seen at the dermo-epidermal junction, predominantly along the follicular dermo-epidermal junction, associated with vacuolar change and occasional apoptosis in the basal follicular keratinocytes and, to a lesser extent, the basal epidermal keratinocytes.

Granulomatous inflammatory infiltrates were also observed in mice without clinical signs, with lower severity and higher incidence in males (21%; 6/29) than in females (11%; 3/28). Liver, spleen, lymph nodes, bone marrow at different locations (sternum, femur and tibia, vertebrae and frontal bones in the skull) and kidneys were most consistently affected (Table 5). Prevalence and severity of the inflammatory infiltrates was comparable across all engrafted mice, with no obvious differences between the reconstitutions from different donors; however, this could not be specifically addressed due to the low number of mice reconstituted with the same donor.

Comparison of blood and lymphoid tissues

471 The FACS analysis performed on the peripheral blood of the hu-NSG mice revealed
472 a large variability in the proportion of human leukocytes (hCD45⁺), ranging from
473 0.14% to 66.5% (Figs. 25, 26). As mentioned above, mice with more than 15%
474 hCD45⁺ cells in the blood were considered as efficiently humanized (Figs. 25, 27),
475 and below this threshold as inefficiently humanized (Figs. 26, 28).

476 Immunohistochemistry against hCD45 was performed on the lymphoid organs of a
477 random selection of efficiently and inefficiently humanized mice (each n = 8) to
478 correlate with the FACS data. As expected, this grouping of mice matched to some
479 extent with the degree of repopulation of the hemolymphatic organs, as overall the
480 percentage of human cells was significantly higher in lymph nodes, thymus and bone
481 marrow of the efficiently compared to the inefficiently humanized mice (Table 4).

482 Interestingly, there was no substantial difference in the spleen. This may be due to
483 the overall low relative extent of repopulation of this organ, which still contained a
484 significant proportion of murine hematopoietic cells; even in efficiently humanized
485 mice, the mean percentage area covered by human leukocytes (hCD45⁺) was 21.0%,
486 whereas it was 46.1% and 54.1% in thymus and lymph nodes respectively (Table 3).

487 However, looking at repopulation levels in the different organs of individual animals it
488 became obvious that there was substantial variation. The bone marrow was
489 specifically analyzed because it can be expected to be most relevant for the
490 production of cells that later appear in the blood stream. However, a mouse classified
491 as inefficiently humanized could have a proportion of human cells in the bone marrow
492 that was as high as that seen in efficiently humanized mice (Figs. 26, 28).

493 The FACS results of animals with evidence of granulomatous inflammation (n = 13)
494 were compared with those of mice without such lesions (n = 48). Interestingly,
495 animals with granulomatous inflammation were found to have significantly lower
496 proportions of human leukocytes (Table 6). In the latter, the human leukocyte

population contained significantly lower total lymphocyte proportions and B cells, but significantly higher proportions of T cells and monocytes. There were also significantly more activated T cells, activated T helper cells and activated cytotoxic T cells (Table 6) (correlation coefficient of 0.630 for CD4DR⁺ and of 0.661 for CD8DR⁺ cells, Spearman's correlation analysis).

Discussion

Data illustrating the spectrum of spontaneous and experimentally induced diseases in humanized mice are very limited, and the situation is similar for the recipient NSG immunodeficient mice. Besides, detailed characterization of the morphological aspects of repopulation at tissue level is highly desirable to allow accurate correlation with the engraftment features obtained via FACS analysis. This study aimed to characterise the morphological phenotype of NSG mice and their humanized counterpart, the CD34⁺ hu-NSG murine model, and to gather data on the most common background lesions in both types of mice. In addition, a comparative quantitative assessment was undertaken in the attempt to relate levels of human repopulation in the hemolymphatic organs of hu-NSG mice to FACS results obtained from the peripheral blood, as the latter is commonly used as a tool to determine the extent of humanization.

Full histological examination of a cohort of 48 NSG mice aged 3 to 6 months revealed a limited spectrum of background lesions, occurring with low severity. Salient changes were observed in lungs, kidneys, testes and adrenal glands and were all among those commonly encountered in other strains.^{13,17,44} In addition, there was a very low prevalence of incidental inflammatory changes, without evidence of infectious conditions. This can likely be ascribed to housing of the mice under specific

523 pathogen free conditions as in general NSG mice are prone to infections because
524 their immune system is compromised.¹⁶

525 Since the present study focused on young animals, it cannot provide data on
526 potential spontaneous neoplastic processes that might develop with age.⁴⁷

527 Interestingly though, lymphoma was found in the thoracic cavity of a 6-month-old
528 non-irradiated female NSG mouse, which could have originated from the thymus or
529 the mediastinal lymph nodes. The tumor was predominantly composed of CD3⁺,
530 CD4⁺ T cells and further characterized as a T cell lymphoblastic lymphoma.

531 Hematopoietic neoplasms are reported to occur with low prevalence in NSG mice, in
532 subjects older than 1 year,^{16,47} due to the inactivation of IL-2R γ , which plays an
533 important role in the signalling pathways for B and T cell growth.²⁶ In the present
534 case, it could be a spontaneous event that might have compensated for IL-2R γ
535 deficiency, and led to full manifestation of the NOD-scid background phenotype,
536 which has been reported to frequently develop lymphoma.⁴¹ Lymphoma, especially
537 thymic lymphoma might also occur secondarily to irradiation, which is used to deplete
538 mouse hematopoietic cells prior to human cell engraftment, or insertional
539 mutagenesis resulting from gene editing therapeutic products. Hence, it is crucial to
540 report on the occurrence of such tumors in untreated NSG mice at an age when they
541 are used in transplantation experiments, to build an accurate historical database.

542 All NSG mice in the present study showed poorly developed lymphoid organs,
543 lacking the typical lymphoid tissue architecture. This has previously been reported as
544 a feature in the lymphoid organs of several immunodeficient murine lines, including
545 NSG mice, whose genetic manipulation leads to severe impairment of immune
546 functions.^{7,47,49,52} However, we observed small or moderately sized periaarteriolar
547 clusters of mCD45⁺ cells in the spleen of numerous NSG mice, a feature that has to
548 our knowledge not been reported yet. Cells in these clusters did not express more

specific lymphocyte or macrophage markers, so further work is needed to assess their exact nature and whether they represent early lymphoid precursors, dendritic or myeloid subsets. According to the experience of the authors, these aggregates can complicate the histologic interpretation of NSG mice engrafted with human hematopoietic cells or administered cell-based therapy products, which might have morphological features similar to these native cells in HE-stained sections. Another interesting observation was that, like the bone marrow in *scid* and other immunodeficient mouse lines, the bone marrow of NSG mice did not show major histological abnormalities in the hematopoietic cell component.¹⁴

The comprehensive histological screening of hu-NSG mice, i.e. NSG mice engrafted with human CD34⁺ HSC, revealed a spectrum of spontaneous lesions similar to that observed in naïve NSG mice. However, the mice additionally exhibited changes that can be ascribed to either the preconditioning irradiation and/or the engraftment of human hematopoietic cells.

Among the lesions potentially related to perinatal total body irradiation, to which the *scid* mutation of NSG mice renders them particularly sensitive,⁵ were nephropathy, ovarian atrophy and ocular changes. All three are well-known complications of radiation exposure in humans.^{3,12} Radiation nephropathy has also been described in different preclinical species including mice.¹² In both humans and laboratory animals it represents a late onset, adverse event following external beam irradiation or radionuclide therapy, characterized by concurrent injury to glomerular and tubular compartments.^{12,40} In the present study it was observed with low frequency and severity, which suggests an early stage of the disease in the still-young hu-NSG mice. At this early stage, radiation-induced lesions can be hard to differentiate from tubular basophilia and the early changes that can occur in the context of chronic

574 progressive nephropathy, a common degenerative spontaneous disease in the
575 kidneys of mice and rats.¹⁷

576 So far, both ovarian atrophy and retinal changes have only been sporadically
577 reported as radiation-induced alterations in animal models, and the present report is
578 the first of such lesions in hu-NSG mice undergoing perinatal preconditioning.

579 Interestingly, both types of changes occurred with high prevalence and severity,
580 indicating a high sensitivity of ovaries and retina of these mice to irradiation. It is
581 known that the germline cells in the ovary are highly susceptible to radiation damage
582 and that accelerated reproductive aging can occur when the follicle pool, which is
583 finite and non-renewable, is damaged due to irradiation.¹ From the present findings it
584 could be speculated that radiation-induced damage of the female germ cells at an
585 early prepubertal stage might cause loss of ovarian reserve, which then manifests as
586 atrophy of the gonads and lack of cyclical changes in uterus and vagina.

587 Interestingly, there were no substantial microscopic changes in the testes of hu-NSG
588 mice, suggesting that the irradiation procedure did not affect the male germline. This
589 difference might be due to different radiation exposure or reduced sensitivity of the
590 male gonadal tissues in the postnatal period, as previously reported.¹⁵

591 Radiation retinopathy in humans encompasses a number of retinal changes following
592 exposure to radiation from any source, typically external beam radiation exposure in
593 patients affected by tumors of the nasopharynx, sinus or orbita.³ In animal models,
594 complications of ocular radiation have been reported as rare, most frequently
595 manifesting as cataracts, which also occurred in this study with low prevalence and
596 low severity.⁴³ The retinal lesions observed in our mouse cohort suggest a perinatal
597 arrest of the retinal development, allowing only the neuroblastic layer and the
598 ganglion cell layer to be identified.⁵⁹ To our knowledge, these retinal lesions have not
599 been previously reported in mice that have undergone total body irradiation.

Extensive photoreceptor loss and impaired retinal development in the hu-NSG mice might therefore be linked to radiation exposure in the perinatal period, when cell proliferation is still ongoing in the retina as part of the postnatal development process. Nonetheless, a more thorough investigation of the retinal changes was beyond the scope of the present study, as it would require dedicated long-term studies with multiple endpoints and multiple radiation quantities. Notably though, researchers should be aware of potential impaired vision resulting from the retinal lesions. Impaired retinal development affects predominantly the outer layers, hence resembling outer retinal atrophy, from which it needs to be differentiated. The latter is characterized by loss of photoreceptors and is caused by a number of factors, including aging and phototoxicity.⁴²

The changes that can be ascribed to the engraftment of human hematopoietic cells are represented by granulomatous inflammatory infiltrates of almost exclusively human origin that were found in multiple organs of around 20% of hu-NSG mice. The absence of microorganisms and foreign material and the dominance of macrophages and CD4⁺ T cells suggest either an uncontrolled proliferation of activated human immune cells and/or an underlying human-anti-mouse immunopathological process. Granulomatous infiltrates containing hemosiderin-laden macrophages are reminiscent of post-transplant hemophagocytic lymphohistiocytosis (HLH), an hyperinflammatory condition driven by hypercytokinemia and triggered, for example, by transplantation of HSC.⁴⁶ The disease has been reproduced in perforin-deficient mice infected with lymphocytic choriomeningitis virus²⁷ and in humanized mice following experimental infection with EBV.⁴⁸ More recently, it has also been described in NSG-SGM3 mice without human thymus, engrafted with human CD34⁺ fetal liver cells.⁶³ The infiltrates in these mice were similar to the lymphohistiocytic infiltrates observed in hu-NSG mice in our study and were not present in NSG mice. However,

in general, the inflammatory infiltrates in CD34+ HSC humanized NSG mice as in our study exhibit only occasional hemosiderin-laden macrophages and, in the lungs, have a predominantly lymphocytic rather than histiocytic/granulomatous character. In the liver, inflammatory foci were predominantly present in portal areas, but seemed not to target the biliary ducts; the latter is a striking feature of GvHD in humans. To date, a number of studies have reported multiorgan infiltrates of lymphocytes and macrophages, occasionally with epithelioid macrophages and giant cells, as a manifestation of GvHD in humanized mice,^{11,18,28,34,53} and report GvHD as a major cause of morbidity in studies employing humanized mice.^{21,28} Considering that Yoshihara and co-authors consider lymphohistiocytic infiltrates with a prominent hemophagocytic component as indicative of HLH rather than GvHD it is also possible that both conditions manifest concurrently in the same model. This seems likely in our murine model, where the inflammatory processes observed in the skin of a few mice, i.e. an interface dermatitis with vacuolation and apoptosis of keratinocytes in the basal layer of hair follicles, closely resemble the typical manifestation of chronic GvHD in human patients, while the multisystemic granulomatous infiltration would rather suggest an uncontrolled proliferation of human macrophages driven by an excess in cytokines, as in HLH.^{27,46} In the absence of additional evidence pointing toward one entity or the other, we feel that other methodological approaches, such as T cell receptor repertoire analysis and quantification of plasma and tissue cytokine levels are needed to provide more insight into the exact nature and pathogenesis of these inflammatory lesions.^{11,21,51}

Since mice affected by granulomatous inflammation do not reach the experimental end-point they are often excluded from the analysis. Thus, the frequency of the respective pathological changes, whose underlying cause is ascribed to GvHD or HLH, is rarely reported.³ In the present study, thirteen mice showed weight reduction

or clinical signs and all but one of them exhibited granulomatous inflammation, with more males found to be affected (21%) than females (11%). These data indicate that monitoring of weight loss and clinical signs can identify the majority of mice with these specific pathological changes. Still, some mice with only few and mild lesions that can only be detected by histological examination may not be identified based on clinical signs, yet these may show an aberrant immunological response of the engrafted human cells in different types of experiments. It is important to highlight though that the prevalence and features of granulomatous inflammation reported here might solely apply to the model employed in our study, as there is growing evidence that the incidence and severity of inflammatory lesions varies extensively across experiments depending on the source, number and manipulation of human donor cells employed and the features of the recipient host system (e.g. strain susceptibility, environmental features and preconditioning protocols involving irradiation or chemotherapy).^{20,36}

In the present study, the *in situ* detection of human and murine cells in the hemolymphatic tissues provided information on the extent and distribution of homing of graft and host leukocytes after humanization with CD34⁺ HSC. We observed that the mouse component (mCD45⁺ cells) generally decreased with humanization of the animal, even though the difference was not statistically significant. This phenomenon cannot be explained without further studies employing larger numbers of animals. It could simply be a consequence of irradiation; alternatively, it is possible that the introduction of human cells leads to a reduced proliferation of the murine leukocytes. Both FACS data and the image analysis of tissue sections of hemolymphatic organs suggested that the extent of hCD45⁺ repopulation was highly variable among the engrafted animals. The reason for this is not clear, but pre-treatment, injection route, and source of HSCs will inevitably have an impact on the inter- and intra-

678 experimental variability of engraftment. This makes comparisons across different
679 models difficult, even when experimental conditions vary only slightly. Human cells
680 showed a variable distribution in the different organs. In the spleen, hCD45⁺ cells
681 formed aggregates reminiscent of the white pulp of immunocompetent mice, despite
682 the absence of discernible PALS and lymphoid follicle organisation. The thymus of
683 hu-NSG mice was variably repopulated by human T cells, providing further evidence
684 of some functional homing of the lymphocytes; however, the typical architecture was
685 not observed. In the lymph nodes, however, there was no evidence of a cell type-
686 specific arrangement. It has previously been suggested that the genetic background
687 of the mice is responsible for the lack of the typical architecture in the lymphoid
688 organs, as γ_c deficiency compromises IL-7-dependent lymphoid tissue inducer cell
689 development.³³ The architecture is crucial for the proper functionality of the immune
690 system,³⁹ and it has been suggested that the poorly organized lymphoid organs are a
691 limiting factor in the humoral immune response of humanized mice.⁶¹ Repopulation of
692 the bone marrow seems to be less complicated; in α -bone marrows free of
693 inflammatory lesions, all cell types appeared to home effectively.

694 The present study also investigated the correlation between the pattern and extent of
695 reconstitution in the lymphoid organs by human leukocytes and the results of the
696 FACS analysis on peripheral blood. The FACS analysis revealed a high variability in
697 reconstitution between different animals, and similarly the actual distribution of
698 hCD45⁺ in the lymphoid organs of an individual can be quite variable. Upon pairing
699 the obtained FACS data of the reconstitution 3 to 6 months after human HSC
700 injection with the morphological analysis of the lymphoid organs it became evident
701 that a high reconstitution based on analysis of blood does not necessarily correlate
702 with a high repopulation at the tissue level. In the efficiently humanized mice there
703 was no significant correlation between the level of circulating hCD45⁺ cells and the

number of hCD45⁺ cells in the organs, whereas a significant correlation was seen in the inefficiently humanized animals. This significance may be due to the low hCD45⁺ cell levels in all the compartments and thus a lower variability.

In the animals affected by granulomatous infiltrates the proportion of human leukocytes and lymphocytes in the blood were significantly lower compared to mice that did not exhibit evidence of such inflammatory changes. This might result from migration of human leukocytes from the blood stream to the sites of injury, similarly to what occurs in infections and sepsis,⁵⁵ and by compromised hematopoietic function due to granulomatous lesions in the bone marrow, as was visible in the histological evaluation of some of the animals. However, compared to the cohort not affected by granulomatous inflammation, those affected by this process had a significantly higher proportion of T cells in the blood including higher numbers of activated T cells, activated T helper cells and activated cytotoxic T cells. The increased numbers of T cells fit with the central role of effector graft donor T cells in driving these post-transplant pathological processes.^{10,36} Moreover, the granulomatous lesions in the bone marrow of affected animals were dominated by MHC II-positive cells, and also activated T cells are known to express this surface antigen.³⁰ This hypothesis is supported by a study that shows an increase in the proportion and extent of fluctuation of CD3⁺CD4⁺CD8β⁺ T cells.¹⁰

Identification of an increase in T cells, primarily activated helper T cells in the FACS data might help to spot individual mice affected by subclinical inflammatory lesions, which could then be confirmed via the histological examination of typically affected organs such as the bone marrow, liver and kidneys.

Acknowledgements

The authors wish to thank the technical staff of the Histology Laboratory, Laboratory for Animal Model Pathology, Institute of Veterinary Pathology, Vetsuisse Faculty, University of Zurich, for excellent technical support.

CM is supported by Cancer Research Switzerland (KFS-4091-02-2017), KFSP-Precision^{MS} of the University of Zurich, the Vontobel Foundation, the Baugarten Foundation, the Sobek Foundation, the Swiss Vaccine Research Institute, Roche, ReiThera and the Swiss National Science Foundation (310030B_182827 and CRSII5_180323).

References

- 1 Adriaens I, Smitz J, Jacquet P. The current knowledge on radiosensitivity of ovarian follicle development stages. *Hum Reprod Update*. 2009;3;359–377.
- 2 Antsiferova O, Müller A, Rämer PC, et al. Adoptive transfer of EBV specific CD8+ T cell clones can transiently control EBV infection in humanized mice. *PLoS Pathog*. 2014;8;e1004333.
- 3 Bawankar P, Barman M, Bhattacharjee H, Soibam R, Paulbuddhe V. Radiation retinopathy after external beam irradiation for nasopharyngeal carcinoma: A case report and review of the literature. *Practical Radiation Oncology*. 2018;6;366–368.
- 4 Borges HL, Chao C, Xu Y, Linden R, Wang JYJ. Radiation-induced apoptosis in developing mouse retina exhibits dose-dependent requirement for ATM phosphorylation of p53. *Cell Death and Differentiation*. 2004;5;494.
- 5 Bosma MJ, Carroll AM. The SCID mouse mutant: definition, characterization, and potential uses. *Annu Rev Immunol*. 1991;323–350.

- 755 6 Braga-Tanaka I, Tanaka S, Kohda A, et al. Experimental studies on the
756 biological effects of chronic low dose-rate radiation exposure in mice: overview
757 of the studies at the Institute for Environmental Sciences. *Int J Radiat Biol*.
758 2018;5;423–433.
- 759 7 Brehm MA, Cuthbert A, Yang C, et al. Parameters for establishing humanized
760 mouse models to study human immunity: analysis of human hematopoietic stem
761 cell engraftment in three immunodeficient strains of mice bearing the
762 IL2rgamma(null) mutation. *Clin Immunol*. 2010;1;84–98.
- 763 8 Brehm MA, Shultz LD, Luban J, Greiner DL. Overcoming current limitations in
764 humanized mouse research. *J Infect Dis*. 2013;S125-30.
- 765 9 Brehm MA, Wiles MV, Greiner DL, Shultz LD. Generation of improved
766 humanized mouse models for human infectious diseases. *J Immunol Methods*.
767 2014;3–17.
- 768 10 Brinkman RR, Gasparetto M, Lee S-JJ, et al. High-content flow cytometry and
769 temporal data analysis for defining a cellular signature of graft-versus-host
770 disease. *Biol Blood Marrow Transplant*. 2007;6;691–700.
- 771 11 Chandra S, Cristofori P, Fonck C, O'Neill CA. Ex Vivo Gene Therapy: Graft-
772 versus-host Disease (GVHD) in NSG™ (NOD.Cg-Prkdcscid Il2rgtm1Wjl/SzJ)
773 Mice Transplanted with CD34+ Human Hematopoietic Stem Cells. *Toxicol*
774 *Pathol*. 2019;192623319844484.
- 775 12 Cohen EP, Robbins MEC. Radiation nephropathy. *Semin Nephrol*. 2003;5;486–
776 499.
- 777 13 Creasy D, Bube A, Rijk E de, et al. Proliferative and nonproliferative lesions of
778 the rat and mouse male reproductive system. *Toxicol Pathol*. 2012;6 Suppl;40S-
779 121S.

- 780 14 Custer RP, Bosma GC, Bosma MJ. Severe combined immunodeficiency (SCID)
781 in the mouse. Pathology, reconstitution, neoplasms. *Am J Pathol*. 1985;3;464–
782 477.
- 783 15 Forand A, Messiaen S, Habert R, Bernardino-Sgherri J. Exposure of the mouse
784 perinatal testis to radiation leads to hypospermia at sexual maturity.
785 *Reproduction*. 2009;3;487–495.
- 786 16 Foreman O, Kavirayani AM, Griffey SM, Reader R, Shultz LD. Opportunistic
787 bacterial infections in breeding colonies of the NSG mouse strain. *Vet Pathol*.
788 2011;2;495–499.
- 789 17 Frazier KS, Seely JC, Hard GC, et al. Proliferative and nonproliferative lesions of
790 the rat and mouse urinary system. *Toxicol Pathol*. 2012;4 Suppl;14S-86S.
- 791 18 Fujii H, Luo Z-J, Kim HJ, et al. Humanized Chronic Graft-versus-Host Disease in
792 NOD-SCID il2ry^{-/-} (NSG) Mice with G-CSF-Mobilized Peripheral Blood
793 Mononuclear Cells following Cyclophosphamide and Total Body Irradiation.
794 *PLoS ONE*. 2015;7;e0133216.
- 795 19 Gille C, Orlikowsky TW, Spring B, et al. Monocytes derived from humanized
796 neonatal NOD/SCID/IL2R γ (null) mice are phenotypically immature and exhibit
797 functional impairments. *Hum Immunol*. 2012;4;346–354.
- 798 20 Gorin N-C, Piantadosi S, Stull M, Bonte H, Wingard JR, Civin C. Increased risk
799 of lethal graft-versus-host disease-like syndrome after transplantation into
800 NOD/SCID mice of human mobilized peripheral blood stem cells, as compared
801 to bone marrow or cord blood. *J Hematother Stem Cell Res*. 2002;2;277–292.
- 802 21 Greenblatt MB, Vrbanac V, Vbranac V, et al. Graft versus host disease in the
803 bone marrow, liver and thymus humanized mouse model. *PLoS ONE*.
804 2012;9;e44664.

- 805 22 Greiner DL, Hesselton RA, Shultz LD. SCID Mouse models of human stem cell
806 engraftment. *Stem Cells*. 1998;3;166–177.
- 807 23 Ishikawa F, Yasukawa M, Lyons B, et al. Development of functional human
808 blood and immune systems in NOD/SCID/IL2 receptor γ chainnull mice. *Blood*.
809 2005;5;1565–1573.
- 810 24 Ito M, Hiramatsu H, Kobayashi K, et al. NOD/SCID/ γ ©(null) mouse: an
811 excellent recipient mouse model for engraftment of human cells. *Blood*.
812 2002;9;3175–3182.
- 813 25 Ito M, Kobayashi K, Nakahata T. NOD/Shi-scid IL2rgamma(null) (NOG) mice
814 more appropriate for humanized mouse models. *Curr Top Microbiol Immunol*.
815 2008;53–76.
- 816 26 Ito R, Takahashi T, Katano I, Ito M. Current advances in humanized mouse
817 models. *Cell Mol Immunol*. 2012;3;208–214.
- 818 27 Jordan MB, Hildeman D, Kappler J, Marrack P. An animal model of
819 hemophagocytic lymphohistiocytosis (HLH): CD8⁺ T cells and interferon gamma
820 are essential for the disorder. *Blood*. 2004;3;735–743.
- 821 28 King MA, Covassin L, Brehm MA, et al. Human peripheral blood leucocyte non-
822 obese diabetic-severe combined immunodeficiency interleukin-2 receptor
823 gamma chain gene mouse model of xenogeneic graft-versus-host-like disease
824 and the role of host major histocompatibility complex. *Clin Exp Immunol*.
825 2009;1;104–118.
- 826 29 Koboziev I, Jones-Hall Y, Valentine JF, Webb CR, Furr KL, Grisham MB. Use of
827 Humanized Mice to Study the Pathogenesis of Autoimmune and Inflammatory
828 Diseases. *Inflamm Bowel Dis*. 2015;7;1652–1673.

- 829 30 Lal G, Shaila MS, Nayak R. Activated mouse T-cells synthesize MHC class II,
830 process, and present morbillivirus nucleocapsid protein to primed T-cells. *Cell*
831 *Immunol.* 2005;2;133–145.
- 832 31 Lan P, Tonomura N, Shimizu A, Wang S, Yang Y-G. Reconstitution of a
833 functional human immune system in immunodeficient mice through combined
834 human fetal thymus/liver and CD34+ cell transplantation. *Blood.* 2006;2;487–
835 492.
- 836 32 Lang J, Kelly M, Freed BM, et al. Studies of lymphocyte reconstitution in a
837 humanized mouse model reveal a requirement of T cells for human B cell
838 maturation. *J Immunol.* 2013;5;2090–2101.
- 839 33 Li Y, Masse-Ranson G, Garcia Z, et al. A human immune system mouse model
840 with robust lymph node development. *Nat Methods.* 2018;8;623–630.
- 841 34 Lockridge JL, Zhou Y, Becker YA, et al. Mice engrafted with human fetal thymic
842 tissue and hematopoietic stem cells develop pathology resembling chronic graft-
843 versus-host disease. *Biol Blood Marrow Transplant.* 2013;9;1310–1322.
- 844 35 Lysenko V, McHugh D, Behrmann L, et al. Humanised mouse models for
845 haematopoiesis and infectious diseases. *Swiss Med Wkly.* 2017;w14516.
- 846 36 MacDonald KPA, Hill GR, Blazar BR. Chronic graft-versus-host disease:
847 biological insights from preclinical and clinical studies. *Blood.* 2017;1;13–21.
- 848 37 Mähler Convenor M, Berard M, Feinstein R, et al. FELASA recommendations for
849 the health monitoring of mouse, rat, hamster, guinea pig and rabbit colonies in
850 breeding and experimental units. *Lab Anim.* 2014;3;178–192.
- 851 38 Morse HC, Anver MR, Fredrickson TN, et al. Bethesda proposals for
852 classification of lymphoid neoplasms in mice. *Blood.* 2002;1;246–258.
- 853 39 Pearson T, Shultz LD, Miller D, et al. Non-obese diabetic-recombination
854 activating gene-1 (NOD-Rag1 null) interleukin (IL)-2 receptor common gamma

- 855 chain (IL2r gamma null) null mice: a radioresistant model for human
856 lymphohaematopoietic engraftment. *Clin Exp Immunol.* 2008;2;270–284.
- 857 40 Pellegrini G, Siwowska K, Haller S, et al. A short-term biological indicator for
858 long-term kidney damage after radionuclide therapy in mice. *Pharmaceuticals*
859 *(Basel).* 2017;2.
- 860 41 Prochazka M, Gaskins HR, Shultz LD, Leiter EH. The nonobese diabetic scid
861 mouse: model for spontaneous thymomagenesis associated with
862 immunodeficiency. *Proc Natl Acad Sci U S A.* 1992;8;3290–3294.
- 863 42 Ramos MF, Baker J, Atzpodien E-A, et al. Nonproliferative and proliferative
864 lesions of the rat and mouse special sense organs (ocular [eye and glands],
865 olfactory and otic). *J Toxicol Pathol.* 2018;3 Suppl;97S-214S.
- 866 43 Ramos MS, Echegaray JJ, Kuhn-Asif Dacvo S, et al. Animal models of radiation
867 retinopathy - From teletherapy to brachytherapy. *Exp Eye Res.* 2019.
- 868 44 Renne R, Brix A, Harkema J, et al. Proliferative and nonproliferative lesions of
869 the rat and mouse respiratory tract. *Toxicol Pathol.* 2009;7 Suppl;5S-73S.
- 870 45 Rongvaux A, Willinger T, Martinek J, et al. Development and function of human
871 innate immune cells in a humanized mouse model. *Nat Biotechnol.* 2014;4;364–
872 372.
- 873 46 Sandler RD, Carter S, Kaur H, Francis S, Tattersall RS, Snowden JA.
874 Haemophagocytic lymphohistiocytosis (HLH) following allogeneic
875 haematopoietic stem cell transplantation (HSCT)-time to reappraise with modern
876 diagnostic and treatment strategies? *Bone Marrow Transplant.* 2020;2;307–316.
- 877 47 Santagostino SF, Arbona RJR, Nashat MA, White JR, Monette S. Pathology of
878 aging in NOD scid gamma female mice. *Vet Pathol.* 2017;5;855–869.

- 879 48 Sato K, Misawa N, Nie C, et al. A novel animal model of Epstein-Barr virus-
880 associated hemophagocytic lymphohistiocytosis in humanized mice. *Blood*.
881 2011;21;5663–5673.
- 882 49 Seymour R, Sundberg JP, Hogenesch H. Abnormal lymphoid organ
883 development in immunodeficient mutant mice. *Vet Pathol*. 2006;4;401–423.
- 884 50 Shackelford C, Long G, Wolf J, Okerberg C, Herbert R. Qualitative and
885 quantitative analysis of nonneoplastic lesions in toxicology studies. *Toxicol*
886 *Pathol*. 2002;1;93–96.
- 887 51 Shultz LD, Brehm MA, Garcia-Martinez JV, Greiner DL. Humanized mice for
888 immune system investigation: progress, promise and challenges. *Nat Rev*
889 *Immunol*. 2012;11;786–798.
- 890 52 Shultz LD, Lyons BL, Burzenski LM, et al. Human lymphoid and myeloid cell
891 development in NOD/LtSz-scid IL2R null mice engrafted with mobilized human
892 hemopoietic stem cells. *J Immunol*. 2005;10;6477–6489.
- 893 53 Sonntag K, Eckert F, Welker C, et al. Chronic graft-versus-host-disease in
894 CD34(+)-humanized NSG mice is associated with human susceptibility HLA
895 haplotypes for autoimmune disease. *J Autoimmun*. 2015;55–66.
- 896 54 Strowig T, Chijioke O, Carrega P, et al. Human NK cells of mice with
897 reconstituted human immune system components require preactivation to
898 acquire functional competence. *Blood*. 2010;20;4158–4167.
- 899 55 Tanaka J, Sato T, Jones RT, Trump BF, Cowley RA. The pathophysiology of
900 septic shock: responses to different doses of live *Escherichia coli* injection in
901 rats. *Adv Shock Res*. 1983;101–114.
- 902 56 Tanaka S, Saito Y, Kunisawa J, et al. Development of mature and functional
903 human myeloid subsets in hematopoietic stem cell-engrafted
904 NOD/SCID/IL2ryKO mice. *J Immunol*. 2012;12;6145–6155.

- 57 Theocharides APA, Rongvaux A, Fritsch K, Flavell RA, Manz MG. Humanized hemato-lymphoid system mice. *Haematologica*. 2016;1;5–19.
- 58 Unanue ER. Antigen presentation in the autoimmune diabetes of the NOD mouse. *Annu Rev Immunol*. 2014;579–608.
- 59 van Cruchten S, Vrolyk V, Perron Lepage M-F, et al. Pre- and postnatal development of the eye: a species comparison. *Birth Defects Res*. 2017;19;1540–1567.
- 60 Vuyyuru R, Patton J, Manser T. Human immune system mice: current potential and limitations for translational research on human antibody responses. *Immunol Res*. 2011;2-3;257–266.
- 61 Walsh NC, Kenney LL, Jangalwe S, et al. Humanized mouse models of clinical disease. *Annu Rev Pathol*. 2017;187–215.
- 62 Yahata T, Ando K, Nakamura Y, et al. Functional human T lymphocyte development from cord blood CD34+ cells in nonobese diabetic/Shi-scid, IL-2 receptor null mice. *J Immunol*. 2002;1;204–209.
- 63 Yoshihara S, Li Y, Xia J, Danzl N, Sykes M, Yang Y-G. Posttransplant hemophagocytic lymphohistiocytosis driven by myeloid cytokines and vicious cycles of T-cell and macrophage activation in humanized mice. *Front Immunol*. 2019;186.
- 64 Zhang B, Duan Z, Zhao Y. Mouse models with human immunity and their application in biomedical research. *J Cell Mol Med*. 2008;6;1043–1058.

Figure legends

Figures 1-3. Radiation exposure (one-time irradiation with 1Gy at the age of 1-6 days), hu-NSG mouse. Hematoxylin and eosin. **Figure 1.** Kidney. Radiation nephropathy. Cortical tubules are collapsed (arrows in main image and top inset). Inset bottom: There is deposition of proteinaceous material and reduced number of capillaries in a glomerulus (arrowhead). **Figure 2.** Eye. Most structures of the retina cannot be identified. There appears to be an irregular ganglion cell layer (GCL) and a defined neuroblastic layer (NBL) of up to six cell layers. **Figure 3.** Ovary. The ovary is small and devoid of follicles and corpora lutea.

Figures 4-7. Spleen. **Figure 4.** NSG mouse. **a.** There are no distinct white pulp structures. Occasional aggregates of round cells form structures reminiscent of periarteriolar lymphoid sheaths (PALS) (arrows). The red pulp is cell-rich, mainly due to extramedullary hematopoiesis. Inset: PALS-like structure (arrowhead: artery). Hematoxylin and eosin (HE). **b.** The PALS-like structures are comprised of mCD45⁺ cells that aggregate around a splenic arteriole (arrowhead). Numerous mCD45⁺ cells are also randomly distributed in the red pulp. Immunohistochemistry, hemalaun counterstain. **Figure 5.** hu-NSG mouse. **a.** The white pulp is prominent, with large aggregates of lymphoid cells clustering around arterioles (arrowhead), consistent with PALS. The red pulp is cell-rich, with abundant extramedullary hematopoiesis. HE. **b.** Murine leukocytes (mCD45⁺) are rare (arrowheads). Inset: Higher magnification of mCD45⁺ cells (arrowheads). Immunohistochemistry, hemalaun counterstain. **c.** Human leukocytes (hCD45⁺) form the PALS-like aggregates and are also distributed in moderate number throughout the red pulp (hCD45-positive cell fraction area of 13.4%). Immunohistochemistry, hemalaun counterstain. **Figure 6.** Boxplot presenting the area in the spleen of NSG and hu-NSG mice covered by mCD45⁺ cells (mCD45

positive cell fraction area in %). There is a trend toward a lower percentage of mCD45⁺ cells in hu-NSG mice, however, the difference is not statistically significant ($p = 0.148$). **Figure 7.** hu-NSG mouse. **a.** The PALS-like structures around the arteries are mainly comprised of T cells (CD3⁺). **b.** B cells (CD20⁺) arrange around the PALS-like structures, without forming clear follicles. Immunohistochemistry, hemalaun counterstain.

Figures 8-10. Lymph nodes. **Figure 8.** Mesenteric lymph node, NSG mouse. **a.** The lymph node is very small. The inset shows that it is mainly represented by a meshwork of fibrous tissue (reticular stroma), with low numbers of embedded leukocytes (arrowheads). Hematoxylin and eosin (HE). **b.** The lymph node contains only few mCD45⁺ leukocytes. Immunohistochemistry, hemalaun counterstain. **Figure 9.** Mesenteric lymph node, hu-NSG mouse (well repopulated; hCD45-positive cell fraction area of 43.2%). **a.** The lymph node exhibits high cellularity, although no clear follicular and paracortical structures are identified. HE. **b, c.** The repopulating cells are B cells (b, CD20⁺) and T cells (c, CD3⁺) that seem to cluster to some extent but do not form follicles or T cell zones. **d.** Almost all cells are hCD45-positive. Immunohistochemistry, hemalaun counterstain. **Figure 10.** Boxplot presenting the area in the lymph nodes of NSG and hu-NSG mice covered by mCD45⁺ cells (mCD45 positive cell fraction area in %). There is a trend toward a lower percentage of mCD45⁺ cells in hu-NSG mice, however, this is not statistically significant ($p = 0.059$).

Figures 11-14. Thymus. **Figures 11, 12.** NSG mouse. **Figure 11.** Hypoplastic thymus without defined cortex and medulla, devoid of lymphocytes and with a large cyst (*). Hematoxylin and eosin (HE). **Figure 12.** Leukocytes (mCD45⁺) are found in

low numbers and randomly distributed (arrowhead). Immunohistochemistry, hemalaun counterstain. **Figure 13.** hu-NSG mouse. **a.** Cortex and medulla cannot be identified, but there is a moderate cellularity with numerous disseminated lymphoid cells. HE. **b.** Murine leukocytes (mCD45⁺) are disseminated in low numbers. **c.** The vast majority of the lymphoid cells are hCD45⁺ human leukocytes, confirming repopulation (hCD45 positive cell fraction area of 42.6%). Immunohistochemistry, hemalaun counterstain. **Figure 14.** Boxplot presenting the area in the thymus of NSG and hu-NSG mice covered by mCD45⁺ cells (mCD45 positive cell fraction area in %). There is no significant difference in the percentage of mCD45⁺ cells between the two groups of mice ($p = 0.533$).

Figures 15-17. Femoral bone marrow. **Figure 15.** NSG mouse. **a.** The bone marrow is cell-rich; all hematopoietic cells are represented. Hematoxylin and eosin (HE). **b.** There are abundant mCD45⁺ leukocytes. Immunohistochemistry, hemalaun counterstain. **Figure 16.** hu-NSG mouse. **a.** The bone marrow is highly cellular; all hematopoietic cell lineages are represented. HE. **b.** The number of mCD45⁺ cells is low, positive cells are often apoptotic (arrowheads, also in inset). **c.** The majority of cells are hCD45-positive. Immunohistochemistry, hemalaun counterstain. **Figure 17.** Boxplot presenting the area in the bone marrow of NSG and hu-NSG mice covered by mCD45⁺ cells (mCD45 cell fraction area in %). A significantly ($p = 0.006$) lower percentage of mCD45⁺ cells is present in hu-NSG mice.

Figures 18-24. Granulomatous inflammation, hu-NSG mouse. **Figure 18.** Liver. There are multifocal inflammatory infiltrates, mainly arranged around portal areas. *, portal vein. Hematoxylin and eosin (HE). **Figure 19.** Liver. Cells in the focal infiltrates predominantly have the morphology of macrophages and lymphocytes (a, HE) and

almost all are Ku80-positive (b), confirming their human origin. These cells include numerous T cells (c, CD3⁺) and fewer B cells (d, CD20⁺). Immunohistochemistry, hemalaun counterstain. **Figure 20.** Bone marrow. **a.** Within the hematopoietic tissue are variably sized aggregates of larger mononuclear cells (arrows). HE. **b.** The majority of cells in such focal aggregates express MHC II, suggesting that there are abundant macrophages and activated lymphocytes. Immunohistochemistry, hemalaun counterstain. **Figures 21, 22.** Spleen. The red pulp is widely replaced by large granulomatous infiltrates (Fig. 21, arrows) including epithelioid cells (Fig. 22, arrowhead) and multinucleated cells (Fig. 22, arrow). HE. **Figures 23, 24.** Cervical lymph node. The normal architecture is widely replaced by granulomatous infiltrates (*). HE.

Figures 25-28. Comparison of efficiently humanized mice (hu-NSG(e), Figures 25 and 27) and inefficiently humanized mice (hu-NSG(i), Figures 26 and 28). **Figures 25, 26.** Proportion of human cells in the blood (hCD45⁺, FACS) and lymphoid organs (hCD45⁺, immunohistochemistry). Each symbol and line represents one individual. Note the large variability among the different individuals but also among different organs of a single individual. Grouping of the mice followed FACS analysis (cut off 15% hCD45). Lymph node values include the average of all detected lymph nodes in each animal (axillary, cervical and mesenteric). Animals with granulomatous inflammatory infiltrates are marked with an asterisk. Only organs without lesions were evaluated. **Figures 27, 28.** Proportion of human cells in the blood (hCD45⁺, FACS) and bone marrow (Ku80⁺, immunohistochemistry). Each symbol and line represents one individual. Note the large variability among the different individuals but also among different organs of a single individual, especially in the group of hu-NSG(i)

1030 mice. Animals with granulomatous inflammatory processes are marked with an
1031 asterisk in Figures 25 and 26.

1032

1033 Supplemental figures

1034 **Figures S1, 2.** T cell lymphoblastic lymphoma, thoracic cavity, NSG mouse, 6
1035 months, female. **Figure S1.** Thoracic mass composed of a monomorphic neoplastic
1036 cell population that also infiltrates the adjacent mediastinal adipose tissue. HE stain.

1037 **Figure S2. a.** Neoplastic cells are arranged in tightly packed sheets and display
1038 scant amphophilic cytoplasm, round nuclei, and moderate anisocytosis. There are
1039 several mitotic (arrows) and apoptotic (arrowheads) cells. HE stain. **b.** The vast
1040 majority of neoplastic cells express the pan T cell marker CD3. **c.** Neoplastic cells are
1041 also CD4 positive (pink reaction along the cell border), but CD8 negative (no cells
1042 with blue reaction along the cell border). Immunohistochemistry, hemalaun
1043 counterstain.

1044

Table 1. Antibodies and detection methods used for immunohistochemistry.

Antigen	Cells detected (human, murine)	Antibody (clone)	Antigen retrieval	Detection method
hCD45	Human leukocytes	pAB rabbit anti-human CD45 ^a	CB pH 6.0, 96°C, 30 min	1:500, 60 min, RT, HRP Envision Rb ^e
mCD45	Murine leukocytes	mAB rat anti-mouse CD45 (I3/2.3) ^a	CB pH 6.0, 96°C, 30 min	1:100, ON, RT, HRP Envision Rb ^e
Ku80	Human cells	mAB rabbit anti-human Ku80 (C48E7) ^b	TE pH 9.0, 96°C, 30 min	1:200, ON, 4 °C, HRP Envision. Rb ^e
Iba1	Human and murine macrophages	pAB rabbit anti-human Iba1 ^c	CB pH 6.0, 96°C, 30 min	1:750, 60 min, RT, HRP Envision Rb ^e
F4/80	Mature murine macrophages	mAB rabbit anti-mouse F4/80 (SP115) ^d	TE pH 9.0, 96°C, 30 min	1:150, 2 h, 37 °C, Omni Ultra Map Kit Rb (Discovery)
Lysozyme	Human and murine macrophages, neutrophils	pAB rabbit anti-human lysozyme ^e	Proteinase K ^e , RT, 5 min	1:400, 60min, RT, HRP Envision Rb ^e
CD45R	Murine B cells, reported to cross react with human	mAB rat anti-mouse CD45R/B220 (RA3- 6B2) ^f	CB pH 6.0, 96°C, 30 min	1:800, 60 min, RT, HRP Envision Rb ^e
CD3	Human and murine	mAB rabbit anti-mouse	TE pH 9.0,	1:900, 1 h, 37 °C,
Calprotectin	T cells	CD3 (SP7) ^g	96°C, 30 min	Omni Ultra Map Kit
	Human and murine	mAB mouse anti-	CB pH 6.0,	Rb (Discovery)
	granulocytes, monocytes, macrophages	human S100A8/A9 (MAC387) ^a	96°C, 30 min	1:100, 30 min, RT, Omni Ultra Map Kit Rb (Discovery)
CD4	Human and murine	mAB rabbit anti-mouse	CB pH 6.0	1:250, 1 h, RT,

	T helper cells	CD4 (EPR19514) ^a	RT, 2 h	HRP Envision Rb ^e
CD8	Human and murine	mAB rabbit anti-mouse	CB pH 6.0	1:50, 10 min, RT,
	cytotoxic T cells	CD8 (D4W2Z) ^b	100°C, 20 min	Refine Detection Kit Mixed DAB ^h
CD20	Human and murine	pAB rabbit ^a	CB pH 6.0	1:400, 37°C, 1 h,
	B cells		100°C, 20 min	Omni Ultra Map Kit Rb (Discovery)
MHC II	Murine MHC II	mAB rat anti-mouse	CB pH 6.0	1:150, 60 min, RT,
		MHC II (NIMR-4) ^a	98°C, 20 min	HRP Envision Rb ^e

Legend: mAB – monoclonal antibody; pAB – polyclonal antibody; CB – citrate buffer; TE – Tris-EDTA buffer; ON – overnight; RT – room temperature; Rb - rabbit

Commercial providers:

^aAbcam, Cambridge, UK

^bCell Signaling Technology, Leiden, The Netherlands

^cWAKO, Osaka, Japan

^dInvitrogen/Thermo Fisher Scientific, Waltham, MA, USA

^eDako, Glostrup, Denmark

^fBD Pharmingen, Franklin Lakes, USA

^gSpring Bioscience, Ventana Medical Systems, Tucson, USA

^hLeica Biosystems, Wetzlar, Germany

Table 2. Antibodies applied in the FACS analysis to detect human cells.

Antigen	Cells detected	Antibody and fluorophore (clone)	Dilution
CD45	Leukocytes	mAB hCD45 Pacific Blue (HI30) ^a	1:500
CD3*	T cells	mAB CD3 PE (UCHT1) ^a	1:100
		mAB CD3 BV785(OKT3) ^a	1:100
CD4*	T helper cells	mAB CD4 APC-Cy7 (RPA-T4) ^a	1:100
		mAB CD4 BV605 (OKT4) ^a	1:100
CD8*	Cytotoxic T cells	mAB CD8 PerCP (SK1) ^a	1:100
HLA-DR*	Activated leukocytes	mAB HLA-DR FITC (L243) ^a	1:200
		mAB HLA-DR PE-Dazzle 594 (L243) ^a	1:200
CD19*	B cells	mAB CD19 Pe-Cy7 (HIB19) ^a	1:100
		mAB CD19 A700 (HIB19) ^a	1:50
NKp46*	NK cells	mAB NKp46 APC (9E2) ^b	1:100

Legend: mAB – mouse monoclonal antibody

*Analysis was conducted after gating for hCD45 in order to only include human cells for subsequent FACS analysis.

Commercial Providers:

^aBiolegend, San Diego, USA

^bBD Pharmingen Franklin Lakes, USA

Table 3. Spectrum of histopathological lesions in male and female NSG and hu-NSG mice

NSG mice, aged 1-3 months (n=10) and 6 months (n=38) and hu-NSG mice, aged 3-6 months (n=61)

Organs (alphabetical order) and histological findings	NSG Males	NSG Females	Hu-NSG Males	Hu-NSG Females
Adrenal glands				
Subcapsular cell hyperplasia	5/28 (18%)	11/16 (69%)	10/22 (45%)	24/25 (96%)
Extramedullary hematopoiesis	2/28 (7%)	-	-	-
Angiectasis (corticomedullary junction)	-	2/16 (13%)	-	4/25 (16%)
Accessory cortical tissue	-	2/16 (13%)	1/22 (4.5%)	2/25 (8%)
Bones and joint				
Intersternebral joint degeneration	1/28 (4%)	-	-	-
Femoral articular cartilage degeneration (clefts)	3/30 (10%)	-	-	1/15 (7%)
Intervertebral joint degeneration	1/30 (3%)	-	-	-
Focal cortical thickening of femoral diaphysis	3/30 (10%)	1/15 (7%)	-	-
Bone marrow (sternum and femur)				
Hemosiderosis	6/31 (19%)	6/15 (40%)	-	-
Fatty infiltration (femur only)	5/30 (17%)	11/15 (73%)	4/14 (29%)	8/15 (53%)
Myeloid hyperplasia	1/31 (3%)	-	1/27 (4%)	1/28 (4%)

Granulomatous inflammation (human cells) ^a	-	-	8/27 (30%)	4/28 (14%)
---	---	---	------------	------------

Eyes

Impaired retinal development	-	-	16/22 (73%)	18/24 (75%)
------------------------------	---	---	-------------	-------------

Cataract	-	-	3/22 (14%)	1/24 (4%)
----------	---	---	------------	-----------

Kidneys

Tubular dilation with epithelial cell hypertrophy	4/31 (13%)	1/17 (6%)	2/31 (6%)	1/30 (3%)
---	------------	-----------	-----------	-----------

Tubular basophilia	2/31 (6%)	1/17 (6%)	-	3/30 (10%)
--------------------	-----------	-----------	---	------------

Radiation nephropathy	-	-	4/31 (13%)	5/30 (17%)
-----------------------	---	---	------------	------------

Granulomatous inflammation (human cells) ^a	-	-	2/31 (6%)	2/30 (7%)
---	---	---	-----------	-----------

Liver

Multifocal lymphohistiocytic cell aggregates (human cells) ^a	-	-	8/31 (26%)	5/30 (17%)
---	---	---	------------	------------

Granulomatous inflammation (human cells) ^a	-	-	5/3 (16%)	5/30 (17%)
---	---	---	-----------	------------

Extramedullary hematopoiesis	-	-	7/31 (23%)	8/30 (27%)
------------------------------	---	---	------------	------------

Focal hepatocellular necrosis	-	-	1/31 (3%)	-
-------------------------------	---	---	-----------	---

Lungs

Alveolar macrophage aggregation with pleural thickening	24/31 (77%)	11/17 (65%)	29/31 (94%)	26/30 (87%)
---	-------------	-------------	-------------	-------------

Hair shaft granuloma	1/31 (3%)	-	-	-
----------------------	-----------	---	---	---

Multifocal lymphohistiocytic cell aggregates (human cells) ^a	-	-	9/31 (29%)	4/30 (13%)
with alveolar hemorrhage and fibrin deposition				
Ovaries				
Atrophy		-		24/27 (89%)
Pancreas				
Acinar atrophy with chronic inflammation	1/31 (3%)	-	1/22 (5%)	-
Multifocal lymphohistiocytic cell aggregates (human cells) ^a	-	-	1/22 (5%)	2/24 (8%)
Salivary gland (mandibular)				
Acinar atrophy with chronic inflammation	-	-	1/22 (5%)	-
Chronic inflammation, due to foreign body (hair)	-	1/17 (6%)	-	-
Skeletal muscle				
Myofiber degeneration with inflammation, retroorbital muscle	-	1/17 (6%)	-	-
Myofiber degeneration with inflammation, masticatory muscle	1/31 (3%)	-	1/21 (5%)	-
Skin				
Interface dermatitis with scleroderma	-	-	4/19 (21%)	-
Neutrophilic inflammation, hair follicle, muzzle	-	1/17 (6%)	-	-
Spleen				
Extramedullary hematopoiesis	31/31 (100%)	15/15 (100%)	28/29 (97%)	29/29 (100%)

Hemosiderosis	10/31 (32%)	12/15 (80%)	1/29 (3%)	9/29 (31%)
Granulomatous inflammation (human cells) ^a	-	-	3/29 (10%)	3/29 (10%)
Testes				
Seminiferous tubule degeneration with mineralization	13/31 (42%)		10/22 (45%)	
Thymus				
Cysts	9/16 (56%)	8/13 (62%)	7/15 (47%)	7/15 (47%)
Thymus/mediastinal lymph node^b				
Precursor T cell lymphoblastic lymphoma	-	1/13 (8%)	-	-
Uterus				
Glandular dilation with luminal debris		5/17 (29%)		-

^a: Ku80-positive infiltrates; see also Table 5.

Numbers in parenthesis represent the number of animals exhibiting the specific lesion over the number of examined animals

^b: Tissue of origin could not be determined

Table 4. Human cells in the lymphoid organs of efficiently and inefficiently humanized NSG mice. The area covered by human cells (hCD45+) in spleen, lymph nodes, thymus, and the number of Ku80-positive human cells in the bone marrow was measured. Significant differences between hu-NSG(e) and hu-NSG(i) were tested using t test.

Organ	Hu-NSG(e) (n=8)			Hu-NSG(i) (n=8)			P-value
	Range (%)	Mean (%)	SD ±	Range (%)	Mean (%)	SD±	
Spleen	8.4 - 46.8	21.0	13.9	0.1 - 35.5	8.8	12.8	p = 0.87
LN ^a	41.8 - 59.5	54.1	6.5	0.0 - 51.2	18.6	24.3	p = 0.008
Thymus	27.9 - 65.2	46.1	11.8	0.0 - 65.2	16.5	27.5	p = 0.030
BM ^b	42.3 - 88.4	69.6	15.0	0.5 - 56.3	28.2	23.3	p = 0.001

hu-NSG(e) and hu-NSG(i) mice: efficiently and inefficiently humanized NSG mice were defined as more than 15% and less than 15% hCD45⁺ cells in the blood at the age of three months, respectively

LN - lymph nodes; BM - bone marrow

^aThe mean of hCD45⁺ area of the detected, i.e. histologically examined lymph nodes in each animal was taken for the calculation.

^bhu-NSG mice: n = 12; hu-NSG(i) mice: n = 4

Significant values are highlighted in bold.

Table 5. Incidence and severity of granulomatous and/or mononuclear inflammatory infiltration (mediated by human cells) in the organs of hu-NSG mice.

Organ	Sex	Granulomatous inflammatory infiltration				
		Minimal	Mild	Moderate	Marked	Severe
Bone marrow	Male	2	1	3 (1)	-	1 (1)
	Female	2	-	-	1 (1)	1 (1)
Kidneys	Male	3	2 (2)	-	-	-
	Female	1	1 (1)	-	-	-
Liver	Male	1	-	3 (1)	1 (1)	-
	Female	-	2	2 (1)	1 (1)	-
Lungs*	Male	-	3 (1)	1 (1)	-	-
	Female	1	1 (1)	-	-	-
Lymph nodes	Male	-	3 (2)	2	-	-
	Female	1	1 (1)	-	-	-
Skin*	Male	2 (1)	2	-	-	-
	Female	-	-	-	-	-
Spleen	Male	-	1	1 (1)	-	1 (1)
	Female	1 (1)	-	-	-	-

*Lesions were dominated by mononuclear cell infiltrates without typical granulomatous character.

Numbers give the total numbers of affected animals; numbers in brackets indicate how many of the affected animals had been euthanized due to clinical disease prior to the end of the experiment.

Table 6. Cellular composition of peripheral blood in animals with and without granulomatous inflammation (GI).

Cell type	Control group	Granulomatous	P-value and	
	Mean (\pm SD)	inflammation Mean (\pm SD)	tendency (GI vs	non-GI)
Leukocytes ^a	63.1% (13.0)	39.0% (21.3)	0.002	↓
Lymphocytes ^b	74.9% (12.5)	53.0% (21.0)	0.003	↓
T cells (CD3+)	26.2% (10.6)	35.9% (20.1)	0.040	↑
B cells (CD19+)	66.5% (11.5)	26.1% (9.8)	0.020	↓
Activated T cells (CD3+/HLA-DR+) ^c	5.7% (5.0)	20.5% (12.3)	0.001	↑
Activated T helper cells (CD4+/HLA-DR+) ^c	3.4% (2.7)	14.4% (13.3)	0.010	↑
Activated cytotoxic T cells (CD8+/HLA-DR+) ^c	9.6% (9.3)	29.6% (19.5)	0.003	↑
Monocytes ^d	1.7% (0.6)	4.6% (2.8)	0.002	↑

Human leukocytes (a) were identified based on the expression of hCD45. The hCD45+ cells were subsequently separated further into lymphocytes (b) based on their size in the forward and sideward scatter, as well as T and B cells based on the expression of CD3 and CD19, respectively. HLA-DR co-expression identified activated T cells, activated T helper and activated T killer cells (c), whereas monocytes (d) were cells negative for all other markers, but HLA-DR positive. Statistical analysis was done using t test.



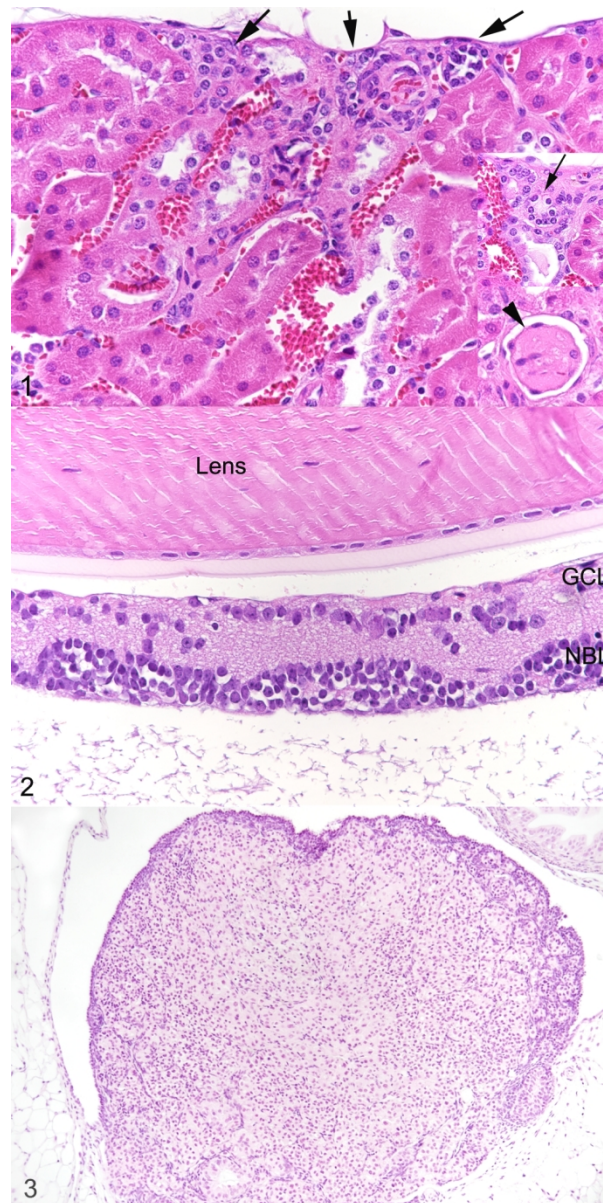

90x179mm (300 x 300 DPI)



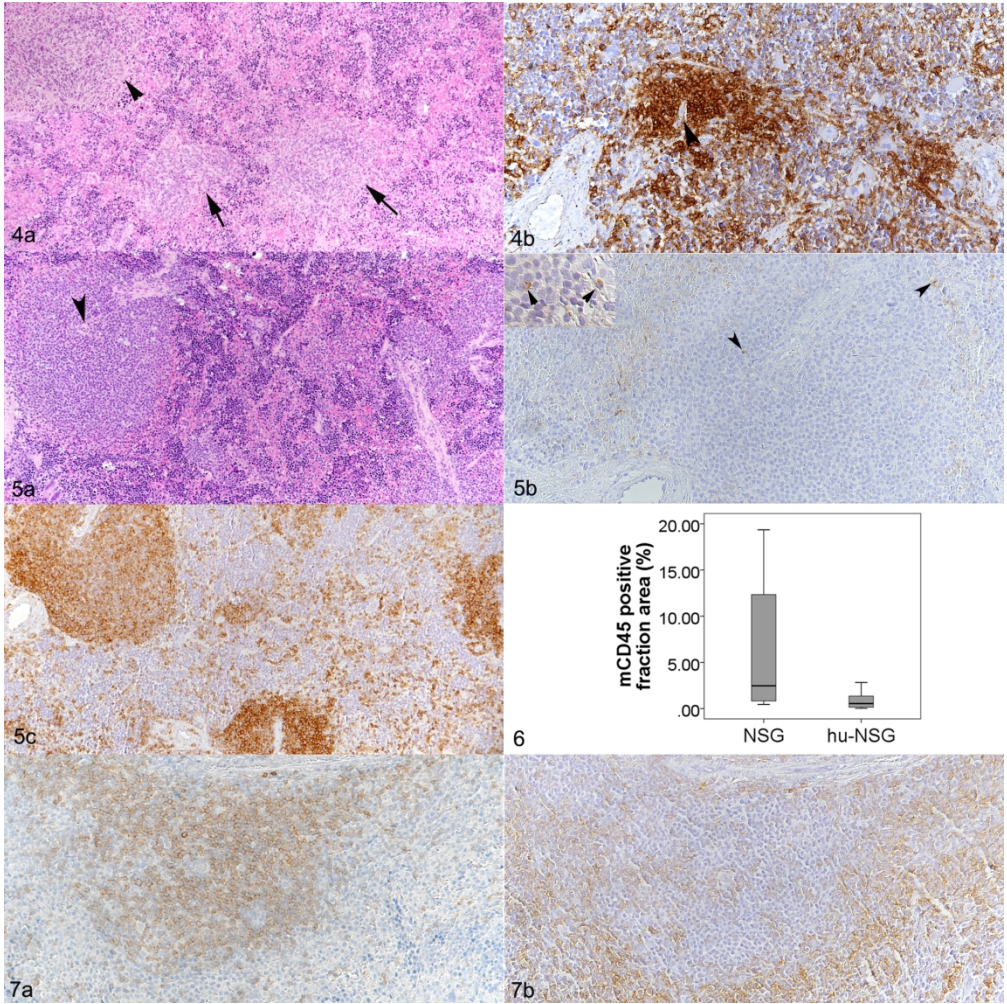

180x180mm (300 x 300 DPI)



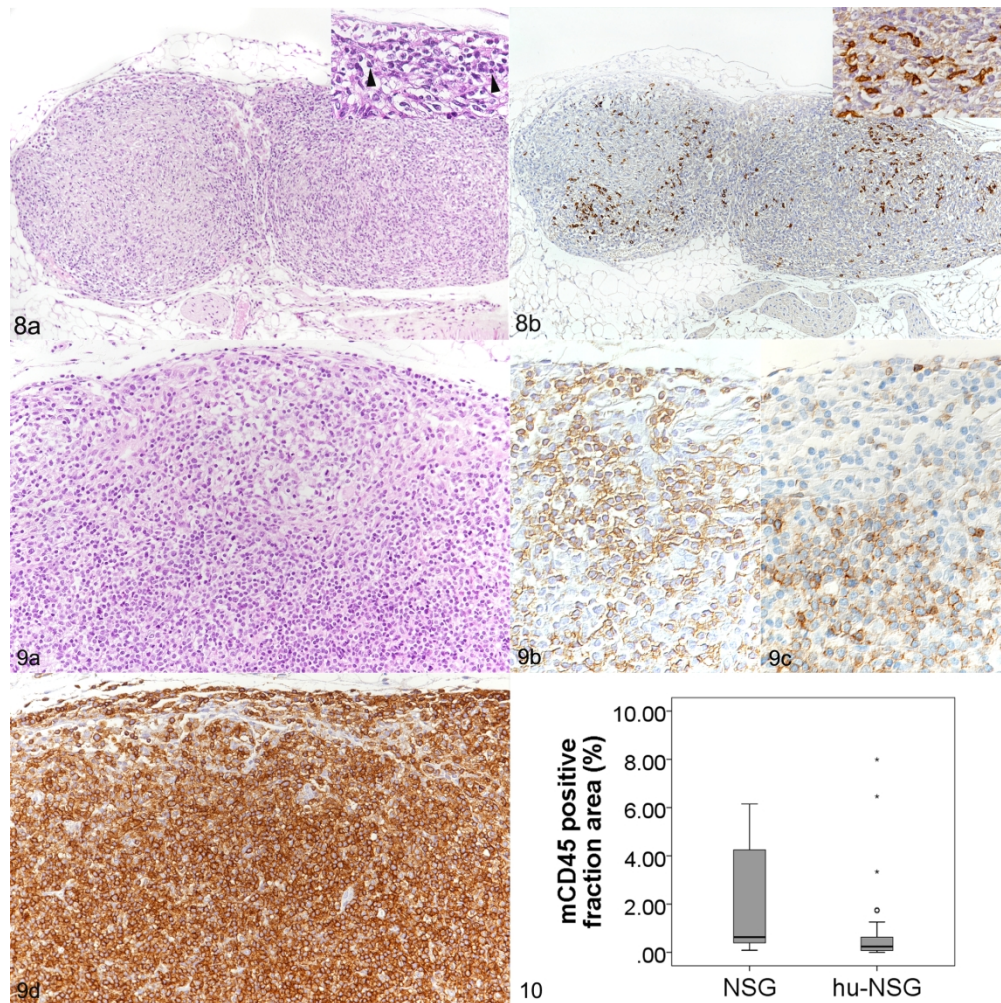

180x179mm (300 x 300 DPI)



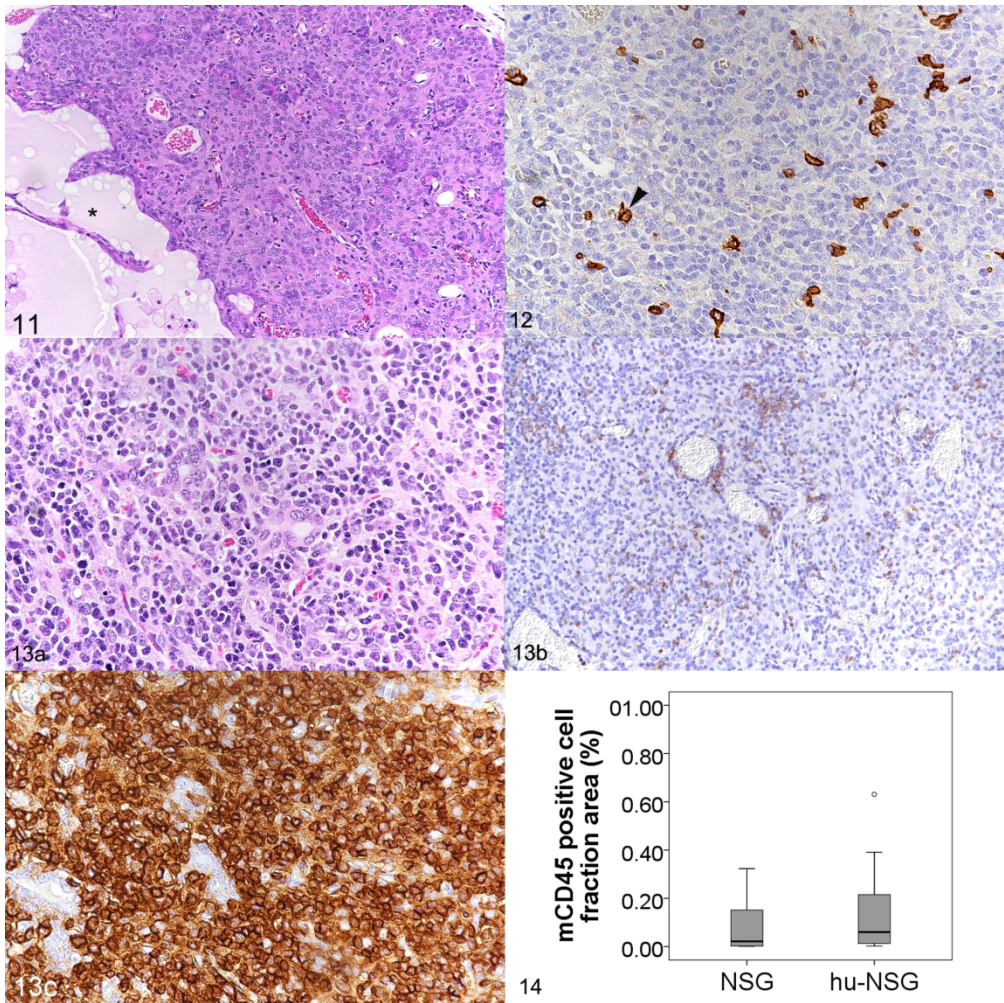

180x179mm (300 x 300 DPI)



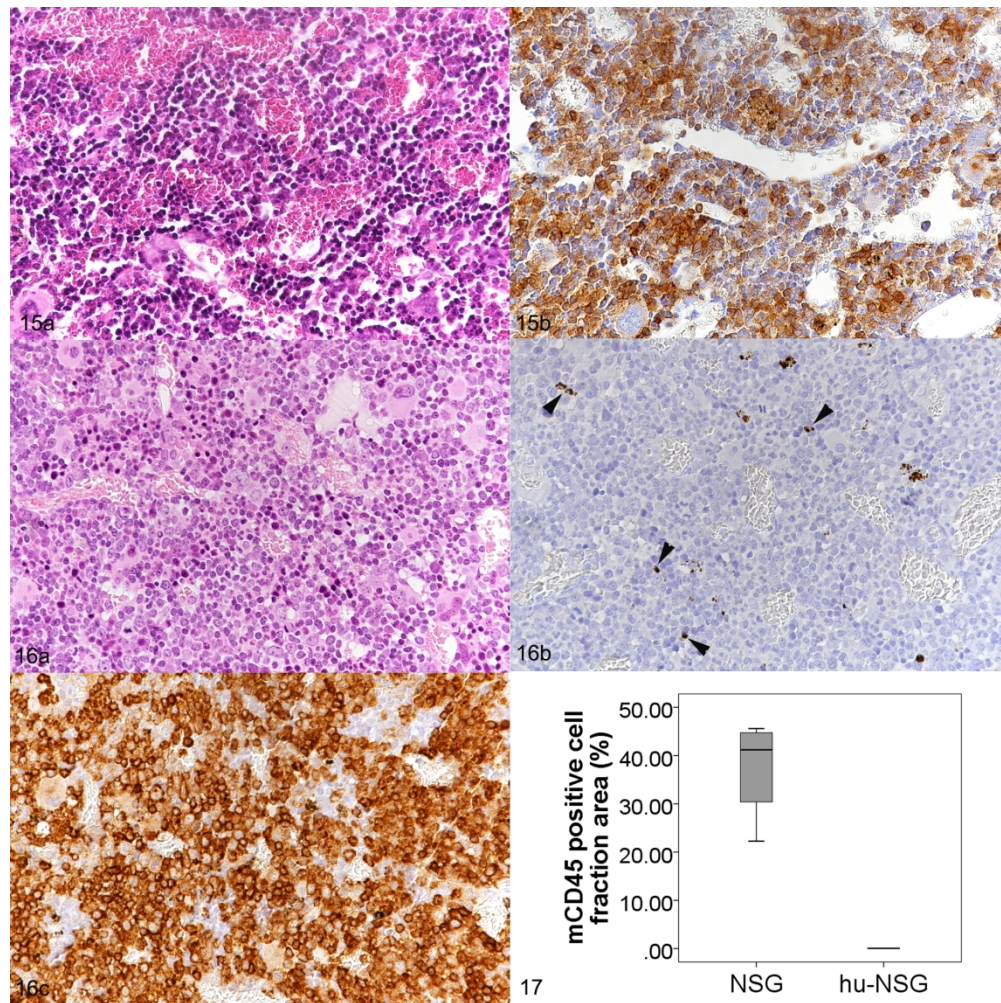

180x179mm (300 x 300 DPI)



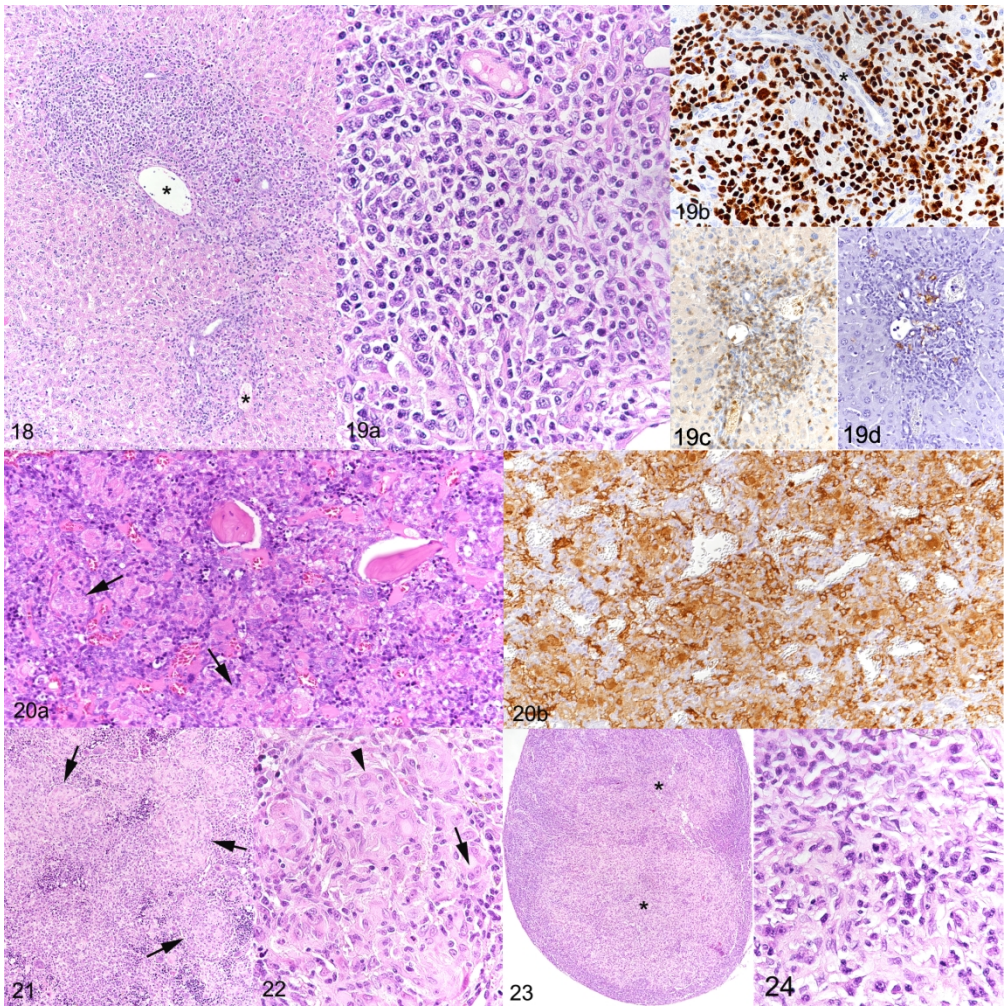

180x180mm (300 x 300 DPI)



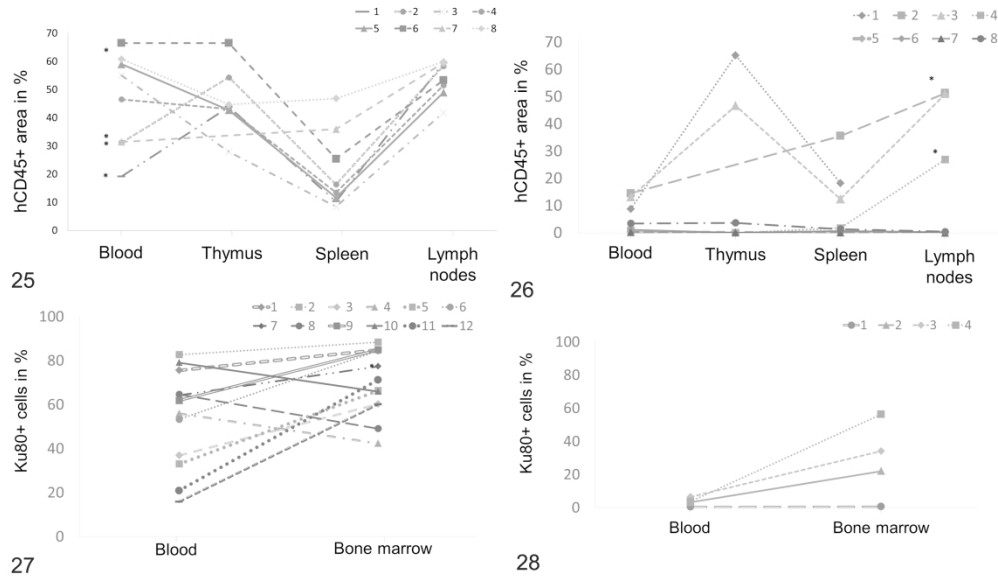

180x105mm (600 x 600 DPI)



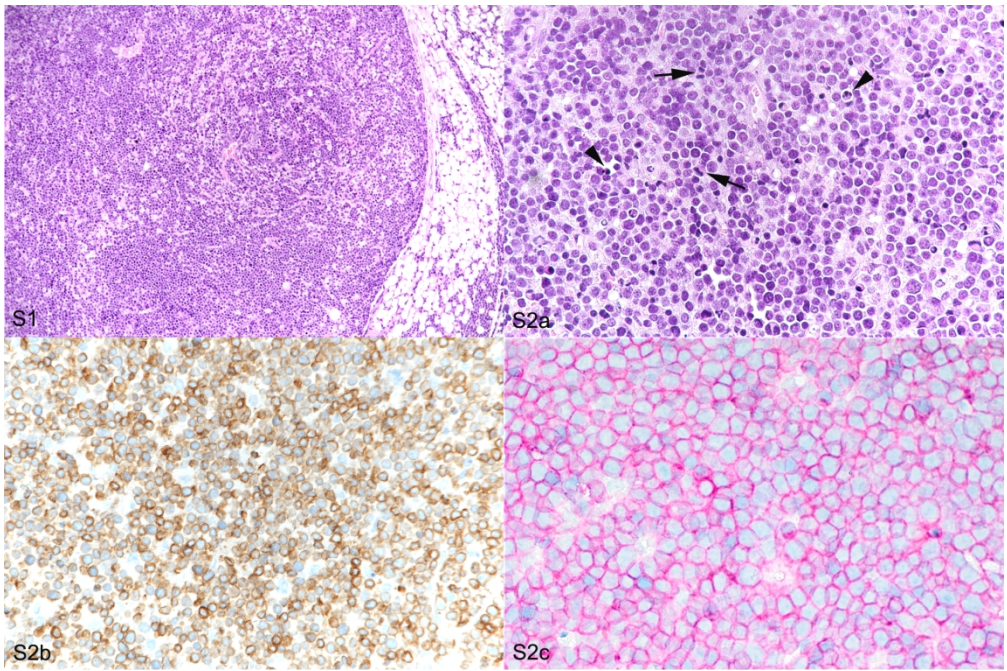

180x119mm (300 x 300 DPI)

Human CD34⁺ hematopoietic stem cell-engrafted NSG mice: Morphological and immunophenotypic features

Sandra Blümich, Hana Zdimerova, Christian Münz, Anja Kipar, Giovanni Pellegrini

Laboratory for Animal Model Pathology (LAMP), Institute of Veterinary Pathology,

Vetsuisse Faculty, University of Zurich, Zurich, Switzerland (SB, AK, GP)

Viral Immunobiology, Institute of Experimental Immunology, University of Zurich,

Zurich, Switzerland (HZ, CM)

Corresponding author:

Anja Kipar

Institute of Veterinary Pathology

Vetsuisse Faculty

University of Zurich

Winterthurerstrasse 268

CH - 8057 Zurich

Switzerland

Phone: 41 44 635 85 51

Fax: +41 44 6358934

E-mail address: anja.kipar@uzh.ch

Abstract

Immunodeficient mice engrafted with human immune cells represent an innovative tool to improve translatability of animal models for the study of human diseases. Immunophenotyping in these mice focuses on engraftment rates and cellular differentiation in blood and secondary lymphoid organs, and is predominantly carried out by FACS analysis; information on the morphological aspects of engraftment and the prevalence of histologic lesions is limited.

We histologically examined 3-6-month-old NSG mice, naïve or engrafted with CD34⁺ human hemopoietic stem cells (HSC), and employed a quantitative immunohistochemical approach to identify human and murine cell compartments, comparing the results with the FACS data.

NSG mice mainly exhibited incidental findings in lungs, kidneys, testes and adrenal glands. A 6-month-old NSG mouse had a mediastinal lymphoblastic lymphoma. The lymphoid organs of NSG mice lacked typical lymphoid tissue architecture but frequently exhibited small periarteriolar leukocyte clusters in the spleen. Mice engrafted with human HSC frequently showed nephropathy, ovarian atrophy, cataract and abnormal retinal development, lesions considered secondary to irradiation. In addition, 20% exhibited multisystemic granulomatous inflammatory infiltrates, dominated by human macrophages and T cells, leading to the observed 7% mortality and morbidity. Immunophenotypic data revealed variable repopulation of lymphoid organs with hCD45⁺ human cells, which did not always parallel the engraftment levels measured via FACS.

The study describes the most common pathological features in young NSG mice after human HSC engraftment. As some of these lesions contribute to morbidity, morphological assessment of the engraftment at tissue level might help improve immunophenotypic evaluations of this animal model.

51

52

53 **Keywords:** NSG mice, non-obese diabetic mice, Prkdc^{scid}, IL-2R^γ^{null}, CD34⁺ stem
54 cells, engraftment, humanized mice, granulomatous inflammation, graft versus host
55 disease, lymphoma, radiation nephropathy.

56

For Peer Review

57 Recent advances in the generation of humanized murine models, featuring
58 immunodeficient mice engrafted with human immune system cells, have brought
59 tangible breakthroughs in numerous research fields, such as the preclinical
60 development of immunotherapeutic agents and the study of infectious, metabolic and
61 autoimmune diseases. Progress has been facilitated by the optimisation of
62 immunodeficient mouse models, which, being deprived of acquired and innate
63 immunity, can be transplanted with human cells that eventually develop into a
64 variably functional immune system in the model.^{9,45,57,61}

65 Among the numerous immunodeficient mouse strains available, the NOD-scid IL-
66 2R γ^{null} (NSG) mouse is currently the most widely used for successful humanization of
67 the immune system, showing one of the highest engraftment rates among the various
68 strains.^{29,64} NSG mice are non-obese diabetic (NOD) mice bearing the *Prkdc^{scid}*
69 mutation and a genetic deletion of the common γ chain of the IL-2 receptor.
70 Accordingly, they exhibit defects in lymphoid cell development, lacking both innate
71 and adaptive lymphocytes, and have diminished complement activity due to C5
72 deficiency.^{9,24,52} In contrast to their NOD/scid predecessors, NSG mice are not prone
73 to develop thymic lymphoma; they have a long life span of about two years.^{9,23}

74 Functional immune system abnormalities in immunodeficient mice are associated
75 with abnormal development of the primary and secondary lymphoid organs; however,
76 the morphological equivalents of the latter vary across the available models.⁴⁹ NSG
77 mice, for example, exhibit a small spleen, thymus and lymph nodes that lack
78 lymphoid structures and are composed almost exclusively of reticular stromal
79 cells.^{47,51,52}

80 Immunodeficient mice can be transiently or stably humanized by administration of
81 human mature lymphoid or CD34⁺ hematopoietic stem cells (HSC), respectively.⁶¹
82 Most models allow multi-lineage human immune cell engraftment and both the

acquired and innate human immune system components develop to variable degrees. The present study focuses on CD34⁺ HSC humanized NSG (hu-NSG) mice, a model in which T and B cell engraftment is generally successful, though without consistent immunoglobulin (Ig) class switching and mostly IgM production by B cells.^{19,45,56} Hu-NSG mice have human dendritic cells, NK cells and myeloid cells including neutrophils.^{25,35,60} However, the latter two are generally seen at low numbers, and seem to be defective in their maturation and function.^{19,23,45,57} It has been shown that the transplanted human leukocytes form variably sized aggregates in the lymphoid organs of these mice, which in general do not exhibit distinctive secondary lymphoid structures such as lymphoid follicles in spleen and lymph nodes.^{23,57,60} In the thymus, repopulation appears to be more efficient in immunodeficient mice transplanted shortly after birth, whilst in mice engrafted at adult age the thymus is less prone to support human cell engraftment.^{7,62} In the bone marrow the proportion of lymphoid and myeloid cells varies, as different published studies indicate.^{60,62}

Effective engraftment in hu-NSG mice is generally determined by fluorescent activated cell sorting (FACS) analysis of the blood, usually at 12-16 weeks post-engraftment. The FACS data suggest that the extent of engraftment can vary substantially depending on the age of the mice, the source and manipulation of the HSC, and the administration route.^{23,26} So far, most of the immunophenotyping data that are available for these mice are based on FACS analyses, carried out on circulating and organ-specific immune cells at different endpoints.^{7,26,39,56}

Accordingly, there is very limited information concerning the *in situ* aspects of engraftment, in particular in the hemolymphatic tissues and, specifically, how these correlate with the engraftment rates and cellular differentiation determined by FACS. Furthermore, little is known about the incidence of spontaneous diseases and

common histopathological lesions in hu-NSG mice, and even in NSG mice. Information about the spectrum of histopathological lesions occurring spontaneously in NSG mice is mainly limited to the prevalence of neoplastic findings in the NOD background strain²² or a few reports on the most common causes of mortality and morbidity and age-related lesions in old NSG mice housed in conventional mouse facilities.^{16,47} In the few reports available about hu-NSG mice, spontaneous changes were generally mentioned alongside the findings relevant to the study instead of being a focus of investigation.^{8,32,47,62} However, a recent study reported histological lesions that provide evidence of the occurrence of graft versus host disease (GvHD) in HSC hu-NSG mice.¹¹ Considering the increasing use of humanized mice in efficacy and safety studies, including regulatory safety assessment, this knowledge gap needs to be addressed and better characterization of the model is warranted to consolidate its translatability.

The present study aimed to characterize the morphological phenotype of NSG mice and their humanized counterpart, the CD34⁺ hu-NSG murine model generated via perinatal intrahepatic injection of human CD34⁺ fetal liver cells into NSG mice after preconditioning irradiation. We found high variability in the levels of human cell engraftment in the blood of hu-NSG mice within the same experiment and hypothesized that this is reflected by a similarly variable reconstitution in the lymphoid organs. Another purpose of this study was to assess the spectrum of histopathological lesions and identify the main causes of morbidity and mortality in young NSG and CD34⁺ HSC hu-NSG mice, since, despite the increased popularity of these animal models in nonclinical testing, the published data on this topic is very sparse.

Materials and Methods

Animals

The study was undertaken on NOD-scid IL-2R γ^{null} (NSG) mice from a breeding colony established in a research facility at the Institute of Experimental Immunology, University of Zurich, Switzerland from animals originally purchased from Jackson Laboratories (Bar Harbor, USA). Animals were housed in groups of up to five males or females respectively and fed *ad libitum* with conventional diet (M/R Haltung Extrudat, Alleinfuttermittel für Mäuse und Ratten, 3436; Granovit AG, Kaiseraugst, Switzerland). Water was provided *ad libitum*, the day and night cycle included 12 hours of light, from 6 am to 6 pm. The colony was maintained under specific pathogen-free conditions and sentinel animals were confirmed to be free of viral, bacterial, and parasitic pathogens listed in the FELASA recommendations,³⁷ except for mouse norovirus (MNV) and *Helicobacter*.

The study cohort comprised a total of 109 mice. Among these were 48 NSG mice (31 males, 17 females) that did not receive any treatment. Of these, 10 (6 males, 4 females) were culled at 1-3 months of age, representing animals bred for, but not used in humanization experiments. Thirty-eight (25 males, 13 females) were breeding animals that were culled at 6 months of age, at the end of their breeding career. The second cohort of 61 hu-NSG mice (31 males, 30 females) were subjected to human cell engraftment (inefficiently humanized mice at 3 months of age ($n = 22$; $<15\%$ hCD45⁺ cells in peripheral blood after reconstitution), and efficiently humanized mice at 4-5 months of age ($n = 39$)). These animals had served as the non-infected control group in an experiment to investigate the effects of Epstein-Barr virus infection on the immune system and were culled at the age of 3-5 months, at termination of the experiment. As part of the above-mentioned experiment on Epstein-Barr virus infection, the animals were injected intraperitoneally with 100 μ l PBS at 12 to 14

weeks after irradiation. At the age of 4 months, 4 of these animals, 2 males and 2 females, developed progressive weight loss and signs of unease such as hunched posture, rough coat and reddened skin, and had to be euthanized. After reconstitution, mice were clinically checked daily for three days, and then three times a week until weaning. A weekly check was performed on mice four weeks and older, including naïve NSG mice.

Human Tissue Engraftment

CD34⁺ HSC were isolated from fetal livers (Advanced Bioscience Resources, CA, USA) following established protocols.⁵⁴ Cells originated from 13 different donors and were frozen in liquid nitrogen prior to their use in the engraftment experiments. At the age of 1-6 days, NSG mice (n=61) were each irradiated with 1Gy (preconditioning), using a “Rad Source 2000” equipped with an X-ray source, and injected intrahepatically 5-7 hours later with $1-3 \times 10^5$ CD34⁺ human HSC. After 10-12 weeks, blood was collected via the tail vein and analyzed by FACS. In addition to the above reported morbidity after 4 months, 6% of irradiated and reconstituted hu-NSG pups were lost prior to weaning due to neglect or cannibalism by the mother. It remains unclear if this was connected to irradiation and/or reconstitution.

Ethics Statement

All animal protocols were in accordance with the Swiss Animal Welfare Act, Tierschutzgesetz (TSchG) and were approved by the veterinary office of the canton of Zurich, Switzerland (protocols 148/2011, 209/2014 and 159/17). The studies involving human samples were reviewed and approved by the cantonal ethics committee of Zurich, Switzerland (protocol KEK-StV-Nr.19/08, KEK-ZH-Nr. 2010-0057 and 2019-00837).

187

188 *Macroscopic and Histological Examination*

189 Mice were euthanized by 100% carbon dioxide asphyxiation, followed by
190 exsanguination and creation of a pneumothorax. A full necropsy was conducted on
191 each mouse and a standard selection of organs, hemolymphatic tissues, as well as
192 bones and joints were sampled and fixed in 10% neutral buffered formalin for 48-120
193 hours, then trimmed and routinely embedded in paraffin wax following a predefined
194 blocking pattern. Consecutive sections (3-5 μ m) were prepared and routinely stained
195 with hematoxylin and eosin (HE), special stains (when appropriate) or subjected to
196 immunohistochemistry. Examined tissues were adrenal glands, brain, eyes, female
197 genital tract (mammary gland, ovaries, uterus, vagina), gastrointestinal tract
198 (stomach, duodenum, jejunum, ileum, cecum, colon and rectum), Harderian gland,
199 heart, kidneys, liver with gall bladder, lungs, male genital tract (epididymis, prostate,
200 testes, seminal vesicles), pancreas, salivary glands, skeletal muscle (*Musculus*
201 *quadriceps femoris*), skin, spinal cord, tongue, and urinary bladder. Examined
202 hemolymphatic tissues were bone marrow from several locations (see bones), lymph
203 nodes [cervical (one lymph node of the cervical chain: mandibular, accessory
204 mandibular or superficial parotid), mesenteric (colic or jejunal), proper axillary] (in
205 most animals, not all three lymph nodes were successfully sampled as these could
206 not be identified grossly), spleen (1-2 cross sections), and thymus. Since thymus and
207 lymph nodes were difficult to grossly identify especially in NSG mice, tissue in the
208 corresponding area was collected and included in the paraffin block. Bones (sternum,
209 femur and tibia with femorotibial joint, spinal column) as well as the head with nasal
210 and oral cavities and teeth were also collected. After fixation, these were decalcified
211 for 3-5 days in a mild decalcifying solution (RDF, Mild Decalcifier, CellPath, Newtown,
212 UK), followed by paraffin embedding. Special stains were applied when considered

necessary and comprised the Gram, Giemsa, Grocott, and Ziehl-Neelsen stains as well as the periodic acid-Schiff reaction).

Immunohistochemistry

Immunohistochemistry was applied to detect cells of human origin (Ku80⁺), human and mouse leukocytes (hCD45⁺, mCD45⁺), T cells (CD3⁺, CD4⁺, CD8⁺), human and mouse B cells (CD20⁺ and CD45R-B220⁺, respectively, monocytes/macrophages (calprotectin⁺, Iba1⁺, F4/80⁺, lysozyme⁺) and MHC II expression. Antibodies and detection methods are listed in Tables 1 and 2.

Histological Scoring and Histomorphometry

All tissues/organs were examined for histopathological changes which were diagnosed following the International Harmonization of Nomenclature and Diagnostic Criteria (INHAND), Society of Toxicological Pathology (www.toxpath.org/inhand.asp). When appropriate, lesions were graded semi-quantitatively using a score from 1 to 5. Granulomatous inflammation scores were primarily determined by the amount of tissue involvement (1 = minimal [$< 1\%$]; 2 = mild [$1-25\%$]; 3 = moderate [$26-50\%$]; 4 = marked [$51-75\%$]; 5 = severe [$76-100\%$]) as described.⁵⁰

For morphometric evaluation, slides with hemolymphatic tissue sections stained by immunohistochemistry were scanned using a digital slide scanner (NanoZoomer-XR C12000, Hamamatsu Photonics K.K., Iwata City, Japan), the Visiopharm Integrator System (Visiopharm, Hoersholm, Denmark) was used for the subsequent quantitative analysis. The mCD45 and hCD45 positive cell fraction areas and the number of Ku80 (nuclear marker) positive nuclei per high power field were calculated on consecutive sections. The mCD45 positive cell fraction area in hemolymphatic organs

repopulated by human cells was calculated following subtraction of the hCD45 positive area from the total tissue area.

FACS Analysis

FACS served to identify hCD45⁺, CD3⁺, CD4⁺, CD8⁺, CD19⁺, NKp46⁺, CD4/DR⁺, CD8/DR⁺ populations and followed previously described protocols.²

Peripheral blood was collected from hu-NSG mice 3 months after human cell engraftment by tail vein bleeding into heparin-containing tubes (Heparin-Na, Braun).

After two rounds of red blood cell lysis, peripheral blood mononuclear cells (PBMCs) were washed with PBS and stained with fluorescence coupled antibodies for 20 minutes at 4 °C. Antibodies are listed in Table 2. Subsequently, cells were fixed in 4% paraformaldehyde diluted in phosphate buffered saline (PBS) for 0 to 24 hours.

Data was acquired on the BD FACSCanto II using DIVA software and analysed using FlowJo software Version 10.2. The cells were first gated for singlets, followed by hCD45.

Statistical Analysis

Statistical analysis was conducted using a Statistics Software (SPSS, 23).

Correlation between FACS results and abundance of hCD45 positive cells in the lymphoid organ tissue sections was tested using Pearson test. Spearman's

correlation analysis was used to study the relationship between granulomatous inflammation and activated T cells. For this analysis, granulomatous inflammation

was divided in three categories as 0 = not present; 1 = mild, occurring with low

severity and limited distribution; and 2 = severe , occurring with high severity and

broad distribution. Statistical significance was evaluated using Mann-Whitney-U-Test

and t-test. p values <0.05 were considered statistically significant.

264

265

266 Results*267 Background lesions and radiation-induced changes*

268 The NSG mouse cohort (n = 48) remained healthy during the examination period and
269 exhibited only a limited selection of histological lesions, with generally low severity
270 (Table 3). The most frequently encountered changes were minimal or mild multifocal
271 alveolar macrophage accumulation with pleural thickening in the lungs; minimal focal
272 tubular basophilia and tubular dilation with epithelial cell hypertrophy in the kidneys;
273 minimal or mild patchy degeneration and dystrophic mineralization of seminiferous
274 tubules in the testes; and minimal to moderate multifocal subcapsular cell hyperplasia
275 in the adrenal glands.⁵⁰ The latter occurred with higher frequency in females.

276 Sporadically, minimal or mild focal degenerative changes in the intersternebral and
277 intervertebral joints as well as cortical thickening of the femoral diaphysis were noted.

278 Individual animals exhibited inflammatory processes, such as minimal focal
279 neutrophilic myositis in retro-orbital and masticatory muscles, focal neutrophilic
280 folliculitis in the skin of the muzzle, and a moderate diffuse chronic sialoadenitis. The
281 latter appeared to be the consequence of an obstruction of the main excretory duct
282 by a hair. Also, one mouse showed marked chronic pancreatitis, characterized by
283 diffuse fibrosis, moderate mononuclear cell inflammation and lobular acinar atrophy.
284 Apart from occasional dilation of endometrial glands, the female reproductive tract
285 was free of histopathological changes. Ovaries exhibited numerous follicles at
286 different stages of maturation and corpora lutea. The vagina showed normal cyclic
287 changes consistent with all four phases of the rodent reproductive cycle.

288 The hu-NSG mice exhibited the same type of background lesions as the NSG mice,
289 and with similar frequency and severity (Table 3). In addition, hu-NSG mice showed

histological changes consistent with exposure to radiation in the early postnatal period, i.e. radiation nephropathy, cataract and impaired retinal development,⁴ and ovarian atrophy.^{1,6} Radiation nephropathy was characterized as deposition of proteinaceous material and reduced number of capillaries in glomeruli, cortical tubular collapse⁴⁰, and was observed in relatively few mice (13% of males, 17% of females) and with minimal severity (Fig. 1). Impaired retinal development was more frequent (more than 70% of animals), and ranged from a thinning of the outer nuclear layer and the outer segment layer, to a lack of distinction between outer and inner nuclear layer, leading to a very thin retina composed of a single row of nuclei (Fig. 2). Changes were more severe in the peripheral portion of the retina. Cataract occurred in fewer mice (Table 3) with low severity and consisted of rupture of the posterior lens capsule with lens fibre fragmentation and focal liquefaction. Almost all female animals exhibited ovarian atrophy of varying degree. In more severe cases, the ovaries were reduced in size and exhibited a marked reduction to complete absence of oocytes, follicles and corpora lutea (Fig. 3). Such animals appeared to be in persistent anestrus, as there was no evidence of estrus cycling in uterus and vagina.

Hemolymphatic tissues

Spleens, lymph node, thymus and bone marrow were compared in both groups of mice, in particular to comparatively assess the murine and human leukocyte component in hu-NSG mice. Based on previous experience of the group, hu-NSG mice were classified as inefficiently humanized (hu-NSG(i) mice), when they exhibited less than 15% hCD45⁺ cells in the blood (determined by FACS). This applied to 22/61 (40%) of the animals in the present study.

Spleen. In the NSG mice, spleens were generally small, less than 12 x 2 x 1 mm in size, with rare, randomly distributed leukocytes (mCD45⁺) and no morphological

evidence of lymphocytes populating follicles and T cell zones. In 27/48 of the NSG mice, small aggregates of mCD45⁺ cells were found around one or two arterioles, reminiscent of periarteriolar lymphoid sheaths (PALS; Fig. 4a, b). The aggregates were composed of round to polygonal cells of approximately 15 µm diameter, with scant cytoplasm and a large round to slightly elongated nucleus with finely stippled chromatin and no evident nucleolus. These cells were consistently negative for T cell (CD3), B cell (CD45R-B220) and macrophage (F4/80, calprotectin and lysozyme) markers. The red pulp was mainly populated by erythroid progenitors and some megakaryocytes, representing minimal to moderate extramedullary hematopoiesis (Fig. 4a), and scattered leukocytes; some animals also exhibited minimal hemosiderosis.

In all hu-NSG mice, the spleens were substantially larger, approximately 15 x 5 x 2 mm on average. Histologically, this was due to the much higher cellularity of the organ secondary to human cell repopulation. While there was no evidence of follicular structures, human cells tended to cluster around splenic arterioles, forming PALS-like structures (Fig. 5) similar to but generally much larger than those formed occasionally by mCD45⁺ cells in the spleen of NSG mice. In the latter, due to the PALS-like aggregates, the proportion of the area in the spleen covered by mCD45⁺ cells averaged 6% (n = 6; mean = 6.3; SD = ±7.8), but exceeded 10% in individual animals (Fig. 6), whereas murine leukocytes (mCD45⁺) were extremely rare in hu-NSG mice (Figs. 5b, 6). In contrast, they carried numerous hCD45⁺ cells (Fig. 5c). In efficiently humanized (hu-NSG(e)) mice, the hCD45-positive cell fraction area was 21.0% on average, though the proportion varied considerably between animals (Table 4). In hu-NSG(i) mice, the hCD45 positive cell fraction area had a mean of 8.8% (Table 4); however, the difference between the two groups was not significant. The white pulp in hu-NSG mice consisted of B cells (CD20⁺) and T cells (CD3⁺) in

equal proportions. The T cells were mostly found in the center of the reconstituted white pulp, in the PALS-like structures around the arteries (Fig. 7a). B cells tended to occupy the periphery of the white pulp but did not arrange in clear follicular structures (Fig. 7b). Immunolabeling for CD4 and CD8 identified mainly CD4⁺ T cells whereas only random individual cells scattered throughout the parenchyma were CD8⁺. In all animals, the remaining area (red pulp) was mainly occupied by erythroid progenitor cells, intermingled with megakaryocytes (moderate extramedullary hematopoiesis) and scattered hCD45⁺ leukocytes with the morphology of lymphocytes; these appeared to be represented by B cells and T cells in equal proportions (Fig. 7).

Lymph nodes. In NSG mice, lymph nodes were generally very small and difficult to identify grossly. However, in the majority of animals, the mesenteric and mandibular lymph nodes were successfully sampled. They were composed predominantly of connective tissue, i.e. the reticular stroma (Fig. 8a). Leukocytes (mCD45⁺) were present in low numbers, scattered throughout the fibrous scaffold (Fig. 8b). When sampled successfully, axillary and inguinal lymph nodes exhibited the same morphological features.

In hu-NSG mice, lymph nodes were in general larger and therefore easier to identify grossly. Histologically, most lymph nodes were abundantly populated by lymphoid round cells (Fig. 9). They contained only few murine leukocytes (mCD45⁺; $n = 33$, mean \pm SD = 0.86 ± 1.8 %), and on average less than the lymph nodes of NSG mice ($n = 11$; 2.8 ± 4.1 %) (Fig. 10). Instead, human leukocytes (hCD45⁺) repopulated the fibrous stroma ($n = 33$; 42.1 ± 22.4 %) (Fig. 9d). In efficiently humanized mice, the hCD45-positive cell fraction area had a mean of 54.1%, whereas in inefficiently humanized mice, the mean was 18.6% (Table 4). In some of the latter animals, no human cells were identified at all; these lymph nodes had morphological features identical to those of the NSG mice. However, also in the efficiently humanized mice,

repopulating hCD45⁺ cells appeared to distribute randomly across the lymph node, did not aggregate to form appreciable lymphoid follicles or paracortical structures, and did not allow distinction of the cortex and medulla. Accordingly, CD20⁺ B cells which were present in moderate to high numbers, and CD3⁺ T cells which were slightly less numerous, were seen randomly distributed throughout the stroma. Overall, the periphery had a higher proportion of B cells (Fig. 9b) while T cells tended to be more numerous in the center (Fig. 9c). Most T cells appeared to be CD4⁺, whereas CD8⁺ cells were only present in very small numbers.

Thymus. In NSG mice, the thymus was generally barely visible and composed of hypoplastic lobules that lacked a defined cortex and medulla and often contained cysts, as previously reported (Fig. 11).⁷ Again, leukocytes (mCD45⁺) were rare (Fig. 12).

In hu-NSG mice, the thymus generally appeared slightly larger, with an approximate size of 2 x 1 x 1 mm. Lobules were more cellular and exhibited moderate numbers of lymphoid cells (Fig. 13), but still lacked the typical corticomedullary distinction. Murine leukocytes were rare (Fig. 13b): the mCD45 positive cell fraction area had a mean of 0.4% (Fig. 14). Still, mCD45⁺ cells were sometimes more numerous than in NSG mice, where the area covered by mCD45⁺ cells did not exceed 0.3% (n = 9; mean \pm SD = 0.09 \pm 0.1 %) (Fig. 14). Repopulation with hCD45⁺ leukocytes was variable in hu-NSG mice. In efficiently humanized mice (Fig. 13c), the mean of the hCD45 positive cell fraction area reached 46.1%, whereas it was 16.5% in inefficiently humanized mice (Table 3). The majority of these cells were CD3⁺. Of this subpopulation, most cells were CD4⁺ whereas CD8⁺ cells were only visible in very small numbers. CD20⁺ cells were barely present.

One 6-month-old female breeding NSG mouse exhibited a white-tan, firm mass of approximately 0.4 cm in diameter in the thoracic cavity. Histologically, it was

composed of dense sheets of large round neoplastic cells which also infiltrated the adjacent adipose tissue (Supplemental Fig. S1). The cells exhibited scant amphophilic cytoplasm and round nuclei with coarsely arranged chromatin. There was moderate anisocytosis and a mitotic rate of 2-4/HPF; a moderate number of apoptotic cells was observed (Supplemental Fig. S2a). The vast majority of cells were found to express CD3 and CD4 (Supplemental Fig. S2b, c), whereas B cells (CD45R⁺) were seen in low numbers and randomly distributed. This led to the diagnosis of a precursor T cell lymphoblastic lymphoma.³⁸ It was not possible to determine whether the neoplasia originated from the thymus or the mediastinal lymph nodes. The mouse did not exhibit any additional histopathological changes.

Bone marrow. In NSG mice, the bone marrow (sternal and femoral) generally exhibited a high cellularity, represented by erythroid, mCD45⁺ myeloid and megakaryocytic hematopoietic precursors (Fig. 15). Mild to moderate hemosiderosis as well as fatty infiltration (femur only) was occasionally seen (Table 2A).

In hu-NSG mice, the morphology of the bone marrow was similar, with high to very high cellularity (Fig. 16). While mCD45⁺ cells were very rare, making up a significantly lower proportion of area than in the NSG mice (Fig. 16b, 17), hCD45⁺ cells were the dominant cell population (Figs. 16c). The number of human cells (Ku80⁺) was significantly higher in efficiently humanized vs inefficiently humanized mice (Table 4).

Granulomatous inflammation in CD34⁺ hu-NSG mice

Two male and two female hu-NSG mice developed poor health before study completion and were electively euthanized, the females at 28 weeks after HSC transplantation due to severe progressive weight loss, and the males at 30 weeks. Both males were thin and exhibited clinical signs, i.e. hunched posture, rough coat

420 and reddened skin. All four mice exhibited grossly enlarged lymph nodes and spleen,
421 diffusely pale bone marrow, and a red and white mottled liver. Histological
422 examination revealed extensive granulomatous inflammatory infiltrates in these
423 tissues as well as in the kidneys (Figs. 18-24). There was no evidence of bacterial or
424 fungal organisms within the inflammatory infiltrates, as confirmed by various special
425 stains (Gram, Giemsa, periodic acid-Schiff, Grocott, and Ziehl-Neelsen).

426 ^{11,53}Granulomatous infiltrates were represented by multifocal to coalescing, partly
427 nodular aggregates of macrophages and epithelioid cells, admixed with numerous
428 lymphocytes and multinucleated giant cells (Figs. 18-24). In the infiltrates, cells were
429 often found to proliferate, which was reflected by the presence of 1-3 mitotic figures
430 per high power field. The vast majority of cells were human leukocytes (Ku80⁺ (Fig.
431 19b), hCD45⁺), with only very few intermingled murine (mCD45⁺) leukocytes.

432 Macrophages and T cells (CD3⁺) dominated in the infiltrates which also contained a
433 variable portion of B cells and a few viable neutrophils (Fig. 19c, d). Combined
434 immunohistochemistry for CD4 and CD8 antigens revealed a striking predominance
435 of CD4⁺ T cells, with only rare CD8 or double-positive cells. In the liver, lesions
436 consisted of lymphohistiocytic or granulomatous infiltrates that were mainly located in
437 periportal areas (Figs. 18, 19a) and were associated with minimal to moderate
438 deposition of fibrous connective tissue as well as scattered hemosiderin-laden
439 macrophages. Bile ducts were often embedded within the inflammatory reaction, but
440 were neither altered nor infiltrated, suggesting that they were not targeted by the
441 inflammatory cells at this stage. Bone marrow changes presented as scattered
442 nodules randomly distributed in the hematopoietic tissue (Fig. 20a) to subtotal
443 replacement of the hematopoietic cell component by, in the majority, MHC II positive
444 cells (Fig. 20b), with concurrent bone marrow necrosis and hemorrhage as well as
445 trabecular bone resorption (data not shown). Affected spleens and lymph nodes

(Figs. 21-24) showed scattered focal infiltrates or severe disruption of the architecture by the inflammatory infiltrates. When affected, kidneys exhibited only mild changes, represented by scattered granulomatous foci randomly distributed throughout the cortical interstitium. In individual cases, pancreas, ovaries, serosae, Harderian glands, nose and/or oral cavity also showed granulomatous infiltrates.

Some animals with the above-described lesions also exhibited inflammatory infiltrates in lungs and skin. In the lungs, these represented peribronchiolar and perivascular aggregates of Ku80-positive cells, which were predominantly T cells and B cells, with fewer macrophages, occasionally containing golden brown pigment, and no evident giant cells. Infiltrates occasionally extended into the bronchiolar and alveolar lumina. In the skin, minimal or mild infiltration of Ku80-positive, predominantly CD4⁺ and fewer CD8⁺ T cells and rare B cells was seen at the dermo-epidermal junction, predominantly along the follicular dermo-epidermal junction, associated with vacuolar change and occasional apoptosis in the basal follicular keratinocytes and, to a lesser extent, the basal epidermal keratinocytes.

Granulomatous inflammatory infiltrates were also observed in mice without clinical signs, with lower severity and higher incidence in males (21%; 6/29) than in females (11%; 3/28). Liver, spleen, lymph nodes, bone marrow at different locations (sternum, femur and tibia, vertebrae and frontal bones in the skull) and kidneys were most consistently affected (Table 5). Prevalence and severity of the inflammatory infiltrates was comparable across all engrafted mice, with no obvious differences between the reconstitutions from different donors; however, this could not be specifically addressed due to the low number of mice reconstituted with the same donor.

Comparison of blood and lymphoid tissues

471 The FACS analysis performed on the peripheral blood of the hu-NSG mice revealed
472 a large variability in the proportion of human leukocytes (hCD45⁺), ranging from
473 0.14% to 66.5% (Figs. 25, 26). As mentioned above, mice with more than 15%
474 hCD45⁺ cells in the blood were considered as efficiently humanized (Figs. 25, 27),
475 and below this threshold as inefficiently humanized (Figs. 26, 28).

476 Immunohistochemistry against hCD45 was performed on the lymphoid organs of a
477 random selection of efficiently and inefficiently humanized mice (each n = 8) to
478 correlate with the FACS data. As expected, this grouping of mice matched to some
479 extent with the degree of repopulation of the hemolymphatic organs, as overall the
480 percentage of human cells was significantly higher in lymph nodes, thymus and bone
481 marrow of the efficiently compared to the inefficiently humanized mice (Table 4).

482 Interestingly, there was no substantial difference in the spleen. This may be due to
483 the overall low relative extent of repopulation of this organ, which still contained a
484 significant proportion of murine hematopoietic cells; even in efficiently humanized
485 mice, the mean percentage area covered by human leukocytes (hCD45⁺) was 21.0%,
486 whereas it was 46.1% and 54.1% in thymus and lymph nodes respectively (Table 3).

487 However, looking at repopulation levels in the different organs of individual animals it
488 became obvious that there was substantial variation. The bone marrow was
489 specifically analyzed because it can be expected to be most relevant for the
490 production of cells that later appear in the blood stream. However, a mouse classified
491 as inefficiently humanized could have a proportion of human cells in the bone marrow
492 that was as high as that seen in efficiently humanized mice (Figs. 26, 28).

493 The FACS results of animals with evidence of granulomatous inflammation (n = 13)
494 were compared with those of mice without such lesions (n = 48). Interestingly,
495 animals with granulomatous inflammation were found to have significantly lower
496 proportions of human leukocytes (Table 6). In the latter, the human leukocyte

population contained significantly lower total lymphocyte proportions and B cells, but significantly higher proportions of T cells and monocytes. There were also significantly more activated T cells, activated T helper cells and activated cytotoxic T cells (Table 6) (correlation coefficient of 0.630 for CD4DR⁺ and of 0.661 for CD8DR⁺ cells, Spearman's correlation analysis).

Discussion

Data illustrating the spectrum of spontaneous and experimentally induced diseases in humanized mice are very limited, and the situation is similar for the recipient NSG immunodeficient mice. Besides, detailed characterization of the morphological aspects of repopulation at tissue level is highly desirable to allow accurate correlation with the engraftment features obtained via FACS analysis. This study aimed to characterise the morphological phenotype of NSG mice and their humanized counterpart, the CD34⁺ hu-NSG murine model, and to gather data on the most common background lesions in both types of mice. In addition, a comparative quantitative assessment was undertaken in the attempt to relate levels of human repopulation in the hemolymphatic organs of hu-NSG mice to FACS results obtained from the peripheral blood, as the latter is commonly used as a tool to determine the extent of humanization.

Full histological examination of a cohort of 48 NSG mice aged 3 to 6 months revealed a limited spectrum of background lesions, occurring with low severity. Salient changes were observed in lungs, kidneys, testes and adrenal glands and were all among those commonly encountered in other strains.^{13,17,44} In addition, there was a very low prevalence of incidental inflammatory changes, without evidence of infectious conditions. This can likely be ascribed to housing of the mice under specific

523 pathogen free conditions as in general NSG mice are prone to infections because
524 their immune system is compromised.¹⁶

525 Since the present study focused on young animals, it cannot provide data on
526 potential spontaneous neoplastic processes that might develop with age.⁴⁷

527 Interestingly though, lymphoma was found in the thoracic cavity of a 6-month-old
528 non-irradiated female NSG mouse, which could have originated from the thymus or
529 the mediastinal lymph nodes. The tumor was predominantly composed of CD3⁺,
530 CD4⁺ T cells and further characterized as a T cell lymphoblastic lymphoma.

531 Hematopoietic neoplasms are reported to occur with low prevalence in NSG mice, in
532 subjects older than 1 year,^{16,47} due to the inactivation of IL-2R γ , which plays an
533 important role in the signalling pathways for B and T cell growth.²⁶ In the present
534 case, it could be a spontaneous event that might have compensated for IL-2R γ
535 deficiency, and led to full manifestation of the NOD-scid background phenotype,
536 which has been reported to frequently develop lymphoma.⁴¹ Lymphoma, especially
537 thymic lymphoma might also occur secondarily to irradiation, which is used to deplete
538 mouse hematopoietic cells prior to human cell engraftment, or insertional
539 mutagenesis resulting from gene editing therapeutic products. Hence, it is crucial to
540 report on the occurrence of such tumors in untreated NSG mice at an age when they
541 are used in transplantation experiments, to build an accurate historical database.

542 All NSG mice in the present study showed poorly developed lymphoid organs,
543 lacking the typical lymphoid tissue architecture. This has previously been reported as
544 a feature in the lymphoid organs of several immunodeficient murine lines, including
545 NSG mice, whose genetic manipulation leads to severe impairment of immune
546 functions.^{7,47,49,52} However, we observed small or moderately sized periaarteriolar
547 clusters of mCD45⁺ cells in the spleen of numerous NSG mice, a feature that has to
548 our knowledge not been reported yet. Cells in these clusters did not express more

specific lymphocyte or macrophage markers, so further work is needed to assess their exact nature and whether they represent early lymphoid precursors, dendritic or myeloid subsets. According to the experience of the authors, these aggregates can complicate the histologic interpretation of NSG mice engrafted with human hematopoietic cells or administered cell-based therapy products, which might have morphological features similar to these native cells in HE-stained sections. Another interesting observation was that, like the bone marrow in *scid* and other immunodeficient mouse lines, the bone marrow of NSG mice did not show major histological abnormalities in the hematopoietic cell component.¹⁴

The comprehensive histological screening of hu-NSG mice, i.e. NSG mice engrafted with human CD34⁺ HSC, revealed a spectrum of spontaneous lesions similar to that observed in naïve NSG mice. However, the mice additionally exhibited changes that can be ascribed to either the preconditioning irradiation and/or the engraftment of human hematopoietic cells.

Among the lesions potentially related to perinatal total body irradiation, to which the *scid* mutation of NSG mice renders them particularly sensitive,⁵ were nephropathy, ovarian atrophy and ocular changes. All three are well-known complications of radiation exposure in humans.^{3,12} Radiation nephropathy has also been described in different preclinical species including mice.¹² In both humans and laboratory animals it represents a late onset, adverse event following external beam irradiation or radionuclide therapy, characterized by concurrent injury to glomerular and tubular compartments.^{12,40} In the present study it was observed with low frequency and severity, which suggests an early stage of the disease in the still-young hu-NSG mice. At this early stage, radiation-induced lesions can be hard to differentiate from tubular basophilia and the early changes that can occur in the context of chronic

574 progressive nephropathy, a common degenerative spontaneous disease in the
575 kidneys of mice and rats.¹⁷

576 So far, both ovarian atrophy and retinal changes have only been sporadically
577 reported as radiation-induced alterations in animal models, and the present report is
578 the first of such lesions in hu-NSG mice undergoing perinatal preconditioning.

579 Interestingly, both types of changes occurred with high prevalence and severity,
580 indicating a high sensitivity of ovaries and retina of these mice to irradiation. It is
581 known that the germline cells in the ovary are highly susceptible to radiation damage
582 and that accelerated reproductive aging can occur when the follicle pool, which is
583 finite and non-renewable, is damaged due to irradiation.¹ From the present findings it
584 could be speculated that radiation-induced damage of the female germ cells at an
585 early prepubertal stage might cause loss of ovarian reserve, which then manifests as
586 atrophy of the gonads and lack of cyclical changes in uterus and vagina.

587 Interestingly, there were no substantial microscopic changes in the testes of hu-NSG
588 mice, suggesting that the irradiation procedure did not affect the male germline. This
589 difference might be due to different radiation exposure or reduced sensitivity of the
590 male gonadal tissues in the postnatal period, as previously reported.¹⁵

591 Radiation retinopathy in humans encompasses a number of retinal changes following
592 exposure to radiation from any source, typically external beam radiation exposure in
593 patients affected by tumors of the nasopharynx, sinus or orbita.³ In animal models,
594 complications of ocular radiation have been reported as rare, most frequently
595 manifesting as cataracts, which also occurred in this study with low prevalence and
596 low severity.⁴³ The retinal lesions observed in our mouse cohort suggest a perinatal
597 arrest of the retinal development, allowing only the neuroblastic layer and the
598 ganglion cell layer to be identified.⁵⁹ To our knowledge, these retinal lesions have not
599 been previously reported in mice that have undergone total body irradiation.

Extensive photoreceptor loss and impaired retinal development in the hu-NSG mice might therefore be linked to radiation exposure in the perinatal period, when cell proliferation is still ongoing in the retina as part of the postnatal development process. Nonetheless, a more thorough investigation of the retinal changes was beyond the scope of the present study, as it would require dedicated long-term studies with multiple endpoints and multiple radiation quantities. Notably though, researchers should be aware of potential impaired vision resulting from the retinal lesions. Impaired retinal development affects predominantly the outer layers, hence resembling outer retinal atrophy, from which it needs to be differentiated. The latter is characterized by loss of photoreceptors and is caused by a number of factors, including aging and phototoxicity.⁴²

The changes that can be ascribed to the engraftment of human hematopoietic cells are represented by granulomatous inflammatory infiltrates of almost exclusively human origin that were found in multiple organs of around 20% of hu-NSG mice. The absence of microorganisms and foreign material and the dominance of macrophages and CD4⁺ T cells suggest either an uncontrolled proliferation of activated human immune cells and/or an underlying human-anti-mouse immunopathological process. Granulomatous infiltrates containing hemosiderin-laden macrophages are reminiscent of post-transplant hemophagocytic lymphohistiocytosis (HLH), an hyperinflammatory condition driven by hypercytokinemia and triggered, for example, by transplantation of HSC.⁴⁶ The disease has been reproduced in perforin-deficient mice infected with lymphocytic choriomeningitis virus²⁷ and in humanized mice following experimental infection with EBV.⁴⁸ More recently, it has also been described in NSG-SGM3 mice without human thymus, engrafted with human CD34⁺ fetal liver cells.⁶³ The infiltrates in these mice were similar to the lymphohistiocytic infiltrates observed in hu-NSG mice in our study and were not present in NSG mice. However,

in general, the inflammatory infiltrates in CD34+ HSC humanized NSG mice as in our study ~~are characterized by less prominent hemophagocytosis exhibit only occasional hemosiderin-laden macrophages~~ and, in the lungs, have a predominantly lymphocytic rather than histiocytic/granulomatous character. In the liver, inflammatory foci were predominantly present in portal areas, but seemed not to target the biliary ducts; the latter is a striking feature of GvHD in humans. To date, a number of studies have reported multiorgan infiltrates of lymphocytes and macrophages, occasionally with epithelioid macrophages and giant cells, as a manifestation of GvHD in humanized mice,^{11,18,28,34,53} and report GvHD as a major cause of morbidity in studies employing humanized mice.^{21,28} Considering that Yoshihara and co-authors consider lymphohistiocytic infiltrates with a prominent hemophagocytic component as indicative of HLH rather than GvHD it is also possible that both conditions manifest concurrently in the same model. This seems likely in our murine model, where the inflammatory processes observed in the skin of a few mice, i.e. an interface dermatitis with vacuolation and apoptosis of keratinocytes in the basal layer of hair follicles, closely resemble the typical manifestation of chronic GvHD in human patients, while the multisystemic granulomatous infiltration would rather suggest an uncontrolled proliferation of human macrophages driven by an excess in cytokines, as in HLH.^{27,46} In the absence of additional evidence pointing toward one entity or the other, we feel that other methodological approaches, such as T cell receptor repertoire analysis and quantification of plasma and tissue cytokine levels are needed to provide more insight into the exact nature and pathogenesis of these inflammatory lesions.^{11,21,51}

Since mice affected by granulomatous inflammation do not reach the experimental end-point they are often excluded from the analysis. Thus, the frequency of the respective pathological changes, whose underlying cause is ascribed to GvHD or

HLH, is rarely reported.³ In the present study, thirteen mice showed weight reduction or clinical signs and all but one of them exhibited granulomatous inflammation, with more males found to be affected (21%) than females (11%). These data indicate that monitoring of weight loss and clinical signs can identify the majority of mice with these specific pathological changes. Still, some mice with only few and mild lesions that can only be detected by histological examination may not be identified based on clinical signs, yet these may show an aberrant immunological response of the engrafted human cells in different types of experiments. It is important to highlight though that the prevalence and features of granulomatous inflammation reported here might solely apply to the model employed in our study, as there is growing evidence that the incidence and severity of inflammatory lesions varies extensively across experiments depending on the source, number and manipulation of human donor cells employed and the features of the recipient host system (e.g. strain susceptibility, environmental features and preconditioning protocols involving irradiation or chemotherapy).^{20,36}

In the present study, the *in situ* detection of human and murine cells in the hemolymphatic tissues provided information on the extent and distribution of homing of graft and host leukocytes after humanization with CD34⁺ HSC. We observed that the mouse component (mCD45⁺ cells) generally decreased with humanization of the animal, even though the difference was not statistically significant. This phenomenon cannot be explained without further studies employing larger numbers of animals. It could simply be a consequence of irradiation; alternatively, it is possible that the introduction of human cells leads to a reduced proliferation of the murine leukocytes. Both FACS data and the image analysis of tissue sections of hemolymphatic organs suggested that the extent of hCD45⁺ repopulation was highly variable among the engrafted animals. The reason for this is not clear, but pre-treatment, injection route,

678 and source of HSCs will inevitably have an impact on the inter- and intra-
679 experimental variability of engraftment. This makes comparisons across different
680 models difficult, even when experimental conditions vary only slightly. Human cells
681 showed a variable distribution in the different organs. In the spleen, hCD45⁺ cells
682 formed aggregates reminiscent of the white pulp of immunocompetent mice, despite
683 the absence of discernible PALS and lymphoid follicle organisation. The thymus of
684 hu-NSG mice was variably repopulated by human T cells, providing further evidence
685 of some functional homing of the lymphocytes; however, the typical architecture was
686 not observed. In the lymph nodes, however, there was no evidence of a cell type-
687 specific arrangement. It has previously been suggested that the genetic background
688 of the mice is responsible for the lack of the typical architecture in the lymphoid
689 organs, as γ_c deficiency compromises IL-7-dependent lymphoid tissue inducer cell
690 development.³³ The architecture is crucial for the proper functionality of the immune
691 system,³⁹ and it has been suggested that the poorly organized lymphoid organs are a
692 limiting factor in the humoral immune response of humanized mice.⁶¹ Repopulation of
693 the bone marrow seems to be less complicated; in - bone marrows free of
694 inflammatory lesions, all cell types appeared to home effectively.

695 The present study also investigated the correlation between the pattern and extent of
696 reconstitution in the lymphoid organs by human leukocytes and the results of the
697 FACS analysis on peripheral blood. The FACS analysis revealed a high variability in
698 reconstitution between different animals, and similarly the actual distribution of
699 hCD45⁺ in the lymphoid organs of an individual can be quite variable. Upon pairing
700 the obtained FACS data of the reconstitution 3 to 6 months after human HSC
701 injection with the morphological analysis of the lymphoid organs it became evident
702 that a high reconstitution based on analysis of blood does not necessarily correlate
703 with a high repopulation at the tissue level. In the efficiently humanized mice there

was no significant correlation between the level of circulating hCD45⁺ cells and the number of hCD45⁺ cells in the organs, whereas a significant correlation was seen in the inefficiently humanized animals. This significance may be due to the low hCD45⁺ cell levels in all the compartments and thus a lower variability.

In the animals affected by granulomatous infiltrates the proportion of human leukocytes and lymphocytes in the blood were significantly lower compared to mice that did not exhibit evidence of such inflammatory changes. This might result from migration of human leukocytes from the blood stream to the sites of injury, similarly to what occurs in infections and sepsis,⁵⁵ and by compromised hematopoietic function due to granulomatous lesions in the bone marrow, as was visible in the histological evaluation of some of the animals. However, compared to the cohort not affected by granulomatous inflammation, those affected by this process had a significantly higher proportion of T cells in the blood including higher numbers of activated T cells, activated T helper cells and activated cytotoxic T cells. The increased numbers of T cells fit with the central role of effector graft donor T cells in driving these post-transplant pathological processes.^{10,36} Moreover, the granulomatous lesions in the bone marrow of affected animals were dominated by MHC II-positive cells, and also activated T cells are known to express this surface antigen.³⁰ This hypothesis is supported by a study that shows an increase in the proportion and extent of fluctuation of CD3⁺CD4⁺CD8 β ⁺ T cells.¹⁰

Identification of an increase in T cells, primarily activated helper T cells in the FACS data might help to spot individual mice affected by subclinical inflammatory lesions, which could then be confirmed via the histological examination of typically affected organs such as the bone marrow, liver and kidneys.

Acknowledgements

The authors wish to thank the technical staff of the Histology Laboratory, Laboratory for Animal Model Pathology, Institute of Veterinary Pathology, Vetsuisse Faculty, University of Zurich, for excellent technical support.

CM is supported by Cancer Research Switzerland (KFS-4091-02-2017), KFSP-Precision^{MS} of the University of Zurich, the Vontobel Foundation, the Baugarten Foundation, the Sobek Foundation, the Swiss Vaccine Research Institute, Roche, ReiThera and the Swiss National Science Foundation (310030B_182827 and CRSII5_180323).

References

- 1 Adriaens I, Smitz J, Jacquet P. The current knowledge on radiosensitivity of ovarian follicle development stages. *Hum Reprod Update*. 2009;3;359–377.
- 2 Antsiferova O, Müller A, Rämer PC, et al. Adoptive transfer of EBV specific CD8+ T cell clones can transiently control EBV infection in humanized mice. *PLoS Pathog*. 2014;8;e1004333.
- 3 Bawankar P, Barman M, Bhattacharjee H, Soibam R, Paulbuddhe V. Radiation retinopathy after external beam irradiation for nasopharyngeal carcinoma: A case report and review of the literature. *Practical Radiation Oncology*. 2018;6;366–368.
- 4 Borges HL, Chao C, Xu Y, Linden R, Wang JYJ. Radiation-induced apoptosis in developing mouse retina exhibits dose-dependent requirement for ATM phosphorylation of p53. *Cell Death and Differentiation*. 2004;5;494.

- 754 5 Bosma MJ, Carroll AM. The SCID mouse mutant: definition, characterization,
755 and potential uses. *Annu Rev Immunol*. 1991;323–350.
- 756 6 Braga-Tanaka I, Tanaka S, Kohda A, et al. Experimental studies on the
757 biological effects of chronic low dose-rate radiation exposure in mice: overview
758 of the studies at the Institute for Environmental Sciences. *Int J Radiat Biol*.
759 2018;5;423–433.
- 760 7 Brehm MA, Cuthbert A, Yang C, et al. Parameters for establishing humanized
761 mouse models to study human immunity: analysis of human hematopoietic stem
762 cell engraftment in three immunodeficient strains of mice bearing the
763 IL2rgamma(null) mutation. *Clin Immunol*. 2010;1;84–98.
- 764 8 Brehm MA, Shultz LD, Luban J, Greiner DL. Overcoming current limitations in
765 humanized mouse research. *J Infect Dis*. 2013;S125-30.
- 766 9 Brehm MA, Wiles MV, Greiner DL, Shultz LD. Generation of improved
767 humanized mouse models for human infectious diseases. *J Immunol Methods*.
768 2014;3–17.
- 769 10 Brinkman RR, Gasparetto M, Lee S-JJ, et al. High-content flow cytometry and
770 temporal data analysis for defining a cellular signature of graft-versus-host
771 disease. *Biol Blood Marrow Transplant*. 2007;6;691–700.
- 772 11 Chandra S, Cristofori P, Fonck C, O'Neill CA. Ex Vivo Gene Therapy: Graft-
773 versus-host Disease (GVHD) in NSG™ (NOD.Cg-Prkdcscid Il2rgtm1Wjl/SzJ)
774 Mice Transplanted with CD34+ Human Hematopoietic Stem Cells. *Toxicol*
775 *Pathol*. 2019;192623319844484.
- 776 12 Cohen EP, Robbins MEC. Radiation nephropathy. *Semin Nephrol*. 2003;5;486–
777 499.

- 778 13 Creasy D, Bube A, Rijk E de, et al. Proliferative and nonproliferative lesions of
779 the rat and mouse male reproductive system. *Toxicol Pathol.* 2012;6 Suppl;40S-
780 121S.
- 781 14 Custer RP, Bosma GC, Bosma MJ. Severe combined immunodeficiency (SCID)
782 in the mouse. Pathology, reconstitution, neoplasms. *Am J Pathol.* 1985;3;464–
783 477.
- 784 15 Forand A, Messiaen S, Habert R, Bernardino-Sgherri J. Exposure of the mouse
785 perinatal testis to radiation leads to hypospermia at sexual maturity.
786 *Reproduction.* 2009;3;487–495.
- 787 16 Foreman O, Kavirayani AM, Griffey SM, Reader R, Shultz LD. Opportunistic
788 bacterial infections in breeding colonies of the NSG mouse strain. *Vet Pathol.*
789 2011;2;495–499.
- 790 17 Frazier KS, Seely JC, Hard GC, et al. Proliferative and nonproliferative lesions of
791 the rat and mouse urinary system. *Toxicol Pathol.* 2012;4 Suppl;14S-86S.
- 792 18 Fujii H, Luo Z-J, Kim HJ, et al. Humanized Chronic Graft-versus-Host Disease in
793 NOD-SCID $\text{il2ry}^{-/-}$ (NSG) Mice with G-CSF-Mobilized Peripheral Blood
794 Mononuclear Cells following Cyclophosphamide and Total Body Irradiation.
795 *PLoS ONE.* 2015;7;e0133216.
- 796 19 Gille C, Orlikowsky TW, Spring B, et al. Monocytes derived from humanized
797 neonatal NOD/SCID/IL2R γ (null) mice are phenotypically immature and exhibit
798 functional impairments. *Hum Immunol.* 2012;4;346–354.
- 799 20 Gorin N-C, Piantadosi S, Stull M, Bonte H, Wingard JR, Civin C. Increased risk
800 of lethal graft-versus-host disease-like syndrome after transplantation into
801 NOD/SCID mice of human mobilized peripheral blood stem cells, as compared
802 to bone marrow or cord blood. *J Hematother Stem Cell Res.* 2002;2;277–292.

- 803 21 Greenblatt MB, Vrbanac V, Vbranac V, et al. Graft versus host disease in the
804 bone marrow, liver and thymus humanized mouse model. *PLoS ONE*.
805 2012;9:e44664.
- 806 22 Greiner DL, Hesselton RA, Shultz LD. SCID Mouse models of human stem cell
807 engraftment. *Stem Cells*. 1998;3;166–177.
- 808 23 Ishikawa F, Yasukawa M, Lyons B, et al. Development of functional human
809 blood and immune systems in NOD/SCID/IL2 receptor γ chainnull mice. *Blood*.
810 2005;5;1565–1573.
- 811 24 Ito M, Hiramatsu H, Kobayashi K, et al. NOD/SCID/ γ chainnull mouse: an
812 excellent recipient mouse model for engraftment of human cells. *Blood*.
813 2002;9;3175–3182.
- 814 25 Ito M, Kobayashi K, Nakahata T. NOD/Shi-scid IL2 γ chainnull (NOG) mice
815 more appropriate for humanized mouse models. *Curr Top Microbiol Immunol*.
816 2008;53–76.
- 817 26 Ito R, Takahashi T, Katano I, Ito M. Current advances in humanized mouse
818 models. *Cell Mol Immunol*. 2012;3;208–214.
- 819 27 Jordan MB, Hildeman D, Kappler J, Marrack P. An animal model of
820 hemophagocytic lymphohistiocytosis (HLH): CD8⁺ T cells and interferon gamma
821 are essential for the disorder. *Blood*. 2004;3;735–743.
- 822 28 King MA, Covassin L, Brehm MA, et al. Human peripheral blood leucocyte non-
823 obese diabetic-severe combined immunodeficiency interleukin-2 receptor
824 gamma chain gene mouse model of xenogeneic graft-versus-host-like disease
825 and the role of host major histocompatibility complex. *Clin Exp Immunol*.
826 2009;1;104–118.

- 827 29 Kobozev I, Jones-Hall Y, Valentine JF, Webb CR, Furr KL, Grisham MB. Use of
828 Humanized Mice to Study the Pathogenesis of Autoimmune and Inflammatory
829 Diseases. *Inflamm Bowel Dis*. 2015;7;1652–1673.
- 830 30 Lal G, Shaila MS, Nayak R. Activated mouse T-cells synthesize MHC class II,
831 process, and present morbillivirus nucleocapsid protein to primed T-cells. *Cell*
832 *Immunol*. 2005;2;133–145.
- 833 31 Lan P, Tonomura N, Shimizu A, Wang S, Yang Y-G. Reconstitution of a
834 functional human immune system in immunodeficient mice through combined
835 human fetal thymus/liver and CD34+ cell transplantation. *Blood*. 2006;2;487–
836 492.
- 837 32 Lang J, Kelly M, Freed BM, et al. Studies of lymphocyte reconstitution in a
838 humanized mouse model reveal a requirement of T cells for human B cell
839 maturation. *J Immunol*. 2013;5;2090–2101.
- 840 33 Li Y, Masse-Ranson G, Garcia Z, et al. A human immune system mouse model
841 with robust lymph node development. *Nat Methods*. 2018;8;623–630.
- 842 34 Lockridge JL, Zhou Y, Becker YA, et al. Mice engrafted with human fetal thymic
843 tissue and hematopoietic stem cells develop pathology resembling chronic graft-
844 versus-host disease. *Biol Blood Marrow Transplant*. 2013;9;1310–1322.
- 845 35 Lysenko V, McHugh D, Behrmann L, et al. Humanised mouse models for
846 haematopoiesis and infectious diseases. *Swiss Med Wkly*. 2017;w14516.
- 847 36 MacDonald KPA, Hill GR, Blazar BR. Chronic graft-versus-host disease:
848 biological insights from preclinical and clinical studies. *Blood*. 2017;1;13–21.
- 849 37 Mähler Convenor M, Berard M, Feinstein R, et al. FELASA recommendations for
850 the health monitoring of mouse, rat, hamster, guinea pig and rabbit colonies in
851 breeding and experimental units. *Lab Anim*. 2014;3;178–192.

- 852 38 Morse HC, Anver MR, Fredrickson TN, et al. Bethesda proposals for
853 classification of lymphoid neoplasms in mice. *Blood*. 2002;1;246–258.
- 854 39 Pearson T, Shultz LD, Miller D, et al. Non-obese diabetic-recombination
855 activating gene-1 (NOD-Rag1 null) interleukin (IL)-2 receptor common gamma
856 chain (IL2r gamma null) null mice: a radioresistant model for human
857 lymphohaematopoietic engraftment. *Clin Exp Immunol*. 2008;2;270–284.
- 858 40 Pellegrini G, Siwowska K, Haller S, et al. A short-term biological indicator for
859 long-term kidney damage after radionuclide therapy in mice. *Pharmaceuticals*
860 *(Basel)*. 2017;2.
- 861 41 Prochazka M, Gaskins HR, Shultz LD, Leiter EH. The nonobese diabetic scid
862 mouse: model for spontaneous thymomagenesis associated with
863 immunodeficiency. *Proc Natl Acad Sci U S A*. 1992;8;3290–3294.
- 864 42 Ramos MF, Baker J, Atzpodien E-A, et al. Nonproliferative and proliferative
865 lesions of the rat and mouse special sense organs (ocular [eye and glands],
866 olfactory and otic). *J Toxicol Pathol*. 2018;3 Suppl;97S-214S.
- 867 43 Ramos MS, Echegaray JJ, Kuhn-Asif Dacvo S, et al. Animal models of radiation
868 retinopathy - From teletherapy to brachytherapy. *Exp Eye Res*. 2019.
- 869 44 Renne R, Brix A, Harkema J, et al. Proliferative and nonproliferative lesions of
870 the rat and mouse respiratory tract. *Toxicol Pathol*. 2009;7 Suppl;5S-73S.
- 871 45 Rongvaux A, Willinger T, Martinek J, et al. Development and function of human
872 innate immune cells in a humanized mouse model. *Nat Biotechnol*. 2014;4;364–
873 372.
- 874 46 Sandler RD, Carter S, Kaur H, Francis S, Tattersall RS, Snowden JA.
875 Haemophagocytic lymphohistiocytosis (HLH) following allogeneic
876 haematopoietic stem cell transplantation (HSCT)-time to reappraise with modern
877 diagnostic and treatment strategies? *Bone Marrow Transplant*. 2020;2;307–316.

- 878 47 Santagostino SF, Arbona RJR, Nashat MA, White JR, Monette S. Pathology of
879 aging in NOD scid gamma female mice. *Vet Pathol.* 2017;5;855–869.
- 880 48 Sato K, Misawa N, Nie C, et al. A novel animal model of Epstein-Barr virus-
881 associated hemophagocytic lymphohistiocytosis in humanized mice. *Blood.*
882 2011;21;5663–5673.
- 883 49 Seymour R, Sundberg JP, Hogenesch H. Abnormal lymphoid organ
884 development in immunodeficient mutant mice. *Vet Pathol.* 2006;4;401–423.
- 885 50 Shackelford C, Long G, Wolf J, Okerberg C, Herbert R. Qualitative and
886 quantitative analysis of nonneoplastic lesions in toxicology studies. *Toxicol*
887 *Pathol.* 2002;1;93–96.
- 888 51 Shultz LD, Brehm MA, Garcia-Martinez JV, Greiner DL. Humanized mice for
889 immune system investigation: progress, promise and challenges. *Nat Rev*
890 *Immunol.* 2012;11;786–798.
- 891 52 Shultz LD, Lyons BL, Burzenski LM, et al. Human lymphoid and myeloid cell
892 development in NOD/LtSz-scid IL2R null mice engrafted with mobilized human
893 hemopoietic stem cells. *J Immunol.* 2005;10;6477–6489.
- 894 53 Sonntag K, Eckert F, Welker C, et al. Chronic graft-versus-host-disease in
895 CD34(+)-humanized NSG mice is associated with human susceptibility HLA
896 haplotypes for autoimmune disease. *J Autoimmun.* 2015;55–66.
- 897 54 Strowig T, Chijioke O, Carrega P, et al. Human NK cells of mice with
898 reconstituted human immune system components require preactivation to
899 acquire functional competence. *Blood.* 2010;20;4158–4167.
- 900 55 Tanaka J, Sato T, Jones RT, Trump BF, Cowley RA. The pathophysiology of
901 septic shock: responses to different doses of live *Escherichia coli* injection in
902 rats. *Adv Shock Res.* 1983;101–114.

- 56 Tanaka S, Saito Y, Kunisawa J, et al. Development of mature and functional human myeloid subsets in hematopoietic stem cell-engrafted NOD/SCID/IL2ryKO mice. *J Immunol.* 2012;12;6145–6155.
- 57 Theodorides APA, Rongvaux A, Fritsch K, Flavell RA, Manz MG. Humanized hemato-lymphoid system mice. *Haematologica.* 2016;1;5–19.
- 58 Unanue ER. Antigen presentation in the autoimmune diabetes of the NOD mouse. *Annu Rev Immunol.* 2014;579–608.
- 59 van Cruchten S, Vrolyk V, Perron Lepage M-F, et al. Pre- and postnatal development of the eye: a species comparison. *Birth Defects Res.* 2017;19;1540–1567.
- 60 Vuyyuru R, Patton J, Manser T. Human immune system mice: current potential and limitations for translational research on human antibody responses. *Immunol Res.* 2011;2-3;257–266.
- 61 Walsh NC, Kenney LL, Jangalwe S, et al. Humanized mouse models of clinical disease. *Annu Rev Pathol.* 2017;187–215.
- 62 Yahata T, Ando K, Nakamura Y, et al. Functional human T lymphocyte development from cord blood CD34+ cells in nonobese diabetic/Shi-scid, IL-2 receptor null mice. *J Immunol.* 2002;1;204–209.
- 63 Yoshihara S, Li Y, Xia J, Danzl N, Sykes M, Yang Y-G. Posttransplant hemophagocytic lymphohistiocytosis driven by myeloid cytokines and vicious cycles of T-cell and macrophage activation in humanized mice. *Front Immunol.* 2019;186.
- 64 Zhang B, Duan Z, Zhao Y. Mouse models with human immunity and their application in biomedical research. *J Cell Mol Med.* 2008;6;1043–1058.

Figure legends

Figures 1-3. Radiation exposure (one-time irradiation with 1Gy at the age of 1-6 days), hu-NSG mouse. Hematoxylin and eosin. **Figure 1.** Kidney. Radiation nephropathy. Cortical tubules are collapsed (arrows in main image and top inset). Inset bottom: There is deposition of proteinaceous material and reduced number of capillaries in a glomerulus (arrowhead). **Figure 2.** Eye. Most structures of the retina cannot be identified. There appears to be an irregular ganglion cell layer (GCL) and a defined neuroblastic layer (NBL) of up to six cell layers. **Figure 3.** Ovary. The ovary is small and devoid of follicles and corpora lutea.

Figures 4-7. Spleen. **Figure 4.** NSG mouse. **a.** There are no distinct white pulp structures. Occasional aggregates of round cells form structures reminiscent of periarteriolar lymphoid sheaths (PALS) (arrows). The red pulp is cell-rich, mainly due to extramedullary hematopoiesis. Inset: PALS-like structure (arrowhead: artery). Hematoxylin and eosin (HE). **b.** The PALS-like structures are comprised of mCD45⁺ cells that aggregate around a splenic arteriole (arrowhead). Numerous mCD45⁺ cells are also randomly distributed in the red pulp. Immunohistochemistry, hemalaun counterstain. **Figure 5.** hu-NSG mouse. **a.** The white pulp is prominent, with large aggregates of lymphoid cells clustering around arterioles (arrowhead), consistent with PALS. The red pulp is cell-rich, with abundant extramedullary hematopoiesis. HE. **b.** Murine leukocytes (mCD45⁺) are rare (arrowheads). Inset: Higher magnification of mCD45⁺ cells (arrowheads). Immunohistochemistry, hemalaun counterstain. **c.** Human leukocytes (hCD45⁺) form the PALS-like aggregates and are also distributed in moderate number throughout the red pulp (hCD45-positive cell fraction area of 13.4%). Immunohistochemistry, hemalaun counterstain. **Figure 6.** Boxplot presenting the area in the spleen of NSG and hu-NSG mice covered by mCD45⁺ cells (mCD45

positive cell fraction area in %). There is a trend toward a lower percentage of mCD45⁺ cells in hu-NSG mice, however, the difference is not statistically significant ($p = 0.148$). **Figure 7.** hu-NSG mouse. **a.** The PALS-like structures around the arteries are mainly comprised of T cells (CD3⁺). **b.** B cells (CD20⁺) arrange around the PALS-like structures, without forming clear follicles. Immunohistochemistry, hemalaun counterstain.

Figures 8-10. Lymph nodes. **Figure 8.** Mesenteric lymph node, NSG mouse. **a.** The lymph node is very small. The inset shows that it is mainly represented by a meshwork of fibrous tissue (reticular stroma), with low numbers of embedded leukocytes (arrowheads). Hematoxylin and eosin (HE). **b.** The lymph node contains only few mCD45⁺ leukocytes. Immunohistochemistry, hemalaun counterstain. **Figure 9.** Mesenteric lymph node, hu-NSG mouse (well repopulated; hCD45-positive cell fraction area of 43.2%). **a.** The lymph node exhibits high cellularity, although no clear follicular and paracortical structures are identified. HE. **b, c.** The repopulating cells are B cells (b, CD20⁺) and T cells (c, CD3⁺) that seem to cluster to some extent but do not form follicles or T cell zones. **d.** Almost all cells are hCD45-positive. Immunohistochemistry, hemalaun counterstain. **Figure 10.** Boxplot presenting the area in the lymph nodes of NSG and hu-NSG mice covered by mCD45⁺ cells (mCD45 positive cell fraction area in %). There is a trend toward a lower percentage of mCD45⁺ cells in hu-NSG mice, however, this is not statistically significant ($p = 0.059$).

Figures 11-14. Thymus. **Figures 11, 12.** NSG mouse. **Figure 11.** Hypoplastic thymus without defined cortex and medulla, devoid of lymphocytes and with a large cyst (*). Hematoxylin and eosin (HE). **Figure 12.** Leukocytes (mCD45⁺) are found in

low numbers and randomly distributed (arrowhead). Immunohistochemistry, hemalaun counterstain. **Figure 13.** hu-NSG mouse. **a.** Cortex and medulla cannot be identified, but there is a moderate cellularity with numerous disseminated lymphoid cells. HE. **b.** Murine leukocytes (mCD45⁺) are disseminated in low numbers. **c.** The vast majority of the lymphoid cells are hCD45⁺ human leukocytes, confirming repopulation (hCD45 positive cell fraction area of 42.6%). Immunohistochemistry, hemalaun counterstain. **Figure 14.** Boxplot presenting the area in the thymus of NSG and hu-NSG mice covered by mCD45⁺ cells (mCD45 positive cell fraction area in %). There is no significant difference in the percentage of mCD45⁺ cells between the two groups of mice ($p = 0.533$).

Figures 15-17. Femoral bone marrow. **Figure 15.** NSG mouse. **a.** The bone marrow is cell-rich; all hematopoietic cells are represented. Hematoxylin and eosin (HE). **b.** There are abundant mCD45⁺ leukocytes. Immunohistochemistry, hemalaun counterstain. **Figure 16.** hu-NSG mouse. **a.** The bone marrow is highly cellular; all hematopoietic cell lineages are represented. HE. **b.** The number of mCD45⁺ cells is low, positive cells are often apoptotic (arrowheads, also in inset). **c.** The majority of cells are hCD45-positive. Immunohistochemistry, hemalaun counterstain. **Figure 17.** Boxplot presenting the area in the bone marrow of NSG and hu-NSG mice covered by mCD45⁺ cells (mCD45 cell fraction area in %). A significantly ($p = 0.006$) lower percentage of mCD45⁺ cells is present in hu-NSG mice.

Figures 18-24. Granulomatous inflammation, hu-NSG mouse. **Figure 18.** Liver. There are multifocal inflammatory infiltrates, mainly arranged around portal areas. *, portal vein. Hematoxylin and eosin (HE). **Figure 19.** Liver. Cells in the focal infiltrates predominantly have the morphology of macrophages and lymphocytes (a, HE) and

almost all are Ku80-positive (b), confirming their human origin. These cells include numerous T cells (c, CD3⁺) and fewer B cells (d, CD20⁺). Immunohistochemistry, hemalaun counterstain. **Figure 20.** Bone marrow. **a.** Within the hematopoietic tissue are variably sized aggregates of larger mononuclear cells (arrows). HE. **b.** The majority of cells in such focal aggregates express MHC II, suggesting that there are abundant macrophages and activated lymphocytes. Immunohistochemistry, hemalaun counterstain. **Figures 21, 22.** Spleen. The red pulp is widely replaced by large granulomatous infiltrates (Fig. 21, arrows) including epithelioid cells (Fig. 22, arrowhead) and multinucleated cells (Fig. 22, arrow). HE. **Figures 23, 24.** Cervical lymph node. The normal architecture is widely replaced by granulomatous infiltrates (*). HE.

Figures 25-28. Comparison of efficiently humanized mice (hu-NSG(e), Figures 25 and 27) and inefficiently humanized mice (hu-NSG(i), Figures 26 and 28). **Figures 25, 26.** Proportion of human cells in the blood (hCD45⁺, FACS) and lymphoid organs (hCD45⁺, immunohistochemistry). Each symbol and line represents one individual. Note the large variability among the different individuals but also among different organs of a single individual. Grouping of the mice followed FACS analysis (cut off 15% hCD45). Lymph node values include the average of all detected lymph nodes in each animal (axillary, cervical and mesenteric). Animals with granulomatous inflammatory infiltrates are marked with an asterisk. Only organs without lesions were evaluated. **Figures 27, 28.** Proportion of human cells in the blood (hCD45⁺, FACS) and bone marrow (Ku80⁺, immunohistochemistry). Each symbol and line represents one individual. Note the large variability among the different individuals but also among different organs of a single individual, especially in the group of hu-NSG(i)

1031 mice. Animals with granulomatous inflammatory processes are marked with an
1032 asterisk in Figures 25 and 26.
1033
1034 Supplemental figures
1035 **Figures S1, 2.** T cell lymphoblastic lymphoma, thoracic cavity, NSG mouse, 6
1036 months, female. **Figure S1.** Thoracic mass composed of a monomorphic neoplastic
1037 cell population that also infiltrates the adjacent mediastinal adipose tissue. HE stain.
1038 **Figure S2. a.** Neoplastic cells are arranged in tightly packed sheets and display
1039 scant amphophilic cytoplasm, round nuclei, and moderate anisocytosis. There are
1040 several mitotic (arrows) and apoptotic (arrowheads) cells. HE stain. **b.** The vast
1041 majority of neoplastic cells express the pan T cell marker CD3. **c.** Neoplastic cells are
1042 also CD4 positive (pink reaction along the cell border), but CD8 negative (no cells
1043 with blue reaction along the cell border). Immunohistochemistry, hemalaun
1044 counterstain.
1045