



Year: 2020

Hippocampal Shape Is Associated with Memory Deficits in Temporal Lobe Epilepsy

Postma, Tjardo S ; Cury, Claire ; Baxendale, Sallie ; Thompson, Pamela J ; Cano-López, Irene ; de Tisi, Jane ; Burdett, Jane L ; Sidhu, Meneka K ; Caciagli, Lorenzo ; Winston, Gavin P ; Vos, Sjoerd B ; Thom, Maria ; Duncan, John S ; Koepp, Matthias J ; Galovic, Marian

Abstract: OBJECTIVE Cognitive problems, especially disturbances in episodic memory, and hippocampal sclerosis are common in temporal lobe epilepsy (TLE), but little is known about the relationship of hippocampal morphology with memory. We aimed to relate hippocampal surface-shape patterns to verbal and visual learning. METHODS We analyzed hippocampal surface shapes on high-resolution magnetic resonance images and the Adult Memory and Information Processing Battery in 145 unilateral refractory TLE patients undergoing epilepsy surgery, a validation set of 55 unilateral refractory TLE patients, and 39 age- and sex-matched healthy volunteers. RESULTS Both left TLE (LTLE) and right TLE (RTLE) patients had lower verbal (LTLE 44 ± 11 ; RTLE 45 ± 10) and visual learning (LTLE 34 ± 8 , RTLE 30 ± 8) scores than healthy controls (verbal 58 ± 8 , visual 39 ± 6 ; $p < 0.001$). Verbal learning was more impaired the greater the atrophy of the left superolateral hippocampal head. In contrast, visual memory was worse with greater bilateral inferomedial hippocampal atrophy. Postsurgical verbal memory decline was more common in LTLE than in RTLE (reliable change index in LTLE 27% vs RTLE 7%, $p = 0.006$), whereas there were no differences in postsurgical visual memory decline between those groups. Preoperative atrophy of the left hippocampal tail predicted postsurgical verbal memory decline. INTERPRETATION Memory deficits in TLE are associated with specific morphological alterations of the hippocampus, which could help stratify TLE patients into those at high versus low risk of presurgical or postsurgical memory deficits. This knowledge could improve planning and prognosis of selective epilepsy surgery and neuropsychological counseling in TLE. ANN NEUROL 2020 ANN NEUROL 2020;88:170-182.

DOI: <https://doi.org/10.1002/ana.25762>

Posted at the Zurich Open Repository and Archive, University of Zurich

ZORA URL: <https://doi.org/10.5167/uzh-192444>

Journal Article

Accepted Version

Originally published at:

Postma, Tjardo S; Cury, Claire; Baxendale, Sallie; Thompson, Pamela J; Cano-López, Irene; de Tisi, Jane; Burdett, Jane L; Sidhu, Meneka K; Caciagli, Lorenzo; Winston, Gavin P; Vos, Sjoerd B; Thom, Maria; Duncan, John S; Koepp, Matthias J; Galovic, Marian (2020). Hippocampal Shape Is Associated with Memory Deficits in Temporal Lobe Epilepsy. *Annals of Neurology*, 88(1):170-182.

DOI: <https://doi.org/10.1002/ana.25762>

Hippocampal shape is associated with memory deficits in temporal lobe epilepsy

Tjardo S. Postma MD^{1,2,3}, Claire Cury PhD^{1,4,5}, Sallie Baxendale PhD¹, Pamela J. Thompson PhD¹, Irene Cano-López MSc^{1,6}, Jane de Tisi¹, Jane L. Burdett², Meneka K. Sidhu PhD^{1,2}, Lorenzo Caciagli MD^{1,2}, Gavin P. Winston FRCP PhD^{1,2,7}, Sjoerd B. Vos PhD^{1,2,8}, M Thom PhD¹, John S. Duncan FRCP^{1,2}, Matthias J. Koepp PhD^{1,2}, Marian Galovic MD^{1,2,9*}*

* authors share senior authorship.

1. Department of Clinical and Experimental Epilepsy, UCL Queen Square Institute of Neurology, Queen Square, London, WC1N 3BG, United Kingdom
2. MRI Unit, Epilepsy Society, Chalfont St Peter, Buckinghamshire, United Kingdom
3. Department of Child Neurology, University Medical Center (UMC) Utrecht, Utrecht, The Netherlands
4. Department of Medical Physics and Biomedical Engineering, University College London
5. Univ Rennes, Inria, Inserm, CNRS, IRISA UMR 6074, VISAGES – ERL U 1228, F-35000 Rennes, France
6. IDOCAL/Department of Psychobiology, Psychology Center, University of Valencia. Avda. Blasco Ibañez, 21, 46010, Valencia, Spain.
7. Department of Medicine, Division of Neurology, Queen's University, Kingston, Ontario, Canada
8. Centre for Medical Image Computing, University College London, London, United Kingdom
9. Department of Neurology, University Hospital Zurich, Zurich, Switzerland

Address for correspondence:

Prof. Matthias Koepp
UCL Institute of Neurology
Queen Square
London WC1N 3BG
Telf: +44 1494 601344
Fax: +44 1494 875666
m.koepp@ucl.ac.uk

Running head: Hippocampal morphology and memory in epilepsy

Number of words: Abstract: (255), Introduction (509), Main Body (4609)

Number of color figures: 2

Number of tables: 3

Abstract

Objectives: Cognitive problems, especially disturbances in episodic memory and hippocampal sclerosis are common in temporal lobe epilepsy (TLE) but little is known about the relationship of hippocampal morphology with memory. We aimed to relate hippocampal surface-shape patterns to verbal and visual learning.

Methods: We analysed hippocampal surface shapes on high-resolution MRI images and the Adult Memory and Information Processing Battery in 145 unilateral refractory TLE patients undergoing epilepsy surgery, a validation set of 55 unilateral refractory TLE patients and 39 age- and sex-matched healthy volunteers.

Results: Both left (LTLE) and right (RTLE) TLE patients had lower verbal (LTLE 44 ± 11 ; RTLE 45 ± 10) and visual learning (LTLE 34 ± 8 ; RTLE 30 ± 8) scores than healthy controls (verbal 58 ± 8 ; visual 39 ± 6 ; $p < 0.001$). Verbal learning was more impaired the greater the atrophy of the left superolateral hippocampal head. In contrast, visual memory was worse with greater bilateral inferiomedial hippocampal atrophy. Postsurgical verbal memory decline was more common in LTLE than in RTLE (reliable change index in LTLE 27% vs. RTLE 7%, $p = 0.006$), whereas there were no differences in postsurgical visual memory decline between those groups. Preoperative atrophy of the left hippocampal tail predicted postsurgical verbal memory decline.

Interpretation: We showed that memory deficits in TLE are associated with specific morphological alterations of the hippocampus, which could help stratify TLE patients into those at high vs. low risk of presurgical or postsurgical memory deficits. This knowledge could improve planning and prognosis of selective epilepsy surgery and neuropsychological counselling in TLE.

Key words: brain; hippocampus; shape; epilepsy; memory

Abbreviations: AMIPB = adult memory and information processing battery; ATLR = anterior temporal lobe resection; AUC = area under the curve; CA = cornu ammonis; fMRI = functional MRI; GIF = geodesic information flows; HS = hippocampal sclerosis; ILAE = International League against Epilepsy; LTLE = left temporal lobe epilepsy; RCI = reliable change index; RTLE = right temporal lobe epilepsy; SPHARM-PDM = spherical harmonics point distribution model; TIV = total intracranial volume; TLE = temporal lobe epilepsy

Introduction

Temporal lobe epilepsy (TLE) is the most frequent form of chronic focal epilepsy in adults, with up to 70% of TLE patients suffering from declarative memory problems [1]. Many factors contribute to cognitive decline in TLE including the neuronal, physical, and psychological impact of seizures, comorbidities, head trauma, and medical treatment. Despite its impact on patients' quality of life, several key questions regarding cognitive comorbidities in TLE remain unanswered.

Firstly, how strongly are memory functions lateralised in TLE? The traditional material-specific model states that verbal deficits are usually observed in epilepsy affecting the dominant (usually left) hemisphere [2], whereas visual memory is typically affected by epilepsy in the non-dominant (usually right) hemisphere [3]. This concept is one of the cornerstones of presurgical planning and provides a framework for assessing cognitive risks associated with epilepsy surgery and postoperative outcome. However, verbal memory deficits are not restricted to left TLE (LTLE), as right TLE (RTLE) patients too display poor performance on verbal memory tests, suggesting a more bilateral framework [4]. Following anterior temporal lobe resections, memory functions decline in a quarter of surgically treated TLE patients [5]. Verbal memory decline can also be observed after right temporal lobe removal, although less frequently than after left temporal lobe resections [5]. Several fMRI studies suggest a more bilateral dynamic functionality between both temporal lobes [6–8].

Secondly, why do some patients with TLE have memory impairments whereas others do not? Most cognitive difficulties are already detectable at or even before the onset of seizures, suggesting an important role of the underlying structural and cellular pathology

[1]. Hippocampal volume reductions have been linked to verbal and visual memory deficits [9], but it remains uncertain whether certain areas of the hippocampus specifically contribute to verbal and visual memory formation, and consequently, whether particular subtypes of hippocampal sclerosis are associated with presurgical memory deficits or carry a higher risk of postsurgical memory decline [10].

Lastly, is there a subregionally specific contribution of the hippocampus to verbal and visual memory formation? Various quantitative histology studies assessed neuronal cell counts on hippocampal specimen obtained during temporal lobe resections but produced conflicting findings (Supplementary Table 1) [10–20].

Histological neuronal cell counts have two major limitations. Histopathology only evaluates tissue from a limited number of slices of the hippocampus, restricting the method's ability to make spatial inferences on the location of the findings. Additionally, the contralateral hippocampus cannot be investigated.

To overcome some of these limitations, we analysed alterations of hippocampal morphology using non-invasive surface shape analysis on high-resolution MRI [21], allowing analysis of both resected and non-resected tissue. Specifically, we aimed to (i) determine the localisation and extent of surface displacements within the left and right hippocampi that are associated with verbal and visual memory performance in TLE and to (ii) define whether the identified imaging patterns can be used to stratify TLE patients into those at high or low risk of presurgical and postsurgical memory deficits. Such knowledge would be crucial to guide neuropsychological counselling before temporal lobe removal and might lead to recommendations for tailored resections.

Material and Methods

Participants

We identified consecutive TLE patients undergoing epilepsy surgery at the National Hospital for Neurology and Neurosurgery (NHNN, London, UK) and 39 age- and sex-matched healthy volunteers. The details of our ongoing epilepsy cohort study have been described previously [22]. We included a subset of 145 patients with medically refractory TLE, as determined by multidisciplinary presurgical evaluation before undergoing temporal lobe resections. All participants had pre-operative high-resolution structural T1-weighted MRI on the same scanner and received a standardised multidisciplinary pre-operative evaluation including long-term Video-EEG telemetry, neuropsychiatric and neuropsychological evaluations. We excluded those with lesions other than HS that could alter hippocampal morphology (e.g. cavernoma, dysplasia, or tumours affecting the medial temporal lobe) and scans of insufficient quality (i.e. subject movement or technical artefacts). Participants with lesions that did not affect the mesial temporal lobe were not excluded.

In addition, we included a validation set of 55 independent unilateral refractory TLE patients (30 left TLE, age 37.5 ± 12.0 years, 29 female) evaluated at NHNN and meeting the criteria described above.

The standard anterior temporal lobe resection consisted of the removal of the temporal pole, opening of the temporal horn, followed by *en bloc* resection of the hippocampus with a posterior resection margin at the mid-brainstem level. Typically, the anterior–posterior extent of the temporal lobe resection as measured from the temporal pole to the posterior margin of resection is 30% and 35% of the distance from the temporal pole to

the occipital pole after left and right anterior temporal lobe resection, respectively. Only the anterior part of the hippocampus is resected during this procedure and parts of the body and the tail remain as a postsurgical remnant [23]. The operation being performed by the same neurosurgeon resulted in little variation of the temporal neocortical extent of the resection. The study was classified as a service evaluation involving further anonymized analysis of previously acquired clinical data, not requiring individual consent. Healthy controls provided written consent as part of previous studies approved by the local research ethics committee.

Neuropsychological evaluation

Verbal and visual memory was assessed preoperatively and 1 year postoperatively using the Adult Memory and Information Processing Battery (AMIPB) [24]. Data on postoperative (1 year) follow-up was available in 109 patients in the main dataset (55/76 with LTLE and 54/69 with RLTE, $p=0.41$) and in 24 patients in the validation cohort (14/30 with LTLE and 10/25 with RTLE, $p=0.79$). List and Design learning was used for memory assessment [25]. During this task subjects will read a list of 15 words five times [26]. After each reading the subject is asked to immediately recall as many words as possible and the total number of correctly recalled items is used as an indicator of verbal learning. To assess visual memory, subjects are presented with a graphical design five times, with learning being tested after each presentation. Delayed recall has been tested as the number of correctly recalled items following a distraction task.

Change in neuropsychological performance 1 year after epilepsy surgery was measured as the difference in pre- and postsurgical memory z-scores. Significant memory decline

was defined as decline below the 5th percentile on a reliable change index (RCI) as described previously [5]. The RCI reflects meaningful memory decline adjusted for a tests reliability and practice effects in a test-retest setting.

MRI acquisition

MRI data of the development cohort were collected between September 2005 and August 2012 on a 3T GE Signa HDx Scanner (GE, Milwaukee, WI, USA), at the Epilepsy Society. A coronal T1W 3D fast spoiled gradient echo (FSPGR) with repetition time / echo time / inversion time = 6.6 / 2.8 / 450 ms; matrix 256x256x178; field-of-view 24x240x196 mm; voxel size 0.9375x0.9375x1.1mm was acquired in all subjects. In the validation cohort, subjects underwent imaging on a 3T GE Discovery MR750. A 3D T1-weighted inversion-recovery fast spoiled gradient recalled echo (TE/TR/TI 3.1/7.4/400 ms, field of view (FOV) 224×256×256 mm, matrix 224×256×256, parallel imaging acceleration 2) was acquired in all validation subjects.

Hippocampal segmentation

First, we used Hipposeg [27] (<http://niftyweb.cs.ucl.ac.uk/program.php?p=HIPPOSEG>) to automatically extract the initial hippocampal masks [28]. Hipposeg delineates the hippocampus with no more variability than seen between expert human raters and is robust to atrophic hippocampi. Second, one blinded rater (TP) received anonymized hippocampal masks and corrected misclassifications (e.g. inclusion of the parahippocampal gyrus in the hippocampal segmentation) according to a well-established protocol [29] using ITK-SNAP [30].

To assess intra-rater variability of this combined manual-automated approach, one blinded rater manually corrected Hipposeg segmentation in randomly selected 10 TLE patients on two different occasions 3 months apart and compared the resulting masks using Dice coefficients [31]. To determine inter-rater variability, a second blinded rater corrected Hipposeg segmentations of 10 randomly selected TLE patients using the same segmentation protocol. A high intra-rater (0.98 ± 0.01) and inter-rater (0.96 ± 0.02) reliability demonstrated a high consistency of the combined manual-automated method, exceeding the reliability reported for an entirely manual method (intra-rater 0.89 ± 0.02 , inter-rater 0.83 ± 0.02) [27].

Hippocampal volumes were corrected for total intracranial volume (TIV) as described previously [27]. TIV was calculated using a parcellation algorithm based on Geodesic Information Flows (GIF) [32].

Hippocampal shape analysis

3D surface meshes were extracted from binary hippocampal segmentations and parametrised with a spherical harmonics point distribution model (SPHARM-PDM) (Styner *et al.*, 2006, Manning *et al.*, 2015). In short, to ensure spherical topology of hippocampal segmentations, uneven boundaries were minimally smoothed while the original binary surface was used as a constraint ensuring marginal loss of ± 3 voxels of the original surface. Subsequently, these surfaces were represented by spherical harmonics (SPHARM), which were then sampled onto triangulated surfaces (SPHARM-PDM). We generated a mean shape from 39 healthy controls to which all hippocampal surfaces were aligned. Hippocampal shapes were visually checked for both surface mesh

and alignment failures. Displacement values were generated using a point to mesh approach calculating the shortest perpendicular distance between the mean template surface and each point on an individual's hippocampal surface mesh. An inward displacement (negative displacement value) typically corresponds to atrophy, outward displacement (positive displacement value) to hypertrophy. All pre-processing was done separately for left and right hippocampi.

To enhance the interpretation of hippocampal surface maps, several groups have defined heuristic boundaries between hippocampal subregions [34–36]. This approach provides a conceptually sound approximation, because all subfields reach the surface, except CA4 which is hidden in depth [36]. With this in mind, we defined major hippocampal subregional boundaries using surface projections of histological data (Fig. 1 and 2).

Statistical analysis

We statistically compared point-wise displacement values on hippocampal surfaces using fixed-effect linear models implemented in SurfStat (<http://www.math.mcgill.ca/keith/surfstat/>). Two independent variables (verbal memory and visual memory) were analysed in three groups (all TLE patients and the subgroups of left and right TLE).

We first compared all TLE patients in a single analysis while controlling for epilepsy lateralisation. This allowed us to detect findings that are common to both LTLE and RTLE, irrespective of lateralisation. We adjusted the analyses for TIV and lateralisation of epilepsy to correct for different patterns of network disruption occurring in left and right TLE.

To analyse the association of the presurgical shape of the to-be resected hippocampus with postsurgical memory outcome, we restricted the postsurgical memory analyses only to the ipsilateral hippocampus (i.e. left for left-sided resections, right for right-sided resections). The outcome parameter used was the change in z-scores between pre- and 1-year postsurgical memory assessments and the analyses were corrected for age of onset of habitual seizures and residual seizures after surgery.

We report findings corrected for multiple comparisons using random field theory for non-isotropic images on a cluster level [37], thresholded to a corrected $p < 0.05$.

The effect size is shown on T-value maps. A higher T-value (blue colour) signifies a positive correlation, i.e. the association between a regional inward deformation (atrophy) and lower memory performance. A negative T-value represents a negative correlation, i.e. the association of outward deformations (hypertrophy) with lower memory performance.

We also aimed to determine the prognostic value of the significant shape patterns. On an individual level, we determined the predictive value of deformations in these clusters using the area under the receiver operating characteristics curve (AUC). On a group level, we divided patients into those with or without significant inward deviations (i.e. below the 5th percentile of values estimated in 39 healthy controls). We compared poor presurgical performance and the risk of poor postsurgical memory performance between these imaging-based patient subgroups using logistic regression and provide bootstrapped confidence-intervals to improve generalisability. In addition, we used logistic regression and calculated the AUC to determine the association of hippocampal shape patterns with memory performance in the validation cohort.

Demographic data and volumetric findings are reported as N (%) or mean \pm standard deviation. We compared hippocampal volumes between groups with the t-test for independent samples. We correlated hippocampal volumes with neuropsychological scores using the Pearson Correlation Coefficient [38] corrected for TIV, age at seizure onset and seizure frequency. Calculations were done in SPSS (IBM Corp. Version 24).

Results

Participant demographics

We included 76 patients with LTLE (45 female, age 38 ± 12 years), 69 patients with RTLE (40 female, age 39 ± 11) and 39 controls (25 female, age 36 ± 11). There were no between-group differences in age ($t=-1.337$, $p=0.183$) or sex ($t=0.617$, $p=0.538$). Detailed participant characteristics are displayed in Table 1.

Both RTLE and LTLE patients had lower verbal (LTLE $t=8.495$, RTLE $t=7.867$) and visual (LTLE $t=4.158$, RTLE $t=6.821$) memory scores than healthy controls ($p<0.001$, Table 1). Both groups also had lower verbal (LTLE $t=7.3$, RTLE $t=5.4$) and visual (LTLE $t=3.5$, RTLE $t=4.5$) delayed recall scores than healthy controls ($p\leq 0.001$, Table 1).

There were no differences in mean verbal memory between patient groups (RTLE 45.2 vs. LTLE 43.5, $t=0.983$, $p=0.33$), but RTLE patients had lower visual memory scores than LTLE patients (RTLE 29.9 vs. LTLE 33.5, $t=-2.722$, $p=0.007$).

Postsurgical (1 year) verbal memory decline was more common after left compared to right temporal lobe removal (mean change in verbal memory scores: LTLE -6.8 vs. RTLE 0.6, $p=0.001$; decline on the reliable change index: LTLE 27% vs. RTLE 7%,

$t=3.550$, $p=0.006$). There were no significant changes in visual memory after left or right anterior temporal lobe resection (ATLR).

There was no difference in memory scores between lesional and non-lesional patients (Supplementary Table 2). Data on language lateralization and its association with pre- and postsurgical memory performance in LTLE is given in Supplementary Table 3.

Volumetric results

The ipsilateral hippocampus was significantly smaller in both LTLE ($t=-7.438$) and RTLE ($t=-6.467$) patients compared to controls ($p<0.001$, Table 1). The right hippocampus was larger in LTLE than in controls ($t=2.821$, $p=0.006$).

For all TLE patients, a greater left hippocampal volume weakly correlated with better verbal memory ($r=0.16$, $p=0.047$) and greater right hippocampal volume with better visual memory ($r=0.18$, $p=0.03$) before surgery (Table 2). In RTLE patients, increased left, i.e. contra-lateral, hippocampal volume correlated with better visual memory before surgery ($r=0.24$, $p=0.04$).

The presurgical volume of the left hippocampus predicted postsurgical change in verbal memory for all patients with TLE ($r=0.28$, $p=0.003$). Whilst significant, these correlation coefficients ($r<0.30$) only suggest a weak linear relationship between overall hippocampal volume and neuropsychological performance.

Hippocampal shape and presurgical memory

All TLE patients (n=145)

We compared pre-surgical memory performance with hippocampal shape patterns that were common to both LTLE and RTLE while correcting for epilepsy lateralisation. Atrophy of the left superolateral hippocampal head was associated with decreased verbal memory (Fig. 1A). Atrophy of the inferomedial hippocampal surface bilaterally was associated with worse visual memory (Fig. 1B).

We also compared hippocampal shape patterns with delayed recall (Supplementary Figure 1). Delayed verbal recall was associated with atrophy of the left superolateral hippocampal head and delayed visual recall was associated with atrophy of the right inferomedial hippocampal surface.

LTLE (n=76)

In LTLE patients, we did not detect a significant pattern of hippocampal shape alterations associated with verbal memory (Fig. 1C). However, the pattern seen on the T-value map in LTLE patients (Fig. 1C) was largely similar to that observed in all TLE patients (Fig. 1A), without any clusters reaching significance. We observed that bilateral atrophy of the inferomedial hippocampal surface was significantly associated with poorer visual memory performance (Fig. 1D).

RTLE (n=69)

In RTLE, increased atrophy of the medial and lateral surface of the ipsilateral hippocampus corresponded to decreased mean verbal memory scores (Fig. 1E). No significant hippocampal shape patterns linked to visual memory (Fig. 1F).

Hippocampal shape and postsurgical memory

Preoperative atrophy of the left hippocampal tail was associated with decline in verbal memory 1 year after anterior left temporal lobe resection (Fig. 2A). This part of the hippocampus will not be resected (Fig. 2A left).

There were no significant shape patterns predicting visual memory outcome after left temporal resection (Fig. 2A), or of visual or verbal memory outcome after right temporal resections (Fig. 2B).

Associations of hippocampal shape patterns

Three-dimensional reconstructions of the hippocampi of four example cases are presented in Figure 3.

Verbal memory before surgery

Patients with (n=55) compared to those without (n=90) significant atrophy in the left superolateral hippocampal head (Fig. 1A) had a 2.9-times (95% CI 1.2-6.8) higher risk of poor verbal memory (35% vs. 16%, $p=0.008$). Atrophy here was a significant predictor of poor verbal memory (AUC 0.66, $p=0.004$) and this association remained significant when controlling for presence of hippocampal sclerosis ($p=0.009$). This pattern was, however, not predictive of poor visual memory performance (24% vs. 13%, $p=0.18$).

In the validation cohort, patients with (n=13) compared to those without (n=42) significant atrophy in the left superolateral hippocampal head had a 3.3-times (95% CI 0.7-14.8; 31% vs. 12%) higher risk of poor verbal memory with an AUC of 0.74 ($p=0.003$).

Visual memory before surgery

Patients with (n=33) as opposed to those without (n=112) significant atrophy of the bilateral inferomedial hippocampal surface (Fig. 1B) had a 9.5-times (95% CI 3.8-29.3) higher risk of poor visual memory (45% vs. 8%, $p<0.001$). The magnitude of this atrophy was an individual predictor of poor visual memory (AUC 0.74, $p<0.001$) and it remained significant after controlling for hippocampal sclerosis ($p=0.002$). This pattern was not predictive of poor verbal memory (27% vs. 21%, $p=0.48$).

In the validation cohort, only 3 patients had poor visual memory, thus not supporting enough data for model validation.

Memory decline after surgery

18 of the 55 patients who underwent left anterior temporal lobe resection had an atrophic left hippocampal tail (Fig. 2A). This pattern was associated with a 3.9-times (95% CI 1.1-14.6) higher risk of postsurgical verbal memory decline below the 5th percentile on a reliable change index compared to those without (44% vs. 19%, $p=0.04$). This pattern was predictive at an individual level (AUC 0.69, $p=0.03$) but was not significant when controlling for hippocampal sclerosis (odds ratio 2.5, 95% CI 0.7-9.8, $p=0.18$). There were no shape abnormalities predictive of visual memory decline.

In the validation cohort, patients with (n=3) compared to those without (n=21) significant atrophy of the left hippocampal tail had a 2.1-times (95% CI 0.2-29.7; 33% vs. 19%) higher risk of postsurgical verbal memory decline with an AUC of 0.74 ($p=0.04$).

Discussion

We found that distinct morphological alterations of the hippocampal surface that were common to both LTLE and RTLE correlated with verbal and visual memory performance. Atrophy of the superolateral side of the left hippocampal head was associated with poor verbal memory (Fig. 1A). Poor visual memory was associated with bilateral atrophy of the inferomedial hippocampus (Fig. 1B). Atrophy of the left hippocampal tail increased the risk of verbal memory decline after left temporal lobe resection (Fig. 2A). We validated the hippocampal shape patterns predicting pre- and postsurgical verbal memory in an independent cohort of unilateral TLE cases.

We demonstrated distinct patterns of hippocampal atrophy that were associated with a higher risk of memory deficits before and after epilepsy surgery, supporting a subregionally specific representation of certain memory functions in the hippocampus. Some of our findings argue against a traditional fully lateralised model of material-specific memory and rather support a more bilateral representation of memory function (Fig. 1B, 1D, 1E).

Verbal memory

Poor verbal memory was associated with atrophy of the superolateral head of the left hippocampus irrespective of TLE lateralisation (Fig. 1A). This most likely corresponds to atrophy in the anterior CA1 subfield. Numerous studies [11,12, 16–18,39,40], but not all previous histopathological investigations [9,10] reported a correlation between neuronal cell loss in the CA1 subfield and preoperative verbal memory. Studies in non-demented elderly showed an association between verbal memory and hippocampal head size [41].

The left hippocampal head is included in a standard left anterior temporal lobe resection (Fig. 2A left). This is consistent with the finding of frequent verbal memory impairment after left anterior temporal lobe resection and could explain why such deficits are less common after right temporal resections (reliable change index, left 27% vs. right 7%, Table 1).

Worsened verbal memory after left anterior temporal lobe removal was predicted by atrophy of the left hippocampal tail (Fig. 2A), which is not resected during standard anterior temporal lobe resection. A memory-fMRI study showed increased activation of the hippocampal tail in patients whose memory improves following surgery. Increased activation in the remnant hippocampal tail compared to pre-operatively was seen three months after surgery in those with declining memory function, suggesting compensatory but inefficient neuronal plasticity [42,43]. Another study indicates that postsurgical ipsilateral recruitment of the posterior hippocampal remnant is important for preserving language [44]. We speculate that presurgical structural disturbances of the left hippocampal tail could contribute to the above fMRI findings, leading to an impaired ability of the remnant to compensate for anterior temporal lobe removal and so impair neuronal plasticity after surgery. Oppositely, an fMRI study showed that increased preoperative verbal memory activation in the posterior left hippocampus was protective against verbal memory decline following surgery [43]. Presurgical atrophy of the left hippocampal tail may explain failure to engage the posterior hippocampus prior to surgery on fMRI memory tasks and may represent a novel predictor of verbal memory decline after left temporal lobe removal.

Visual memory

Poor visual memory was associated with atrophy of the bilateral inferomedial hippocampal surface in the overall group of all TLE patients (Fig. 1B). This is in accordance with recent fMRI evidence for a more bilateral representation of visual memory [45]. Such a bilateral representation of visual memory within both hippocampi could explain why patients after both left and right temporal lobe resections are at similar risk of visual memory decline (reliable change index, left 9% vs. right 6%, Table 1). We speculate that due to a bilateral visual memory representation the unaffected contralateral hippocampus might compensate for resections of the ipsilateral temporal lobe. This could explain why visual memory decline was less severe and less frequent than verbal memory decline after temporal lobe resection (reliable change index, 17% in verbal vs. 7% in visual memory, Table 1).

Atrophy of the inferomedial hippocampal surface likely corresponds to cell loss in the subiculum (Fig. 1B). The subiculum has received little attention in previous literature on memory function [46], although some studies indicate this region's importance in supporting visual memory [47]. Episodic memory fMRI studies suggested activation of the dentate gyrus and several subfields during learning, while the subiculum was predominantly activated during episodic memory recollection [48], which is key to perform well on most verbal/visual memory tests such as the AMIPB.

Laterality of findings

Some aspects of our findings are in support of a material specific segregation of memory function into dominant and non-dominant hemispheres [49]. RTLE patients had lower presurgical visual memory scores than LTLE patients (Table 1), verbal immediate and

delayed recall correlated with a cluster in the left hippocampal head in all TLE patients (Fig. 1A), and visual delayed recall was associated with atrophy of the right inferomedial hippocampus (Supplementary Figure 1). Moreover, following left TLE surgery verbal learning skill decreases with no change in visual learning ability after right TLE surgery. On the other hand, several of our findings argue against a strict lateralisation of memory functions. Both LTLE and RTLE had worse verbal memory performance than healthy controls and there was no verbal learning difference between left and right TLE groups (Table 1). Additionally, In RTLE, verbal memory correlated with inward deformations of the right hippocampus (Fig. 1E). These results suggest a more important role for the right hippocampus in verbal memory, which is supported by significantly decreased verbal memory performance in RTLE patients compared to controls (See Table 2). In recent years a paradigm shift towards a more bilateral framework of memory organisation could be observed that is in accordance with these observations [4].

Visual memory correlated with bilateral clusters affecting the inferomedial surface of both hippocampi (Fig. 1B,D). These findings support a predominantly, but not exclusively, left-lateralised representation of verbal memory and a more bilateral representation of visual memory.

A novel finding was that the right hippocampus was larger in LTLE patients compared to controls (Table 1). Previously fMRI studies described reorganization of memory function in the contralateral hemisphere in unilateral TLE patients [45]. We hypothesize that functional compensation after disruption of the left hippocampus could lead to increased activation in the right hippocampus eventually promoting hippocampal growth. A recent

shape analysis study interestingly indicated contralateral inflation of the left hippocampus in RTLE, proposing a similar mechanism of functional compensation [50].

Methodological considerations

This study has several strengths. Our data were obtained from a large cohort of well-phenotyped TLE patients undergoing epilepsy surgery that had standardised neuropsychological testing and high-resolution MRI data acquired on the same scanner. Hippocampal shape analysis is an objective non-invasive method with high inter-rater reliability that can be applied to routine MR imaging. Shape analysis allowed us to detect novel findings that are not measurable using histopathology, i.e. bilateral hippocampal changes in visual memory deficits (Fig. 1B) and the prognostic role of hippocampal tail abnormalities for postsurgical verbal memory decline (Fig. 2A). Comparable results were observed in immediate (Figure 1) and delayed (Supplementary Figure 1) recall, adding further support to our findings Hippocampal shape patterns can be determined non-invasively before surgery and thus, can thus support presurgical neuropsychological counselling and surgical planning. We successfully validated the hippocampal shape patterns predicting pre- and postsurgical verbal memory in an independent cohort, supporting the generalisability of these results.

Our study has several limitations. Analyses of postsurgical outcome were restricted to data available in 109 subjects. We did not have a sufficiently large and severely affected validation cohort of patients with poor visual memory (n=3). Thus, hippocampal shape patterns predictive of poor visual memory need to be interpreted with caution and validation in a larger cohort is warranted. Our analysis was restricted to the hippocampal

surface and hippocampal subfields hidden in depth (CA4) could not be explored. We provided heuristic subfield boundaries on our hippocampal fig., but these approximations need to be interpreted with caution. A limitation inherent to all studies in refractory TLE patients undergoing epilepsy surgery is that patients are treated with anti-epileptic drugs and the influence of medication on cognition cannot be eliminated.

Not all morphological results found in the combined epilepsy group translated to the LTLE and RTLE subgroups. Some of these differences can be attributed to a reduced power to detect significant results in a smaller group of subjects. Several effects and trends seen on T-value maps in these subgroups implicate similar regions as those found in the overall patient group. Similar trends compared to the overall group were observed in relation to verbal and visual memory in LTLE (Figures 1C and 1D) and to visual memory in RTLE (Figure 1F). However, important differences should also be noted. Verbal memory in RTLE correlated with medial and lateral atrophy of the right hippocampus. This argues against the traditional material specific model of memory [4]. It also highlights that relevant differences in memory representation and processing might exist between patients with left and right TLE. Larger studies will need to explore these differences in future.

Conclusions

Hippocampal surface-shape analysis can demonstrate hippocampal morphology and its impact on cognitive function, which is not captured by global volume measurements. Our results suggest a subregionally-specific representation of memory functions in the hippocampus which will be relevant in view of recently developed highly selective

surgical procedures (i.e. laser-induced thermal therapy or MR-guided focused ultrasound) [50]. TLE is not a homogeneous disease but rather a disorder with different subtypes (Bernhardt et al. 2015). We extend these findings by segregating TLE patients into subgroups based on their hippocampal shape patterns showing that these patterns correlate with the risk of presurgical and postsurgical memory deficits. This has practical implications for neuropsychological counselling of people with epilepsy.

Acknowledgments

We are grateful to the Wolfson Foundation and the Epilepsy Society for supporting the Epilepsy Society MRI scanner.

Author contributions

TP, SB, PT, MS, SV, MT, JD, MK, and MG contributed to the conception and design of the study; TP, CC, IC, JT, JB, LC, GW, SV, JD, MK and MG contributed to the acquisition and analysis of data; TP, CC, IC, MK and MG contributed to drafting the text and preparing the figures.

Funding and potential conflicts of interest

This work was supported by the National Institute for Health Research University College London Hospitals Biomedical Research Centre.

IC was supported by the FPU Program of the Spanish Ministry of Education, Culture and Sport [grant number FPU14/00471] and GPW by the Medical Research Council (G0802012, MR/M00841X/1). MJK and MG are supported by the Medical Research Council (MR/L013215/1). All other authors report no conflicts of interest.

References

1. Helmstaedter C, Kockelmann E. Cognitive outcomes in patients with chronic temporal lobe epilepsy. *Epilepsia*. 2006 Nov 1;47(SUPPL. 2):96–8.
2. Frisk V, Milner B. The role of the left hippocampal region in the acquisition and retention of story content. *Neuropsychologia*. 1990;28(4):349–59.
3. Smith M Lou, Milner B. The role of the right hippocampus in the recall of spatial location. *Neuropsychologia*. 1981;19(6):781–93.
4. Saling MM. Verbal memory in mesial temporal lobe epilepsy: Beyond material specificity [Internet]. Vol. 132, *Brain*. Oxford University Press; 2009. p. 570–82.
5. Baxendale S, Thompson P. Defining meaningful postoperative change in epilepsy surgery patients: Measuring the unmeasurable? *Epilepsy Behav*. 2005;6(2):207–11.
6. Burgess N, Maguire EA, O’Keefe J. The human hippocampus and spatial and episodic memory. Vol. 35, *Neuron*. Cell Press; 2002. p. 625–41.
7. Sommer T, Rose M, Gläscher J, et al. Dissociable contributions within the medial temporal lobe to encoding of object-location associations. *Learn Mem*. 2005 May 1;12(3):343–51.
8. Kennepohl S, Sziklas V, Garver KE, et al. Memory and the medial temporal lobe: Hemispheric specialization reconsidered. *Neuroimage*. 2007;36(3):969–78.
9. Witt J-A, Helmstaedter C, Elger CE. Is there evidence of a subordinate role of the hippocampal CA1 field for declarative memory formation? *Brain*. 2015 Apr 1;138(4):e343–e343.
10. Coras R, Pauli E, Li J, et al. Differential influence of hippocampal subfields to memory formation: Insights from patients with temporal lobe epilepsy. *Brain*. 2014;137(7):1945–57.
11. Sass KJ, Spencer DD, Kim JH, et al. Verbal memory impairment correlates with hippocampal pyramidal cell density. *Neurology*. 1990 Nov 1;40(11):1694–7.
12. Comper SM, Jardim AP, Corso JT, et al. Impact of hippocampal subfield histopathology in episodic memory impairment in mesial temporal lobe epilepsy and hippocampal sclerosis. *Epilepsy Behav*. 2017 Oct 1;75:183–9.
13. Sass KJ, Lencz T, Westerveld M, et al. The Neural Substrate of Memory Impairment Demonstrated by the Intracarotid Amobarbital Procedure. *Arch Neurol*. 1991 Jan 1;48(1):48–52.
14. Sass KJ, Sass A, Westerveld M, et al. Specificity in the correlation of verbal memory and hippocampal neuron loss: Dissociation of memory, language, and verbal intellectual ability. *J Clin Exp Neuropsychol*. 1992 Sep 4;14(5):662–72.
15. O’Rourke DM, Saykin AJ, Gilhool JJ, et al. Unilateral Hemispheric Memory and Hippocampal Neuronal Density in Temporal Lobe Epilepsy. *Neurosurgery*. 1993 Apr

1;32(4):574–81.

16. Sass KJ, Buchanan CP, Kraemer S, et al. Verbal memory impairment resulting from hippocampal neuron loss among epileptic patients with structural lesions. *Neurology*. 1995 Dec 1;45(12):2154–8.
17. Baxendale SA, Van Paesschen W, Thompson PJ, et al. Hippocampal cell loss and gliosis: relationship to preoperative and postoperative memory function. *Neuropsychiatry, Neuropsychol Behav Neurol*. 1998 Jan;11(1):12–21.
18. Zentner J, Wolf HK, Helmstaedter C, et al. Clinical relevance of amygdala sclerosis in temporal lobe epilepsy. *J Neurosurg*. 1999 Jul 13;91(1):59–67.
19. Pauli E, Hildebrandt M, Romstöck J, et al. Deficient memory acquisition in temporal lobe epilepsy is predicted by hippocampal granule cell loss. *Neurology*. 2006 Oct 24;67(8):1383–9.
20. Witt J-A, Coras R, Schramm J, et al. The overall pathological status of the left hippocampus determines preoperative verbal memory performance in left mesial temporal lobe epilepsy. *Hippocampus*. 2014 Apr 1;24(4):446–54.
21. Styner M, Oguz I, Xu S, et al. Statistical Shape Analysis of Brain Structures using SPHARM-PDM. *Insight J*. 2006;(1).
22. De Tisi J, Bell GS, Peacock JL, et al. The long-term outcome of adult epilepsy surgery, patterns of seizure remission, and relapse: A cohort study. *Lancet*. 2011 Oct 15;378(9800):1388–95.
23. Baxendale SA, Thompson PJ, Kitchen ND. Postoperative hippocampal remnant shrinkage and memory decline: a dynamic process. *Neurology*. 2000;55(2):243–9.
24. Coughlan AK, Hollows SE. The adult memory and information processing battery (amipb): Test manual. AK Coughlin, Psychology Department, St James' Hospital; 1985.
25. Helmstaedter C, Elger CE. Chronic temporal lobe epilepsy: a neurodevelopmental or progressively dementing disease? *Brain*. 2009 Oct 1;132(10):2822–30.
26. Baxendale S. Neuropsychology – testing the brain. *Intelligence*. (Figure 1):219–24.
27. Winston GP, Cardoso MJ, Williams EJ, et al. Automated hippocampal segmentation in patients with epilepsy: Available free online. *Epilepsia*. 2013 Dec 1;54(12):2166–73.
28. Cardoso M, Leung K, Modat M, et al. STEPS: Similarity and Truth Estimation for Propagated Segmentations and its application to hippocampal segmentation and brain parcellation. *Med Image Anal*. 2013 Aug 1;17(6):671–84.
29. Cook MJ, Fish DR, Shorvon SD, et al. Hippocampal volumetric and morphometric studies in frontal and temporal lobe epilepsy. *Brain*. 1992 Aug 1;115(4):1001–15.
30. Yushkevich PA, Piven J, Hazlett HC, et al. User-guided 3D active contour segmentation of anatomical structures: Significantly improved efficiency and reliability. *Neuroimage*.

2006 Jul 1;31(3):1116–28.

31. Dice LR. Measures of the Amount of Ecologic Association Between Species. *Ecology*. 1945 Jul 1;26(3):297–302.
32. Cardoso MJ, Modat M, Wolz R, et al. Geodesic Information Flows: Spatially-Variant Graphs and Their Application to Segmentation and Fusion. *IEEE Trans Med Imaging*. 2015 Sep;34(9):1976–88.
33. Manning EN, Macdonald KE, Leung KK, et al. Differential hippocampal shapes in posterior cortical atrophy patients: A comparison with control and typical AD subjects. *Hum Brain Mapp*. 2015 Dec 1;36(12):5123–36.
34. Hogan RE, Wang L, Bertrand ME, et al. MRI-based high-dimensional hippocampal mapping in mesial temporal lobe epilepsy. *Brain*. 2004 Jun 16;127(8):1731–40.
35. Bernhardt BC, Kim H, Bernasconi N. Patterns of subregional mesiotemporal disease progression in temporal lobe epilepsy. *Neurology*. 2013 Nov 19;81(21):1840–7.
36. Bernhardt BC, Hong S-J, Bernasconi A, Bernasconi N. Magnetic resonance imaging pattern learning in temporal lobe epilepsy: classification and prognostics. *Ann Neurol*. 2015;77(3):436–46.
37. Worsley KJ, Andermann M, Koulis T, et al. Detecting Changes In Non-Isotropic Images. 1999;
38. Benesty J, Chen J, Huang Y, Cohen I. Pearson Correlation Coefficient. In 2009. p. 1–4.
39. Sass KJ, Sass A, Westerveld M, et al. Specificity in the correlation of verbal memory and hippocampal neuron loss: Dissociation of memory, language, and verbal intellectual ability. *J Clin Exp Neuropsychol*. 1992 Sep;14(5):662–72.
40. Witt J-A, Coras R, Schramm J, et al. The overall pathological status of the left hippocampus determines preoperative verbal memory performance in left mesial temporal lobe epilepsy. *Hippocampus*. 2014 Apr 1;24(4):446–54.
41. Hackert VH, den Heijer T, Oudkerk M, et al. Hippocampal Head Size Associated with Verbal Memory Performance in Nondemented Elderly. *Neuroimage*. 2002 Nov 1;17(3):1365–72.
42. Sidhu MK, Stretton J, Winston GP, et al. Memory network plasticity after temporal lobe resection: A longitudinal functional imaging study. *Brain*. 2016 Feb;139(2):415–30.
43. Bonelli SB, Powell RHW, Yogarajah M, et al. Imaging memory in temporal lobe epilepsy: predicting the effects of temporal lobe resection. *Brain*. 2010 Apr 1;133(4):1186–99.
44. Bonelli SB, Thompson PJ, Yogarajah M, et al. Imaging language networks before and after anterior temporal lobe resection: Results of a longitudinal fMRI study. *Epilepsia*. 2012 Apr 1;53(4):639–50.
45. Sidhu MK, Stretton J, Winston GP, et al. A functional magnetic resonance imaging study

mapping the episodic memory encoding network in temporal lobe epilepsy. *Brain*. 2013 Jun 1;136(6):1868–88.

46. Zammit AR, Ezzati A, Zimmerman ME, et al. Roles of hippocampal subfields in verbal and visual episodic memory. *Behav Brain Res*. 2017 Jan 15;317:157–62.
47. Nauer RK, Whiteman AS, Dunne MF, et al. Hippocampal subfield and medial temporal cortical persistent activity during working memory reflects ongoing encoding. *Front Syst Neurosci*. 2015 Mar 9;9:30.
48. Eldridge LL. A Dissociation of Encoding and Retrieval Processes in the Human Hippocampus. *J Neurosci*. 2005 Oct 30;25(13):3280–6.
49. Baxendale S, Thompson P. Beyond localization: The role of traditional neuropsychological tests in an age of imaging [Internet]. Vol. 51, *Epilepsia*. Blackwell Publishing Ltd; p. 2225–30.
50. Yoo JG, Jakabek D, Ljung H, et al. MRI morphology of the hippocampus in drug-resistant temporal lobe epilepsy: Shape inflation of left hippocampus and correlation of right-sided hippocampal volume and shape with visuospatial function in patients with right-sided TLE. *J Clin Neurosci*. 2019 Sep 1;67:68–74.
51. Vakharia VN, Duncan JS, Witt J-A, et al. Getting the best outcomes from epilepsy surgery. *Ann Neurol*. 2018 Apr 1;83(4):676–90.

Figure legends

Figure 1: Association of hippocampal shape alterations with presurgical verbal and visual memory in temporal lobe epilepsy

Upper panels show findings common to both left and right temporal lobe epilepsy, correcting for epilepsy lateralisation (verbal memory panel A, visual memory panel B). Displayed are also separate analyses of left (verbal memory panel C, visual memory panel D) and right (verbal memory panel E, visual memory panel F) temporal lobe epilepsy subgroups. Each panel shows T-value maps on the left, representing deformations related to memory scores (blue colours: more atrophy related to worse memory). Significant p-values are displayed on the right thresholded to $p < 0.05$ corrected for multiple comparisons using random field theory. The right and left hippocampi are visualised from a superior and an inferior perspective. An approximation of major hippocampal subregional boundaries is overlaid on hippocampal surfaces, description are in panel A. CA = cornu ammonis; DG = Dentate Gyrus; Sub = Subiculum; TLE = temporal lobe epilepsy

Figure 2: Association of presurgical hippocampal shape alterations with verbal and visual memory decline after anterior temporal lobe resection

Displayed are results after left (panel A) and right (panel B) anterior temporal lobe resections. The mean extent of hippocampal resection projected on the hippocampal surface is shown on the left. T-value maps represent deformations related to decline in memory scores (blue colours: more presurgical atrophy related to postsurgical worsening of memory). Significant p-values are displayed on the right thresholded to $p < 0.05$ corrected for multiple comparisons using random field theory. The right and left hippocampi are visualised from a superior and an inferior perspective. An approximation of major hippocampal subregional boundaries is overlaid on hippocampal surfaces, description are in panel A. CA = cornu ammonis; DG = Dentate Gyrus; Sub = Subiculum

Figure 3: Three-dimensional reconstructions of hippocampi in example cases

Displayed are 3D reconstructions of the hippocampal surface. The z scores of inward (blue, i.e. atrophy) or outward (yellow/red, i.e. hypertrophy) displacements from a mean normal hippocampal template are projected onto these surfaces. Panel (A) shows the hippocampi of a 41-year-old female with left temporal lobe epilepsy with poor presurgical verbal memory (25 points) and slightly impaired visual memory (30 points) but no verbal memory decline after surgery (35 points). She had left hippocampal atrophy mainly affecting the left hippocampal head. Panel (B) shows the hippocampi of a 63-year-old female with left temporal lobe epilepsy with slightly

impaired presurgical verbal (41 points) and visual (26 points) memory and verbal memory decline following surgery (24 points). She had left hippocampal atrophy affecting the left hippocampal head and tail. Panel (C) shows the hippocampi of a 65-year-old female with right temporal lobe epilepsy with normal presurgical verbal memory (44 points) and poor visual memory (12 points) but no verbal or visual memory decline after surgery (49 and 10 points respectively). Despite having normal hippocampal volumes there was localised atrophy that affected the inferomedial hippocampal surface mainly on the right. Panel (D) shows the hippocampi of a 30-year-old healthy male with good verbal and visual memory performance (73 and 43 points respectively).

Table 1: Participant characteristics

	All patients (n=145)	LTLE (n=76)	RTLE (n=69)	Healthy controls (n=39)
Sex				
Female	85 (59%)	45 (59%)	40 (58%)	25 (64%)
Male	60 (41%)	31 (41%)	29 (42%)	14 (36%)
Presurgical seizures				
SPS	76 (52%)	41 (54%)	35 (51%)	N/A
CPS	139 (96%)	73 (96%)	66 (96%)	N/A
SGS	102 (70%)	53 (70%)	49 (71%)	N/A
CPS frequency (<i>per month</i>)	16 ± 83	11 ± 14	23 ± 120	N/A
SGS frequency (<i>per month</i>)	0.8 ± 2.0	1.0 ± 2.6	0.5 ± 1.0	N/A
Age and duration (years)				
Age at scan	38 ± 12	38 ± 12	39 ± 11	36 ± 11
Age at seizure onset	16 ± 12	16 ± 12	15 ± 11	N/A
Epilepsy duration at scan	23 ± 13	22 ± 3	23 ± 14	N/A
Pathology				
Hippocampal sclerosis	100 (69%)	52 (68%)	48 (70%)	N/A
Cavernoma	8 (6%)	4 (5%)	4 (6%)	N/A
DNT	9 (6%)	5 (7%)	4 (6%)	N/A
Focal cortical dysplasia	2 (1%)	2 (3%)	0 (0%)	N/A
Gliosis	7 (5%)	5 (7%)	2 (3%)	N/A
Other	7 (5%)	2 (3%)	5 (7%)	N/A
No abnormality	12 (8%)	6 (8%)	6 (9%)	N/A
Neuropsychometry before surgery				
Verbal memory	44.2 ± 10.7*	43.5 ± 11.3*	45.2 ± 9.9*	58.3 ± 8.3
Visual memory	31.8 ± 8.0*	33.5 ± 7.9*	29.9 ± 7.8*#	38.8 ± 5.6
Verbal memory recall	8.5 ± 3.4*	7.6 ± 3.7*#	9.5 ± 2.8*	12.4 ± 2.5
Visual memory recall	6.3 ± 2.6*	6.6 ± 2.5*	6.0 ± 2.7*	8.1 ± 1.5
Neuropsychometry 1 year after surgery⁺				
Change in verbal memory	-3.1 ± 11.3	-6.8 ± 11.7#	0.6 ± 9.6	N/A
Change in visual memory	-1.2 ± 7.0	-2.1 ± 7.7	-0.2 ± 6.1	N/A
RCI decline verbal memory	19 (17%)	15 (27%)#	4 (7%)	N/A
RCI decline visual memory	8 (7%)	5 (9%)	3 (6%)	N/A
Hippocampal volume (cm³)				
Left hippocampus	2.6 ± 0.5	2.3 ± 0.5*#	2.9 ± 0.3	2.9 ± 0.2
Right hippocampus	2.7 ± 0.6	3.03 ± 0.3*	2.4 ± 0.6*#	2.9 ± 0.2

LTLE: Left temporal lobe epilepsy, RTLE: Right temporal lobe epilepsy, SPS: Simple partial seizures, CPS: Complex partial seizures, SGS: secondary Generalized seizures, HS: Hippocampal Sclerosis, DNT: Dysembryoplastic neuroepithelial tumour. Other: Gliosis, focal cortical dysplasia, non-diagnosed. RCI: reliable change index indicating memory decline below the 5th percentile of the expected change on a follow-up examination.

* significant (p<0.05) difference compared to controls

significant (p<0.05) difference compared to contralateral TLE

⁺ Neuropsychometry data 1 year after epilepsy surgery was not available in 36 patients.

Table 2: *Correlation between hippocampal volume and memory scores before and after epilepsy surgery.*

	Before surgery		1 year after surgery ⁺	
	Verbal memory	Visual memory	Change in verbal memory	Change in visual memory
All Patients (n=145)				
Left hv	0.17*	0.05	0.25**	0.02
Right hv	0.00	0.19*	-0.18	0.00
LTLE (n=76)				
Left hv	0.15	0.18	0.17	-0.09
Right hv	-0.18	-0.02	0.18	0.18
RTLE (n=69)				
Left hv	0.16	0.27*	-0.13	-0.05
Right hv	0.12	0.15	-0.01	0.11

TLE= Temporal lobe epilepsy, LTLE= Left temporal lobe epilepsy, RTLE: Right temporal lobe epilepsy, hv= hippocampal volume

* p<0.05, ** p<0.01

⁺ Neuropsychometry data 1 year after epilepsy surgery was not available in 30 patients.

A Verbal learning in all TLE patients (n=145)



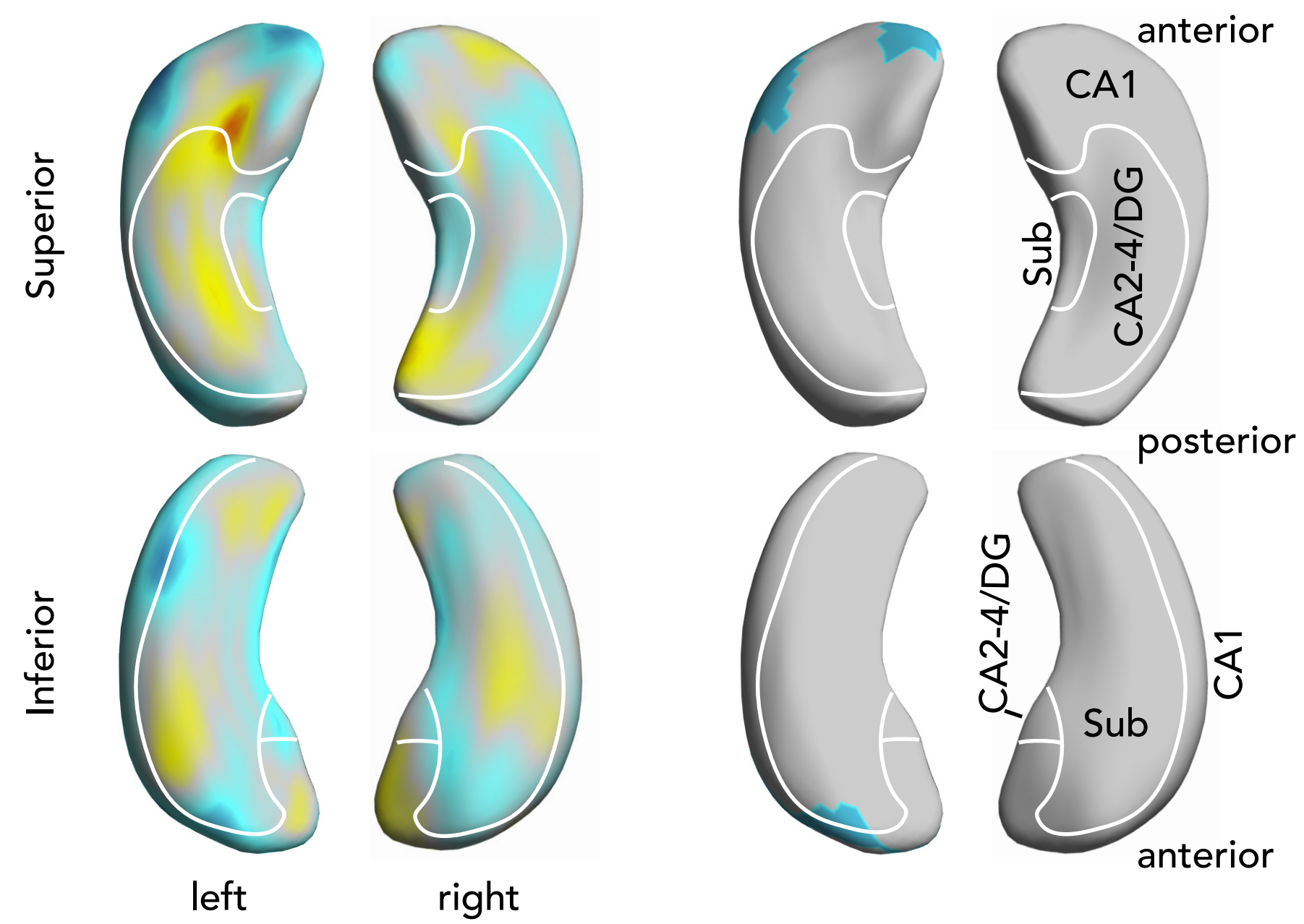

B Visual learning in all TLE patients (n=145)



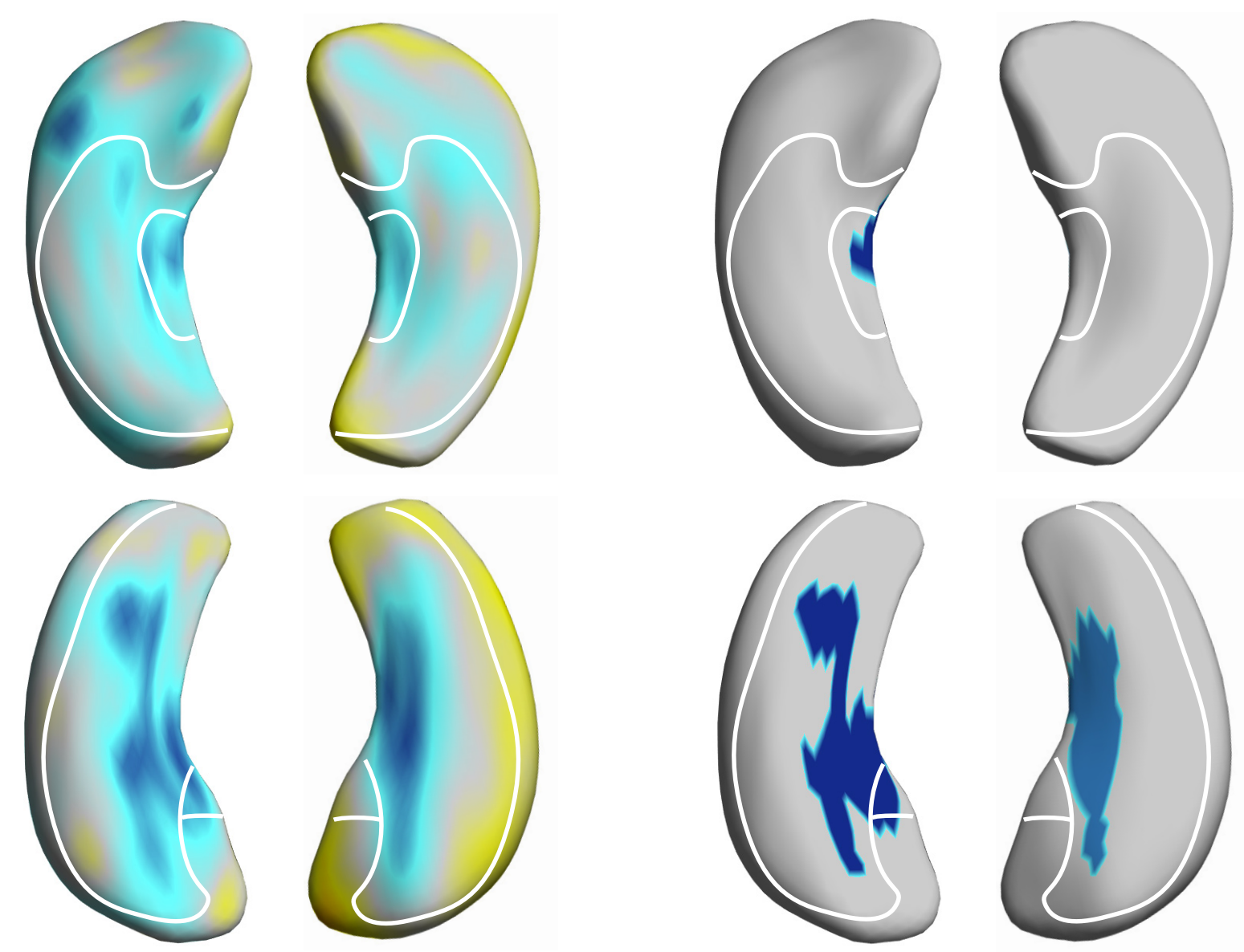

C Verbal learning in left TLE patients (n=76)



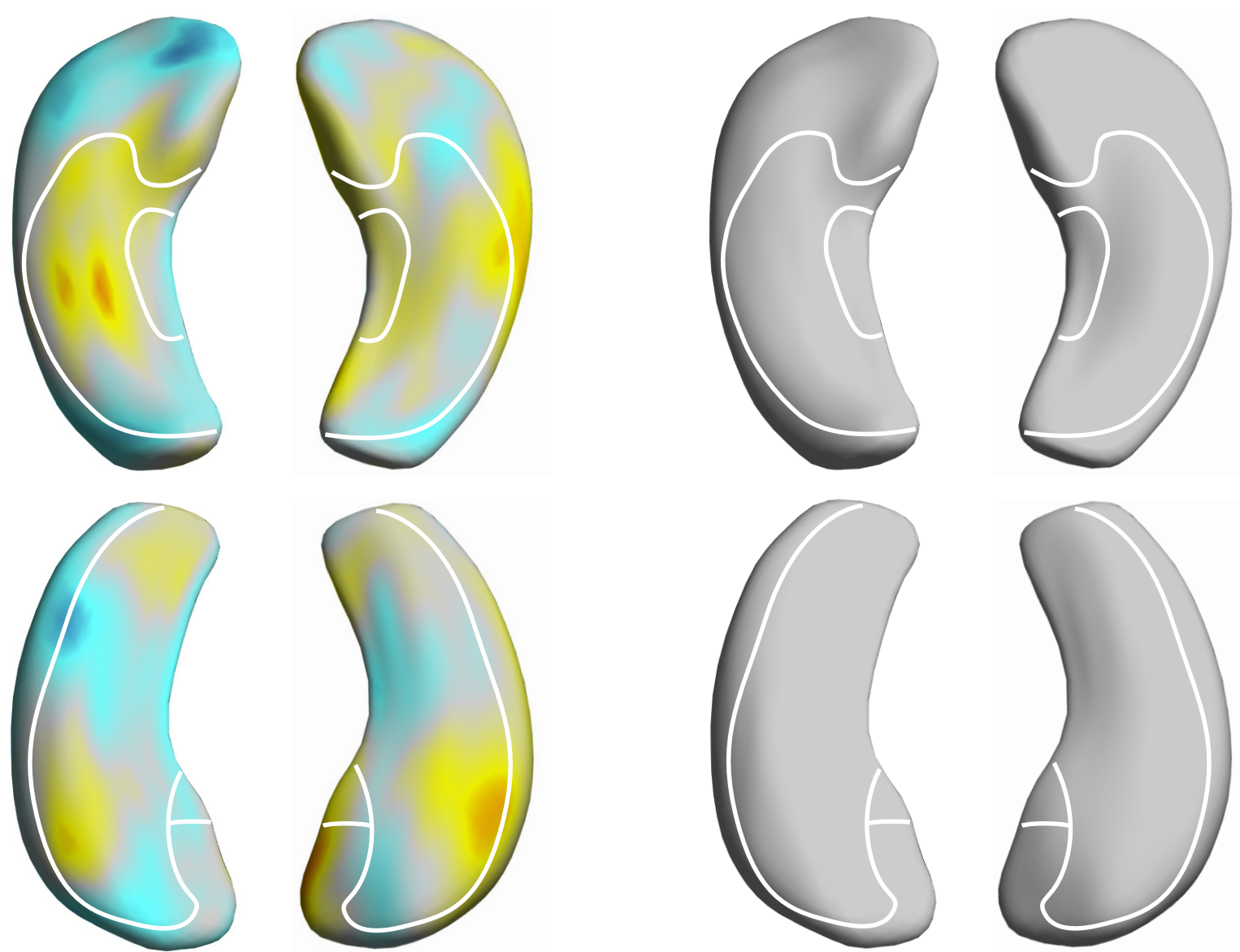

D Visual learning in left TLE patients (n=76)



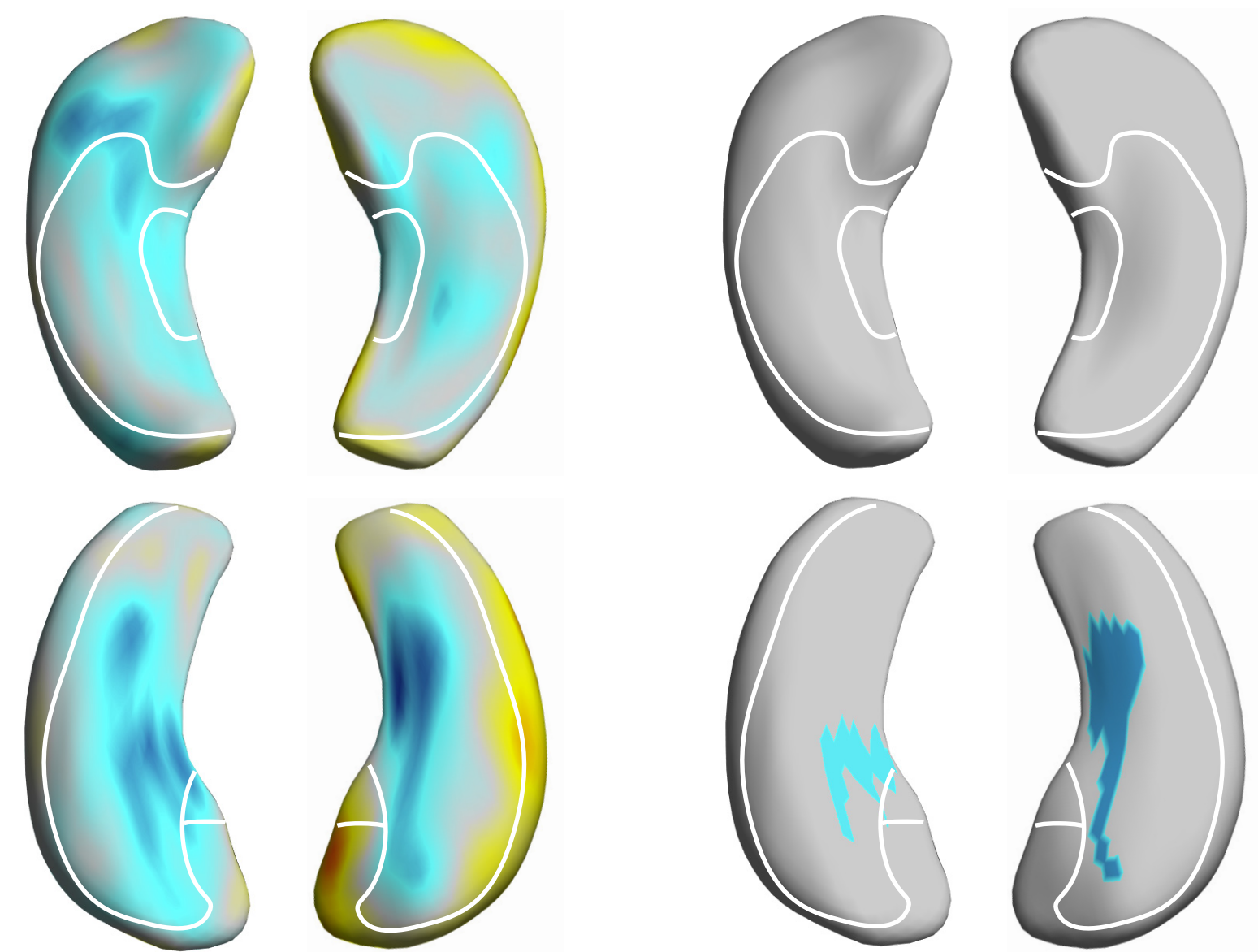

E Verbal learning in right TLE patients (n=69)



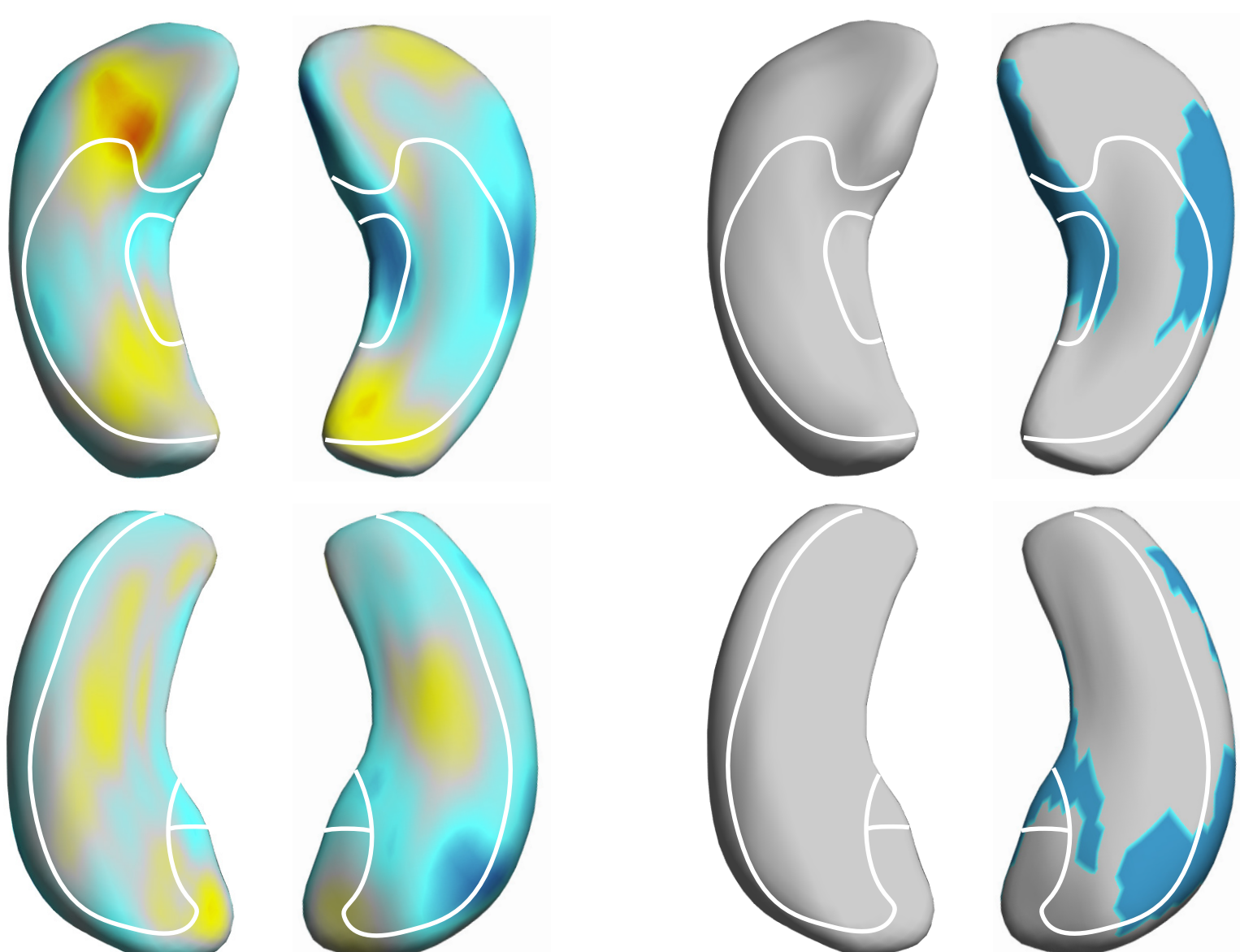

F Visual learning in right TLE patients (n=69)



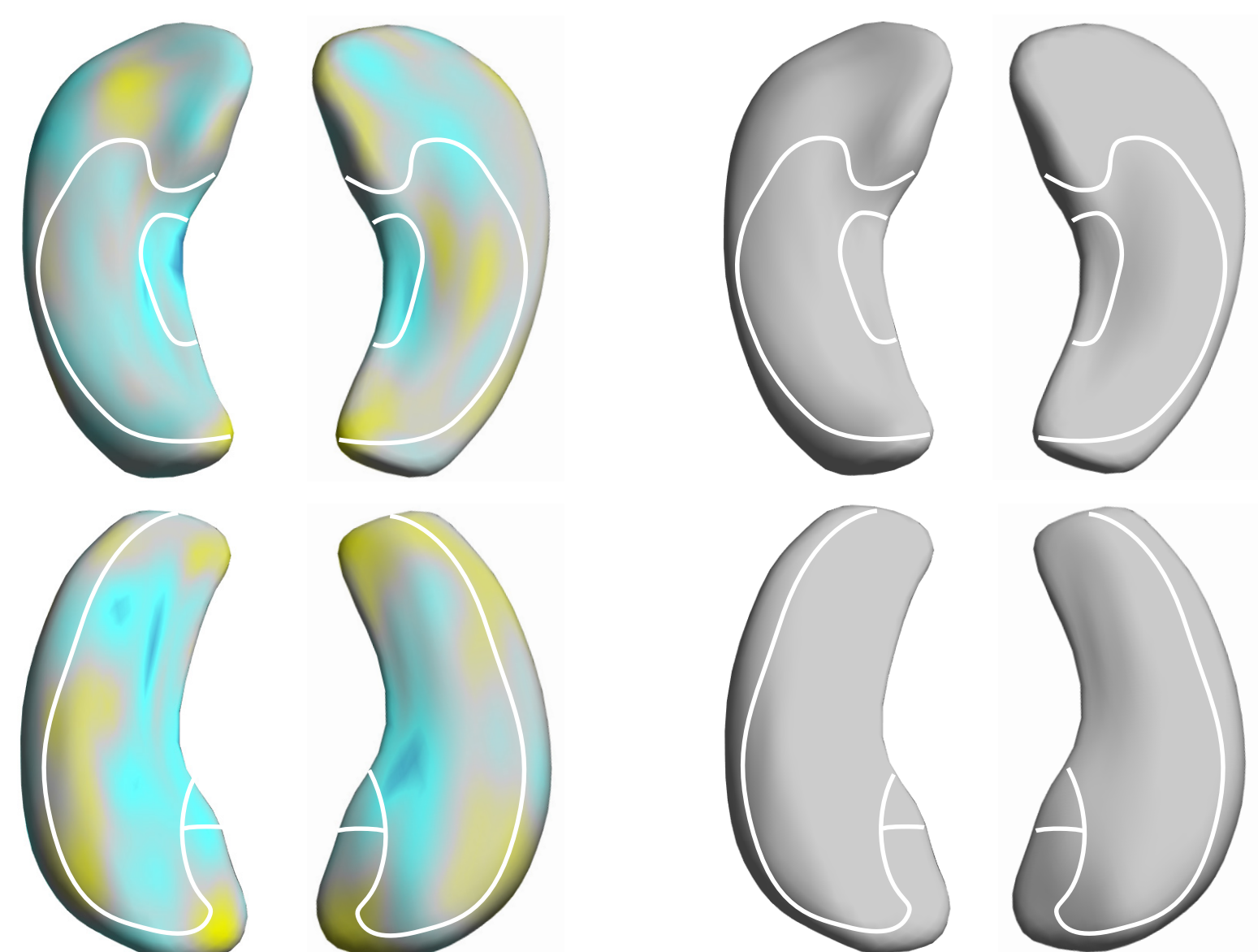

G Verbal recall in all TLE patients (n=145)



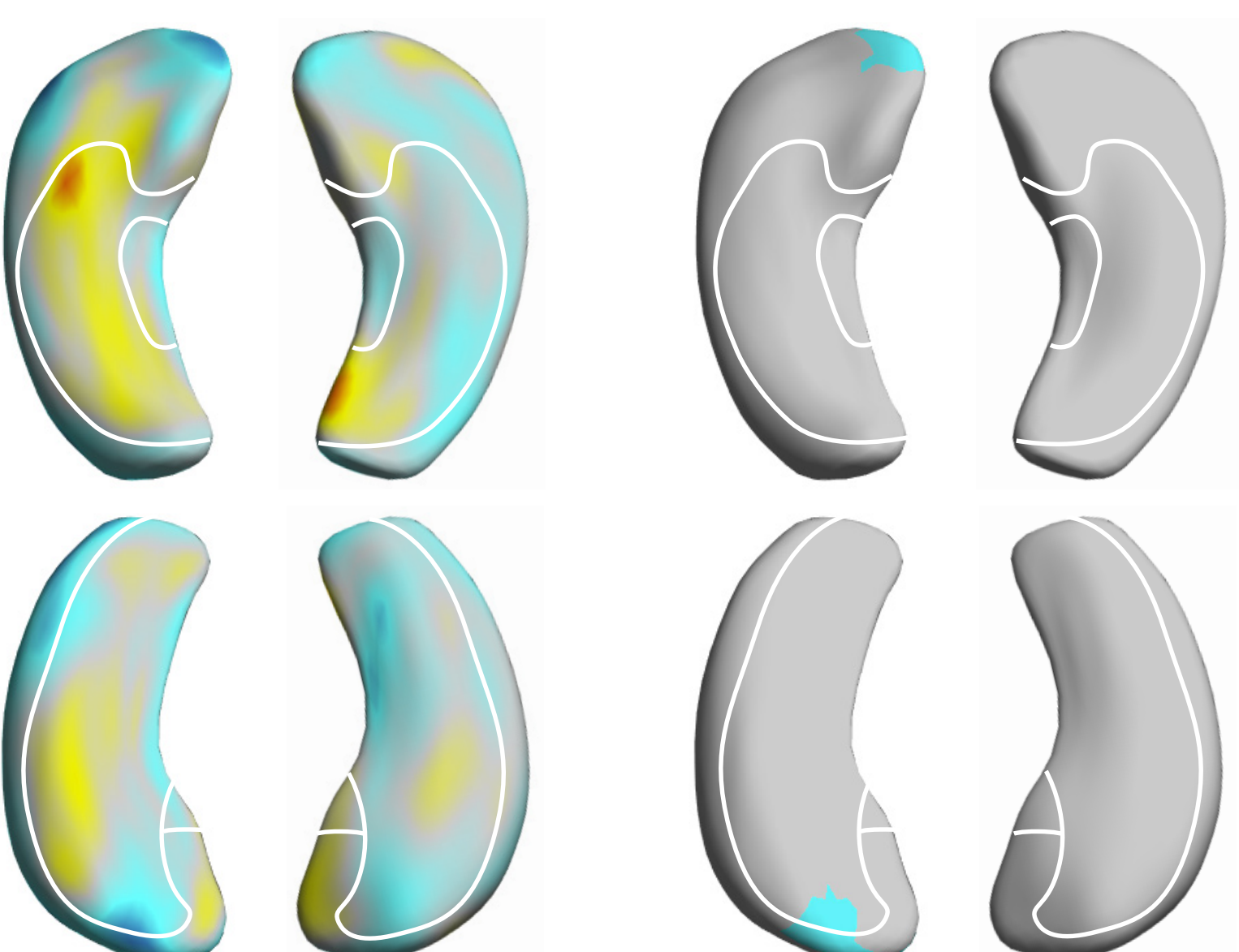

H Visual recall in all TLE patients (n=145)



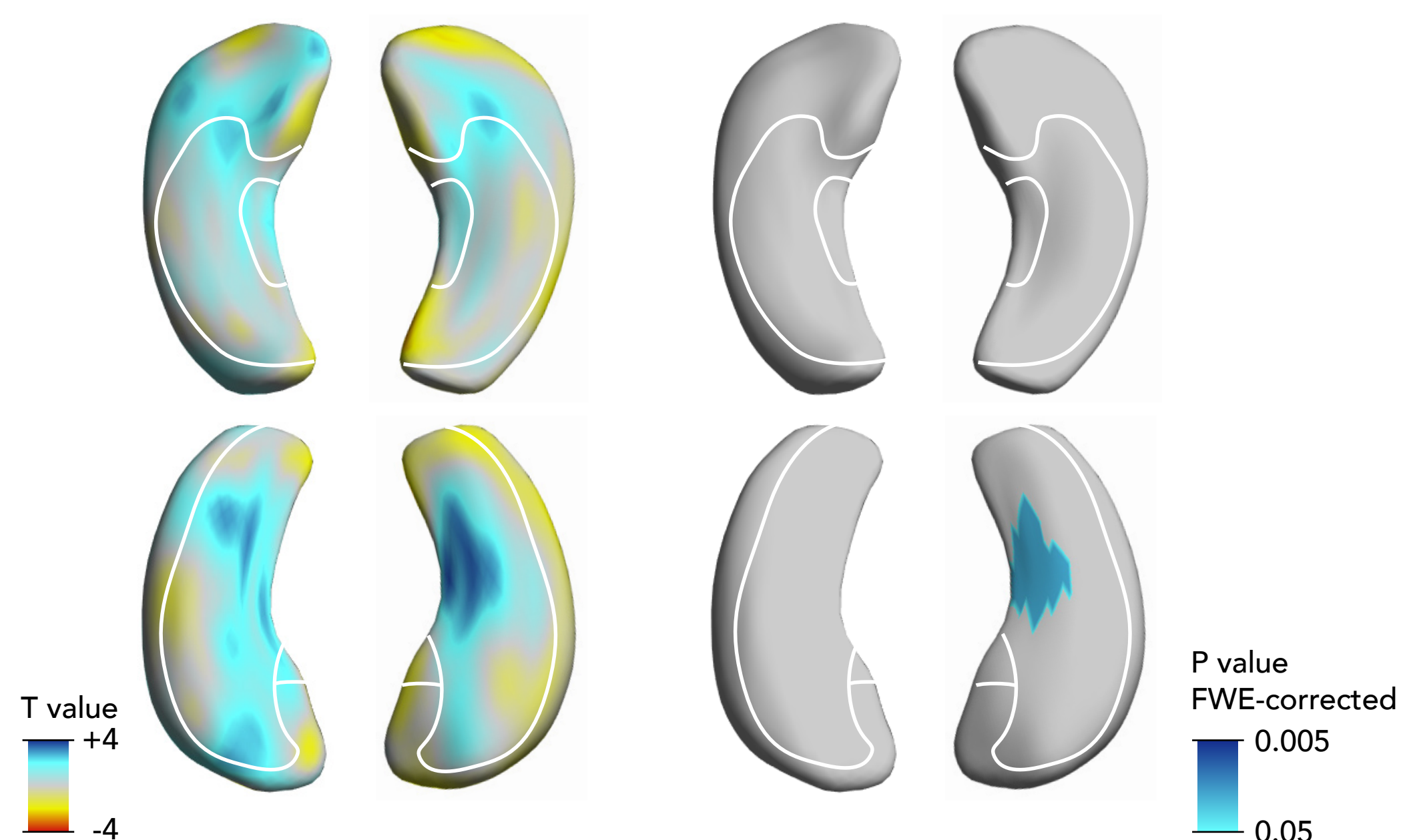

Verbal memory (T value map)

Verbal memory (P value map)

Visual memory (T value map)

Visual memory (P value map)

T value
+4
-4

P value
FWE-corrected
0.005
0.05

A Memory outcome after left temporal lobe resection (n=55)



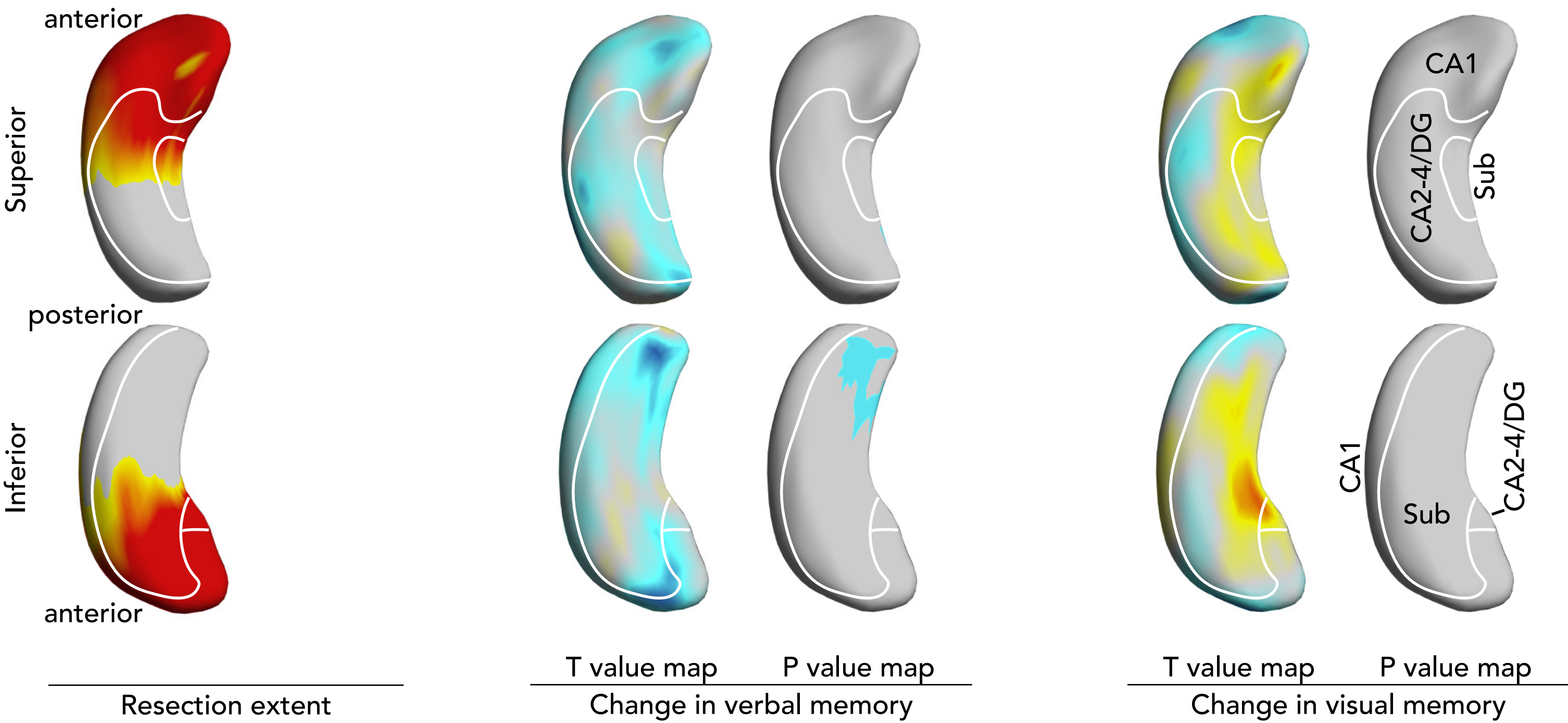

B Memory outcome after right temporal lobe resection (n=54)



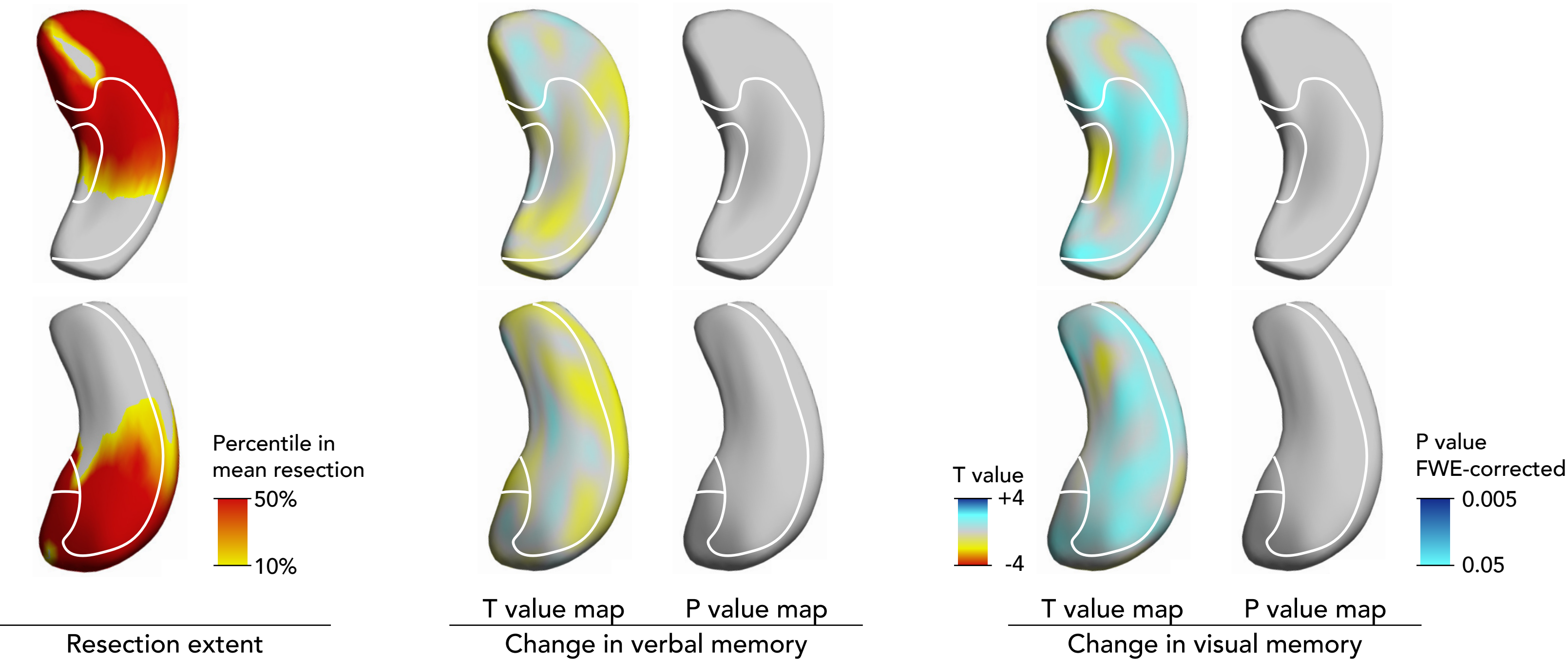

A Patient with poor verbal memory



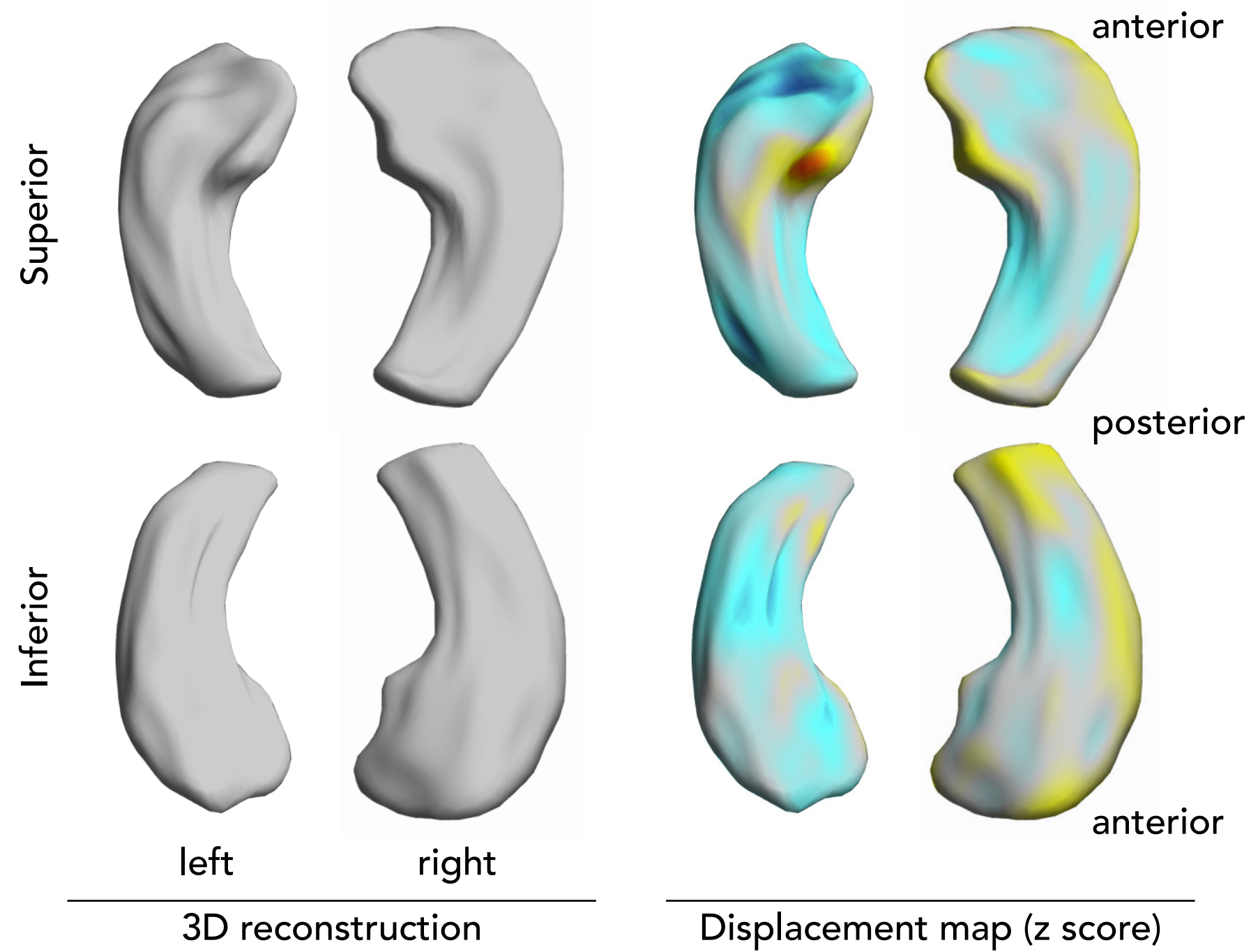

B Patient with postoperative verbal memory decline



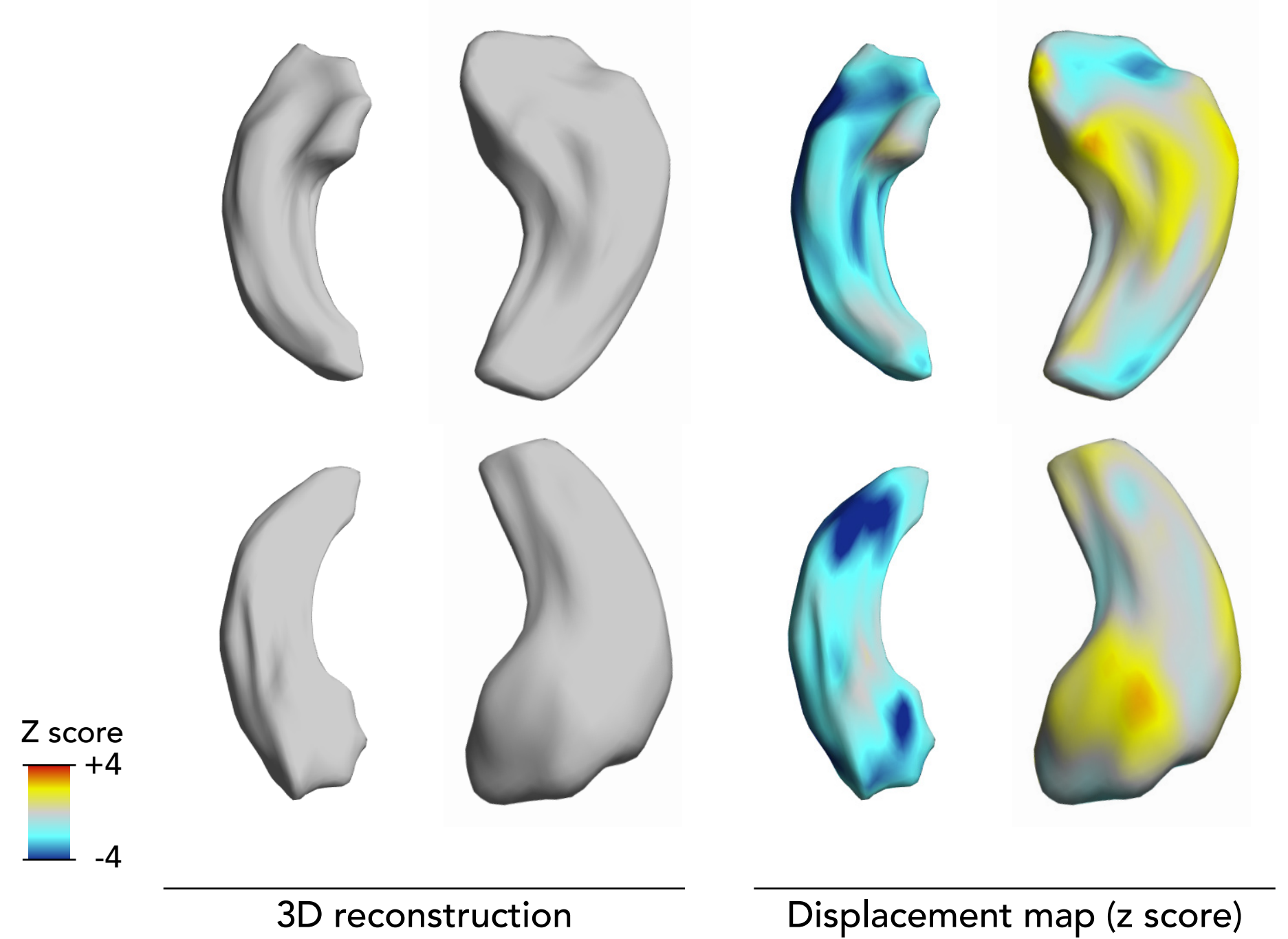

C Patient with poor visual memory



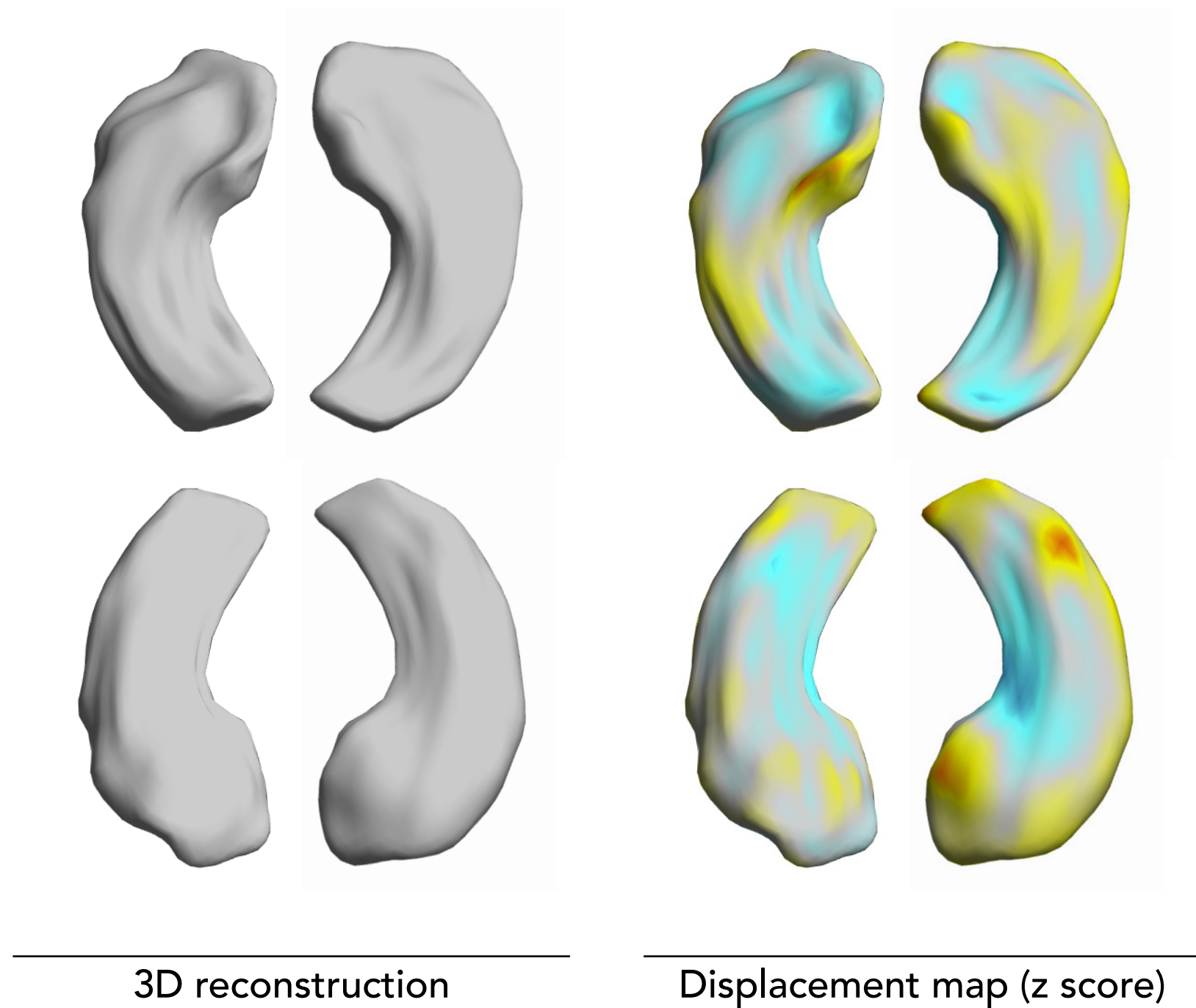

D Healthy volunteer with normal memory



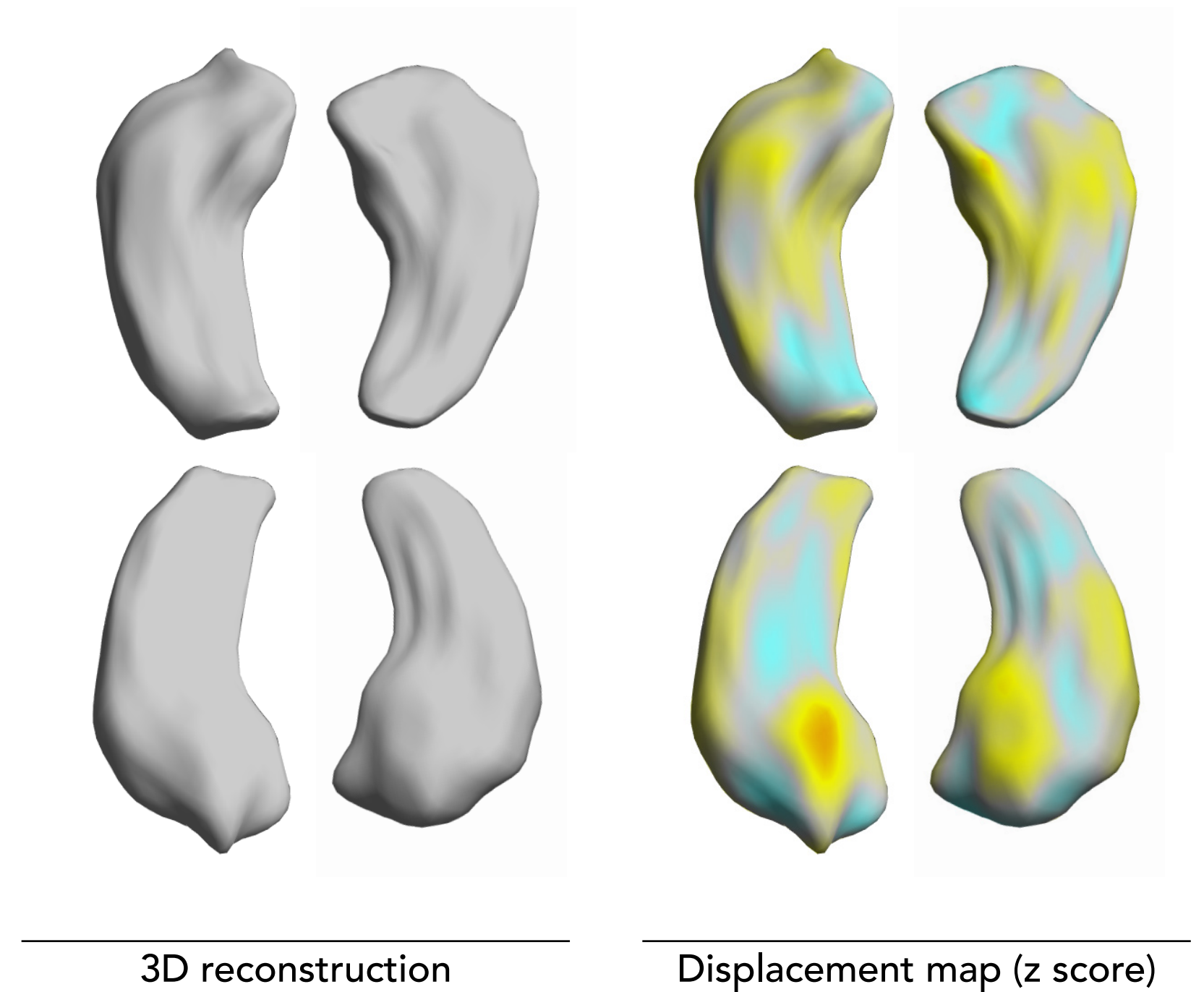

Supplementary Table 1: Review of quantitative histology studies analysing the association of hippocampal subfields neuronal counts and verbal/visual memory.

Study	Participants	Analysed regions/subfields	Outcome	Conclusions
Sass et al. 1990	TLE (n=35), L (n=18), R (n=17)	CA1, CA2, CA3, the hilar area, granule cell layer of the area dentata	vSRT	Association between neuronal density in CA3 and the hilar area in the dominant hemisphere and presurgical verbal memory impairment.
Sass et al. 1991	TLE (n= 46), L (n=21), R (n=25)	CA1, CA2, and CA3; the hilum; and the dentate granule cell layer	Brief memory assessment during IAP	Association between neuronal density in CA3 and memory scores.
Sass et al. 1992	TLE (n=59), L (n=28), R (n=31)	CA1, CA2, CA3, the hilar area and the granular layer of area dentata	BNT, WAIS-R, WMS	Association between neuronal density in CA3 and the hilar area with percent retention scores in left TLE.
O'Rourke et al. 1993	TLE (n=23)	CA1, CA2, and CA3; the hilum; and the dentate granule cell layer	Brief memory assessment during IAP	Association between neuronal density in the hilar and dentate granule regions with the degree of unilateral memory impairment ipsilateral to the seizure focus.
Sass et al. 1995	TLE with structural lesions (n=22)	CA1, CA2, CA3, the hilar area, and the granule layer of area dentata	vSRT, WMS	Association between neuronal density in CA1 and Longlong term retrieval.
Baxendale et al. 1998	TLE-HS (n=47), L (n=24), R (n=24)	CA1, CA4	WAIS-R, AMIBP, GNT	Association between neuronal density in CA1 in the left hemisphere with scores on immediate and delayed recall of story.
Zentner et al. 1999	TLE (n=40), L (n=20), R (n=20)	CA1–CA4 sectors, dentate fascia, and subiculum	Verbal memory: VLMT, Visual memory: DCS-R	Association between neuronal density of left CA1, subiculum, and dentate gyrus with verbal memory performance (learning capacity, recall after delay, and recognition). CA2, CA3, and CA4 correlated with visual recognition.
Pauli et al. 2006	TLE (n=24)	CA1, CA2, and CA3; the hilum; and the dentate granule cell layer	Brief memory assessment during IAP	Association between neuronal density of the dentate gyrus, CA1, and CA3 with memory scores.
Coras et al. 2014	TLE (n=100), L (n=45), R (n=55)	CA1, CA2, CA3 and CA, the internal and external limbs of the DG, subiculum	Berlin Amnesia Test	Association between neuronal loss affecting all hippocampal subfields (HS ILAE Type 1) and predominant cell loss in CA4 partially affecting also CA3 and DG (HS ILAE Type 3) with reduced declarative memory. No association between CA1 predominant cell loss (HS ILAE Type 2) with declarative memory.
Witt et al. 2014	mTLE (n= 104), L (n=53), R (n=49)	CA1, CA2, CA3, CA4, internal and external limb of the DG	Verbal memory: VLMT, Visual memory: DCS-R	The overall pathological status of the left hippocampus correlated with verbal memory scores. A superior role of a single hippocampal subregion or cell loss pattern was not found.
Comper et al. 2017	mTLE (n=72), L (n=36), R (n=36)	CA1, CA2, CA3, CA4	RAVLT and Logical Memory, Complex Rey Figure	Association between neuronal density of left CA1 with Logical Memory and RAVLT delayed recall. Association between right CA1 subfield and Complex Rey Figure immediate recall scores.

TLE= temporal lobe epilepsy, L = left, R= right, HS=Hippocampal sclerosis, CA= cornu ammoni, DG = Dentate Gyrus, ERC= entorhinal cortex, vSRT= verbal selective reminding test, WAIS-R= Wechsler Adult Intelligence Scale-Revised, AMIBP= Adult Memory and Information Processing Battery, DCS-R= Diagnosticum für Cerebralschädigung, VLMT=Verbaler Lern- und Merkfähigkeitstest, which represents a German equivalent to the Rey auditory verbal learning test, RAVLT= Rey Auditory Verbal Learning Test, BNT= Boston naming test, WMS= Wechsler Memory Scale, GNT= graded naming test, RBANS= Repeatable Battery for the Assessment of Neuropsychological Status, DGint= internal limb of the dentate gyrus, DGext= external limb of the dentate gyrus, ILAE= International League Against Epilepsy.

Supplementary Table 2: *Association of pathology with presurgical memory performance.*

	All TLE			LTLE			RTLE		
	Non-lesional (n=112)	Lesional (n=33)	P value	Non-lesional (n=58)	Lesional (n=18)	P value	Non-lesional (n=54)	Lesional (n=15)	P value
Verbal memory	47.2 ± 11.8	47.0 ± 12.5	0.94	45.7 ± 12.1	44.4 ± 13.3	0.70	48.8 ± 11.4	50.2 ± 11.1	0.68
Visual memory	33.1 ± 8.4	35.2 ± 6.8	0.20	34.2 ± 8.2	37.2 ± 5.3	0.15	32.0 ± 8.6	32.8 ± 7.8	0.74
Verbal memory recall	9.3 ± 3.8	9.3 ± 3.6	0.95	8.5 ± 4.3	8.2 ± 3.9	0.84	10.2 ± 3.1	10.7 ± 2.8	0.59
Visual memory recall	6.5 ± 2.8	7.1 ± 2.1	0.27	6.6 ± 2.8	7.4 ± 1.6	0.26	6.4 ± 2.8	6.7 ± 2.6	0.70

Non-lesional cases include cases with hippocampal sclerosis or normal pathology/MRI. Lesional cases include patients with lesions other than hippocampal sclerosis.

Data on language lateralization was determined using language fMRI and was available in 59/76 (78%) of LTLE cases. In 48/59 (81%) LTLE patients the left hemisphere was language dominant, in 11/59 (11%) language was atypical lateralized. There were no differences in presurgical memory performance between groups with typical and atypical language lateralization. Although patients with atypically localized language had a slightly smaller risk of verbal memory decline after surgery (45% vs. 59%), the difference was not significant ($p=0.27$). See Supplementary Table 2 for details.

Supplementary Table 3: *Association of atypical language lateralization with pre- and postsurgical memory scores in LTLE.*

	LTLE with left dominant language (n=48)	LTLE with atypical language lateralisation (n=11)	P value
Neuropsychometry before surgery			
Verbal memory	45.0 \pm 10.0	47.4 \pm 11.1	0.30
Visual memory	31.4 \pm 8.0	33.2 \pm 6.9	0.29
Verbal memory recall	8.6 \pm 3.6	9.0 \pm 3.1	0.62
Visual memory recall	6.4 \pm 2.6	6.6 \pm 3.0	0.81
Neuropsychometry 1 year after surgery (data in 86 subjects)			
Change in verbal memory	-4.5 \pm 10.5	-1.7 \pm 13.0	0.32
Change in visual memory	-1.6 \pm 6.9	-2.7 \pm 6.4	0.54
RCI decline verbal memory	48 (59%)	(45%)	0.27
RCI decline visual memory	11 (17%)	3 (15%)	0.86