



**University of  
Zurich**<sup>UZH</sup>

**Zurich Open Repository and  
Archive**

University of Zurich  
University Library  
Strickhofstrasse 39  
CH-8057 Zurich  
[www.zora.uzh.ch](http://www.zora.uzh.ch)

---

Year: 2020

---

## **Limited Impact of Serial Follow-Up Imaging in Clinically Stable Patients With Brainstem Cavernous Malformations**

Velz, Julia ; Vasella, Flavio ; Yang, Yang ; Neidert, Marian Christoph ; Regli, Luca ; Bozinov, Oliver

**Abstract:** Background: Clinical management of patients with brainstem cavernous malformations (BSCM) is often challenging due to the unpredictable clinical course and lack of high-quality evidence. Nevertheless, radiologic follow-up is often performed routinely. The objective of this work was to investigate whether active follow-up by serial imaging is justified and how planned imaging will impact clinical decision making in absence of clinical progression. Methods: We included all consecutive patients with BSCM treated and followed at our Department between 2006 and 2018. Results: Of 429 patients with CCM, 118 were diagnosed with BSCM (27.5%). Patients were followed for a mean of 8.1 ( $\pm$  7.4 SD) years. Conservative treatment was recommended in 54 patients over the complete follow-up period, whereas 64 patients underwent surgical extirpation of BSCM. In total, 75 surgical procedures were performed. Over a period of 961 follow-up years in total, routinely performed follow-up MRI in clinically stable patients did not lead to a single indication for surgery. Conclusion: Due to the difficult-to-predict clinical course of patients with BSCM and the relatively high risk associated with surgery, routine imaging is unlikely to have any influence on surgical decision making in clinically stable patients with BSCM.

DOI: <https://doi.org/10.3389/fneur.2020.00789>

Posted at the Zurich Open Repository and Archive, University of Zurich

ZORA URL: <https://doi.org/10.5167/uzh-192529>

Journal Article

Published Version



The following work is licensed under a Creative Commons: Attribution 4.0 International (CC BY 4.0) License.

Originally published at:

Velz, Julia; Vasella, Flavio; Yang, Yang; Neidert, Marian Christoph; Regli, Luca; Bozinov, Oliver (2020). Limited Impact of Serial Follow-Up Imaging in Clinically Stable Patients With Brainstem Cavernous Malformations. *Frontiers in Neurology*, 11:789.

DOI: <https://doi.org/10.3389/fneur.2020.00789>



# Limited Impact of Serial Follow-Up Imaging in Clinically Stable Patients With Brainstem Cavernous Malformations

Julia Velz<sup>1,2†</sup>, Flavio Vasella<sup>1,2†</sup>, Yang Yang<sup>1,2</sup>, Marian Christoph Neidert<sup>1,2</sup>, Luca Regli<sup>1,2</sup> and Oliver Bozinov<sup>1,2\*</sup>

<sup>1</sup> Department of Neurosurgery, University Hospital Zurich, Zurich, Switzerland, <sup>2</sup> Clinical Neuroscience Center, University of Zurich, Zurich, Switzerland

## OPEN ACCESS

### Edited by:

Jean-Claude Baron,  
University of Cambridge,  
United Kingdom

### Reviewed by:

Vanessa Cano Nigenda,  
Instituto Nacional de Neurología y  
Neurocirugía Manuel Velasco  
Suárez, Mexico  
Antonio Arauz,  
Instituto Nacional de Neurología y  
Neurocirugía Manuel Velasco  
Suárez, Mexico

### \*Correspondence:

Oliver Bozinov  
oliver.bozinov@kssg.ch

†These authors have contributed  
equally to this work

### Specialty section:

This article was submitted to  
Stroke,  
a section of the journal  
Frontiers in Neurology

Received: 03 March 2020

Accepted: 25 June 2020

Published: 06 August 2020

### Citation:

Velz J, Vasella F, Yang Y, Neidert MC,  
Regli L and Bozinov O (2020) Limited  
Impact of Serial Follow-Up Imaging in  
Clinically Stable Patients With  
Brainstem Cavernous Malformations.  
Front. Neurol. 11:789.  
doi: 10.3389/fneur.2020.00789

**Background:** Clinical management of patients with brainstem cavernous malformations (BSCM) is often challenging due to the unpredictable clinical course and lack of high-quality evidence. Nevertheless, radiologic follow-up is often performed routinely. The objective of this work was to investigate whether active follow-up by serial imaging is justified and how planned imaging will impact clinical decision making in absence of clinical progression.

**Methods:** We included all consecutive patients with BSCM treated and followed at our Department between 2006 and 2018.

**Results:** Of 429 patients with CCM, 118 were diagnosed with BSCM (27.5%). Patients were followed for a mean of 8.1 ( $\pm$  7.4 SD) years. Conservative treatment was recommended in 54 patients over the complete follow-up period, whereas 64 patients underwent surgical extirpation of BSCM. In total, 75 surgical procedures were performed. Over a period of 961 follow-up years in total, routinely performed follow-up MRI in clinically stable patients did not lead to a single indication for surgery.

**Conclusion:** Due to the difficult-to-predict clinical course of patients with BSCM and the relatively high risk associated with surgery, routine imaging is unlikely to have any influence on surgical decision making in clinically stable patients with BSCM.

**Keywords:** brainstem cavernous malformations, BSCM, cerebral cavernous malformations, imaging, follow-up

## INTRODUCTION

Cerebral cavernous malformations (CCM) are among the most common vascular lesions of the central nervous system (CNS). While a majority of CCM are located supratentorially, a significant subset comprising ~15–18% of all intracranial CCM affect the brainstem (1). The clinical management of brainstem cavernous malformations (BSCM) poses a particular challenge. Given the highly eloquent anatomy with high density of cranial nerve nuclei and fiber tracts within the brainstem, even small BSCM hemorrhages can cause severe neurological symptoms. Furthermore, BSCM are associated with an increased risk of hemorrhage compared to CCM in other locations (1–3). It is unknown whether this is due to the fact that CCM hemorrhages that cause significant symptomatology in the brainstem would go unnoticed in an ineloquent

supratentorial location, implying that supratentorial CCM hemorrhages are underdiagnosed relative to those in the brainstem. In any case, it is known that especially recurrent BSCM hemorrhages often create a pattern of progressive neurological decline, with most patients never returning to their prehemorrhage baseline (2, 4).

Risk assessment with regard to morbidity and mortality is essential to balance the risk of surgery against the natural history of BSCM when deciding whether or not to offer surgery. The decision to recommend surgery is difficult and depends on a number of factors such as patient presentation, lesion size, accessibility, distance to the pial or ependymal surface, history of repetitive hemorrhage and surgeon expertise, among others. However, assessing and discussing the indication for surgical treatment of BSCM is beyond the scope of the manuscript (1–3).

In cases of unclear distinction of BSCM from that of BSCM mimics due to initial acute brainstem hemorrhage, follow-up MRI within 3 months is recommended to confirm the diagnosis of BSCM (5–7).

As the clinical course of patients with BSCM is unpredictable and high-quality evidence is lacking, it is unclear whether or not active, serial clinical and radiological follow-up should be recommended in the further course. Currently, indication and timing of follow-up imaging in patients with BSCM is likely based on individual judgment.

Given the lack of literature on follow-up strategies for patients with BSCM (8), the objective of this study was to critically address whether serial follow-up imaging in clinically stable patients with BSCM is justified and how frequently imaging will influence clinical decision making in these cases.

## MATERIALS AND METHODS

### Study Design and Patient Population

The present work is an observational, retrospective single-center study encompassing all patients with CCM that presented to our institution between 2006 and 2018. Inclusion criteria were as follows: Radiological or histological diagnosis of BSCM (1) and availability of follow-up data (2). Diagnosis of BSCM was confirmed by a board-certified neuroradiologist on imaging, and histologically by a board-certified neuropathologist when tissue was available for analysis.

### Data Collection

The medical history of each patient was analyzed for age, gender and clinical symptoms. In addition, date of first diagnosis, date of first contact to any neurosurgical department, date of last follow-up, as well as the number and dates of MRI-studies were collected. MRI-studies always comprised at least T1-weighted imaging (with and without contrast enhancement), T2-weighted imaging, and gradient echo sequences in all three planes (axial, coronal and sagittal) or susceptibility-weighted imaging (SWI). The dates and indications for each

surgical intervention were obtained, as was the type of patient contact—being elective (outpatient consultation), referral to our institution for second opinion, or emergency (in-patient consultation/emergency room).

### Patient Management

At our department, we tend to recommend conservative management to patients with BSCM in absence of severe neurological deficits, and we restrain from operating after the first hemorrhage or when spontaneously improving neurological deficits occur. In cases of recurrent BSCM hemorrhage surgical treatment is further evaluated and discussed.

We perform routine radiological and clinical follow-up 6 months after initial diagnosis of BSCM and yearly in patients with known BSCM, comprising both MRI studies and consultation with a specialized neurosurgeon.

### Statistical Analysis

Descriptive statistical analysis was performed with IBM SPSS Statistics version 20.0 (IBM Corp., Armonk, New York, USA).

## RESULTS

### Study Population and Patient Demographics

Four hundred and twenty-nine patients with CCM were seen at our institution between 2006 and 2018. Of those,  $n = 118$  (27.5%) patients harbored BSCM, fulfilled the above-mentioned criteria for this study and were included in the analysis (**Figure 1**). The mean age at first diagnosis was 41.1 years ( $\pm 17.11$  SD; range 7.46–84.64); 44.9% of the patients were male (**Table 1**). The mean follow-up was 8.1 ( $\pm 7.4$  SD) years per patient. The total follow-up time was 961 person-years.

### Clinical Management—Conservative and Operative Group

Conservative treatment was performed in 54 patients, while 64 patients underwent surgical resection of the BSCM (**Figure 1**). In the conservatively treated patient cohort, 17 patients (31.5%) stayed free of symptoms during FU, whereas 37 patients (68.5%) presented with neurological deficits. BSCM hemorrhage occurred in 41 (75.9%), whereas in 13 patients (24.1%) no BSCM hemorrhage was observed. During follow-up, an increase of size of the BSCM was radiologically confirmed in 15 patients (27.8%).

Among the 64 patients, 75 surgical procedures related to BSCM were performed in total, including 10 patients having undergone multiple surgeries. Two surgeries were performed due to the BSCM but without the aim of surgically resecting the BSCM (1 third ventriculocisternostomy, 1 external ventricular drain placement). In 9 instances, multiple surgeries were performed due to previously incompletely resected BSCM.

Surgery was performed within 3 months after initial diagnosis of BSCM in 38 patients, and at later stages of follow-up (>3 months) in 26 patients.

**Abbreviations:** BSCM, Brainstem cavernous malformations; CCM, cerebral cavernous malformations; cMRI, cerebral magnetic resonance imaging; CNS, central nervous system; KPS, Karnofsky Performance Scale; mRS, modified Rankin Scale; NIHSS, National Institutes of Health Stroke Scale.



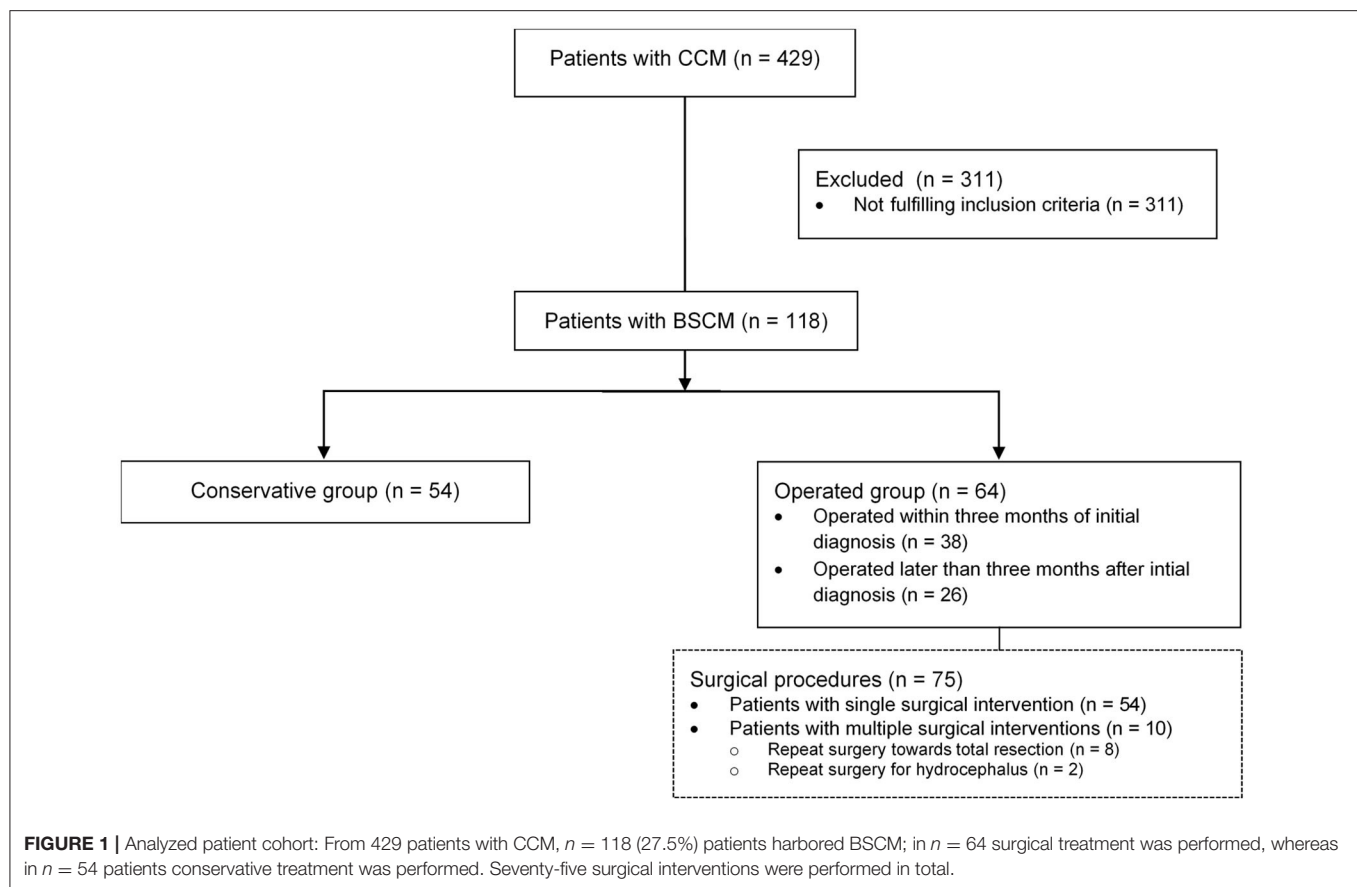

## Surgical Intervention Due to (Recurrent) BSCM Hemorrhage

Among the 64 patients that had undergone surgery, in 62 patients (96.8%) indication for surgical extirpation of the BSCM was done based on no-routine imaging that was performed in the context of clinical worsening (based on the KPS, mRS and NIHSS) as a direct consequence of BSCM (recurrent) hemorrhage.

In two patients, BSCM diagnosis was made and follow-up performed abroad. In both cases BSCM resection was not performed due to the lack of surgical experience at the institution where the patient was initially treated. Thus, surgery was deferred and in the patients were followed-up including routinely performed imaging studies. After continuous clinical deterioration due to the recurrent BSCM hemorrhage, the patients were ultimately referred to our Department of Neurosurgery where microsurgical removal of the BSCM was performed after the first consultation.

## Impact of Planned Follow-Up Imaging on Surgical Decision Making

During 961 follow-up years of 118 patients with BSCM, routinely performed follow-up MRI in clinically stable (= no clinical worsening based on the KPS, mRS and NIHSS) patients did not lead to a single indication for surgery.

## DISCUSSION

The clinical course of patients with BSCM is difficult to predict and high quality evidence on follow-up management of BSCM is lacking (9). To date, there is no consensus on the best management for BSCM. The aim of this study was therefore to critically appraise the clinical management of patients with BSCM.

Currently, indication and timing of follow-up imaging in this patient population is highly individualized as relatively little convincing data is available to make evidence-based recommendations. Clinical management of patients with BSCM is thus largely based on the treating physician's subjective judgement, which aims at integrating relevant factors such as a patient's quality of life, size and location of the BSCM, previous hemorrhages and patient preference to make treatment recommendations. In the absence of indication for immediate surgical intervention, the two strategies most frequently pursued involve either active follow-up and serial imaging on a regular basis, or performing imaging studies only with new onset of suggestive symptoms such as atypical headache or new neurological deficit (8, 10). Independent of the specific approach recommended, patients should be treated at a neurosurgical referral center with experience in the clinical management of BSCM, given the rarity of BSCM and the complexity of its management (11).

**TABLE 1 |** Baseline patient characteristics.

|   |                                       |             |
|---|---------------------------------------|-------------|
| Age in years (mean $\pm$ SE)  | 41.1                                  | $\pm$ 17.11 |
|   | No. of patients<br>(Total number 118) | %           |
| Sex   |                                       |             |
| Male  | 53                                    | 44.9%       |
| Female  | 65                                    | 55.1%       |
| Symptomatic   | 17                                    | 14.4%       |
| Asymptomatic  | 101                                   | 85.6%       |
| Conservative treatment  | 54                                    | 45.8%       |
| Surgical treatment  | 64                                    | 54.2%       |
| • Within 3 months after initial diagnosis                           | 38                                    |             |
| • During Follow-Up  | 26                                    |             |
| Indication for surgical treatment based on                          |                                       |             |
| • No-routine performed MRI  | 62                                    |             |
| • External “routinely” performed MRI                                | 2                                     |             |
| • No data   | 0                                     |             |
| Indication for surgical treatment due                               |                                       |             |
| • (Recurrent) Hemorrhage with new/progressive neurological symptoms | 64                                    |             |
| • No data   | 0                                     |             |
| Follow-up time in years (mean $\pm$ SD)                             | 8.1                                   | 7.4         |

Based on general recommendations for patients with CCM (8), we have typically performed routine follow-up imaging to monitor growth dynamics or asymptomatic hemorrhages in patients with BSCM at our institution. However, as there are no predictive models available for BSCM, it is unclear which radiographic changes predict a clinical course where immediate or early surgery is superior to conservative management with regard to clinical outcome. We hypothesized that, as a consequence, routine follow-up imaging will only lead to the decision to surgically treat the patient in very rare cases, if any.

In the cohort of 118 patients with BSCM treated at our institution a slight majority (54.2%) underwent surgery during a total of 961 years, whereas 46.8% were treated conservatively.

Of the 64 patients that were surgically treated for BSCM, in the overwhelming majority (96.8%) indication for surgery was done based on non-routine imaging that was performed in the context of new or progressive symptoms due to BSCM hemorrhage. Two patients, which were initially treated abroad, BSCM resection was not performed at the respective institution due to the lack of surgical experience. Ultimately, both patients underwent surgery after clinical deterioration and subsequent referral to our department. Therefore, during 961 follow-up years of 118 patients with BSCM, routinely performed follow-up MRI in clinically stable patients did not lead to a single indication for surgery.

The methodological limitations of retrospective and single-center cohorts, the heterogenous patient cohort and the lack of previously defined endpoints regarding clinical outcome represent significant limitations to this study. While the design of the present study does not allow for conclusions regarding the adequacy of the treatment decisions made, it can be clearly stated that the impact of routine follow-up imaging is very limited. These findings are in line with another study recently

published by our group. There, we addressed the question whether routinely performed imaging had an impact on surgical decision making in patients with multiple CCM and found that it is highly questionable as there is no evidence for therapeutic relevance (12).

In general, it is likely a reasonable strategy to avoid imaging studies in absence of a clear indication. While the imaging process in and of itself can already cause discomfort and be inconvenient to patients, cost-effectiveness will become increasingly important in the context of rising healthcare costs and financial pressure. Avoiding relatively expensive imaging studies with unclear value regarding decision-making may be an attractive option to reduce healthcare spending without impairing the quality of patient care. However, a prospective study with a large number of patients is warranted to confirm our results.

Furthermore, although generally considered safe, repeated use of gadolinium-based contrast-enhancing agents has been linked to MRI signal changes and deposition of gadolinium in the brain (13). While the clinical significance of these deposits remains unclear, the fact that repeat contrast-enhanced imaging is indeed associated with measurable changes provides an additional rationale to minimize the number of MRI performed on a patient.

Another important aspect to consider is the impact of routine follow-up imaging on patients' psychology. It is conceivable that many patients may prefer not to be reminded of their diagnosis on a regular basis if there is no therapeutic consequence to the regular follow-up visits. On the other hand, it is possible that some patients would value the certainty of knowing on a regular basis that the CCM has not grown, especially those patients that had previously undergone routine follow-up imaging for many years. Regular follow-up consultation visits focusing on clinical evaluation without imaging studies could be a reasonable option to strike a balance between routinely performed imaging and no follow-up visits at all. In any case, careful patient education and inclusion of the patient in the decision process will allow the treating physician to individually tailor the treatment plan to the patient.

## CONCLUSION

Routinely performed imaging in clinically stable patients with brainstem cavernoma had no impact on surgical decision making in this series. Therefore, it appears reasonable to limit clinical management to patient education and symptom-driven follow-up strategy.

## DATA AVAILABILITY STATEMENT

The datasets generated for this study are available on request to the corresponding author.

## ETHICS STATEMENT

This study was carried out in accordance with the recommendations of the University of Zurich. The protocol



was approved by the Cantonal Ethics Committee (KEK-ZH; 2017-00330).

## AUTHOR CONTRIBUTIONS

JV, FV, and OB: conception and design, acquisition of data, analysis and interpretation of data, and drafting the article. YY, MN, and LR: analysis and

interpretation of data and critically revising the article. All authors contributed to the article and approved the submitted version.

## FUNDING

This work was supported by the University Hospital of Zurich and the University of Zurich.

## REFERENCES

- Gross BA, Batjer HH, Awad IA, Bendok BR, Du R. Brainstem cavernous malformations: 1390 surgical cases from the literature. *World Neurosurg.* (2013) 80:89–93. doi: 10.1016/j.wneu.2012.04.002
- Garcia RM, Ivan ME, Lawton MT. Brainstem cavernous malformations: surgical results in 104 patients and a proposed grading system to predict neurological outcomes. *Neurosurgery.* (2015) 76:265–77. doi: 10.1227/NEU.0000000000000602
- Kearns KN, Chen C-J, Tvrdik P, Park MS, Kalani MYS. Outcomes of surgery for brainstem cavernous malformations. *Stroke.* (2019) 50:2964–6. doi: 10.1161/STROKEAHA.119.026120
- Abla AA, Lekovic GP, Turner JD, De Oliveira JG, Porter R, Spetzler RF. Advances in the treatment and outcome of brainstem cavernous malformation surgery: a single-center case series of 300 surgically treated patients. *Neurosurgery.* (2011) 68:403–14. doi: 10.1227/NEU.0b013e3181ff9cde
- Kumar S, Brinjikji W, Lanzino G, Flemming KD. Distinguishing mimics from true hemorrhagic cavernous malformations. *J Clin Neurosci.* (2020) 74:11–7. doi: 10.1016/j.jocn.2020.01.070
- Flemming KD, Kumar S, Lanzino G, Brinjikji W. Baseline and evolutionary radiologic features in sporadic, hemorrhagic brain cavernous malformations. *Am J Neuroradiol.* (2019) 40:967–72. doi: 10.3174/ajnr.A6076
- Wang SS, Yang Y, Velz J, Keller E, Luft AR, Regli L, et al. Management of brainstem haemorrhages. *Swiss Med Wkly.* (2019) 149:w20062. doi: 10.4414/smww.2019.20062
- Akers A, Al-Shahi Salman R, Awad IA, Dahlem K, Flemming K, Hart B, et al. Guidelines for the clinical management of cerebral cavernous malformations: consensus recommendations based on systematic literature review by the angioma alliance scientific advisory board clinical experts panel. *Neurosurgery.* (2017) 80:665–80. doi: 10.1093/neuros/nyx091
- Taslimi S, Modabbernia A, Amin-Hanjani S, Barker II F, Macdonald R. Natural history of cavernous malformation - systematic review and meta-analysis of 25 studies. *Neurology.* (2016) 86:1984–91. doi: 10.1212/WNL.0000000000002701
- Agazzi S, Maeder P, Villemure JG, Regli L. *De novo* formation and growth of a sporadic cerebral cavernous malformation: Implications for management in an asymptomatic patient. *Cerebrovasc Dis.* (2003) 16:432–5. doi: 10.1159/000072569
- Bozinov O, Hatano T, Sarnthein J, Burkhardt JK, Bertalanffy H. Current clinical management of brainstem cavernomas. *Swiss Med Wkly.* (2010) 140:20–2. doi: 10.4414/smww.2010.13120
- Velz J, Stienen MN, Neidert MC, Yang Y, Regli L, Bozinov O. Routinely performed serial follow-up imaging in asymptomatic patients with multiple cerebral cavernous malformations has no influence on surgical decision making. *Front Neurol.* (2018) 9:848. doi: 10.3389/fneur.2018.00848
- Gulani V, Calamante F, Shellock FG, Kanal E, Reeder SB. Gadolinium deposition in the brain: summary of evidence and recommendations. *Lancet Neurol.* (2017) 16:564–70. doi: 10.1016/S1474-4422(17)30158-8

**Conflict of Interest:** The authors declare that the research was conducted in the absence of any commercial or financial relationships that could be construed as a potential conflict of interest.

Copyright © 2020 Velz, Vasella, Yang, Neidert, Regli and Bozinov. This is an open-access article distributed under the terms of the Creative Commons Attribution License (CC BY). The use, distribution or reproduction in other forums is permitted, provided the original author(s) and the copyright owner(s) are credited and that the original publication in this journal is cited, in accordance with accepted academic practice. No use, distribution or reproduction is permitted which does not comply with these terms.