



Year: 2020

Immunohistochemical PSMA expression patterns of primary prostate cancer tissue are associated with the detection rate of biochemical recurrence with ⁶⁸Ga-PSMA-11-PET

Ferraro, Daniela A ; Rüschhoff, Jan H ; Muehlematter, Urs J ; Kranzbühler, Benedikt ; Müller, Julian ; Messerli, Michael ; Husmann, Lars ; Hermanns, Thomas ; Eberli, Daniel ; Rupp, Niels J ; Burger, Irene
A

Abstract: Prostate-specific membrane antigen (PSMA) targeted PET has a high detection rate for biochemical recurrence (BCR) of prostate cancer (PCa). Nevertheless, even at high prostate-specific antigen (PSA) levels (> 3 ng/ml), a relevant number of PSMA-PET scans are negative, mainly due to PSMA-negative PCa. Our objective was to investigate whether PSMA-expression patterns of the primary tumour on immunohistochemistry (IHC) are associated with PSMA-PET detection rate of recurrent PCa. **Methods:** Retrospective institutional review board approved single-centre analysis of patients who had undergone ⁶⁸Ga-PSMA-11-PET for BCR after radical prostatectomy (RPE) between 04/2016 and 07/2019, with tumour specimens available for PSMA-IHC. Clinical information (age, PSA-level, ongoing androgen deprivation therapy (ADT), Gleason score) and PSMA-IHC of the primary tumour were collected and their relationship to results from PSMA-PET (positive/negative) was investigated using a multiple logistic regression analysis. **Results:** 120 PSMA-PET scans in 74 patients were available for this analysis. Overall detection rate was 62% (74/120 scans), with a mean PSA value at scan time of 0.99 ng/ml (IQR 0.32-4.27). Of the clinical factors, only PSA-level and ADT were associated with PSMA-PET positivity. The percentage of PSMA-negative tumour area on IHC (PSMA%neg) had a significant association to PSMA-PET negativity (OR = 2.88, p < 0.001), while membranous PSMA-expression showed no association (p = 0.73). The positive predictive value of PSMA%neg 50% for a negative PSMA-PET was 85% (13/11) and for a PSMA%neg of 80% or more, 100% (9/9). **Conclusions:** PSMA-negative tumour area on IHC exhibited the strongest association with negative PSMA-PET scans, beside PSA-level and ADT. Even at very high PSA levels, PSMA-PET scans were negative in most of the patients with PSMA%neg 50%.

DOI: <https://doi.org/10.7150/thno.44584>

Posted at the Zurich Open Repository and Archive, University of Zurich

ZORA URL: <https://doi.org/10.5167/uzh-193331>

Journal Article

Published Version



The following work is licensed under a Creative Commons: Attribution 4.0 International (CC BY 4.0) License.

Originally published at:

Ferraro, Daniela A; Rüschoff, Jan H; Muehlematter, Urs J; Kranzbühler, Benedikt; Müller, Julian; Messerli, Michael; Husmann, Lars; Hermanns, Thomas; Eberli, Daniel; Rupp, Niels J; Burger, Irene A (2020). Immunohistochemical PSMA expression patterns of primary prostate cancer tissue are associated with the detection rate of biochemical recurrence with ⁶⁸Ga-PSMA-11-PET. *Theranostics*, 10(14):6082-6094.

DOI: <https://doi.org/10.7150/thno.44584>

Research Paper

Immunohistochemical PSMA expression patterns of primary prostate cancer tissue are associated with the detection rate of biochemical recurrence with ^{68}Ga -PSMA-11-PET

Daniela A. Ferraro^{1*}, Jan H. Rüschhoff^{2*}, Urs J. Muehlematter^{1,3}, Benedikt Kranzbühler⁴, Julian Müller¹, Michael Messerli¹, Lars Husmann¹, Thomas Hermanns⁴, Daniel Eberli⁴, Niels J. Rupp^{2#}, Irene A. Burger^{1,5#}✉

1. Department of Nuclear Medicine, University Hospital Zürich, University of Zürich, Zurich, Switzerland
2. Department of Pathology and Molecular Pathology, University Hospital Zurich, University of Zurich, Zurich, Switzerland.
3. Department of Interventional and Diagnostic Radiology, University Hospital Zurich, University of Zurich, Zurich, Switzerland
4. Department of Urology, University Hospital Zürich, University of Zurich, Zurich, Switzerland
5. Department of Nuclear Medicine, Kantonsspital Baden, Baden, Switzerland

*contributed equally to this work

#contributed equally to this work

✉ Corresponding author: Irene A. Burger, Department of Nuclear Medicine, University Hospital Zürich, Rämistrasse 100, 8091 Zürich, Switzerland. Phone: +41-44-2551111; Mail: irene.burger@usz.ch. ORCID: 0000-0001-8029-8692

© The author(s). This is an open access article distributed under the terms of the Creative Commons Attribution License (<https://creativecommons.org/licenses/by/4.0/>). See <http://ivyspring.com/terms> for full terms and conditions.

Received: 2020.02.05; Accepted: 2020.04.19; Published: 2020.05.15

Abstract

Prostate-specific membrane antigen (PSMA) targeted PET has a high detection rate for biochemical recurrence (BCR) of prostate cancer (PCa). Nevertheless, even at high prostate-specific antigen (PSA) levels (> 3 ng/ml), a relevant number of PSMA-PET scans are negative, mainly due to PSMA-negative PCa. Our objective was to investigate whether PSMA-expression patterns of the primary tumour on immunohistochemistry (IHC) are associated with PSMA-PET detection rate of recurrent PCa.

Methods: Retrospective institutional review board approved single-centre analysis of patients who had undergone ^{68}Ga -PSMA-11-PET for BCR after radical prostatectomy (RPE) between 04/2016 and 07/2019, with tumour specimens available for PSMA-IHC. Clinical information (age, PSA-level, ongoing androgen deprivation therapy (ADT), Gleason score) and PSMA-IHC of the primary tumour were collected and their relationship to results from PSMA-PET (positive/negative) was investigated using a multiple logistic regression analysis.

Results: 120 PSMA-PET scans in 74 patients were available for this analysis. Overall detection rate was 62% (74/120 scans), with a mean PSA value at scan time of 0.99 ng/ml (IQR 0.32-4.27). Of the clinical factors, only PSA-level and ADT were associated with PSMA-PET positivity. The percentage of PSMA-negative tumour area on IHC (PSMA_{%neg}) had a significant association to PSMA-PET negativity (OR = 2.88, $p < 0.001$), while membranous PSMA-expression showed no association ($p = 0.73$). The positive predictive value of PSMA_{%neg} $\geq 50\%$ for a negative PSMA-PET was 85% (13/11) and for a PSMA_{%neg} of 80% or more, 100% (9/9).

Conclusions: PSMA-negative tumour area on IHC exhibited the strongest association with negative PSMA-PET scans, beside PSA-level and ADT. Even at very high PSA levels, PSMA-PET scans were negative in most of the patients with PSMA_{%neg} $\geq 50\%$.

Key words: immunohistochemistry, PSMA-negative prostate cancer, PSMA PET, PSMA staining, restaging

Introduction

Prostate-specific membrane antigen (PSMA) is a type 2 integral membrane protein expressed in the cytoplasm of normal prostate tissue and particularly overexpressed on the cell membrane in prostate cancer (PCa) [1-4]. There is increasing evidence that PSMA-expression of the primary tumour is associated with a higher Gleason Score (GS) and a worse prognosis [5-10]. Recently, higher membranous PSMA-expression was not only associated with hormone resistant PCa, but also with an increase in defective DNA repair mutations, a further explanation why PSMA-expression seems to have a strong association to survival [9]. However, PSMA-expression is very heterogeneous with a marked inter- and inpatient heterogeneity [1]. Furthermore, increasing evidence shows that even within the same primary tumour PSMA-expression can be highly variable [11]. Therefore, the association between PSMA-expression of primary tumour and metastases is still not well understood. However, it is reasonable to hypothesize that metastasis of patients with a PSMA-negative primary tumour are more likely to also be PSMA-negative. Interestingly, in a recently published paper Paschalis et al. found that absence of PSMA-expression in the primary lesion on immunohistochemistry (IHC) at diagnosis was associated with a lack of PSMA expression on IHC in the metastasis in patients with castration-resistant disease [9].

PSMA expression in PCa has gained great importance in the past decade since PSMA binding tracers are increasingly used for positron emission tomography (PET) [12]. In patients with biochemical recurrence (BCR), PSMA-PET holds a high detection rate with an impact on disease management in around 50% of patients [13-15]. Detection and localization of lesions depend on prostate-specific antigen (PSA) level, with patient-based detection rates of around 50% with PSA levels ≤ 0.5 ng/ml and around 90% with PSA levels > 3 ng/ml [16, 17].

According to the literature, around 5-10% of primary PCa are PSMA-negative on IHC [8] and around 10% are negative on PSMA-PET despite high PSA levels [18, 19]. Even though PSMA-negative primary PCa is associated with a better prognosis [5, 8, 20], PSMA-negative recurrence represents a challenge due to false negative PSMA-PET scans. In some cases, after a first negative PSMA-PET, clinician and patient opt to postpone treatment initiation in attempt to localize disease in a subsequent examination [15, 21, 22]. Therefore, discrimination between negative PSMA-PET due to its limited spatial resolution of small tumour burden or due to PSMA-negative PCa could improve patient management.

The aim of our study is to investigate whether the immunohistochemical PSMA expression patterns on IHC of the primary tumour is associated with the ^{68}Ga -PSMA-11-PET positivity for BCR.

Patients and Methods

Study population

This retrospective single-centre cohort study included all consecutive patients referred to ^{68}Ga -PSMA-11-PET for BCR of PCa or PSA persistence after surgery between April 2016 and July 2019 who had previously undergone radical prostatectomy (RPE) at our institution. For patients who had had more than one ^{68}Ga -PSMA-11-PET for restaging, up to 3 scans were included per patient, including subsequent scans after a previously negative ^{68}Ga -PSMA-11-PET and further scans because of a new rise in PSA value after ^{68}Ga -PSMA-11-PET-guided treatment. ^{68}Ga -PSMA-11-PET for staging PCa were excluded, as well as patients with prostatectomy specimen not available for histopathological evaluation. For patients with nodal metastasis found by pelvic lymph node dissection (pLND), the largest nodal metastasis was included in histopathology analysis. The local ethics committee approved the study protocol and all patients had given a general written informed consent for retrospective use of their data (BASEC Nr. 2016-01776).

Study design

We collected relevant clinical data from patient's charts such as PSA level at scan time, tumour (modified) Gleason Score (GS) / respective ISUP/WHO prognostic grade group [23] and information regarding ongoing androgen deprivation therapy (ADT). Prostatectomy specimens were analysed for PSMA expression in the primary tumour on IHC. We classified ^{68}Ga -PSMA-11-PET for BCR as positive or negative according to the clinical reports. For the positive scans, maximum standard uptake value (SUV_{max}) was recorded for local recurrence and for the lesion with the highest SUV_{max} in case of metastasis, which were also characterized by localization (local lymph nodes (LN), distant LN, bone or visceral).

Imaging

Patients had undergone clinical routine ^{68}Ga -PSMA-11-PET/computed tomography (CT) on a Discovery VCT 690 PET/CT (GE Healthcare, Waukesha, WI, USA) or on a Discovery MI PET/CT (GE Healthcare, Waukesha, WI, USA) or ^{68}Ga -PSMA-11-PET/magnetic resonance (MR) (SIGNA PET/MR, GE Healthcare, Waukesha, WI, USA) after a single injection of ^{68}Ga -PSMA-11 (mean

dose \pm standard deviation (SD) 130 ± 18 MBq, range 81–171 MBq). The institutional protocol is in agreement with the EANM and SNMMI procedure guidelines [24]. Details are given in the supplements.

Imaging analysis

The acquired PET/CT and PET/MR images were analysed in a dedicated review workstation (Advantage Workstation, Version 4.6 or 4.7, GE Healthcare), which enables the review of the PET and the CT or MR images side by side and in fused mode. All scans were analysed and reported on clinical routine by dual board-certified radiologists and nuclear medicine physicians with 5–10 years of experience, incorporating both the MR or CT and PET information and being aware of ^{68}Ga -PSMA-11-PET pitfalls such as neural ganglia, Paget's disease, sarcoidosis and others [25, 26]. In order to correctly classify ^{68}Ga -PSMA-11-PET scans as positive or negative the validated Prostate Cancer Molecular Imaging Standardized Evaluation (PROMISE) guidelines were used [27]. Patients with equivocal findings on reports were followed-up to determine whether lesions were true or false-positive. SUV_{max} was recorded for all local recurrence lesions as well as for the metastatic lesion with the highest SUV_{max} in each positive ^{68}Ga -PSMA-11-PET.

Radical prostatectomy and lymphadenectomy

All RPEs were performed in form of a robot-assisted transperitoneal laparoscopic radical prostatectomy including the seminal vesicles, with bilateral pLND by experienced urologists at our institution as described earlier [28]. All operations were performed using the four-arm Da Vinci SI system (Intuitive Surgical, Inc., USA). pLND included the external iliac, obturator and internal iliac LN with an upper resection boundary defined by the crossing of the ureter over the common iliac artery and was performed in all patients selected for RPE.

PSMA and additional staining on immunohistochemistry

One slide from the RPE specimen was chosen for further investigation, harbouring the largest area of representative tumour and therefore defining the dominant tumour. For the regional lymph node metastases (pN1) the single one or, if more than one was available, the largest one was chosen for further investigation. PSMA-IHC staining for the dominant tumour on the prostatectomy specimen and for the largest metastatic node from pLND was performed as described previously [29]. The predominant PSMA-expression patterns were visually quantified using a four-tiered system (0 = negative, 1+ = weak, 2+ = moderate, 3+ = strong) for each membranous and

cytoplasmic PSMA expression (PSMA_{mem} and PSMA_{cytosol}) by two board certified, experienced genito-urinary pathologists (J.H.R, N.J.R.). Examples of expression patterns are shown in Figure S1 (supplementary material). Furthermore, tumour areas without PSMA expression were quantified in steps of 5%, 10% and further 10% increments in relation to the total tumour area, as percentage PSMA-negative tumour area (PSMA_{%neg}) as a consent of both pathologists. Heterogeneity was defined by differences in the staining pattern of at least 5% of the representative tumour slide, in both primary tumour and lymph node metastasis (Figure S2, supplementary material).

In selected cases, depending on the results, additional stainings were performed. For Chromogranin A staining, the LK2H10 clone (1:500, Cell Marque Lifescience Ltd.) was used like previously described PSMA staining. For Synaptophysin staining the 27G12 clone (1:50, Novocastra Ltd.) and for Androgenreceptor the F39.4.1 clone (1:250, BioGenex) were used on a Leica Bond device according to standard protocols. Synaptophysin expression was visually evaluated in 1%, 5%, 10% and further 10% steps of expression. Predominant Androgenreceptor expression of the tumour was semi-quantitatively evaluated using a four-tiered system (0 = negative, 1+ = weak, 2+ = moderate, 3+ = strong).

Statistical analysis

Descriptive statistics were used to display patient data as median and interquartile range (IQR) with 25th and 75th percentiles (Q1–Q3), as well as percentages, and were performed using Excel (Excel, version 2016, Microsoft, USA). Data was analysed for normal distribution using normal probability plots. Correlations were done using bivariate Pearson's correlation in SPSS Version 25 (IBM, Armonk, New York, USA) and results are presented with the coefficient (r), p value and confidence interval (CI). Receiver operating curves (ROC) were analysed using DeLong method in Medcalc Statistical Software version 18.2.1 (MedCalc Software bvba, Ostend, Belgium).

Associations between ^{68}Ga -PSMA-11-PET positivity and several clinical and primary tumour variables were assessed and investigated with multiple logistic regression analysis. The variables entered in the multiple logistic regression analysis were selected by a univariate analysis with a p value cut-off point of 0.1. All logistic regression analyses were performed using R (details given in the supplements, R version 3.6.1; R Foundation for Statistical computing, Vienna, Austria) and SPSS Version 25 (IBM, Armonk, New York, USA). A p value

of < 0.05 was considered statistically significant. All tests were two-tailed.

Results

One hundred and sixty-three ^{68}Ga -PSMA-11-PET scans from 101 patients were available. Patients or scans were excluded because of unavailability of clinical data or RPE specimens as well as the fourth scan of patients who already had three scans included. A total of 120 ^{68}Ga -PSMA-11-PET scans from 74 patients were available for this retrospective analysis. Figure 1 illustrates patient selection and characteristics. Interval between surgery and ^{68}Ga -PSMA-11-PET ranged from two months to 13 years (median 4 years). Seven scans, in seven patients, were performed for PSA persistence after RPE with intervals from 2 to 4.2 months. In 30 patients there was pN1 disease on pLND. All patients were classified as having high-risk disease according to D'Amico risk score, based on initial PSA level and pT stage and GS after surgery. Characteristics of the patients at staging and at BCR are shown in Table 1.

Table 1. Patient's characteristics ($n = 74$). Age and PSA are presented in years and ng/ml, respectively.

ISUP/WHO grade groups* ($n = 74$)	
1	1 (1%)
2	6 (8%)
3	14 (19%)
4	24 (33%)
5	29 (39%)
pT stadium ($n = 74$)	
pT2	22 (30%)
pT3	51 (69%)
pT4	1 (1%)
pN stadium ($n = 74$)	
pN0	44 (59%)
pN1	30 (41%)
At RPE ($n = 74$)	
Age median (IQR)	65 (60-70)
PSA median (IQR)	12 (7-19)
<10	33 (45%)
10-20	23 (31%)
>20	18 (24%)
At ^{68}Ga -PSMA-11 PET scan time point ($n = 120$)**	
Age median (IQR)	69 (65-73)
ADT	17 (14%)
PSA median (IQR)	0.99 (0.32-4.27)
≤ 0.5	42 (35%)
0.5-10	59 (49%)
≥ 10	19 (16%)

*from radical prostatectomy (RPE) specimen

**34 patients had two or three ^{68}Ga -PSMA-11 PET scans

Median PSA value at scan time was 0.99 ng/ml (IQR 0.32-4.27, mean 8 ng/ml). Seventy-four of the 120 (62%) ^{68}Ga -PSMA-11-PET scans were positive. In 10 scans (13%, 10/74), local recurrence was detected (median SUV_{max} 10.2, IQR 7.5-14.3), in 4 of them (5%, 4/74) it was the only suspicious lesion for PCa. In 70 scans, metastatic lesions were detected (median SUV_{max} 9.7, IQR 7.4-24.1, considering the lesion with

the highest SUV_{max}). The highest SUV_{max} was found in the prostate bed in 9 scans (12%, 9/74), in nodes in 33 scans (45%, 15 pelvic, 18 distant), in bone in 27 scans (36%) and in visceral organs in 5 (7%, 4 in the lungs and 1 peritoneal). Figure 2 (A and B) shows the ^{68}Ga -PSMA-11-PET detection rate according to PSA level and the correlation between PSA and SUV_{max} .

From the 30 patients with pN1 disease (from the pLND), a total of 44 scans was available. Twenty-eight scans (64%) were positive and 16 (36%) were negative. All positive scans showed PSMA positive metastases with additional local recurrence only in one.

PSMA-expression on IHC and additional staining

Primary tumour

Forty primary tumours (54%, 40/74) fully expressed PSMA ($\text{PSMA}_{\% \text{neg}} = 0$) and 34 showed some PSMA-negative area: in 25 $\text{PSMA}_{\% \text{neg}}$ was $< 50\%$ (34%, 25/74) and in 9 $\geq 50\%$ (12%). The primary tumour showed a homogeneous PSMA expression in 25 specimens (34%) and heterogeneous in 49 (66%). PSMA-expressing tumour area correlated with GS ($r = 0.243$, $p = 0.007$, CI: 0.066, 0.420, Figure 2C) and intensity of PSMA expression for both $\text{PSMA}_{\text{cytosol}}$ ($r = 0.328$, $p < 0.001$, CI: 0.156, 0.501) and $\text{PSMA}_{\text{memb}}$ ($r = 0.583$, $p < 0.001$, CI: 0.434, 0.731). $\text{PSMA}_{\text{cytosol}}$ and $\text{PSMA}_{\text{memb}}$ had a positive correlation with each other ($r = 0.374$, $p < 0.001$, CI: 0.205, 0.543).

The primary tumours from patients with PSA > 1 ng/ml and $\text{PSMA}_{\% \text{neg}} > 50\%$ (8 scans from 5 patients) were re-evaluated on pathology. The morphology showed mixed conventional patterns (Table 2; Figure 3), without morphological evidence of a large- or small cell neuroendocrine carcinoma. Also staining for the neuroendocrine marker Synaptophysin revealed only single cell reaction at a maximum of $< 5\%$ of the tumour cells. Identical Synaptophysin expression patterns were obtained in a control group of 6 carcinomas with strong and homogenous PSMA-expression correlating with positive ^{68}Ga -PSMA-11-PET scans.

Lymph nodes

PSMA-expression was more homogeneous in LN compared to primary tumours, with 22 homogenous (73%, 22/30) compared to only 8 heterogeneous nodes (7%). 25 nodes (83%, 25/30) showed no $\text{PSMA}_{\% \text{neg}}$ (Figure 4A). Just two nodes had more than 50% $\text{PSMA}_{\% \text{neg}}$ (Figure 4B). The two lymph node metastases in Figure 3 were stained for neuroendocrine markers such as Synaptophysin and Chromogranin A and revealed a maximum of $< 1\%$ reactive cells in these stainings. A positive correlation was found between primary tumour and nodes for

both PSMA_{%neg} ($r = 0.841$, $p < 0.001$, CI: 0.731, 1) and PSMA_{mem} ($r = 0.446$, $p = 0.002$, CI: 0.146, 0.616). Table 3 gives a patient-based comparison between PSMA-IHC of the primary tumour and the LN, as

well as an overview of the positive and negative ^{68}Ga -PSMA-11-PET scans according to PSA level for these 30 patients.

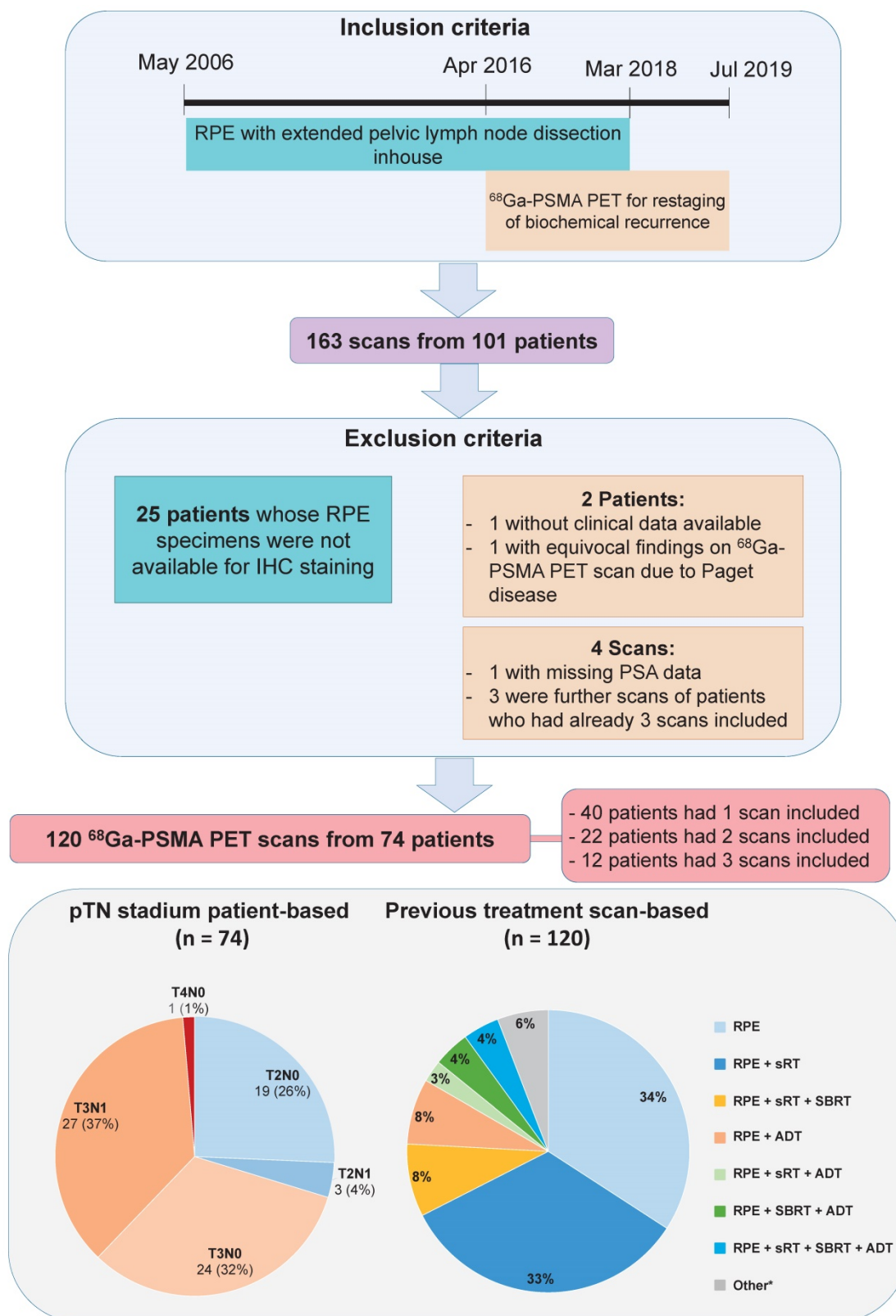

Figure 1. Patient inclusion flowchart and patient characteristics. *including salvage lymph node dissection and other treatment combinations. ADT = androgen-deprivation therapy; IHC = immunohistochemistry; RPE = radical prostatectomy; SBRT = stereotactic body radiation therapy; sRT = salvage radiotherapy

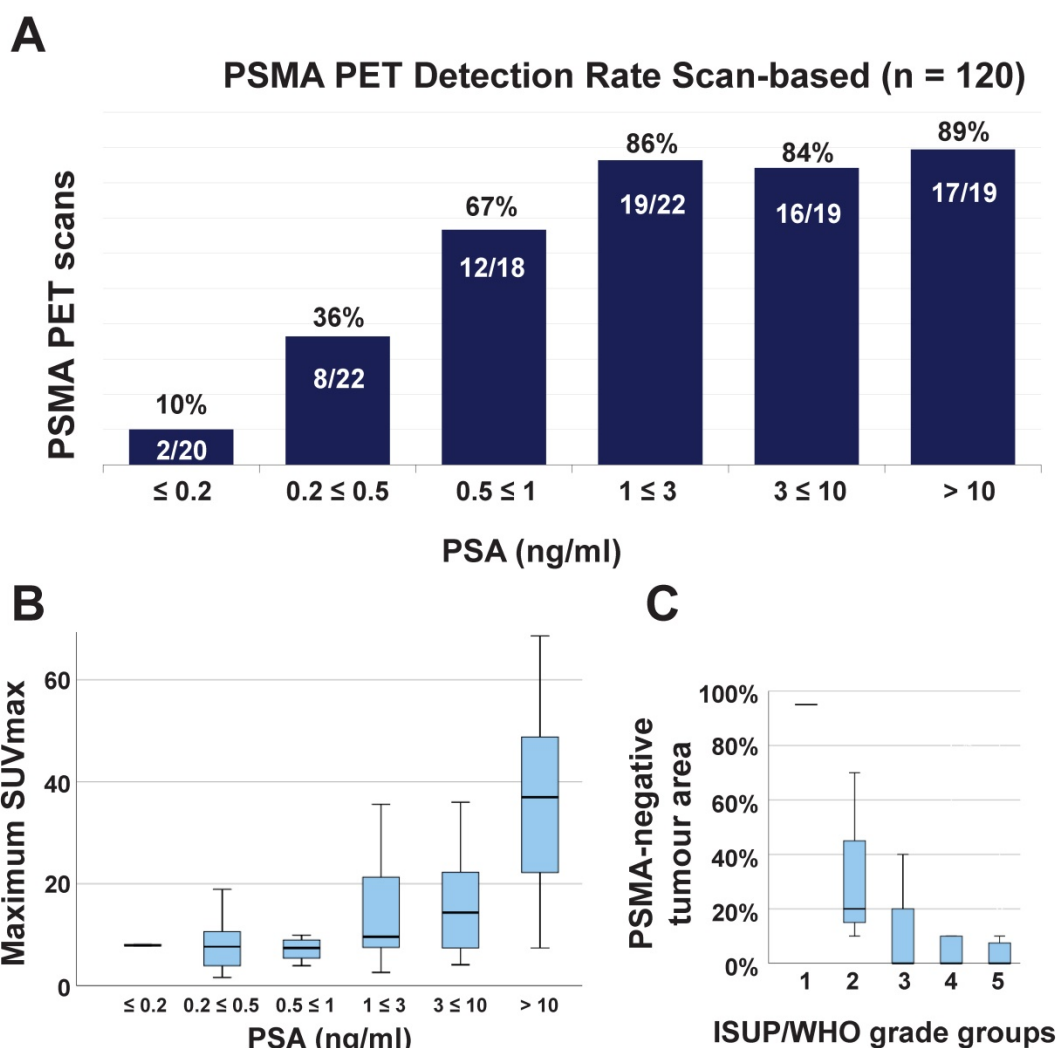

Figure 2. (A) Bar chart of ^{68}Ga -PSMA-II-PET detection rate in relation to the PSA level at scan time. (B) Boxplot of the correlation between patient PSA level at scan time and maximum SUV_{max} of ^{68}Ga -PSMA-II-PET for the 74 positive scans ($r = 0.518$, $p < 0.001$, CI: 0.260, 0.594). (C) Boxplot of the inverse correlation between PSMA-negative tumour area on immunohistochemistry ($\text{PSMA}_{\% \text{neg}}$) and maximum ISUP/WHO grade groups of the primary tumour ($r = -0.243$, $p < 0.007$, CI: -0.066, -0.420) for all 74 patients included in the study. SUV_{max} = maximum standardized uptake value

Table 2. Histopathological characteristics including androgen receptor (AR) and synaptophysin expression of the primary tumour of the five patients with $\text{PSA} > 1 \text{ ng/ml}$ and $\text{PSMA}_{\% \text{neg}} > 50\%$, six patients with homogeneous primary tumours without any $\text{PSMA}_{\% \text{neg}}$ and analysis for lymph nodes for AR, synaptophysin and Chromogranin A of the two patients shown in Figure 4.

Primary Tumour					
Patient	$\text{PSMA}_{\% \text{neg}}$	Heterogeneity (+ or -)	AR	Synaptophysin	Morphology
Pat.14	80%	+	2	single cells (<1%)	fused, poorly defined glands, no cribriform
Pat.19	80%	+	2	single cells (<5%)	fused, poorly defined glands, solid and single cells, cytoplasmic vacuoles, no cribriform
Pat.31	95%	+	1	0	single, acinary atypical glands, no cribriform
Pat.59	70%	+	2	single cells (<5%)	fused, poorly defined glands, prominent secretions, cribriform glands (<10%)
Pat.62	80%	+	3	single cells (<1%)	fused, cribriform glands (~50%), solid, single cells, partially intraductal
Pat.5	0%	-	2	single cells (<5%)	
Pat.10	0%	-	1	single cells (<5%)	
Pat.29	0%	-	0	0	
Pat.32	0%	-	1	single cells (<1%)	
Pat.42	0%	-	0	single cells (<5%)	
Pat.71	0%	-	1	single cells (<5%)	
Lymph Node					
Patient	$\text{PSMA}_{\% \text{neg}}$	Heterogeneity (+ or -)	AR	Synaptophysin	Chromogranin A
Pat.55	0%	-	1	single cells (<1%)	single cells (<1%)
Pat.45	90%	+	3	single cells (<1%)	0

AR = Androgenreceptor (quantified using a four-tiered system (0 = negative, 1+ = weak, 2+ = moderate, 3+ = strong); $\text{PSMA}_{\% \text{neg}}$ = PSMA-negative tumour area

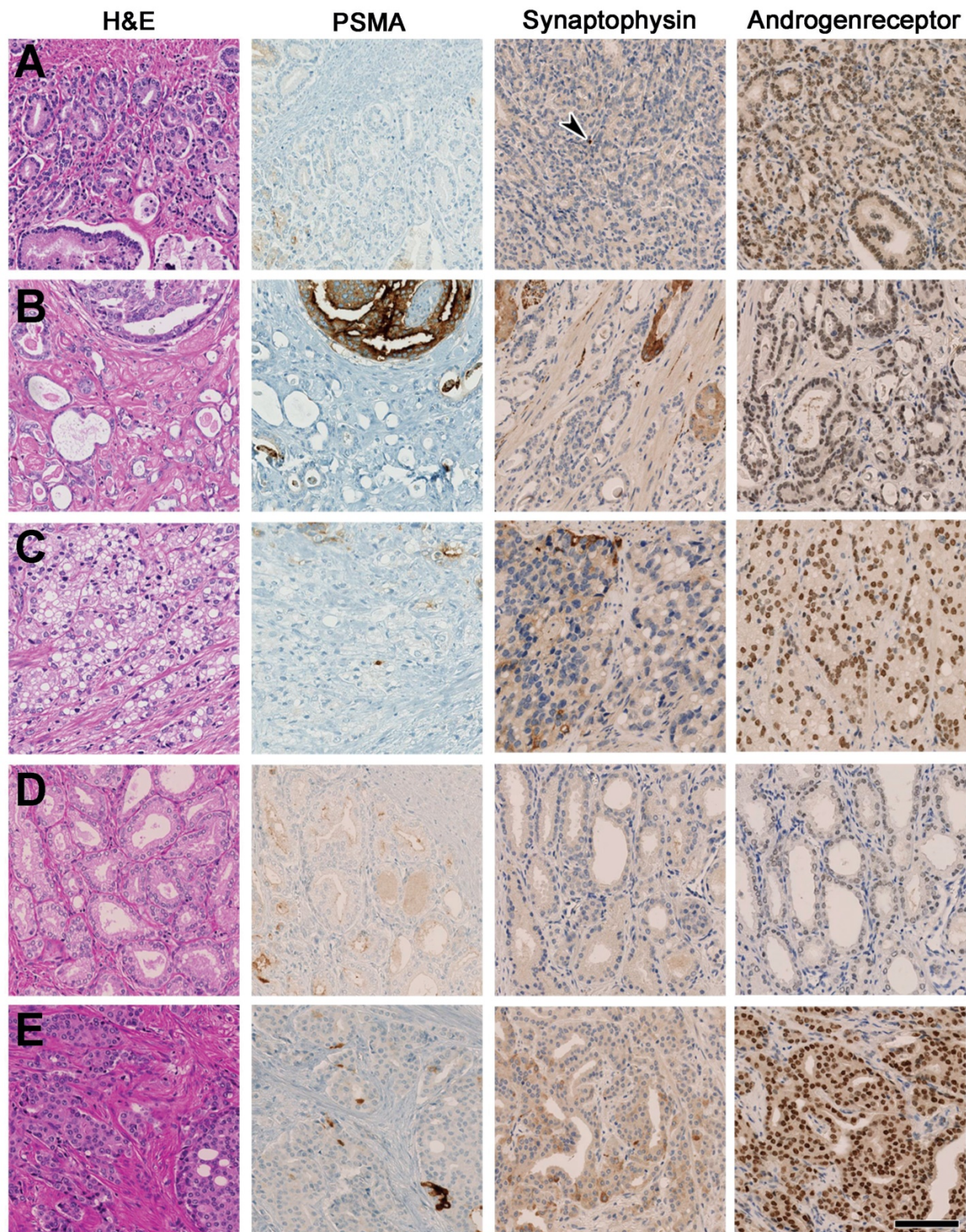

Figure 3. Overview of the primary tumour of the 5 patients with $PSMA_{neg} > 50\%$. **(A)** shows GS 4+4 = 8, poorly defined, fused glands, wide negativity for PSMA, only single cell expression of Synaptophysin (arrowhead) and moderate Androgenreceptor (AR) expression (Pat. 14). **(B)** shows GS 4+4 = 8, focal cribriform morphology in H&E and predominantly fused glands with secretions, focal expression of PSMA and single cell expression of Synaptophysin and moderate AR expression (Pat. 59). **(C)** shows GS 4+5 = 9, poorly defined to solid glands with cytoplasmic vacuoles, vast negativity in the PSMA staining, single cells reactive for synaptophysin and moderate AR expression (Pat. 19). **(D)** shows GS 3+3 = 6, isolated glands can be appreciated being widely negative for PSMA, with no Synaptophysin expression and weak AR reactivity (Pat. 31). **(E)** shows GS 4+5 = 9, poorly defined glands and focal cribriform growth is visible with vast negativity for PSMA, single cell Synaptophysin expression and strong AR reactivity (Pat. 62). Scale bar 100 μ m.

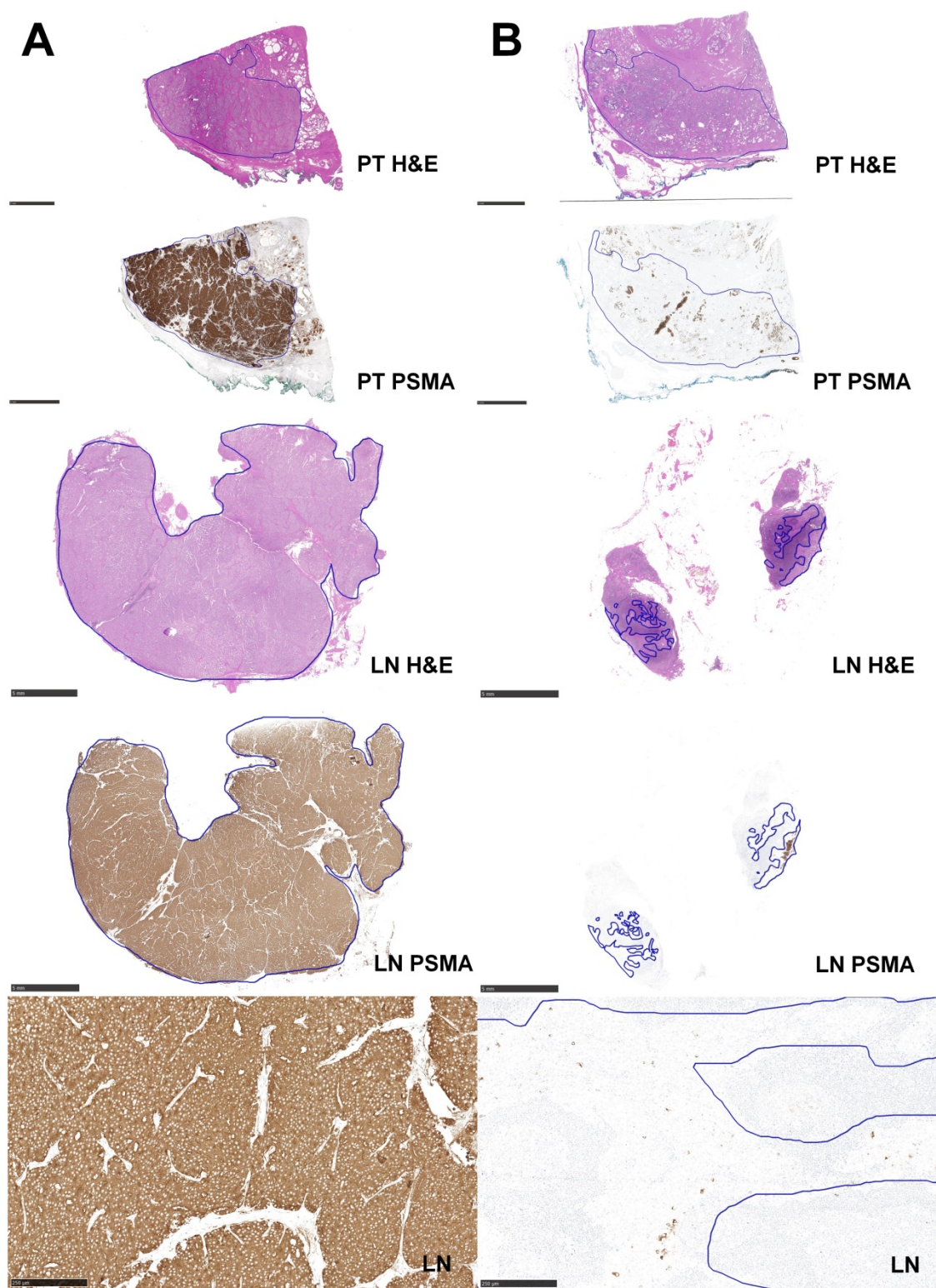

Figure 4. Hematoxylin and eosin staining (H&E) and immunohistochemical (IHC) PSMA staining of primary tumour (PT) and metastatic lymph node (LN) from two patients who had LN showing a homogeneous pattern of PSMA-expression and PSMA_{neg} in concordance to the PT. **(A)** Shows a PT with GS 4+4 = 8 and 0% PSMA_{neg} and LN metastasis with GS 4+5 = 9 and 0% PSMA_{neg} (Pat.45). **(B)** Shows a primary tumour with GS 4+4 = 8 and 80% PSMA_{neg} and LN metastasis with GS 4+5 = 9 and 90% PSMA_{neg} (Pat.45). Bars represent 5mm with tumour outlined in blue, with exception of the bottom row which shows a magnification of PSMA-IHC images (bar 250 µm).

Logistic regression analysis

All predictors except PSA showed an approximately normal distribution. Since PSA showed a skewed distribution and suspected

nonlinear effect has been reported [30], a log transformation was applied to this predictor. In the univariate analysis to predict negative scans (results given in the supplements), age, injected tracer dose

and ISUP grade group did not reach the cut-off point of $p = 0.1$ and were, therefore, not selected for the multiple logistic regression. In the multiple logistic regression analysis, only PSA, ongoing ADT and PSMA_{%neg} had an association with ⁶⁸Ga-PSMA-11-PET detection rate. Both higher PSA values and ongoing ADT were associated with scan positivity yielding areas under the ROC curve (AUC) of 0.836 (95% CI: 0.757-0.914, $p < 0.001$ / OR 0.28, $p < 0.001$) and 0.736 (95% CI: 0.648-0.823, $p < 0.001$ / OR 0.01, $p = 0.047$), respectively. PSMA_{%neg} of the primary tumour was associated with scan negativity with an AUC of 0.608 (95% CI: 0.501-0.714, $p = 0.047$ / OR 2.88, $p < 0.001$). PSMA_{cytosol} and PSMA_{membr} had no association with ⁶⁸Ga-PSMA-11-PET detection rate. Values for all variables are given in Table 4.

Table 3. Patient-based comparison ($n = 30$) between PSMA-expression on IHC of primary tumours and lymph nodes. The right column shows an overview of positive (+) and negative (-) ⁶⁸Ga-PSMA-11-PET scans the patient had according to PSA level at scan time (≤ 2 or > 2 ng/ml).

	PSMA-cytosol*		PSMA-membranous*		PSMA _{%neg}		PSMA PET scan status (+ or -)	
	Primary tumour	Lymph node	Primary tumour	Lymph node	Primary tumour	Lymph node	PSA ≤ 2 ng/ml	PSA > 2 ng/ml
Pat.1	3	1	2	2	4%	0%	+	
Pat.2	3	2	3	3	0%	0%	+	
Pat.4	2	2	3	3	0%	0%	-	
Pat.5	2	1	3	3	0%	0%		++
Pat.7	2	2	3	3	0%	0%	+	++
Pat.12	2	2	2	2	20%	0%	+	+
Pat.16	3	2	3	3	0%	0%	-	
Pat.23	2	2	2	3	0%	0%	- + +	
Pat.27	2	1	2	2	10%	0%		+
Pat.32	2	2	3	3	0%	0%		+
Pat.33	3	2	3	2	5%	10%	+	
Pat.34	3	2	3	3	0%	0%	-	
Pat.36	1	1	3	3	0%	0%	+	
Pat.38	2	2	3	2	10%	10%	-	
Pat.39	1	2	3	3	5%	0%	-	
Pat.40	2	2	3	3	0%	0%	--	
Pat.42	2	2	3	3	0%	0%		++
Pat.44	2	1	2	2	0%	0%	- + +	
Pat.45	2	2	2	3	80%	90%	---	
Pat.50	3	2	3	3	0%	0%	-	
Pat.51	3	2	3	3	0%	0%	-	
Pat.52	3	2	3	3	5%	0%	++	
Pat.54	3	2	3	3	40%	0%		++
Pat.55	2	2	3	2	0%	0%	+	
Pat.62	2	2	2	2	80%	70%	-	
Pat.64	2	2	2	2	0%	0%		+
Pat.65	2	2	2	2	40%	40%	+	+
Pat.69	2	2	2	3	60%	0%	-	
Pat.70	3	2	2	3	0%	0%	-	
Pat.71	2	2	3	3	0%	0%		+

*quantified using a four-tiered system (0 = negative, 1+ = weak, 2+ = moderate, 3+ = strong) for PSMA-positive expression. IHC: immunohistochemistry. PSMA_{%neg}: percentage of PSMA-negative tumour area.

Correlation of PSMA_{%neg} with ⁶⁸Ga-PSMA-11-PET positivity

On a scan-based analysis, PSMA_{%neg} correlated with scan negativity ($r = 0.309$, $p = 0.001$, CI: 0.136,

0.482). The distribution of positive and negative ⁶⁸Ga-PSMA-11-PET scans according to PSMA_{%neg} of the primary tumour and PSA level is shown in Figure 5 (A and B). A PSMA_{%neg} of 50% or more could predict a negative ⁶⁸Ga-PSMA-11-PET with a positive predictive value (PPV) of 85% (11/13 scans were negative, in 9 patients). Only one patient with PSMA_{%neg} of 70% had positive scans (two), in both scans the PSMA-positive metastases were small, despite high PSA values of 10.4 ng/ml and 24 ng/ml (Figure 5C). By increasing the threshold to 80%, PPV would be 100% in our sample (9/9 scans were negative, in 6 patients, Figure 5D and supplementary Figure S3), without any patient presenting with a positive scan. Furthermore, all patients with a PSA level above 2 ng/ml and less than 80% PSMA_{%neg} had a positive ⁶⁸Ga-PSMA-11-PET. For PSA values below 2 ng/ml in patients with a PSMA_{%neg} below 50%, scans were positive in 49% (33/68, Figure 5E) and negative in 51% (35/68). Nine of these 35 patients had a second scan, which was positive in five patients (median PSA: 1.32 ng/ml, IQR 1.2-3.37, Figure 5F) and again negative in four patients (median PSA: 0.55 ng/ml, IQR 0.4-0.76).

Table 4. Results of a multiple logistic regression model to predict negative PSMA PET scans

Variable	Estimate (log odds)	SE	p-value	OR	95% CI
(Intercept)	1.22	1.77	0.49	3.37	0.1 - 108.94
PSMA _{membr}	-0.29	0.58	0.61	0.75	0.24 - 2.31
PSMA _{cytosol}	-0.73	0.53	0.17	0.48	0.17 - 1.37
PSMA _{%neg} (multiples of 20%)	1.06	0.02	<0.001	2.88	2.8 - 2.97
ADT	-2.31	1.16	0.047	0.1	0.01 - 0.97
PSA _{log}	-1.29	0.26	<0.001	0.28	0.17 - 0.46

ADT = androgen-deprivation therapy; CI = confidence interval; OR = odds ratio; PSA_{log} = PSA transformed to a natural logarithmic scale; PSMA_{cytosol} = PSMA-expression in the cytosol; PSMA_{membr} = PSMA-expression on the membrane; PSMA_{%neg} = PSMA-negative tumour area in the primary tumour; SE = standard error

On a patient-based analysis including only one scan per patient (74 scans, chosen the one with the highest PSA value for patients with more than one scan), PSMA_{%neg} also correlated with scan negativity ($r = 0.342$, $p = 0.003$, CI: 0.121, 0.563). PPV for PSMA_{%neg} $\geq 50\%$ and $\geq 80\%$ was 88.8% and 100%, respectively.

Discussion

Investigating clinical parameters and the dominant lesion of the primary tumour with PSMA-IHC, we found that ⁶⁸Ga-PSMA-11-PET positivity in the BCR setting of PCa is associated with the PSA level at scan time, ongoing ADT and PSMA_{%neg} of the primary tumour.

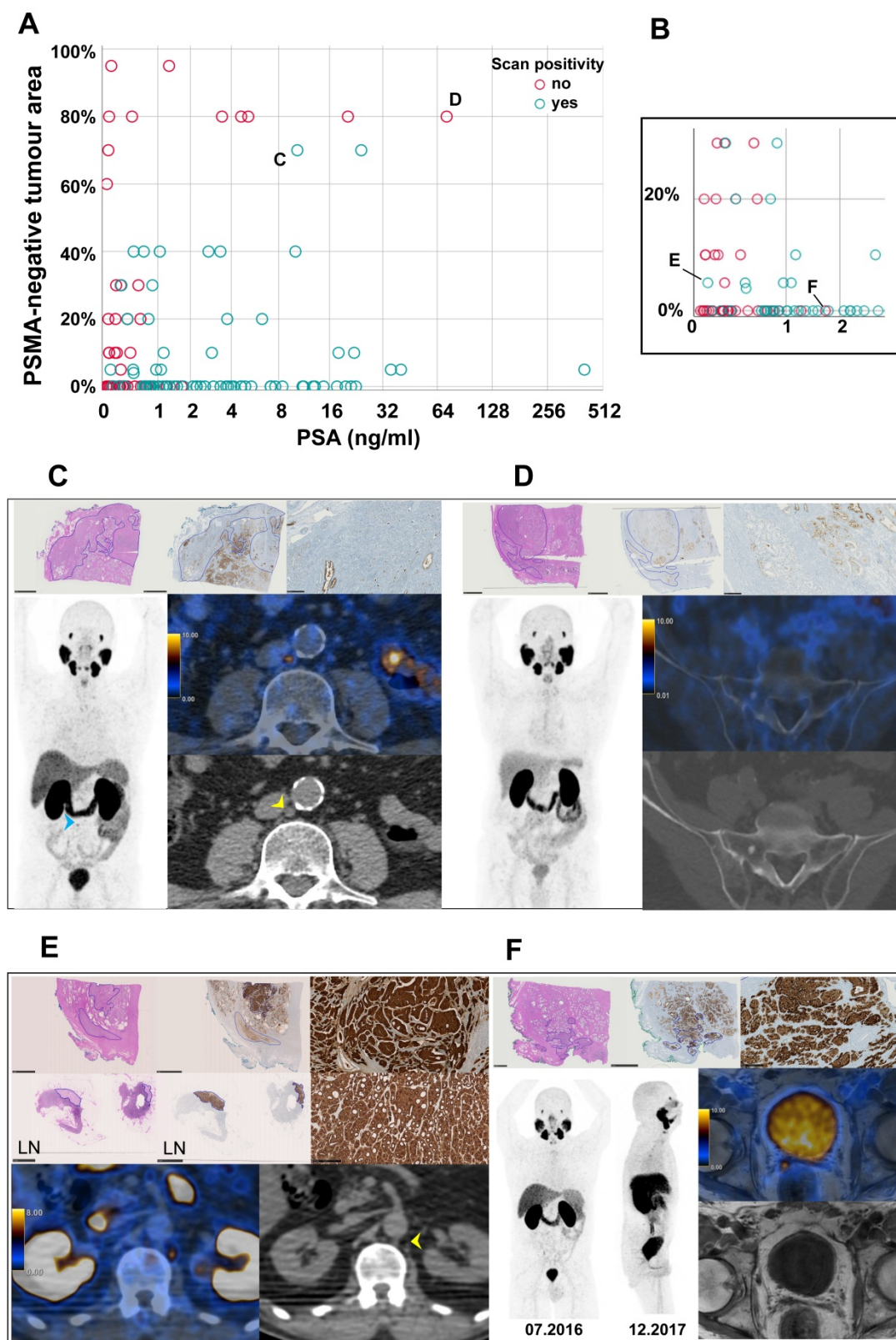

Figure 5. (A) Distribution of ^{68}Ga -PSMA-11-PET scans according to primary tumour PSMA-negative tumour area ($\text{PSMA}_{\%neg}$) on immunohistochemistry (IHC) and patient prostate-specific antigen (PSA) level at scan time. $\text{PSMA}_{\%neg}$ is presented on linear scale and PSA level on logarithmic scale. Patients with a $\text{PSMA}_{\%neg}$ of 80% or more always had negative ^{68}Ga -PSMA-11-PET scans, regardless of PSA levels. Patients with a PSMA-negative tumour area $< 80\%$ and a PSA level ≥ 2 ng/ml always had positive ^{68}Ga -PSMA-11-PET scans. (B) Detail from figure A magnifying on scans from patients with low $\text{PSMA}_{\%neg}$ and low PSA values. (C-F) H&E (top left) and PSMA-IHC (top middle and magnification on top right) of the primary tumour and lymph nodes (only in figure E, middle row), as well as ^{68}Ga -PSMA-11-PET images (maximum intensity projection (MIP), fused PET/CT or PET/MR and CT or MR) of the patients who had scans marked with the respective letters in figures A or B. MIP images are in the same intensity as the fused PET images. In the histopathology images, bars represent 5mm with tumour outlined in blue and 250 μm in the magnification of the PSMA-IHC: (C) Primary tumour (pT3b, GS 4+4 = 8) of a 57 y.o. patient with 70% $\text{PSMA}_{\%neg}$. ^{68}Ga -PSMA-11-PET performed for biochemical recurrence at a PSA level of 10.4 ng/ml shows only two retroperitoneal lymph nodes with 7mm (arrowhead, SUV_{max} 7.4) and 5mm (not shown). The patient received radiotherapy (RT), with a partial drop of PSA and an immediate further rise, allowing the hypothesis that

⁶⁸Ga-PSMA-11-PET underestimated disease. **(D)** Primary tumour (pT2c, GS 4+4 = 8) of a 68 y.o. patient with 80% PSMA_{neg}. The patient had two negative ⁶⁸Ga-PSMA-11-PET scans for biochemical recurrence under PSA levels of 4.65 ng/ml and 20.36 ng/ml, respectively, and refused treatment. A third ⁶⁸Ga-PSMA-11-PET scan was performed under a PSA level of 72 ng/ml and showed a new sclerotic lesion in the sacrum (arrowhead), suspicious for metastasis in the clinical context despite missing PSMA-expression, and confirmed by MR (supplementary Figure S3) which showed also multiple lesions in the vertebral spine and iliac bones. **(E)** Primary tumour (pT3a, GS 4+3 = 7) and a metastatic lymph node (LN) of a 64 y.o. patient with 5% and 0% PSMA_{neg}, respectively. ⁶⁸Ga-PSMA-11-PET performed for biochemical recurrence under a PSA level of 0.11 ng/ml with two small retroperitoneal nodes (SUV_{max} 7.8, pointed by the arrowhead, and 6.2, not shown). The patient underwent RT for the paraaortic lymphatic chain achieving an undetectable PSA until last follow up. **(F)** Primary tumour (pT3b, GS 4+4 = 8) of a 64 y.o. patient with 0% PSMA_{neg}. ⁶⁸Ga-PSMA-11-PET was negative despite a PSA of 1.69 ng/ml (only MIP shown). Patient underwent PSA follow-up and a second scan was performed when PSA level achieved 4.63 ng/ml, showing local recurrence in the seminal vesicles bed (blue arrowhead, SUV_{max} 7.3).

Indeed, in patients with PSA values above 1 ng/ml and a dominant PSMA_{neg} of 50% or more, ⁶⁸Ga-PSMA-11-PET were either negative or likely underestimating the tumour burden as shown in Figure 5C, where two small lymph nodes were the only PSMA-positive findings at a PSA of 10.4 ng/ml. None of these tumours showed neuroendocrine differentiation.

PSMA-negativity is not an established IHC parameter for prostate cancer yet. However, the importance of prostate cancer heterogeneity and the high correlation between more than 50% positive tumour cells on PSMA-IHC with SUV_{max} of the primary tumour on ⁶⁸Ga-PSMA-PET imaging has already been shown by Woythal et al [31]. Our results suggest that this correlation between PSMA_{neg} of the primary tumour with ⁶⁸Ga-PSMA-PET imaging is maintained for metastasis in the BCR setting. In our cohort, the simple grading of intensity of membranous or cytosolic PSMA-expression was not associated with ⁶⁸Ga-PSMA-11-PET positivity.

Several studies investigated potential clinical factors to predict a positive PSMA-PET for BCR. The best predictive factors reported so far are PSA level and ADT [16], which we could confirm as the only clinical parameters associated with PSMA-PET positivity in our cohort. However, even in patients with high PSA levels, the rate of positive PSMA-PET scans of around 90% probably implies that around 10% of PCa are PSMA-negative [16], without any clinical factor that can predict this.

Interestingly, molecular analysis of primary and recurrent PCA by Paschalis et al. also showed that the PSMA expression seems to be higher in lesions after ADT [9], which has also been confirmed with *in vitro* studies [32]. Therefore, we believe that a combination of clinical parameters (PSA level and ADT) with quantitative PSMA-IHC of the primary tumour could be used to prevent repeated negative PSMA-PET scans.

Given that PCa can be a heterogeneous disease, and that PSMA-expression is associated with more aggressive PCa histology, it seems reasonable to not exclude patients from a first PSMA-PET scan for BCR. As in our cohort a patient with PSMA_{neg} of 60% had a metastatic lymph node with PSMA_{neg} of 0% (Pat.69 in Table 3), there is evidence by others that primary tumour and metastasis are not always concordant

regarding PSMA-expression [1, 11, 33]. Nevertheless, in patients who underwent RPE and had a first negative PSMA-PET performed for BCR, a high PSMA_{neg} of the primary tumour is reducing the probability of PSMA-PET positivity. This limits the justification to further postpone blind salvage radiation in the hope to localize disease on later PSMA-PET scans, especially in patients with PSA levels of 1 ng/ml or more, as shown in Figure 5A-B. Of note is that the correlation between higher aggressiveness of tumour lesions and high PSMA expression is not correct in every stage of the disease. Results from the LuPSMA trial showed that in late stage castration-resistant prostate cancer patients with PSMA-negative, FDG-positive lesions did worse [34].

In this regard, PSMA-IHC analysis of the primary tumour might be an interesting tool to learn more about the specific disease of an individual patient and to evaluate the potential of PSMA-PET on a personal base. This might improve the individualized disease approach and avoid further negative scans.

The low number of primary tumours with significant PSMA-negative areas (9 patients with PSMA_{neg} ≥ 50%) is the main limitation of our study. Therefore, it was not possible to give a definitive optimal threshold of percentage of PSMA_{neg} for the likelihood of a negative ⁶⁸Ga-PSMA-11-PET, which would have to be assessed in future studies with larger number of patients. The use of both PET/CT and PET/MR might have introduced some bias in the SUV_{max} measures as there is some variability among different PET scanners [35], though we believe it would not substantially affect the results or alter our conclusion. The use of ⁶⁸Ga-PSMA-11 that is excreted over the kidneys might also be a potential limitation for PET/CT, evaluation of local recurrence. This was minimized with the use of diuretics. Furthermore, immediate applicability of our results is limited by the lack of assessment of PSMA-expression in clinical routine in prostatectomy specimens and, therefore, more research needs to be done to standardize the evaluation of PSMA_{neg}. However, the future potential of semiautomatic assessment of IHC with digital pathology will increase the possibility to incorporate these molecular parameters into decision making for patient selection.

Conclusions

PSMA-negative tumour area of the primary tumour is associated with negative PSMA-PET scans for BCR. The integration of quantitative PSMA-expression based on the molecular pathology of the primary tumour with clinical parameters (PSA and ADT) has the potential to improve the patient selection and avoid further negative PET scans.

Abbreviations

ADT: antiandrogen therapy; AUC: area under the receiver operating curve; BCR: biochemical recurrence; CI: confidence interval; CT: computed tomography; GS: Gleason Score; IHC: immunohistochemistry; IQR: interquartile range; LN: lymph nodes; MIP: maximum intensity projection; MR: magnetic resonance; OR: odds ratio; PCa: prostate cancer; pLND: pelvic lymph node; PPV: positive predictive value; PSA: prostate-specific antigen; PSMA: prostate-specific membrane antigen; PSMA_{cytosol}: cytoplasmic PSMA-expression; PSMA_{mem}: membranous PSMA-expression; PSMA_{%neg}: PSMA-negative tumour area on immunohistochemistry; PET: positron emission tomography; ROC: receiver operating curve; RPE: radical prostatectomy; RT: radiotherapy; SD: standard deviation; SUV_{max}: maximum standard uptake value

Supplementary Material

Supplementary imaging protocols, contingency tables, statistical analysis, and supplementary figures. <http://www.thno.org/v10p6082s1.pdf>

Acknowledgements

The authors acknowledge the technicians Marlena Hofbauer and Josephine Trinckauf and their team for the excellent work on high quality PET images and Dr. Anton Becker for the valuable opinion.

Author Contributions

Study concept and design: NJR, IAB.

Data collection: DAF, JHR, BK, JM, MM, LH.

Data analysis and interpretation: DAF, JHR, NJR, IAB, UJM.

Statistical analysis: UJM.

Manuscript writing: DAF, IAB.

Critical revision of the manuscript for important intellectual content: DAF, JHR, TH, DE, NJR, IAB, UJM.

Supervision: NJR, IAB.

Competing Interests

IAB has received research grants and speaker honorarium from GE Healthcare, research grants

from Swiss Life and speaker honorarium from Bayer Health Care and Astellas Pharma AG. MM received speaker fees from GE Healthcare. TH holds an advisory function for MSD and Bayer. Authors DAF, JHR, UJM, BK, JM, LH, DE, and NJR declare no conflict of interest. The Department of Nuclear Medicine holds an institutional Research Contract with GE Healthcare. The authors thank the Sick legat and the Iten-Kohaut foundation for their financial support.

References

- Wright GL, Jr., Haley C, Beckett ML, Schellhammer PF. Expression of prostate-specific membrane antigen in normal, benign, and malignant prostate tissues. *Urol Oncol*. 1995;1:18-28.
- Bostwick DG, Pacelli A, Blute M, Roche P, Murphy GP. Prostate specific membrane antigen expression in prostatic intraepithelial neoplasia and adenocarcinoma - A study of 184 cases. *Cancer*. 1998;82:2256-61.
- Silver DA, Pellicer I, Fair WR, Heston WD, Cordon-Cardo C. Prostate-specific membrane antigen expression in normal and malignant human tissues. *Clin Cancer Res*. 1997;3:81-5.
- Sweat SD, Pacelli A, Murphy GP, Bostwick DG. Prostate-specific membrane antigen expression is greatest in prostate adenocarcinoma and lymph node metastases. *Urology*. 1998;52:637-40.
- Hu MC, Philippi C, Roth D, Kumpers C, Ribbat-Idel J, Becker F, et al. Expression of Prostate-Specific Membrane Antigen (PSMA) on Biopsies Is an Independent Risk Stratifier of Prostate Cancer Patients at Time of Initial Diagnosis. *Frontiers in Oncology*. 2018;8.
- Uprimny C, Kroiss AS, Decristoforo C, Fritz J, von Guggenberg E, Kendl D, et al. (68)Ga-PSMA-11 PET/CT in primary staging of prostate cancer: PSA and Gleason score predict the intensity of tracer accumulation in the primary tumour. *Eur J Nucl Med Mol Imaging*. 2017;44:941-9.
- Ross JS, Sheehan CE, Fisher HA, Kaufman RP, Jr., Kaur P, Gray K, et al. Correlation of primary tumor prostate-specific membrane antigen expression with disease recurrence in prostate cancer. *Clin Cancer Res*. 2003;9:6357-62.
- Minner S, Wittmer C, Graefen M, Salomon G, Steuber T, Haese A, et al. High level PSMA expression is associated with early PSA recurrence in surgically treated prostate cancer. *Prostate*. 2011;71:281-8.
- Paschalis A, Sheehan B, Riisnaes R, Rodrigues DN, Gurel B, Bertan C, et al. Prostate-specific Membrane Antigen Heterogeneity and DNA Repair Defects in Prostate Cancer. *Eur Urol*. 2019.
- Bravaccini S, Puccetti M, Bocchini M, Ravaoli S, Celli M, Scarpi E, et al. PSMA expression: a potential ally for the pathologist in prostate cancer diagnosis. *Sic Rep*. 2018;8:4254.
- Mannweiler S, Amersdorfer P, Trajanoski S, Terrett JA, King D, Mehres G. Heterogeneity of prostate-specific membrane antigen (PSMA) expression in prostate carcinoma with distant metastasis. *Pathol Oncol Res*. 2009;15:167-72.
- Zamboglou C, Schiller F, Fechter T, Wieser G, Jilg CA, Chirindel A, et al. (68)Ga-HBED-CC-PSMA PET/CT Versus Histopathology in Primary Localized Prostate Cancer: A Voxel-Wise Comparison. *Theranostics*. 2016;6:1619-28.
- Han S, Woo S, Kim YJ, Suh CH. Impact of (68)Ga-PSMA PET on the Management of Patients with Prostate Cancer: A Systematic Review and Meta-analysis. *Eur Urol*. 2018.
- Mena E, Lindenberg ML, Shih JH, Adler S, Harmon S, Bergvall E, et al. Clinical impact of PSMA-based (18)F-DCFBC PET/CT imaging in patients with biochemically recurrent prostate cancer after primary local therapy. *Eur J Nucl Med Mol Imaging*. 2018;45:4-11.
- Muller J, Ferraro DA, Muehlethaler UJ, Garcia Schuler HI, Kedzia S, Eberli D, et al. Clinical impact of (68)Ga-PSMA-11 PET on patient management and outcome, including all patients referred for an increase in PSA level during the first year after its clinical introduction. *Eur J Nucl Med Mol Imaging*. 2018.
- Afshar-Oromieh A, Holland-Letz T, Giesel FL, Kratochwil C, Mier W, Haufe S, et al. Diagnostic performance of (68)Ga-PSMA-11 (HBED-CC) PET/CT in patients with recurrent prostate cancer: evaluation in 1007 patients. *Eur J Nucl Med Mol Imaging*. 2017;44:1258-68.
- Evans JD, Jethwa KR, Ost P, Williams S, Kwon ED, Lowe VJ, et al. Prostate cancer-specific PET radiotracers: A review on the clinical utility in recurrent disease. *Pract Radiat Oncol*. 2018;8:28-39.
- Yaxley JW, Raveenthiran S, Nouhaud FX, Samaratunga H, Yaxley WJ, Coughlin G, et al. Risk of metastatic disease on (68) Ga-PSMA PET/CT scan for primary staging of 1253 men at the diagnosis of prostate cancer. *BJU Int*. 2019.
- Maurer T, Gschwend JE, Rauscher I, Souvatzoglou M, Haller B, Weirich G, et al. Diagnostic Efficacy of (68)Gallium-PSMA Positron Emission Tomography Compared to Conventional Imaging for Lymph Node Staging of 130 Consecutive Patients with Intermediate to High Risk Prostate Cancer. *J Urol*. 2016;195:1436-43.

20. Perner S, Hofer MD, Kim R, Shah RB, Li HJ, Moller P, et al. Prostate-specific membrane antigen expression as a predictor of prostate cancer progression. *Hum Pathol.* 2007;38:696-701.
21. Emmett L, van Leeuwen PJ, Nandurkar R, Scheltema MJ, Cusick T, Hruba G, et al. Treatment Outcomes from (68)Ga-PSMA PET/CT-Informed Salvage Radiation Treatment in Men with Rising PSA After Radical Prostatectomy: Prognostic Value of a Negative PSMA PET. *J Nucl Med.* 2017;58:1972-6.
22. Emmett L, Metser U, Bauman G, Hicks RJ, Weickhardt A, Davis ID, et al. Prospective, Multisite, International Comparison of (18)F-Fluoromethylcholine PET/CT, Multiparametric MRI, and (68)Ga-HBED-CC PSMA-11 PET/CT in Men with High-Risk Features and Biochemical Failure After Radical Prostatectomy: Clinical Performance and Patient Outcomes. *J Nucl Med.* 2019;60:794-800.
23. Humphrey PA, Moch H, Cubilla AL, Ulbright TM, Reuter VE. The 2016 WHO Classification of Tumours of the Urinary System and Male Genital Organs-Part B: Prostate and Bladder Tumours. *Eur Urol.* 2016;70:106-19.
24. Fendler WP, Eiber M, Beheshti M, Bomanji J, Ceci F, Cho S, et al. Ga-68-PSMA PET/CT: Joint EANM and SNMMI procedure guideline for prostate cancer imaging: version 1.0. *Eur J Nucl Med Mol I.* 2017;44:1014-24.
25. Hofman MS, Hicks RJ, Maurer T, Eiber M. Prostate-specific Membrane Antigen PET: Clinical Utility in Prostate Cancer, Normal Patterns, Pearls, and Pitfalls. *Radiographics.* 2018;38:200-17.
26. Fendler WP, Calais J, Allen-Auerbach M, Bluemel C, Eberhardt N, Emmett L, et al. (68)Ga-PSMA-11 PET/CT Interobserver Agreement for Prostate Cancer Assessments: An International Multicenter Prospective Study. *J Nucl Med.* 2017;58:1617-23.
27. Eiber M, Herrmann K, Calais J, Hadaschik B, Giesel FL, Hartenbach M, et al. Prostate Cancer Molecular Imaging Standardized Evaluation (PROMISE): Proposed mTNM Classification for the Interpretation of PSMA-Ligand PET/CT. *J Nucl Med.* 2018;59:469-78.
28. Feicke A, Baumgartner M, Talimi S, Schmid DM, Seifert HH, Muntener M, et al. Robotic-assisted laparoscopic extended pelvic lymph node dissection for prostate cancer: surgical technique and experience with the first 99 cases. *Eur Urol.* 2009;55:876-83.
29. Rupp NJ, Umbricht CA, Pizzuto DA, Lenggenhager D, Topfer A, Muller J, et al. First Clinicopathologic Evidence of a Non-PSMA-Related Uptake Mechanism for (68)Ga-PSMA-11 in Salivary Glands. *J Nucl Med.* 2019;60:1270-6.
30. Kattan MW, Eastham JA, Stapleton AM, Wheeler TM, Scardino PT. A preoperative nomogram for disease recurrence following radical prostatectomy for prostate cancer. *J Natl Cancer Inst.* 1998;90:766-71.
31. Woythal N, Arsenic R, Kempkensteffen C, Miller K, Janssen JC, Huang K, et al. Immunohistochemical Validation of PSMA Expression Measured by (68)Ga-PSMA PET/CT in Primary Prostate Cancer. *J Nucl Med.* 2018;59:238-43.
32. Kranzbuhler B, Salemi S, Umbricht CA, Muller C, Burger IA, Sulser T, et al. Pharmacological upregulation of prostate-specific membrane antigen (PSMA) expression in prostate cancer cells. *Prostate.* 2018;78:758-65.
33. Noto B, Auf der Springe K, Huss S, Allkemper T, Stegger L. Prostate-Specific Membrane Antigen-Negative Metastases-A Potential Pitfall in Prostate-Specific Membrane Antigen PET. *Clin Nucl Med.* 2018;43:e186-e8.
34. Hofman MS, Violet J, Hicks RJ, Ferdinandus J, Thang SP, Akhurst T, et al. [(177)Lu]-PSMA-617 radionuclide treatment in patients with metastatic castration-resistant prostate cancer (LuPSMA trial): a single-centre, single-arm, phase 2 study. *Lancet Oncol.* 2018;19:825-33.
35. Ringheim A, Campos Neto GC, Martins KM, Vitor T, da Cunha ML, Baroni RH. Reproducibility of standardized uptake values of same-day randomized (68)Ga-PSMA-11 PET/CT and PET/MR scans in recurrent prostate cancer patients. *Ann Nucl Med.* 2018;32:523-31.