



Year: 2020

Ultrasonographic documentation of type-3 abomasal ulcer in a cow with left displacement of the abomasum

Gerspach, Christian ; Oschlies, Carina ; Kuratli, Jasmin ; Braun, Ueli

Abstract: Background: Ultrasonographic documentation of perforated abomasal ulcer has not been published till now. This report describes the clinical, ultrasonographic and postmortem findings in a Jersey cow with type-3 abomasal ulcer and left displacement of the abomasum (LDA). Case report: The main clinical findings were abnormal demeanour, rumen atony and tympany, positive foreign body tests, positive auscultation and simultaneous ballottement on the left side, abdominal guarding and loss of negative pressure in the abdominal cavity. The tentative diagnosis was peritonitis and LDA. Abdominal ultrasonography produced images typical of LDA, and in one location between the abdominal wall and abomasum there was a layer of fibrin, a fibrin clot, a break in the abomasal contour, suggestive of a perforated ulcer, and partial obstruction of this gap with fibrin. The diagnosis of perforated abomasal ulcer with subsequent peritonitis was confirmed during postmortem examination. Conclusions: The examination of this case shows that under certain circumstances, ultrasonographic imaging of a perforated abomasal ulcer in a cow is possible. Antemortem diagnosis of type-3 abomasal ulcer is preferable to relying on exploratory laparotomy and/or post-mortem examination.

DOI: <https://doi.org/10.1186/s13028-020-00527-1>

Posted at the Zurich Open Repository and Archive, University of Zurich

ZORA URL: <https://doi.org/10.5167/uzh-193837>

Journal Article

Published Version



The following work is licensed under a Creative Commons: Attribution 4.0 International (CC BY 4.0) License.

Originally published at:

Gerspach, Christian; Oschlies, Carina; Kuratli, Jasmin; Braun, Ueli (2020). Ultrasonographic documentation of type-3 abomasal ulcer in a cow with left displacement of the abomasum. *Acta veterinaria Scandinavica*, 62(1):29.

DOI: <https://doi.org/10.1186/s13028-020-00527-1>

CASE REPORT

Open Access



Ultrasonographic documentation of type-3 abomasal ulcer in a cow with left displacement of the abomasum

Christian Gerspach¹, Carina Oschlies¹, Jasmin Kuratli² and Ueli Braun^{1*} 

Abstract

Background: Ultrasonographic documentation of perforated abomasal ulcer has not been published till now. This report describes the clinical, ultrasonographic and postmortem findings in a Jersey cow with type-3 abomasal ulcer and left displacement of the abomasum (LDA).

Case report: The main clinical findings were abnormal demeanour, rumen atony and tympany, positive foreign body tests, positive auscultation and simultaneous ballottement on the left side, abdominal guarding and loss of negative pressure in the abdominal cavity. The tentative diagnosis was peritonitis and LDA. Abdominal ultrasonography produced images typical of LDA, and in one location between the abdominal wall and abomasum there was a layer of fibrin, a fibrin clot, a break in the abomasal contour, suggestive of a perforated ulcer, and partial obstruction of this gap with fibrin. The diagnosis of perforated abomasal ulcer with subsequent peritonitis was confirmed during post-mortem examination.

Conclusions: The examination of this case shows that under certain circumstances, ultrasonographic imaging of a perforated abomasal ulcer in a cow is possible. Antemortem diagnosis of type-3 abomasal ulcer is preferable to relying on exploratory laparotomy and/or post-mortem examination.

Keywords: Abomasum, Cattle, Type-3 abomasal ulcer, Ultrasonography

Background

Abomasal ulcers in cattle are classified as types 1–5 (U1–U5) [1–5]. U1 is a non-perforated ulcer of the abomasal mucosa associated with minimal haemorrhage [1], whereas U2 involves the erosion of a large blood vessel and is therefore associated with massive intraluminal haemorrhage [2]. Type-3 is a perforated ulcer accompanied by localised peritonitis [3], U4 is a perforated ulcer characterised by generalised peritonitis [4] and U5 is an ulcer that has perforated into the omental bursa causing omental bursitis [5]. Ultrasonographic examination

of the abomasum has been described in cows [6] as well as in calves [7]. The abomasum can be visualised about 10 cm caudal to the xyphoid in cows and it occupies more space on the right side of the median than the left. The abomasal wall is difficult to consistently visualize but when seen appears as a thin echogenic line. Abomasal contents appear heterogeneous with moderately echogenic material interspersed with echogenic stippling. Abomasal folds are occasionally seen as echogenic structures. With left and right displacement, the abomasum can be visualised between the left abdominal wall and rumen [8–10] and between the right abdominal wall and the liver [11], respectively. In a study of cows with right displacement of the abomasum and cows with abomasal volvulus it was not possible to differentiate the two conditions on the basis of ultrasonographic findings [11].

*Correspondence: ubraun@vetclinics.uzh.ch

¹ Department of Farm Animals, Vetsuisse Faculty, University of Zurich, Zurich, Switzerland

Full list of author information is available at the end of the article



© The Author(s) 2020. This article is licensed under a Creative Commons Attribution 4.0 International License, which permits use, sharing, adaptation, distribution and reproduction in any medium or format, as long as you give appropriate credit to the original author(s) and the source, provide a link to the Creative Commons licence, and indicate if changes were made. The images or other third party material in this article are included in the article's Creative Commons licence, unless indicated otherwise in a credit line to the material. If material is not included in the article's Creative Commons licence and your intended use is not permitted by statutory regulation or exceeds the permitted use, you will need to obtain permission directly from the copyright holder. To view a copy of this licence, visit <http://creativecommons.org/licenses/by/4.0/>. The Creative Commons Public Domain Dedication waiver (<http://creativecommons.org/publicdomain/zero/1.0/>) applies to the data made available in this article, unless otherwise stated in a credit line to the data.

Likewise, ultrasonographic visualisation of abomasal ulcers has not been possible so far. It may be possible to visualise abomasal ulcers using high-resolution ultrasound probes, but the main reason for not being able to detect them via ultrasonography is the fact that ulcers are usually not located directly adjacent to the abdominal wall and the depth of typical abomasal ulcers preclude imaging with traditional ultrasonographic machines [12]. However, a tentative diagnosis can sometimes be made indirectly based on ultrasonographic findings; omental bursitis is strongly suggestive of type-5 abomasal ulcer [5] and generalised peritonitis is suggestive of type-4 ulcer [4]. Other abomasal disorders that have been diagnosed sonographically include malignant lymphoma [13] and a metal foreign body in the abomasum of a cow [14]. The present report is apparently the first to describe a cow with type-3 abomasal ulcer in which the perforated ulcer as well as the inflammatory lesions caused by the ulcer could be imaged ultrasonographically.

Case presentation

A 2.3-year-old Jersey cow that had calved 4 weeks previously without complications developed acute mastitis 2 weeks after parturition followed by unilateral peritarsitis 2 weeks later. Treatment with oxytetracycline (30 mg, intravenously (IV)) led to transient improvement but the cow relapsed and stopped eating. Treatment with a rumen magnet, glucose infusion (500 mL of a solution containing 109 g glucose and 70 g sorbitol), brotizolam (1 mg, IV) and dexamethasone (20 mg, IV) was unsuccessful. The cow developed rumen tympany and spontaneous grunting and was therefore referred to our clinic.

The general health and appetite of the cow were poor, the skin surface temperature and muzzle were cold to the touch and the scleral vessels were congested. The heart rate was 84 beats/min (normal 60–80 beats/min, [15]), the respiratory rate was 40 breaths/min (normal 15–35 breaths/min, [15]) and the rectal temperature was 39.0 °C (normal 38.6–39.0 °C, [15]). There was rumen atony and tympany.

The cow showed signs consistent with abdominal pain (grunting in response to foreign body tests, which included the withers pinch test, pain percussion of the reticular area and the pole test, each of which was done three times). Ballottement and simultaneous auscultation were positive on the left side. Intestinal motility was poor and there was abdominal guarding. Transrectal examination revealed a loss of negative pressure in the abdominal cavity but the faeces were normal. The California mastitis test was positive in all quarters. The cow had peritarsitis in the left hind leg but was not lame. Urinalysis using a test strip (Combur9®, Roche, Basel) produced no abnormal findings (pH=9; leukocytes, nitrite, urobilinogen,

bilirubin, ketone bodies, protein, haemoglobin/erythrocytes negative, mild glucosuria presumably of prior intravenous infusion of a solution containing glucose), and the rumen chloride concentration was 25 mmol/L (normal 15–30 mmol/L, [16]). The main abnormal laboratory findings were hyperproteinaemia (82 g/L, normal 60–80 g/L, [15]), leukopenia (4600 cells/μL, normal 5000–10,000 cells/μL), hypokalaemia (2.9 mmol/L, normal 4–5 mmol/L) and hypophosphataemia (0.75 mmol/L, normal 1.3–2.4 mmol/L). The glutaraldehyde test clotting time was 4 min (normal 10–15 min).

Based on the positive foreign body tests, abdominal guarding, rumen atony and tympany and reduction in negative abdominal pressure, a tentative diagnosis of peritonitis was made, and the auscultatory findings on the left were suggestive of left displacement of the abomasum (LDA). Ultrasonography of the reticulum and the abdominal cavity [17] and radiography of the reticulum [18] were carried out to confirm the diagnosis and to rule out traumatic reticuloperitonitis. Ultrasonographic findings typical of LDA, which is the interposition of the abomasum between the rumen and the left abdominal wall, were seen on the left side [8, 10]. Furthermore, echogenic changes, which were interpreted as fibrin [18], were seen at one location at the interface between the abdominal wall and the abomasum (Fig. 1). Associated with that lesion was a hyperechogenic plug-like mass, 2.5 cm wide and 1.5 cm deep, which was accompanied medially by an

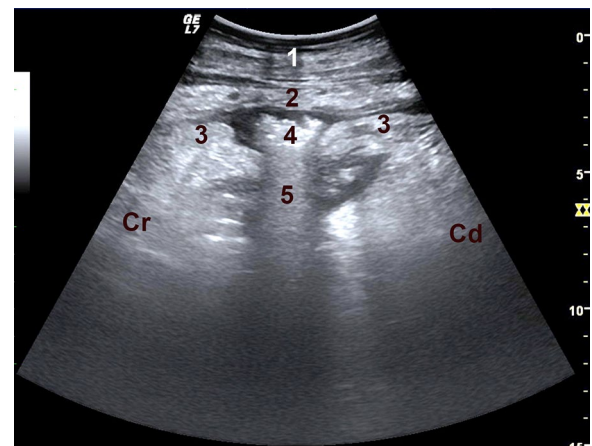

Fig. 1 Ultrasonogram of a perforated abomasal ulcer. Ultrasonogram of a perforated (type-3) abomasal ulcer in a Jersey cow. The abomasum is characterised by an irregularity in its contour measuring several centimetres and containing a 2.5 cm (width) × 1.5 cm (depth) hyperechogenic plug-like structure (fibrin clot). A comet-tail artefact is visible medial to the hyperechogenic mass. Echogenic (fibrinous) changes are seen between the abdominal wall and the abomasum. 1 Abdominal wall, 2 echogenic fibrin layer, 3 abomasal wall, 4 hyperechogenic fibrin clot, 5 comet-tail artefact, Cr cranial, Cd caudal

approximately 1.5 to 2.0 cm × 7.0 cm comet tail artefact. Moreover, the abomasal contour was interrupted at this location. Radiographic findings of the reticulum were normal.

Based on the ultrasonographic findings, a diagnosis of localised fibrinous peritonitis attributable to a perforated (type-3) abomasal ulcer was made, in addition to LDA. Based on a grave prognosis, the cow was euthanased and underwent postmortem examination. Incision of the abdominal cavity resulted in release of malodorous gas, and small amounts of free greenish plant material were seen within the abdominal cavity. The abomasum was in an anatomically normal position at the time of examination and had two perforated ulcers measuring 4.0 and 1.5 cm in diameter, respectively, and multiple small type-1 ulcers (Fig. 2). There were thick fibrinous adhesions on the serosa surrounding the largest ulcer.

Discussion

The different types of abomasal ulcers have been described in many studies [1–5, 19–24]. Type-3 abomasal ulcers are typically located directly adjacent to other visceral organs and the omentum or parietal peritoneum. This results in localised inflammation and adhesions, which limit the leakage of abomasal contents into the peritoneal cavity [3]. Type-3 ulcers are associated with localised peritonitis and occasionally abscesses, and the clinical signs are similar to those seen in cows with traumatic reticuloperitonitis [19, 21]. The most common clinical signs in 60 cows with type-3 ulcer were, in decreasing order of frequency, complete or almost complete anorexia, abnormal demeanour, reduced skin

surface temperature, congested scleral vessels, abdominal guarding, tachypnoea, fever and tachycardia [3], all of which were also seen in our case. Rumen tympany was also present, which was in agreement with the results of another study [25]. Only 10% of 60 cows with type-3 ulcer have been shown to have melena [3], which is consistent with the findings in our case. Hyperproteinaemia, reduced clotting time in the glutaraldehyde test and hypokalaemia were observed in the present case and were seen in 32, 46 and 75% of 60 cows with type-3 ulcer, respectively. Hyperproteinaemia and reduced clotting time indicate inflammation and are typically seen in cows with peritonitis, whereas hypokalaemia is attributable to reduced forage intake [26].

A gap partially occupied by a plug-like clot of fibrin in what otherwise should have been a smooth abomasal contour was clearly imaged by ultrasonography. It was likely that bacterial gas production led to a marked increase in the echogenicity of the fibrin clot and the comet artefact medially. This notion was supported by malodorous gas that escaped after the abdominal cavity was opened. The fibrinous adhesions between the abdominal wall and the abomasum were the result of massive inflammation caused by leakage of abomasal contents. Subjective signs of abomasal ulcers such as lesions associated with peritonitis have been seen via ultrasonography in cattle with type-3 [3], type-4 [4] and type-5 ulcer [5]. For instance, ultrasonographic examination of 46 cows with type-3 ulcer showed fibrin deposits on the abomasal serosa in five cows and free abdominal fluid in the abomasal region in six cows [3]. In the present case, imaging of the ulcer was facilitated by abomasal displacement, which resulted in direct juxtaposition of the ulcer and the abdominal wall and close proximity of the lesion to the ultrasound probe. However, 16 of 60 cows with type-3 abomasal ulcer had LDA, but ultrasonographic visualisation of the ulcer was not possible in any of them; nevertheless, the detection of signs of peritonitis in the cranial abdomen were strongly suggestive of type-3 ulcer particularly in the absence of radiographic evidence of a foreign body [3]. This appears to be the first time that ultrasonography could be used for the antemortem diagnosis of type-3 abomasal ulcer rather than relying on exploratory surgery [25] and/or a postmortem examination [3].

We were surprised to find the previously displaced abomasum in its correct position during postmortem examination considering the degree of peritonitis and the amount of fibrin between the left abdominal wall and the perforated ulcer. We suspected that the adhesions were at an early stage of development and that tearing occurred during movement of the dead cow from the barn to the postmortem room.

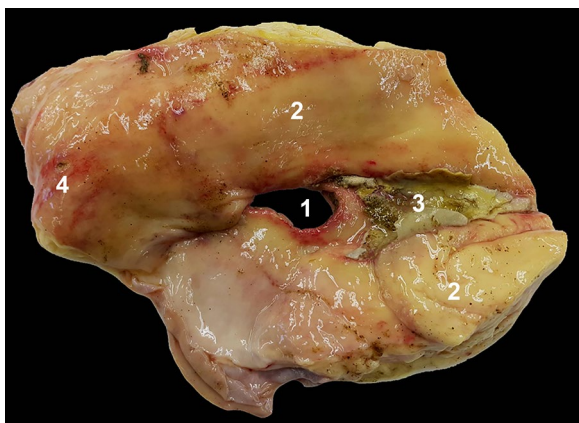

Fig. 2 Image of the abomasal ulcer. Image of the mucosal surface of a part of the abomasum from a cow with type-3 abomasal ulcer. A perforated ulcer is visible at the centre and fibrin deposits containing pieces of green ingesta are seen to the right of the perforation. 1 Abomasal perforation, 2 abomasal mucosa with multifocal areas of hyperaemia, 3 fibrin with ingesta, 4 type-1 ulcer

Conclusion

This case report should encourage clinicians to continue to place emphasis on ultrasonographic examination of the abdomen when perforated abomasal ulcers are suspected, particularly in cows with LDA. Advances in ultrasound technology and the availability of high-resolution transducers have increased the probability of detecting a variety of disorders including ulcers.

Acknowledgements

The authors thank Dr. Christine Bachofner for referral of the cow to our clinic, the technicians of the Medical Laboratory for the haematological and biochemical analyses and the technical staff of the Institute of Veterinary Pathology for postmortem examination.

Authors' contributions

UB prepared the manuscript together with CG, CO and JK. CG and CO examined the cow and made the diagnosis, and postmortem examination was performed by JK. All authors read and approved the final manuscript.

Competing interests

The authors declare that they have no competing interests.

Author details

¹ Department of Farm Animals, Vetsuisse Faculty, University of Zurich, Zurich, Switzerland. ² Institute of Veterinary Pathology, Vetsuisse Faculty, University of Zurich, Zurich, Switzerland.

Received: 11 April 2020 Accepted: 9 June 2020

Published online: 12 June 2020

References

- Braun U, Gerspach C, Reif C, Hilbe M, Nuss K. Clinical, laboratory and ultrasonographic findings in 94 cows with type-1 abomasal ulcer. *Schweiz Arch Tierheilk*. 2020;162:235–44.
- Braun U, Gerspach C, Nuss K, Hässig M, Hilbe M, Reif C. Clinical and laboratory findings, treatment and outcome in 145 cows with type-2 abomasal ulcer. *Res Vet Sci*. 2019;124:366–74.
- Braun U, Gerspach C, Hilbe M, Devaux DJ, Reif C. Clinical and laboratory findings in 60 cows with type-3 abomasal ulcer. *Schweiz Arch Tierheilk*. 2019;161:523–31.
- Braun U, Reif C, Nuss K, Hilbe M, Gerspach C. Clinical, laboratory and ultrasonographic findings in 87 cows with type-4 abomasal ulcer. *BMC Vet Res*. 2019;15:100.
- Braun U, Reif C, Hilbe M, Gerspach C. Type-5 abomasal ulcer and omental bursitis in 14 cows. *Acta Vet Scand*. 2020;62:4.
- Braun U, Wild K, Guscetti F. Ultrasonographic examination of the abomasum of 50 cows. *Vet Rec*. 1997;140:93–8.
- Braun U. Ultrasonographic examination of the reticulum, rumen, omasum, abomasum, and liver in calves. *Vet Clin N Am Food Anim Pract*. 2016;32:85–107.
- Braun U, Pusterla N, Schönmann M. Ultrasonographic findings in cows with left displacement of the abomasum. *Vet Rec*. 1997;141:331–5.
- Oman RE, Streeter RN, Reppert EJ, Chako CZ. Left displacement of the abomasum in 4 beef calves. *J Vet Intern Med*. 2016;30:1376–80.
- Li XW, Xu QS, Zhang RH, Yang W, Li Y, Zhang YM, Tian Y, Zhang M, Wang Z, Liu GW, Xia C, Li XB. Ultrasonographic findings in cows with left displacement of abomasum, before and after reposition surgery. *BMC Vet Res*. 2018;14:44.
- Braun U, Feller B. Ultrasonographic findings in cows with right displacement of the abomasum and abomasal volvulus. *Vet Rec*. 2008;162:311–5.
- Braun U. Labmagen. In: Braun U, editor. *Atlas und Lehrbuch der Ultraschalldiagnostik beim Rind*. Berlin: Parey Buchverlag; 1997. p. 69–89.
- Braun U, Schnetzler C, Dettwiler M, Sydler T, Meyer S, Gerspach C. Ultrasonographic findings in a cow with abomasal lymphosarcoma: case report. *BMC Vet Res*. 2011;7:20.
- Constant C, Francoz D, Babkine M, Desrochers A. Imaging diagnosis—traumatic abomasitis caused by foreign bodies in a cow. *Vet Radiol Ultrasound*. 2016;57:E63–6.
- Braun U, Beckmann C, Gerspach C, Hässig M, Muggli E, Knubben-Schweizer G, Nuss K. Clinical findings and treatment in cattle with caecal dilatation. *BMC Vet Res*. 2012;8:75.
- Dirksen G. Pansensaftentnahme und -untersuchung. In: Dirksen G, Gründer HD, Stöber M, editors. *Gustav Rosenberger. Die klinische Untersuchung des Rindes*. Berlin: Paul Parey; 1990. p. 312–26.
- Braun U. Ultrasonography of the gastrointestinal tract in cattle. *Vet Clin N Am Food Anim Pract*. 2009;25:567–90.
- Braun U, Gerspach C, Warislohner S, Nuss K, Ohlerth S. Ultrasonographic and radiographic findings in 503 cattle with traumatic reticuloperitonitis. *Res Vet Sci*. 2018;119:154–61.
- Whitlock RH. Bovine stomach diseases. In: Anderson NV, editor. *Veterinary gastroenterology*. Philadelphia: Lea and Febiger; 1980. p. 425–8.
- Smith DF, Munson L, Erb HN. Abomasal ulcer disease in adult dairy cattle. *Cornell Vet*. 1983;73:213–24.
- Francoz D, Guard CL. Abomasal ulcers. In: Smith BP, editor. *Large animal internal medicine*. St. Louis: Elsevier Mosby; 2015. p. 815–7.
- Constable PD. Abomasal ulcers. In: *The Merck veterinary manual*. New York: Merck and Co. Inc; 2010. p. 219–22.
- Constable PD, Hinchcliff KW, Done SH, Grünberg W. Abomasal ulcers of cattle. In: Constable PD, Hinchcliff KW, Done SH, Grünberg W, editors. *Veterinary medicine. A textbook of the diseases of cattle, horses, sheep, pigs, and goats*. St. Louis: Elsevier; 2017. p. 518–22.
- Hund A, Wittek T. Abomasal and third compartment ulcers in ruminants and south american camelids. *Vet Clin N Am Food Anim Pract*. 2018;34:35–54.
- Palmer JE, Whitlock RH. Perforated abomasal ulcers in adult dairy cows. *J Am Vet Med Assoc*. 1984;184:171–4.
- Sattler N, Fecteau G. Hypokalemia syndrome in cattle. *Vet Clin N Am Food Anim Pract*. 2014;30:351–7.

Publisher's Note

Springer Nature remains neutral with regard to jurisdictional claims in published maps and institutional affiliations.

Ready to submit your research? Choose BMC and benefit from:

- fast, convenient online submission
- thorough peer review by experienced researchers in your field
- rapid publication on acceptance
- support for research data, including large and complex data types
- gold Open Access which fosters wider collaboration and increased citations
- maximum visibility for your research: over 100M website views per year

At BMC, research is always in progress.

Learn more biomedcentral.com/submissions

