



Year: 2020

Ultrasound assessment of upper airway dilator muscle contraction during transcutaneous electrical stimulation in patients with obstructive sleep apnoea

Al-Sherif, Miral ; He, Baiting ; Schwarz, Esther Irene ; Cheng, Michael ; Said, Azza Farag ; AbdelWahab, Nashwa Hassan ; Refat, Nezar ; Luo, Yuanming ; Ratneswaran, Deeban ; Steier, Joerg

Abstract: Background: Electrical current can be used to stimulate upper airway dilator muscles to treat obstructive sleep apnoea (OSA). Ultrasound devices are widely available and may be used to detect contraction of the upper airway dilator muscles assessing the functionality of electrical stimulation (ES) used for this treatment. Methods: In a physiological sub-study of a randomised controlled trial, patients with OSA underwent ultrasound examination to assess contraction of the upper airway dilator muscles in response to transcutaneous ES. Ultrasound scans were scored according to the picture quality (poor = '0', acceptable = '1' and good = '2'). Tongue base thickness was assessed in mid-sagittal and coronal planes with (D2, A2) and without ES (D1, A1), while awake and seated. The primary outcome was to determine the increase in tongue thickness during ES in both views ($D2 - D1 = \Delta D$), as well as any increase in the cross-sectional area (CSA) in the coronal view ($A2 - A1 = \Delta A$). Data were presented as mean and standard deviation (SD). Results: Fourteen patients [eight male, age 57.5 (9.8) years, body mass index (BMI) 29.5 (2.8) kg/m²] with OSA [Apnea-Hypopnea Index (AHI) 19.5 (10.6) \times hour-1] were studied. Quality of the ultrasound scans was acceptable or good with 1.5 (0.5) points. In the mid-sagittal plane, ΔD was +0.17 (0.07) cm in midline and +0.21 (0.09) cm in the widest diameter, a percentual change of 12.2% (4%) and 12.8% (5.2%) ($P < 0.001$, respectively). In the coronal plane, ΔD was +0.17 (0.04) cm, an increase of 12.3% (4.6%) ($P < 0.001$, respectively), ΔA in the CSA increased by +18.9% (3.0%) with stimulation ($P < 0.001$). There was a negative correlation between age and ΔA ($r = -0.6$, $P = 0.03$), but no significant associations were found with gender, BMI, neck circumference, Epworth Sleepiness Scale (ESS), AHI, skin and subcutaneous tissue in the submental area. Conclusions: Ultrasound can visualise upper airway dilator muscle contraction during transcutaneous ES in awake patients with OSA. Contraction is best detected in the CSA of the tongue base in the coronal plane. Keywords: Tongue; genioglossus; geniohyoid; ultrasonographic; sonography; upper airway

DOI: <https://doi.org/10.21037/jtd-cus-2020-001>

Posted at the Zurich Open Repository and Archive, University of Zurich

ZORA URL: <https://doi.org/10.5167/uzh-194638>

Journal Article

Published Version



The following work is licensed under a Creative Commons: Attribution-NonCommercial-NoDerivatives 4.0 International (CC BY-NC-ND 4.0) License.

Originally published at:

Al-Sherif, Miral; He, Baiting; Schwarz, Esther Irene; Cheng, Michael; Said, Azza Farag; AbdelWahab, Nashwa Hassan; Refat, Nezar; Luo, Yuanming; Ratneswaran, Deeban; Steier, Joerg (2020). Ultrasound assessment of upper airway dilator muscle contraction during transcutaneous electrical stimulation in patients with obstructive sleep apnoea. *Journal of Thoracic Disease*, 12(S2):S139-S152.
DOI: <https://doi.org/10.21037/jtd-cus-2020-001>



Ultrasound assessment of upper airway dilator muscle contraction during transcutaneous electrical stimulation in patients with obstructive sleep apnoea

Miral Al-Sherif^{1,2,3}, Baiting He^{1,2,4}, Esther Irene Schwarz^{1,5}, Michael Cheng^{1,2,6}, Azza Farag Said³, Nashwa Hassan AbdelWahab⁷, Nezar Refat³, Yuanming Luo^{2,4}, Deeban Ratneswaran^{1,2}, Joerg Steier^{1,2}

¹Lane Fox Unit/Sleep Disorders Centre, Guy's & St Thomas' NHS Foundation Trust, London, UK; ²Centre of Human and Applied Physiological Sciences (CHAPS), Faculty of Life Sciences and Medicine, King's College London, London, UK; ³Department of Respiratory Medicine, Minia University, Minia, Egypt; ⁴Key National Laboratory for Respiratory Disease, Guangzhou Medical University, Guangzhou, China; ⁵Department of Pulmonology and Sleep Disorders Centre, University Hospital Zurich, Zurich, Switzerland; ⁶Department of Respiratory Medicine University of Sydney, Sydney, Australia; ⁷Department of Respiratory Medicine, University of Alexandria, Alexandria, Egypt

Contributions: (I) Conception and design: M Al-Sherif, B He, EI Schwarz, Y Luo, D Ratneswaran, J Steier; (II) Administrative support: M Cheng, AF Said, NH AbdelWahab, N Refat, Y Luo; (III) Provision of study materials or patients: M Al-Sherif, B He, EI Schwarz, M Cheng, D Ratneswaran, J Steier; (IV) Collection and assembly of data: MAS, BH, EIS, MC, DR, JS; (V) Data analysis and interpretation: M Al-Sherif, B He, EI Schwarz, M Cheng, D Ratneswaran, J Steier; (VI) Manuscript writing: All authors; (VII) Final approval of manuscript: All authors.

Correspondence to: Professor Joerg Steier, FRCP, MD, PhD. Guy's & St Thomas' NHS Foundation Trust, King's College London, Westminster Bridge Road, London SE1 7EH, UK. Email: Joerg.steier@gstt.nhs.uk.

Background: Electrical current can be used to stimulate upper airway dilator muscles to treat obstructive sleep apnoea (OSA). Ultrasound devices are widely available and may be used to detect contraction of the upper airway dilator muscles assessing the functionality of electrical stimulation (ES) used for this treatment.

Methods: In a physiological sub-study of a randomised controlled trial, patients with OSA underwent ultrasound examination to assess contraction of the upper airway dilator muscles in response to transcutaneous ES. Ultrasound scans were scored according to the picture quality (poor = '0', acceptable = '1' and good = '2'). Tongue base thickness was assessed in mid-sagittal and coronal planes with (D2, A2) and without ES (D1, A1), while awake and seated. The primary outcome was to determine the increase in tongue thickness during ES in both views ($D2 - D1 = \Delta D$), as well as any increase in the cross-sectional area (CSA) in the coronal view ($A2 - A1 = \Delta A$). Data were presented as mean and standard deviation (SD).

Results: Fourteen patients [eight male, age 57.5 (9.8) years, body mass index (BMI) 29.5 (2.8) kg/m²] with OSA [Apnea-Hypopnea Index (AHI) 19.5 (10.6) × hour⁻¹] were studied. Quality of the ultrasound scans was acceptable or good with 1.5 (0.5) points. In the mid-sagittal plane, ΔD was +0.17 (0.07) cm in midline and +0.21 (0.09) cm in the widest diameter, a percentual change of 12.2% (4%) and 12.8% (5.2%) ($P < 0.001$, respectively). In the coronal plane, ΔD was +0.17 (0.04) cm, an increase of 12.3% (4.6%) ($P < 0.001$, respectively), ΔA in the CSA increased by +18.9% (3.0%) with stimulation ($P < 0.001$). There was a negative correlation between age and ΔA ($r = -0.6$, $P = 0.03$), but no significant associations were found with gender, BMI, neck circumference, Epworth Sleepiness Scale (ESS), AHI, skin and subcutaneous tissue in the submental area.

Conclusions: Ultrasound can visualise upper airway dilator muscle contraction during transcutaneous ES in awake patients with OSA. Contraction is best detected in the CSA of the tongue base in the coronal plane.

Keywords: Tongue; genioglossus; geniohyoid; ultrasonographic; sonography; upper airway

Submitted May 01, 2020. Accepted for publication Jul 27, 2020.

doi: 10.21037/jtd-cus-2020-001

View this article at: <http://dx.doi.org/10.21037/jtd-cus-2020-001>

Introduction

Obstructive sleep apnoea (OSA) is the most common form of sleep-disordered breathing (1,2). It represents a global health problem that causes daytime symptoms like sleepiness and affects the cardiovascular system (3,4). Symptomatic OSA affects up to 10% of middle-aged men and 3% of middle-aged women (1,2). Almost a quarter of the 30–69 year-old population in the UK may have mild OSA, while 4.8% of the same age range might have moderate to severe OSA (5).

OSA is characterised by repeated episodes of partial or complete upper airway collapse that results in hypopnoeas or apnoeas while asleep and leads to intermittent hypoxia, frequent arousals and sleep fragmentation which causes daytime symptoms like excessive daytime sleepiness and impaired cognition (6). Several pathophysiological mechanisms such as upper airway anatomy and control, ventilatory control and arousal threshold contribute to OSA, and phenotypes can vary considerably between individuals (7,8). Obesity, male gender, age, alcohol and smoking are potential risk factors for OSA (9–12). Diminished upper airway dilator neuromuscular tone to maintain airway patency during sleep represents a major contributing factor (13,14).

Therapeutical recommendations for OSA include continuous positive airway pressure (CPAP), oral appliances (mandibular advancement device, MAD) (15), positional therapy (16), behavioural interventions, such as lifestyle advice including weight loss, smoking cessation, and reduction of alcohol and sedatives use (17), bariatric surgery (18,19) and in a minority of selected cases upper airway surgery or maxillomandibular advancement surgery (20,21).

CPAP therapy remains the first line therapy for OSA in most cases (22). It acts as a pneumatic splint and delivers pressurised air into the upper airway to maintain patency while asleep (17,23). It improves OSA associated symptoms, quality of life and reduces the clinical sequelae. However, long-term adherence to CPAP remains limited (24,25) and effective second line therapies are needed.

Electrical stimulation (ES) of the upper airway dilator muscles during sleep is a relatively novel approach to treat OSA. It targets the diminished neuromuscular tone of the upper airway dilator muscles, particularly the genioglossus muscle (GG), that promotes upper airway collapsibility (14,26,27). External activation of the dilator muscles can help to maintain airway patency while asleep with different methods employing this approach, invasively and non-invasively (28–31).

Hypoglossal nerve stimulation (HNS) is a unilateral

method, approved by the United States Food and Drug Administration (FDA) in 2014 following publication of the STAR trial results (29). The National Institute for Health and Care Excellence (NICE) in the UK published its interventional procedure guidance on HNS in 2017 (32). In a follow up cohort study of patients with HNS it was shown that safety, treatment efficacy, improved sleepiness and quality of life were sustained over five years of use (33). Another invasive approach is the bilateral HNS stimulation using the Genio™ system (Nyxoah SA, Mont-Saint-Guibert, Belgium). It makes use of an implanted neurostimulator system that is activated by a battery-unit worn externally and effectively reduces OSA severity and improves quality of life (34).

As a non-invasive approach, transcutaneous ES in OSA (TESLA) was first introduced in 2011 (35). It is delivered via transcutaneous patches that apply low currents to the submental area throughout the night, stimulating the upper airway dilator muscle group without disturbing sleep (30,35). In a randomised sham-controlled crossover trial, patients significantly improved in the 4% oxygen desaturation index. Responders to the treatment were found to be slimmer, predominantly female and with mild-to-moderate OSA (30). This method is currently undergoing further assessment regarding usability, functionality and task accomplishment in clinical trials (36). A recent meta-analysis of HNS and transcutaneous ES concluded that there was a significant effect size, reducing the severity of OSA, when using ES (37).

Effective assessment of upper airway dilator muscle stimulation and contraction is required to identify potential responders to these methods. However, most methods to visualise the upper airway are cumbersome and require costly equipment (MRI) (38) and time (drug-induced sleep endoscopy, DISE) (39). In contrast, ultrasound is a non-invasive bedside device that is available in most hospitals. It can visualise the tongue in different planes and evaluate the contraction of the upper airway dilator muscles in response to ES (35,36,40).

In the current study, we sought to evaluate the use of ultrasound to demonstrate the contraction of upper airway dilator muscles using transcutaneous ES in patients with OSA while awake.

We present the following article in accordance with the STROBE checklist (available at <http://dx.doi.org/10.21037/jtd-cus-2020-001>).

Methods

This was a physiological sub-study of a randomised

controlled trial (NCT03160456) at Guy's and St Thomas' NHS Foundation Trust in London, UK. The trial was conducted in accordance with the Declaration of Helsinki and the Harmonized Tripartite Guideline for Good Clinical Practice from the International Conference on Harmonization. The study included recruited patients from the Lane Fox Unit and the Sleep Disorders Centre between July 2018 until March 2019. Following approval by the research ethics committee (IRAS ID 217448), as well as the NHS Trust's R&D department, eligible patients received the patient information sheet prior to discussions of eligibility; written and informed consent was obtained in all patients.

Objectives

The main outcome of interest of this sub-study was to determine the increase in tongue base diameters during transcutaneous ES ($D2 - D1 = \Delta D$) measured in mid-sagittal and coronal planes, as well as the increase in the cross-sectional area (CSA) of the tongue base in the coronal view while ES was turned on and off ($A2 - A1 = \Delta A$).

Secondary outcome parameters were to address the best planes and diameters showing muscle contraction during ES (delta and % of change), correlations between measurements in different planes (Pearson correlation analysis), establishing the most feasible method of tongue ultrasound examination in different scanning planes, and classification of the scanned ultrasound pictures based on quality and clarity of the targeted measurements (semi-quantitative score, 0–2 points).

Inclusion criteria

Patients with mild to mildly severe OSA who were diagnosed using overnight polysomnography with an Apnea-Hypopnea Index (AHI) >5 /hour to <35 /hour plus symptoms of sleepiness (ESS >10 points), who failed and/or had withdrawn from CPAP, with a body mass index (BMI) of 18.5 – 32 kg/m² were included.

Exclusion criteria

Exclusion criteria were based on our previous experience (TESLA trial) (30), the eligibility criteria of the STAR trial (29) and other trials that used HNS. A range of co-morbidities made patients non-eligible for recruitment into the trial: non-respiratory sleep disorders, relevant respiratory and cardiovascular co-morbidities, facial hair

affecting placement of the hydrogel patches, and known allergies to plasters or similar products.

Short protocol

Ultrasound was used to assess the functionality of transcutaneous electrical current to stimulate the upper airway dilator muscles by studying the change in tongue diameters in different scanning planes, in awake patients, seated, with and without the ES turned on. Each patient came for their assessment to Guy's & St Thomas' NHS Foundation Trust, the medical history was recorded, and a general physical examination took place, tongue ultrasound examination with and without transcutaneous ES, as well as a polysomnographic sleep study (Alice 6 equipment, Respironics, Murrysville, Pennsylvania, USA) were recorded to establish the patients' AHI.

Transcutaneous ES and ultrasound examination

The patients were awake and in seated posture with the head supported by the investigator's non-dominant hand, and a relaxed and slightly opened mouth.

The skin in the patient's submental area was wiped using alcohol pads. Then, two self-adhesive hydrogel skin patches (4×4 cm²; TENS company, Everway Medical Instruments Co Ltd) were placed in the submental area midway between the angle of the mandible and the chin, as previously described (30,35,36) (Figure 1).

The patches were connected via cables to a transcutaneous ES (TENS) machine (*Premier Combo Plus*, EM-6300A TENS/EMS, Everway Medical Instruments Co Ltd).

First, the machine remained switched OFF, skin patches were kept in place and the ultrasound scans were obtained (LOGIQ™, GE Healthcare, WI/USA).

GE 9L-RS superficial linear probe (band width 3.33 – 10 MHz, GE Healthcare, WI/USA) was used for imaging, in frequency 8 – 10 MHz, and 3.5 – 5 cm depth (the depth setting differs according to neck circumference as well as the tongue bulk).

A generous amount of ultrasound gel was applied for better ultrasound transduction in the presence of the skin patches.

The transducer was positioned 2 cm from the chin in the mid-sagittal plane (Plane A), pointing cranially. Scans in this plane showed the skin, subcutaneous tissue and the thickness of tongue base muscles. The patient was then asked to move the tongue to confirm its' visualization in the

real-time sonography. Repeated images were collected and saved for offline measurements and analysis (Figure 2).

In a next step, the probe was turned 90° pointing cranially to scan images in coronal view (Plane B). This view showed the skin, subcutaneous tissue, the two anterior bellies of digastric muscles, mylohyoid, geniohyoid and genioglossus muscles. Images in this plane were saved (Figure 3).

Ultrasound scans in both planes were performed again during transcutaneous ES. The electrical current was delivered at 30Hz and pulse duration of 250 μ s. The current



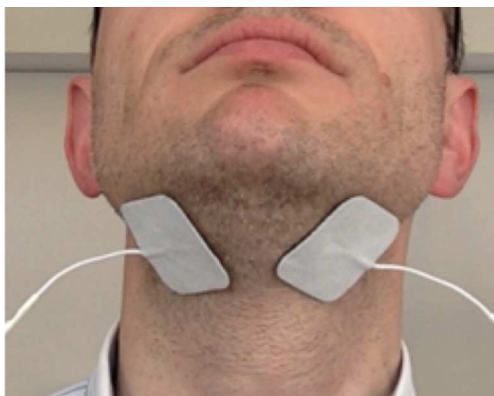

Figure 1 Frontal view showing the submental skin patches (4×4 cm²) placed in the submental area midway between angle of mandible and the chin.

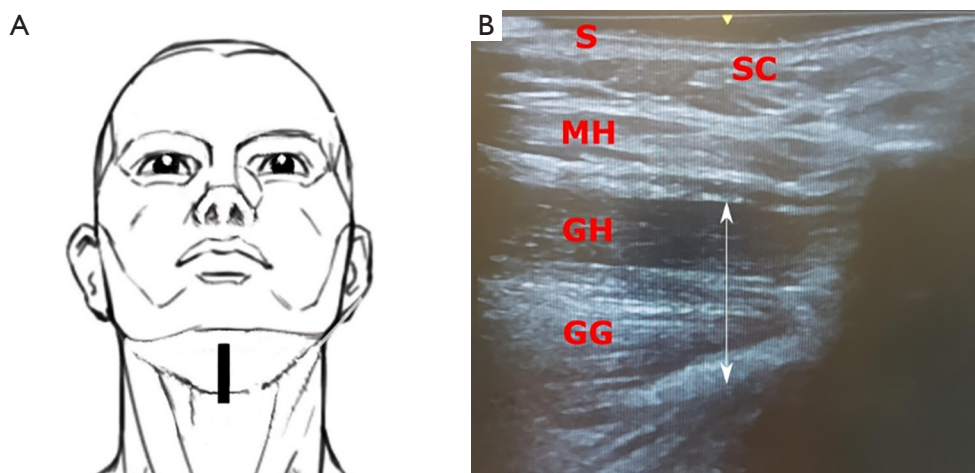

Figure 2 Sagittal view. (A) the position of the transducer in the submental area (mid-sagittal plane), (B) ultrasound scan in the mid-sagittal plane with the following structures: skin (S), subcutaneous tissue (SC), mylohyoid (MH), geniohyoid (GH) and genioglossus (GG). The distance of the upper margin of GH to the lower margin of GG represents the tongue base thickness (white arrow).

required to evoke a visible muscle contraction differed among patients.

Positions of the probe for each scanning plane are kept unchanged. The distance between the upper margin of the geniohyoid muscle to the lower margin of the genioglossus muscle represents the tongue thickness. This distance with stimulation (D2) and without stimulation (D1) allowed to calculate the change in diameters ($D2 - D1 = \Delta D$). The increase in the CSA of the tongue in the coronal plane is represented as ($A2 - A1 = \Delta A$) (Figures 4,5).

Offline evaluation of the scans regarding picture quality using a semi-quantitative scale (0–2 points, Figure 6), with '0' indicating poor and '2' indicating the best quality:

- ❖ Poor quality score ('0'), scans could not be clearly assessed due to blurred pictures, unadjusted and/or uncentralised view, not showing the structures of interest, unadjusted depth.
- ❖ Acceptable quality score ('1'), scans were of good average picture quality and resolution, but some of the structures were difficult to identify.
- ❖ Good quality score ('2'), scans could clearly assess and record all structures and measurements in both planes, no blurring with distinct borders, good view, with stimulation on and off.

Offline data analysis

At least four different pictures for each plane were recorded

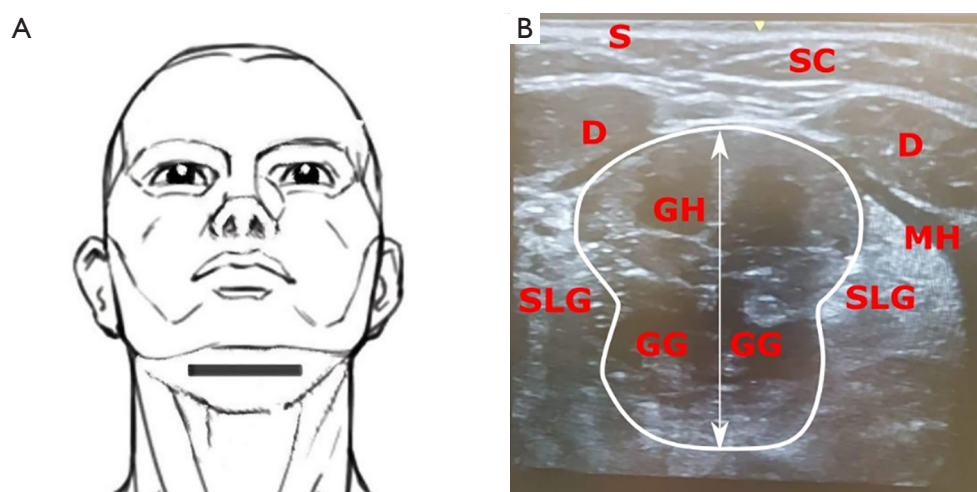

Figure 3 Coronal view. (A) positioning of the transducer in the submental area (coronal plane), (B) ultrasound scan in the coronal plane showing the following structures: skin (S), subcutaneous tissue (SC), anterior bellies of digastric muscles bilaterally (D), mylohyoid (MH), geniohyoid (GH), genioglossus (GG) and sublingual glands (SLG) on both sides. The distance of the upper margin of the GH to the lower border of the GG represents the tongue base thickness (white arrow) and the surrounding (white outline) represent the cross-sectional area (CSA).

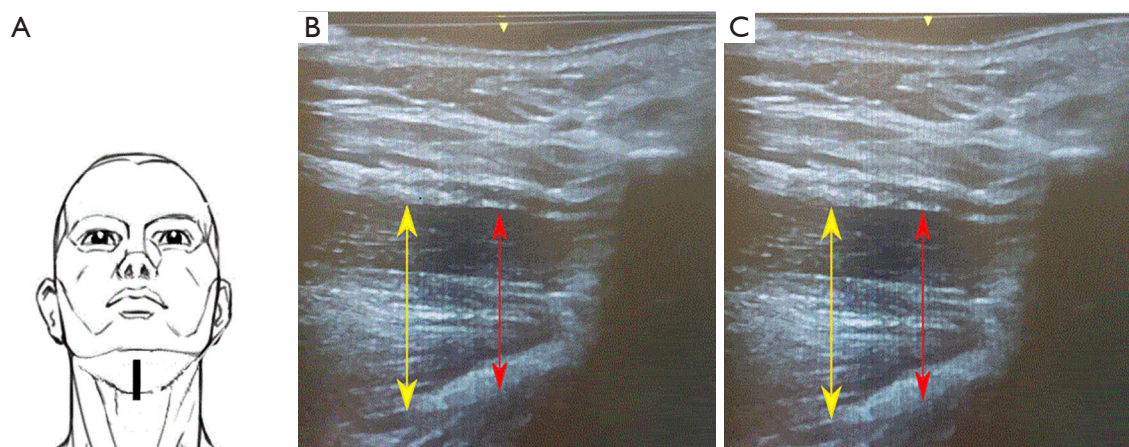

Figure 4 The tongue diameters in mid-sagittal plane with and without stimulation. (A) Position of the probe in the mid-sagittal plane, (B) in OFF-mode, illustrating the measured distances (D1), (C) in ON-mode, illustrating the increased distances (D2); in (B) & (C) tongue base thickness is measured in the mid-line by the double-arrowed red line, and in the widest diameter by the double-arrowed yellow line, ($D2 - D1 = \Delta D$).

and assessed for quality (0–2 points), on and off stimulation, respectively. Each structure was measured at least three different times on each picture, the average of these measurements was recorded. The following measurements were taken:

(I) Mid-sagittal plane: the midline and the widest

diameter of the tongue base thickness while stimulation was on compared to the off mode ($\Delta D_{\text{sagittal}}$; *Figure 4B,C*).

(II) Coronal plane: the tongue base thickness in the midline ($\Delta D_{\text{coronal}}$; *Figure 5B,C*) as well as the CSA of the tongue, comparing on with off mode (ΔA)

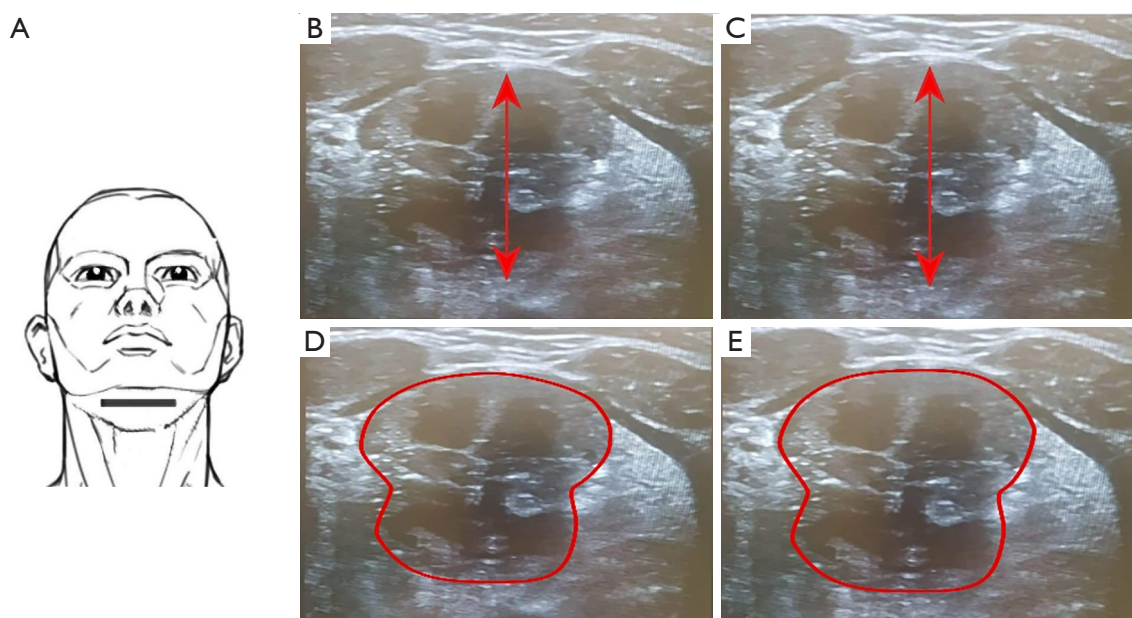

Figure 5 The tongue diameter and cross-sectional area in coronal plane with and without stimulation. (A) The position of the probe in the coronal plane. (B) In OFF-mode, illustrating the measured tongue base thickness with the double-headed red arrow (D1) and (C) in ON-mode, showing (D2). (D) In OFF-mode, illustrating the measured cross-sectional area (A1) of the tongue thickness (red outline) and (E) in ON-mode, showing the increased cross-sectional area (A2) with the red outline, ($A_2 - A_1 = \Delta A$).

(Figure 5D,E).

- (III) Differences in diameters (Δ) were reported in centimeters (cm) and percentual change (%) from baseline, and in square centimeters (cm^2) for the CSA.

Statistical analysis

The analysis of the data was carried out using the IBM SPSS 20.0 statistical package software (SPSS Inc., Chicago, IL, USA). Data were expressed as mean and standard deviation (SD) for quantitative parametric measures in addition to both number and percentage for categorized data. ANOVA test was used for comparison between different planes using a post-hoc analysis with Least Significance Difference (LSD) for multiple comparisons. Correlations between the parameters were analysed reporting the Pearson correlation analysis. A P value of 0.05 or less was considered significant. Bland-Altman plots were used to detect bias and 95% limits of agreement between different ultrasound measurements.

Results

The study screened 26 and enrolled 14 patients with OSA

[AHI 19.6 (10.7) $\times \text{hour}^{-1}$] (Figure 7). The patients were middle-aged, overweight, with more men included. During ES, first sensation of the current was noted at 4.4 (1.5) mA, while contraction of the muscles was achieved at a level of 10.9 (1.1) mA (Table 1).

The mean quality of the ultrasound scans was scored as acceptable or good with 1.5 (0.5) points. The tongue base in the mid-sagittal plane ($\Delta D_{\text{sagittal}}$) increased by +12.2% (4.0%) with stimulation (Figure 8; $P < 0.001$). The widest diameter in the sagittal plane increased similarly by +12.9% (5.2%) during stimulation (Figure 9; $P < 0.001$; Table 2).

In the coronal plane, $\Delta D_{\text{coronal}}$ increased by +12.3% (4.6%) with stimulation, while $\Delta A_{\text{coronal}}$ increased by +18.9% (3.0%) ($P < 0.001$, respectively; Table 2; Figures 10,11).

Although similar changes were recorded in the different planes and parameters, there was no significant correlation between them (Table 3).

A Bland-Altman plot was generated to demonstrate the bias between the measurements in two planes (mid-sagittal and coronal diameters). The bias for ΔD in both planes was small [1×10^{-3} (0.056) cm] and the 95% limits of agreement reached from -0.109 to 0.111 cm (Figure 12).

There was a negative correlation between age and ΔA (coronal plane, $r = -0.6$, $P = 0.03$; Table 4).

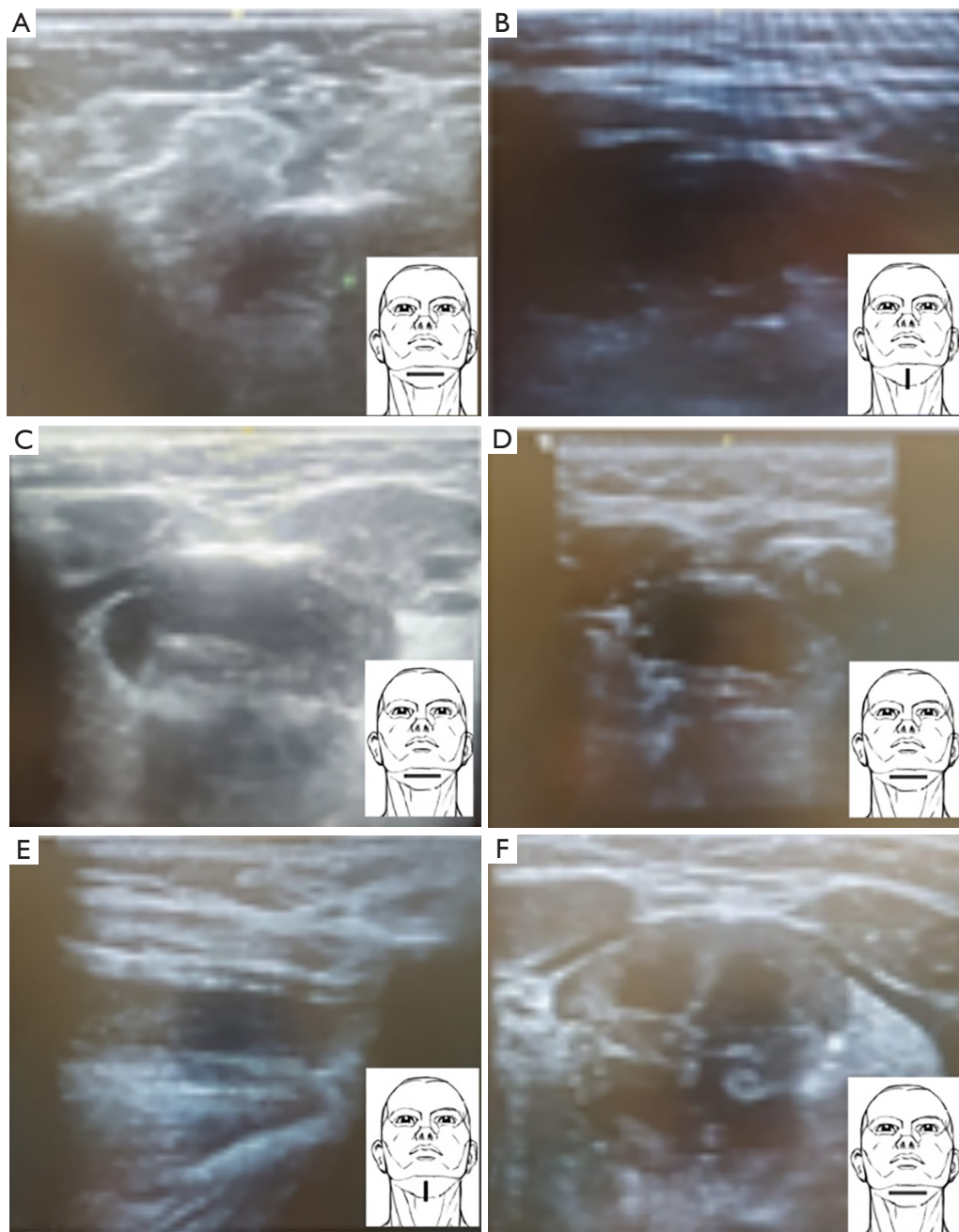

Figure 6 Different ultrasound pictures of the submental area, the positioning of the probe is shown on the right lower corner of each picture, they were classified according to semi-quantitative score. (A) and (B) are scored as '0' due to inaccurate positioning of the probe (not centralized), improper view not showing the required structures, (C) and (D) are scored as '1', as they hardly show the lower margins. (E) and (F) are scored as '2', with good quality, unblurred vision showing the required structures adequately with proper positioning of the probe.

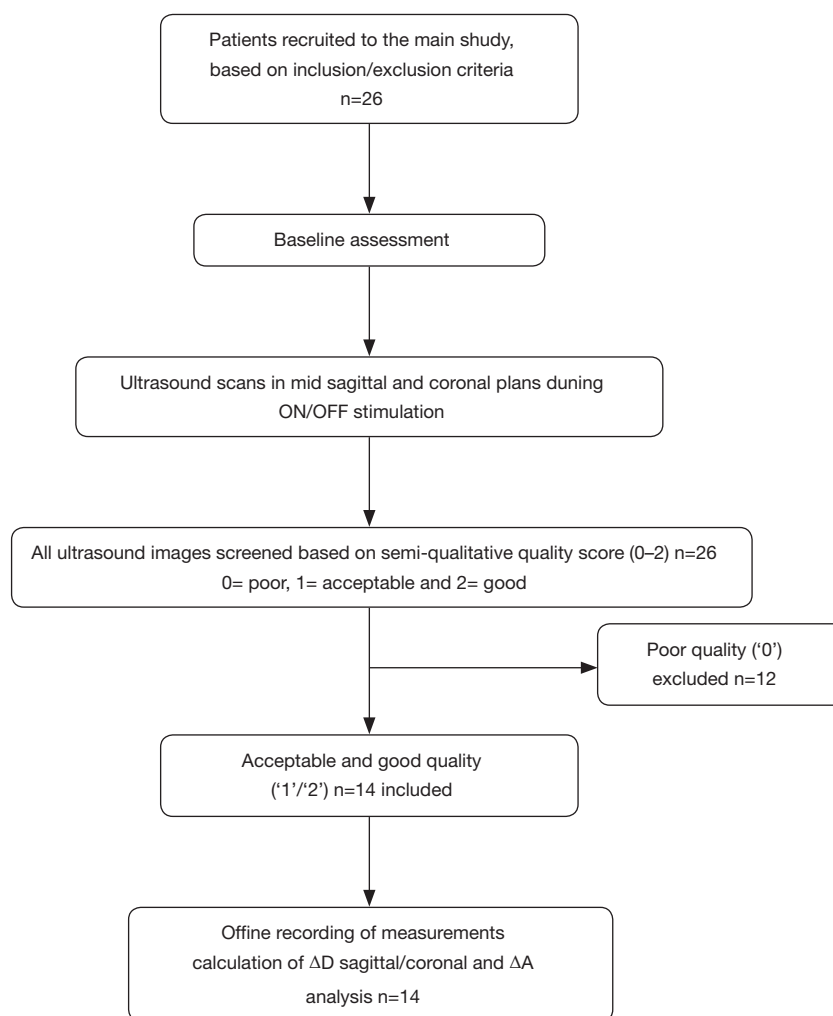

Figure 7 Flowchart showing the trial procedure steps.

Table 1 Patients characteristics, reported as mean (SD), gender reported in numbers

Parameter (n=14)	Mean ± SD
Sex (male/female)	8/6
Age (year)	57.6 (9.8)
Weight (kg)	87.4 (11.8)
Height (m)	1.70 (0.10)
BMI (kg/m ²)	29.5 (2.8)
Neck circumference (cm)	39.1 (4.0)
ESS (points)	9.6 (5.0)
AHI (event × hour ⁻¹)	19.6 (10.7)
Electrical current (mA)	10.9 (1.1)

ESS, Epworth Sleepiness Scale score. AHI, Apnea-Hypopnea Index.

Discussion

In this study, we found that on analysis of the mid-sagittal and coronal ultrasound images of the submental area in 14 awake seated OSA patients, the tongue base thickness and CSA were significantly increased during the use of the transcutaneous ES. There was small bias for ΔD in both planes (95% limits of agreement: -0.109 to 0.111 cm). Contraction is best detected in the CSA of the tongue base in the coronal plane. Thus, the contraction of the upper airway dilator muscles in direct response to transcutaneous ES can be visualised using ultrasound.

In this context, reproducible measurements of the contraction of the tongue-ground muscles in the mid-sagittal and coronal planes indicate a thickening of the muscles of about 10% (ΔD) (35). Considering the CSA of

a muscle with a round model, any contraction leading to an increased diameter of +10% results in an increase of the CSA of about 21% ($CSA = \pi * r^2$) (35), and this is consistent with the observations of increased dimensions in the coronal plane ($\Delta A_{\text{coronal}}$). The quality of the measurements depends

on the individual anatomy, with a large neck circumference making it difficult to position the probe. However, once a good view is achieved, measurements of upper airway dilator muscle contraction can be accurately recorded.

Clinical significance

Previous studies have shown the importance of using different imaging methods (MRI, DISE and ultrasound) in visualisation of the pharynx, the tongue and the upper airway dilator muscles in OSA (38,41,42) evaluating the response of different muscle groups to ES, typically applied via HNS (43), but also non-invasively (30,35,36). In the current study, we demonstrated the use of ultrasound to detect muscle contraction in response to the electrical current delivered transcutaneously in awake patients with OSA. Although ultrasound imaging is non-invasive and allows good visualisation of the pharyngeal structures, standardisation of the technique is challenging. Posture, mouth position (open/closed), wake state, activity (talking/quiet), probe positioning and movement artefacts can make accurate recordings difficult, as indicated by the excluded screened patients. However, we have shown reproducible results indicating the contraction of the upper airway dilator muscles in different planes, indicating that there is little difference in the mid-sagittal and coronal planes. Similarly, the percentual change in the mid-line diameter or the largest diameter in the sagittal plane indicates that both can be chosen for analysis, as long as comparisons are made with the correct reference. Our group has previously used ultrasound scans with similar findings, describing an increase in the distance from skin-to-tongue surface of 10.0% (2.8%) on the sagittal view and 9.4% (3.7%) on the coronal view (35).

Hofauer *et al.*, used sonography to evaluate tongue motions in OSA patients who were using HNS. The tongue was scanned in four planes and, the horizontal and sagittal

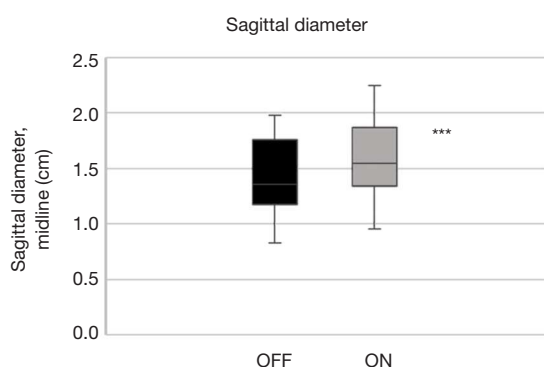

Figure 8 Box and whisker plot illustrating the recorded measurements of tongue base in the sagittal plane, midline ($\Delta D_{\text{sagittal}}$); OFF-mode (black box, left), ON-mode (grey box, right side). ***, $P < 0.001$.

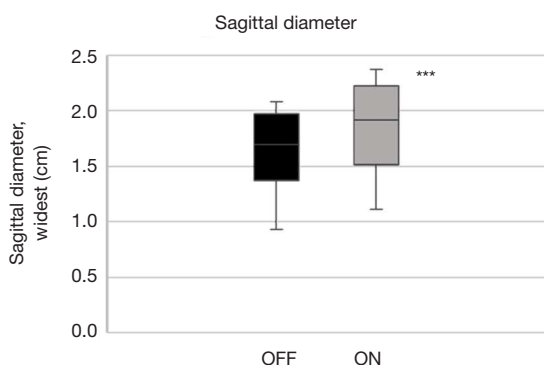

Figure 9 Box and whisker plots chart illustrating the widest diameter in mid-sagittal plane, OFF-mode (black box, left), ON-mode (grey box, right). ***, $P < 0.001$.

Table 2 Mean (SD) of the measurements recorded in the two planes with electrical stimulation on and off

	Off	On	Δ change	% change	P value
Sagittal diameter, midline (cm)	1.41 (0.37)	1.58 (0.40)	0.17 (0.07)	12.2 (4.0)	<0.001
Sagittal diameter, widest (cm)	1.64 (0.37)	1.85 (0.42)	0.21 (0.09)	12.9 (5.3)	<0.001
Plane B, coronal midline diameter (cm)	1.40 (0.28)	1.57 (0.29)	0.17 (0.04)	12.3 (4.6)	<0.001
Plane B, Coronal CSA (cm ²)	2.60 (0.63)	3.10 (0.77)	0.49 (0.16)	18.9 (3.0)	<0.001

CSA, cross sectional area (reported in cm²), other parameters reported in cm and percent (%).

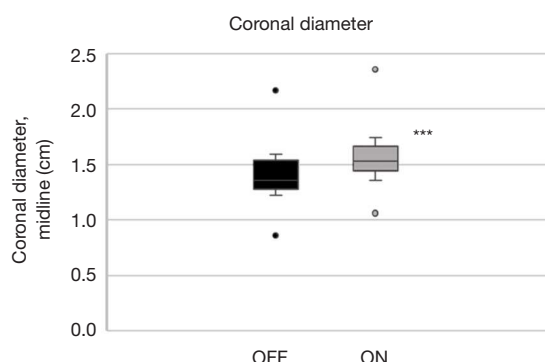

Figure 10 Box-whisker plots illustrating the coronal diameter; OFF (black box, left) and ON (grey box, right). ***, $P < 0.001$.

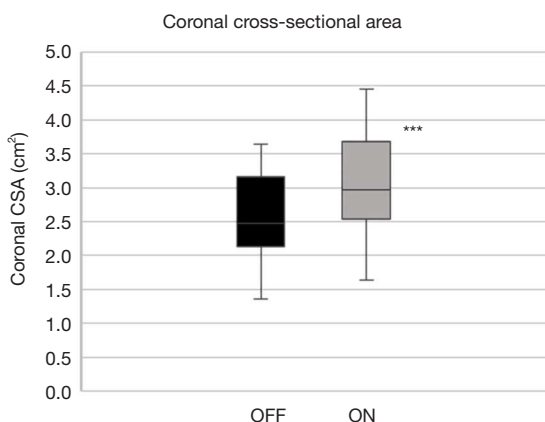

Figure 11 Box-whisker plots chart illustrating the coronal cross-sectional area (CSA); OFF (black box, left) and ON (grey box, right). ***, $P < 0.001$.

Table 3 Pearson correlation analysis; % change

Parameters (change, %)	R	P
sagittal midline vs. coronal midline diameter	0.391	0.17
sagittal midline diameter vs. coronal CSA	0.295	0.31
coronal midline diameter vs. coronal CSA	0.274	0.34

CSA, cross-sectional area.

planes were found to be preferable to the other investigated planes. Tongue motion was evident on the right (implanted) side in 75% in the horizontal plane (44). In our study, we detected motion during muscle contraction in 80%.

Kwan *et al.*, compared ultrasound with magnetic resonance imaging to assess the sagittal measurements of the tongue movement during respiration in twenty-

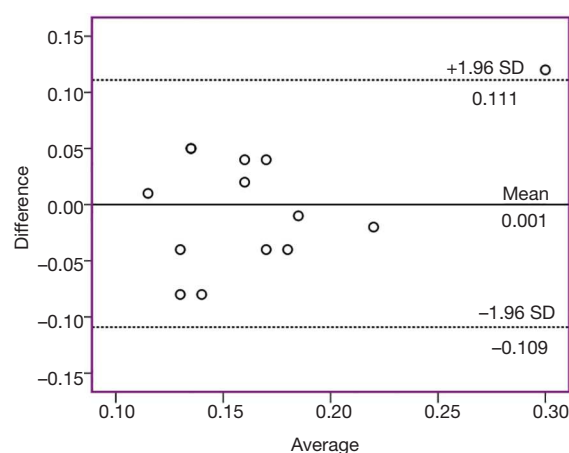

Figure 12 Bland-Altman plots for ΔD sagittal vs. coronal.

one participants with and without OSA. There was an agreement between the two imaging methods with respect to the anteroposterior tongue motion during inspiration. Ultrasound measurements of the posterior tongue displacement were 0.24 ± 0.64 mm greater than MRI measurements (95% limits of agreement: 1.03 to -1.49). The study concluded that ultrasound was a suitable method for measuring tongue movements (45).

In an earlier study, Liu *et al* measured the lateral pharyngeal wall thickness using ultrasound in fifty-eight patients with OSA who had an $AHI \geq 10 \times \text{hour}^{-1}$ and eighteen patients with an $AHI < 10 \times \text{hour}^{-1}$. The sonographic measurements correlated well when compared to magnetic resonance imaging in 15 patients out of the entire cohort (46).

Schwab *et al.*, used computer tomography (CT) imaging during wakefulness in seven patients who responded to HNS and compared it to six non-responders. The patients had baseline scans without HNS, followed by repeat scans with HNS. In the baseline scan it was found that responders to HNS had a smaller soft palate volume and, with stimulation, they had a greater tongue displacement anteriorly, an increased retroglottal airway size, as well as a greater shortening of the mandible-hyoid distance. It was concluded that these findings can be considered as predictors of response to upper airway stimulation. (47). In our study, anterior tongue displacement was reliably observed. Despite difficulty of soft palate volume assessment by ultrasound, further studies are needed to assess the retroglottal airway size and the mandible-hyoid distance (48-50) with observation of changes in response to the ES.

Table 4 Correlations of ΔD and ΔA with demographics, variables defining obstructive sleep apnoea (OSA), skin and subcutaneous tissue measured on ultrasound images

	$\Delta D_{\text{sagittal, midline}}$		$\Delta D_{\text{sagittal, widest}}$		$\Delta D_{\text{Coronal, midline}}$		$\Delta A_{\text{coronal}}$	
	r	P	r	P	r	P	r	P
Age	-0.029	0.92	0.15	0.61	-0.441	0.11	-0.6	0.03*
BMI	0.354	0.21	0.291	0.31	0.394	0.16	-0.286	0.32
Neck circumference	0.159	0.60	0.341	0.25	-0.094	0.76	-0.013	0.97
ESS	0.069	0.82	0.304	0.29	-0.017	0.96	-0.347	0.22
AHI	-0.186	0.52	-0.023	0.94	0.366	0.20	0.423	0.13
Skin	-0.114	0.699	-0.205	0.481	0.233	0.423	0.023	0.937
SC	0.264	0.362	0.42	0.135	-0.06	0.839	-0.138	0.638
Skin & SC	0.242	0.405	0.379	0.181	-0.008	0.977	-0.134	0.647

*, $P < 0.05$. BMI, body-mass index; ESS, Epworth Sleepiness Scale; AHI, Apnea-Hypopnea Index; SC, subcutaneous tissue. Skin and SC thickness in cm; ΔD , change in diameter; ΔA , change in area.

Limitations

This was a small physiological sub-study on the feasibility of a novel approach to assess upper airway muscle dilator response to transcutaneous ES. Although the sample size was small, reproducible measurements were obtained in multiple planes by the investigators. The ultrasound settings, particularly quality of tissue penetration of the picture varied amongst patients due to neck circumference and bulky soft tissue, as well as the anatomical relief allowing the placement of the probe in the right position. A previous lack of standardisation regarding recommendations about positioning and pressure of the applied probe may have further contributed to variability in the measurements. And thus, 12 (46%) out of 26 patients were excluded during the screening process (semi-quantitative score) due to low quality of their ultrasound images. Lastly, the patches used for transcutaneous ES interfered with the placement of the ultrasound probe and this emphasises the importance of an experienced investigator to record reliable measurements when assessing patients. Future studies could compare this method on a larger sample size and test different positions and investigators, as well as standardisation approaches. Furthermore, it would be useful to understand whether the observed effects of ES on the upper airway dilator muscles in the seated posture can be translated to the supine position, as this may be more relevant to the asleep patients. However, none of these confounders negate the relevance of having a ubiquitous tool available at the bedside when screening for responders to ES prior to engaging them for

further assessments.

Conclusions

Ultrasound can visualise the upper airway dilator muscles in OSA patients and may serve to identify responders to ES to treat OSA, like HNS and TESLA. It has the advantage of being non-invasive and is widely available at the bedside. Despite limitations when using ultrasound due to qualitative pictures, contraction caused by transcutaneous ES can be determined by measuring the sagittal and coronal diameters of the tongue base. In future studies, it would be useful to combine the non-invasive ultrasound approach with other techniques, such as DISE and MRI, to validate the approach when assessing patients with OSA for novel treatment trials.

Acknowledgments

The views expressed are those of the authors and not necessarily those of the NHS, the NIHR or the Department of Health.

Funding: None.

Footnote

Provenance and Peer Review: This article was commissioned by the Guest Editor (Joerg Steier) for the series “5th Clinical Update Sleep” published in Journal of Thoracic Disease. The article was sent for external peer review organized by the Guest Editor and the editorial office.

Reporting Checklist: The authors have completed the STROBE reporting checklist. Available at <http://dx.doi.org/10.21037/jtd-cus-2020-001>

Data Sharing Statement: Available at <http://dx.doi.org/10.21037/jtd-cus-2020-001>

Conflicts of Interest: All authors have completed the ICMJE uniform disclosure form (available at <http://dx.doi.org/10.21037/jtd-cus-2020-001>). The series “5th Clinical Update Sleep” was commissioned by the editorial office without any funding or sponsorship. JS served as the unpaid Guest Editor of the series and serves as an unpaid editorial board member of *Journal of Thoracic Disease*. JS’s contribution was partially supported by the National Institute for Health Research (NIHR) Biomedical Research Centre based at Guy’s and St Thomas’ NHS Foundation Trust and King’s College London. The authors have no other conflicts of interest to declare.

Ethical Statement: The authors are accountable for all aspects of the work in ensuring that questions related to the accuracy or integrity of any part of the work are appropriately investigated and resolved. The trial was conducted in accordance with the Declaration of Helsinki (as revised in 2013) and the Harmonised Tripartite Guideline for Good Clinical Practice from the International Conference on Harmonisation. This was a physiological substudy of a randomised controlled trial (NCT03160456) that was approved by the responsible research ethics committee. All patients enrolled completed the informed consent form.

Open Access Statement: This is an Open Access article distributed in accordance with the Creative Commons Attribution-NonCommercial-NoDerivs 4.0 International License (CC BY-NC-ND 4.0), which permits the non-commercial replication and distribution of the article with the strict proviso that no changes or edits are made and the original work is properly cited (including links to both the formal publication through the relevant DOI and the license). See: <https://creativecommons.org/licenses/by-nc-nd/4.0/>.

References

1. Peppard PE, Young T, Barnet JH, et al. Increased prevalence of sleep-disordered breathing in adults. *Am J Epidemiol* 2013;177:1006-14.
2. Steier J, Martin A, Harris J, et al. Predicted relative prevalence estimates for obstructive sleep apnoea and the associated healthcare provision across the UK. *Thorax* 2014;69:390-2.
3. Marin JM, Carrizo SJ, Vicente E, et al. Long-term cardiovascular outcomes in men with obstructive sleep apnoea-hypopnoea with or without treatment with continuous positive airway pressure: An observational study. *Lancet* 2005;365:1046-53.
4. Punjabi NM, Caffo BS, Goodwin JL, et al. Sleep-disordered breathing and mortality: A prospective cohort study. *PLoS Med* 2009;6:e1000132.
5. Benjafield AV, Ayas NT, Eastwood PR, et al. Estimation of the global prevalence and burden of obstructive sleep apnoea: a literature-based analysis. *Lancet Respir Med* 2019;7:687-98.
6. Jordan AS, McSharry DG. Adult obstructive sleep apnoea syndrome. *J R Coll Physicians Lond* 1999;33:439-44.
7. Eckert DJ, Malhotra A. Pathophysiology of adult obstructive sleep apnea. *Proc Am Thorac Soc* 2008;5:144-53.
8. Bosi M, De Vito A, Kotecha B, et al. Phenotyping the pathophysiology of obstructive sleep apnea using polygraphy/polysomnography: a review of the literature. *Sleep Breath* 2018;22:579-92.
9. Romero-Corral A, Caples SM, Lopez-Jimenez F, et al. Interactions between obesity and obstructive sleep apnea: Implications for treatment. *Chest* 2010;137:711-9.
10. Deng X, Gu W, Li Y, et al. Age-group-specific associations between the severity of obstructive sleep apnea and relevant risk factors in male and female patients. *PLoS One* 2014;9:e107380.
11. Simou E, Britton J, Leonardi-Bee J. Alcohol and the risk of sleep apnoea: a systematic review and meta-analysis. *Sleep Med* 2018;42:38-46.
12. Zhu H, Xu H, Chen R, et al. Smoking, obstructive sleep apnea syndrome and their combined effects on metabolic parameters: Evidence from a large cross-sectional study. *Sci Rep* 2017;7:8851.
13. Dempsey JA, Veasey SC, Morgan BJ, et al. Pathophysiology of sleep apnea. *Physiol Rev* 2010;90:47-112.
14. Steier J, Jolley CJ, Seymour J, et al. Increased load on the respiratory muscles in obstructive sleep apnea. *Respir Physiol Neurobiol* 2010;171:54-60.
15. Quinnell TG, Bennett M, Jordan J, et al. A crossover randomised controlled trial of oral mandibular advancement devices for obstructive sleep apnoea-

- hypopnoea (TOMADO). *Thorax* 2014;69:938-45.
16. de Vries GE, Hoekema A, Doff MHJ, et al. Usage of positional therapy in adults with obstructive sleep apnea. *J Clin Sleep Med* 2015;11:131-7.
 17. Spicuzza L, Caruso D, Maria G. Obstructive sleep apnoea syndrome and its management. *Ther Adv Chronic Dis* 2015;6:273-85.
 18. Mitchell LJ, Davidson ZE, Bonham M, et al. Weight loss from lifestyle interventions and severity of sleep apnoea: A systematic review and meta-analysis. *Sleep Med* 2014;15:1173-83.
 19. Sarkhosh K, Switzer NJ, El-Hadi M, et al. The impact of bariatric surgery on obstructive sleep apnea: A systematic review. *Obes Surg* 2013;23:414-23.
 20. MacKay SG, Chan L. Surgical Approaches to Obstructive Sleep Apnea. *Sleep Med Clin* 2016;11:331-41.
 21. Sethukumar P, Kotecha B. Tailoring surgical interventions to treat obstructive sleep apnoea: one size does not fit all. *Breathe* 2018;14:e84-93.
 22. Sullivan CE, Berthon-Jones M, Issa FG, et al. Reversal of obstructive sleep apnoea by continuous positive airway pressure applied through the nares. *Lancet* 1981;1:862-5.
 23. Cao MT, Sternbach JM, Guilleminault C. Continuous positive airway pressure therapy in obstructive sleep apnea: benefits and alternatives. *Expert Rev Respir Med* 2017;11:259-72.
 24. Pengo MF, Czaban M, Berry MP, et al. The effect of positive and negative message framing on short term continuous positive airway pressure compliance in patients with obstructive sleep apnea. *J Thorac Dis* 2018;10:S160-9.
 25. Richard W, Venker J, den Herder C, et al. Acceptance and long-term compliance of nCPAP in obstructive sleep apnea. *Eur Arch Otorhinolaryngol* 2007;264:1081-6.
 26. Mezzanotte WS, Tangel DJ, White DP. Waking Genioglossal Electromyogram in Sleep Apnea Patients versus Normal Controls (a Neuromuscular Compensatory Mechanism). *J Clin Invest* 1992;89:1571-9.
 27. Mezzanotte WS, Tangel DJ, White DP. Influence of sleep onset on upper-airway muscle activity in apnea patients versus normal controls. *Am J Respir Crit Care Med* 1996;153:1880-7.
 28. Pengo MF, Steier J. Emerging technology: electrical stimulation in obstructive sleep apnoea. *J Thorac Dis* 2015;7:1286-97.
 29. Strollo PJ, Soose RJ, Maurer JT, et al. Upper-Airway Stimulation for Obstructive Sleep Apnea. *N Engl J Med* 2014;370:139-49.
 30. Pengo MF, Xiao S, Ratneswaran C, et al. Randomised sham-controlled trial of transcutaneous electrical stimulation in obstructive sleep apnoea. *Thorax* 2016;71:923-31.
 31. Bisogni V, Pengo MF, De Vito A, et al. Electrical stimulation for the treatment of obstructive sleep apnoea: a review of the evidence. *Expert Rev Respir Med* 2017;11:711-20.
 32. NICE. Hypoglossal nerve stimulation for moderate to severe obstructive sleep apnoea. 2017. Available online: www.nice.org.uk/guidance/ipg598
 33. Woodson BT, Strohl KP, Soose RJ, et al. Upper Airway Stimulation for Obstructive Sleep Apnea: 5-Year Outcomes. *Otolaryngol Head Neck Surg* 2018;159:194-202.
 34. Eastwood PR, Barnes M, MacKay SG, et al. Bilateral hypoglossal nerve stimulation for treatment of adult obstructive sleep apnoea. *Eur Respir J* 2020;55:1901320.
 35. Steier J, Seymour J, Rafferty GF, et al. Continuous transcutaneous submental electrical stimulation in obstructive sleep apnea: A feasibility study. *Chest* 2011;140:998-1007.
 36. He B, Al-Sherif M, Nido M, et al. Domiciliary use of transcutaneous electrical stimulation for patients with obstructive sleep apnoea: A conceptual framework for the TESLA home programme. *J Thorac Dis* 2019;11:2153-64.
 37. Ratneswaran D, Guni A, Pengo MF, et al. Electrical stimulation as therapeutic approach in obstructive sleep apnea—a meta-analysis. *Sleep Breath* 2020. doi: 10.1007/s11325-020-02069-2.
 38. Feng Y, Keenan BT, Wang S, et al. Dynamic upper airway imaging during wakefulness in obese subjects with and without sleep apnea. *Am J Respir Crit Care Med* 2018;198:1435-43.
 39. DE Corso E, Fiorita A, Rizzotto G, et al. The role of drug-induced sleep endoscopy in the diagnosis and management of obstructive sleep apnoea syndrome: our personal experience. *Acta Otorhinolaryngol Ital* 2013;33:405-13.
 40. Isaiah A, Mezrich R, Wolf J. Ultrasonographic Detection of Airway Obstruction in a Model of Obstructive Sleep Apnea. *Ultrasound Int Open* 2017;3:E34-42.
 41. Wang SH, Keenan BT, Wiemken A, et al. Effect of Weight Loss on Upper Airway Anatomy and the Apnea-Hypopnea Index. The Importance of Tongue Fat. *Am J Respir Crit Care Med* 2020;201:718-27.
 42. Oliven R, Cohen G, Dotan Y, et al. Alteration in upper airway dilator muscle coactivation during sleep: Comparison of patients with obstructive sleep apnea and healthy subjects. *J Appl Physiol* 2018;124:421-9.

43. Baptista PM, Costantino A, Moffa A, et al. Hypoglossal Nerve Stimulation in the Treatment of Obstructive Sleep Apnea: Patient Selection and New Perspectives. *Nat Sci Sleep* 2020;12:151-9.
44. Hofauer B, Strohl K, Knopf A, et al. Sonographic evaluation of tongue motions during upper airway stimulation for obstructive sleep apnea — a pilot study. *Sleep Breath* 2017;21:101-7.
45. Kwan BCH, Jugé L, Gandevia SC, et al. Sagittal Measurement of Tongue Movement During Respiration: Comparison Between Ultrasonography and Magnetic Resonance Imaging. *Ultrasound Med Biol* 2019;45:921-34.
46. Liu KH, Chu WCW, To KW, et al. Sonographic measurement of lateral parapharyngeal wall thickness in patients with obstructive sleep apnea. *Sleep* 2007;30:1503-8.
47. Schwab RJ, Wang SH, Verbraecken J, et al. Anatomic predictors of response and mechanism of action of upper airway stimulation therapy in patients with obstructive sleep apnea. *Sleep* 2018;41:1-12.
48. Singh M, Chin K, Chan V, et al. Use of Sonography for Airway Assessment An Observational Study. *J Ultrasound Med* 2010;29:79-85.
49. Shu CC, Lee P, Lin JW, et al. The Use of Sub-Mental Ultrasonography for Identifying Patients with Severe Obstructive Sleep Apnea. *PLoS One* 2013;8:e62848.
50. Petrișor C, Trancă S, Szabo R, et al. Clinical versus Ultrasound Measurements of Hyomental Distance Ratio for the Prediction of Difficult Airway in Patients with and without Morbid Obesity. *Diagnostics* 2020;10:140.

Cite this article as: Al-Sherif M, He B, Schwarz EI, Cheng M, Said AF, AbdelWahab NH, Refat N, Luo Y, Ratneswaran D, Steier J. Ultrasound assessment of upper airway dilator muscle contraction during transcutaneous electrical stimulation in patients with obstructive sleep apnoea. *J Thorac Dis* 2020;12(Suppl 2):S139-S152. doi: 10.21037/jtd-cus-2020-001