



**University of  
Zurich**<sup>UZH</sup>

**Zurich Open Repository and  
Archive**

University of Zurich  
University Library  
Strickhofstrasse 39  
CH-8057 Zurich  
[www.zora.uzh.ch](http://www.zora.uzh.ch)

---

Year: 2020

---

## **Ridge preservation of compromised extraction sockets applying a soft cortical membrane: A canine proof-of-principle evaluation**

Fischer, Kai R ; Götz, Werner ; Kauffmann, Frederic ; Schmidlin, Patrick R ; Friedmann, Anton

**Abstract:** Objectives: To explore whether placement of a soft cortical membrane can restore and regenerate the original alveolar ridge contour in deficient sockets. Materials and methods: One Beagle dog was used in this proof-of-principle evaluation. In a first intervention, a standardized buccal dehiscence defect was artificially created at the distal roots of the 3rd and 4th mandibular premolars. Four weeks later, following endodontic treatment of the mesial roots, teeth were hemisected and the distal roots were extracted without raising a flap. A cortical membrane (Lamina®, Osteobiol) was placed outside of the bony envelope of the extraction socket to rebuild the buccal bone contour. Afterwards, sockets were filled with a collagen-modified porcine bone graft material (Gen-Os®, Osteobiol) to the level of the surrounding bone height. The socket orifice was closed with a porcine dermal matrix (Derma®). After four months, block specimens containing the socket-sites and remaining roots were retrieved, histologically processed and analyzed. Results: Surgery and post-operative healing were uneventful. Histologically, bone formation under the membrane was found, i.e. bony protrusions and ossicles by osteoblasts could be identified. Concomitantly, the membrane showed clear signs of degradation. Bone substitute was well integrated in newly formed bone and resorption of particles was found. Conclusion: Three major observations were made in the present proof-of-principle study: (i) regeneration of a compromised socket seems possible when applying the presented approach, (ii) the soft cortical membrane was sufficiently stable to allow for the establishment of the contour and to inhibit soft tissue invasion and (iii) the applied xenogenic graft material was undergoing remodelling processes while allowing adequate bone regeneration. Keywords: Compromised socket; Cortical lamina; Extraction socket; Porcine bone substitute; Ridge preservation.

DOI: <https://doi.org/10.1016/j.aanat.2020.151524>

Posted at the Zurich Open Repository and Archive, University of Zurich

ZORA URL: <https://doi.org/10.5167/uzh-195937>

Journal Article

Accepted Version



The following work is licensed under a Creative Commons: Attribution-NonCommercial-NoDerivatives 4.0 International (CC BY-NC-ND 4.0) License.

Originally published at:

Fischer, Kai R; Götz, Werner; Kauffmann, Frederic; Schmidlin, Patrick R; Friedmann, Anton (2020). Ridge preservation of compromised extraction sockets applying a soft cortical membrane: A canine

proof-of-principle evaluation. *Annals of Anatomy - Anatomischer Anzeiger*, 231:151524.  
DOI: <https://doi.org/10.1016/j.aanat.2020.151524>

# **Ridge preservation of compromised extraction sockets applying a soft cortical membrane: A canine proof-of-principle evaluation**

Kai R. Fischer, Dr.med.dent. <sup>1,2</sup>

Werner Götz, Prof. Dr.med. <sup>4</sup>

Frederic Kauffmann, Dr.med.dent. <sup>3</sup>

Patrick R. Schmidlin, Prof. Dr.med.dent. <sup>2</sup>

Anton Friedmann, Prof. Dr.med.dent. <sup>1</sup>

- <sup>1</sup> Department for Periodontology, Faculty of Health, Witten/Herdecke University, Witten, Germany
- <sup>2</sup> Clinic of Conservative and Preventive Dentistry, Division of Periodontology and Peri-implant Diseases, Zurich University, Switzerland
- <sup>3</sup> Department of Oral and Craniomaxillofacial Surgery, University Medical Center, Freiburg, Germany
- <sup>4</sup> Department for Orthodontics, Friedrich-Wilhelm-University Bonn, Bonn, Germany

**Running head:** Socket rebuilding with a soft cortical membrane

**Keywords:** Extraction socket, ridge preservation, cortical lamina, compromised socket, porcine bone substitute

## **Corresponding author:**

Dr. Kai Fischer

Clinic of Conservative and Preventive Dentistry

Division of Periodontology and Peri-implant Diseases

Zurich University, Switzerland

E: kai.fischer@zzm.uzh.ch

## **Abstract**

*Objectives:* To explore whether placement of a soft cortical membrane can restore and regenerate the original alveolar ridge contour in deficient sockets.

*Material and Methods:* One Beagle dog was used in this proof-of-principle evaluation. In a first intervention, a standardized buccal dehiscence defect was artificially created at the distal roots of the 3<sup>rd</sup> and 4<sup>th</sup> mandibular premolars. Four weeks later, following endodontic treatment of the mesial roots, teeth were hemisected and the distal roots were extracted without raising a flap. A cortical membrane (Lamina<sup>®</sup>, Osteobiol) was placed outside of the bony envelope of the extraction socket to rebuild the buccal bone contour. Afterwards, sockets were filled with a collagen-modified porcine bone graft material (Gen-Os<sup>®</sup>, Osteobiol) to the level of the surrounding bone height. The socket orifice was closed with a porcine dermal matrix (Derma<sup>®</sup>). After 4 months, block specimens containing the socket-sites and remaining roots were retrieved, histologically processed and analysed.

*Results:* Surgery and post-operative healing were uneventful. Histologically, bone formation under the membrane was found, i.e. bony protrusions and ossicles by osteoblasts could be identified. Concomitantly, the membrane showed clear signs of degradation. Bone substitute was well integrated in newly formed bone and resorption of particles was found.

*Conclusion:* Three major observations were made in the present proof-of-principle study: i) regeneration of a compromised socket seems possible when applying the presented approach, ii) the soft cortical membrane was sufficiently stable to allow for the establishment of the contour and to inhibit soft tissue invasion and iii) the applied

xenogenic graft material was undergoing remodelling processes while allowing adequate bone regeneration.

## **1. Introduction**

Maintaining hard and soft tissue architecture after tooth extraction represents a prerequisite to achieve functional and esthetic results. Conventional tooth extraction is still performed without any additional tissue manipulation in routine dental practice. The formed blood clot serves as a natural scaffold for granulation tissue formation and, finally, to new bone formation (Devlin and Sloan, 2002; Kanyama et al., 2003). Soft tissue closure of the extraction site by keratinized tissue is established after about 24-35 days (Amler, 1969). However, interim healing by granulation tissue may result in vertical and horizontal hard and soft tissue volume reduction. Bone loss in horizontal dimension may account for up to 5–7 mm in the first ten months, which corresponds to approximately 50 % of the original width of the alveolar bone (Schropp et al., 2003). It has been shown that particularly the buccal bone plate is resorbed during healing process leading to collapse and shrinkage of surrounding soft tissues as well (Araujo and Lindhe, 2005).

Different treatment options of extraction socket – generally accepted as a standard treatment approach - have therefore been considered and controversially discussed in literature. Several studies have proposed various ridge preservation techniques, including placement of graft materials and/or usage of occlusive membranes focusing on preservation and regeneration of hard tissue (Artzi and Nemcovsky, 1998; Artzi et al., 2000; Cardaropoli et al., 2005; Carmagnola et al., 2003b; Elian et al., 2007; Fickl et al., 2007; Lekovic et al., 1998; Lekovic et al., 1997). As a conclusion, most studies demonstrated that ridge preservation techniques are beneficial in maintaining the hard tissue volume to a certain extent. However, a complete preservation and regeneration

of the bone volume after tooth extraction has not been reported, especially in compromised sites with partial or complete loss of the buccal bone plate, nevertheless, these deficient sockets (Carmagnola et al., 2003b; Fickl et al., 2008a; Nevins et al., 2006). There is no evidence to support the superiority of one technique over another. There is also no conclusive evidence that ridge preservation procedures improve the ability to place implants or the long-term outcome of implants (Darby et al., 2009). So far, mainly deproteinized bovine bone was investigated. As a significant shortcoming, incomplete bone regeneration and soft tissue encapsulation was reported (Fickl et al., 2017; Fischer et al., 2018) and clinical relevance of this incomplete regeneration on long-term implant success stays unclear (Thoma et al., 2017). Collagenated porcine bone substitutes are another alternative biomaterial and have been investigated in pre-clinical (Fischer et al., 2015) and clinical studies (Barone et al., 2014a; Barone et al., 2014b; Barone et al., 2015) showing promising results with regard to turnover into new bone while maintaining the ridge dimension. Furthermore, these studies often only evaluate intact extraction sockets, while, under most clinical circumstances, at least parts of the bony housing of the tooth (e.g. buccal wall) is missing or gets lost during socket remodeling. In case of a deficient bone wall, raising a flap and covering the applied biomaterial is mostly needed, resulting in further bone loss (Fickl et al., 2011) and shift of the muco-gingival border. Especially in deficient sockets, however, placing a membrane and/or a soft tissue graft seems to improve the clinical outcome (Jambhekar et al., 2015). Most animal models focus on posterior teeth and results are extrapolated ever since. Today, there is no pre-clinical animal model which allows investigation in anterior teeth, however, anterior teeth are the main target for ridge preservation procedures or immediate implant placement in daily clinical practice.

Therefore, the aim of this proof-of-principle evaluation was to assess the use of a porcine soft cortical membrane in combination with a porcine graft material aiming to restore the original ridge contour and to achieve complete bone regeneration in case of a missing buccal wall without raising a flap and attempting primary wound closure. In this study, osteogenesis of the buccal regions around the membrane and healing of the alveolar socket was the main focus.

## **2. Material and Methods**

All surgeries were performed under the supervision of a veterinary. The Ethics Committee for Animal Research at the University of Budapest approved the study protocol (PEI/001/961-2/2013). One beagle dog was used for this experiment. Clinical examination prior to intervention revealed good general health of the animal including intact jaws without any dental trauma or mucosal lesions.

### **2.1. Interventions**

The animal was pre-anesthetized with intramuscular injection of a mixture of acepromazine 0.25 mg/kg, buprenorphine 0.01 mg/kg, and medetomidine 35 µg/kg. In the surgery theatre, an intravenous catheter was inserted into the cephalic vein, and propofol (0.4 mg/kg/min) was infused. A local anaesthesia (articaine 40 mg, 1% epinephrine) was injected at the respective intraoral sites for additional pain control and blood homeostasis.

To create standardized buccal dehiscences of about 50% of root length, a first surgery was performed to remove the buccal bone at the distal roots of the 3<sup>rd</sup> and 4<sup>th</sup> mandibular premolars (Fig. 1). For this purpose, a full-thickness flap was raised and



the bone was removed with rotating instruments, chisels and curettes. Afterwards, flaps were readapted to achieve primary wound closure.

One month later, a second surgery was performed ("tooth extraction & ridge preservation"). The 3<sup>rd</sup> and 4<sup>th</sup> mandibular premolars were hemisected, the mesial root was endodontically treated and the distal root was extracted without raising a flap.

To allow for placement of the 0.5 mm semi-rigid membrane (Osteobiol Lamina®, TecnoSS, Giaveno, Italy) outside of the extraction socket and therefore recreating the buccal bone wall, a pouch was prepared within the soft tissue using micro-blades and tunnelling knives (Fig. 2). This membrane is made by down-grinding porcine cortical bone and, after superficial decalcification, acquires some flexibility while maintaining the compactness of the original bone structure derived from and a barrier function. Unlike other xenogenic bone substitutes, Lamina® does not get treated with high temperature. After placement of the membrane, the socket was filled with a collagen-modified porcine bone substitute (Osteobiol Gen-Os®, TecnoSS), which was placed to the level of the surrounding bone height (Fig. 3). To support surrounding soft tissues and to close socket orifice, a porcine dermal matrix (Osteobiol Derma®, TecnoSS) was sutured over the socket (Fig. 4).

After surgery, the animal was monitored once per day for any clinical complications or side effects. The dog was placed on soft diet throughout the entire observation period. Tooth cleaning and administration of 0.2 % chlorhexidine solution was performed for four weeks.

## 2.2. Histologic procedure

Four months after the second surgery, the dog was sacrificed and the extraction sites

were dissected in blocks with a diamond saw in a frontal (bucco-lingual) and sagittal orientation. In a first step, radiographs were performed on the retrieved segments in a.p. direction. Afterwards, samples were fixed in formaldehyde, dehydrated and infiltrated with ultraviolet light-activated polymethylmethacrylate (PMMA, Technovit 72100®, Heraeus Kulzer, Hanau, Germany) for one week. This procedure was followed by a 3-day immersion in a 1:1 combination of PMMA and 2-hydroxyethylmethacrylate (GMA, Heraeus Kulzer). After subsequent immersion in 100% embedding medium, samples were polymerized under high power UV-light in three steps. Parallel sections were then cut from the specimens using a microsaw device (EXAKT Advanced Technologies, Norderstedt, Germany) and grinded up to 20 µm thickness using a microgrinding system (EXAKT). Sections were stained using toluidine blue staining without the removal of the plastic medium. All grinded sections were photographed (1:1) with a reflecting microscope (Leica, Wetzlar, Germany) using a Leica camera DFC420 with software V3.8 (Leica) and evaluated under a light microscope (Zeiss-Axio-Imager®, Zeiss, Jena, Germany) at original magnifications between 5x and 50x. All biopsies were cut and grinded in serial sections and all sections were evaluated.

### **3. Results**

No adverse complications were observed neither intra- nor post-operatively with respect to animal or surgical sites. For instance, no wound dehiscence or abscess was observed.

#### **3.1. Radiological and histological findings**

The ground sections were first visualized with radiographs to identify the regions of socket healing after bone substitute application and bone repair. The peri-apical radiographs did not reveal any impaired healing and good maintenance of the bone height. Due to some orientation problems during preparing the sections and due to the small number of sockets, the original aim to volumetrically compare the four augmented sockets with the corresponding retained roots, as described earlier (Fischer et al., 2015), had to be withdrawn.

### 3.2. Socket healing

In the ground sections of all sites, the area of socket healing could be identified as a radio-dense cylindrical or pyramid-like zone (Fig. 5). At lower magnification, these histological areas could also be identified in mesio-distal serial sections (Fig. 6), again, showing good preservation and regeneration of the sockets compared to the retained roots. At higher magnification, different stages of osteogenesis and bone formation were visible in the augmented areas. The augmented socket consisted of aggregation of bone substitute granules appearing as cortical lamellar bone showing peri-granular osteogenesis presenting with osteoid formation, but also larger areas of newly formed woven bone connecting the granules were visible (Figs. 7a-d). At the border between membrane and augmented areas, ossicles covered by osteoblast seams were also observed. Focally, resorption lacunae were visible on the surfaces of single porcine bone substitute granules indicating the remodelling (Fig. 7d).

### 3.3. Buccal bone repair

In the buccal-lingual grinding sections, a regeneration of a thin buccal lamella was clearly visible (Figs. 8a, b). Newly formed bone was visible under the soft cortical membrane. At higher magnification, osteogenesis along the membrane could be observed. Bony protrusions and blebs or small ossicles outside the former bone borders were observed (Figs. 8a). The newly formed bone consisted of mostly woven bone and was covered by osteoblasts. Focally, the membrane showed signs of degradation. In some cases, remnants of the membrane were incorporated into the newly formed bone.

#### **4. Discussion**

The present proof-of-principle dog evaluation study aimed to evaluate healing of compromised extraction sockets with a partially missing buccal bone wall treated with a soft cortical membrane without raising a flap for primary closure. The following major observations were made: i) regeneration of a deficient socket seems to be possible applying the presented approach enabling implant placement; ii) the soft cortical membrane was sufficiently stable to form and stabilize the bone contour and to inhibit soft tissue invasion, thereby, promoting bone regeneration; iii) the xenogenic bone substitute was undergoing remodelling while allowing bone regeneration within the extraction socket defect. This promising technique might be used in aesthetically challenging situation e.g. immediate buccal bone reconstruction in conjunction with immediate implant placement without the need to raise a flap. The above-mentioned results need to be approved in a clinical setting in anterior extraction sockets.

Several reviews systematically investigated the field of ridge preservation (Darby et al., 2009). Socket preservation techniques conceptually aim to entirely stop volumetric

changes after tooth extraction. However, no such technique was described yet, which could completely and predictably achieve this ideal goal. Ridge preservation, hence, should at least help to reduce bone dimensional changes with regard to height and width loss enabling implant placement without further augmentation (Ten Heggeler et al., 2011). Horizontal dimensional reduction seems to be more distinctive than vertical reduction and more loss occurs in the first 3-6 months' post-extraction. Human studies have shown horizontal bone loss of 29-63% and vertical bone loss of 11-22% after six months (Tan et al., 2012). Multiple techniques have been proposed for ridge preservation after tooth extraction mainly using and adapting guided bone regeneration techniques or solely placing a bone material. Comparing different methods applying a bovine bone substitute alone or with a free gingival graft or with a collagen membrane, no approach was found to be able to entirely compensate for the alterations after tooth extraction and in respect of the buccal bone plate as well (Fickl et al., 2008b; Fickl et al., 2008c). Application of a bone substitute only (w/o membrane) seems also not to be able to entirely stop the ridge shrinkage and even might delay healing (Araujo et al., 2009). Furthermore, the bone substitutes might not be well integrated in newly formed bone, but are rather encapsulated in connective tissue, especially in the coronal aspect (Carmagnola et al., 2003a). Application of a barrier membrane seems to improve the results after ridge preservation (Faria-Almeida et al., 2019). The material combination used in this study has been shown to effectively preserve fully intact extraction sockets, however, with the shortcoming of raising a flap for primary closure (Festa et al., 2013). In the present evaluation, we found healing of the extraction socket without any signs of inflammation or foreign body reactions in all analysed sections and, moreover, remodelling of the applied collagenated bone

substitute was seen. Similar observations were found in biopsies from humans and rabbits (Kim et al., 2009; Nannmark and Sennerby, 2008; Pagliani et al., 2012; Rossi et al., 2016), where peri- and intergranular osteogenesis with osteoblast seams were observed. No soft tissue encapsulation has been seen as reported for other xenografts (Carmagnola et al., 2003a; Thoma et al., 2017). Even advanced stages of osteogenesis revealing remodelling by osteoclasts was visible. These findings corroborate the osteoconductive functions of the bone substitute material applied in this study. It has been shown that the presence of collagen in this material favours vascular ingrowth during healing (Rombouts et al., 2016). By finding resorption lacunae on the surface of some granules, there are also indications that the material applied shows signs of resorption. Osteogenesis along and near the cortical membrane was also obvious in our histological findings. This indicates osteoconductive properties of this type of membrane as it has already been described after histological analysis of clinical cases of alveolar ridge augmentation (Rossi et al., 2016). Due to the mechanical properties of this membrane it might be superior to traditional collagen membranes in cases with higher demands for defects stabilization. The biggest shortcomings of this study are missing controls and investigation in only one animal. Since no control was applied, we can only extrapolate the true effect of the presented socket grafting technique, meaning, that maybe the sockets would have healed by only using one of the applied biomaterials (bone substitute versus barrier membrane) or even without any intervention in this canine model. It is not clear whether the present defects can be regarded as a chronic defect, nevertheless no spontaneous healing has been observed in a similar model (Fickl et al., 2014). The level of evidence of a pre-clinical model is limited and, since a living animal is

sacrificed, only as many animals as needed should be used. This study clearly shows the potential of the approach and might be directly transferred into a clinical study. Additional 3D-imaging might be included in future studies to evaluate the bony defects and repair at different time points. A limitation of this study from a histological point of view is the use of grinding sections which do not allow to identify details of the membrane induced osteogenesis on tissue and cellular level due to the reduced resolution of microscopy.

Hence, within the limitations of this study, the original hypothesis of regeneration of the missing buccal socket wall was approved. Since this study was conducted as a proof-of-principle with only one animal and consequently a limited number of specimens, further research is needed to evaluate the presented approach and material combination clinically and to investigate details of the membrane biology. A randomized controlled clinical study focusing on deficient extraction sockets together with e.g. flapless immediate implant placement or ridge preservation especially in the anterior maxilla are needed at this point.

### **Conflict of interest and source of funding statement**

The authors declare that they have no conflict of interest. The study was funded by the authors institutions and partially by an unrestricted grant from Tecross Dental Srl., Turin, Italy, for e.g. travelling costs & biomaterials.

### **Acknowledgements**

The authors thank Prof. Dr. M. Frentzen and Mrs. B. Schiermayer for technical support in histology.

## Legends

**Fig. 1:** To create standardized buccal dehiscences (6x3 mm), a first surgery was performed to remove the buccal bone at the distal roots of the mandibular premolars.



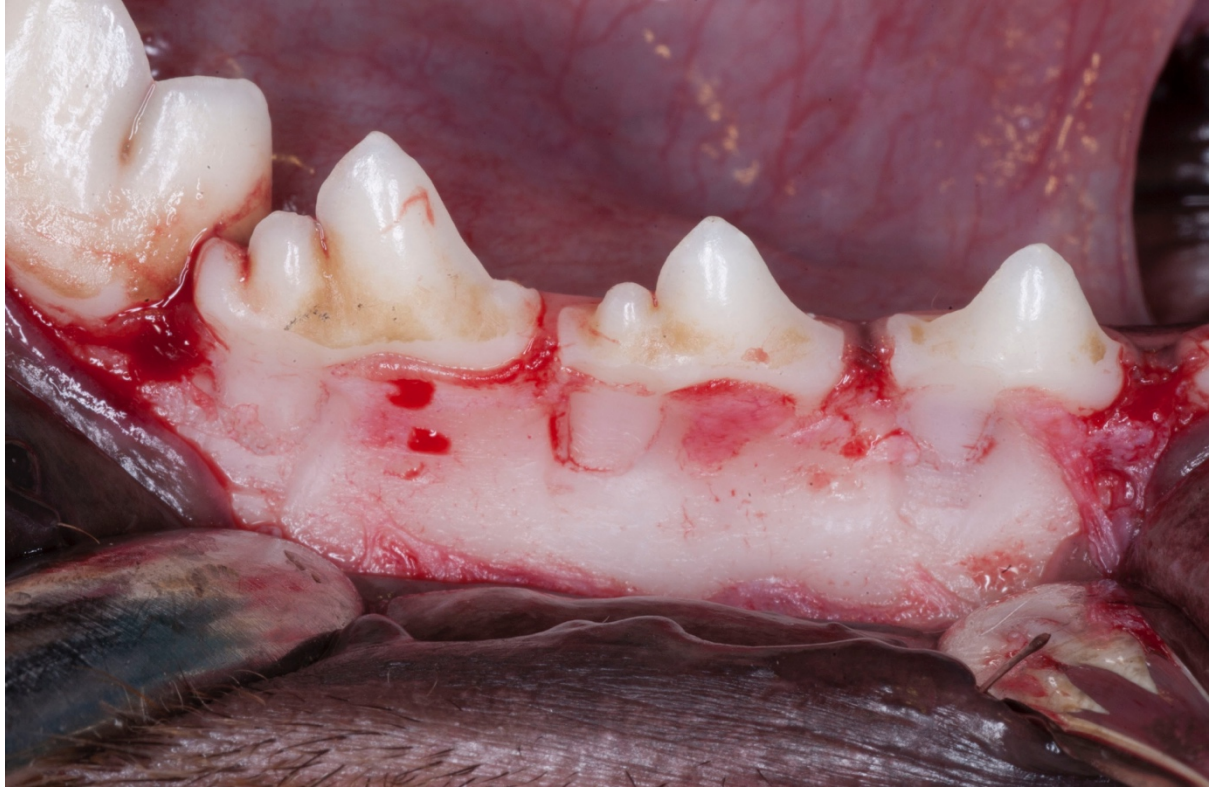

**Fig. 2:** A pouch was prepared within the soft tissue on the buccal side to allow for placement of the soft cortical membrane (Osteobiol Lamina®) outside of the extraction socket and therefore recreating the buccal bone wall.

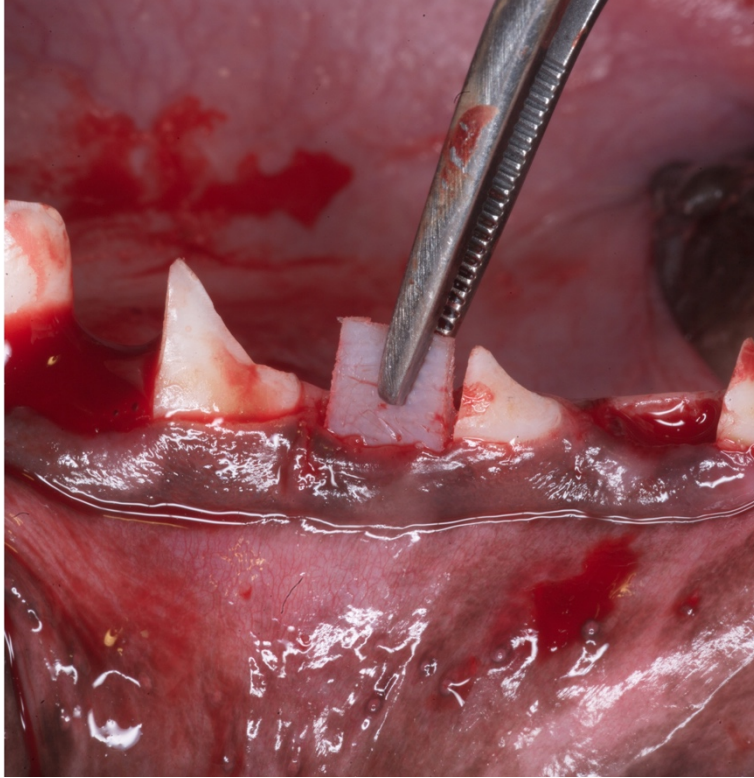

**Fig. 3:** After placement of the membrane, sockets were filled with a collagenated porcine bone graft material (Osteobiol Gen-Os®) to the level of the surrounding bone height.

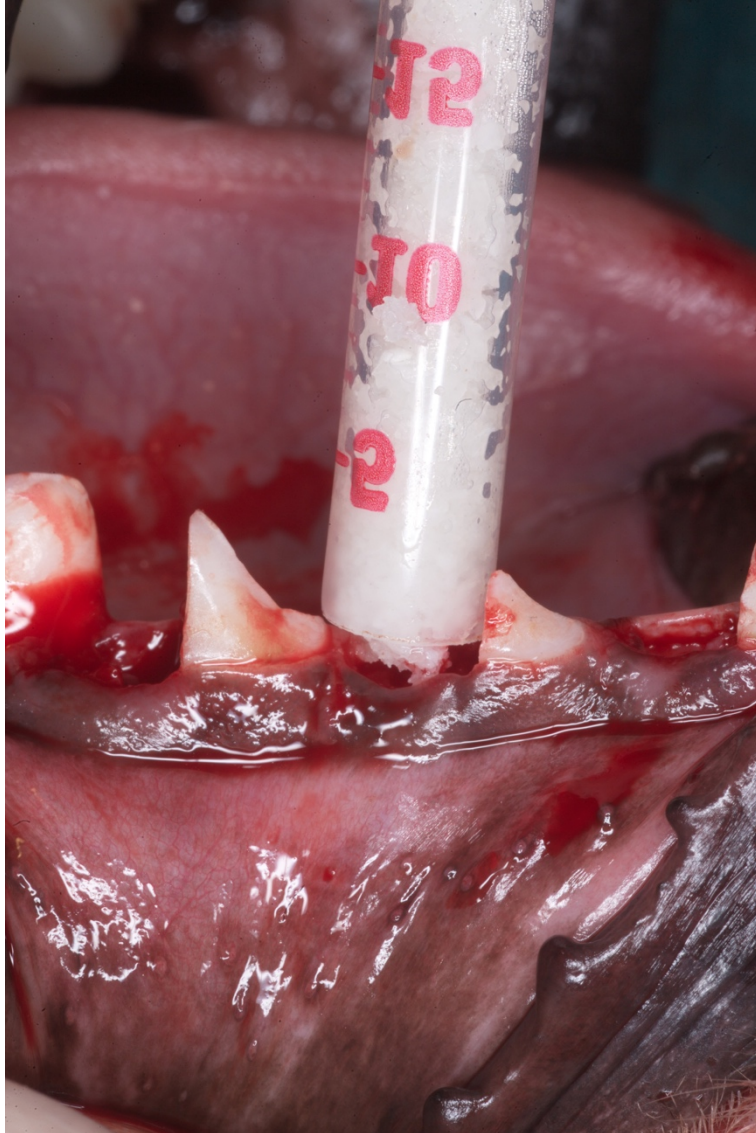

**Fig. 4:** To close socket orifice and to support surrounding soft tissues, a porcine dermal matrix was applied and sutured over the socket.



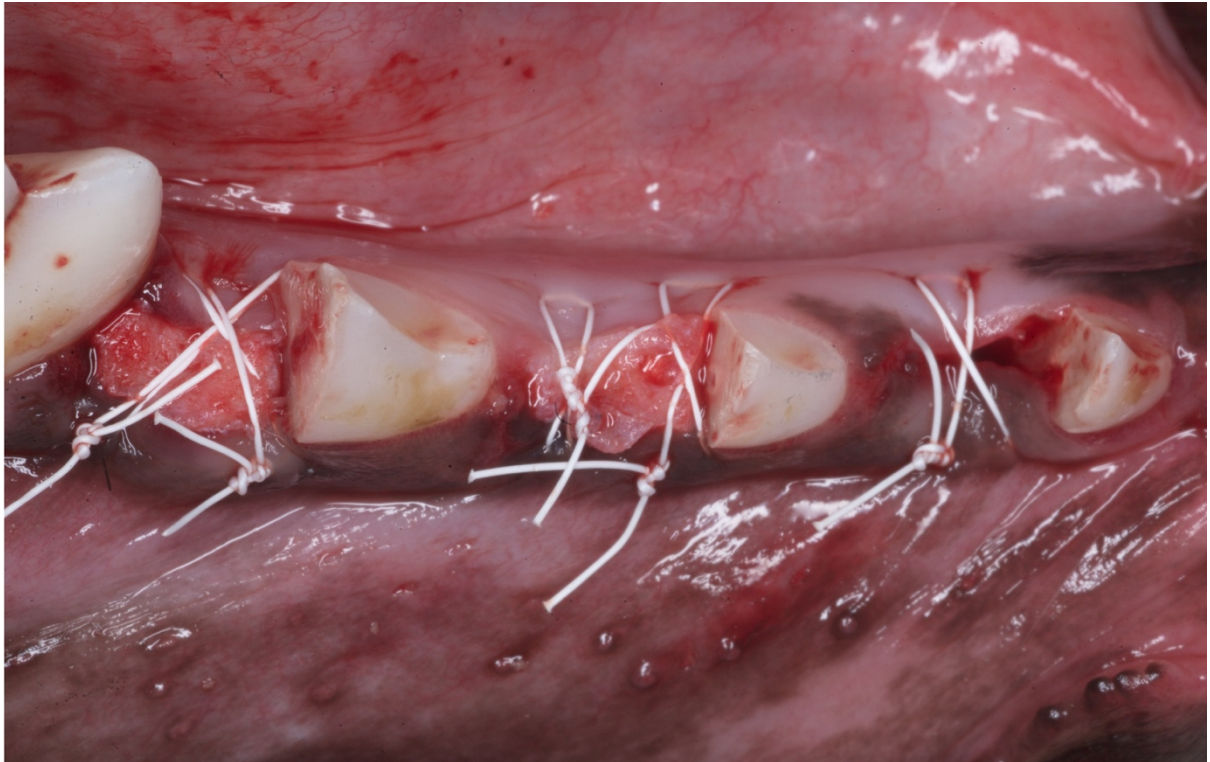

**Fig. 5:** Augmented socket area between 3<sup>rd</sup> and 4<sup>th</sup> mandibular premolars (red line) on a dental film (a) and corresponding area in grinded section (b) (toluidine blue staining, bar = 2mm).

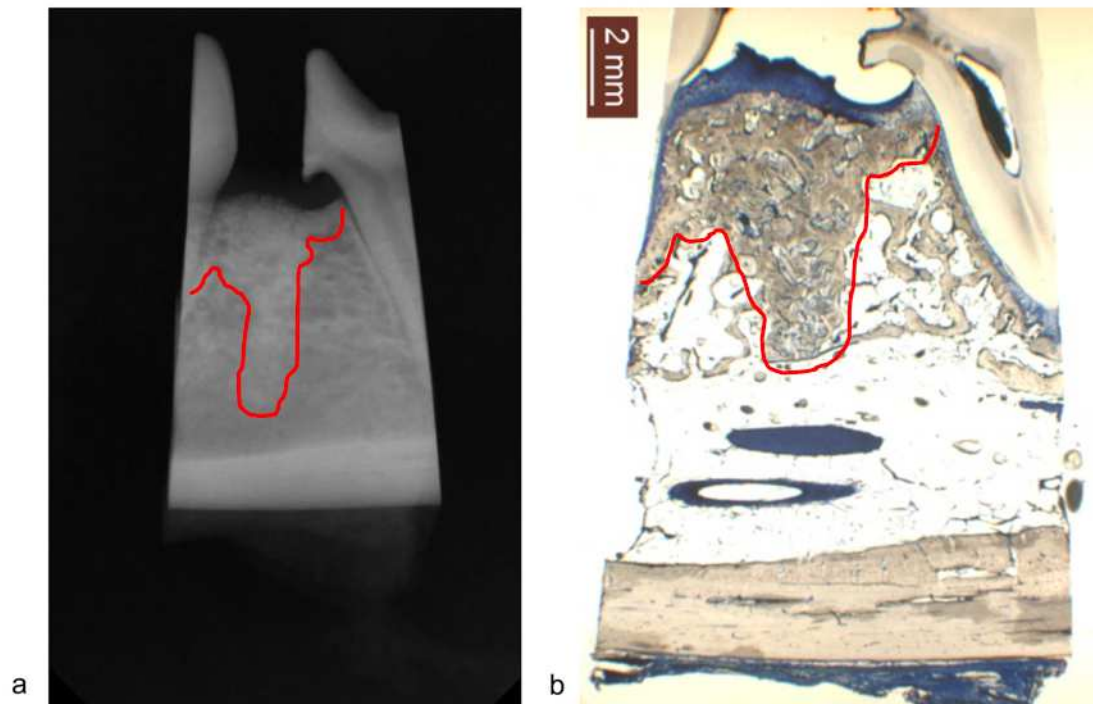

**Fig. 6:** Serial grinding sections from mesial to distal (from upper row left to lower row right) to demonstrate areas of buccal bone repair (green line) and augmented area (red line) (toluidine blue staining, bar = 2 mm).

**Fig. 7:** Histological details from augmented areas: a) Bone substitute granules appearing as cortical bone fragments showing peri-granular osteogenesis (stars); b) newly formed bone bridging two substitute granules (star); c) newly formed bone with ongoing appositional osteogenesis (arrows); d) ongoing resorption of bone substitute granule with resorption lacuna (arrow) with concomitant peri-granular osteogenesis (star) (toluidine blue staining, original magnifications x10 (a), x20 (b, d), x40 (c)).



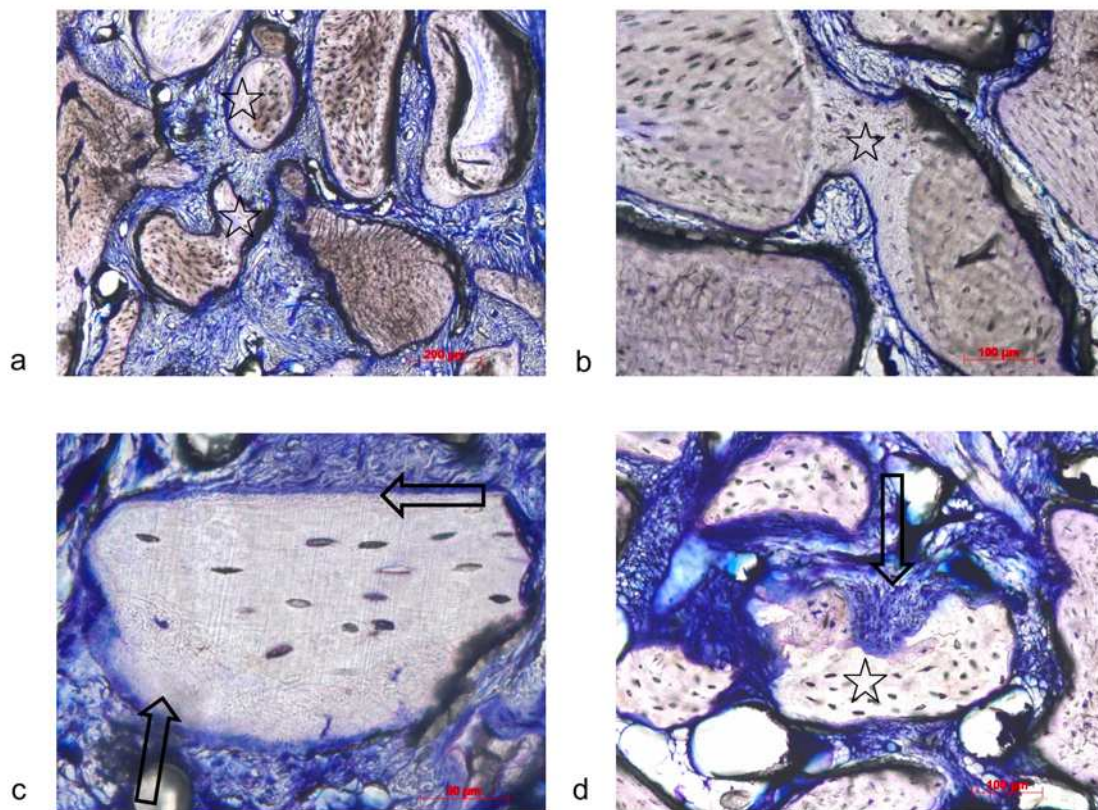

**Fig. 8:** Histological details from buccal-lingual sections; areas covered by cortical lamina membrane: a) overview: membrane (star) with underlying bone surface (left side) (reconstruction from grinding sections of the same specimen, toluidine staining, original magnification x10); b) higher magnification from a): Bleb-like protrusion indicating appositional osteogenesis at interface to the membrane (arrow) (original magnification x20).





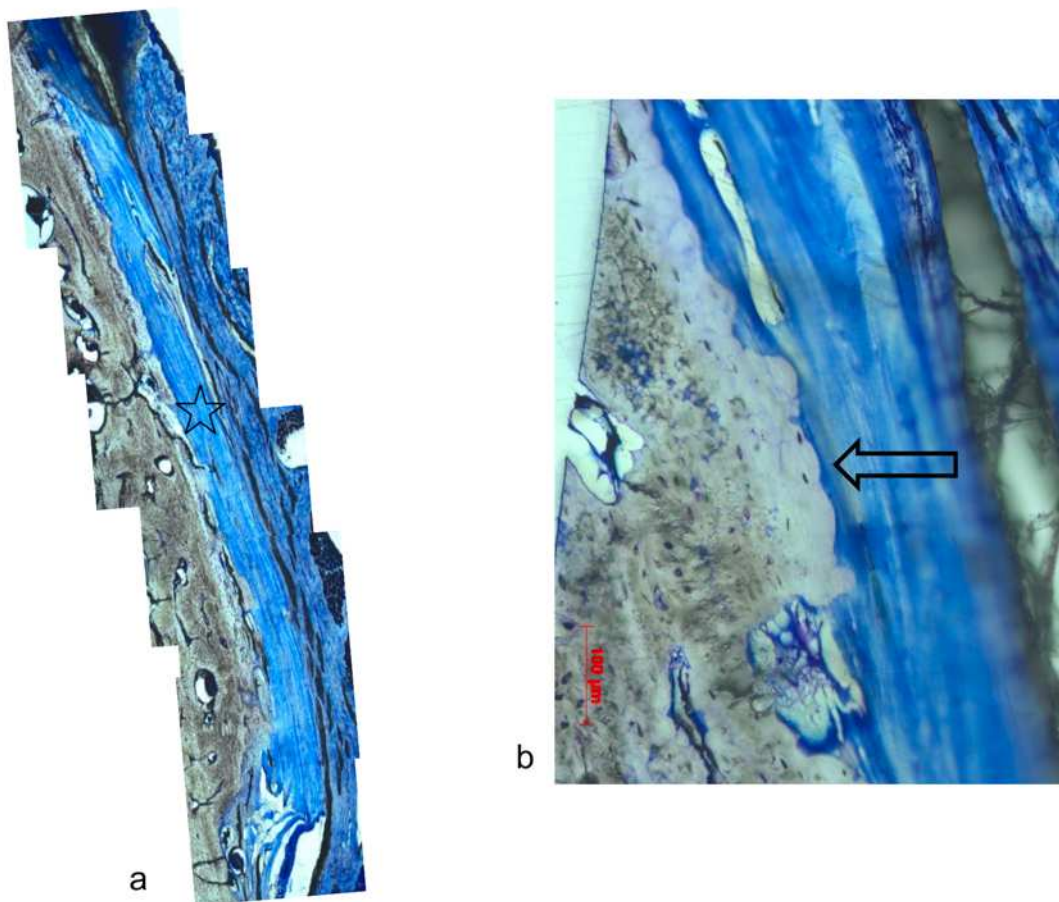

## References

- Amler, M.H., 1969. The time sequence of tissue regeneration in human extraction wounds. *Oral Surg Oral Med Oral Pathol* 27, 309-318.
- Araujo, M., Linder, E., Lindhe, J., 2009. Effect of a xenograft on early bone formation in extraction sockets: an experimental study in dog. *Clin Oral Implants Res* 20, 1-6.
- Araujo, M.G., Lindhe, J., 2005. Dimensional ridge alterations following tooth extraction. An experimental study in the dog. *J Clin Periodontol* 32, 212-218.
- Artzi, Z., Nemcovsky, C.E., 1998. The application of deproteinized bovine bone mineral for ridge preservation prior to implantation. Clinical and histologic observations in a case report. *Journal of Periodontology* 69, 1062-1067.
- Artzi, Z., Tal, H., Dayan, D., 2000. Porous bovine bone mineral in healing of human extraction sockets. Part 1: histomorphometric evaluations at 9 months. *Journal of Periodontology* 71, 1015-1023.
- Barone, A., Borgia, V., Covani, U., Ricci, M., Piattelli, A., Iezzi, G., 2014a. Flap versus flapless procedure for ridge preservation in alveolar extraction sockets: a histological evaluation in a randomized clinical trial. *Clin Oral Implants Res*.
- Barone, A., Ricci, M., Romanos, G.E., Tonelli, P., Alfonsi, F., Covani, U., 2014b. Buccal bone deficiency in fresh extraction sockets: a prospective single cohort study. *Clin Oral Implants Res*.
- Barone, A., Toti, P., Quaranta, A., Alfonsi, F., Cucchi, A., Calvo-Guirado, J.L., Negri, B., Di Felice, R., Covani, U., 2015. Volumetric analysis of remodelling pattern after ridge preservation comparing use of two types of xenografts. A multicentre randomized clinical trial. *Clin Oral Implants Res*.
- Cardaropoli, G., Araújo, M., Hayacibara, R., Sukekava, F., Lindhe, J., 2005. Healing of extraction sockets and surgically produced - augmented and non-augmented - defects in the alveolar ridge. An experimental study in the dog. *Journal of Clinical Periodontology* 32, 435-440.
- Carmagnola, D., Adriaens, P., Berglundh, T., 2003a. Healing of human extraction sockets filled with Bio-Oss. *Clin Oral Implants Res* 14, 137-143.
- Carmagnola, D., Adriaens, P., Berglundh, T., 2003b. Healing of human extraction sockets filled with Bio-Oss. *Clinical Oral Implants Research* 14, 137-143.
- Darby, I., Chen, S.T., Buser, D., 2009. Ridge preservation techniques for implant therapy. *Int J Oral Maxillofac Implants* 24 Suppl, 260-271.
- Devlin, H., Sloan, P., 2002. Early bone healing events in the human extraction socket. *Int J Oral Maxillofac Surg* 31, 641-645.
- Elian, N., Cho, S.C., Froum, S., Smith, R.B., Tarnow, D.P., 2007. A simplified socket classification and repair technique. *Pract Proced Aesthet Dent* 19, 99-104; quiz 106.
- Faria-Almeida, R., Astramskaite-Januseviciene, I., Puisys, A., Correia, F., 2019. Extraction Socket Preservation with or without Membranes, Soft Tissue Influence on Post Extraction Alveolar Ridge Preservation: a Systematic Review. *J Oral Maxillofac Res* 10, e5.
- Festa, V.M., Addabbo, F., Laino, L., Femiano, F., Rullo, R., 2013. Porcine-derived xenograft combined with a soft cortical membrane versus extraction alone for implant site development: a clinical study in humans. *Clin Implant Dent Relat Res* 15, 707-713.
- Fickl, S., Fischer, K., Petersen, N., Happe, A., Schlee, M., Schlagenhauf, U., Kebschull, M., 2017. Dimensional Evaluation of Different Ridge Preservation Techniques: A Randomized Clinical Study. *Int J Periodontics Restorative Dent* 37, 403-410.

- Fickl, S., Kebschull, M., Schupbach, P., Zuhr, O., Schlagenhauf, U., Hurzeler, M.B., 2011. Bone loss after full-thickness and partial-thickness flap elevation. *J Clin Periodontol* 38, 157-162.
- Fickl, S., Nannmark, U., Schlagenhauf, U., Hurzeler, M.B., Kebschull, M., 2014. Porcine dermal matrix in the treatment of dehiscence-type defects - an experimental split-mouth animal trial. *Clin Oral Implants Res*.
- Fickl, S., Zuhr, O., Wachtel, H., Bolz, W., Huerzeler, M., 2007. Hard tissue alterations after various socket preservation techniques – an experimental study in the beagle dog. *Clinical Oral Implants Research*, accepted for publication.
- Fickl, S., Zuhr, O., Wachtel, H., Bolz, W., Huerzeler, M., 2008a. Tissue alterations after tooth extraction with and without surgical trauma: a volumetrical study in the beagle dog. *Journal of Clinical Periodontology* 35, 356-363.
- Fickl, S., Zuhr, O., Wachtel, H., Bolz, W., Huerzeler, M.B., 2008b. Hard tissue alterations after socket preservation: an experimental study in the beagle dog. *Clin Oral Implants Res* 19, 1111-1118.
- Fickl, S., Zuhr, O., Wachtel, H., Stappert, C.F., Stein, J.M., Hurzeler, M.B., 2008c. Dimensional changes of the alveolar ridge contour after different socket preservation techniques. *J Clin Periodontol* 35, 906-913.
- Fischer, K.R., Muhlemann, S., Jung, R.E., Friedmann, A., Fickl, S., 2018. Dimensional Evaluation of Different Ridge Preservation Techniques with a Bovine Xenograft: A Randomized Controlled Clinical Trial. *Int J Periodontics Restorative Dent* 38, 549-556.
- Fischer, K.R., Stavropoulos, A., Calvo-Guirado, J.L., Schneider, D., Fickl, S., 2015. Influence of local administration of pamidronate on extraction socket healing--a histomorphometric proof-of-principle pre-clinical in vivo evaluation. *Clin Oral Implants Res* 26, 1135-1142.
- Jambhekar, S., Kernen, F., Bidra, A.S., 2015. Clinical and histologic outcomes of socket grafting after flapless tooth extraction: a systematic review of randomized controlled clinical trials. *J Prosthet Dent* 113, 371-382.
- Kanyama, M., Kuboki, T., Akiyama, K., Nawachi, K., Miyauchi, F.M., Yatani, H., Kubota, S., Nakanishi, T., Takigawa, M., 2003. Connective tissue growth factor expressed in rat alveolar bone regeneration sites after tooth extraction. *Arch Oral Biol* 48, 723-730.
- Kim, Y.K., Yun, P.Y., Kim, S.G., Lim, S.C., 2009. Analysis of the healing process in sinus bone grafting using various grafting materials. *Oral surgery, oral medicine, oral pathology, oral radiology, and endodontics* 107, 204-211.
- Lekovic, V., Carmargo, P., Klokkevold, P., Weinlaender, M., Kenney, E., Dimitrijevic, B., Nedic, M., 1998. Preservation of alveolar bone in extraction sockets using bioabsorbable membranes. *Journal of Periodontology* 69, 1044-1049.
- Lekovic, V., Kenney, E., Weinlaender, M., Han, T., Klokkevold, P., Nedic, M., Orsini, M., 1997. A bone regenerative approach to alveolar ridge maintenance following tooth extractions. Report of 10 cases. *Journal of Periodontology* 68, 563-570.
- Nannmark, U., Sennerby, L., 2008. The bone tissue responses to prehydrated and collagenated cortico-cancellous porcine bone grafts: a study in rabbit maxillary defects. *Clin Implant Dent Relat Res* 10, 264-270.
- Nevins, M., Camelo, M., De Paoli, S., Friedland, B., Schenk, R.K., Parma-Benfenati, S., Simion, M., Tinti, C., Wagenberg, B., 2006. A study of the fate of the buccal wall of extraction sockets of teeth with prominent roots. *Int J Periodontics Restorative Dent* 26, 19-29.
- Pagliani, L., Andersson, P., Lanza, M., Nappo, A., Verrocchi, D., Volpe, S., Sennerby, L., 2012. A collagenated porcine bone substitute for augmentation at Neoss implant sites: a

prospective 1-year multicenter case series study with histology. *Clin Implant Dent Relat Res* 14, 746-758.

Rombouts, C., Jeanneau, C., Camilleri, J., Laurent, P., About, I., 2016. Characterization and angiogenic potential of xenogeneic bone grafting materials: Role of periodontal ligament cells. *Dent Mater J* 35, 900-907.

Rossi, R., Rancitelli, D., Poli, P.P., Rasia Dal Polo, M., Nannmark, U., Maiorana, C., 2016. The use of a collagenated porcine cortical lamina in the reconstruction of alveolar ridge defects. A clinical and histological study. *Minerva Stomatol* 65, 257-268.

Schropp, L., Wenzel, A., Kostopoulos, L., Karring, T., 2003. Bone healing and soft tissue contour changes following single-tooth extraction: a clinical and radiographic 12-month prospective study. *International Journal of Periodontics & Restorative Dentistry* 23, 313-323.

Tan, W.L., Wong, T.L., Wong, M.C., Lang, N.P., 2012. A systematic review of post-extraction alveolar hard and soft tissue dimensional changes in humans. *Clin Oral Implants Res* 23 Suppl 5, 1-21.

Ten Heggeler, J.M., Slot, D.E., Van der Weijden, G.A., 2011. Effect of socket preservation therapies following tooth extraction in non-molar regions in humans: a systematic review. *Clin Oral Implants Res* 22, 779-788.

Thoma, D.S., Naenni, N., Benic, G.I., Munoz, F., Hammerle, C.H., Jung, R.E., 2017. Effect of ridge preservation for early implant placement - is there a need to remove the biomaterial? *J Clin Periodontol*.