



**University of
Zurich**^{UZH}

**Zurich Open Repository and
Archive**

University of Zurich
University Library
Strickhofstrasse 39
CH-8057 Zurich
www.zora.uzh.ch

Year: 2020

Atypical presentations of ectopic pancreatic tissue

Sulser, P S ; Azarhoush, S ; Aronson, D C ; Tharakan, S J ; Zweifel, N ; Moehrlen, Ueli

Abstract: Background Ectopic pancreatic tissue (EPT) in a Meckel diverticulum is a well-known anomaly. Other locations are rare, especially in pediatric patients. We report on three children with incidental findings of EPT and reviewed the literature. Patients and methods Three children with incidental findings of EPT treated in our department, and 62 patients found in the literature were analyzed. The literature search was performed excluding EPT in Meckel's diverticulum and in tumors, i.e. teratomas. Results Two of our patients presented with an umbilical mass. The third patient presented with a gastric outlet obstruction due to an antral/pyloric mass. Histopathology showed EPT in all three of our patients without any signs of malignancy. In the literature, patients with EPT often appear to be asymptomatic. Symptomatic patients may present with bowel obstruction or intussusception. EPT in the umbilicus frequently seems to cause umbilical discharge. Our analysis supported the leading opinion in the literature that the upper gastrointestinal tract and especially the gastric antrum must be considered the most common location of EPT. Conclusion Although unusual in children, awareness of EPT may help to obtain the proper diagnosis faster and to plan accurate surgical therapy.

DOI: <https://doi.org/10.1016/j.epsc.2020.101450>

Posted at the Zurich Open Repository and Archive, University of Zurich

ZORA URL: <https://doi.org/10.5167/uzh-199709>

Journal Article

Published Version



The following work is licensed under a Creative Commons: Attribution-NonCommercial-NoDerivatives 4.0 International (CC BY-NC-ND 4.0) License.

Originally published at:

Sulser, P S; Azarhoush, S; Aronson, D C; Tharakan, S J; Zweifel, N; Moehrlen, Ueli (2020). Atypical presentations of ectopic pancreatic tissue. *Journal of Pediatric Surgery Case Reports*, 58:101450.

DOI: <https://doi.org/10.1016/j.epsc.2020.101450>



Atypical presentations of ectopic pancreatic tissue

P.S. Sulser^{*}, S. Azarhoush, D.C. Aronson, S.J. Tharakan, N. Zweifel, U. Moehrlen

Department of Pediatric Surgery, University Children's Hospital Zürich, Zürich, Switzerland

ARTICLE INFO

Keywords:

Ectopic pancreas
Pancreatic malformation
Omphalo-mesenteric duct
Umbilical swelling
Children

ABSTRACT

Background: Ectopic pancreatic tissue (EPT) in a Meckel diverticulum is a well-known anomaly. Other locations are rare, especially in pediatric patients. We report on three children with incidental findings of EPT and reviewed the literature.

Patients and methods: Three children with incidental findings of EPT treated in our department, and 62 patients found in the literature were analyzed. The literature search was performed excluding EPT in Meckel's diverticulum and in tumors, i.e. teratomas.

Results: Two of our patients presented with an umbilical mass. The third patient presented with a gastric outlet obstruction due to an antral/pyloric mass. Histopathology showed EPT in all three of our patients without any signs of malignancy.

In the literature, patients with EPT often appear to be asymptomatic. Symptomatic patients may present with bowel obstruction or intussusception. EPT in the umbilicus frequently seems to cause umbilical discharge. Our analysis supported the leading opinion in the literature that the upper gastrointestinal tract and especially the gastric antrum must be considered the most common location of EPT.

Conclusion: Although unusual in children, awareness of EPT may help to obtain the proper diagnosis faster and to plan accurate surgical therapy.

Level of evidence: Prognosis study, Level IV.

1. Introduction

EPT is defined as pancreatic tissue without vascular or anatomical connection to the pancreas [1–9]. The finding of pancreatic tissue in a Meckel's diverticulum as a remnant of the omphalo-mesenteric duct is a well-known anomaly. Other locations of EPT are much rarer. The most common location is the upper gastrointestinal tract [1,5,10,11] especially along the greater curvature in the antrum, and less frequent in the jejunum, ileum, ampulla of Vater, or the gallbladder [2,9,12–14]. Of all cases with EPT, 70–90% are located within the gastrointestinal tract [15,16]. Other locations as the umbilicus, the fallopian tubes or even the mediastinum have been described [1,5,17,18]. Symptomatic cases are usually seen with EPT located in the stomach or in the duodenum [1]. There seems to be a male predominance of 3:1 [19].

More than 60% of patients with EPT are believed to be non-symptomatic [15]. It is therefore usually detected in the 4th – 6th decade of life [4,5] when it may lead to malignancies [20] or as an in-

cidental finding during surgery or at autopsy [1,6,12]. Pediatric cases are reported rarely [21], most likely due to the paucity of symptoms, the small size of the lesions and its extremely slow growth [4].

We therefore report three cases of EPT in pediatric patients that have recently been diagnosed and treated at our department. In addition, we reviewed all published cases of EPT in pediatric patients in other sites than Meckel's diverticulum or tumors, i.e. teratoma.

2. Patients

2.1. Patient 1

A 4-month old male infant, born at term, was referred to our outpatient clinic for an umbilical granuloma that had been resistant to the pediatrician's therapy with topical application of silver nitrate. The granuloma was first observed at the age of 2 weeks and showed clear umbilical discharge. An ultra-sound excluded a connection to the intestine or the bladder, upon which the application of topical sil-

^{*} This research did not receive any specific grant from funding agencies in the public, commercial or not-for-profit sectors.

^{*} Corresponding author. Department of Pediatric Surgery, University Children's Hospital Zürich, Steinwiesstrasse 75, CH-8032, Zürich, Switzerland.

E-mail address: patrizia.sulser@kispi.uzh.ch (P.S. Sulser).

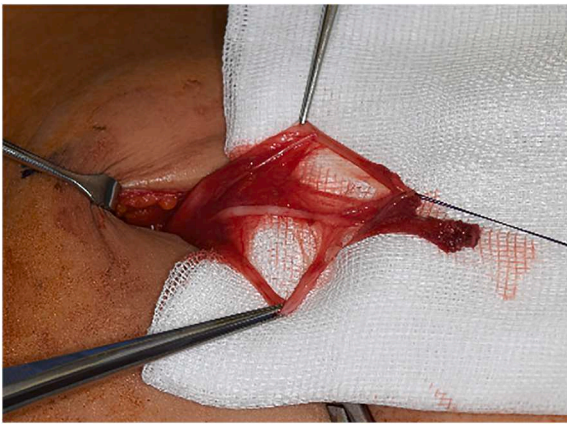

Fig. 1. Umbilical exploration in Patient 2.

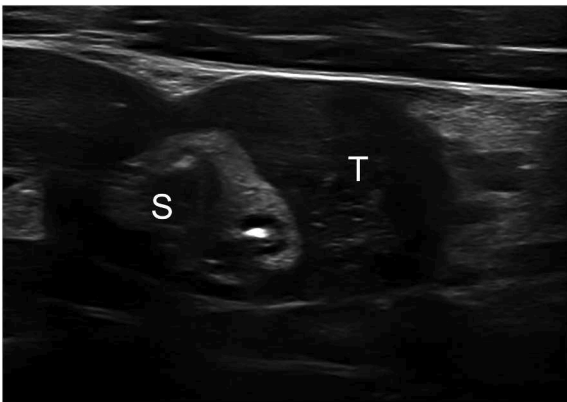

Fig. 2. Ultrasound of patient 3 (S: Stomach, T: Tumor).

ver nitrate was continued. Since there was persistent discharge and ultrasound could not exclude an omphalomesenteric duct, a surgical umbilical exploration was performed. Intraoperatively, the lesion appeared to be epi-fascial without connection to the abdominal cavity. The lesion was resected and the postoperative course was uneventful.

2.2. Patient 2

An 8-year old boy presented to our clinic with clear umbilical discharge since birth. The boy had recently emigrated from Afghanistan and the condition had never been treated medically before. Five months prior to presenting to our clinic, he had suffered from an umbilical infection which had healed quickly after the application of betadine ointment. At examination, the umbilical skin was non-irritated and seemed to consist partly of mucosal tissue. A blunt probe revealed

a tiny fistula channel of a few millimeters in depth. There was no discharge upon pressure. Ultrasonography and VCUG did neither show a connection to the intestine, nor a urachal remnant. We therefore performed an umbilical exploration, revealing fibrous tissue connected to the umbilicus, which was resected (Fig. 1). No other anatomical abnormality was found. The postoperative course was uneventful.

2.3. Patient 3

A 16-year old boy was transferred to our clinic with recurrent upper abdominal pain for 2 weeks and findings of an elevated CRP (83 mg/L) with a normal leucocyte count. An ultrasound showed a cystic lesion at the antral gastric wall close to the pylorus (Fig. 2). This finding was confirmed by a CT-scan (Fig. 3). An infected mesenteric cyst or a duplication cyst was considered and antibiotics (Zinacef (Cefuroxim, Fresenius Kabi AG) and Metronidazol (Metronidazole Bioren, Sintetica SA) were administered for 5 days. The therapy showed to be effective as the patient's condition improved and the cyst volume decreased fast. Over the next months, the recurrent episodes of upper abdominal pain persisted despite a decreased cyst volume. Therefore, a resection of the lesion was planned and a preoperative MRI was performed (Fig. 4), which showed a regression of the tumor in size compared to the initial CT-scan.

A few weeks before the elective surgery, the boy presented to our ER, this time severely in pain with recurrent non-bilious vomiting for 3 days. The patient did not suffer from fever, the abdomen was soft and non-tender. Laboratory values showed no signs of infection. An ultrasound was performed revealing a distended stomach and the known echogenic lesion at the pylorus.

As the lesion appeared to have caused a gastric outlet obstruction, an explorative laparoscopy was performed aimed to remove the obstructing tumor. The procedure was converted to an upper median laparotomy while the lesion was solid and clear margins were not visible (Fig. 5). The complete resection of the lesion included the opening of the pylorus upon which a pyloroplasty was performed. The postoperative course was uneventful and the symptoms resolved entirely during follow-up.

3. Results

Histopathological work-up was performed and showed EPT in all three patients (Fig. 6). In the first patient, additional ectopic intestinal tissue was found. There were no signs of malignant transformation in any of the specimens.

4. Discussion

In the present paper three cases of symptomatic EPT were described and to the best of our knowledge another 62 cases were found in the literature.



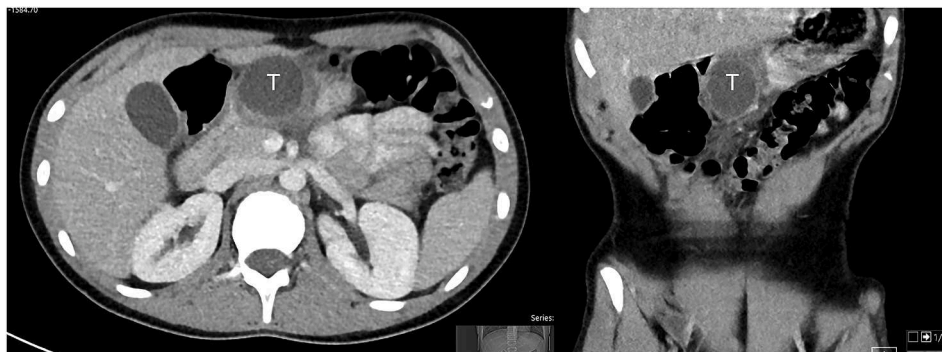

Fig. 3. CT-scan of patient 3 (T: Tumor).

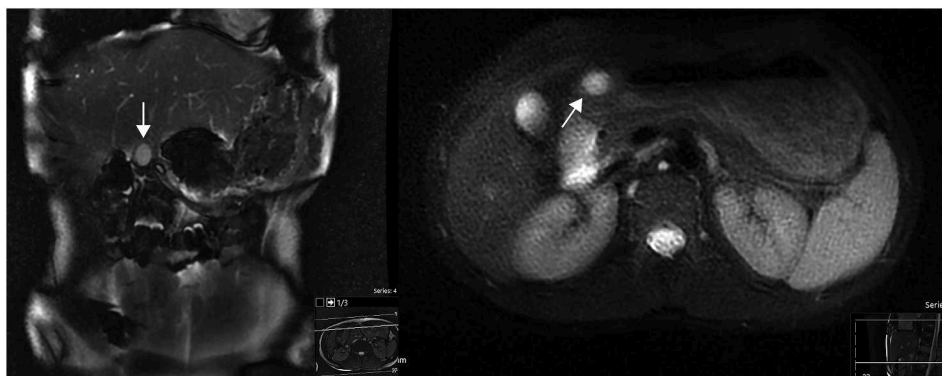

Fig. 4. Preoperative MRI of patient 3 (Arrow: Tumor).

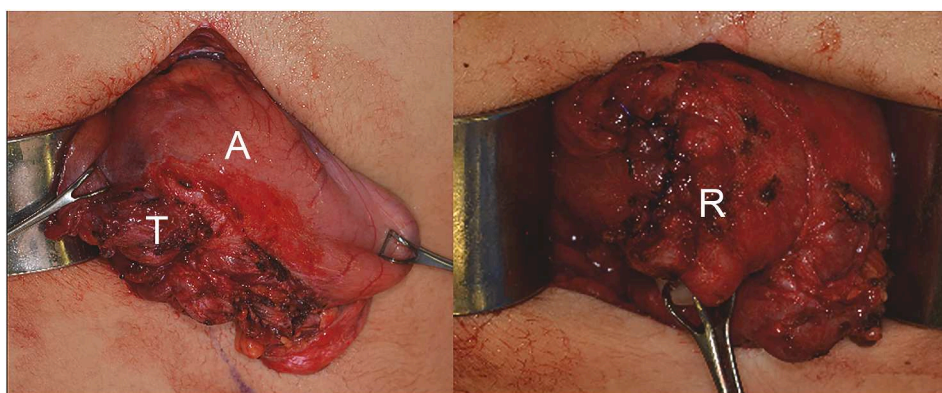

Fig. 5. Intraoperative finding in Patient 3 (A: Antrum, T: Tumor, R: Resection margin).

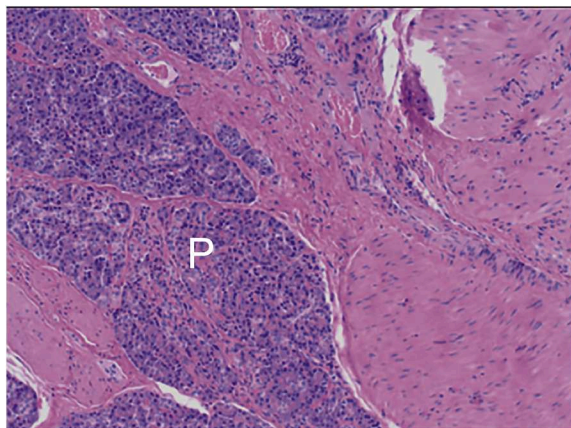

Fig. 6. Histopathology of Patient 3 (P: Ectopic pancreatic tissue).

The embryonic etiology of EPT is still not completely understood. Nakame et al. as well as Park et al. proposed three different mechanisms how EPT may develop. Their first hypothesis is the misplacement concept, explaining that in embryology during the rotation of the foregut primitive pancreatic tissue can be separated and relocated anywhere in the gastrointestinal tract, where it may develop into mature pancreatic tissue. The second hypothesis is the metaplasia concept, where endodermal tissue migrates to the submucosa of the gastrointestinal tract during embryogenesis and may develop into pancreatic tissue at random sites. The third hypothesis is the totipotent cell concept, arguing that totipotent cells lining the gut may develop into pancreatic tissue by some unknown stimulus [22–25]. EPT in Meckel's diverticulum as well as in vitelline cysts, umbilical fistulas or masses, which are in the literature believed to be remnants of the omphalo-

mesenteric duct or yolk sac [26–28], may also develop from totipotent cells.

EPT is often detected incidentally during surgery or at autopsies. The incidence in the literature ranges between 0.5 and 15% [1,2,10,29]. Because of its incidental finding and a very often asymptomatic clinical course, EPT is frequently not diagnosed adequately at first [3]. Although Caberwal et al. reported the first documented case of umbilical EPT already in 1977 [24] and the umbilicus seems to be the second most common location in our literature review [16,18,21–28,30–32], even in our 2 patients the diagnosis came as a surprise. The prevalence of remnants of the omphalo-mesenteric duct is described in literature in 2% of the population, although most of them remain asymptomatic [23]. Tillig et al. described a supraumbilical pseudocystic tumor, which they believed to be caused by chronic inflammation due to the secretion of pancreatic enzymes into the space surrounding the EPT in the remnant of the omphalo-mesenteric duct [15].

EPT causing an intestinal obstruction as seen in our third patient, is rare. Goto, Kernohan, Hayes-Jordan and Sharma et al. described patients with EPT at the pylorus, that presented as gastric outlet obstruction with symptoms resembling hypertrophic pyloric stenosis [3,14,33,34]. Our literature review furthermore confirmed that EPT at the gastric antrum or pylorus seems to be the most common site to cause an intestinal obstruction. Younger patients with this finding often presented with vomiting, in some cases also mimicking a hypertrophic pyloric stenosis [35–37]. Older patients, as seen in our third case often suffered from abdominal pain [38]. Kim et al. proposed ultrasound for screening and upper GI contrast study as well as abdominal MRI for further evaluation to be the ideal examination in patients with pyloric masses mimicking hypertrophic pyloric stenosis [35]. Dolan et al. described the macroscopic appearance of intraluminal EPT in the stomach or intestine as usually firm, yellow irregular nodules that are often found in the subserosa or submucosa [5]. In our lit-

Table 1
Review of the literature.

	Author	Publication Date	Sex	Age	Symptoms	Location	Size (mm)	Finding	Surgery
1	Kernohan	1956	M	3m	Vomiting, bleeding	Pylorus	–	Necropsy	–
2	Harris	1963	–	Newborn	Umbilical mass	Umbilicus	4	–	Tumor excision
3	Eklof (n = 2)	1973	M	15y	Abdominal pain, vomiting	Antrum	–	–	–
4		1973	F	8y	Abdominal pain	Antrum	–	–	Tumor excision
5	Lucaya	1976	F	3m	Vomiting	Antrum	–	–	Tumor excision
6	Caberwal	1977	M	13m	Mass, umbilical discharge	Umbilicus	5–12	Clinical	Tumor excision
7	Lalit	1980	M	13y	Umbilical discharge and mass	Umbilicus	–	–	Tumor excision
8	Chiang	1982	M	1y	Umbilical mass	Umbilicus	–	–	Tumor excision
9	Mollit (n = 6)	1984	M: 4, F: 2	6m	Vomiting	Antrum	5–20	UGI contrast study & endoscopy	4 wedge resection, 2 tumor excision
10		1984		8m	Vomiting	Antrum			
11		1984		4y	Vomiting	Antrum			
12		1984		11y	Abdominal pain	Antrum			
13		1984		12y	Abdominal pain	Antrum			
14		1984		13y	Abdominal pain	Antrum			
15	Gonzalez	1988	F	9d	Vomiting	Duodenum	15–29	Incidental in Surgery	Tumor excision
16	Visentin	1991	M	18d	Vomiting	Pylorus	–	Ultrasound	Tumor biopsy, watchful waiting
17	Erdener	1993	M	8m	Intussusception	Ileum	–	Incidental in Surgery	Segment resection
18	Allison	1995	M	1y5m	Abdominal pain, vomiting	Antrum	–	UGI contrast study	–
19	Blais	1995	M	22m	Abdominal pain & vomiting	Duplication cyst at the pylorus	10	Ultrasound & UGI contrast study	Excision
20	Avolio (n = 2)	1998	M	8m	Umbilical discharge and mass	Umbilicus	–	Ultrasound	Tumor excision
21		1998	M	15m	Umbilical discharge and mass	Umbilicus	18–21	Ultrasound	Tumor excision
22	Hayes-Jordan	1998	M	2d	Vomiting	Antrum	3–4	Ultrasound & endoscopy	Tumor excision
23	Kawashima	1998	M	7d	Vomiting	Noncystic duodenal duplication	–	Ultrasound & UGI contrast study	Excision
24	Perez-Martinez	1998	M	6m	Umbilical discharge	Umbilicus (Urachus remnant)	–	Clinical	Umbilical exploration and resection
25	Tan (n = 2)	1999	M	3m	Umbilical discharge	Umbilicus	10	Ultrasound, Voiding Cystogram	Tumor excision
26		1999	M	2m	Umbilical discharge	Umbilicus	–	–	Tumor excision
27	Prasad	2001	F	3m	–	Jejunum	1,5-2	Incidental in Surgery	Tumor excision
28		2001	M	3m	–	Jejunum	–	Incidental in Surgery	Tumor excision
29	Ozcan	2002	M	1m	Vomiting	Antrum	4–5	Incidental in Surgery	Tumor excision
30	Fragoso	2003	M	21d	Vomiting	Antrum	–	UGI contrast study & endoscopy	Partial gastrectomy
31	Ormarsson	2003	M	9y	Vomiting	Antrum	15	Endoscopy	Tumor excision
32	Chandan	2004	M	17y	Abdominal pain	Antrum	10	Endoscopy	Tumor excision
33	Sharma	2004	M	1m	Vomiting	Antrum	5–6	–	Tumor excision
34	Tillig	2004	M	2y	Abdominal pain	Supraumbilical	60–80	Ultrasound and CT	Tumor excision
35	Hsu	2005	F	15y	Abdominal pain	Gastric Body	15	Endoscopy	Wedge resection
36	Lee	2005	M	8d	Umbilical mass, discharge	Umbilicus	7–26	Clinical & Ultrasound	Umbilical exploration and resection
37	Matsumoto	2005	F	3y	Recurrent pancreatitis	Mesocolon	100	Ultrasound & CAT scan	Extirpation of the mass
38	Ertem	2006	F	11y	Vomiting	Antrum, Bulbus	10–15	Endoscopy	Excision pyloric canal
39	Ogata (n = 9)	2007	M: 3, F: 9	1d	–	Jejunum: 3, Stomach: 2, Duoden.: 2, Ileum: 2	–	Incidental in surgery	–
40				16d	–		–	Incidental in surgery	–
41				2d	–		–	Incidental in surgery	–
42				1d	–		–	Incidental in surgery	–
43				1d	–		–	Incidental in surgery	–
44				21d	–		–	Incidental in surgery	–
45				1y	–		–	Incidental in surgery	–
46				3y	–		–	Incidental in surgery	–
47				3y	–		–	Incidental in surgery	–
48	Saka	2008	M	6d	Vomiting	Jejunum	9–10	UGI contrast study	Wedge resection
49	De Silva	2009	M	18m	Umbilical discharge	Umbilicus	10–15	–	Tumor excision
50	Tripathy	2009	–	1y	Umbilical mass, asymptomatic	Umbilicus	20	Ultrasound	Tumor excision
51	Goto	2010	F	2y	Abdominal pain	Antrum	40	Ultrasound & CT scan	Distal gastrectomy
52	Singh	2012	M	12y	Intussusception	Ileum	20–60	Ultrasound	Segment resection

(continued on next page)

Table 1 (continued)

	Author	Publication Date	Sex	Age	Symptoms	Location	Size (mm)	Finding	Surgery
53	Abdelgabar	2013	M	2y	Recurrent bleeding abrasion	Umbilicus	3–6	Ultrasound	Tumor excision
54	Sharma	2013	M	2y	Umbilical discharge	Umbilicus	10–12	Ultrasound	Tumor excision
55	Kim	2014	M	20d	Vomiting	Pylorus	4–8	Ultrasound & UGI contrast study & MRI	Excision
56	Park	2014	F	3m	Umbilical discharge	Umbilicus	5–7	Ultrasound	Tumor excision
57	Trandafir	2014	F	24d	Vomiting	Jejunum	10	Incidental in Surgery	Wedge resection
58	Jain	2015	F	5y	Abdominal pain	Duplication cyst & accessory pancreatic lobe	–	CAT scan	Excision
59	Zhao	2017	F	9m	Umbilical discharge	Umbilicus	20	Ultrasound	Tumor excision
60	Juricic	2018	M	15y	Bleeding	Jejunum	15	Incidental in Surgery	Wedge resection
61	Nakame	2018	M	9m	Umbilical discharge	Umbilicus	3–5	Clinical & Ultrasound	Umbilical exploration and resection
62	Seymore	2018	F	Prenatal	Hypoglycemia	Abdominopelvic cyst, retroperitoneum	4–6	Ultrasound	Excision

erature review we found two cases depicting EPT located in a duplication cysts, one in a gastric [39] and one in a duodenal location [40]. EPT in the ileum, notably without being associated with Meckel's diverticulum, can function as a lead point for intussusception in children, that may require surgery [41–45].

Overall the finding of EPT in children in other locations than Meckel's diverticulum is quite unusual. Especially, compared to the adult population, pediatric cases are an exception probably due to the paucity of symptoms. A variety of complications may be associated with EPT as bowel obstruction, intussusception, the occurrence of pseudocysts, inflammation, or bleeding (Table 1). Seymore et al. described a case of a newborn with recurrent hypoglycemia due to too high insulin excretion of the EPT [7]. Although malignant transformation is a rare complication in EPT in adults [20], no such case has been described in the pediatric population [4,46]. The treatment of EPT in children is proposed to be the same as in symptomatic Meckel's diverticulum. Therefore complete resection is recommended [4,5,19].

In conclusion, EPT in pediatric patients is a rare finding, with only 65 cases being reported in the literature including our cases. Although the most common location in the antrum of the stomach can cause symptoms like vomiting and abdominal pain, other locations are often detected incidentally.

We consider a full resection of the ectopic tissue necessary to confirm the diagnosis, relieve symptoms and avoid further complications. Especially as seen in our patients, both in the case of an antral gastric mass and in the case of a non-healing umbilical mass despite local treatment, EPT should be considered in the differential diagnosis to initiate proper diagnostics and accurate surgical treatment.

Patient consent

Although this report does not contain any personal information that could lead to the identification of the patient, we collected the patient's parents written consent for our study.

Funding

No funding or grant support.

Authorship

All authors attest that they meet the current ICMJE criteria for Authorship.

Declarations of competing interest

None.

References

- [1] Matsumoto F, Tohda A, Shimada K, Kubota A. Pancreatic pseudocyst arising from ectopic pancreas and isolated intestinal duplication in mesocolon caused hydronephrosis in a girl with horseshoe kidney. *J Pediatr Surg* 2005 Jul;40(7):e5–7.
- [2] Štor Z, Hanžel J. Gastric ectopic pancreas mimicking a gastrointestinal stromal tumour: a case report. *Int J Surg Case Rep* 2018;53:348–50.
- [3] Goto S, Okazaki T, Koga H, Miyano G, Arakawa A, Yao T, et al. Ectopic pancreas presenting as a submucosal gastric tumor: case report and literature review. *Pediatr Surg Int* 2011 Jan;27(1):107–9.
- [4] Juricic M, Djagbare DY, Carmassi M, Panait N, Faure A, NDour O, et al. Heterotopic pancreas without Meckel's diverticulum in children as unique cause of gastrointestinal bleeding: think about it!. *Surg Radiol Anat* 2018 Aug;40(8):963–5.
- [5] Dolan RV, ReMine WH, Dockerty MB. The fate of heterotopic pancreatic tissue. A study of 212 cases. *Arch Surg* 1974 Dec;109(6):762–5.
- [6] Sheshe AA, Yusuf I. Ectopic pancreas causing partial gastric outlet obstruction: a case report and review of literature. *Niger J Surg*. 2018 2018 Jan-Jun;24(1):56–9.
- [7] Seymore NM, Zoghbi B, Sotelo-Avila C, Farmakis SG. Pancreatic heterotopia in a neonatal abdominopelvic cyst. *Pediatr Radiol* 2019 03;49(3):415–8.
- [8] Saka R, Gomi A, Sugiyama A, Ohashi Y, Ohike N, Shiokawa A, et al. Ectopic pancreas as a cause of jejunal obstruction in a neonate. *J Pediatr Surg* 2009 Apr;44(4):856–8.
- [9] Visentin M, Vaysse P, Guitard J, Fedacou F, Juskiewinski S. Pyloric obstruction with complicated pancreatic heterotopia. *Eur J Pediatr Surg* 1991 Aug;1(4):247–8.
- [10] Chandan VS, Wang W. Pancreatic heterotopia in the gastric antrum. *Arch Pathol Lab Med* 2004 Jan;128(1):111–2.
- [11] Kida M, Kawaguchi Y, Miyata E, Hasegawa R, Kaneko T, Yamauchi H, et al. Endoscopic ultrasonography diagnosis of subepithelial lesions. *Dig Endosc* 2017 May;29(4):431–43.
- [12] Lin YM, Chiu NC, Li AF, Liu CA, Chou YH, Chiou YY. Unusual gastric tumors and tumor-like lesions: radiological with pathological correlation and literature review. *World J Gastroenterol* 2017 Apr;23(14):2493–504.
- [13] Ormarsson OT, Haugen SE, Juul I. Gastric outlet obstruction caused by heterotopic pancreas. *Eur J Pediatr Surg* 2003 Dec;13(6):410–3.
- [14] Sharma SB, Gupta V. Ectopic pancreas as a cause of gastric outlet obstruction in an infant. *Indian J Gastroenterol*. 2004 2004 Nov-Dec;23(6):219.
- [15] Tillig B, Gerein V, Coerdts W, Vahdani R, Engert J. Large supraumbilical pseudocystic tumour due to ectopic pancreatic tissue located in a rest of the omphaloenteric duct. *Eur J Pediatr Surg* 2004 Apr;14(2):126–9.
- [16] Avolio L, Cerritello A, Verga L. Heterotopic pancreatic tissue at umbilicus. *Eur J Pediatr Surg* 1998 Dec;8(6):373–5.
- [17] Trandafir LM, Aprodu SG, Mihailă D, Anton Păduraru DT, Butnariu L, Straticiu C, Giongradi IC. Ectopic jejunal pancreas and congenital duodenal stenosis in a newborn patient: an unusual association. *Rom J Morphol Embryol* 2014;55(2 Suppl):707–10.
- [18] Tan HL, Yoong A, Yu CC. Ectopic pancreatic rests: a rare cause of persistent umbilical discharge. *Pediatr Surg Int* 2000;16(1–2):116–7.
- [19] Prasad TR, Gupta SD, Bhatnagar V. Ectopic pancreas associated with a choledochal cyst and extrahepatic biliary atresia. *Pediatr Surg Int* 2001 Sep;17(7):552–4.
- [20] Kaneko T, Ohara M, Okamura K, Fujiwara-Kuroda A, Miyasaka D, Yamabuki T, et al. Adenocarcinoma arising from an ectopic pancreas in the duodenum: a case report. *Surg Case Rep* 2019 Aug;5(1):126.
- [21] Tripathy K, Bhuyan P, Mohanty L, Pukari S, Mohapatra S. Pancreatic heterotopia in the skin of the abdominal wall. *J Pediatr Surg* 2009 Oct;44(10):2057–8.
- [22] Nakame K, Hamada R, Suzuhigashi M, Nanashima A, Ieiri S. Rare case of ectopic pancreas presenting with persistent umbilical discharge. *Pediatr Int* 2018 Sep;60(9):891–2.
- [23] Park E, Kim H, Jung KW, Chung JH. Heterotopic pancreas in omphalomesenteric duct remnant results in persistent umbilical discharge. *Korean J Pathol* 2014 Aug;48(4):323–6.

- [24] Caberwal D, Kogan SJ, Levitt SB. Ectopic pancreas presenting as an umbilical mass. *J Pediatr Surg* 1977 Aug;12(4):593–9.
- [25] Sharma LK, Jaiswal TS. Isolated ectopic pancreatic tissue at umbilicus. *Indian J Pediatr*. 1980 1980 Jul-Aug;47(387):347.
- [26] Lee WT, Tseng HI, Lin JY, Tsai KB, Lu CC. Ectopic pancreatic tissue presenting as an umbilical mass in a newborn: a case report. *Kaohsiung J Med Sci* 2005 Feb;21(2):84–7.
- [27] Pérez-Martínez A, González-Piñera J, Marco-Macián A, Iñiguez de Ozoño L, Goñi-Orayen C, Moya-Marchante M. Wet umbilicus caused by pancreatic heterotopia in urachal remains. *Pediatr Surg Int* 1999;15(2):143–4.
- [28] Chiang LS. Vitelline duct remnant appearing as a hemorrhagic umbilical mass. *J Am Med Assoc* 1982 May;247(20):2812–3.
- [29] Jain AS, Patel AM, Jain SR, Thakkar A. Accessory pancreatic lobe with gastric duplication cyst: diagnostic challenges of a rare congenital anomaly. *BMJ Case Rep* 2015 Mar;2015.
- [30] Harris LE, Wenzl JE. Heterotopic pancreatic tissue and intestinal mucosa in the umbilical cord. Report of a case. *N Engl J Med* 1963 Mar;268:721–2.
- [31] Zhao Z, Sim CK, Mantoo S. Heterotopic pancreas in the omphalomesenteric duct remnant in a 9-month-old girl: a case report and literature review. *Diagn Pathol* 2017 Jul;12(1):49.
- [32] de Silva WD, Samarasinghe MC, Dias MN, Perera CS. Ectopic gastric and pancreatic tissue: a rare cause of umbilical discharge. *Ann Trop Paediatr* 2010;30(1):73–5.
- [33] Kernohan RJ, Morison JE. Symptomatic pancreatic heterotopia of the pylorus associated with bilateral renal cortical necrosis in an infant. *Arch Dis Child* 1956 Aug;31(158):276–8.
- [34] Hayes-Jordan A, Idowu O, Cohen R. Ectopic pancreas as the cause of gastric outlet obstruction in a newborn. *Pediatr Radiol* 1998 Nov;28(11):868–70.
- [35] Kim SH, Yoo TK, Kim HY, Jung SE, Park KW. How should the pyloric submucosal mass coexisting with hypertrophic pyloric stenosis be treated?: a case of pyloric ectopic pancreas with hypertrophic pyloric stenosis. *Pediatr Gastroenterol Hepatol Nutr* 2014 Sep;17(3):196–200.
- [36] Fragoso AC, Correia-Pinto J, Carvalho JL, Dias JA, Troncoso MP, Estevão-Costa J. Ectopic pancreas and foveolar hyperplasia in a newborn: a unifying etiopathogenesis for gastric outlet obstruction. *J Pediatr Gastroenterol Nutr* 2004 Jul;39(1):92–4.
- [37] Gonzalez OR, Hardin WD, Isaacs H, Lally KP, Brennan LP. Duplication of the hepatopancreatic bud presenting as pyloric stenosis. *J Pediatr Surg* 1988 Nov;23(11):1053–4.
- [38] Hsu SD, Wu HS, Kuo CL, Lee YT. Robotic-assisted laparoscopic resection of ectopic pancreas in the posterior wall of gastric high body: case report and review of the literature. *World J Gastroenterol* 2005 Dec;11(48):7694–6.
- [39] Blais C, Massé S. Preoperative ultrasound diagnosis of a gastric duplication cyst with ectopic pancreas in a child. *J Pediatr Surg* 1995 Sep;30(9):1384–6.
- [40] Kawashima H, Iwanaka T, Matsumoto M, Takayasu H, Aihara T, Kishimoto H, et al. Pyloric stenosis caused by noncystic duodenal duplication and ectopic pancreas in a neonate. *J Pediatr Gastroenterol Nutr* 1998 Aug;27(2):228–9.
- [41] Singh S, Batra A, Sangwaiya A, Marwah N, Rattan K, Sen R. Heterotopic pancreas presenting as ileoileal intussusception. *J Surg Case Rep* 2012 Sep;2012(9):13.
- [42] Ogata H, Oshio T, Ishibashi H, Takano S, Yagi M. Heterotopic pancreas in children: review of the literature and report of 12 cases. *Pediatr Surg Int* 2008 Mar;24(3):271–5.
- [43] Erdener A, Avanoğlu A, Ozok G, Genc AK, Tuncyurek M. Intussusception in an infant caused by aberrant pancreas. *J Pakistan Med Assoc* 1993 Jan;43(1):22–3.
- [44] Riccardo G, Valeria B, Giulia C, Alessia C, Luisa F, Elisabetta T, et al. Heterotopic pancreas in Meckel's diverticulum in a 7-year-old child with intussusception and recurrent gastrointestinal bleeding: case report and literature review focusing on diagnostic controversies. *Afr J Paediatr Surg*. 2014 2014 Oct-Dec;11(4):354–8.
- [45] Mollitt DL, Golladay ES. Symptomatic gastroduodenal pancreatic rest in children. *J Pediatr Surg* 1984 Aug;19(4):449–50.
- [46] Ozcan C, Celik A, Güçlü C, Balik E. A rare cause of gastric outlet obstruction in the newborn: pyloric ectopic pancreas. *J Pediatr Surg* 2002 Jan;37(1):119–20.