



**University of
Zurich**^{UZH}

**Zurich Open Repository and
Archive**

University of Zurich
University Library
Strickhofstrasse 39
CH-8057 Zurich
www.zora.uzh.ch

Year: 2021

A patient with a germline GATA2 mutation and primary myelofibrosis

Rütsche, Cyrill V ; Haralambieva, Eugenia ; Lysenko, Veronika ; Balabanov, Stefan ; Theocharides, Alexandre P A

DOI: <https://doi.org/10.1182/bloodadvances.2020003401>

Posted at the Zurich Open Repository and Archive, University of Zurich

ZORA URL: <https://doi.org/10.5167/uzh-202793>

Journal Article

Published Version

The following work is licensed under a Publisher License.

Originally published at:

Rütsche, Cyrill V; Haralambieva, Eugenia; Lysenko, Veronika; Balabanov, Stefan; Theocharides, Alexandre P A (2021). A patient with a germline GATA2 mutation and primary myelofibrosis. Blood advances, 5(3):791-795.

DOI: <https://doi.org/10.1182/bloodadvances.2020003401>

A patient with a germline *GATA2* mutation and primary myelofibrosis

Cyrill V. Rütsche,¹ Eugenia Haralambieva,² Veronika Lysenko,¹ Stefan Balabanov,^{1,*} and Alexandre P. A. Theodorides^{1,*}

¹Department of Medical Oncology and Hematology, University Hospital Zurich–University of Zurich, Zurich, Switzerland; and ²Institute of Pathology and Molecular Pathology, University Hospital Zurich, Zurich, Switzerland

Key Points

- First description of a patient with a germline *GATA2* mutation and diagnosis of primary myelofibrosis.
- Development of bone marrow failure on a Janus kinase inhibitor.

Introduction

The human *GATA2* gene is located on the long arm of chromosome 3 (3q21.3) and contains 6 to 7 exons.¹ Together with *GATA1* and *GATA3*, it is primarily expressed in hematopoietic cells and is a master regulator of early hematopoiesis.^{2–8}

Mutations in *GATA2* can be either inherited or acquired. The *GATA2*-deficiency syndrome was first described as an autosomal-dominant immunodeficiency and bone marrow (BM) failure disorder caused by heterozygous loss-of-function mutations in *GATA2*.^{9–15} It is also an established cause of familial forms of acute myeloid leukemia (AML) and myelodysplastic syndrome.¹⁴ Furthermore, it is associated with an increased risk of chronic myelomonocytic leukemia.¹⁶ In patients with *GATA2* deficiency, the BM examination typically reveals hypocellularity with a severe decrease of hematogones, monocytes, natural killer cells, and B cells. Atypical megakaryocytes are frequently found.^{10,17} Recently, single-cell analysis of *GATA2*-deficient patients revealed a markedly skewed differentiation pattern with expansion of the erythroid and megakaryocytic lineage and a reduction in myeloid and lymphoid differentiation.¹⁸

Acquired *GATA2* mutations are found in patients with myeloid neoplasms. In AML, somatic *GATA2* gain-of-function mutations are associated with mutations in *FLT3* and *NPM1* and correlate with poor outcome.^{19,20} In chronic myeloid leukemia, a gain-of-function mutation in *GATA2* (p.Leu359Val) was found in 10% of cases during blast phase.²¹ In contrast, <5% of patients with primary myelofibrosis (PMF) carry somatic *GATA2* mutations.²² Although *GATA1* downregulation in megakaryocytes was observed in PMF, there is no established association between *GATA2*-deficiency syndrome and PMF.²³ Here, we describe, to our knowledge, the first case of a patient with PMF and an inherited *GATA2* mutation who developed BM failure on a Janus kinase (JAK) inhibitor.

Case description

Before the diagnosis of PMF at the age of 38 years, the female patient had suffered an abortion and had a history of human papillomavirus–positive cervical dysplasia. At diagnosis of PMF, the patient presented with asymptomatic hepatosplenomegaly. Her complete blood count revealed mild thrombocytopenia with normal hemoglobin and leukocyte values (Figure 1). The peripheral blood smear showed abundant erythrocyte teardrops and leukoerythroblastosis. The lactate dehydrogenase was markedly elevated. The BM biopsy was hypercellular, with increased inconspicuous granulopoiesis, preserved erythropoiesis, and marked proliferation of pleomorphic megakaryocytes, with a predominance of large forms with hyperchromatic, bulbous, and naked nuclei (Figure 2A). There were occasional small megakaryocytes with hyposegmented nuclei as well as some large forms with multiple separated nuclei. Most of the megakaryocytes formed clusters and sheets, frequently adjacent to bone trabeculae within dilated vascular sinuses. A BM fibrosis grade 2 was diagnosed according to World Health Organization (WHO) criteria and a *JAK2*-V617F mutation was detected by qualitative polymerase chain reaction. In addition, conventional cytogenetics identified a translocation of chromosomes 3 and 12 (46,XX,t(3;12)(p21;p13)[3]/46,XX[7]).

Fluorescence in situ hybridization analysis confirmed the loss of one 3'ETV6 signal (centromeric probe) in 50 of 200 nuclei (25%). Based on the WHO 2016 classification, the diagnosis of PMF was made. Three months after the initial diagnosis, the patient reported satiety and symptomatic splenomegaly. The

Submitted 21 September 2020; accepted 11 December 2020; published online 3 February 2021. DOI 10.1182/bloodadvances.2020003401.

*S.B. and A.P.A.T. contributed equally to this work.

Requests for data may be e-mailed to the corresponding author, Alexandre P. A. Theodorides, at alexandre.theodorides@usz.ch.

The full-text version of this article contains a data supplement.

© 2021 by The American Society of Hematology

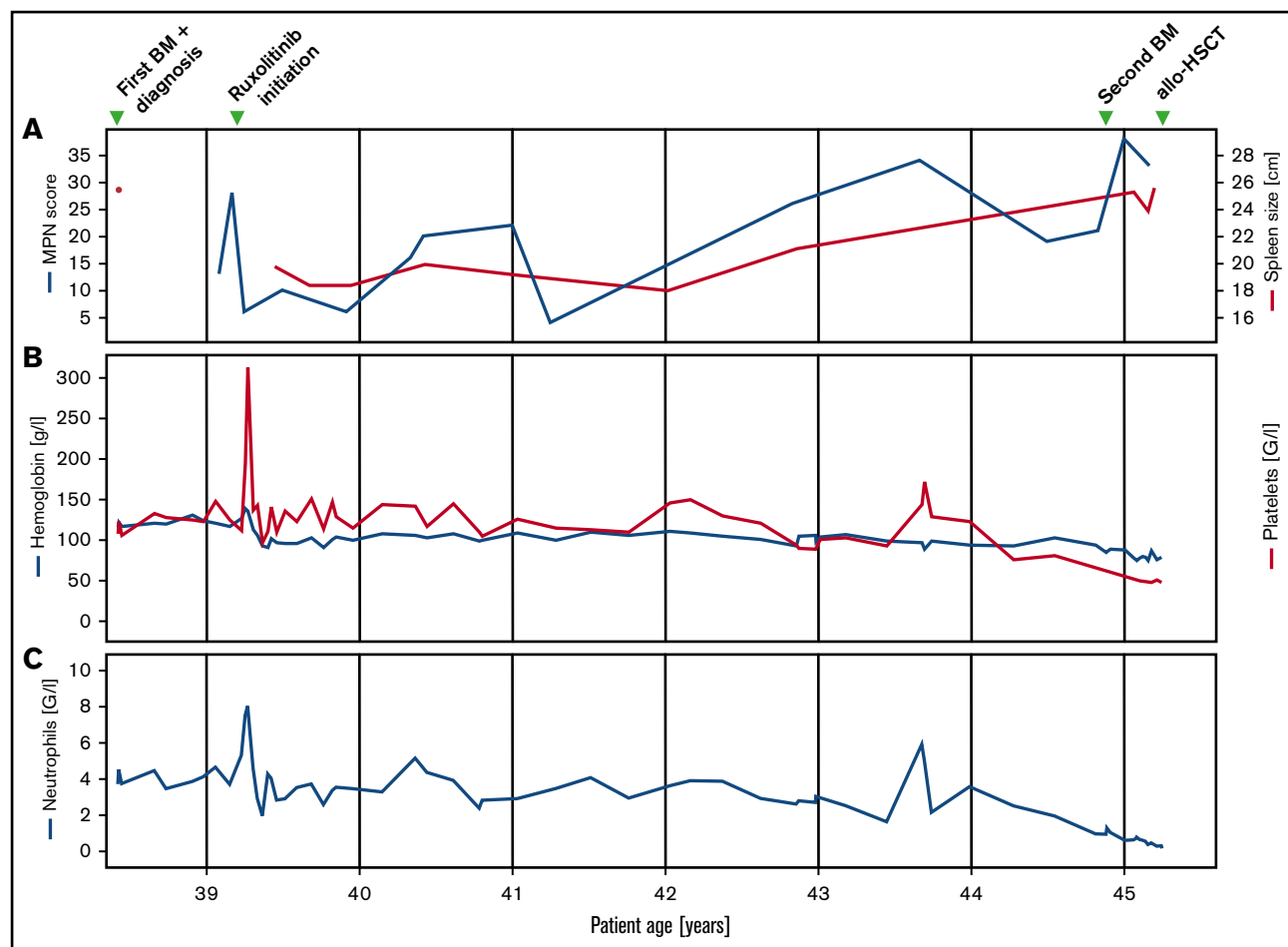

Figure 1. Clinical and laboratory parameters. Longitudinal follow-up of myeloproliferative neoplasm total symptom score, spleen size (A), hemoglobin, platelet (B), and neutrophil count (C).

spleen was palpable 10 cm below the left costal arch and the myeloproliferative neoplasm (MPN) total symptom score²⁴ was 15. Over the next 8 months, fatigue and symptomatic splenomegaly worsened and the patients also reported night sweats. A therapy with the JAK inhibitor ruxolitinib was initiated and her symptoms responded promptly (Figure 1). Six months after therapy initiation, the spleen size was reduced to 3 to 4 cm below the left costal arch. On therapy, the patient suffered recurrent cutaneous herpes zoster infections. Three years after treatment initiation, PMF-associated symptoms deteriorated and the spleen size increased, implying resistance to ruxolitinib. Due to the lack of alternative treatment options including allogeneic hematopoietic stem cell transplantation (allo-HSCT), which the patient declined, she remained on a stable dose of ruxolitinib. Six years after the initial diagnosis, the patient was diagnosed with basal cell carcinoma of the facial skin. Coincidentally, pancytopenia with anemia grade 2, thrombocytopenia grade 2, and new-onset neutropenia grade 3 were diagnosed. The dose of ruxolitinib was reduced, which led to further worsening of the symptoms, but no improvement of the blood counts, which continuously decreased (minimal values: hemoglobin, 68 g/L; platelets, $38 \times 10^9/L$; neutrophils $0.23 \times 10^9/L$). A follow-up BM examination was performed (Figure 2B). In contrast to the BM analysis, at diagnosis 6 years prior, the cellularity was markedly

reduced, particularly myelopoiesis. Megakaryopoiesis remained increased with typical PMF morphology. As at diagnosis, some small and hyposegmented/monosegmented and larger multinucleated forms were noted. Next-generation sequencing analysis revealed the known *JAK2*-V617F mutation (variant allele frequency [VAF], 80%) and a *GATA2*-N317S mutation (VAF, 48%). The molecular analysis of the buccal swab and of the biopsy of the cervix uteri confirmed the germline origin of the *GATA2* (VAF, 51.6% [buccal swab] and 50.0% [cervix uteri]), but not the *JAK2* mutation (VAF, 5.5% [buccal swab] and 11.8% [cervix uteri]). The diagnosis of BM failure in the context of *GATA2* deficiency was made and the patient proceeded to allo-HSCT.

At the last follow-up, 9 months after allo-HSCT, the patient was in a complete molecular remission with a complete donor chimerism (>99%). The BM fibrosis was strongly reduced with only a minimal increase of reticulin fibers.

Methods

Patient and healthy donor samples

Peripheral blood samples were collected after obtaining informed consent.

Figure 2. Comparison of BM biopsies at diagnosis and during follow-up. (A) BM biopsy at diagnosis. (B) BM biopsy at follow-up 6 years later. Row 1: (A) H&E stain; scale bar, 500 μ m. (B) Giemsa stain; scale bar, 1000 μ m. Row 2: (A-B) Gomori methenamine silver stain; scale bar, 100 μ m. Row 3: (A-B) CD61 immunohistochemistry; scale bars, 100 μ m.



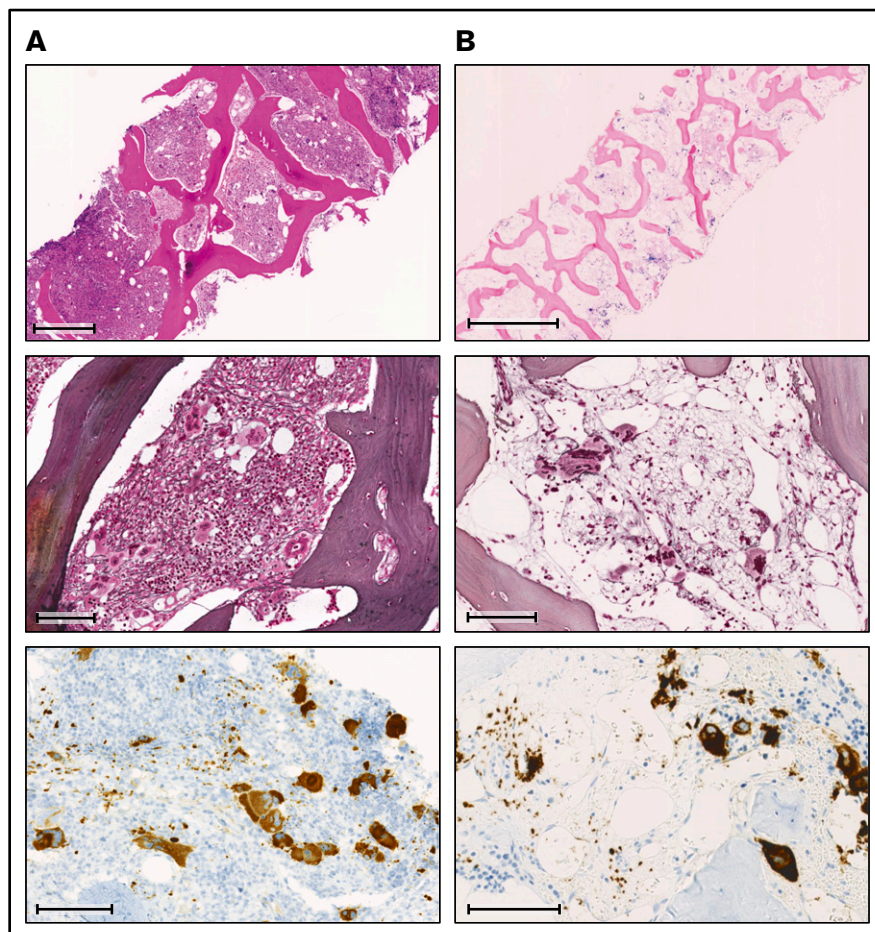

Next-generation sequencing analysis

Genomic profiling was performed by using the Illumina TruSight Myeloid, Archer VariantPlex Myeloid and FoundationOne Heme Panels.

Flow cytometry

Mobilized peripheral blood mononuclear cells (PBMCs) from a healthy donor (control) and PBMCs from a patient with PMF were stained for NK cells with the following monoclonal antibodies: Zombie Aqua Fixable Viability Kit (BioLegend), PC5.5-Conjugated Anti-Human CD56 (clone N901; Beckman Coulter), and Pacific Blue-Conjugated Anti-Human CD3 (clone UCHT1; Beckman Coulter). Stained cells were analyzed on a BD LSRFortessa cell analyzer.

Results and discussion

We retrospectively performed a targeted sequencing analysis of genes frequently mutated in myeloid neoplasms at diagnosis and at the BM failure stage 6 years later. The burden of the mutated *JAK2* allele rose from 55% at diagnosis to 80%, whereas, as predicted, the VAF of the *GATA2* mutation remained stable (supplemental Table 1). The increase of the mutated *JAK2* allelic burden was paralleled by an increase of the t(3;12)(p21;p13) mutated clone, which leads to rearrangement of *ETV6*. *ETV6* rearrangements have been described in 0.3% of patients with MPNs, but not in PMF.²⁵⁻²⁷

The germline *GATA2*-N317S mutation is a missense mutation that has previously been described in patients with myelodysplastic syndrome and AML but not in patients with *GATA2*-deficiency syndrome. Although the familial history did not reveal stigmata of *GATA2* deficiency, this patient had suffered several manifestations of *GATA2*-deficiency syndrome; spontaneous abortion, recurrent human papillomavirus, and herpes virus infections have been reported. Also, patients with germline *GATA2* mutation are at increased risk for skin cancer, including basal cell carcinoma. Moreover, we detected intermittent monocytopenia, but no deficiency in natural killer cells (supplemental Figures 1-2).

First-degree relatives of patients with MPNs have a fivefold to sevenfold increased risk of MPN development.²⁸ Recently, 17 genetic risk loci for MPN development were identified, including the previously reported *JAK2* 46/1 haplotype.^{29,30} Interestingly, 1 of these risk loci was detected in chromosomal locus 3q21.3 and the main single-nucleotide polymorphism (rs9864772) localized to a distal enhancer for *GATA2*. In the presented case, the *GATA2* mutation preceded and possibly favored the acquisition of a *JAK2* mutation, which led to PMF development. Previous studies have shown that mutations can precede the acquisition of a *JAK2* mutation in MPNs.³¹

Cytopenias are common adverse events of ruxolitinib therapy, particularly at the beginning of treatment. However, new-onset grade 3/4 cytopenias after >3.5 years of treatment are unlikely to

be ruxolitinib-related.³² They may suggest transformation to AML, which was excluded in this patient. The sudden development of late pancytopenia in this patient is therefore likely related to the GATA2-deficiency syndrome rather than to ruxolitinib treatment. We therefore propose to assess germline origin in patients with PMF and GATA2 mutations, as development of pancytopenia in PMF patients with germline GATA2 mutations may be indicative of BM failure. Of note, a patient with PMF who developed aplastic BM while treated with the JAK inhibitor fedratinib has previously been described, but molecular analyses were not reported.³³

In summary, we here report the first case of a patient with GATA2-deficiency syndrome who developed PMF. The identification of germline GATA2 mutations in PMF is of particular relevance because patients may proceed to related donor allo-HSCT.

Acknowledgment

A.P.A.T. was supported by the Professor Dr Max Cloëtta Foundation.

Authorship

Contribution: C.V.R., E.H., V.L., S.B., and A.P.A.T. analyzed the data; and C.V.R. and A.P.A.T. wrote the paper.

Conflict-of-interest disclosure: The authors declare no competing financial interests.

ORCID profiles: C.V.R., 0000-0002-1868-5672; V.L., 0000-0002-6886-5444; A.P.A.T., 0000-0002-1535-8692.

Correspondence: Alexandre P. A. Theocharides, Department of Medical Oncology and Hematology, University Hospital Zurich—University of Zurich, Rämistr 100, 8091 Zurich, Switzerland; e-mail: alexandre.theocharides@usz.ch.

References

- Wieser R, Volz A, Vinatzer U, et al. Transcription factor GATA-2 gene is located near 3q21 breakpoints in myeloid leukemia. *Biochem Biophys Res Commun*. 2000;273(1):239-245.
- Kitajima K, Tanaka M, Zheng J, et al. Redirecting differentiation of hematopoietic progenitors by a transcription factor, GATA-2. *Blood*. 2006;107(5):1857-1863.
- Pevny L, Simon MC, Robertson E, et al. Erythroid differentiation in chimaeric mice blocked by a targeted mutation in the gene for transcription factor GATA-1. *Nature*. 1991;349(6306):257-260.
- Weiss MJ, Keller G, Orkin SH. Novel insights into erythroid development revealed through in vitro differentiation of GATA-1 embryonic stem cells. *Genes Dev*. 1994;8(10):1184-1197.
- Pevny L, Lin CS, D'Agati V, Simon MC, Orkin SH, Costantini F. Development of hematopoietic cells lacking transcription factor GATA-1. *Development*. 1995;121(1):163-172.
- Fujiwara Y, Browne CP, Cuniff K, Goff SC, Orkin SH. Arrested development of embryonic red cell precursors in mouse embryos lacking transcription factor GATA-1. *Proc Natl Acad Sci USA*. 1996;93(22):12355-12358.
- Ko LJ, Yamamoto M, Leonard MW, George KM, Ting P, Engel JD. Murine and human T-lymphocyte GATA-3 factors mediate transcription through a cis-regulatory element within the human T-cell receptor delta gene enhancer. *Mol Cell Biol*. 1991;11(5):2778-2784.
- Ting C-N, Olson MC, Barton KP, Leiden JM. Transcription factor GATA-3 is required for development of the T-cell lineage. *Nature*. 1996;384(6608):474-478.
- Kazenwadel J, Secker GA, Liu YJ, et al. Loss-of-function germline GATA2 mutations in patients with MDS/AML or MonoMAC syndrome and primary lymphedema reveal a key role for GATA2 in the lymphatic vasculature. *Blood*. 2012;119(5):1283-1291.
- McReynolds LJ, Calvo KR, Holland SM. Germline GATA2 mutation and bone marrow failure. *Hematol Oncol Clin North Am*. 2018;32(4):713-728.
- Vinh DC, Patel SY, Uzel G, et al. Autosomal dominant and sporadic monocytopenia with susceptibility to mycobacteria, fungi, papillomaviruses, and myelodysplasia. *Blood*. 2010;115(8):1519-1529.
- Bigley V, Haniffa M, Doulatov S, et al. The human syndrome of dendritic cell, monocyte, B and NK lymphoid deficiency. *J Exp Med*. 2011;208(2):227-234.
- Dickinson RE, Griffin H, Bigley V, et al. Exome sequencing identifies GATA-2 mutation as the cause of dendritic cell, monocyte, B and NK lymphoid deficiency. *Blood*. 2011;118(10):2656-2658.
- Hahn CN, Chong C-E, Carmichael CL, et al. Heritable GATA2 mutations associated with familial myelodysplastic syndrome and acute myeloid leukemia. *Nat Genet*. 2011;43(10):1012-1017.
- Ostergaard P, Simpson MA, Connell FC, et al. Mutations in GATA2 cause primary lymphedema associated with a predisposition to acute myeloid leukemia (Emberger syndrome). *Nat Genet*. 2011;43(10):929-931.
- Spinner MA, Sanchez LA, Hsu AP, et al. GATA2 deficiency: a protean disorder of hematopoiesis, lymphatics, and immunity. *Blood*. 2014;123(6):809-821.
- Ganapathi KA, Townsley DM, Hsu AP, et al. GATA2 deficiency-associated bone marrow disorder differs from idiopathic aplastic anemia. *Blood*. 2015;125(1):56-70.
- Wu Z, Gao S, Diamond C, et al. Sequencing of RNA in single cells reveals a distinct transcriptome signature of hematopoiesis in GATA2 deficiency. *Blood Adv*. 2020;4(12):2702-2716.
- Suzuki M, Katayama S, Yamamoto M. Two effects of GATA2 enhancer repositioning by 3q chromosomal rearrangements. *IUBMB Life*. 2020;72(1):159-169.

20. Vicente C, Vazquez I, Conchillo A, et al. Overexpression of GATA2 predicts an adverse prognosis for patients with acute myeloid leukemia and it is associated with distinct molecular abnormalities. *Leukemia*. 2012;26(3):550-554.
21. Zhang S-J, Shi J-Y, Li J-Y. GATA-2 L359 V mutation is exclusively associated with CML progression but not other hematological malignancies and GATA-2 P250A is a novel single nucleotide polymorphism. *Leuk Res*. 2009;33(8):1141-1143.
22. Patel KP, Newberry KJ, Luthra R, et al. Correlation of mutation profile and response in patients with myelofibrosis treated with ruxolitinib. *Blood*. 2015;126(6):790-797.
23. Gilles L, Arslan AD, Marinaccio C, et al. Downregulation of GATA1 drives impaired hematopoiesis in primary myelofibrosis. *J Clin Invest*. 2017;127(4):1316-1320.
24. Emanuel RM, Dueck AC, Geyer HL, et al. Myeloproliferative neoplasm (MPN) symptom assessment form total symptom score: prospective international assessment of an abbreviated symptom burden scoring system among patients with MPNs [published correction appears in *J Clin Oncol*. 2012;30(36):4590]. *J Clin Oncol*. 2012;30(33):4098-4103.
25. Haeflrich C, Bacher U, Schnittger S, et al. ETV6 rearrangements are recurrent in myeloid malignancies and are frequently associated with other genetic events. *Genes Chromosomes Cancer*. 2012;51(4):328-337.
26. Asp J, Andréasson B, Hansson U, et al. Mutation status of essential thrombocythemia and primary myelofibrosis defines clinical outcome. *Haematologica*. 2016;101(4):e129-e132.
27. Song J, Hussaini M, Zhang H, et al. Comparison of the mutational profiles of primary myelofibrosis, polycythemia vera, and essential thrombocytosis. *Am J Clin Pathol*. 2017;147(5):444-452.
28. Landgren O, Goldin LR, Kristinsson SY, Helgadóttir EA, Samuelsson J, Björkholm M. Increased risks of polycythemia vera, essential thrombocythemia, and myelofibrosis among 24,577 first-degree relatives of 11,039 patients with myeloproliferative neoplasms in Sweden. *Blood*. 2008;112(6):2199-2204.
29. Jones AV, Campbell PJ, Beer PA, et al. The JAK2 46/1 haplotype predisposes to MPL-mutated myeloproliferative neoplasms. *Blood*. 2010;115(22):4517-4523.
30. Bao EL, Nandakumar SK, Liao X, et al; 23andMe Research Team. Inherited myeloproliferative neoplasm risk affects haematopoietic stem cells. *Nature*. 2020;586(7831):769-775.
31. Ortmann CA, Kent DG, Nangalia J, et al. Effect of mutation order on myeloproliferative neoplasms. *N Engl J Med*. 2015;372(7):601-612.
32. Verstovsek S, Mesa RA, Gotlib J, et al; COMFORT-I investigators. Long-term treatment with ruxolitinib for patients with myelofibrosis: 5-year update from the randomized, double-blind, placebo-controlled, phase 3 COMFORT-I trial. *J Hematol Oncol*. 2017;10(1):55.
33. Schaefer JK, Choi SM, Luker GD, Chenevert TL, Ross BD, Talpaz M. Primary myelofibrosis evolving to an aplastic appearing marrow. *Clin Case Rep*. 2018;6(7):1393-1395.