



University of  
Zurich<sup>UZH</sup>

Zurich Open Repository and  
Archive

University of Zurich  
University Library  
Strickhofstrasse 39  
CH-8057 Zurich  
[www.zora.uzh.ch](http://www.zora.uzh.ch)

---

Year: 2021

---

## Ultrasound and CBCT analysis of blood flow and dimensions of the lingual vascular canal: A case control study

Lakha, Tabrez ; Kheur, Mohit ; Mühlemann, Sven ; Kheur, Supriya ; Le, Bach

**Abstract:** Objective To assess the correlation between the diameter of the mandibular lingual vascular canal (MLVC) as determined on CBCT examination to blood flow and arterial diameter as determined by ultrasound Doppler analysis (USG) in dentate and edentulous patients. Methods 20 subjects were equally distributed into two groups based on the status of their dentition. Group 1 included dentate subjects (DE) and Group 2 included edentulous subjects (ED). The subjects from both the groups underwent CBCT scan for the assessment of the diameter of the MLVC. Similarly, USG was done to assess the diameter of the sublingual artery anastomosis and blood flow in the anterior mandible. Data was analysed using Karl Pearson's Correlation coefficient test and Student's unpaired 't' test. Results Irrespective of the status of the dentition and age, a positive correlation was noted between the diameter of foramen on CBCT examination and the diameter of anastomosing artery as studied by the USG ( $r = 0.290$ ). Similarly, a positive correlation was observed between the diameter of foramen on CBCT and the volume of blood entering the mandible ( $r = 0.447$ ). A positive correlation ( $r = 0.138$ ) was observed between the diameter of the anastomosing artery and the volume of blood entering the mandible. Conclusion The anterior mandible has a rich vascular supply independent of age and status of the dentition. The dimensions and location of MVLC could be assessed on a CBCT prior to implant placement so that the operating surgeon has an idea about the vascularity of the region. Further studies with higher sample size should be undertaken to confirm these findings.

DOI: <https://doi.org/10.1016/j.jobcr.2020.11.007>

Posted at the Zurich Open Repository and Archive, University of Zurich

ZORA URL: <https://doi.org/10.5167/uzh-203385>

Journal Article

Accepted Version



The following work is licensed under a Creative Commons: Attribution-NonCommercial-NoDerivatives 4.0 International (CC BY-NC-ND 4.0) License.

Originally published at:

Lakha, Tabrez; Kheur, Mohit; Mühlemann, Sven; Kheur, Supriya; Le, Bach (2021). Ultrasound and CBCT analysis of blood flow and dimensions of the lingual vascular canal: A case control study. *Journal of Oral Biology and Craniofacial Research*, 11(1):40-46.

DOI: <https://doi.org/10.1016/j.jobcr.2020.11.007>

# Journal Pre-proof

Ultrasound and CBCT analysis of blood flow and dimensions of the lingual vascular canal: A case control study

Tabrez Lakha, Mohit Kheur, Sven Mühlemann DrMedDent, Supriya Kheur, Bach Le



PII: S2212-4268(20)30168-8

DOI: <https://doi.org/10.1016/j.jobcr.2020.11.007>

Reference: JOBCR 579

To appear in: *Journal of Oral Biology and Craniofacial Research*

Received Date: 4 August 2020

Revised Date: 24 October 2020

Accepted Date: 6 November 2020

Please cite this article as: Lakha T, Kheur M, DrMedDent Sven.Mü., Kheur S, Le B, Ultrasound and CBCT analysis of blood flow and dimensions of the lingual vascular canal: A case control study, *Journal of Oral Biology and Craniofacial Research* (2020), doi: <https://doi.org/10.1016/j.jobcr.2020.11.007>.

This is a PDF file of an article that has undergone enhancements after acceptance, such as the addition of a cover page and metadata, and formatting for readability, but it is not yet the definitive version of record. This version will undergo additional copyediting, typesetting and review before it is published in its final form, but we are providing this version to give early visibility of the article. Please note that, during the production process, errors may be discovered which could affect the content, and all legal disclaimers that apply to the journal pertain.

© 2020 Published by Elsevier B.V. on behalf of Craniofacial Research Foundation.

## Title page

Title: Ultrasound and CBCT analysis of blood flow and dimensions of the lingual vascular canal: A Case Control study

Running title: Determination of vascularity in the mandible.

Tabrez Lakha MDS<sup>a\*</sup>, Mohit Kheur MDS, PhD<sup>a</sup>, Sven Mühlemann Dr.Med.Dent<sup>b</sup>, Supriya Kheur MDS, PhD<sup>c</sup>, Bach Le DDS, MD, FICD, FACD<sup>d</sup>

Authors:

a) Tabrez Lakha

BDS,MDS, Prosthodontics and Implantology

Senior Lecturer, Department of Prosthodontics and Implantology, M.A.Rangoonwala College of Dental Sciences and Research Center, Pune, India.

Email: tabrezlakha@gmail.com

b) Mohit kheur

BDS, MDS, PhD, Prosthodontics and Implantology

Professor, Department of Prosthodontics and Implantology, M.A.Rangoonwala College of Dental Sciences and Research Center, Pune, India.

Email: mkheur@gmail.com

c) Sven Mühlemann

PD,Dr.med.dent

Senior Lecturer, Clinic of Fixed and Removable Prosthodontics and Dental Material  
Science, Center of Dental Medicine, University of Zurich, Zurich, Switzerland.

Email: [sven.muehlemann@zzm.uzh.ch](mailto:sven.muehlemann@zzm.uzh.ch)

d) Supriya Kheur

Head of the Department, Department of Oral Pathology and Microbiology, D.Y.Patil  
Vidyapeeth, D.Y. Patil Dental College, Pune, India.

Email: [drskheur@gmail.com](mailto:drskheur@gmail.com)

e) Bach Le

Associate Professor, Department of Oral and Maxillofacial Surgery, The Herman Ostrow  
School of Dentistry, University of Southern California, Los Angeles, CA.

Email: [btl@usc.edu](mailto:btl@usc.edu)

Corresponding Author: Dr. Tabrez Lakha, Email: [tabrezlakha@gmail.com](mailto:tabrezlakha@gmail.com)

Mailing address: Department of Prosthodontics and Implantology, M.A. Rangoonwala  
College of Dental Sciences and Research Center, Hidayatullah Road, Azam Campus, Camp,  
Pune-411011.

Tel No: +919766675324

1    Ultrasound and CBCT analysis of blood flow and dimensions of the lingual vascular canal: A

2    Case Control study

3    Abstract:

4    Objective: To assess the correlation between the diameter of the mandibular lingual vascular  
5    canal (MLVC) as determined on CBCT examination to blood flow and arterial diameter as  
6    determined by ultrasound Doppler analysis (USG) in dentate and edentulous patients.

7    Methods: 20 subjects were equally distributed into two groups based on the status of their  
8    dentition. Group 1 included dentate subjects (DE) and Group 2 included edentulous subjects  
9    (ED).The subjects from both the groups underwent CBCT scan for the assesement of the  
10    diameter of the MLVC.Similarly, USG was done to assess the diameter of the sublingual  
11    artery anastomosis and blood flow in the anterior mandible. Data was analysed using Karl  
12    Pearson's Correlation coefficient test and Student's unpaired 't' test.

13    Results: Irrespective of the status of the dentition and age, a positive correlation was noted  
14    between the diameter of foramen on CBCT examination and the diameter of anastomosing  
15    artery as studied by the USG ( $r=0.290$ ).Similarly, a positive correlation was observed  
16    between the diameter of foramen on CBCT and the volume of blood entering the mandible  
17    ( $r=0.447$ ).A positive correlation ( $r = 0.138$ ) was observed between the diameter of the  
18    anastomosing artery and the volume of blood entering the mandible.

19    Conclusion: The anterior mandible has a rich vascular supply independent of age and status  
20    of the dentition.The dimensions and location of MVLC could be assessed on a CBCT prior to  
21    implant placement so that the operating surgeon has an idea about the vascularity of the  
22    region. Further studies with higher sample size should be undertaken to confirm these  
23    findings.

24    **Key words:** midline lingual vascular canal, blood velocity, blood volume, hemmorrhage.

25 Conflict of interest statement: The authors declare no conflict of interest.

26

Journal Pre-proof

## Introduction:

The anterior mandible is considered a favorable site for implant placement with reported success rates of up to 95%.<sup>1</sup> Implant surgeries are routinely performed in this region, specifically for single, two or four implant supported overdentures. The inter- foraminal region of the anterior mandible is also considered as a donor site for harvesting of autogenous bone.

Even though anterior mandible is considered safe for implant placement, the literature reports rare and hemorrhagic episodes encountered in this region during implant placement.<sup>1,2</sup> A thorough review of complications of implant placement in the anterior mandible performed by Kalpidis et al concluded that unnecessary insertion of long implants should be avoided specifically in cases of the atrophic mandible as it can lead to hemorrhage.<sup>3</sup> Similarly a review by Kusum et al presented 21 cases of haemorrhagic episodes in this region, 17 out of 21 cases required emergency treatment due to air-way obstruction.<sup>4</sup>

Hemorrhage in the anterior mandible occurs due to the accidental perforation of the lingual cortex with resultant injury to the sublingual artery.<sup>1,5</sup> The sublingual artery is a branch of the lingual artery, the branches of which supply the floor of the mouth and enter the mandible through the lingual foramen situated in the midline of the mandible.<sup>6</sup>

The contents of the lingual foramen is a focus of controversy and debate. According to Ennis et al, the lingual foramen transmits a branch of the incisive artery to anastomose with the sublingual artery.<sup>7</sup> Another study states that the content of this foramen is a neurovascular bundle formed by filaments of the mylohyoid nerve.<sup>8</sup> McDonnell et al reports, that the content of the lingual foramen is an artery, resulting from an anastomosis of the sublingual branches of the right and left sublingual arteries.<sup>9</sup> These findings were reaffirmed by Rosano et al, who evaluated the blood supply in cadavers and concluded that the anterior mandible

derived its blood supply from anastomosis of sublingual arteries at the entrance of the lingual foramen.<sup>10</sup>

Computed tomography is considered a reliable imaging method that allows visualization of bony canals in which the examined vessels course through the mandibular bone.<sup>11</sup> However, dynamic features of both vascular architecture and blood flow in real time can only be assessed by Doppler ultrasonography.<sup>12</sup>

Several studies report the diameter, frequency and the contents of these lingual foramina or the mandibular lingual vascular canals (MLVC) and the course of the sublingual artery anastomosis.<sup>11-14</sup> To determine the risk of bleeding during implant placement, it is important to assess the volume of blood entering the mandible through the lingual foramen. The blood flow in real time can only be evaluated using Doppler ultrasonography which is not commonly used as a diagnostic aid prior to implant surgeries.

No study in the literature has correlated the volume of blood entering the mandible and the diameter of the sublingual artery anastomosis (as evaluated by Doppler ultrasonography) to the dimensions of the mandibular lingual vascular canal as observed on the CBCT.

This study aims to assess the correlation between the diameter of the mandibular lingual vascular canal (MLVC) as determined on CBCT examination to the blood volume, velocity and arterial diameter as determined by ultrasound Doppler in different age groups.

Hypothesis –Diameter of the lingual foramen studied on CBCT may correlate with diameter of the artery observed on doppler ultrasonography.



74

75 **Material and Methods:**76 **Study Design:**

77 The present study was designed as a case control study and was conducted at the Department  
78 of Prosthodontics and Implantology at M.A.Rangoonwala College of Dental Sciences and  
79 Research Center , Pune. Ethical approval was obtained from the Institutional Review Board  
80 of Maharashtra University of Health Sciences (Adm/7505-A/2016). Informed consent was  
81 obtained from all the patients prior to their enrolment in the study. All procedures were  
82 carried out in accordance with the principles set out in the Helsinki Declaration for human  
83 experimentation.

84

85 *Inclusion and Exclusion Criteria:*

86 Patients presenting for dental treatment in the clinic were enrolled in this study. The selected  
87 patients were either edentulous with over 5 years of edentulism (Group ED, n=10) or dentate  
88 (Group DE, n=10) showing presence of all teeth up to 1<sup>st</sup> mandibular molars. Patients with  
89 any blood or metabolic disorders, such as diabetes and vitamin D deficiency, or with a history  
90 of radiotherapy were excluded from the study.

91

92 *CBCT Examination:*

93 All patients received a limited CBCT PSR9000N (i-CAT, Kavo, Germany). The exposure  
94 conditions were 70–80 kV, 6– 10 mA, 13.3 or 6.7 s. Axial images were transmitted to a  
95 personal computer in the digital imaging and communications in medicine (DICOM) format  
96 and reconstructed into multiplanar reconstruction images using the DICOM viewer. Axial

and coronal sections were evaluated to identify the presence and position of the MLVC. The horizontal diameter of the MLVC (mm) was measured at the entrance to the anterior mandible in the axial section (Fig 1 and Fig 3). The presence of MLVC can also be appreciated in the sagittal section (Fig 2 and Fig 4).

#### Doppler analysis:

For the ultrasound Doppler analysis (HD3000 Unit, ATL, Bothell, WA) of the anterior mandible, the patients were positioned with the head in an overextended position to the posterior. All measurements were performed by an experienced and calibrated radiologist. An 8 to 12 Mhz linear high-resolution superficial transducer with a 60-degree insonation angle was used to evaluate the location of the sublingual arteries and the blood volume. Initially right and left branches of sublingual arteries were identified, and sublingual artery anastomosis was traced following the course of the artery as it entered the mandible as reported by lustig et al.<sup>14</sup> The volume (ml/min) and velocity (cm/s) of blood flow entering the mandible and the diameter (mm) of the anastomosing artery were determined (Fig 5 and Fig 6).

#### Variables:

In this study the primary outcome variables were the diameter of the MLVC and volume of blood entering the mandible. The secondary outcome variable were the velocity of the blood and diameter of the anastomosing artery. The effect confounders such as age was also analysed.

#### Data Evaluation:

Data obtained was compiled on a MS Office Excel Sheet (v 2010, Microsoft Redmond Campus, Redmond, Washington, United States). Data was subjected to statistical analysis using Statistical package for social sciences (SPSS v 21.0, IBM). Student's 't' test was

performed to compare the outcome variables between the groups. Karl Pearson's Correlation coefficient test was performed to analyze the correlation between the diameter of the MLVC and the blood flow measures. For all the statistical tests,  $P < 0.05$  was considered to be statistically significant, keeping  $\alpha$  error at 5% and  $\beta$  error at 20%, thus giving a power to the study as 80%.

This study followed the guidelines established Strobe Statement (<http://www.strobe-statement.org>)

129

130 **Results**

131 The mean age of patients involved in the study was  $61.9 \pm 5$  years in the group ED (6  
 132 females, 4 males) and  $49 \pm 5$  years in the group DE (5 females, 5 males). The presence of  
 133 MLVC was noted in the all the subjects irrespective of the age and status of the dentition.  
 134 Positive correlation was observed between the diameter of the MLVC observed on the CBCT  
 135 and the anastomosing artery irrespective of the groups (Fig 7, Table 1). A statistically  
 136 significant positive correlation was observed between the diameter of the lingual foramen  
 137 observed on the CBCT and the volume and velocity of the blood flow as recorded in the  
 138 doppler ultrasonography (Table 1).

139 On intergroup comparison, a strong positive correlation was noted in the group DE ( $r=0.62$ )  
 140 between the diameter of the MLVC and the volume of blood compared to the group ED (  
 141  $r=0.38$ ) (Table 2 & 3). Similarly, the correlation between the diameter of the MLVC and the  
 142 velocity of the blood flow was stronger in the group DE ( $r= 0.59$ ) compared to the group ED  
 143 ( $r=0.39$ ) (Table 2 & 3). The differences between the group DE and ED were statistically  
 144 insignificant ( $p>0.05$ ). Furthermore, the correlation between the diameter of the  
 145 anastomosing artery as seen on the doppler ultrasonography and the diameter of the MLVC  
 146 was stronger in the DE group ( $r=0.56$ ) compared to the ED group ( $r=0.27$ ).

147

148 The mean diameter of the MLVC was  $0.76 \pm 0.2$  mm (ED group) and  $0.85 \pm 0.1$  mm (DE  
 149 group) and the mean diameter of the anastomosing artery was  $0.88 \pm 0.2$  mm (ED group) and  
 150  $0.82 \pm 0.2$  mm (DE group). The velocity and volume of blood was greater in the DE group  
 151 ( $15.1$  cm/sec and  $8.90$  ml/min) as compared to the ED group ( $13.8$  cm/sec &  $8.3$  ml/min). No

152 statistical significant difference was noted for these parameters between the DE and ED  
153 groups ( $P>0.05$ ) (Table 4, Fig 8).

154

Journal Pre-proof

155

156 **Discussion:**

157 The purpose of the study was to assess the correlation between the diameter of the MLVC as  
 158 measured on the CBCT to the blood flow entering the mandible as analysed in Doppler  
 159 ultrasonography in dentate and edentulous patients.

160 The present clinical study demonstrated that in edentulous patients the correlation between  
 161 the diameter of the MLVC and the blood flow is weak, whereas these correlations are  
 162 stronger in dentate patients. Therefore, the null hypothesis was accepted.

163 The edentulous mandible with sufficient bone is classified as a 'Straightforward' condition  
 164 for implant placement by ITI treatment guidelines (SAC classification). Tomljenovic et al in  
 165 a recent systematic review reported 27 cases in which implant surgery was associated with a  
 166 severe bleeding. Interestingly more than 2 out of 3 such cases were reported in the anterior  
 167 mandible<sup>15</sup>. The anatomy of the anterior mandible seems to play a crucial role in the cause of  
 168 these incidents. Perforation of the lingual artery during implant placement can lead  
 169 hemorrhagic incidents. Even when the lingual cortical plate is not perforated, the sublingual  
 170 artery running within the bone may be injured during implant placement<sup>15,16</sup>. This  
 171 complication can lead to the formation of a large hematoma in the floor of the mouth which  
 172 in turn can result in airway obstruction<sup>16,17</sup>.

173 *Presence of MLVC:*

174 The presence of the lingual vascular canal (MLVC) and the vascularity of the interforamina  
 175 region have been assessed in the literature<sup>14</sup>. Kilic et al evaluated 200 CBCT scans for the  
 176 presence of mandibular lingual vascular canal (MLVC) and reported that the typical location  
 177 of this canal was the midline region of the mandible<sup>13</sup>. Similarly, Longoni et al reported that a  
 178 single midline vascular canal is consistently present in the anterior mandible and a CT

examination should be performed prior implant surgery to avoid the risk of hemorrhage during implant surgery<sup>16</sup>. Mc Donnel et al evaluated dry specimens of 314 mandibles and noted that the lingual foramen in the mandibular midline was a consistent finding, being present in over 99 % of the dried specimens examined<sup>18</sup>. A recent retrospective study analysed 460 CT scans and concluded that the lingual foramen in the anterior mandible is a consistent finding irrespective of the age and gender of the patient.<sup>19</sup> Similarly, in this study, a single midline mandibular vascular canal was observed in all the samples analyzed.

#### *Dimensions of MLVC:*

To determine the risk of bleeding, it is important to analyze the vascularity of the anterior mandible. Doppler ultrasonography is a reliable method of assessing risk factors associated with vascularity as it measures blood flow in real time. Lustig et al studied the diameter of the sublingual artery anastomosis and volume of blood entering the mandible in 20 healthy volunteers. It was observed that the diameter of the sublingual artery ranged from 0.18-1.8mm, whereas the blood volume ranged from 0.7-3.7ml/min<sup>18</sup>. The results of the present study are not in agreement with the above . In the present study the blood volume ranged between 2.8 and 17 ml/min in edentulous patients and 3.6 and 13.2 ml/min in the dentate patients (Table 1). This variation could be due to the different age groups and populations of the subjects analyzed. Similarly, it was observed that the diameter of the MLVC as studied by CBCT ranged from 0.7-1 mm in the control group, and between 0.5 – 1 mm in the group ED (Table 1). A similar range of MLVC was noted by Babiuc et al and Gahleitner et al <sup>20, 21</sup>.

#### *Assessment of correlation between blood volume and MLVC :*

No study in the literature has correlated the volume of blood entering the mandible and the diameter of the sublingual artery anastomosis (as evaluated during Doppler ultrasonography) to the dimensions of the MLVC as observed on the CBCT. In this study, overall a statistically

significant positive correlation was noted between the diameter of the MLVC and the blood volume and blood velocity. However on intergroup comparison, a stronger positive correlation was observed in dentate patients as compared to edentulous patients (Table 2 and 3). These findings indicate that in dentate patients the amount of blood flow correlated better with the diameter of the MLVC (Table 2). However, there was no statistically significant difference noted between the diameter of the MLVC and the blood flow in dentate and edentulous subjects (Table 2 and 3) .

Similarly, a positive correlation was noted between the diameter of the foramen as observed on the CBCT and the volume of blood entering the lingual foramen (Table 2 and 3).

Although Doppler ultrasonography helps in determining the blood volume in real time, from this study, it was observed that CBCT can serve as a fairly accurate guide for determining the dimension of the artery entering the mandible along with the blood volume. As CBCT is commonly used for planning implant surgeries, it can, therefore, be inferred that clinicians should note the diameter of the foramen on the CBCT as it can predict the diameter of artery along with its blood flow into the anterior mandible.

#### *Correlation of Blood volume and age:*

Several reports have been published analyzing the correlation between age changes and vascularity of the mandible. Ethunandhan et al analyzed central blood flow of the mandible using Doppler sonography in age groups ranging from 20-60 years. The variables analyzed in this study were the patency of the artery, the velocity of blood flow, pulsatility index. The authors reported that the velocity, flow, and pulsatility of the artery decreases with increasing age<sup>21</sup>.

Similarly, in a study by Eiseman et al, ultrasound measurement of arterial supply to the mandible was performed in patients of different age groups. In this study, a strong sublingual



artery pulsation was noted in all the individuals belonging to the age group of <65 years. However, only 65% of subjects showed strong pulsation signals in the age group of >65 years. This study reported an age-related decrease in blood supply<sup>22</sup>. The results of the current study are contradictory to the results of the above-mentioned studies. In the present study, no statistically significant differences in blood volume was noted between the group ED and group DE (Table 2 and 3).

Pogrel et al studied the patency of the inferior alveolar artery by performing an arteriographic assessment in the edentulous mandible. They observed that there was no significant difference in the patency of the artery in edentulous and dentate individuals<sup>24</sup>. Haesman et al analyzed the patency of the inferior alveolar artery in varied age groups and observed that the patency of the artery was unaffected by age<sup>25</sup>.

In the present study MLVC was a consistent finding in all the patients irrespective of the age and the status of the dentition. Therefore, careful evaluation of the lingual vascular canal should be done, prior to implant surgery in the midline region of the anterior mandible irrespective of the age group. It is important for clinicians to locate the lingual vascular canal and measure its diameter, specifically when planning implants in the anterior mandible. The authors strongly suggest that, prior to implant surgery clinicians should measure the distance between the lingual foramen and the alveolar ridge. In cases of immediate implant placement, a clinician should be cautious as the implants are placed deeper than the natural socket and this may encroach upon the lingual foramen<sup>26</sup>. Surgery in the anterior mandible must always be done with extra caution as the chances of haemorrhage are high due to anastomoses of blood vessels from incisive and mandibular canals<sup>26</sup>. Furthermore, understanding the course of these canals may help clinicians assess the spread of tumours in the lingual cortex region<sup>27</sup>.

251

252 The limitation of this study is the small sample size. Studies evaluating different locations of  
253 the lingual foramen (medial and lateral) in different age groups with larger sample size  
254 should be undertaken in the future. The results of the present study should be carefully  
255 interpreted as correlation does not necessarily mean causation and hence studies with higher  
256 sample size should be performed.

257

258

259 **Conclusion:**

260 This study reaffirms that the MLVC is a consistent finding in the anterior mandible and has a  
261 rich vascular supply independent of age and status of the dentition.

262 Implant length should be selected carefully in the anterior mandible as perforation of the  
263 lingual foramen may lead to haemorrhage during the surgery. Pre-operative CBCT scans are  
264 recommended prior to implant placement in the anterior mandible to detect the presence,  
265 position, size of the lingual vascular canal) in the median region of the mandible. Clinicians  
266 should be aware of these anatomic structures and their possible implications. Studies  
267 evaluating the course and communications of the lingual foramen in the anterior mandible  
268 should be performed in the future.

269

270 Conflict of interest:

271 The authors report no conflict of interest

272 Financial Support:

273 None

274 Acknowledgement:

275 None

276 Abbreviations:

277 CBCT: Cone Beam Computed Tomography

278 MLVC: Mandibular Lingual Vascular Canal

279 USG: Ultra Sonography

280

281

282 **References:**

- 283 1. Woo BM, Al-Bustani S, Ueeck BA. Floor of mouth haemorrhage and life-threatening  
284 airway obstruction during immediate implant placement in the anterior mandible. *Int*  
285 *J Oral Maxillofac Implants*. 2006;35(10):961-964.
- 286 2. Mordenfeld A, Andersson L, Bergstrom B. Hemorrhage in the floor of the mouth  
287 during implant placement in the edentulous mandible: a case report. *Int*  
288 *J Oral Maxillofac Implants*. 1997;12(4):558–561.
- 289 3. Kalpidis CD, Setayesh RM. Hemorrhaging associated with endosseous implant  
290 placement in the anterior mandible: a review of the literature. *J Periodontol*.  
291 2004;75(5):631–645.
- 292 4. Kusum CK, Mody PV, Indrajeet DN, Rao SK, Wankhade BG. Interforaminal  
293 hemorrhage during anterior mandibular implant placement: An overview. *Dental*  
294 *research journal*. 2015;12(4):291
- 295 5. Kalpidis C, Konstantinidis A. Critical hemorrhage in the floor of the mouth during  
296 implant placement in the first mandibular premolar position: a case report. *Implant*  
297 *Dent*. 2005;14(2):117–124.
- 298 6. Tepper G, Hofschneider UB, Gahleitner A, Ulm C. Computed tomographic diagnosis  
299 and localization of bone canals in the mandibular interforaminal region for prevention  
300 of bleeding complications during implant surgery. *Int J Oral Maxillofac Implants*.  
301 2001;16(1):68-72.
- 302 7. Ennis LRM. Roentgenographic variation of the maxillary sinus and the nutrient canals  
303 of the maxilla and the mandible. *Int J Orthod Oral Surg*. 1937;23(2):173–193.
- 304 8. Sutton RN. The practical significance of mandibular accessory foramina. *Aust Dent J*.  
305 1974;19(3):167-173.

- 306 9. McDonnell D, Reza Nouri M, Todd M. The mandibular lingual foramen: a consistent  
307 arterial foramen in the middle of the mandible. *J Anat.* 1994;184(2):363-369.
- 308 10. Rosano G, Taschieri S, Gaudy JF, Testori T, Del Fabbro M. Anatomic assessment of  
309 the anterior mandible and relative hemorrhage risk in implant dentistry: a cadaveric  
310 study. *Clin Oral Impl Res.* 2009;20(8):791-795.
- 311 11. Tepper G, Hofschneider UB, Gahleitner A, Ulm C. Computed tomographic diagnosis  
312 and localization of bone canals in the mandibular interforaminal region for prevention  
313 of bleeding complications during implant surgery. *Int J Oral Maxillofac Implants.*  
314 2001;16(1):68–72.
- 315 12. Bavitz JB, Harn SD, Homze EJ. Arterial supply to the floor of the mouth and lingual  
316 gingiva. *Oral Surg Oral Med Oral Pathol.* 1994;77(3): 232–235.
- 317 13. Kilic E, Doganay S, Ulu M, Celebi N, Yikilmaz A, Alkan A. Determination of lingual  
318 vascular canals in the interforaminal region before implant surgery to prevent life  
319 threatening bleeding complications. *Clin Oral Impl Res.* 2014;25(2):e90–e93.
- 320 14. Lustig JP, London D, Dor BL, Yanko R. Ultrasound identification and quantitative  
321 measurement of blood supply to the anterior mandible. *Oral Surg Oral Med Oral*  
322 *Pathol Oral Radiol Endod.* 2003;96(5):625–629.
- 323 15. Tomljenovic B, Herrmann S, Filippi A, Keuhl S. Life threatening hemorrhage  
324 associated with dental implant surgery: a review of the literature. *Clin Oral Impl Res.*  
325 2016;27(9):1079–1084.
- 326 16. Longoni S, Sartori M, Braun M, Bravetti P, Lapi A, Baldoni M, Tredici G. Lingual  
327 vascular canals of the mandible: the risk of bleeding complications during implant  
328 procedures. *Implant Dent.* 2007;16(2):131-138.
- 329 17. Jo JH, Kim SG, Oh JS. Hemorrhage related to implant placement in the anterior  
330 mandible. *Implant Dent.* 2011;20(3):e33-37.

18. McDonnell D, Nouri MR, Todd ME. The mandibular lingual foramen: a consistent arterial foramen in the middle of the mandible. *J Anat.* 1994;184(2):363.
19. Trost M, Mundt T, Biffar R, Heinemann F. The lingual foramina, a potential risk in oral surgery. A retrospective analysis of location and anatomic variability. *Annals of Anatomy-Anatomischer Anzeiger.* 2020;27:151515.
20. Babiuc I, Tarlungeanu I, Pauna M. Cone beam computed tomography observations of the lingual foramina and their bony canals in the median region of the mandible. *Rom J Morphol Embryol.* 2011;52(3):827-829.
21. Gahleitner A, Hofschneider U, Tepper G, Pretterklieber M, Schick S, Zauza K, Watzek G. Lingual Vascular Canals of the Mandible: Evaluation with Dental CT. *Radiology.* 2001;220(1):186-189.
22. Ethunandan M, Birch AA, Evans BT, Goddard JR. Doppler sonography for the assessment of central mandibular blood flow. *Br J Oral Maxillofac Surg.* 2000;38(4):294-298.
23. Eiseman B, Johnson LR, Coll JR. Ultrasound measurement of mandibular arterial blood supply: Techniques for defining ischemia in the pathogenesis of alveolar ridge atrophy and tooth loss in the elderly?. *J Oral Maxillofac Surg.* 2005;63(1):28-35.
24. Pogrel MA, Dodson T, Tom W. Arteriographic assessment of patency of the inferior alveolar artery and its relevance to alveolar atrophy. *J Oral Maxillofac Surg.* 1987;45(9):767-769.
25. Heasman PA, Adamson J. An investigation of possible age-related changes in the inferior alveolar artery in man. *Br J Oral Maxillofac Surg.* 1987;25(5):406-409.

26. He P, Truong MK, Adeeb N, Tubbs RS, Iwanaga J. Clinical anatomy and surgical significance of the lingual foramina and their canals. *Clinical Anatomy*. 2017;30(2):194-204.

27. Trikeriotis D, Paravalou E, Diamantopoulos P, Nikolaou D. Anterior mandible canal communications: a potential portal of entry for tumour spread. *Dentomaxillofacial radiology*. 2008;37(3):125-129.

#### **Figure Legends:**

Figure 1: Axial section of CBCT depicting presence of MLVC of greater diameter

Figure 2: Sagittal section of CBCT depicting presence of MLVC of greater diameter

Figure 3: Axial section of CBCT depicting presence of MLVC of lesser diameter

Figure 4: Sagittal section of CBCT depicting presence of MLVC of lesser diameter

Figure 5: Determination of blood flow on USG in a patient having high velocity of blood flow.

Figure 6: Determination of blood flow on USG in a patient having low velocity of blood flow.

Figure 7 : Correlations between the diameter of the MLVC (observed on CBCT) and the diameter of the artery (observed in USG) irrespective of Dentate and Edentulous group

Figure 8: Intergroup Comparison of diameter of MLVC, Anastomosing artery, Blood volume and velocity

#### **Table Legends:**



376 Table 1: Bivariate Correlations irrespective of Dentate and Edentulous group

377 Table 2: Bivariate correlation in Dentate group

378 Table 3: Bivariate correlation in Edentulous patients

379 Table 4: Inter-group Comparison of variables using t test

380

381

382

383

384

385 **Tables:**

386 Table 1: Bivariate Correlations irrespective of Dentate and Edentulous group

Parameter	N=20	Diameter of the artery	Velocity	Volume
Diameter of MLVC	Pearson Correlation	.290	.447*	.447*
	Sig. (2-tailed)	.215	.048	.048
	N	20	20	20
Volume Doppler	Pearson Correlation	.138	.994**	1
	Sig. (2-tailed)	.563	.000	NA
	N	20	20	20
Velocity Doppler	Pearson Correlation	.137	1	.994**
	Sig. (2-tailed)	.566		.000
	N	20	20	20
Diameter of the artery	Pearson Correlation	1	.137	.138
	Sig. (2-tailed)		.566	.563
	N	20	20	20

387 \* = statistically significant difference ( $P > 0.05$ ), N = number of subjects

388

389 Table 2: Bivariate correlation in Dentate group

390

	N=10	Diameter of the artery	Velocity	Volume	Diameter of MLVC
Diameter of MLVC	Pearson Correlation	0.563	0.590	0.616	1
	Sig. (2-tailed)	0.09	0.07	0.06	NA
	N	10	10	10	10
Volume Doppler	Pearson Correlation	0.16	0.98**	1	0.62
	Sig. (2-tailed)	0.65	0.000	NA	0.06
	N	10	10	10	10
Velocity Doppler	Pearson Correlation	0.18	1	0.98**	0.59
	Sig. (2-tailed)	0.63	NA	.000	0.07
	N	10	10	10	10
Diameter of the artery	Pearson Correlation	1	0.18	0.163	0.56
	Sig. (2-tailed)	NA	0.63	0.65	0.09
	N	10	10	10	10

391 \*\*= Statistically significant difference, Na= Not Applicable, N= number of subjects

392

393 Table 3: Bivariate correlation in Edentulous patients

	N=10	Diameter of the artery	Velocity	Volume	Diameter of MLVC
Diameter of MLVC	Pearson Correlation	0.27	0.39	0.38	NA
	Sig. (2-tailed)	0.44	0.27	0.28	NA
	N	10	10	10	10
Volume Doppler	Pearson Correlation	0.15	1.00**	1	0.38
	Sig. (2-tailed)	0.68	0.000	NA	0.28
	N	10	10	10	10
Velocity Doppler	Pearson Correlation	0.15	1	1.00**	0.39
	Sig. (2-tailed)	0.68	NAS	0.00	0.27
	N	10	10	10	10
Diameter of the artery	Pearson Correlation	NA	0.15	0.15	0.27
	Sig. (2-tailed)	NA	0.68	0.68	0.44
	N	10	10	10	10

394 \*\*=Statistically significant difference, Na= Not applicable, N= number of subjects

395

396 T

Parameter	Groups	N	Mean	Std. Deviation	Std. Error Mean	P value of t test
Diameter of MLVC on CBCT (mm)	ED	10	0.76	0.20	0.62	0.194#
	DE	10	0.85	0.11	0.34	
Diameter of the anastomosing artery (mm)	ED	10	0.88	0.18	0.59	0.480#
	DE	10	0.82	0.19	0.59	
Velocity of blood (cm/s)	ED	10	13.79	7.89	2.50	0.666#
	DE	10	15.10	5.32	1.68	
Volume (ml/min)	ED	10	8.26	4.74	1.50	0.731#
	DE	10	8.90	3.29	1.04	

able 4:

Inter-

group

Comp

arison

of

variabl

es

using t

test

411

412

413

414

415

416

417

418

419 # = non-significant difference ( $P>0.05$ ), N= number of subjects

420

421

422

Journal Pre-proof

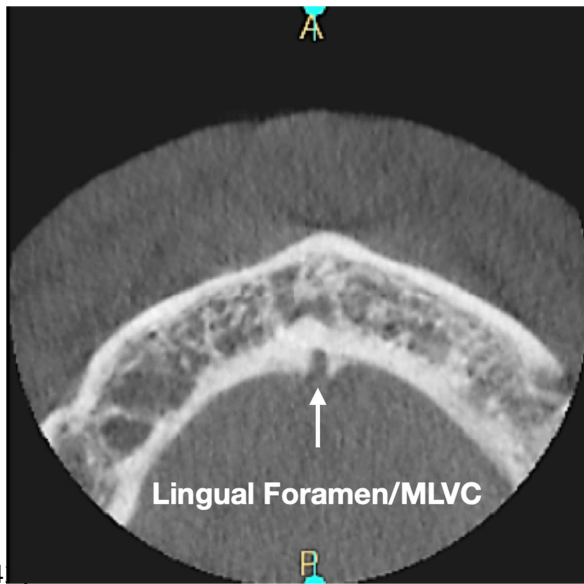

424 Figure 1: Axial section of CBCT depicting presence of MLVC of greater diameter



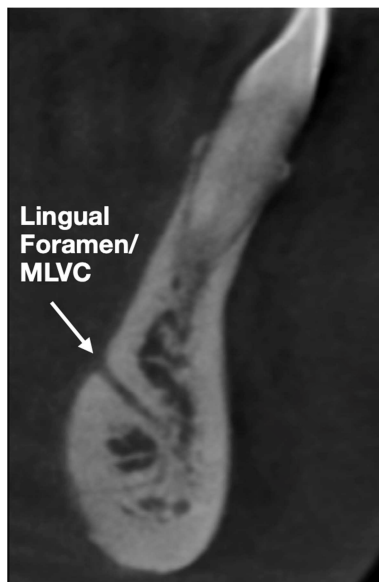

425  
426 Figure 2: Sagittal section of CBCT depicting presence of MLVC of greater diameter

427



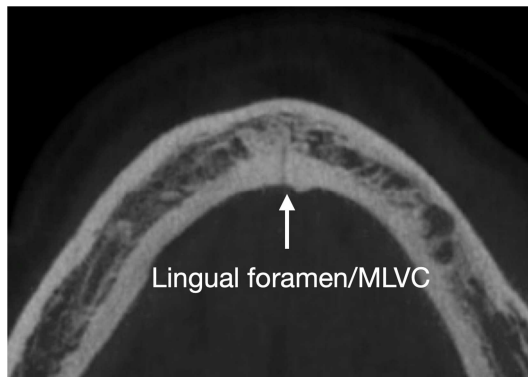

428

429 Figure 3: Axial section of CBCT depicting presence of MLVC of lesser diameter



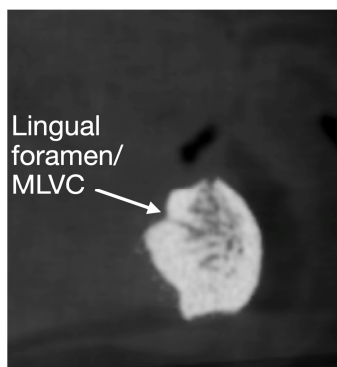

430

431 Figure 4: Sagittal section of CBCT depicting presence of MLVC of lesser diameter

432



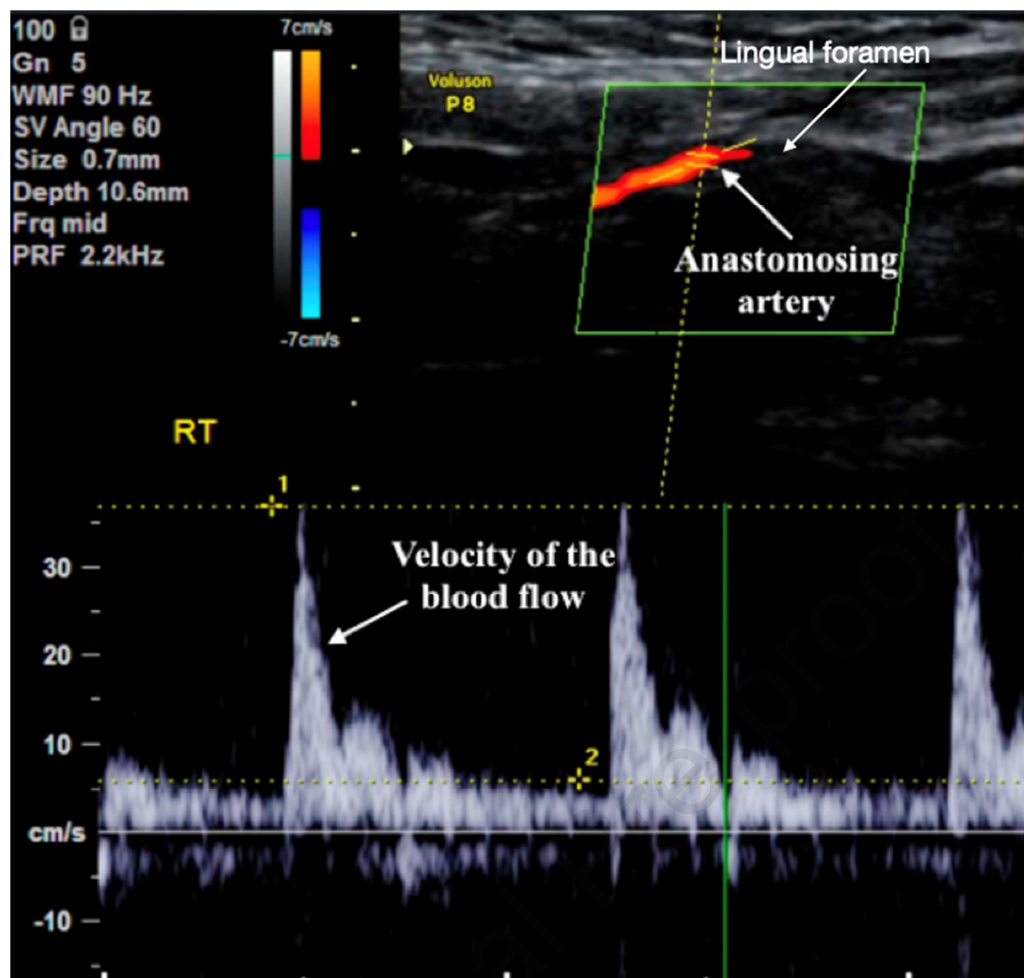

Figure 5: Determination of blood flow on USG in a patient having high velocity of blood flow.

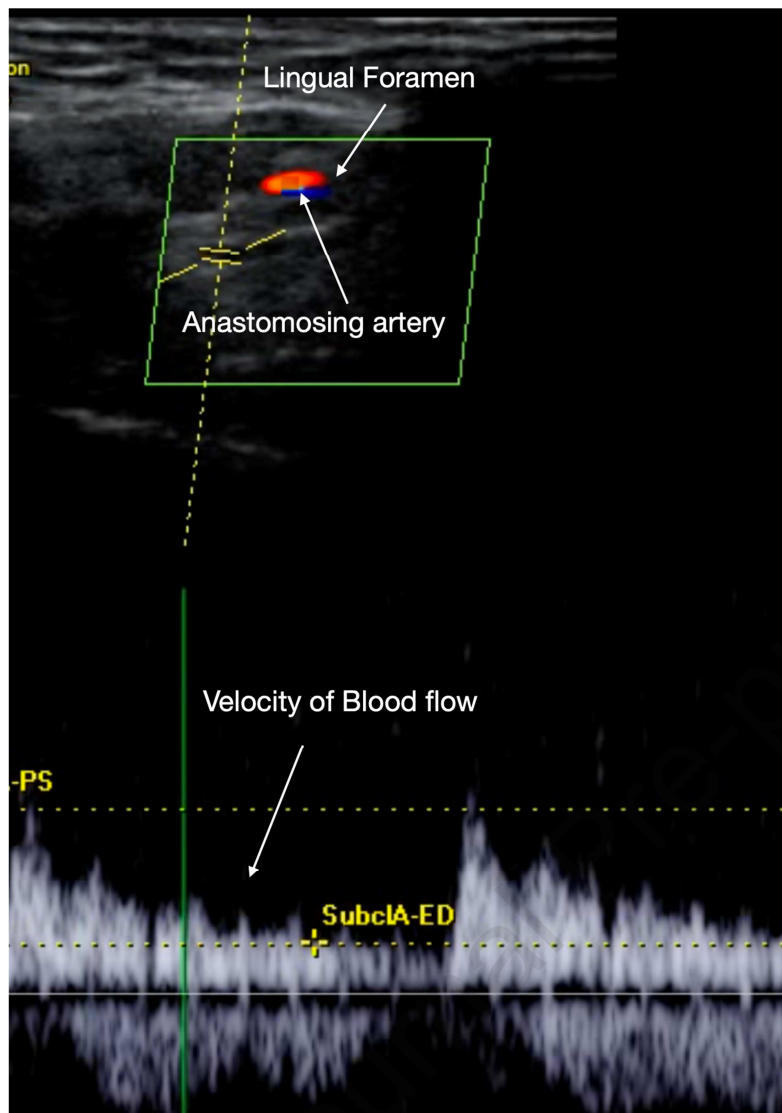

Figure 6: Determination of blood flow on USG in a patient having low velocity of blood flow.

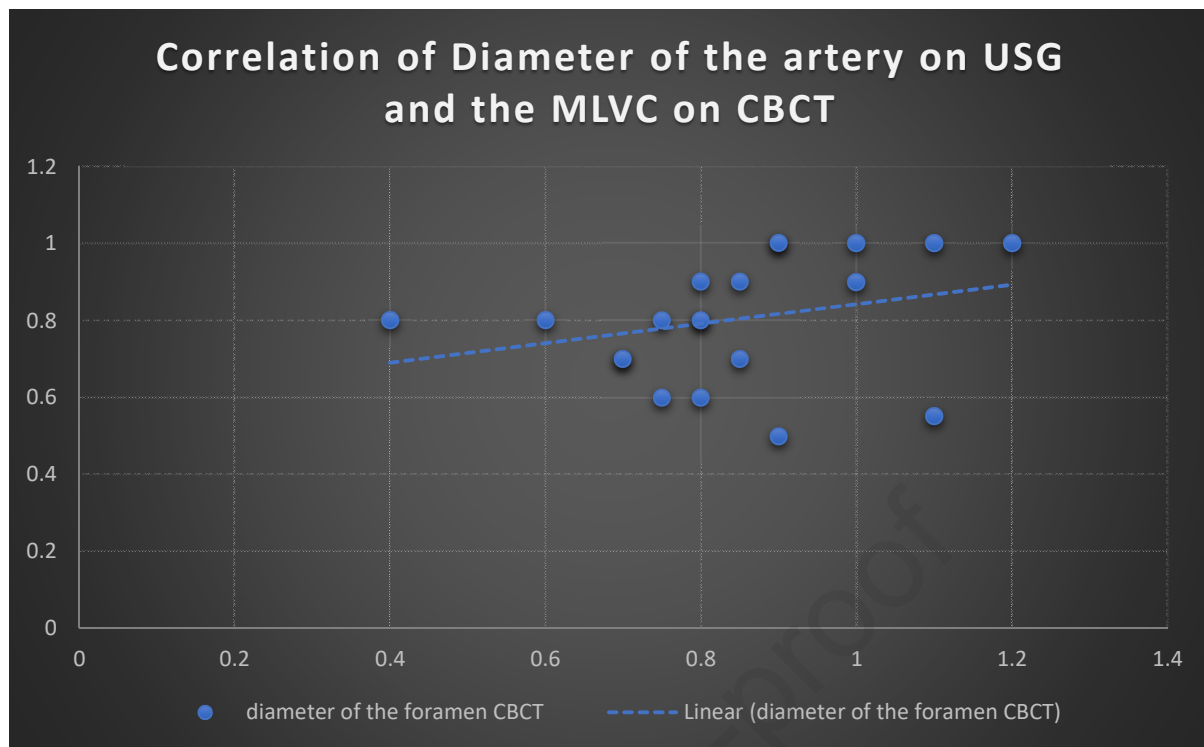

Figure 7 : Correlations between the diameter of the MLVC (observed on CBCT) and the diameter of the artery (observed in USG) irrespective of Dentate and Edentulous group

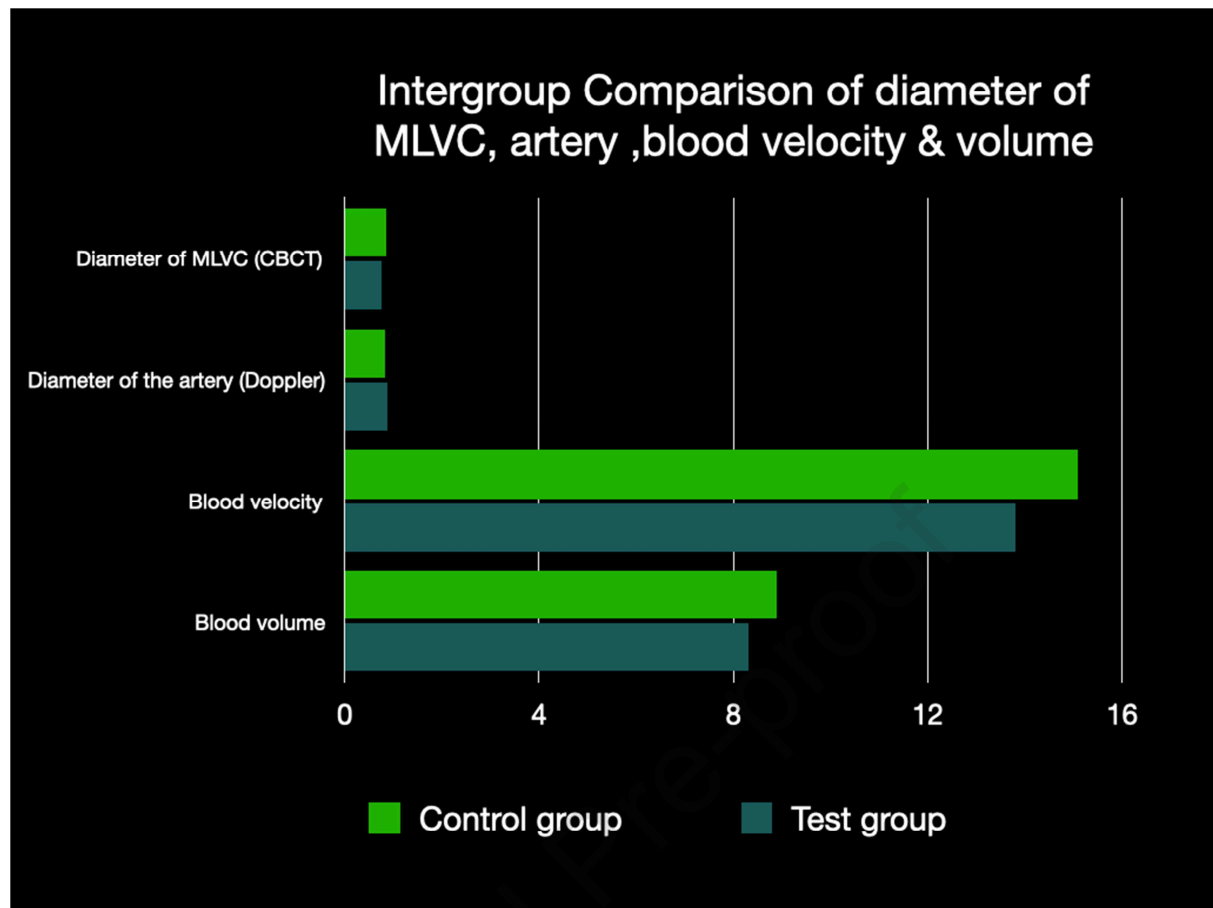

Figure 8: Intergroup Comparison of diameter of MLVC, Anastomosing artery, Blood volume and velocity