



**University of
Zurich**^{UZH}

**Zurich Open Repository and
Archive**

University of Zurich
University Library
Strickhofstrasse 39
CH-8057 Zurich
www.zora.uzh.ch

Year: 2021

Myoepithelial Carcinoma of Soft Tissue With an EWSR1-KLF15 Gene Fusion in an Infant

Bodis, Sandor ; Kroiss, Sabine ; Tchinda, Joëlle ; Fritz, Christine ; Wagner, Ulrich ; Bode, Peter Karl

Abstract: Overall, neonatal cancer is uncommon. Because of its rarity and heterogeneity, diagnosis can be challenging. We report a unique case of a myoepithelial carcinoma in a 7 week old girl. Molecular diagnostic workup revealed a EWSR1-KLF15 gene fusion which was previously described in only six cases of myoepithelial tumors so far. All cases occurred in children and adolescents. To our knowledge, this is the first report of a congenital EWSR1-KLF15 fusion positive myoepithelial tumor in an infant.

DOI: <https://doi.org/10.1177/1093526621999020>

Posted at the Zurich Open Repository and Archive, University of Zurich

ZORA URL: <https://doi.org/10.5167/uzh-205579>

Journal Article

Published Version



The following work is licensed under a Creative Commons: Attribution-NonCommercial 4.0 International (CC BY-NC 4.0) License.

Originally published at:

Bodis, Sandor; Kroiss, Sabine; Tchinda, Joëlle; Fritz, Christine; Wagner, Ulrich; Bode, Peter Karl (2021). Myoepithelial Carcinoma of Soft Tissue With an EWSR1-KLF15 Gene Fusion in an Infant. *Pediatric and Developmental Pathology*, 24(4):371-377.

DOI: <https://doi.org/10.1177/1093526621999020>

Myoepithelial Carcinoma of Soft Tissue With an *EWSR1-KLF15* Gene Fusion in an Infant

Sandor Bodis¹, Sabine Kroiss², Joëlle Tchinda², Christine Fritz¹, Ulrich Wagner¹, and Peter Karl Bode¹ 

Pediatric and Developmental Pathology
2021, Vol. 24(4) 371–377
© 2021, Society for Pediatric Pathology
All rights reserved



Article reuse guidelines:
sagepub.com/journals-permissions
DOI: 10.1177/1093526621999020
journals.sagepub.com/home/pdp



Abstract

Overall, neonatal cancer is uncommon. Because of its rarity and heterogeneity, diagnosis can be challenging. We report a unique case of a myoepithelial carcinoma in a 7 week old girl. Molecular diagnostic workup revealed a *EWSR1-KLF15* gene fusion which was previously described in only six cases of myoepithelial tumors so far. All cases occurred in children and adolescents. To our knowledge, this is the first report of a congenital *EWSR1-KLF15* fusion positive myoepithelial tumor in an infant.

Keywords

myoepithelial tumor soft tissue, *EWSR1*, *KLF15*, pediatric tumor, neonatal cancer

Introduction

Cancer in newborns and infants is very rare and accounts for about 2% of all childhood cancers. Approximately one in 12 500 to 27 500 live births is affected. Compared to cancer in later childhood, neonatal cancer differs in incidence, histological subtypes, clinical behavior, anatomical site and therapy.¹ The most common congenital tumors are teratoma and neuroblastoma, though other tumor types such as soft tissue sarcomas, leukemia, kidney and brain tumors may also occur. Soft tissue tumors comprise 8–10% of neonatal tumors. Malignant soft tissue tumors in this age group are mostly rhabdomyosarcoma, infantile fibrosarcoma, rhabdoid tumors and others, some of them associated with characteristic genetic alterations.² Due to the rarity, the broad spectrum of subtypes and often limited availability of biopsy material, pathological diagnostics can be a challenge.³ We report a female infant with an intramuscular myoepithelial carcinoma of the right shoulder in which an *EWSR1-KLF15* gene fusion was detected.

been growing rapidly since birth. Diagnostic imaging including sonography and MRI revealed an extramuscular tumor of 25 mm diameter, which was localized anterior of the coracoid process and below the pectoralis major. The lesion was characterized by contrast enhancement and was not clearly demarcated. Core-needle biopsy showed a heterogeneous, partially necrotic tumor with a solid and trabecular growth pattern composed of epithelioid cells exhibiting nuclear atypia (Figure 1). Neuroblastoma, rhabdomyosarcoma and infantile fibrosarcoma could be ruled out by immunohistochemistry and FISH for *ETV6* rearrangement. INI1 expression was retained. CD99 showed a heterogeneous expression pattern. Due to foci of extracellular matrix (Figure 1 (C)) and co-expression of cytokeratin (AE1/AE3), S100

Case Report

Clinical History

A 7-week-old, female baby presented with an indolent palpable mass ventral to the right shoulder, which had

¹Department of Pathology and Molecular Pathology, University Hospital Zurich, Zurich, Switzerland

²Department of Oncology, University Children's Hospital Zurich, Zurich, Switzerland

Corresponding Author:

Peter Karl Bode, Department of Pathology and Molecular Pathology, University Hospital Zurich, Schmelzbergstrasse 12, 8091 Zurich, Switzerland.

Email: peterkarl.bode@usz.ch

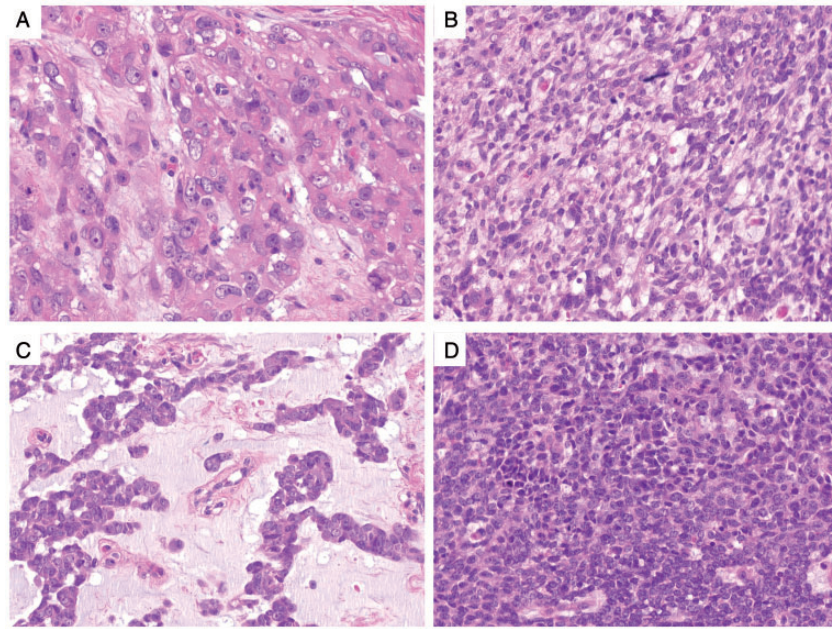

Figure 1. Histologic components of the MET. A, Epithelioid cells with nuclear atypia and discernible nucleoli. B, Ovoid to spindle cell morphology. C, Cords of epithelioid cells embedded in a myxoid stroma. D, Dense population of small blue round cells.

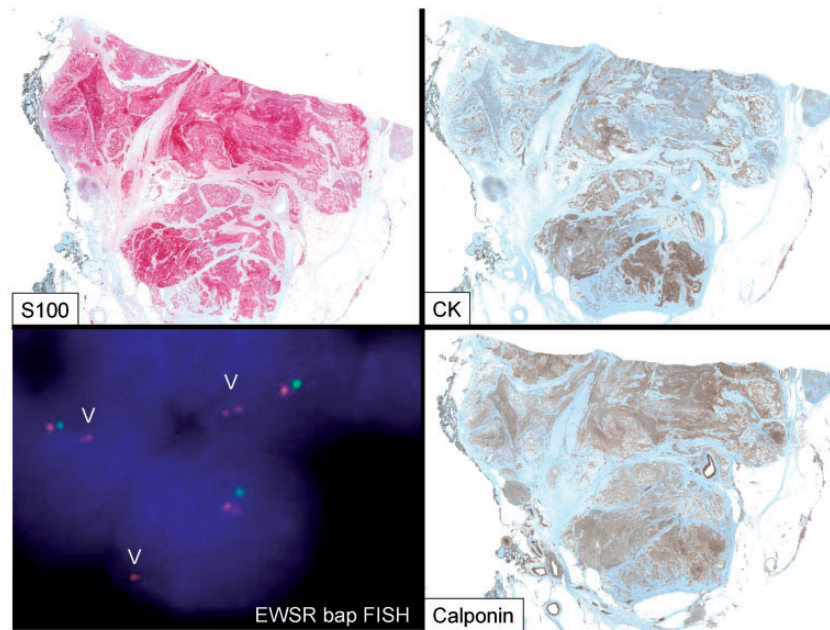

Figure 2. Immunophenotype: Strong S-100 expression. Heterogenous cytokeratin (AE1/AE3) expression. Homogenous Calponin expression. EWSR1 break apart FISH showing an abnormal finding with loss of one 3'EWSR1 signal.

and calponin (Figure 2), a myoepithelial tumor was suspected. FISH with an EWSR1 Breakapart probe showed an abnormal finding with loss of one 3'EWSR1 signal in >80% of cells (Figure 2). NGS based molecular workup (Archer FusionPlex Sarcoma Panel) revealed an *EWSR1-KLF15* gene fusion (Figure 3). Necrotic foci, a high

proliferation rate (50% in a mib1 staining) and nuclear atypia were worrisome for a malignant behavior. Therefore, the diagnosis of a myoepithelial carcinoma (malignant myoepithelial tumor) was established. Staging showed no evidence of metastases. Neoadjuvant chemotherapy was initiated according to the protocol

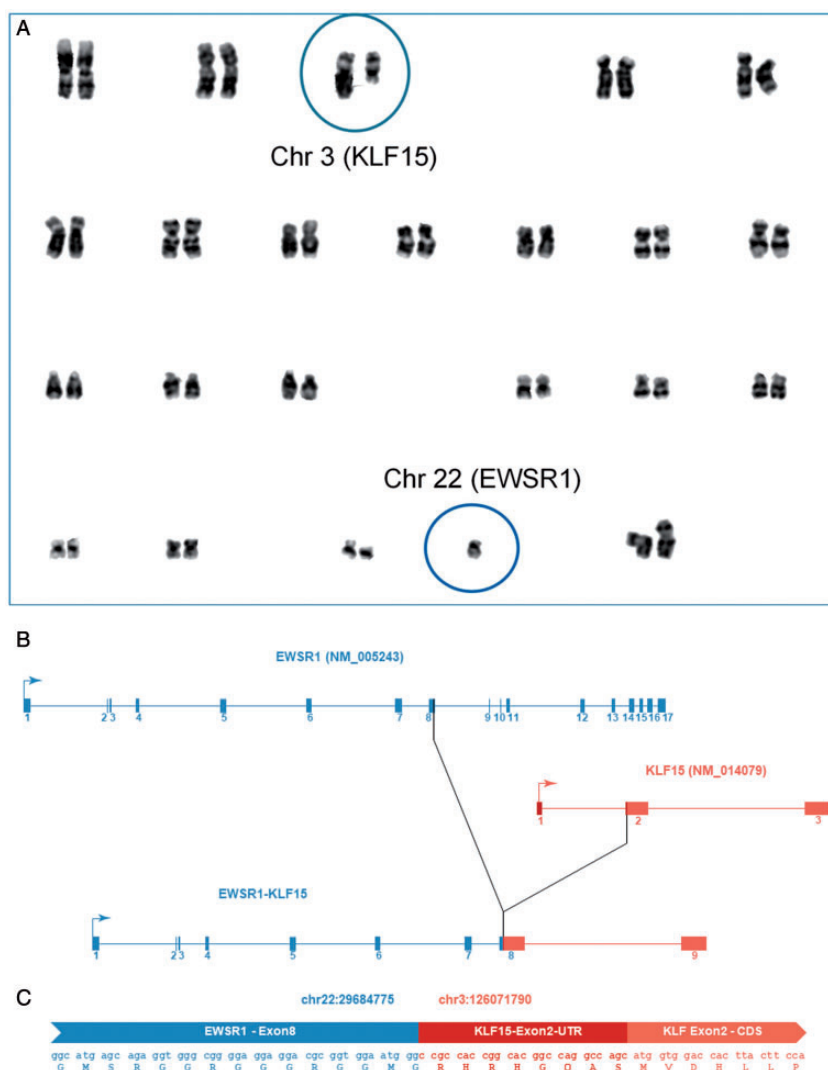

Figure 3. A, Karyogram representing the 10 metaphases analyzed that contained an unbalanced translocation between chromosome 3 and 22 leading to loss of 3q and partial loss of 22q. The karyotype was described as 45,XX,der(3)(3pter→3q11.2::22q11.1→22q11.1::22q12.2), -22[10]. The circled chromosome 3 shows the normal copy on the left and the derivative chromosome on the right. The circled chromosome 22 shows the normal copy. B, Intron-exon structures of the EWSR1 and KLF15-transcripts as well as of the EWSR1-KLF15 fusion transcript described in the text. Boxes with numbers represent exons, lines represent introns and arrows indicate the direction of transcription. C, The sequence of a sample read containing the EWSR1-KLF15-fusion is displayed along with the in-silico translated amino acid sequence. The part of the read that originated from Exon 8 of EWSR1 is coloured blue. The part of the read that originated from Exon 2 of KLF15 is coloured red. The 5'-untranslated region (UTR) of KLF15 is coloured dark red, whereas the coding sequence (CDS) of KLF15 appears light red. The fusion is in-frame.

proposed in the TREP project: ifosfamide, cisplatin, and etoposide (ICpE) for 4 cycles.⁴ Following chemotherapy, the patient underwent tumor resection (Figure 4). Histology showed a completely viable tumor without response to therapy. Adjuvant chemotherapy was switched to 3 cycles of Ifosfamid, Vincristin and Etoposide. Nine months after chemotherapy a local relapse cranial of the scar occurred. The lesion was resected again. Histopathology confirmed relapse of a 8mm tumor, which was completely resected with 6–22mm safety margins. The karyotype confirmed the

previous molecular findings of an *EWSR1-KLF15* gene fusion (Figure 3). Surgery was followed by proton therapy with 59.4 Gy(RBE). The girl is currently disease-free two years after therapy.

Discussion

Myoepithelial tumors (MET) are rare in neonates and infants. In the largest case series of 29 pediatric MET, only four occurred in children younger than one year.⁵ Approximately 20% arise in the pediatric population,

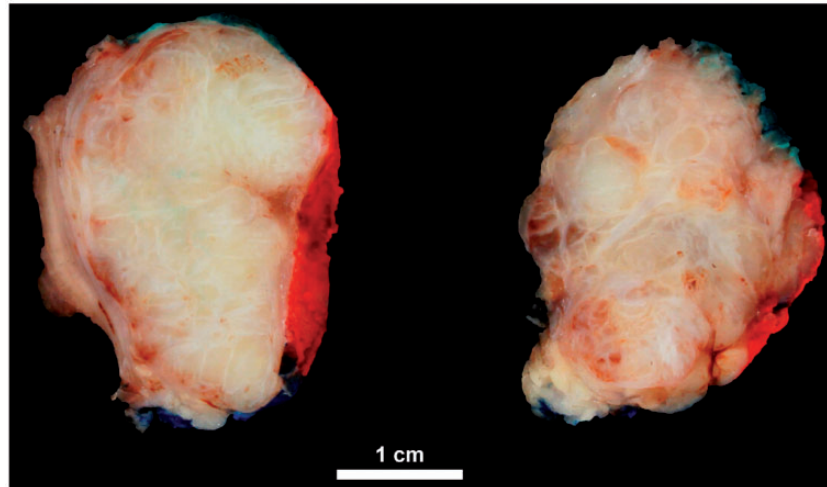

Figure 4. Macroscopic appearance of the resected tumor after chemotherapy: Infiltrative margins and a lobular growth pattern.

although the age range is very broad. They are equally distributed between females and males.^{6,7}

MET, also known as myoepitheliomas or mixed tumors, were originally described in salivary glands, but they can also arise in soft tissues and less frequently in bone and visceral organs where the cell of origin to date remains unknown.^{6,8,9} Although most of them are benign, some MET show a malignant clinical course. They are also called myoepithelial carcinomas and affect children more often than adults.⁵

MET are characterized by a broad range of cytological and architectural heterogeneity. Macroscopically, a multinodular or lobular appearance may be evident. Frequently, the tumor cells are epithelioid, but round or spindle cell morphologies have also been observed. They may be embedded in an extracellular matrix (myxoid, hyalinized or chondroid). However, they all have in common a distinctive, but not specific immunophenotype with co-expression of epithelial markers (cytokeratins, EMA), calponin and S100.^{6,10} SOX10 might also be helpful in the immunohistochemical workup.¹¹ As mentioned before, some MET are malignant. Various histological criteria such as necrosis, mitotic rate or atypia were evaluated as indicators of an aggressive behavior. However, only the presence of nuclear atypia with discernible nucleoli has been reported as reliable criterion for malignancy so far.⁶

In contrast to their counterparts in the salivary glands, MET of soft tissue share a different molecular phenotype. In almost half of the cases, *EWSR1* rearrangements can be detected. A large number of fusion partners are described so far, e.g. *POU5F1*, *PBX1*, *ZNF44*, *ATF1*, *PBX3*, *KLF15* and *KLF17*.^{8,12} Alternative molecular aberrations are less frequent and include homozygous deletion of the *SMARCB1* gene¹³, *FUS*¹² and *PLAG1*¹⁴ rearrangements.

The *EWSR1-KLF15* gene fusion is very rare in MET and was first described in two renal myoepithelial carcinomas. The patients were two girls, 4 and 6 years old. Both presented with a huge kidney mass and lung metastases.¹⁵ Another *EWSR1-KLF15* positive myoepithelial tumor was reported in the parotid of a 20-year-old female patient. At the time of diagnosis, pulmonary metastases were already present.¹⁶ Recently, an intracardiac MET with *EWSR1-KLF15* gene fusion in a 4-month-old male infant was published. After resection the patient had a local relapse and developed brain metastasis.¹⁷ In the very latest case series, two more cases with *EWSR1-KLF15* gene fusion were described: One case was a thigh mass in a 7-year-old male patient. The second developed in the urinary bladder of a 12 year-old female.¹² All cases in the literature have certain similarities with our case. First, they show a heterogeneous morphology with evidence of an undifferentiated round cell component. Second, all cases occurred in children and adolescents. Third, some of them share features of malignant behavior. Four of them manifested with metastases at the time of diagnosis. One showed an aggressive round cell morphology. Only the tumor in the urinary bladder was reported as benign. The information about the so far reported *ESWR1-KLF15* fusion positive myoepithelial tumors are summarized in Table 1.

Since no robust criteria for assessing tumor behavior have yet been established, other parameters would be desirable in this respect. It would be interesting to know whether the different gene fusions could provide insight on the biologic behavior of tumor. Recently, Suurmeijer et al. evaluated possible associations between translocation subtypes and clinicopathologic and morphologic features in a cohort of 66 fusion positive MET. Indeed, they found some emerging genotype-phenotype

Table 1. Summary of Reported EWSR1-KLF15 Fusion Positive Myoepithelial Tumors in Comparison to the Presented Case.

Age/Sex	Localisation	Morphology	Breakpoint	Sequence	Therapy	Metastasis	Follow-up
7 weeks/female (presented case)	Soft tissue right shoulder	Infiltrative Pattern Heterogenous cytologic features (epithelioid, spindle and small round cell component) Fibromyxoid Stroma High mitotic activity	EWSR1 exon 8 / KLF 15 exon 2	ggc atg agc aga ggt ggg cgg gga gga gga cgc ggt gga atg ggc cgc cac cgg cac ggc cag gcc agc atg gtg gac cac tta ctt cca	Pre- and postoperative chemo-therapy, surgery, proton therapy	None Local relapse 9 months after surgery	No evidence of disease 50 months after initial diagnosis
4 year/female ¹⁵	Right kidney	Lobulated architecture Heterogenous cytologic features (epithelioid, spindle, plasmacytoid, small round cell, pleomorphic component) Fibromyxoid Stroma Necrosis	EWSR1 exon 8/ KLF 15 exon 2	ggg cgg gga gga gga cgc ggt gga atg ggc cgc cac cgg cac ggc cag gcc agc atg gtg	Surgery and postoperative chemotherapy	Lung, regional lymph nodes	Dead of disease 45 months after initial diagnosis
6 year/female ¹⁵	Left kidney	High mitotic activity Poorly differentiated neoplasm Clusters of medium-sized round cells with variable pleomorphism and focal clear cells. Myxoid stroma. Necrosis. High mitotic activity	EWSR1 exon 7 / KLF 15 exon 2	cca aca gag cag cag cta cgg gca gca gac cgc cac cgg cac ggc cag gcc agc atg gtg	Surgery, postoperative chemo-therapy and radiotherapy, metastasectomy,	Lung	No evidence of disease 15 months after initial diagnosis (under crizotinib)
20 year/female ¹⁶	Left Parotid	Medium sized blue cells, plasmacytoid cells and focal pleomorphism Necrosis. High mitotic activity Cribriform pattern. Epithelioid, spindle and primitive cells	Not reported	Not reported	Surgery, postoperative chemotherapy	Regional lymph nodes Mediastinal lymph nodes lung	No long term follow-up reported
4 months/male ¹⁷	Heart (right ventricle)	High mitotic activity Epithelioid, spindle and primitive cells Chondromyxoid stroma	Not reported	Not reported	Surgery, postoperative chemotherapy	Brain	Dead of disease 22 months after initial diagnosis
12 years/female ¹² 7 years/male ¹²	Urinary bladder Soft tissue thigh	Highly variable morphology Malignant Neoplasm Epithelioid and undifferentiated round cells	Not reported Not reported	Not reported Not reported	Not reported Not reported	Not reported Not reported	Not reported Not reported

correlations. In particular, the rare myoepithelial tumors with *EWSR1-KLF15* gene fusions seem to be characterized by an undifferentiated (small blue) round cell component, which might explain a more aggressive clinical course.¹²

Due to their broad heterogeneity and overlapping morphology to other soft tissue tumors, the diagnosis of MET can be a challenge. Depending on the dominant cell component, several differential diagnosis should be considered: For example, epithelioid cells are typical for epithelioid sarcoma, (extrarenal) rhabdoid tumor, epithelioid malignant peripheral nerve sheath tumor and sclerosing epithelioid fibrosarcoma. The latter shows additionally not only a fibrotic stroma, but also *EWSR1* rearrangements, which are also characteristic for MET. However, SEF is strongly MUC4 positive and has a different fusion partner (*CREB3L1* or *CREB3L2*). The first three mentioned tumors with epithelioid morphology are also characterized by loss of INI1 expression, which can also be found in a subset of MET, as mentioned above. In addition, they express S100 (epithelioid MPNST) and cytokeratin (epithelioid sarcoma), but none of them should show a co-expression of S100 and cytokeratin. In addition, both do not frequently occur in the pediatric population.

The undifferentiated round cell component opens the broad differential diagnosis of round cell sarcomas (Ewing sarcoma, Ewing-like sarcoma, desmoplastic round cell tumor, undifferentiated synovial sarcoma, etc), whereby the detailed discussion of each entity would go beyond the scope of this article. However, it should be stressed how important a molecular workup is, since many round-cell sarcomas show *EWSR1* rearrangements. Hence, the fusion partners differ from those of MET. For completeness, extraskeletal myxoid chondrosarcoma (EMC) should also be mentioned. It is probably one of the closest mimics due to the strands of round to oval cells embedded in myxoid stroma. Furthermore, EMC may also show an *EWSR1* rearrangement, but the typical fusion partner is *NR4A3*. However, only rare cases have been reported in children.

In conclusion, we report a rare MET of soft tissue with malignant features in a female infant. The molecular workup showed a rare *EWSR1-KLF15* gene fusion, which supported the diagnosis. The girl is in complete remission after surgery and radiotherapy of the tumor relapse.

Declaration of Conflicting Interests

The author(s) declared no potential conflicts of interest with respect to the research, authorship, and/or publication of this article.

Funding

The author(s) received no financial support for the research, authorship, and/or publication of this article.

ORCID iD

Peter Karl Bode  <https://orcid.org/0000-0002-9633-4042>

References

1. Moore SW, Satge D, Sasco AJ, Zimmermann A, Plaschkes J. The epidemiology of neonatal tumours. Report of an international working group. *Pediatr Surg Int*. 2003;19:509–519.
2. Orbach D, Sarnacki S, Brisse HJ, et al. Neonatal cancer. *Lancet Oncol*. 2013;14:e609–e620.
3. Sebire NJ, Roebuck DJ. Pathological diagnosis of paediatric tumours from image-guided needle core biopsies: a systematic review. *Pediatr Radiol*. 2006;36:426–431.
4. Bisogno G, Tagarelli A, Schiavetti A, et al. Myoepithelial carcinoma treatment in children: a report from the TREP project. *Pediatr Blood Cancer*. 2014;61:643–646.
5. Gleason BC, Fletcher CD. Myoepithelial carcinoma of soft tissue in children: an aggressive neoplasm analyzed in a series of 29 cases. *Am J Surg Pathol*. 2007;31:1813–1824.
6. Hornick JL, Fletcher CD. Myoepithelial tumors of soft tissue: a clinicopathologic and immunohistochemical study of 101 cases with evaluation of prognostic parameters. *Am J Surg Pathol*. 2003;27:1183–1196.
7. Thway K, Fisher C. Myoepithelial tumor of soft tissue: histology and genetics of an evolving entity. *Adv Anat Pathol*. 2014;21:411–419.
8. Antonescu CR, Zhang L, Chang NE, et al. *EWSR1-POU5F1* fusion in soft tissue myoepithelial tumors. A molecular analysis of sixty-six cases, including soft tissue, bone, and visceral lesions, showing common involvement of the *EWSR1* gene. *Genes Chromosomes Cancer*. 2010;49:1114–1124.
9. Kurzawa P, Kattapuram S, Hornicek FJ, Antonescu CR, Rosenberg AE, Nielsen GP. Primary myoepithelioma of bone: a report of 8 cases. *Am J Surg Pathol*. 2013;37:960–968.
10. Jo VY. Myoepithelial tumors: an update. *Surg Pathol Clin*. 2015;8:445–466.
11. Miettinen M, McCue PA, Sarlomo-Rikala M, et al. Sox10—a marker for not only Schwannian and melanocytic neoplasms but also myoepithelial cell tumors of soft tissue: a systematic analysis of 5134 tumors. *Am J Surg Pathol*. 2015;39:826–835.
12. Suurmeijer AJH, Dickson BC, Swanson D, et al. A morphologic and molecular reappraisal of myoepithelial tumors of soft tissue, bone, and viscera with *EWSR1* and *FUS* gene rearrangements. *Genes Chromosomes Cancer*. 2020;59:348–356.
13. Le Loarer F, Zhang L, Fletcher CD, et al. Consistent *SMARCB1* homozygous deletions in epithelioid sarcoma and in a subset of myoepithelial carcinomas can be reliably detected by FISH in archival material. *Genes Chromosomes Cancer*. 2014;53:475–486.
14. Antonescu CR, Zhang L, Shao SY, et al. Frequent *PLAG1* gene rearrangements in skin and soft tissue myoepithelioma with ductal differentiation. *Genes Chromosomes Cancer*. 2013;52:675–682.
15. Cajaiba MM, Jennings LJ, Rohan SM, et al. Expanding the spectrum of renal tumors in children: primary renal

- myoepithelial carcinomas with a novel EWSR1-KLF15 fusion. *Am J Surg Pathol*. 2016;40:386–394.
16. Stevens TM, Qarmali M, Morlote D, et al. Malignant Ewing-like neoplasm with an EWSR1-KLF15 fusion: at the crossroads of a myoepithelial carcinoma and a Ewing-like sarcoma. A case report with treatment options. *Int J Surg Pathol*. 2018;26:440–447.
 17. Patel P, Roberts R, Cole J, et al. A rare case of an intra-cardiac myoepithelial carcinoma in an infant. *J Pediatr Hematol Oncol*. 2019;41:e206–e209.