



**University of
Zurich**^{UZH}

**Zurich Open Repository and
Archive**

University of Zurich
University Library
Strickhofstrasse 39
CH-8057 Zurich
www.zora.uzh.ch

Year: 2011

FDG uptake in vaginal tampons is caused by urinary contamination and related to tampon position

Burger, I A ; Scheiner, D A ; Crook, D W ; Treyer, V ; Hany, T F ; von Schulthess, G K

Abstract: **PURPOSE:** The aim of the study was to determine the aetiology of FDG uptake in vaginal tampons (VT), a known artefact in premenopausal women evaluated by PET/CT. **METHODS:** This Institutional Review Board approved study consisted of retrospective and prospective parts. The retrospective analysis included 685 women examined between January 2008 and December 2009 regarding VT presence. PET/CT images were analysed to determine the localization and the standardized uptake value (SUV) of VTs. We prospectively recruited 24 women (20-48 years old) referred for staging or follow-up in an oncology setting between February and April 2010, who were provided a commercial VT to be used during the entire examination after obtaining written informed consent. After image acquisition, VTs were individually analysed for creatinine concentration and blood traces. Statistical significance was tested with the Mann-Whitney U test. **RESULTS:** In the retrospective part, 38 of 685 women were found to have a VT of which 17 (45%) were FDG positive. A statistically significant correlation was found between FDG activity and VT position below the pubococcygeal line (PCL) (13 ± 11.2 mm). In the prospective study, 7 of 24 (29%) women had increased FDG activity in their VTs (SUV 18.8 ± 11 g/ml) but were not menstruating. FDG-positive VTs were significantly lower in position (14.6 ± 11.4 mm, below the PCL) than FDG-negative VTs ($p = 0.039$). The creatinine concentration was significantly increased in all seven positive VTs (931 ± 615 mol/l). **CONCLUSION:** FDG uptake in VTs is caused by urine contamination, which is likely related to localization below the PCL resulting in contact with urine during voiding.

DOI: <https://doi.org/10.1007/s00259-010-1618-7>

Posted at the Zurich Open Repository and Archive, University of Zurich
ZORA URL: <https://doi.org/10.5167/uzh-44043>
Journal Article

Originally published at:

Burger, I A; Scheiner, D A; Crook, D W; Treyer, V; Hany, T F; von Schulthess, G K (2011). FDG uptake in vaginal tampons is caused by urinary contamination and related to tampon position. *European Journal of Nuclear Medicine and Molecular Imaging*, 38(1):90-96.

DOI: <https://doi.org/10.1007/s00259-010-1618-7>

FDG-uptake in vaginal tampons is caused by urinary contamination and related to tampon position

Irene A. Burger¹, David A. Scheiner², David W. Crook¹, Valerie Treyer¹, Thomas F. Hany¹, Gustav K. von Schulthess¹

- (1) Division of Nuclear Medicine, Department Medical Radiology, University Hospital of Zurich, Switzerland
- (2) Division of Obstetrics and Gynecology, University Hospital of Zurich, Switzerland

First author and address for correspondence and reprints:

Irene A. Burger, MD
Nuclear Medicine
University Hospital Zurich
Ramistr. 100
CH-8091 Zurich, Switzerland
Tel. +41 44 255 35 55
Fax. +41 44 255 44 14
Email: irene.burger@usz.ch

Abstract

To determine the etiology of FDG uptake in vaginal tampons (VT), a known artifact in premenopausal women evaluated by PET/CT.

Materials and Methods:

This IRB approved study consisted of retrospective and prospective parts. The retrospective analysis included 685 women examined between January 2008 until December 2009 regarding VT presence. PET/CT images were analyzed to determine the localization and the standard uptake value (SUV) of VTs. We prospectively recruited 24 women (20 - 48 y.o.) referred for staging or follow-up in an oncology setting between February and April 2010, who were provided a commercial VT to be used during the entire examination after obtaining written informed consent. After image acquisition, VTs were individually analyzed for creatinine concentration and blood traces. Statistical significance was tested with the Mann-Whitney U test.

Results:

In the retrospective part, 38 of 685 women were found to have a VT of which 17 (45 %) were FDG positive. A statistically significant correlation was found between FDG activity and VT position below the pubo-coccygeal line (PCL) (13 ± 11.2 mm). In the prospective study, 7 out of 24 (29 %) women had increased FDG activity in their VTs (SUV 18.8 ± 11 g/ml) but were not menstruating. FDG positive VTs were significantly lower in position (14.6 ± 11.4 mm, below PCL) than FDG negative VTs ($p = 0.039$). The creatinine concentration was significantly increased in all 7 positive VTs (931 ± 615 $\mu\text{mol/l}$).

Conclusion:

FDG uptake in VTs is caused by urine contamination, which is likely related to localization below the PCL resulting in a contact with urine during voiding.

Key words: FDG PET/CT, vaginal tampon, misplacement, urinary contamination, spill over artifact, FDG contamination.

Introduction

Increased ^{18}F - Fluorodeoxyglucose (FDG) activity in vaginal tampons (VT) is a commonly encountered artifact in PET/CT [1-2]. Moderately increased FDG activity is observed frequently in the uterine cavity during menstrual bleeding [3-5], thus FDG activity in VTs due to menstrual blood is plausible. However, in routine PET/CT, FDG activity in VTs is often in the range of brain or urine activity, rather than the blood pool, and localized mainly at the base of the VT. Although VTs are not expected to contain urine in case of proper intravaginal placement, we hypothesized that increased FDG uptake in VTs is caused by urine. Urine may reach the VT by capillary effect via its cotton string or its proximity to the voiding pathway.

Although substantial FDG activity in a VT can be easily localized and identified in PET/CT examinations, high FDG uptake in VTs may obscure FDG activity of surrounding structures [6]. This has been described as a spill over artifact and occurs in the surroundings of high activity structures in PET and SPECT [7-8]. Therefore, especially in women with cervico-genital carcinoma this uptake should be prevented. To facilitate local staging of cervical cancer in MRI, several authors have proposed the use of VTs to distend the vaginal vault during imaging [9-10]. However, due to increased resolution of MRI imaging, the use of VTs is no longer recommended [11]. The use of VTs for local staging and follow-up of cervicogenital malignancy has not yet been reported for PET/CT, but in order to analyze a potential benefit of VTs for PET/CT examinations of cervicogenital malignancies, high FDG activities in the VT must be prevented.

The aim of the present study was to determine whether FDG uptake in VTs is caused by menstrual blood, urine contamination or vaginal secretion, and to find a way to prevent it.

MATERIALS AND METHODS

Patients

This study was approved by the institutional review board of the hospital and consisted of a retrospective and a prospective part. In the retrospective part, 685 PET/CT exams of women 20 - 48 y.o. scanned between 03.01.2008 and 30.12.2009 were reviewed for VT presence and position in relation to the pubo-coccygeal line (PCL) as well as VT FDG activity. Medical charts were reviewed with particular attention to obstetric history.

In the prospective part between February and April 2010, we recruited premenopausal women with known or suspected malignancies who regularly used VTs during menstruation and thus were familiar with their use. Exclusion criteria were cervical or genital carcinoma. To assess urine as a potential source of FDG activity in VTs, commercial VTs with normal cotton strings and modified VTs with non-absorbable strings were examined in non-menstruating women. After having obtained written informed consent, medical history was taken on the day of examination, including last menstruation date and parity.

PET/CT acquisition and analysis

All women were examined using our standard protocol on a dedicated PET/CT scanner (GE Healthcare DISCOVERY ST 16 or DISCOVERY VCT 64, 7-8 frames, frame time 1.5 or 2 minutes) with optional administration of 1 liter dilute oral contrast agent approximately 1 hour before the scan, injection of 350 - 370 MBq FDG 40 - 45 minutes prior to the examination (approximate total dose equivalent for the entire PET/CT examination = 10 mSv), and voiding just before the examination to eliminate bladder activity [12].

In the retrospective analysis, PET/CT images were analyzed for maximum standard uptake value (SUVmax) of VTs. SUVmax (g/ml) was calculated by dividing the maximum FDG uptake (kBq/ml) by the injected dose (MBq) and multiplication with the lean body weight (kg). Furthermore, the distance from the base of the VT to the PCL was measured, with negative values indicating a position above and positive values indicating a position below the PCL (Fig. 1).

In the prospective part, women were provided with a commercial VT (Ob® Regular, dimensions: 5 x 1.3 x 1.3 cm, Johnson & Johnson, NJ, USA) and asked to insert it. Every second VT was modified by replacing the cotton string with a sterile, non-absorbent nylon monofilament (Dermalon 3-0, Tyco Healthcare, USA). The investigators were blinded to string type. All patients were asked to insert the VTs before injection. After the FDG-uptake phase and prior to imaging, patients were asked to void with the VT in situ. PET/CT images then were analyzed for VT activity and position relative to the PCL.

Analysis of the VT

After completing imaging, all VTs were weighed and analyzed for FDG-activity by use of an activity-meter. The change in weight was calculated by subtracting 2.9 g (average weight of unused Ob® Regular VTs). VTs were cut into equal thirds (base, middle and top), which were soaked separately for 3 - 4 hours in 10 ml NaCl 9%. An aliquot of this sample was then evaluated for creatinine concentration using the Jaffe method [13].

Statistical Analysis

A SUVmax greater than 3 g/ml was defined as positive FDG uptake. SUVmax greater than 2.5 g/ml in soft tissue is considered to be abnormal [14]. However, due to the proximity to the highly active bladder, background uptake can be higher in the vaginal area. We therefore selected a cut off of 3 g/ml, to prevent false positive VTs. Statistic evaluation was undertaken by means of the non parametric Mann-Whitney U test for unpaired, non-normal distributed data, and the Pearson Chi-Square test for binomial or categorical data (contingency tables), as appropriate. P values less than 0.05 were considered statistically significant (two-sided).

RESULTS

In the retrospective arm, VTs were found in 38 of 685 evaluated women, of which 17 (45 %) demonstrated increased FDG uptake. Patient details are listed in Table 1. Thirteen FDG positive VTs were located below the PCL (13 ± 11.2 mm), one 7 mm above, and 3 VTs were just at the level of the PCL. In contrast, 12 of the FDG negative VTs were above and 9 slightly under the PCL (-1.4 ± 6.9 mm) (Fig. 2a). A statistically significant positive correlation was found between positive FDG uptake and position below the PCL ($p = 0.001$).

Twenty-four premenopausal women were included in the prospective study of which four were in the menstrual phase (patient details listed in Table 1). In seven patients (29%), VTs were FDG positive (SUVmax 18.8 ± 11.9 g/ml), none with blood traces evident at visual inspection. Five FDG positive VTs were localized below (20 ± 7.5 mm), one at the level of, and one 3 mm above the PCL. In contrast, 9 of 17 inactive VTs were at the level of or above the PCL (-6.6 ± 5.7 mm) and 8 inactive VTs were slightly below the PCL (6 ± 4.7 mm) (Fig. 2b). A statistically significant positive correlation was found between VT FDG uptake and position below the PCL ($p =$

0.039). Figure 3 is illustrating all 7 FDG active VTs of the prospective study and one FDG negative VT (Fig. 3a) for direct comparison. FDG activity was found at the base of all seven positive VTs, extending into the mid-portion in 2 cases (SUVmax 37.5 g/ml, 23.7 g/ml; Fig. 3b and c) and into the superior portion in just one patient (SUVmax 24 g/ml, Fig. 3d). Of these seven positive VTs, six had the original manufacturer's cotton string in place (SUVmax 15.7 ± 9.4 g/ml), while one was modified (i.e. cotton string replaced by nylon monofilament), with uptake at its base and middle portion (SUVmax 37.5 g/ml; Fig. 3c). Four of 24 women in the prospective study had blood traces on their VTs without increased FDG uptake.

Pooling the retrospective and the prospective data resulted in a total of 62 cases with FDG active VTs. Thirty-four VTs (54.8%) were located below the PCL, of which 18 (53%) showed increased FDG uptake. On the other hand, 17 VTs were located above the PCL, of which only 2 (11 %) were FDG positive. In the pooled data, no statistically significant correlation was found regarding VT FDG uptake and age ($p = 0.169$), body mass index (BMI) ($p = 0.285$) or height ($p = 0.453$) (Fig. 4). The obstetric history of 38 (61%) patients was known. No statistically significant correlation was found for parity and VT FDG uptake ($p = 0.350$, Pearson Chi Square). Table 2 shows the distribution of FDG positive and negative VTs.

In the prospective arm, activity in the VTs after removal ranged from 202 to 919 kBq, with an average of 518 ± 308 kBq. Creatinine concentration was increased in all seven FDG positive VTs, which was consistently found at the base, and to a lesser degree in the mid and superior portions (base: 728 ± 871 $\mu\text{mol/l}$, middle: 469 ± 595 $\mu\text{mol/l}$, top (positive only for 5 out of 7 VTs): 216 ± 149 $\mu\text{mol/l}$). In contrast, in none of the three FDG negative VTs, which served as negative controls, were creatinine concentrations within detectable limits (< 18 $\mu\text{mol/l}$). A high correlation

was noted between SUVmax and VT creatinine concentration ($p < 0.001$, $R^2 = 0.772$, $y = 0.016x + 2.842$) (Fig. 5a). Active VTs showed a significantly greater increase in weight after use (3.416 ± 2.478 g, range 1.35 g - 8.5 g) compared to FDG negative VTs (0.501 ± 0.311 g, range 0.026 - 1.032 g; $p < 0.001$) (Fig. 5b). Calculating with a specific gravity of 1 g/ml for urine, and subtracting 0.5 g for vaginal secretion (i.e. average increase in weight of FDG negative VTs), the average absorbed urinary volume is estimated at 2.8 – 2.9 ml, with a maximum of 7.97 ml.

DISCUSSION

This study provides strong evidence that urinary contamination is the cause of FDG positive vaginal tampons (VT) in PET/CT scanning. Particularly, in non-menstruating women, creatinine concentration and FDG uptake in VTs correlated well with the increase in weight of up to 8.5 g, proving the presence of urine in VT. In addition, the local distribution of creatinine mainly at the base with lower concentration in the middle or top of the VT correlated well with the imaging findings, which always showed FDG accumulation at the base. While urinary contamination of VTs is not a priori expected, the increased FDG uptake in VTs cannot be explained by menstrual blood, because of dominant radioactivity in the caudal portions of the VTs and because seven non-menstruating women also had FDG positive VTs. If vaginal secretion of FDG or F-active metabolites were causative for VT activity, one would first expect an equal activity distribution over the whole surface of the VTs and therefore also in their top portions. Second, FDG activity would be expected to be increased in the vaginal lumen even in patients without VTs. Third, vaginal secretion has an average glucose concentration of approximately 5.0 mM, which is in the range of typical fasting blood sugar levels. Hence, VT FDG concentration in vaginal secretion should not be higher than blood pool values (SUV 1.5 – 2.5 g/ml) [15].

The prevalence of involuntary leakage of urine for premenopausal women at the age of 20 – 44 is 9-23% and is mainly due to stress urinary incontinence [16]. Involuntary leakage in premenopausal women during the uptake phase in a resting supine position without physical activity is unlikely. Therefore contamination of the VT is likely to occur during voiding, either by direct contamination due to VT positioning

facilitating its contact with urine or by capillary action of the VT string positioned in the voiding pathway.

Direct contamination can only occur when at least a part of the VT is in the voiding pathway. A good correlation was seen between FDG uptake and position of the VT base at or below the pubo-coccygeal line (PCL). Therefore, such a caudal position seems to be a risk factor for direct urinary contamination. Possible explanations for a low VT position could be poor placement of the VT or a weakness of the pelvic floor, and therefore related to age or parity. However, we could not show such correlations in our premenopausal collective.

A contributory factor of capillary action by the cotton string is questionable. The observations in the prospective group suggest that a modified string could reduce contamination since only one modified and six normal VT showed increased activity. However, sheer capillary action of the cotton strings cannot explain quantities of VT urine content of up to 8 ml.

Very intense FDG activity can obscure adjacent structures due to the so called “blooming” or “spill over” artifact [6-8]. Especially in women with cervicogenital malignancies such artefacts could impair diagnostic accuracy. In addition, also the incidental finding of pathological activity in the cervical region could be obscured by a highly FDG avid VT. Therefore all possible measures should be taken to avoid FDG uptake in VTs. As a consequence of the evidence that urinary contamination during voiding is the reason for FDG accumulation in VTs, we suggest three options to prevent this uptake. First, the VT has to be replaced immediately before PET/CT and after voiding. Secondly, the VT has to be removed prior to PET/CT, or thirdly VTs will have to be designed differently.

The fact that urine can be found in 39% of the VTs after voiding raises also concerns for the general female population, using VTs. What impact this urine

contamination can have on comfort and hygiene, however, cannot be answered with the present study and needs further investigations.

A limitation of this study is the incomplete obstetric and gynecologic history for the patients in the retrospective study, in particular, regarding the regular use of VTs and parity. This study cannot differentiate between different factors which may contribute to low VT position, such as improper VT insertion, caudal migration in a resting state or during voiding, or pelvic floor weakness. Therefore further investigations regarding VT position and the voiding dynamics of the pelvic floor would be needed.

In conclusion, frequently observed FDG uptake in VTs is not caused by menstrual blood, but is due to urinary contamination which is related to VT position below the pubo-coccygeal line leading to direct contact with the voiding pathway.

Conflict of Interest Statement

The authors declare that they have no conflict of interest.

REFERENCES

1. Heffernan EJ, Skehan SJ. Artifact on PET/CT secondary to FDG accumulation in a vaginal tampon. *Clin Nucl Med*. 2007;32:208-9. doi:10.1097/01.rlu.0000255018.37567.fd00003072-200703000-00009 [pii].
2. Jadvar H, Parker JA. *Clinical PET and PET/CT* Springer-Verlag London; 2005.
3. Chander S, Meltzer CC, McCook BM. Physiologic uterine uptake of FDG during menstruation demonstrated with serial combined positron emission tomography and computed tomography. *Clin Nucl Med*. 2002;27:22-4.
4. Lerman H, Metser U, Grisaru D, Fishman A, Lievshitz G, Even-Sapir E. Normal and abnormal 18F-FDG endometrial and ovarian uptake in pre- and postmenopausal patients: assessment by PET/CT. *J Nucl Med*. 2004;45:266-71.
5. Liu Y. Benign ovarian and endometrial uptake on FDG PET-CT: patterns and pitfalls. *Ann Nucl Med*. 2009;23:107-12. doi:10.1007/s12149-008-0227-z.
6. Pannu HK, Bristow RE, Cohade C, Fishman EK, Wahl RL. PET-CT in recurrent ovarian cancer: initial observations. *Radiographics*. 2004;24:209-23. doi:10.1148/rg.24103507824/1/209 [pii].
7. Kamel EM, Jichlinski P, Prior JO, Meuwly JY, Delaloye JF, Vaucher L, et al. Forced diuresis improves the diagnostic accuracy of 18F-FDG PET in abdominopelvic malignancies. *J Nucl Med*. 2006;47:1803-7. doi:47/11/1803 [pii].
8. Nuyts J, Dupont P, Van den Maegdenbergh V, Vleugels S, Suetens P, Mortelmans L. A study of the liver-heart artifact in emission tomography. *J Nucl Med*. 1995;36:133-9.
9. Heiken JP, Lee JK. MR imaging of the pelvis. *Radiology*. 1988;166:11-6.
10. Rubens D, Thornbury JR, Angel C, Stoler MH, Weiss SL, Lerner RM, et al. Stage IB cervical carcinoma: comparison of clinical, MR, and pathologic staging. *AJR Am J Roentgenol*. 1988;150:135-8.
11. Olson MC, Posniak HV, Tempny CM, Dudiak CM. MR imaging of the female pelvic region. *Radiographics*. 1992;12:445-65.
12. von Schulthess GK, Steinert HC, Hany TF. Integrated PET/CT: current applications and future directions. *Radiology*. 2006;238:405-22. doi:238/2/405 [pii] 10.1148/radiol.2382041977.
13. Husdan H, Rapoport A. Estimation of creatinine by the Jaffe reaction. A comparison of three methods. *Clin Chem*. 1968;14:222-38.
14. Nestle U, Kremp S, Schaefer-Schuler A, Sebastian-Welsch C, Hellwig D, Rube C, et al. Comparison of different methods for delineation of 18F-FDG PET-positive tissue for target volume definition in radiotherapy of patients with non-Small cell lung cancer. *J Nucl Med*. 2005;46:1342-8. doi:46/8/1342 [pii].
15. Ehrstrom S, Yu A, Rylander E. Glucose in vaginal secretions before and after oral glucose tolerance testing in women with and without recurrent vulvovaginal candidiasis. *Obstet Gynecol*. 2006;108:1432-7. doi:108/6/1432 [pii] 10.1097/01.AOG.0000246800.38892.fc.
16. Hannestad YS, Rortveit G, Sandvik H, Hunskaar S. A community-based epidemiological survey of female urinary incontinence: the Norwegian EPINCONT study. Epidemiology of Incontinence in the County of Nord-Trondelag. *J Clin Epidemiol*. 2000;53:1150-7. doi:S0895435600002328 [pii].

TABLES

Table 1
Patient demographics

	Retrospective	Prospective	p
Number of patients	38	24	-
Age (years \pm SD)	36 \pm 8.4	38 \pm 8.5	0.175
Menstrual bleeding	n.a.	4 (16.6%)	-
Body mass index (kg/m ² \pm SD)	23.7 \pm 4.9	22.5 \pm 4.8	0.731
Parity	0.7 \pm 1	0.6 \pm 0.84	0.664
Primary tumor			
Breast cancer	13	7	
GIST	1	1	
Melanoma	10	6	
Colon carcinoma	2	2	
Lymphoma	6	4	
Focal nodular hyperplasia	0	1	
Bronchial carcinoma	0	2	
Thyroid carcinoma	1	1	
Osteosarcoma	1	0	
Ewing sarcoma	1	0	
Pharyngeal carcinoma	1	0	
Infection	2	0	

SD = standard deviation

Table 2**Previous vaginal delivery versus FDG-activity in VTs**

	Parity 0	Parity ≥ 1	Total
No FDG-activity in VTs	13	7	20
FDG-activity in VTs	9	9	18
Total	22	16	38

P = 0.350 (Pearson Chi-Square test)

FIGURES

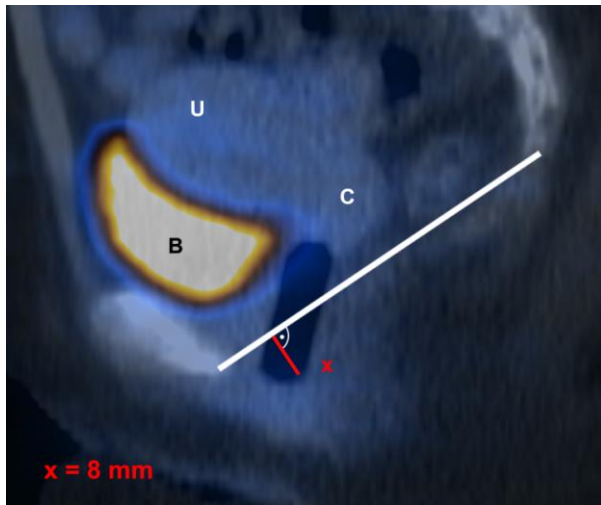

Fig. 1 Sagittal FDG-PET/CT trough the pelvis demonstrating the analysis of the VT position in a 37 y.o. woman with breast cancer. The perpendicular distance (x) from the base of the VT to the PCL (bold white line) was determined, with negative values denoting VT position above and positive values denoting VT position below the PCL.

U = Uterus, C = cervix, B = bladder, filled with urine with a high FDG activity.

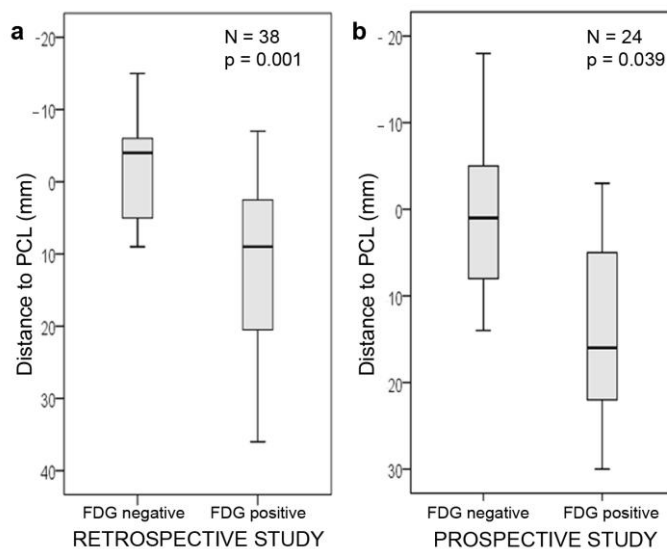

Fig. 2 PET/CT data analysis – Correlation between VT position and FDG activity, illustrated with box plots for FDG negative vs positive VTs. **a)** In the retrospective study (n= 38) for VT position above (negative) or below the PCL (mm) (p = 0.001, Man-Whitney U test) and **b)** analogous in the prospective part (p = 0.039, Man-Whitney U test).

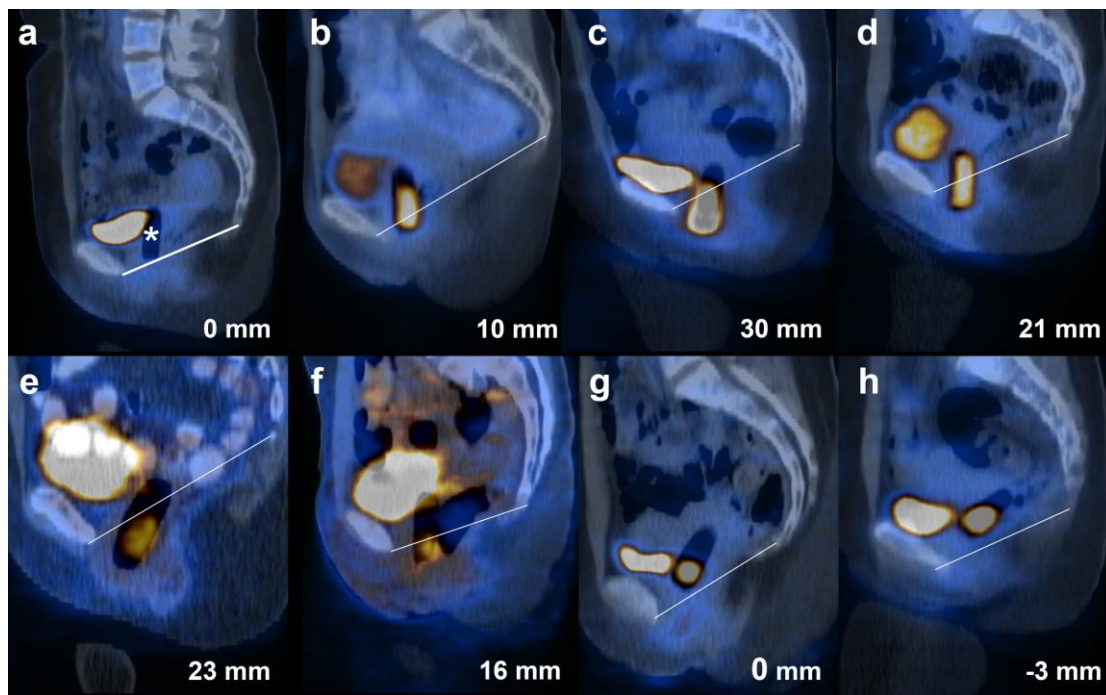

Fig. 3 Sagittal fused PET/CT images through the pelvis of 8 non-menstruating women in the prospective study: **a)** VT Position relative to the PCL in a patient with an FDG negative VT (*), with its base located at the level of the PCL (white line), creatinine concentration was not measurable. **b-h)** All 7 FDG positive VTs of the prospective study have a high creatinine concentration, mainly at the base ($728 \pm 871 \mu\text{mol/l}$). **b-f)** Five VT were located clearly below the PCL, **g)** one just at the level of the PCL, and **h)** one 3 mm above the PCL.

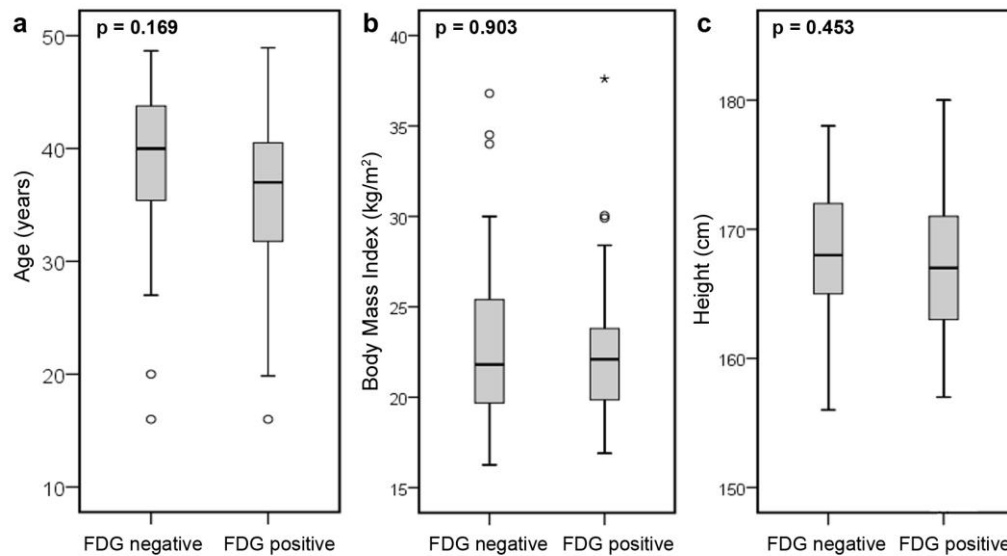

Fig. 4 Box plots for correlation of FDG activity in VTs with Age, BMI or Height: Statistical comparison with the Man-Whitney U test for FDG negative vs positive VTs in the pooled data (N= 62): **a**) for age ($p = 0.169$), **b**) body mass index (BMI) ($p = 0.903$) and **c**) for height ($p = 0.453$). No correlation was found.

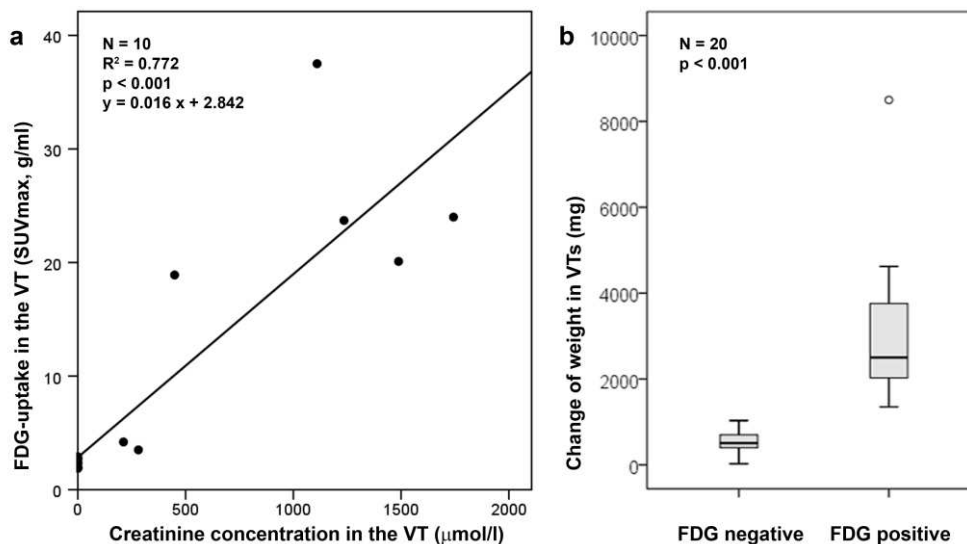

Fig. 5 Results of the VT analysis regarding creatinine concentration and weight: **a**) Correlation between FDG-uptake and creatinine concentration in 10 VTs. All seven VTs with increased FDG-uptake ($SUV > 3$ g/ml), had increased creatinine concentrations which correlated well with FDG-uptake / SUVmax. Three VTs with an $SUV < 3$ g/ml served as negative controls and were not found to have creatinine

concentration within detectable limits ($< 18 \mu\text{mol/l}$); **b)** Box plot graph illustrating weight increases after use for all patients without menses, with no overlap between FDG negative and FDG positive VTs and a significant correlation between increased weight and activity ($p < 0.001$).