



**University of  
Zurich<sup>UZH</sup>**

**Zurich Open Repository and  
Archive**

University of Zurich  
University Library  
Strickhofstrasse 39  
CH-8057 Zurich  
[www.zora.uzh.ch](http://www.zora.uzh.ch)

---

Year: 2011

---

## **Prognostic value of cardiac hybrid imaging integrating single-photon emission computed tomography with coronary computed tomography angiography**

Pazhenkotttil, A P ; Nkoulou, R N ; Ghadri, J R ; Herzog, B A ; Buechel, R R ; Küest, S M ; Wolfrum, M ; Fiechter, M ; Husmann, L ; Gaemperli, O ; Kaufmann, P A

**Abstract:** Aims Although cardiac hybrid imaging, fusing single-photon emission computed tomography (SPECT) myocardial perfusion imaging with coronary computed tomography angiography (CCTA), provides important complementary diagnostic information for coronary artery disease (CAD) assessment, no prognostic data exist on the predictive value of cardiac hybrid imaging. Hence, the aim of this study was to assess the prognostic value of hybrid SPECT/CCTA images. Methods and results Of 335 consecutive patients undergoing a 1-day stress/rest (99m)Tc-tetrofosmin SPECT and a CCTA, acquired on stand-alone scanners and fused to obtain cardiac hybrid images, follow-up was obtained in 324 patients (97%). Survival free of all-cause death or non-fatal myocardial infarction (MI) and free of major adverse cardiac events (MACE: death, MI, unstable angina requiring hospitalization, coronary revascularizations) was determined using the Kaplan-Meier method for the following groups: (i) stenosis by CCTA and matching reversible SPECT defect; (ii) unmatched CCTA and SPECT finding; and (iii) normal finding by CCTA and SPECT. Cox's proportional hazard regression was used to identify independent predictors for cardiac events. At a median follow-up of 2.8 years (25th-75th percentile: 1.9-3.6), 69 MACE occurred in 47 patients, including 20 death/MI. A corresponding matched hybrid image finding was associated with a significantly higher death/MI incidence ( $P < 0.005$ ) and proved to be an independent predictor for MACE. The annual death/MI rate was 6.0, 2.8, and 1.3% for patients with matched, unmatched, and normal findings. Conclusion Cardiac hybrid imaging allows risk stratification in patients with known or suspected CAD. A matched defect on hybrid image is a strong predictor of MACE.

DOI: <https://doi.org/10.1093/eurheartj/ehr047>

Posted at the Zurich Open Repository and Archive, University of Zurich

ZORA URL: <https://doi.org/10.5167/uzh-47543>

Journal Article

Published Version

Originally published at:

Pazhenkotttil, A P ; Nkoulou, R N ; Ghadri, J R ; Herzog, B A ; Buechel, R R ; Küest, S M ; Wolfrum, M ; Fiechter, M ; Husmann, L ; Gaemperli, O ; Kaufmann, P A (2011). Prognostic value of cardiac hybrid imaging integrating single-photon emission computed tomography with coronary computed tomography angiography. *European Heart Journal*, 32(12):1465-1471.

DOI: <https://doi.org/10.1093/eurheartj/ehr047>



# Prognostic value of cardiac hybrid imaging integrating single-photon emission computed tomography with coronary computed tomography angiography

Aju P. Pazhenkottil<sup>1</sup>, René N. Nkoulou<sup>1</sup>, Jelena-Rima Ghadri<sup>1</sup>, Bernhard A. Herzog<sup>1</sup>, Ronny R. Buechel<sup>1</sup>, Silke M. Küest<sup>1</sup>, Mathias Wolfrum<sup>1</sup>, Michael Fiechter<sup>1</sup>, Lars Husmann<sup>1</sup>, Oliver Gaemperli<sup>1</sup>, and Philipp A. Kaufmann<sup>1,2\*</sup>

<sup>1</sup>Cardiac Imaging, University Hospital Zurich, Ramistrasse 100, CH-8091 Zurich, Switzerland; and <sup>2</sup>Zurich Center for Integrative Human Physiology (ZIHP), University of Zurich, Zurich, Switzerland

Received 19 November 2010; revised 25 January 2011; accepted 1 February 2011

This paper was guest edited by Prof. Jeroen Bax, Department of Cardiology, Leiden University Medical Center, Leiden, The Netherlands

## Aims

Although cardiac hybrid imaging, fusing single-photon emission computed tomography (SPECT) myocardial perfusion imaging with coronary computed tomography angiography (CCTA), provides important complementary diagnostic information for coronary artery disease (CAD) assessment, no prognostic data exist on the predictive value of cardiac hybrid imaging. Hence, the aim of this study was to assess the prognostic value of hybrid SPECT/CCTA images.

## Methods and results

Of 335 consecutive patients undergoing a 1-day stress/rest <sup>99m</sup>Tc-tetrofosmin SPECT and a CCTA, acquired on stand-alone scanners and fused to obtain cardiac hybrid images, follow-up was obtained in 324 patients (97%). Survival free of all-cause death or non-fatal myocardial infarction (MI) and free of major adverse cardiac events (MACE: death, MI, unstable angina requiring hospitalization, coronary revascularizations) was determined using the Kaplan–Meier method for the following groups: (i) stenosis by CCTA and matching reversible SPECT defect; (ii) unmatched CCTA and SPECT finding; and (iii) normal finding by CCTA and SPECT. Cox's proportional hazard regression was used to identify independent predictors for cardiac events. At a median follow-up of 2.8 years (25th–75th percentile: 1.9–3.6), 69 MACE occurred in 47 patients, including 20 death/MI. A corresponding matched hybrid image finding was associated with a significantly higher death/MI incidence ( $P < 0.005$ ) and proved to be an independent predictor for MACE. The annual death/MI rate was 6.0, 2.8, and 1.3% for patients with matched, unmatched, and normal findings.

## Conclusion

Cardiac hybrid imaging allows risk stratification in patients with known or suspected CAD. A matched defect on hybrid image is a strong predictor of MACE.

## Keywords

Coronary artery disease • SPECT/CCTA hybrid imaging • CT angiography • Myocardial perfusion imaging • Major adverse cardiac events • Outcome

## Introduction

The definition of functional relevance of a given coronary stenosis by purely morpho-anatomical criteria has remained

controversial, despite many technical advances in invasive angiography over the past decades. A coronary stenosis >50% is generally perceived to confer haemodynamic relevance, although many parameters which cannot be fully

\* Corresponding author. Tel: +41 44 255 4196, Fax: +41 44 255 4414, Email: [pak@usz.ch](mailto:pak@usz.ch)

Published on behalf of the European Society of Cardiology. All rights reserved. © The Author 2011. For permissions please email: [journals.permissions@oup.com](mailto:journals.permissions@oup.com)

elucidated by documenting coronary luminology alone may determine whether a given lesion may eventually cause stress-induced ischaemia or not. Therefore, according to evidence-based guidelines, the proof of ischaemia is essential for best clinical practice prior to any revascularization procedure.<sup>1</sup> Although in the recent prospective randomized FAME trial,<sup>2</sup> the superiority of the evidence-based approach has been once more impressively documented; in many instances, a more angiography-based approach has remained standard in daily clinical practice. As revascularization of a non-flow-limiting stenosis is not of benefit to the patient in terms of prognostic or symptomatic improvement,<sup>2</sup> single-photon emission computed tomography (SPECT)-myocardial perfusion imaging (MPI) has been suggested as a gatekeeper for invasive coronary examinations.<sup>3</sup> The recent introduction of cardiac hybrid imaging integrating morphological information obtained from non-invasive coronary computed tomography angiography (CCTA) with the functional information from the nuclear MPI now allows a comprehensive non-invasive assessment of coronary artery disease (CAD). This can be equally obtained from hybrid scanners<sup>4</sup> or from software fusion of CCTA and SPECT images separately acquired on stand-alone scanners.<sup>5</sup> The initial experience on the added clinical value of hybrid imaging has provided encouraging results<sup>4,6</sup> and has been confirmed by several subsequent reports.<sup>7</sup> In fact, these studies support that hybrid images offer superior diagnostic information with regard to the identification of the culprit vessel and may potentially allow an improved risk stratification. There are, however, no outcome data available so far. Therefore, the aim of the present study was to assess the prognostic predictive value of cardiac hybrid imaging.

## Methods

### Patient population and follow-up

We enrolled 335 consecutive patients who were referred for the evaluation of known or suspected CAD by SPECT and CCTA and therefore underwent a 1-day adenosine stress/rest <sup>99m</sup>Tc-tetrofosmin SPECT and a CCTA 2 ± 10 days apart from each other. The CCTA and SPECT-MPI images were then fused to obtain cardiac hybrid images. Follow-up was obtained with the following endpoints: all-cause death (as declared in the medical charts) and non-fatal myocardial infarction (MI) as defined by Thygesen et al.<sup>8</sup> In addition, following major adverse cardiac events (MACE) were included as combined endpoints: death, MI, unstable angina requiring hospitalization, and coronary revascularization. The first event in each patient was used for the survival analysis. All patients with revascularizations within the first 30 days were excluded because during this period revascularization could potentially be directly triggered by the MPI or by the CCTA test result, which would introduce a confounder between the diagnostic and the prognostic value. The study protocol was approved by the institutional review board (local Ethics Committee) and written informed consent was obtained from each patient before enrolment. The pre-test likelihood of CAD was determined using the Diamond and Forrester<sup>9</sup> method, with a risk threshold of <13.4% for low risk, between 13.4 and 87.2% for intermediate risk, and >87.2% for high risk, as reported previously.

### Single-photon emission computed tomography-myocardial perfusion imaging

All patients underwent a 1-day electrocardiography (ECG)-gated stress/rest protocol. Pharmacological stress was induced by infusion of adenosine at a standard rate of 140 µg/kg/min and a dose of 300–350 MBq <sup>99m</sup>Tc-tetrofosmin was injected 3 min into the pharmacological stress. After a delay of 45–60 min, the ECG-gated stress images were acquired. Then, a three-fold higher dose <sup>99m</sup>Tc-tetrofosmin was administered followed by a delay of 45–60 min before acquisition of the ECG-gated rest data. The SPECT-MPI acquisition was performed on a dual-head camera (Millenium VG and Hawkeye or Ventri, both GE Healthcare, Milwaukee, WI, USA) with a low-energy, high-resolution collimator, a 20% symmetric window at 140 keV, and data were stored in a 64 × 64 matrix. X-ray-based attenuation correction was performed as reported previously.<sup>10</sup> Image analysis was performed using a commercially available software package (Cedars QGS/QPS; Cedars-Sinai Medical Center, Los Angeles, CA, USA). Reversible perfusion defects were identified as reported previously.<sup>11</sup> In brief, myocardial tomograms were divided into 20 segments for each patient. Segments were scored by consensus of two experienced readers using following five-point scoring system (0, normal; 1, equivocal; 2, moderate; 3, severe reduction in radioisotope uptake; and 4, absence of detectable tracer in a segment). A scan was categorized as abnormal if two or more segments had stress scores ≥ 2. A reversible perfusion defect was defined as one in which a stress defect was associated with a rest score ≤ 1 or a stress defect score of 4 with a rest score of 2. Only reversible defects were considered for further analysis as ischaemia-driven patient management is most evidence-based ascertaining best clinical practice.<sup>1,2</sup> Radiation dose for SPECT-MPI was calculated as <sup>99m</sup>Tc-tetrofosmin activity times 7.9 mSv/GBq.

### Coronary computed tomography angiography

All scans were performed on a 64-detector CT scanner (LightSpeed VCT, GE Healthcare) with helical scanning (until 2007; *n* = 241) or prospective (from 2007; *n* = 61) ECG-triggering as previously described in detail.<sup>6,12,13</sup> To achieve a target heart rate <65 b.p.m., intravenous metoprolol (5–20 mg) was administered prior to the CCTA examination if necessary. Furthermore, all patients received 2.5 mg sublingual isosorbiddinitrate 2 min prior to the scan.

The CCTA data sets were analysed using axial source images, multi-planar reformations, and thin-slab maximum intensity projections on a remote workstation (Advantage workstation 4.3, GE Healthcare). Coronary lesions were visually assessed with regard to luminal stenosis. A diameter stenosis ≥ 50% was considered clinically significant. Effective radiation dose for CCTA was estimated as dose–length product times a conversion coefficient for the chest *k* = 0.014 mSv/(mGy cm).<sup>14</sup>

### Image fusion

The image fusion of SPECT with CCTA was performed on a dedicated workstation (Advantage Workstation 4.3, GE Healthcare) using the CardIQ Fusion software package (GE Healthcare) as previously described in detail<sup>5</sup> (Figure 1). In brief, the fusion software provides tools for the optimal alignment of axial source SPECT and CCTA images and for SPECT image projection on the left ventricular (LV) epicardial surface. The window presets for the colour scale projected on the LV epicardium are adopted from the corresponding separate SPECT images and remain unchanged during the fusion process. The three-dimensional (3D) volume-rendered fusion images were displayed in different views including anterior, posterior, lateral, and



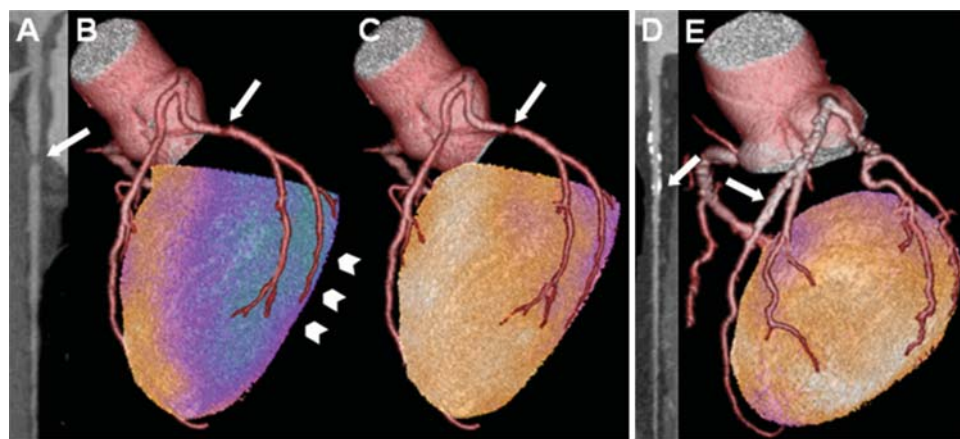

**Figure 1** Visualization of matched and unmatched cardiac hybrid images. Cardiac hybrid single-photon emission computed tomography/coronary computed tomography angiography images of a 40-year-old patient show a stenosis [(A), arrow] and a matched anterolateral reversible perfusion defect [arrowhead; stress (B)/rest (C)], whereas the hybrid image of a 59-year-old patient shows an unmatched finding, i.e. stenosis in coronary computed tomography angiography [(D), arrow] but no findings in the hybrid image (E).

apical views. The right ventricle could be faded away by a cardiac transparency tool for better visualization of the septal wall.

### Data interpretation

The fused SPECT and CCTA images were analysed by consensus of two experienced nuclear cardiologists with regard to reversible perfusion defects and morphologically significant lesions ( $\geq 50\%$ ). A matched hybrid imaging finding was defined as a reversible SPECT-MPI defect in a territory subtended by a coronary artery with a significant stenosis. All other combinations of pathological findings were classified as unmatched. Thus, in order to assess the prognostic value of hybrid imaging, all patients were assigned to one of the following three categories: (i) matched: CCTA and matched (reversible) SPECT findings as defined above; (ii) unmatched: any unmatched pathological finding from CCTA and/or SPECT; and (iii) normal: i.e. normal CCTA or any luminal narrowing  $<50\%$  and no (fixed or reversible) defect by SPECT. Figure 1 illustrates a patient with matched and a patient with unmatched findings.

### Statistical analysis

SPSS software (SPSS 15.0, SPSS Inc.) was used for statistical testing. Quantitative variables were expressed as median and range and categorical variables as frequencies or percentages. *P*-values for continuous variables were calculated by one-way ANOVA. *P*-values for categorical variables were calculated by the  $\chi^2$  test. Differences in event-free survival over time were analysed by the Kaplan–Meier method. The log-rank test was used to compare the survival curves. Univariate and multivariate Cox's proportional hazard regression models were used to identify independent predictors of cardiac events. Variables were selected in a stepwise forward selection manner; entry and retention sets with  $P < 0.05$  were considered to indicate a significant difference. Variables included in the models were age, male gender, more than two risk factors (i.e. hypertension, hypercholesterolaemia, smoking, diabetes mellitus, and a positive family history for CAD), abnormal perfusion, stenosis  $\geq 50\%$ , and a matched hybrid finding. A variable's risk was expressed as hazard ratio with corresponding 95% confidence interval. *P*-values from two-sided tests of  $<0.05$  were considered statistically significant.

## Results

### Patient characteristics

Single-photon emission computed tomography and CCTA were performed in 335 patients. Follow-up was successful in 324 patients (97%). Of these, 22 patients were excluded due to early revascularization ( $<30$  days). Baseline characteristics of the remaining 302 patients included in the final analysis are given in Table 1.

### Single-photon emission computed tomography and coronary computed tomography angiography findings

Single-photon emission computed tomography revealed normal perfusion in 244 patients (81%). An abnormal perfusion was found in 58 patients (19%), of which 40 patients (13%) had a partially ( $n = 6$ ) or fully ( $n = 34$ ) reversible defect. A normal CCTA examination (i.e. no coronary wall changes or non-stenotic coronary plaques) was observed in 198 patients (66%). Coronary computed tomography angiography identified a significant stenosis in 104 patients (34%). Matched pathological hybrid findings (significant CCTA stenosis with a reversible MPI defect) were observed in 37 patients (12%). Unmatched findings were present in 69 patients (22%), whereas the remaining patients were normal by both imaging methods ( $n = 196$ , 67%). Among the 69 patients with unmatched findings, the abnormal finding was confined to SPECT in 2 (reversible defects) and to CT in 66 patients (including 18 patients with fixed defects in SPECT), whereas a pathological finding was found in both SPECT (reversible defects) and CCTA but in non-corresponding territories in 1 patient.

The estimated radiation dose for the CCTA was  $15.0 \pm 4.9$  mSv when helical scanning was used ( $n = 241$ ). After introducing prospective triggering for CCTA, the effective radiation dose was  $1.8 \pm 0.6$  mSv ( $n = 61$ ). The respective value for stress/rest SPECT-MPI was  $10.3 \pm 1.8$  mSv.

**Table 1** Baseline characteristics

	All	Normal	Unmatched	Matched	P-value
n	302	196	69	37	
Age (years)	61 ± 11	60 ± 11	64 ± 9	66 ± 10	<0.001
Males, n (%)	202 (67)	115 (59)	60 (87)	27 (73)	<0.001
Risk factors, n (%)					
Hypertension	171 (57)	111 (57)	38 (55)	22 (59)	0.910
Dyslipidaemia	136 (45)	74 (38)	40 (58)	22 (59)	0.003
Diabetes	43 (14)	21 (11)	15 (22)	7 (19)	0.054
Smoking	85 (28)	44 (22)	28 (41)	13 (35)	0.009
Positive family history	82 (27)	45 (23)	23 (33)	14 (38)	0.074
Obesity (BMI ≥ 30)	59 (20)	41 (21)	9 (13)	9 (24)	0.269
Pre-test likelihood of CAD, n (%)					
Low	26 (9)	22 (11)	3 (4)	1 (3)	0.085
Intermediate	229 (76)	145 (74)	57 (83)	27 (73)	0.323
High	47 (15)	29 (15)	9 (13)	9 (24)	0.275

CAD, coronary artery disease; BMI, body mass index.

**Outcome data**

During a median follow-up of 2.8 years (25th–75th percentile: 1.9–3.6 years), 69 MACE occurred in 47 patients (16%), including 12 all-cause deaths and 8 non-fatal MIs. In the matched group, 21 MACE occurred; of which, for 5 MACE, no information was available on whether the event occurred in the target vessel with the matched finding or not (4 deaths without autopsy and 1 hospitalization for angina pectoris without coronary angiography). For the remaining 16 MACE, we could (angiographically) assign 13 to the index vessel identified by hybrid images, whereas in 3 patients with angiographic total occlusion, the neighbouring artery was revascularized, as origin of collaterals serving the target territory. A total of 42 invasive coronary angiograms were performed during follow-up.

According to the Kaplan–Meier curves, the most favourable event-free survival was found in the normal followed by the unmatched group, whereas the matched group had the most unfavourable outcome with regard to death and non-fatal MI ( $P < 0.005$ ; Figure 2A) and combined MACE ( $P < 0.001$ ; Figure 2B). The predictive value of matched SPECT/CCTA findings proved to be significant by Cox’s regression analysis ( $P < 0.001$ ; Table 2). In addition, by multivariate analysis, the presence of a matched finding was confirmed as an independent predictor of combined MACE ( $P < 0.01$ ), although this fell short of statistical significance for death and non-fatal MI. When the matched findings were expanded to include fixed defects, this turned to significance (multivariate hazard ratio 5.44,  $P < 0.005$ ), reflecting the fact that infarct tissue contributes to a significant risk of future events, although there is less certainty about the appropriateness of target vessel revascularization of infarcted territories.

Finally, the overall annual rate of death or MI was 2.2%. First-year rates of death or MI were 8.1, 5.8, and 1.0% for patients with matched, unmatched, and normal findings, respectively, whereas the first-year rates of MACE were 27.0, 11.7, and 2.1%

for the respective patient groups. Similarly, in patients with matched hybrid findings, the annual rate of death or MI was highest at 6.0%, whereas for patients with unmatched and normal findings, the respective values were 2.8 and 1.3% ( $P < 0.005$ ; Figure 3A). The respective values for annual rate of MACE were 21.0, 7.8, and 2.2% ( $<0.001$ ; Figure 3B).

**Discussion**

Our results demonstrate that cardiac hybrid imaging with fused SPECT/CCTA allows improved risk stratification in patients with known or suspected CAD as a matched finding on hybrid image is a strong predictor of MACE. Although in the past years a number of studies have reported on the added diagnostic value of cardiac hybrid imaging,<sup>6,7,15</sup> the present study is the first to document the prognostic value of the concurrent fused assessment of coronary morphology and myocardial perfusion. In fact, the results of the present study reveal that patients with stenosis in CCTA and a matched reversible perfusion defect in SPECT are at highest risk for future cardiac events.

Recommendations for the interventional coronary catheterization<sup>1</sup> suggest for best clinical practice that the addition of coronary physiological measurements should complement traditional angiographic information because this is essential for evidence-based accurate clinical decision-making as has been recently underlined by the prospective randomized FAME trial.<sup>2</sup> Combining MPI with CCTA allows non-invasive comprehensive CAD assessment which may contribute to avoid unnecessary invasive angiographies.<sup>3,6</sup> Accordingly, hybrid imaging has shown to provide an added diagnostic information for culprit lesion identification and for guiding target vessel revascularization.<sup>6</sup> The present data extend these findings, documenting that hybrid images allow accurate risk stratification.

A wealth of data has been published on the diagnostic accuracy and the prognostic value of MPI. In contrast, only limited data are



available on the prognostic value of anatomic imaging with CCTA<sup>16–18</sup> or on the combination of CT and SPECT.<sup>19</sup> In patients with overall risk comparable to our study population, annual rates of death or MI between 4.3<sup>20</sup> and 5.1%<sup>21</sup> have been reported for MPI abnormalities and between 2.7<sup>18</sup> and 5.3%<sup>17</sup> for significant

lesions in CCTA. The annual rate of death or MI for matched findings in the present study (6.0%) lies above this range, suggesting the superiority of hybrid imaging for risk stratification. This superiority may at least in part be due to the fact that 3D hybrid imaging provides additional information about haemodynamic lesion relevance and facilitates lesion interpretation by allowing exact allocation of perfusion defects to its subtending coronary artery. This cannot reliably be achieved by mental integration of the side-by-side CCTA and SPECT-MPI scan results as recently reported, because standard myocardial distribution territories correspond in only 50–60% with the real anatomic coronary tree.<sup>6</sup> Although in a low pre-test-probability population, a CCTA alone may be appropriate to rule out CAD, the identification of matched findings by hybrid imaging in an intermediate-risk population such as in the present study allows discriminating patients with substantial risk exceeding considerably the margin set to define 'high risk' by the ACC/AHA guidelines for stable angina at 3–5%.<sup>22</sup> In order to provide clinically meaningful information on haemodynamically relevant lesions in the present study, only reversible SPECT-MPI findings were considered as a matched finding because ischaemia in territories subtended by stenotic coronaries constitutes an indication for revascularization, whereas scar tissue does not. Our results support the clinical importance of functional lesion characterization particularly for prognostically relevant target vessel revascularization and confirm that also fixed defects confer a predictive value for adverse events.

In addition to its prognostic value, hybrid imaging on hybrid devices or in dedicated imaging facilities with stand-alone scanners may confer the advantage of increasing the probability that patients are getting a comprehensive anatomic and functional non-invasive assessment before being sent to invasive catheterization. This could contribute to substantially increase the currently reported low yield of elective diagnostic invasive coronary angiography<sup>23</sup> and potentially facilitate evidence-based coronary interventions.<sup>2,3</sup>

## Study limitations

We acknowledge the following limitations: first, all-cause mortality was used although this is not a direct cardiac endpoint. However, an important advantage of all-cause death is the fact that it is easily ascertained, it is not affected by adjudication bias, and therefore constitutes the most valid endpoint.<sup>24</sup> Secondly, the patients

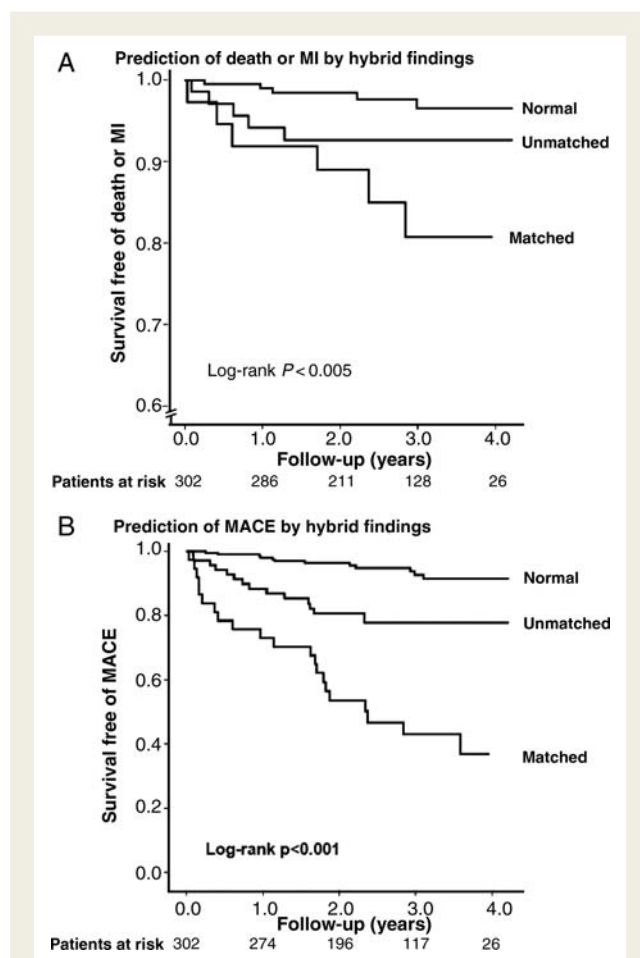

**Figure 2** The Kaplan–Meier survival curves showing the prognostic value of cardiac hybrid imaging. Cardiac hybrid findings predict (A) all-cause death or non-fatal myocardial infarction (MI) and (B) major adverse cardiac events (death, MI, unstable angina requiring hospitalization, and coronary revascularization).

**Table 2** Predictors of events at univariate and multivariate analyses ( $n = 302$ )

Predictors	MACE				Death or MI	
	Univariate HR (95% CI)	P-value	Multivariate HR (95% CI)	P-value	Univariate HR (95% CI)	P-value
Age	1.04 (1.01–1.07)	0.005	NA	NS	1.09 (1.03–1.14)	0.002
Male gender	1.29 (0.68–2.45)	0.433	NA	NS	2.12 (0.60–7.44)	0.241
≥3 risk factors	2.62 (1.48–4.65)	<0.001	NA	NS	3.74 (1.39–10.05)	0.009
Reversible perfusion defect	6.23 (3.51–11.08)	<0.001	NA	NS	3.88 (1.41–10.68)	0.009
Stenosis ≥50%	6.56 (3.46–12.45)	<0.001	3.12 (1.56–6.23)	<0.001	4.83 (1.68–13.91)	0.006
Matched SPECT/CCTA finding	7.48 (4.21–13.29)	<0.001	3.80 (1.76–8.21)	0.002	4.49 (1.63–12.37)	0.005

MACE, major adverse cardiac events; MI, non-fatal myocardial infarction; HR, hazard ratio; CI, confidence interval; NA, not applicable.



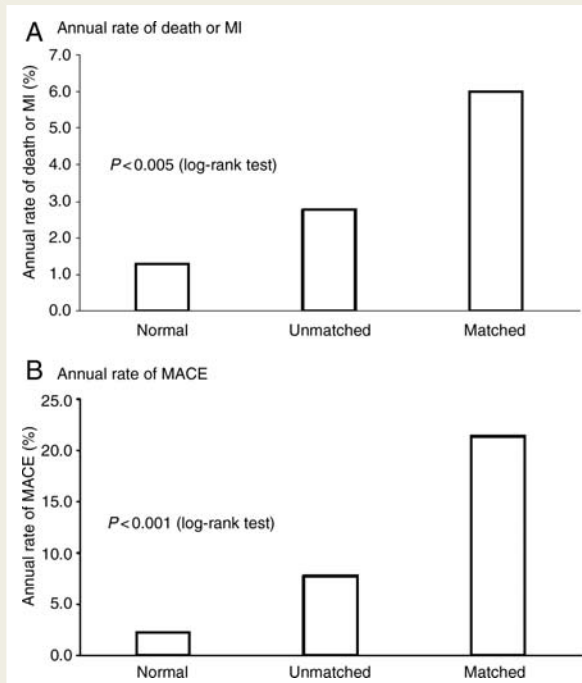

**Figure 3** Annual event rate according to hybrid findings. Patients with matched hybrid findings have a higher annual rate of death or non-fatal myocardial infarction (MI) (A) as well as a higher annual MACE rate (B) than patients with unmatched or normal findings. MACE, major adverse cardiac event.

group with matched hybrid findings was relatively small. This is due to the fact that the probability of early coronary revascularization (defined as exclusion criteria) is much higher in patients with matched findings. Hence, many of these patients with highest risk were excluded from further outcome analysis which leads to an underestimation of the risk assessment. Nevertheless, there was good risk discrimination between the matched and the other groups, further supporting our results. Thirdly, in the univariate analysis, the presence of ischaemia was an independent predictor of adverse outcome, although this fell short of statistical significance for the multivariate analysis in contrast to the previous studies. This is at least in part due to the fact that the present study included into the multivariate analysis CCTA, hybrid, and MPI imaging results, i.e. findings which are linked by interaction. Fourthly, the additive radiation burden from combined SPECT and CCTA is a limitation and may have hampered its widespread use in daily clinical practice. However, the radiation dose can be decreased significantly when dedicated dose reduction techniques are implemented for SPECT<sup>25,26</sup> and CCTA.<sup>13,27</sup> In fact, the last 61 patients of the present study were scanned using prospective ECG triggering, resulting in an average radiation dose of  $1.8 \pm 0.6$  mSv for the CCTA. Combined with new SPECT protocols including low-dose and stress-only MPI scanning,<sup>12,25</sup> radiation dose optimization allows to reach values below 5 mSv for hybrid SPECT/CCTA scanning.<sup>28</sup> These dose reductions may improve the clinical value of hybrid imaging, as the balance of harms and benefits is shifted to the favourable end allowing such combined non-invasive

assessment of CAD to gain importance. Finally, data for MPI and CCTA were acquired on separate stand-alone scanners and hybrid images obtained by software fusion whereby misalignment could result in mismatch. The fact that despite potential misalignment matched findings allowed good risk stratification further strengthens our results. In addition, the accuracy of the fusion software and its clinical validity has been previously validated.<sup>5,6</sup>

## Conclusions

This is the first study to show the independent prognostic value of cardiac hybrid imaging findings. The unique advantage of cardiac hybrid imaging is the complete non-invasive assessment of anatomic and functional data. By revealing both coronary stenosis and its functional relevance, the hybrid approach can provide comprehensive information to guide management decisions in CAD patients. This, however, requires further validation in multicentre studies. In addition to being intuitively convincing and to providing incremental diagnostic information on functionally relevant coronary stenosis,<sup>6</sup> the present study documents that cardiac hybrid imaging integrating SPECT with CCTA allows improved risk stratification.

## Acknowledgements

We are grateful to Patrick von Schulthess, Ennio Mueller, Edlira Loga, Mirjam De Bloeme, Raji Kanagasabai, and Désirée Beutel for their excellent technical support.

## Funding

The study was supported by a grant from the Swiss National Science Foundation.

**Conflict of interest:** none declared.

## References

- Kern MJ, Lerman A, Bech JW, De Bruyne B, Eeckhout E, Fearon WF, Higano ST, Lim MJ, Meuwissen M, Piek JJ, Pijls NHJ, Siebes M, Spaan JAE. Physiological assessment of coronary artery disease in the cardiac catheterization laboratory—a scientific statement from the American Heart Association Committee on Diagnostic and Interventional Cardiac Catheterization, Council on Clinical Cardiology. *Circulation* 2006;**114**:1321–1341.
- Tonino PA, De Bruyne B, Pijls NH, Siebert U, Ikeno F, van't Veer M, Klauss V, Manoharan G, Engstrom T, Oldroyd KG, Ver Lee PN, MacCarthy PA, Fearon WF. Fractional flow reserve versus angiography for guiding percutaneous coronary intervention. *N Engl J Med* 2009;**360**:213–224.
- Gaemperli O, Husmann L, Schepis T, Koepfli P, Valenta I, Jenni W, Alkadhi H, Lüscher TF, Kaufmann PA. Coronary CT angiography and myocardial perfusion imaging to detect flow-limiting stenoses: a potential gatekeeper for coronary revascularization? *Eur Heart J* 2009;**30**:2921–2929.
- Namdar M, Hany TF, Koepfli P, Siegrist PT, Burger C, Wyss CA, Lüscher TF, von Schulthess GK, Kaufmann PA. Integrated PET/CT for the assessment of coronary artery disease: a feasibility study. *J Nucl Med* 2005;**46**:930–935.
- Gaemperli O, Schepis T, Kalff V, Namdar M, Valenta I, Stefani L, Desbiolles L, Leschka S, Husmann L, Alkadhi H, Kaufmann PA. Validation of a new cardiac image fusion software for three-dimensional integration of myocardial perfusion SPECT and stand-alone 64-slice CT angiography. *Eur J Nucl Med Mol Imaging* 2007;**34**:1097–1106.
- Gaemperli O, Schepis T, Valenta I, Husmann L, Scheffell H, Duerst V, Eberli FR, Lüscher TF, Alkadhi H, Kaufmann PA. Cardiac image fusion from stand-alone SPECT and CT: clinical experience. *J Nucl Med* 2007;**48**:696–703.
- Santana CA, Garcia EV, Faber TL, Sirineni GK, Esteves FP, Sanyal R, Halkar R, Ornelas M, Verdes L, Lerakis S, Ramos JJ, Aguade-Bruix S, Cuellar H, Candell-Riera J, Raggi P. Diagnostic performance of fusion of myocardial perfusion imaging (MPI) and computed tomography coronary angiography. *J Nucl Cardiol* 2009;**16**:201–211.

8. Thygesen K, Alpert JS, White HD. Universal definition of myocardial infarction. *J Am Coll Cardiol* 2007;**50**:2173–2195.
9. Diamond GA, Forrester JS. Analysis of probability as an aid in the clinical diagnosis of coronary-artery disease. *N Engl J Med* 1979;**300**:1350–1358.
10. Fricke E, Fricke H, Weise R, Kammeier A, Hagedorn R, Lotz N, Lindner O, Tschöpe D, Burchert W. Attenuation correction of myocardial SPECT perfusion images with low-dose CT: evaluation of the method by comparison with perfusion PET. *J Nucl Med* 2005;**46**:736–744.
11. Berman DS, Kiat H, Friedman JD, Wang FP, van Train K, Matzer L, Maddahi J, Germano G. Separate acquisition rest thallium-201/stress technetium-99m sestamibi dual-isotope myocardial perfusion single-photon emission computed tomography: a clinical validation study. *J Am Coll Cardiol* 1993;**22**:1455–1464.
12. Husmann L, Herzog BA, Gaemperli O, Tatsugami F, Burkhard N, Valenta I, Veit-Haibach P, Wyss CA, Landmesser U, Kaufmann PA. Diagnostic accuracy of computed tomography coronary angiography and evaluation of stress-only single-photon emission computed tomography/computed tomography hybrid imaging: comparison of prospective electrocardiogram-triggering vs. retrospective gating. *Eur Heart J* 2009;**30**:600–607.
13. Husmann L, Valenta I, Gaemperli O, Adda O, Treyer V, Wyss CA, Veit-Haibach P, Tatsugami F, von Schulthess GK, Kaufmann PA. Feasibility of low-dose coronary CT angiography: first experience with prospective ECG-gating. *Eur Heart J* 2008;**29**:191–197.
14. Einstein AJ, Moser KW, Thompson RC, Cerqueira MD, Henzlova MJ. Radiation dose to patients from cardiac diagnostic imaging. *Circulation* 2007;**116**:1290–1305.
15. Sato A, Nozato T, Hikita H, Miyazaki S, Takahashi Y, Kuwahara T, Takahashi A, Hiroe M, Aonuma K. Incremental value of combining 64-slice computed tomography angiography with stress nuclear myocardial perfusion imaging to improve noninvasive detection of coronary artery disease. *J Nucl Cardiol* 2010;**17**:19–26.
16. Gaemperli O, Valenta I, Schepis T, Husmann L, Scheffel H, Desbiolles L, Leschka S, Alkadhi H, Kaufmann PA. Coronary 64-slice CT angiography predicts outcome in patients with known or suspected coronary artery disease. *Eur Radiol* 2008;**18**:1162–1173.
17. Min JK, Shaw LJ, Devereux RB, Okin PM, Weinsaft JW, Russo DJ, Lippolis NJ, Berman DS, Callister TQ. Prognostic value of multidetector coronary computed tomographic angiography for prediction of all-cause mortality. *J Am Coll Cardiol* 2007;**50**:1161–1170.
18. Chow BJ, Wells GA, Chen L, Yam Y, Galiwango P, Abraham A, Sheth T, Dennie C, Beanlands RS, Ruddy TD. Prognostic value of 64-slice cardiac computed tomography severity of coronary artery disease, coronary atherosclerosis, and left ventricular ejection fraction. *J Am Coll Cardiol* 2010;**55**:1017–1028.
19. van Werkhoven JM, Schuijf JD, Gaemperli O, Jukema JW, Boersma E, Wijns W, Stolzmann P, Alkadhi H, Valenta I, Stokkel MP, Kroft LJ, de Roos A, Pundziute G, Scholte A, van der Wall EE, Kaufmann PA, Bax JJ. Prognostic value of multislice computed tomography and gated single-photon emission computed tomography in patients with suspected coronary artery disease. *J Am Coll Cardiol* 2009;**53**:623–632.
20. Patel AD, Abo-Auda WS, Davis JM, Zoghbi GJ, Deierhoi MH, Heo J, Iskandrian AE. Prognostic value of myocardial perfusion imaging in predicting outcome after renal transplantation. *Am J Cardiol* 2003;**92**:146–151.
21. Schinkel AF, Elhendy A, van Domburg RT, Bax JJ, Roelandt JR, Poldermans D. Prognostic value of dobutamine-atropine stress (99m)Tc-tetrofosmin myocardial perfusion SPECT in patients with known or suspected coronary artery disease. *J Nucl Med* 2002;**43**:767–772.
22. Gibbons RJ, Abrams J, Chatterjee K, Daley J, Deedwania PC, Douglas JS, Ferguson TB Jr, Fihn SD, Fraker TD Jr, Gardin JM, O'Rourke RA, Pasternak RC, Williams SV. ACC/AHA 2002 guideline update for the management of patients with chronic stable angina—summary article: a report of the American College of Cardiology/American Heart Association Task Force on practice guidelines (Committee on the Management of Patients With Chronic Stable Angina). *J Am Coll Cardiol* 2003;**41**:159–168.
23. Patel MR, Peterson ED, Dai D, Brennan JM, Redberg RF, Anderson HV, Brindis RG, Douglas PS. Low diagnostic yield of elective coronary angiography. *N Engl J Med* 2010;**362**:886–895.
24. Hachamovitch R, Di Carli MF. Methods and limitations of assessing new noninvasive tests: Part II: outcomes-based validation and reliability assessment of noninvasive testing. *Circulation* 2008;**117**:2793–2801.
25. Herzog BA, Husmann L, Buechel RR, Pazhenkottil AP, Burger IA, Valenta I, Altorfer U, Wolfrum M, Nkoulou RN, Ghadri JR, Wyss CA, Kaufmann PA. Rapid cardiac hybrid imaging with minimized radiation dose for accurate non-invasive assessment of ischemic coronary artery disease. *Int J Cardiol* 2010; doi:10.1016/j.ijcard.2010.08.023.
26. Pazhenkottil AP, Herzog BA, Husmann L, Buechel RR, Burger IA, Valenta I, Landmesser U, Wyss CA, Kaufmann PA. Non-invasive assessment of coronary artery disease with CT coronary angiography and SPECT: a novel dose-saving fast-track algorithm. *Eur J Nucl Med Mol Imaging* 2010;**37**:522–527.
27. Herzog BA, Husmann L, Burkhard N, Gaemperli O, Valenta I, Tatsugami F, Wyss CA, Landmesser U, Kaufmann PA. Accuracy of low-dose computed tomography coronary angiography using prospective electrocardiogram-triggering: first clinical experience. *Eur Heart J* 2008;**29**:3037–3042.
28. Herzog BA, Husmann L, Landmesser U, Kaufmann PA. Low-dose computed tomography coronary angiography and myocardial perfusion imaging: cardiac hybrid imaging below 3mSv. *Eur Heart J* 2009;**30**:644.