



**University of  
Zurich**<sup>UZH</sup>

**Zurich Open Repository and  
Archive**

University of Zurich  
University Library  
Strickhofstrasse 39  
CH-8057 Zurich  
[www.zora.uzh.ch](http://www.zora.uzh.ch)

---

Year: 2011

---

## **NEK1 mutations cause short-rib polydactyly syndrome type majewski**

Thiel, C ; Kessler, K ; Giessler, A ; Dimmler, A ; Shalev, S A ; von der Haar, S ; Zenker, M ; Zahnleiter, D ; Stöss, H ; Beinder, E ; Abou Jamra, R ; Ekici, A ; Schröder-Kress, N ; Aigner, T ; Kirchner, T ; Reis, A ; Brandstätter, J H ; Rauch, A

**Abstract:** Defects of ciliogenesis have been implicated in a wide range of human phenotypes and play a crucial role in signal transduction and cell-cycle coordination. We used homozygosity mapping in two families with autosomal-recessive short-rib polydactyly syndrome Majewski type to identify mutations in NEK1 as an underlying cause of this lethal osteochondrodysplasia. NEK1 encodes a serine/threonine kinase with proposed function in DNA double-strand repair, neuronal development, and coordination of cell-cycle-associated ciliogenesis. We found that absence of functional full-length NEK1 severely reduces cilia number and alters ciliar morphology in vivo. We further substantiate a proposed digenic diallelic inheritance of ciliopathies by the identification of heterozygous mutations in NEK1 and DYNC2H1 in an additional family. Notably, these findings not only increase the broad spectrum of ciliar disorders, but suggest a correlation between the degree of defective microtubule or centriole elongation and organization and the severity of the resulting phenotype.

DOI: <https://doi.org/10.1016/j.ajhg.2010.12.004>

Posted at the Zurich Open Repository and Archive, University of Zurich

ZORA URL: <https://doi.org/10.5167/uzh-47632>

Journal Article

Originally published at:

Thiel, C; Kessler, K; Giessler, A; Dimmler, A; Shalev, S A; von der Haar, S; Zenker, M; Zahnleiter, D; Stöss, H; Beinder, E; Abou Jamra, R; Ekici, A; Schröder-Kress, N; Aigner, T; Kirchner, T; Reis, A; Brandstätter, J H; Rauch, A (2011). NEK1 mutations cause short-rib polydactyly syndrome type majewski. *American Journal of Human Genetics*, 88(1):106-14.

DOI: <https://doi.org/10.1016/j.ajhg.2010.12.004>

# NEK1 Mutations Cause Short-Rib Polydactyly Syndrome Type Majewski

Christian Thiel,<sup>1,\*</sup> Kristin Kessler,<sup>1</sup> Andreas Giessler,<sup>2</sup> Arno Dimmler,<sup>3</sup> Stavit A. Shalev,<sup>4,5</sup> Sigrun von der Haar,<sup>6</sup> Martin Zenker,<sup>7</sup> Diana Zahnleiter,<sup>1</sup> Hartmut Stöss,<sup>8</sup> Ernst Beinder,<sup>9</sup> Rami Abou Jamra,<sup>1</sup> Arif B. Ekici,<sup>1</sup> Nadja Schröder-Kreß,<sup>2</sup> Thomas Aigner,<sup>10</sup> Thomas Kirchner,<sup>11</sup> André Reis,<sup>1</sup> Johann H. Brandstätter,<sup>2</sup> and Anita Rauch<sup>12</sup>

Defects of ciliogenesis have been implicated in a wide range of human phenotypes and play a crucial role in signal transduction and cell-cycle coordination. We used homozygosity mapping in two families with autosomal-recessive short-rib polydactyly syndrome Majewski type to identify mutations in *NEK1* as an underlying cause of this lethal osteochondrodysplasia. *NEK1* encodes a serine/threonine kinase with proposed function in DNA double-strand repair, neuronal development, and coordination of cell-cycle-associated ciliogenesis. We found that absence of functional full-length NEK1 severely reduces cilia number and alters ciliar morphology in vivo. We further substantiate a proposed digenic diallelic inheritance of ciliopathies by the identification of heterozygous mutations in *NEK1* and *DYNC2H1* in an additional family. Notably, these findings not only increase the broad spectrum of ciliar disorders, but suggest a correlation between the degree of defective microtubule or centriole elongation and organization and the severity of the resulting phenotype.

Many key developmental processes are maintained by regulation of cell-signaling pathways. A variety of the involved regulatory proteins localize to the cilium or the basal body of an individual cell and are important for correct body tissue patterning.<sup>1</sup> In principle, cilia are highly conserved, dynamic organelles initiated by the location of a basal body, composed of a pair of centrioles embedded in the pericentriolar material (PCM) and the axoneme to the cytoplasmic side of the cell membrane.<sup>2</sup> During ciliogenesis, new axonemal subunits elongate the cilia to the distal tip.<sup>3</sup> The assembly of the axonemal units divides the cilia into two main classes: motile cilia, with two central microtubules (9+2), and nonmotile or primary cilia, without central microtubules (9+0).<sup>3</sup> The formation and maintenance of the cilium is basically mediated by the dynamic, bidirectional process of intraflagellar transport (IFT).<sup>4</sup> Anterograde movement is driven by the heterotrimeric kinesin 2 motor, whereas retrograde transport is mediated by cytoplasmic dynein 2.<sup>5,6</sup> Although most vertebrate cells form at least one single, nonmotile primary cilium, only recently have the functions of cilia become widely recognized. Whereas motile cilia are involved in fluid flow, especially in epithelial and ependymal tissues,<sup>7</sup> nonmotile, primary cilia play an important role in signal transduction of the Hedgehog, Wnt planar cell polarity, and the platelet-derived growth factor (PDGF) pathways.<sup>1-3,8,9</sup> Additionally, as the primary cilium is reabsorbed before the cell is entering mitosis and the basal

body breaks down into the centrioles, absence of ciliary signaling is observed in uncontrolled cell division and cancer.<sup>10</sup>

Several disorders have been associated with defects of a variety of proteins involved in cilia formation, maintenance, and function.<sup>2,11</sup> These ciliopathies affect the IFT, components of the cilia, the basal body, or the centrosome, and many of the associated phenotypes include brain malformations, polydactyly, kidney cysts, retinal degeneration, and skeletal abnormalities (Table S1 available online).<sup>12,13</sup> In particular, this phenotypic spectrum is present among the patients with short-rib polydactyly syndromes (SRPS, Tables S2A and S2B).<sup>14</sup> This group constitutes the most frequent lethal autosomal-recessive osteochondrodysplasia and was formerly classified into four distinct types (type I, Saldino-Noonan [MIM 263530]; type II, Majewski [MIM 263520]; type III, Verma-Neumhoff [MIM 263510]; type IV, Beemer [MIM 269860]).<sup>15</sup> Types I and III have been recently grouped together. In addition, asphyxiating thoracic dystrophy (ATD [MIM 208500]) and Ellis-van Crefeld syndrome (EVC [MIM 225500]) are phenotypically related to the group of SRPS. From this group of disorders, the underlying cause has been identified for EVC (mutations in *EVC1* or *EVC2* in two-thirds of patients), and only recently have mutations in *IFT80* (MIM 611177) and *DYNC2H1* (MIM 603297) been identified in a small subset of patients with ATD and SRPS type III.<sup>16-18</sup> Both proteins are involved in anterograde and retrograde IFT.

<sup>1</sup>Institute of Human Genetics, University Hospital Erlangen, Friedrich-Alexander University Erlangen-Nuremberg, 91054 Erlangen, Germany; <sup>2</sup>Animal Physiology, Friedrich-Alexander University Erlangen-Nuremberg, 91058 Erlangen, Germany; <sup>3</sup>Institute of Pathology, St. Vincentius Hospital, 76137 Karlsruhe, Germany; <sup>4</sup>Genetic Institute, Emek Medical Center, 18101 Afeka, Israel; <sup>5</sup>Rappaport Faculty of Medicine, Technion-Israel Institute of Technology, 31906 Haifa, Israel; <sup>6</sup>Private Clinic Kossakiewicz, 90402 Nuremberg, Germany; <sup>7</sup>Institute of Human Genetics, Otto-von-Guericke University Magdeburg, 39120 Magdeburg, Germany; <sup>8</sup>Institute of Pathology, St. Johannisstift, 33098 Paderborn, Germany; <sup>9</sup>Department of Obstetrics, University Hospital, 8091 Zurich, Switzerland; <sup>10</sup>Institute of Pathology, University of Leipzig, 04103 Leipzig, Germany; <sup>11</sup>Institute of Pathology, Ludwig-Maximilians University Munich, 80337 Munich, Germany; <sup>12</sup>Institute of Medical Genetics, University of Zurich, 8603 Schwerzenbach-Zurich, Switzerland

\*Correspondence: christian.thiel@uk-erlangen.de

DOI 10.1016/j.ajhg.2010.12.004. ©2011 by The American Society of Human Genetics. All rights reserved.



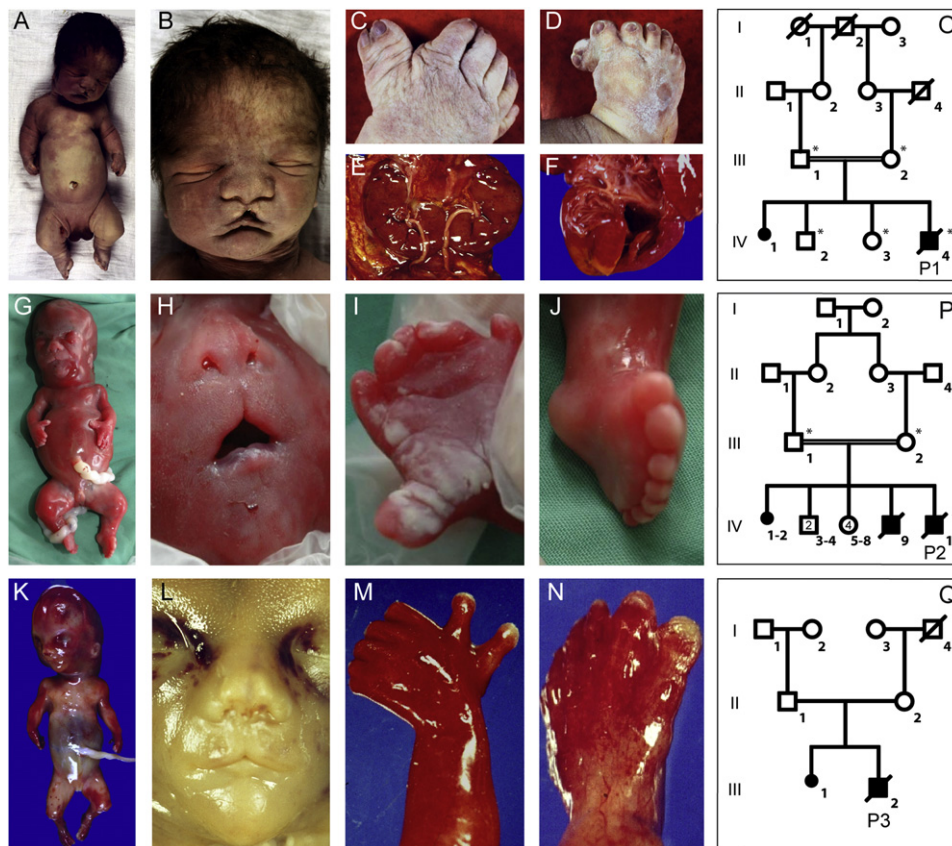

**Figure 1. Morphological Features of the Investigated Patients with SRPS Type Majewski**

(A–F) The affected individual of the consanguineous family 1 was born at 36 wk of gestation and deceased 1 hr postpartum. Clinical evaluation showed severe extreme shortening of the ribs with a narrow thorax, a bulging forehead, a depressed nasal bridge, and median cleft (B); extreme pre- and postaxial polysyndactyly with seven fingers and toes (C, D); horseshoe configuration with fused lower parts of both kidneys (E); and a small ventricular septal defect and open foramen ovale of the heart (F).

(G–J) Similar clinical features were observed in the affected individual of family 2 (G–J) at 21 wk of gestation and the affected individual of family 3 (K–N) at 19 wk of gestation, with hydropic fetus, flat nose and median cleft, high and broad forehead, and mild microretrognathia, as well as pre- and postaxial polysyndactyly in both hands and feet.

(O–Q) Pedigrees of the investigated family 1 (O), family 2 (P), and family 3 (Q). Individuals marked with asterisks were included in the linkage analysis.

We investigated probands (IV-4 in Figure 1O, IV-10 in Figure 1P, and III-2 in Figure 1Q) of three independent families: two consanguineous families (families 1 and 2) of Turkish and Bedouin (Arab Moslem nomadic group) origin and one nonconsanguineous family (family 3) of German origin, with one affected child each (Figure 1). This study was approved by the ethical review board of the Friedrich-Alexander University Erlangen-Nuremberg, and clinical classification was performed according to Majewski et al.<sup>19</sup> and a personal communication with Frank Majewski.

All affected individuals had a narrow thorax with hypoplastic lungs, extreme polysyndactyly, disproportionate dwarfism, and median cleft lip and palate (Figure 1). In addition, the affected individual of family 1 (IV-4 in Figure 1O) presented with a ventriculoseptal defect and cystic kidneys. In accordance with the classification of SRPS type II (Majewski), radiographic hallmarks of all probands included shortened and horizontal ribs, squared scapulae and elevated clavicles with lateral kinking,

normal spine and pelvis configuration, and shortening of the bones of all four extremities, with extreme reduction of tibial bone length (Figure 2, Table S2B).

By histological examination of probands 1 (IV-4 in Figure 1O) and 3 (III-2 in Figure 1Q) we found retardation in endochondral ossification with persistence of hypertrophic chondrocytes within the trabecular bone and almost complete lack of column formation of the epiphyseal zone, as well as heterotopic endochondral ossification in the tibial bone in probands 1 and 3 (Figure 3). In addition, rib bones of the affected individual of family 1 showed a thin and highly disorganized growth zone arranged in a semicircle.

After excluding mutations in *IFT80* (NM\_001190241.1, NM\_020800.2) and *DYNC2H1* (NM\_001080463.1) in families 1 and 2 by Sanger sequencing, we aimed at identifying the underlying molecular basis of SRPS type II through genome-wide linkage analysis and homozygosity mapping by using Affymetrix 6.0 SNP arrays in these two consanguineous families (Figure 4A). For parametric multi-point linkage analysis and haplotype-structure analysis, we



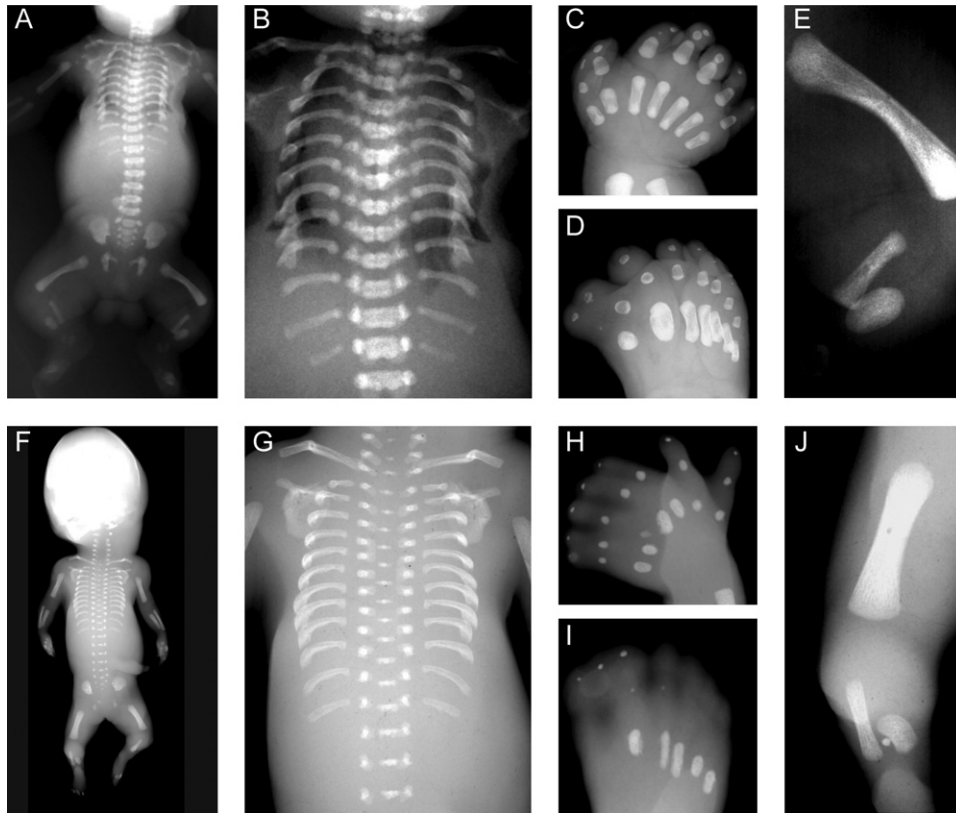

**Figure 2. Radiographic Features of the Investigated Patients with SRPS Type Majewski**

Both affected individuals, from family 1 (A–E) and family 3 (F–J), presented with severely shortened and horizontal ribs (A, B, F, G), squared scapulae and elevated clavicles with lateral kinking (A, F), normal vertebral column and pelvis and regular metaphyseal margins of the tubular bones, incompletely calcified and irregularly shaped metacarpal and metatarsal bones (C, D, H, I), shortened humerus and femurs, and extreme shortening of the tibial bones.

used the programs Allegro,<sup>20,21</sup> Merlin,<sup>22</sup> and easyLinkage-Plus<sup>23</sup> under the assumption of an autosomal-recessive mode of inheritance with 100% penetrance, disease-allele frequency of 0.01%, and at least 0.01 cM intermarker distance. Haplotypes were visualized with the HaploPainter program.<sup>24</sup> We identified one linked interval with a maximum LOD score (HLOD) of 2.95 representing 17.36 Mb/18.65 cM on chromosome 4, encompassing 38 genes (Figure 4A; see also Figure S1). To prioritize genes under the hypothesis of a defect in cilia function, we used known genes of the cilia proteome database<sup>25</sup> and compared them with the genes in our candidate interval using the ENDEAVOUR software<sup>26,27</sup> (Table S3). Additional phenotype information about orthologous genes highlighted the NIMA-related kinase 1 gene (*NEK1*) as a highly interesting candidate, because mutant mice (*kat/kat-2J*) homozygous for the orthologous gene *Nek1* show polycystic kidney disease, craniofacial anomalies, and growth reduction.<sup>28–30</sup> *NEK1* is composed of 34 exons encoding a 1258-amino-acid-long protein localized to the cilium basal body and is suggested to be involved in the coordination between the cilium and the cell cycle (Figures 4B and 4C).<sup>29</sup> Through Sanger sequencing analysis of *NEK1* (NM\_012224.1) we identified the homozygous nonsense mutation c.379C>T (p.Arg127X) resulting in a premature

stop codon in the affected individual of family 1 (IV-4 in Figure 1O) and the homozygous splice-site mutation c.869-2A>G in the affected individual of the second consanguineous family (IV-10 in Figure 1P) (Table 1, Figure S2B). In agreement with autosomal-recessive segregation, parents and unaffected siblings were heterozygous for the identified mutations. Both mutations were excluded in 378 and 370 control chromosomes of the corresponding ethnic origin. In addition to the splice-site mutation c.869-2A>G, we identified in the affected individual of family 2 (IV-10 in Figure 1P) a second homozygous variant, c.2680+5G>A, in which splice-site prediction was not conclusive, suggesting that c.869-2A>G is the main underlying cause of SRPS in this family. Because of the deleterious phenotype, RNA was available only for the affected individual of family 1. Quantitative real-time PCR analysis of *NEK1* (Taqman probe Hs01591486\_m1, Applied Biosystems) demonstrated a 64% reduction of cDNA levels in lymphoblastoid cell lines in the affected individual and 30%–40% reduction in the heterozygous parents, indicating only a partial nonsense-mediated mRNA decay of the c.379C>T nonsense mutant allele (Figure S3).

We were not able to prove the effect of the c.869-2A>G splice-site mutation in family 2, but several splice-site-modeling programs predict aberrant splicing of this





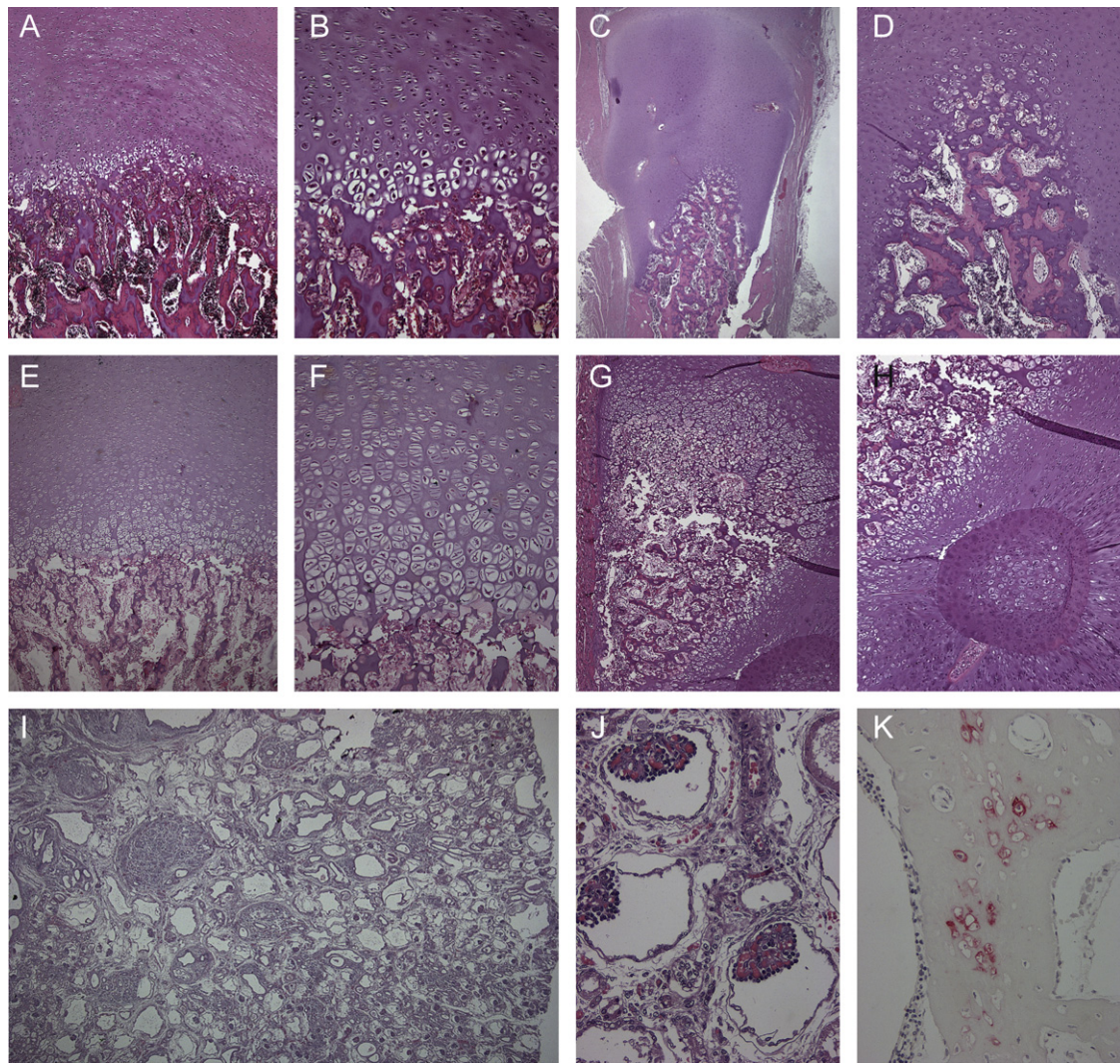

**Figure 3. Histological and Immunohistochemical Analysis**

(A, B, E, F) Normal resting cartilage and growth plates with disorganization of endochondral ossification in the affected individuals P1 (A, B) and P3 (E, F). Note the reduced number of chondrocytes in the epiphyseal zone of proliferation and the diminished cartilage-column formation of the growth zone.

(C, D) Additional lack of columnization of the enchondral ossification of the epiphyses of the ribs. Here, the growth zone was lined in a semicircle around the osseous center of the rib bone.

(G, H) The growing cartilage of the tibial bone formed a semicircle around the metadiaphyseal zone, with heterotopic ossification.

(I, J) Polycystic kidney disease was found in affected individual P1 with dilatated collecting tubules, glomerules of differing size, and well developed glomerules with dense convolutes of capillary vessels. (K) Immunohistochemical analysis showed small islands of persistent hypertrophic chondrocytes with expression of collagen X within osseous trabecules.

mutant allele (Table S4). The position is highly conserved throughout different species and is part of the 3' splice-site motif. In addition, there is no evidence for alternative splicing of exon 11, and skipping of this exon by the mutant allele is predicted to cause a premature stop codon.

Of note, the affected individual of the nonconsanguineous family 3 (III-2 in Figure 1Q) was heterozygous only for an insertion of one nucleotide: c.1640dup (p.Asn547-LysfsX2), resulting in a premature stop codon. No second mutation within the genomic and the promoter region of *NEK1* could be identified. Copy-number variation of the genomic *NEK1* region was excluded by molecular karyotyping with the use of the Affymetrix Cytogenetics

Whole-Genome 2.7M Array and the Affymetrix Chromosome Analysis Suite software. Even though a second, undetected mutation or smaller deletion of *NEK1* could not ultimately be excluded, sequencing of genes known to be mutated in SRPS disclosed the additional heterozygous missense variation of *DYNC2H1*: c.11747G>A (p.Gly3916Asp), affecting the exon 82 splice-acceptor site (Table 1, Figure S2B). Each parent was a carrier of one of these mutations, which were absent in 382 population-matched control chromosomes. Again, no second mutation or deletion was identified in *DYNC2H1*. Given that digenic diallelic inheritance has already been proposed for retinitis pigmentosa and Bardet-Biedl syndrome and



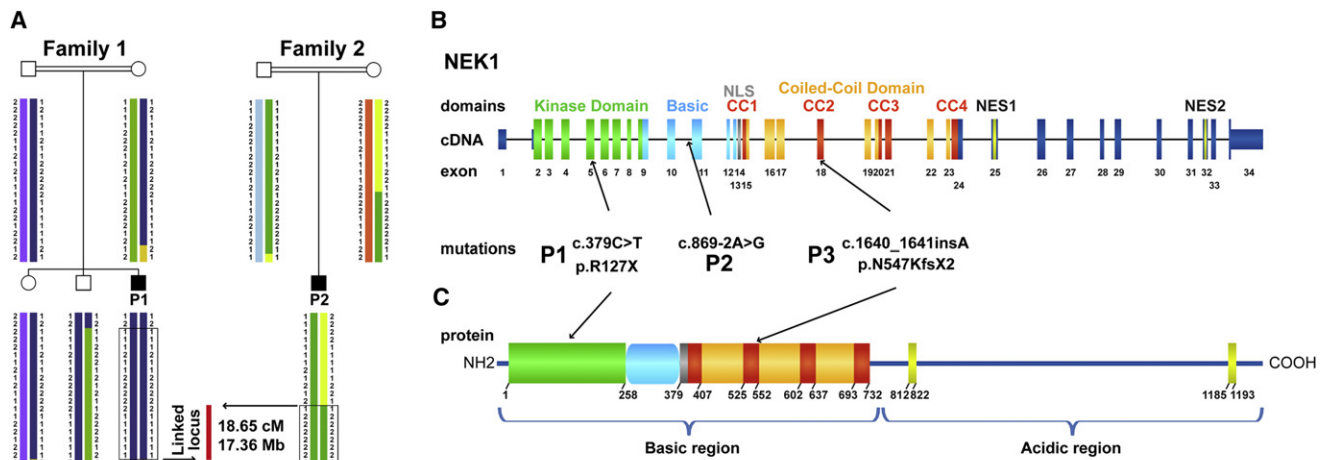

**Figure 4. Identification of *NEK1* Mutations as Underlying Cause of SRPS Majewski Type by Positional Cloning**

(A) Haplotype structure analysis in the two consanguineous families 1 and 2 refined a locus to 18.65 cM / 17.36 Mb by homozygosity mapping including 54 RefSeq and hypothetical genes on chromosome 4q32.1-q34.3.

(B) Sanger sequencing of the prioritized functional candidate gene *NEK1* revealed a homozygous nonsense mutation in P1 (p.R127X), a homozygous splice site mutation in P2 (c.869-2A>G), and a heterozygous insertion in P3 (c.1640\_1641insA).

(B, C) Schematic drawing of domain-coding exons according to the prediction of the domain structure in mice and protein mice-human homology. Abbreviations are as follows: kinase domain, N-terminal kinase domain (green); basic, basic domain (light blue); NLS, nuclear localization signal (gray); CC1-4, coiled-coil domains (red and orange); NES1-2, nuclear export sequence (yellow).

that digenic triallelic inheritance has been observed in other ciliopathies, these two aberrations might be disease causing in this affected individual through combined haploinsufficiency of cilia formation and IFT.<sup>31–33</sup> Apart from the lack of morphological cardiac and kidney abnormalities, this affected individual was otherwise clinically, histologically, and radiographically indistinguishable from the other two individuals with homozygous *NEK1* mutations. Homozygous *Dync2h1* genetrap or ENU-induced alleles in mice appeared to be null alleles leading to an abnormal brain morphology and frequent heart-looping reversal and are not viable.<sup>34,35</sup> Given that heterozygous *Dync2h1* and *Nek1* mice each seem not to show a specific phenotype, a knockout intercross mouse model in further studies might lead to a recognizable phenotype and therefore confirm digenic diallelic inheritance.

NEKs (NIMA-related kinases) represent an ancient family of serine/threonine kinases with proposed function in cell-cycle control and cilia regulation.<sup>36</sup> *NEK1* in particular has been proposed to be involved in DNA double-strand repair, neuronal development, and coordination of cell-cycle-associated ciliogenesis in vitro.<sup>29,37,38</sup> The development of kidney cysts in the *Nek1* knockout mice suggested

aberrant primary cilia. Furthermore, *Nek1* is associated with the centrosomes and translocates from the nucleus during mitosis to the basal body, initiating cilia formation. In the nucleus, *Nek1* may additionally influence nuclear gene expression.<sup>39</sup>

In order to analyze protein levels and location, we evaluated three different commercially available *NEK1* antibodies (sc-7437, Santa Cruz; AP15020PU-N, Acris; ab98237, abcam) for immunofluorescence and immunoblotting. Immunoblot analysis failed to detect any full-length *NEK1* in control cell lysates, which has been reported before in human *NEK1* and might be explained by rapid proteolysis of this large and unstable protein in cell lysates.<sup>40</sup> The AP15020PU-N antibody, which targets amino acids 1173–1202 located downstream of the predicted mutated stop codon, detected a shorter protein (approximately 60 kDa; wild-type protein would be 142 kDa) in control fibroblasts. Genescan gene prediction identified an open reading frame that might lead to a 571-amino-acid-long protein (63 kDa) that harbors the antibody binding site. The AP15020PU-N antibody detected the same shorter protein in the patient cells. None of the antibodies were able to detect either the wild-type or the

**Table 1. Mutations Identified in Families with SRPS Type II**

Family	Gene	Nucleotide Change	Status	Protein	Location	Mutation Type	Domain
Family 1	<i>NEK1</i>	c.379C>T	homozygous	p.Arg127X	exon 5	nonsense	kinase
Family 2	<i>NEK1</i>	c.869-2A>G	homozygous		intron 10	splice site	basic
Family 3	<i>NEK1</i>	c.1640 dup	heterozygous	p.Asn547LysfsX2	exon18	insertion, frameshift	coiled-coil 2
	<i>DYNC2H1</i>	c.11747G>A	heterozygous	p.Gly3916Asp	exon 82	missense, splice site	C domain





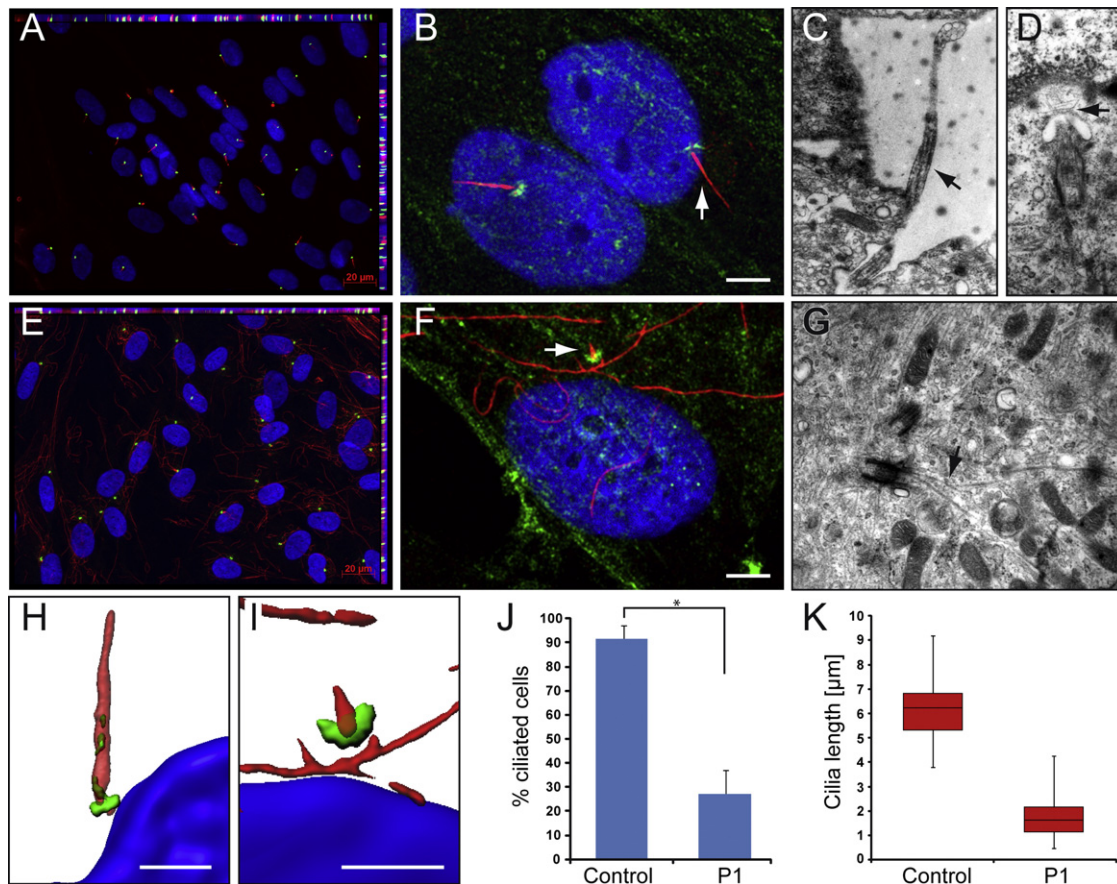

### Figure 5. SRPS Majewski Type Fibroblasts Have a Severely Reduced Number and Structurally Abnormal Cilia

The cells were grown on coverslips or on cell-culture dishes with gas-permeable base to confluence and then serum starved for 5 days, fixed, and treated for immunofluorescence analyses or TEM.

(A, E) Immunofluorescence for acetylated  $\alpha$ -tubulin (red), pericentrin (green), and DAPI (blue) shows normal presentation of cilia in control fibroblast cells (A), but missing or severely shortened cilia with normal appearance of the basal body and increased cytoplasmic acetylated  $\alpha$ -tubulin in P1 fibroblast cells (E).

(J) Only 27% of P1 cells have verifiable cilia, in contrast to 92% of control cells (t test, p value  $4 \times 10^{-10}$ ).

(B, F) Immunofluorescence for  $\alpha$ -tubulin (red), NEK1 (green), and DAPI (blue) suggests the presence of the 63 kDa isoform NEK1 seen by immunoblotting in the PCM in control and P1 cells (white bar represents  $5 \mu$ m). The latter indicates presence of a physiological NEK1 isoform not affected by the nonsense mutation. Such an isoform lacking the N-terminal region would not be able to maintain ciliary formation because of lack of the kinase domain.

(K) Cilia length was measured at  $6.2 \pm 1.2 \mu$ m on average (median  $6.2 \mu$ m, 25<sup>th</sup> centile  $5.3 \mu$ m, 75<sup>th</sup> centile  $6.8 \mu$ m) in control cells but only  $1.7 \pm 0.7 \mu$ m (median  $1.6 \mu$ m, 25<sup>th</sup> centile  $1.2 \mu$ m, 75<sup>th</sup> centile  $2.2 \mu$ m) in P1 fibroblast cells (t test, p value  $1.7 \times 10^{-69}$ ).

(C, D, G) Electron micrographs illustrating representative images from normal control fibroblast cells (C, D) and P1 fibroblast cells (F). (C) shows a primary cilia in full length, whereas in (D) the TEM image illustrates a primary cilia at the beginning of ciliogenesis (stage 2).<sup>41</sup> In contrast, in P1 fibroblast cells (G), we found only centrioles at stage 1 of ciliogenesis with an abnormal microtubule growth (arrow) but no enveloping ciliary pocket around.

(H) Imaris three-dimensional construction of normal cilia reveals the location of NEK1 at the basal body and within the cilium, suggesting participation in the intraflagellar transport.

(I) In contrast, P1 cell cilia are shortened, with a broad base and a thin tip.

predicted truncated NEK1 of an expected size of only 14.9 kDa, which lacks most of the functional domains in the patient (Figures 4B and 4C).

On the basis of the suggested NEK1 localization to the basal body and the phenotype of the mouse mutants,<sup>28–30</sup> we expected loss of functional full-length NEK1 to lead to morphological abnormal or missing cilia in humans. The AP15020PU-N antibody was used for immunofluorescence in cultured fibroblasts of patient P1, and we indeed demonstrated not only a significant decrease to 27%

ciliated cells but, more importantly, structural abnormal remaining cilia with severely reduced length, a broad base, and a thin apex in the three-dimensional reconstruction (Figures 5A, 5B, 5F, 5H, and 5I). This is in marked contrast to DYNC2H1-deficient fibroblasts, in which formation of the primary cilium through elongation and maintenance of the axoneme by IFT is altered.<sup>29</sup> Cells were analyzed with the use of a Zeiss Axio Imager Z1 with an ApoTome, an AxioCam MRm camera, and the Axiovision 4.6.3 program (Zeiss). Further three-dimensional

reconstruction of cilia was performed with the Imaris software (Bitplane). Detection of a signal in fibroblasts of the control and patient P1 by the antibody raised against the C-terminal end of NEK1 (amino acids 1173–1202) suggests the presence of a shorter isoform lacking the N-terminal region of NEK1. This hypothesis is supported by the observation that the N-terminal kinase domain (amino acids 1–258) is necessary for cilia formation, whereas the cilium localization signal is represented by the coiled-coil domain (amino acids 379–732).<sup>29,37</sup> The affected cells of patient P1 do not show regular-shaped cilia of any kind but a considerable increase in acetylated  $\alpha$ -tubulin, confirming a central defect of cilia formation and cytoskeleton microtubule architecture (Figure 5). Furthermore, *Aspergillus nidulans* lacking the functional NEK1 ortholog nimA forms bipolar spindles that fail to separate nucleoplasm. Analysis of the cell cycle of fibroblasts of our affected individual P1 did not reveal any impairment in the mitotic spindle formation (Figure S4).

Primary cilia display distinct stages of ciliogenesis and can be divided into five stages in electron micrographs.<sup>41</sup> For transmission electron microscopy (TEM), we grew cells on cell-culture dishes and prefixed them for 20 min with 2.5% glutaraldehyde followed by an incubation with 2.5% glutaraldehyde. Cells were washed and postfixed with 1% osmium tetroxide for 1 hr at 4°C and with 1% uranyl acetate for 1 hr at 4°C. We then dehydrated the cells in ethanol, followed by flat embedding and cutting with an ultramicrotome (Reichert Ultracut). Sections were examined and photographed with a Zeiss EM10 electron microscope (Zeiss) and a Gatan SC1000 OriusTM CCD camera in combination with the Digital Micrograph TM software (Gatan). TEM of 5-day-starved growing cells of P1 revealed abnormally cilia-like structures (Figure 5G), which was never observed in wild-type cells (Figures 5C and 5D). The NEK1 mutant centrioles had the microtubule composition and morphology of normal-size centrioles at stage 1 of ciliogenesis. Stage 1 was characterized by the presence of two vesicles at the distal end of the mother centriole (basal body). The P1 fibroblast cells never appear to initiate ciliogenesis beyond stage 1, whereas the wild-type fibroblast cell lines progress in ciliogenesis to varying stages (Figures 5C and 5D). The electron micrographs of P1 fibroblasts are examples of misshaped cilia. We illustrated a cell arrest at stage 1 and an abnormal microtubule growth, confirming a defect in centriole elongation or organization in *NEK1* mutated cells. Together, these data indicate that the main defect in ciliogenesis of *NEK1* mutated cells might be located in the progression from stage 1 after vesicular accumulation to stage 2 and subsequent axoneme growth.

Because primary cilia act as chemosensors for different pathways, among other functions, loss of NEK1 and therefore disturbed cilia formation can negatively affect signal transduction in the various pathways, leading to the pleiotropic clinical defects as observed in SRPSs.<sup>2</sup> The PDGF pathway is associated with the primary cilium in fibro-

blasts and is involved in proliferation, survival, and migration. The disruption of these diverse developmental processes goes in line with a median cleft palate, cardiac and kidney abnormalities, polydactyly, and the other observed limb malformations in SRPS type II. Altered sonic hedgehog signaling may also explain neuronal-tube and limb-development defects. Furthermore, the basal body plays a role in the planar cell polarity (PCP) pathway by Wnt/ $\beta$ -catenin signal interpretation. The prenatal phenotype in *NEK1*-deficient humans and mice suggested a specific expression pattern. Quantitative real-time PCR analysis of different wild-type fetal and adult tissues ("Human Fetal MTCTM Panel," "Human MTCTM Panel I," Clontech) confirmed a higher fetal expression in the brain and kidney, supporting the role of cilia in embryonic formation of these tissues, as becomes evident in the histological analysis in our patients and the homozygous mutant mice (*kat/kat-2J*)<sup>28</sup> (Figure S3B). Low expression levels in wild-type lung tissue suggest that the observed hypoplastic lungs in SRPS type II are a secondary effect of the narrow thorax. All genes known to be mutated in SRPSs to date involve the cilia cycle. The clinical distinction in different but phenotypically overlapping SRPSs suggests different degrees of cilia disruption during embryogenesis resulting in different impairment of the involved signal-transduction pathways.

We report of a protein associated with the PCM leading to an SRPS phenotype. Further colocalization of NEK1 within the primary cilium supports an additional direct interaction with proteins of the IFT. Here, a combined effect of NEK1 and *DYNC2H1* might support a diallelic digenic inheritance, as presented in one affected proband. Given that the known defects in *IFT80* and *DYNC2H1*, which are associated with other forms of SRPS phenotypes, are involved in intraflagellar transport, our data suggest that the fundamental disruption of cilia is a premise of the pleiotropic phenotypes of all SRPSs. The phenotypic variability of the different SRPSs might be characterized by the extent of the impairment of cilia formation, elongation, and maintenance and, finally, the combined influence on different proteins of the ciliome network.

### Supplemental Data

Supplemental Data include four figures and six tables and can be found with this article online at <http://www.cell.com/AJHG/>.

### Acknowledgments

We thank Frank Majewski for helpful discussion of the phenotype, the families for giving their consent for this study, and J. Adam for technical assistance. This work was supported by the Bundesministerium für Bildung und Forschung (BMBF) network grant SKELNET GFGM01141901 to A. Rauch and A. Reis and the DFG grant TH896/4-1 to C.T.T. The study was approved by the ethical review board of the Medical Faculty of the Friedrich-Alexander University Erlangen-Nuremberg.



Received: October 8, 2010  
 Revised: December 1, 2010  
 Accepted: December 15, 2010  
 Published online: January 6, 2011

## Web Resources

The URLs for the data presented herein are as follows:

Allegro, <http://www.decode.com/software/>  
 Berkeley *Drosophila* Genome Project (BDGP), [http://www.fruitfly.org/seq\\_tools/splice.html](http://www.fruitfly.org/seq_tools/splice.html)  
 Ciliome database, <http://www.ciliome.com>  
 easyLinkage-Plus <http://compbio.charite.de/genetik/hoffmann/easyLINKAGE/>  
 Endeavour software, <http://homes.esat.kuleuven.be/~bioiuser/endeavour/>  
 Genescan <http://argonaute.mit.edu/GENSCAN.html>  
 HaploPainter, <http://haplopainter.sourceforge.net/>  
 HSF V2.4, <http://www.umd.be/HSF/>  
 Merlin, <http://www.sph.umich.edu/csg/abecasis/merlin/index.html>  
 NetGene2, <http://www.cbs.dtu.dk/services/NetGene2/>  
 PANTHER 7.0 Beta <http://www.pantherdb.org/tools/cnpScoreForm.jsp>  
 PolyPhen, <http://genetics.bwh.harvard.edu/pph/>  
 SpliceView, [http://zeus2.itb.cnr.it/~webgene/wwwspliceview\\_ex.html](http://zeus2.itb.cnr.it/~webgene/wwwspliceview_ex.html)  
 SNAP, <http://cubic.bioc.columbia.edu/services/SNAP/>  
 SIFT, <http://sift.jcvi.org/>

## References

- Rohatgi, R., Milenkovic, L., and Scott, M.P. (2007). Patched1 regulates hedgehog signaling at the primary cilium. *Science* 317, 372–376.
- D'Angelo, A., and Franco, B. (2009). The dynamic cilium in human diseases. *Pathogenetics* 2, 3.
- Satir, P., and Christensen, S.T. (2007). Overview of structure and function of mammalian cilia. *Annu. Rev. Physiol.* 69, 377–400.
- Rosenbaum, J.L., and Witman, G.B. (2002). Intraflagellar transport. *Nat. Rev. Mol. Cell Biol.* 3, 813–825.
- Cole, D.G., and Snell, W.J. (2009). SnapShot: Intraflagellar transport. *Cell* 137, 784.
- Pedersen, L.B., and Rosenbaum, J.L. (2008). Intraflagellar transport (IFT) role in ciliary assembly, resorption and signaling. *Curr. Top. Dev. Biol.* 85, 23–61.
- Eley, L., Yates, L.M., and Goodship, J.A. (2005). Cilia and disease. *Curr. Opin. Genet. Dev.* 15, 308–314.
- Simons, M., Gloy, J., Ganner, A., Bullerkotte, A., Bashkurov, M., Kronig, C., Schermer, B., Benzing, T., Cabello, O.A., Jenny, A., et al. (2005). Inversin, the gene product mutated in nephronophthisis type II, functions as a molecular switch between Wnt signaling pathways. *Nat. Genet.* 37, 537–543.
- Schneider, L., Clement, C.A., Teilmann, S.C., Pazour, G.J., Hoffmann, E.K., Satir, P., and Christensen, S.T. (2005). PDGFR $\alpha$  signaling is regulated through the primary cilium in fibroblasts. *Curr. Biol.* 15, 1861–1866.
- Christensen, S.T., Pedersen, S.F., Satir, P., Veland, I.R., and Schneider, L. (2008). The primary cilium coordinates signaling pathways in cell cycle control and migration during development and tissue repair. *Curr. Top. Dev. Biol.* 85, 261–301.
- Eggenschwiler, J.T., and Anderson, K.V. (2007). Cilia and developmental signaling. *Annu. Rev. Cell Dev. Biol.* 23, 345–373.
- Bisgrove, B.W., and Yost, H.J. (2006). The roles of cilia in developmental disorders and disease. *Development* 133, 4131–4143.
- Fliegauf, M., Benzing, T., and Omran, H. (2007). When cilia go bad: cilia defects and ciliopathies. *Nat. Rev. Mol. Cell Biol.* 8, 880–893.
- Elcioglu, N.H., and Hall, C.M. (2002). Diagnostic dilemmas in the short rib-polydactyly syndrome group. *Am. J. Med. Genet.* 111, 392–400.
- Superti-Furga, A., and Unger, S. (2007). Nosology and classification of genetic skeletal disorders: 2006 revision. *Am. J. Med. Genet. A* 143, 1–18.
- Dagoneau, N., Goulet, M., Genevieve, D., Sznajer, Y., Martinovic, J., Smithson, S., Huber, C., Baujat, G., Flori, E., Tecco, L., et al. (2009). DYNC2H1 mutations cause asphyxiating thoracic dystrophy and short rib-polydactyly syndrome, type III. *Am. J. Hum. Genet.* 84, 706–711.
- Tompson, S.W., Ruiz-Perez, V.L., Blair, H.J., Barton, S., Navarro, V., Robson, J.L., Wright, M.J., and Goodship, J.A. (2007). Sequencing EVC and EVC2 identifies mutations in two-thirds of Ellis-van Creveld syndrome patients. *Hum. Genet.* 120, 663–670.
- Merrill, A.E., Merriman, B., Farrington-Rock, C., Camacho, N., Sebald, E.T., Funari, V.A., Schibler, M.J., Firestein, M.H., Cohn, Z.A., Priore, M.A., et al. (2009). Ciliary abnormalities due to defects in the retrograde transport protein DYNC2H1 in short-rib polydactyly syndrome. *Am. J. Hum. Genet.* 84, 542–549.
- Majewski, F., Pfeiffer, R.A., Lenz, W., Muller, R., Feil, G., and Seiler, R. (1971). *Z. Kinderheilkd.* 111, 118–138.
- Gudbjartsson, D.F., Jonasson, K., Frigge, M.L., and Kong, A. (2000). Allegro, a new computer program for multipoint linkage analysis. *Nat. Genet.* 25, 12–13.
- Gudbjartsson, D.F., Thorvaldsson, T., Kong, A., Gunnarsson, G., and Ingolfsdottir, A. (2005). Allegro version 2. *Nat. Genet.* 37, 1015–1016.
- Rampersaud, E., Scott, W.K., Hauser, E.R., and Speer, M.C. (2005). Potential for expanded power in linkage studies using the ALLEGRO and MERLIN software programs. *J. Med. Genet.* 42, e68.
- Hoffmann, K., and Lindner, T.H. (2005). easyLINKAGE-Plus—automated linkage analyses using large-scale SNP data. *Bioinformatics* 21, 3565–3567.
- Thiele, H., and Nurnberg, P. (2005). HaploPainter: a tool for drawing pedigrees with complex haplotypes. *Bioinformatics* 21, 1730–1732.
- Inglis, P.N., Boroevich, K.A., and Leroux, M.R. (2006). Piecing together a ciliome. *Trends Genet.* 22, 491–500.
- Aerts, S., Lambrechts, D., Maity, S., Van Loo, P., Coessens, B., De Smet, F., Tranchevent, L.C., De Moor, B., Marynen, P., Hassan, B., et al. (2006). Gene prioritization through genomic data fusion. *Nat. Biotechnol.* 24, 537–544.
- Tranchevent, L.C., Barriot, R., Yu, S., Van Vooren, S., Van Loo, P., Coessens, B., De Moor, B., Aerts, S., and Moreau, Y. (2008). ENDEAVOUR update: a web resource for gene prioritization in multiple species. *Nucleic Acids Res.* 36, W377–W384.
- Janaswami, P.M., Birkenmeier, E.H., Cook, S.A., Rowe, L.B., Bronson, R.T., and Davisson, M.T. (1997). Identification and

- genetic mapping of a new polycystic kidney disease on mouse chromosome 8. *Genomics* 40, 101–107.
29. Shalom, O., Shalva, N., Altschuler, Y., and Motro, B. (2008). The mammalian Nek1 kinase is involved in primary cilium formation. *FEBS Lett.* 582, 1465–1470.
30. Vogler, C., Homan, S., Pung, A., Thorpe, C., Barker, J., Birkenmeier, E.H., and Upadhyay, P. (1999). Clinical and pathologic findings in two new allelic murine models of polycystic kidney disease. *J. Am. Soc. Nephrol.* 10, 2534–2539.
31. Hoefele, J., Wolf, M.T., O'Toole, J.F., Otto, E.A., Schultheiss, U., Deschenes, G., Attanasio, M., Utsch, B., Antignac, C., and Hildebrandt, F. (2007). Evidence of oligogenic inheritance in nephronophthisis. *J. Am. Soc. Nephrol.* 18, 2789–2795.
32. Katsanis, N. (2004). The oligogenic properties of Bardet-Biedl syndrome. *Hum. Mol. Genet.* 13 (Spec No 1), R65–R71.
33. Fauser, S., Munz, M., and Besch, D. (2003). Further support for digenic inheritance in Bardet-Biedl syndrome. *J. Med. Genet.* 40, e104.
34. Huangfu, D., and Anderson, K.V. (2005). Cilia and Hedgehog responsiveness in the mouse. *Proc. Natl. Acad. Sci. USA* 102, 11325–11330.
35. May, S.R., Ashique, A.M., Karlen, M., Wang, B., Shen, Y., Zarbalis, K., Reiter, J., Ericson, J., and Peterson, A.S. (2005). Loss of the retrograde motor for IFT disrupts localization of Smo to cilia and prevents the expression of both activator and repressor functions of Gli. *Dev. Biol.* 287, 378–389.
36. O'Regan, L., Blot, J., and Fry, A.M. (2007). Mitotic regulation by NIMA-related kinases. *Cell Div.* 2, 25.
37. White, M.C., and Quarmby, L.M. (2008). The NIMA-family kinase, Nek1 affects the stability of centrosomes and ciliogenesis. *BMC Cell Biol.* 9, 29.
38. Surpili, M.J., Delben, T.M., and Kobarg, J. (2003). Identification of proteins that interact with the central coiled-coil region of the human protein kinase NEK1. *Biochemistry* 42, 15369–15376.
39. Hilton, L.K., White, M.C., and Quarmby, L.M. (2009). The NIMA-related kinase NEK1 cycles through the nucleus. *Biochem. Biophys. Res. Commun.* 389, 52–56.
40. Lanza, D.C., Meirelles, G.V., Alborghetti, M.R., Abrile, C.H., Lenz, G., and Kobarg, J. (2010). FEZ1 interacts with CLASP2 and NEK1 through coiled-coil regions and their cellular colocalization suggests centrosomal functions and regulation by PKC. *Mol Cell Biochem.* 338, 35–45.
41. Moser, J.J., Fritzler, M.J., and Rattner, J.B. (2009). Primary ciliogenesis defects are associated with human astrocytoma/glioblastoma cells. *BMC Cancer* 9, 448.