



**University of
Zurich**^{UZH}

**Zurich Open Repository and
Archive**

University of Zurich
University Library
Strickhofstrasse 39
CH-8057 Zurich
www.zora.uzh.ch

Year: 2011

Motor-evoked potentials (MEP) during brainstem surgery to preserve corticospinal function

Sarnthein, J ; Bozinov, O ; Melone, A G ; Bertalanffy, Helmut

Abstract: Brainstem surgery bears a risk of damage to the corticospinal tract (CST). Motor-evoked potentials (MEPs) are used intraoperatively to monitor CST function in order to detect CST damage at a reversible stage and thus impede permanent neurological deficits. While the method of MEP is generally accepted, warning criteria in the context of brainstem surgery still have to be agreed on.

DOI: <https://doi.org/10.1007/s00701-011-1065-7>

Posted at the Zurich Open Repository and Archive, University of Zurich

ZORA URL: <https://doi.org/10.5167/uzh-52825>

Journal Article

Accepted Version

Originally published at:

Sarnthein, J; Bozinov, O; Melone, A G; Bertalanffy, Helmut (2011). Motor-evoked potentials (MEP) during brainstem surgery to preserve corticospinal function. *Acta Neurochirurgica*, 153(9):1753-1759.

DOI: <https://doi.org/10.1007/s00701-011-1065-7>

Motor evoked potentials (MEP) during brainstem surgery to preserve corticospinal function

Johannes Sarnthein, PhD^{1,2}, Oliver Bozinov, MD¹, Angelina G. Melone, MD^{1,3} and Helmut Bertalanffy, MD⁴

¹ Klinik für Neurochirurgie, UniversitätsSpital Zürich, Switzerland

² Center for Integrative Human Physiology, Universität Zürich, Switzerland

³ Dipartimento di Scienze Neurologiche, Università La Sapienza, Roma, Italy

⁴ International Neuroscience Institute, Hannover, Germany

Corresponding author:

PD Dr. Johannes Sarnthein

Klinik für Neurochirurgie, UniversitätsSpital Zürich,

8091 Zürich, Switzerland

johannes.sarnthein@usz.ch

Tel +41 44 255 5672

Fax +41 44 255 4399

Abstract

Background: Brainstem surgery bears a risk of damage to the corticospinal tract (CST). Motor Evoked Potentials (MEPs) are used intraoperatively to monitor CST function in order to detect CST damage at a reversible stage and thus impede permanent neurological deficits. While the method of MEP is generally accepted, warning criteria in the context of brainstem surgery still have to be agreed on.

Method: We analyzed 104 consecutive patients who underwent microsurgical resection of lesions affecting the brainstem. Motor grade was documented prior to surgery, early postoperatively and at discharge. A baseline MEP stimulation intensity threshold was defined and intraoperative testing aimed to keep MEP response amplitude constant. MEPs were considered deteriorated and the surgical team was notified whenever the threshold was elevated by ≥ 20 mA or MEP response fell under 50%.

Findings: On the first postoperative day, 18 patients experienced new paresis that resolved until discharge in 11. MEPs deteriorated in 39 patients and 16 of these showed new postoperative paresis, indicating a 41% risk of new paresis. In the remaining 2/18 patients, intraoperative MEPs were stable although new paresis appeared postoperatively. In one of these patients, intraoperative hemorrhage caused postoperative swelling and the new motor deficit persisted until discharge. Of all 104 patients, 7 have deteriorated in motor grade at discharge, 92 remained unchanged and 5 patients have improved.

Conclusions: Adjustment of surgical strategy contributed to good motor outcome in 33/39 patients. MEP monitoring may help significantly to prevent motor deficits during demanding neurosurgical procedures on the brainstem.

Keywords:

Brainstem;

Posterior fossa;

Corticospinal tract;

Motor evoked potential;

Intraoperative neuromonitoring;

1. Introduction

Brainstem surgery may be associated with substantial risk of damaging the corticospinal tract (CST). The extirpation of lesions at precarious sites like the brainstem requires intraoperative neuromonitoring (IOM) for mapping and monitoring of nerve function. The value of IOM is twofold. 1) During surgery IOM serves as a warning system to monitor impending nerve damage at an early stage so that action can be taken to prevent permanent neurological deficits. 2) Changes in IOM parameters during surgery contribute to the prediction of the neurological status of the patient after surgery.

To date, only few publications have described monitoring of CST function by Motor Evoked Potentials (MEPs) during surgery for intra- and extraparenchymal brainstem lesions [3, 12]. Although MEPs are well established for the early detection of impending motor deficit during surgery of cranial procedures [10, 11, 14, 17, 19] and the spinal cord [1, 5, 15, 16], for brainstem surgery a warning criterion has not yet become generally accepted.

In this study we focus on the immediate consequences after surgery to identify intraoperative parameters associated with postoperative motor weakness of patients. We analyzed our series of intraoperative MEP recordings during brainstem surgery, which constitutes, to our knowledge, the largest consecutive series to date. We were interested in how motor outcome correlates with MEP and, in particular, which MEP changes indicate impending motor damage.

2. Materials and Methods

2.1. Patient selection

We included all consecutive patients from 07/2007 to 10/2010 who underwent direct surgical resection of lesions with significant involvement of the brainstem. Two surgical procedures were performed by (O. B.) and all others by the senior author (H. B.). This selection criterion resulted in a series of 104 surgical procedures in 98 patients (60 female, median age 34y, range 1-78y).

2.2. Lesion location and histology

The lesions affected the brainstem mainly at the level of the mesencephalon in 23 cases, at the level of the pons in 53 cases, and in 28 cases at the level of the medulla oblongata. Among the 60 intra-axial lesions there were 38 cavernoma, 13

low grade glioma, 6 high grade glioma and 1 cyst and 2 exophytic intrinsic lesions (a low grade glioma and a papillar carcinoma). The 44 extra-axial lesions consisted of 11 ependymoma, 6 low grade glioma, 5 chordoma, 5 meningioma, 4 haemangioblastoma, 4 medulloblastoma; germ cell tumor, plexus papilloma and metastases 2 each; craniopharygioma, high grade glioma and schwannoma 1 each.

In our terminology, intra-axial means that the entire lesion is located within the brainstem and primarily originates from neural or vascular tissue of the brainstem itself, even though part of the lesion may sometimes exophytically bulge beyond the limits of the brainstem. In these lesions, intrinsic brainstem structures such as fibre tracts, nuclei or intrinsic blood vessels are involved directly and to a greater extent than in extra-axial lesions. The extra-axial lesions we describe are topographically located predominantly outside the brainstem and originate from neural or non-neural tissue other than the brainstem, such as cerebellum, cranial nerves, meninges, choroid plexus etc. Some of these lesions may invade the brainstem and others are just compressing and displacing it. This differentiation was certainly made for anatomical and morphological reasons, but mainly because of the existing difference in establishing the indication for surgery. There is more agreement among neurosurgeons in deciding to operate upon an extra-axial lesion than in a lesion strictly confined to the brainstem.

2.3. Neurological assessment

The motor aspect of the clinical status was documented from patient charts prior to surgery, in the early postoperative stage and at discharge by the British Medical Research Council motor grade (Range 1-5; grade 5: normal muscle contraction). We did not assess long-term motor outcome on a regular basis. Starting from 05/2010, in the last 22 patients the neurological status was assessed on a daily basis postoperatively. Worsened postoperative motor grade was considered a new deficit.

2.4. Anesthesia management

Following the standard protocol for neurosurgical interventions, anesthesia was induced with intravenous application of the sedative drug Propofol (4 to 8 mg/kg/min), the opioid analgesic Remifentanyl (1 - 2 µg/kg/min) and the skeletal muscle relaxant Atracurium (0.5 mg/kg). After intubation, the neuromuscular blocking

drug, Atracurium, was omitted because of its interference with electrophysiological monitoring and mapping.

2.5. Electrophysiological technique

The stimulation and recording of evoked potentials was performed using the ISIS system (www.inomed.com). Transcranial electrical stimulation (TES) current was delivered through 2 corkscrew electrodes (XOMED, www.medtronic.com) placed at electrode sites C3 and C4. The C3/C4 montage is optimal for low MEP stimulation thresholds [18]. A bite block was placed in the mouth to prevent bite injuries of the tongue resulting from motor stimulation of the jaw. For TES, a stimulus pulse train of 5 to 9 pulses (pulse width 0.5 ms) was applied with an interstimulus interval ISI of 4 ms [18]. Stimulus polarity was reversed between stimulations to activate target muscles on both sides. Muscle MEP responses were recorded with pairs of non insulated needle electrodes placed under the skin (XOMED twisted pair, www.medtronic.com), typically overlying the target muscle belly. Thenar and hypothenar muscles served as target muscles to monitor upper extremity responses. MEP responses were amplified and filtered (100-4000 Hz) before display.

The baseline MEP stimulation threshold was determined before skin incision. To obtain the baseline MEP threshold we started by a fixed pattern of stimulus intensity at 30 mA, and then increasing by 5 mA increments until either one of the target muscles on one side responded reliably to stimulation. At least 2 seconds elapsed from one stimulus train to another. An evoked MEP response as low as 20 μ V with appropriate response latency qualified as reliable MEP response [1], although responses were typically >100 μ V. The testing was repeated after dura opening and when brainstem function was assumed to be at greatest risk.

2.6. Electrophysiological data analysis

In the case of reduced MEP amplitude responses, first technical failures were ruled out and anesthesia parameters were checked. Then the number of stimulating pulses and subsequently the MEP stimulation intensity was elevated with the aim for constant MEP response amplitude [1]. Stimulus intensity was limited either by the machine-limit (220 mA) or by evoked neck twitches, which disturbed the surgeon. After dura opening the MEP threshold was tested and adjusted if indicated. Gradually progressive threshold elevations were attributed to anesthetic fade and baseline

MEP threshold was adjusted [7, 8]. Rapid threshold elevations were analyzed in the context of the surgical manipulations and were considered possibly pathologic.

For the interpretation of MEP responses, in the last 22 patients we adopted the warning criterion established by Szelenyi et al. [19]. on the basis of preliminary observations in the earlier cases of the series. MEPs were considered deteriorated and the surgical team was notified whenever one of the following two possibilities occurred: 1) The MEP intensity threshold had to be elevated by ≥ 20 mA. 2) In individual patients, MEP intensity could not be elevated to the machine limit because of neck twitches disturbing to the surgeon. In these cases, an individual MEP intensity limit was chosen. MEPs were considered deteriorated if the response amplitude fell under 50% at the individual MEP intensity limit. Occurrence of either possibility was considered a significant MEP deterioration and communicated to the surgical team as such.

2.7. Statistical analysis

The outcomes of MEP and neurological examinations were dichotomized for statistical treatment with the Fisher's exact test. Distributions were compared with the Mann-Whitney U test. 95% confidence intervals (CI) were obtained on the basis of the binomial distribution. Statistical analyses were performed using Matlab R2010a (www.Mathworks.com) and SPSS 19 (www.spss.com). Statistical significance was established as $p < 0.05$.

3. Results

3.1. MEP results in an illustrative case

Figure 1 shows the TES intensity during surgery on a patient with a midbrain cavernoma (m, 38y). Before skin incision, a MEP stimulation threshold of 40 mA was established with 5 stimulating pulses and MEP response amplitude 220 μ V. After dura opening the stimulation threshold was adjusted to 45 mA. The subsequent exposure of the surgical site involved relatively low risk to the brainstem and MEPs remained stable. During manipulation of the brainstem from 11:30 on, the MEP intensity had to be elevated. At 12:05 the number of stimulating pulses was increased to 9. From 12:20 on, elevating stimulation intensity up to a self imposed limit of 140 mA was not sufficient to elicit MEP responses. At dura closing (12:54) the MEPs had recovered with a stimulation intensity of 100 mA. The MEP threshold

elevation thus amounted to 55 mA. The patient showed a slight hemiparesis (grade 4) on the first postoperative day but recovered before discharge.

3.2. MEP results in all patients

Initial MEPs were successful on at least one side in all patients, but in 4 patients (aged 6y, 23y, 30y, 45y) MEPs could be elicited only on one side at their individual MEP threshold. None of these 4 patients developed new weakness postoperatively. The baseline MEP intensity threshold had a median of 80 mA. In the group of 25 children <18y the median was 100 mA and significantly higher than in the group of adults ($p = 0.019$, Mann-Whitney U-test).

During surgery, MEPs remained stable in 65 patients and in 39 patients the warning criterion was reached. The warning was based on MEP threshold elevation in 33 patients and on response amplitude reduction in 6 patients. While one might suspect an effect of subdural air collection, the surgery in sitting position was not significantly associated with MEP deterioration ($p = 0.7$). The MEP threshold elevation varied widely over patients. Figure 2 shows the distribution for all 104 surgical cases; the distribution is skewed to high values.

3.3. Clinical outcome

Preoperative weakness was documented in 24 surgical cases. In 2 of them new weakness appeared postoperatively and 5 were discharged with improved motor grade. At first postoperative exam, new weakness was evident and presumably incurred intraoperatively in 18 of 104 cases. Ten of them had slight (grade 4) motor deficits that resolved by discharge, one returned to preoperative motor grade 4. The other seven had a deficit that did not resolve by discharge; it was slight (grade 4) in four and moderate (grade 3) in three. Their lesions involved the ventral brainstem in 5 cases. Detailed testing in the last 22 patients of the series revealed that the new motor deficit was evident at first exam within 24 hrs after surgery and -if transient- had resolved on the second postoperative day.

3.4. Relationship between MEP results and clinical outcome

Of all 104 cases, 65 had no warning and no postoperative motor deficit. Sixteen patients had MEP warnings and new postoperative motor deficit, 23 had warnings but no new deficit. Thus, MEP deterioration to the warning criterion predicts

a 41% risk of new weakness (95% CI [26%-58%]). The 16 warnings with new postoperative deficit were based on threshold elevation in 11 cases and on amplitude reduction in 5 cases (2 cases with total loss of MEP). The 23 warnings without new deficit were based on threshold elevation in 22 cases and MEP loss in one case. Of these 23 cases, 11 were children <18y.

We next analyzed the effect of threshold elevation (Figure 2) on the incidence of new deficit. For the range 0-19 mA, in 7/71 patients (10%) new weakness appeared. Above 20 mA threshold elevation, 5/14 cases showed new paresis in the range 20-39 mA, 4/13 in the range 40-59mA, and 2/6 in the range 60/120 mA. While there was no linear increase with threshold elevation, the incidence of new deficit was significantly higher above the threshold elevation ≥ 20 mA (Fisher's exact test $p < 0.005$).

In two patients, new postoperative deficit occurred without MEP deterioration. One patient (m, 61y, Ependymoma WHO°II, dorsal medulla oblongata, extra-axial) recovered from a slight unilateral arm weakness (grade 4) on the second postoperative day; we suspect a transient edema. The second patient (8f, 47y) was operated on an extra-axial meningioma of the tentorium (Figure 3A). In the final stage of surgery, a tumor draining vein was occluded, leading to intra- and postoperative swelling of the brainstem. The MEPs were stable until the end of surgery. The postoperative CT (Figure 3B) shows hemorrhage in the dorsal part of the brainstem and a severe permanent paresis (grade 1) developed. It must be noted that the latency for MEP deterioration is directly related to the type of injury: mechanical causes evoke more immediate changes whereas vascular insult may become measurable in the MEP only with significant delay.

Over all patients, the occurrence of deteriorated MEP and a new paresis showed a high degree of association (Fisher's Exact Test $p < 0.001$). However, preoperative deficit was not more frequently associated with MEP deterioration than with stable MEP (18/47 vs. 6/33, $p = 0.229$). For intra-axial lesions, the MEP warning criterion was met more frequently (43% vs. 30%) and also new paresis occurred more frequently (22% vs. 11%) compared to extra-axial lesions, but these differences did not reach statistical significance ($p = 0.2$). MEP deteriorated in 10 of the 15 young children <10y, while only one of them showed new motor deficit at discharge.

4. Discussion

4.1. MEP warning criteria in spinal and supratentorial surgery

Although MEP is a well-established component of intraoperative neuromonitoring, one of the major problems with the use of MEP is to determine criteria when to issue warnings on the basis of changes in the muscle responses [1-5, 8-17, 19, 20]. In intramedullary spinal cord tumor surgery, total MEP loss was shown to be a valid warning criterion.[5] For supratentorial surgery, a 50% reduction of MEP response amplitude has been proposed as a warning criterion [10, 11, 17].

However, criteria based on MEP response amplitude have some drawbacks. First, there is inherent variability in the amplitude of the muscle responses; MEP responses are often polyphasic and extended over time so that they are difficult to quantify. Second, high MEP stimulation intensity is needed to achieve maximal MEP response already at baseline so that subsequent response deterioration can be assessed. High MEP stimulation intensity may cause movements such as neck twitches, which are disturbing to the surgical procedure. As a different approach, the “threshold-level” method operates with lower MEP stimulation intensity at onset and may provide earlier warning of an event of deterioration of corticospinal tract function [1]. In a combined approach, it has been proposed to elevate the MEP stimulation threshold and to monitor MEP response amplitude as well [14, 19]. This latter approach has not yet been applied to MEP monitoring in brainstem surgery.

4.1. MEP warning criteria in brainstem surgery

In our study we investigated the practicability of the combined approach proposed by Szelenyi et al.[19] for our series of brainstem surgeries. It was our aim to relate intraoperative changes in MEP threshold to postoperative changes in muscle strength. In testing the MEP threshold, the increase of MEP stimulation intensity was, however, limited in some cases by appreciable neck twitches that were disturbing to the surgeon. We therefore monitored also MEP response amplitudes and issued a warning at 50% response reduction.

The warning criterion was deliberately defined to emphasize sensitivity, since reactions to warnings were temporary in nature, as outlined in the methods section. Furthermore, it has been shown that sensitive warning criteria trigger surgical re-evaluation earlier [1, 12]. The criterion adopted in our study lead to a warning issued

in 39 surgical interventions (38%). This rate of significant MEP changes is in-between those of two previous studies on MEP in brainstem surgery (46% [12], 22% [3]). The warning rate may partly depend on the number of children in the patient population, as children require higher MEP thresholds [6]. The 23 instances of warnings without ensuing paresis can, however, not qualify as “false positives”, since action was taken intraoperatively with the aim to prevent paresis.

4.1. Consequences of MEP deterioration for the surgeon

The surgery was performed in close contact with the monitoring team. In case a warning of MEP deterioration was issued, the surgical strategy was re-evaluated in the context of all available information and the whole surgical field was inspected. The surgeon reacted to MEP warnings in several ways. Especially in intra-axial lesions, brain retractors, if present, were released. Cottonoids that may compress the brainstem or adjacent vessels were removed, systemic venous and arterial blood pressures were checked by contacting the anaesthetist, and surgical manipulation was sometimes interrupted for a few minutes. A low blood pressure with possible impaired brainstem perfusion was ruled out or corrected. Similarly, a high venous pressure was ruled out or corrected by reducing the positive end-expiratory pressure or elevating the patient's head. In some instances these measures alone have proved to be quite efficient. Conversely, when MEPs remained stable during surgery, the surgeon felt encouraged to continue with surgical dissection, and this contributed to reducing the time of surgery and the associated risks.

5. Conclusions

MEP deterioration pointed to postoperative weakness in 16/39 cases. MEPs were more likely to deteriorate in children but not in patients with preoperative motor deficits. Cases with MEP deterioration and no postoperative weakness are regarded such that impairment of motor function was detected while still in a reversible stage. Adjustment of surgical strategy contributed to good motor outcome: 33/39 patients were without new motor deficit at discharge. Our estimates of the extent in which MEP deterioration is associated with new paresis may thus help to prevent permanent motor deficits during demanding neurosurgical procedures at the brainstem.

6. Acknowledgements We thank Dr. M. Bjeljac and E. Ciessynna for their help with MEP recordings in this case series.

7. Conflict of interest The authors declare that they have no conflict of interest.

8. References

1. Calancie B, Molano MR (2008) Alarm criteria for motor-evoked potentials: what's wrong with the "presence-or-absence" approach? *Spine* 33:406-414
2. Deletis V, Rodi Z, Amassian VE (2001) Neurophysiological mechanisms underlying motor evoked potentials in anesthetized humans. Part 2. Relationship between epidurally and muscle recorded MEPs in man. *Clin Neurophysiol* 112:445-452
3. Kang DZ, Wu ZY, Lan Q, Yu LH, Lin ZY, Wang CY, Lin YX (2007) Combined monitoring of evoked potentials during microsurgery for lesions adjacent to the brainstem and intracranial aneurysms. *Chin Med J (Engl)* 120:1567-1573
4. Kombos T, Süss O (2009) Neurophysiological basis of direct cortical stimulation and applied neuroanatomy of the motor cortex: a review. *Neurosurg Focus* 27:E3
5. Kothbauer KF, Deletis V, Epstein FJ (1998) Motor-evoked potential monitoring for intramedullary spinal cord tumor surgery: correlation of clinical and neurophysiological data in a series of 100 consecutive procedures. *Neurosurg Focus* 4:e1
6. Lieberman JA, Lyon R, Feiner J, Diab M, Gregory GA (2006) The effect of age on motor evoked potentials in children under propofol/isoflurane anesthesia. *Anesthesia and Analgesia* 103:316-321
7. Lyon R, Feiner J, Lieberman JA (2005) Progressive suppression of motor evoked potentials during general anesthesia: the phenomenon of "anesthetic fade". *J Neurosurg Anesthesiol* 17:13-19
8. MacDonald DB (2006) Intraoperative motor evoked potential monitoring: overview and update. *J Clin Monit Comput* 20:347-377
9. Møller AR (2006) *Intraoperative Neurophysiological Monitoring*. Humana Press Totowa, NJ
10. Neuloh G, Pechstein U, Cedzich C, Schramm J (2004) Motor evoked potential monitoring with supratentorial surgery. *Neurosurgery* 54:1061-1070; discussion 1070-1062

11. Neuloh G, Pechstein U, Schramm J (2007) Motor tract monitoring during insular glioma surgery. *J Neurosurg* 106:582-592
12. Neuloh G, Bogucki J, Schramm J (2009) Intraoperative preservation of corticospinal function in the brainstem. *J Neurol Neurosurg Psychiatry* 80:417-422
13. Neuloh G, Schramm J (2009) Are there false-negative results of motor evoked potential monitoring in brain surgery? *Cen Eur Neurosurg* 70:171-175
14. Quinones-Hinojosa A, Alam M, Lyon R, Yingling CD, Lawton MT (2004) Transcranial motor evoked potentials during basilar artery aneurysm surgery: technique application for 30 consecutive patients. *Neurosurgery* 54:916-924; discussion 924
15. Sala F, Palandri G, Basso E, Lanteri P, Deletis V, Faccioli F, Bricolo A (2006) Motor evoked potential monitoring improves outcome after surgery for intramedullary spinal cord tumors: a historical control study. *Neurosurgery* 58:1129-1143; discussion 1129-1143
16. Sutter M, Eggspühler A, Grob D, Jeszenszky D, Benini A, Porchet F, Mueller A, Dvorak J (2007) The diagnostic value of multimodal intraoperative monitoring (MIOM) during spine surgery: a prospective study of 1,017 patients. *Eur Spine J* 16 Suppl 2:S162-170
17. Szelenyi A, Langer D, Kothbauer K, De Camargo AB, Flamm ES, Deletis V (2006) Monitoring of muscle motor evoked potentials during cerebral aneurysm surgery: intraoperative changes and postoperative outcome. *J Neurosurg* 105:675-681
18. Szelenyi A, Kothbauer KF, Deletis V (2007) Transcranial electric stimulation for intraoperative motor evoked potential monitoring: Stimulation parameters and electrode montages. *Clin Neurophysiol* 118:1586-1595
19. Szelenyi A, Hattingen E, Weidauer S, Seifert V, Ziemann U (2010) Intraoperative motor evoked potential alteration in intracranial tumor surgery and its relation to signal alteration in postoperative magnetic resonance imaging. *Neurosurgery* 67:302-313
20. Weinzierl MR, Reinacher P, Gilsbach JM, Rohde V (2007) Combined motor and somatosensory evoked potentials for intraoperative monitoring: intra- and postoperative data in a series of 69 operations. *Neurosurg Rev* 30:109-116; discussion 116

8. Figure captions

Fig. 1 (A) MEP monitoring during surgery on a patient with midbrain cavernoma (m, 38y) (B) MEP stimulation intensity over time, electrodes C3-C4. (C) Muscle MEP response on left thenar muscles, peak-to-peak amplitude. Stimulation events are circled in B if muscle response amplitude exceeded 0.2 mV. The baseline value was obtained before skin incision (10:00) and adjusted to 45 mA at dura opening (10:30-10:45). During manipulation of the brainstem, the number of stimulating pulses and MEP stimulation intensity was increased. Upon warning, brain retractors were released. During the critical stage of the surgery (from 12:20 on), MEP stimulation intensity reached a self imposed threshold maximum of 140 mA without muscle response. During dura closing the muscle response reappeared at a MEP threshold of 100 mA, resulting in a MEP threshold increase of 55 mA compared to baseline. The patient showed a transient slight hemiparesis (grade 4) postoperatively, which had resolved completely at discharge. (D, E) Preoperative MR-images.

Fig. 2 MEP stimulation threshold elevation during surgery on all 104 cases. There were 42 surgical cases where MEP stimulation threshold remained unchanged (y-axis cropped). In 33 cases, MEP stimulation threshold was elevated ≥ 20 mA.

Fig. 3 Images from the patient (f, 47y) with stable MEP and severe new motor deficit postoperatively. (A) Meningioma of the tentorium, WHO°II. (B) In the final stage of surgery, a tumor draining vein was occluded, leading to intra- and postoperative swelling of the brainstem. The MEPs were stable until the end of surgery. The postoperative CT shows hemorrhage in the dorsal part of the brainstem. The patient showed a severe hemiparesis (grade 1) postoperatively. The patient needed extended rehabilitation and was ambulatory at 6 months follow-up postoperatively with residual hemiparesis.

Figure 1

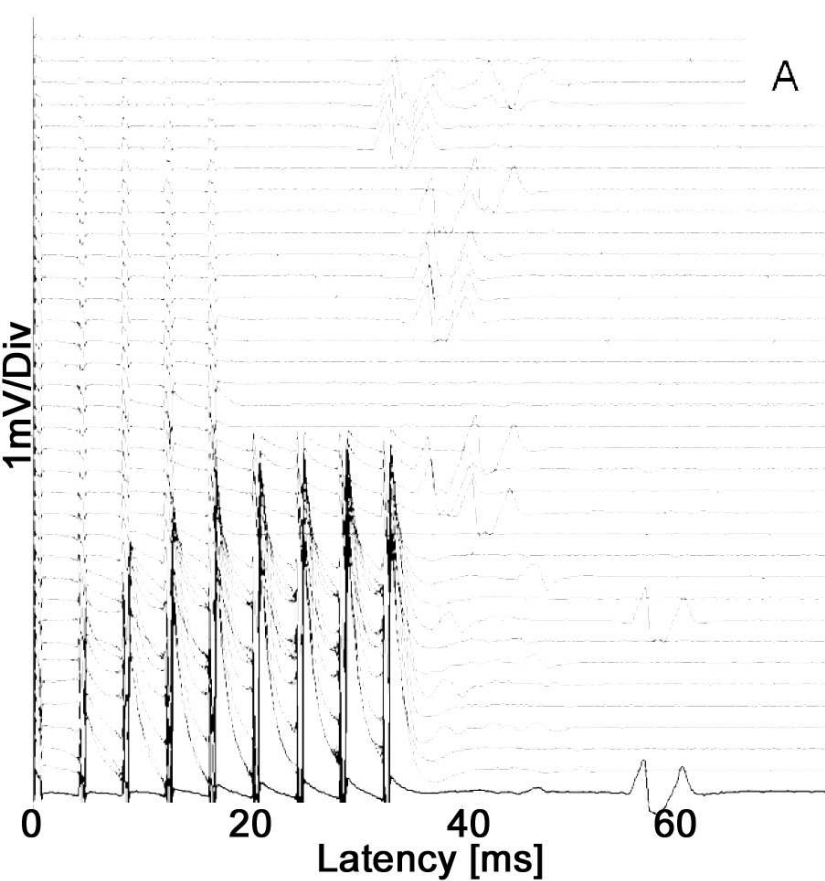

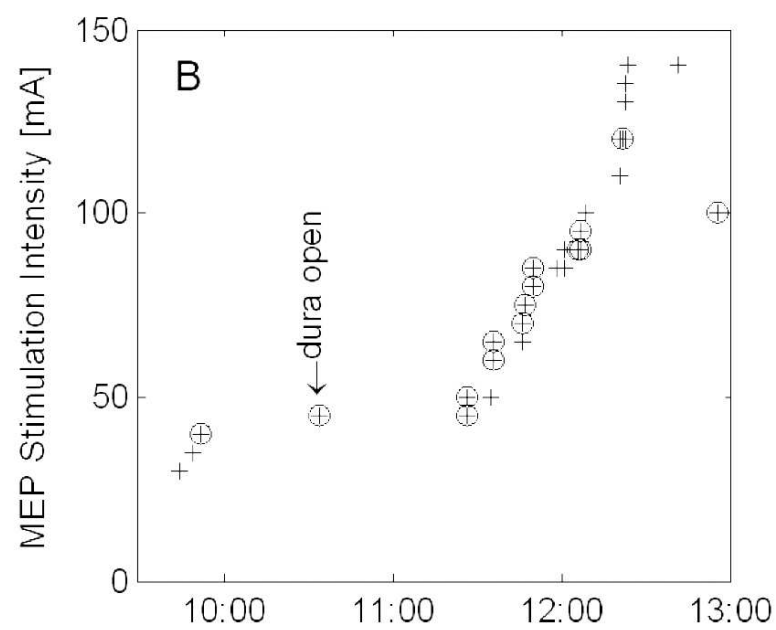

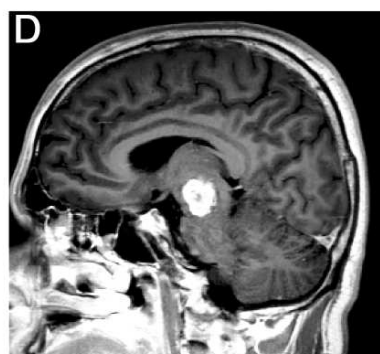

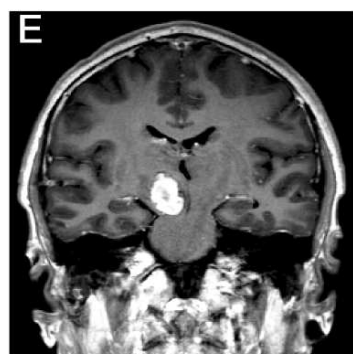

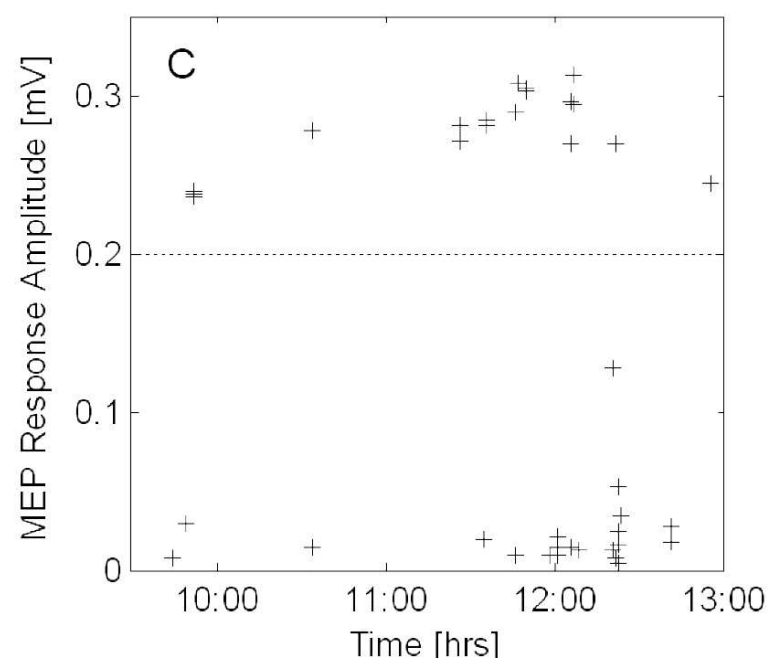

Figure 2

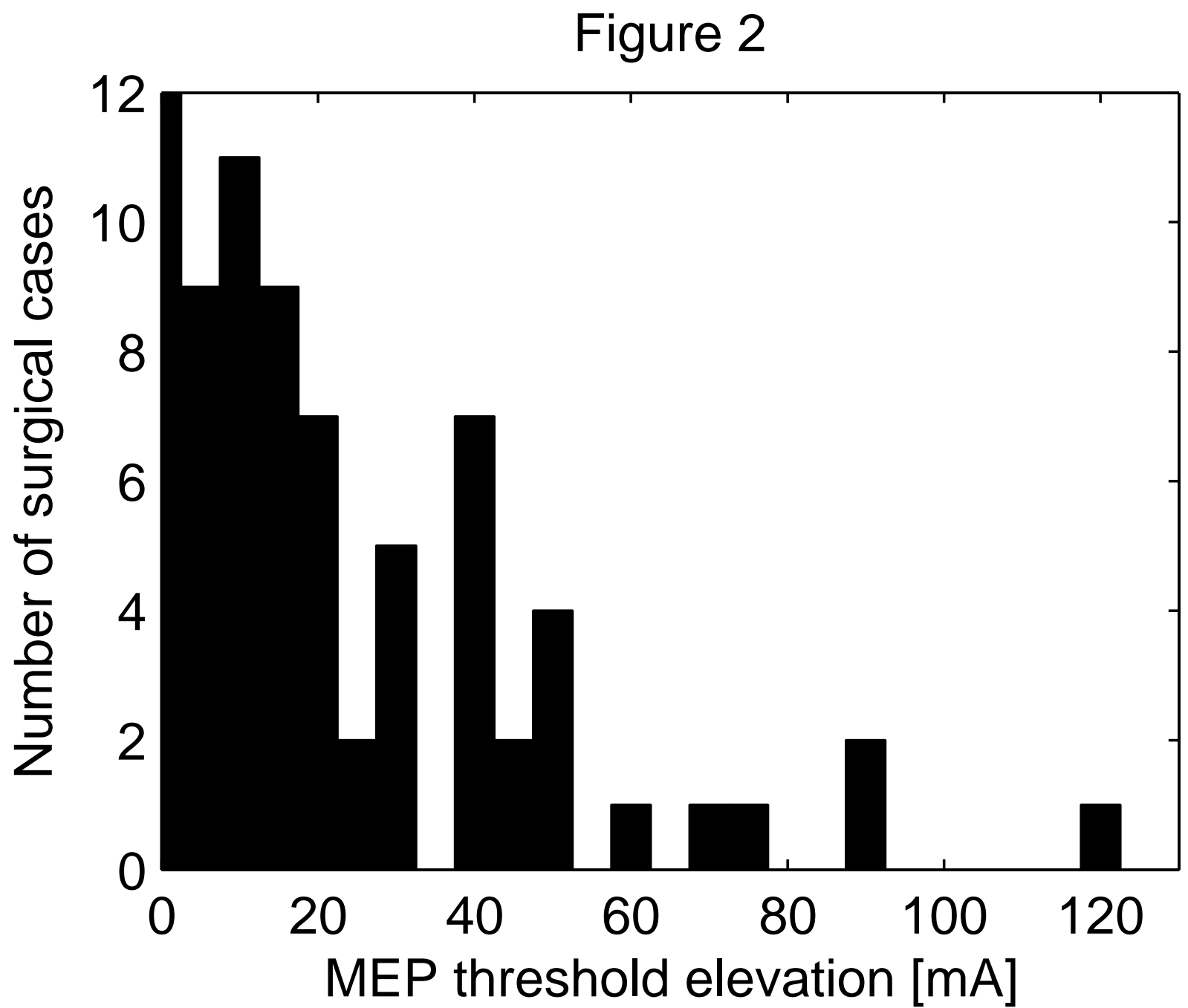

Figure 3
[Click here to download high resolution image](#)

