



**University of  
Zurich**<sup>UZH</sup>

**Zurich Open Repository and  
Archive**

University of Zurich  
University Library  
Strickhofstrasse 39  
CH-8057 Zurich  
[www.zora.uzh.ch](http://www.zora.uzh.ch)

---

Year: 2013

---

## Ocular manifestations of a metastatic adenocarcinoma in a horse

Matheis, Franziska L ; Birkmann, Katharina ; Ruetten, Maja ; Pot, Simon A ; Spiess, Bernhard M

**Abstract:** A 10-year-old German Warmblood gelding was referred to the Equine Department of the Vetsuisse Faculty, University of Zurich, Switzerland, for an iris mass OD, lethargy, intermittent fever, and coughing. Ophthalmic examination revealed a 7 × 9 mm raised, fleshy, whitish to pinkish, vascularized iris mass at the 2 o'clock position OD. Fundic examination showed multifocal round, brown to black, slightly raised lesions with indistinct margins and a surrounding hyperreflective zone OU. Physical examination revealed a temperature of 39.2 °C, sinus tachycardia, preputial and ventral edema, and an enlarged right mandibular lymph node. Results of a complete blood count and plasma biochemical profile showed mild anemia, leukocytosis, and thrombocytopenia. Severe splenopathy, moderate splenomegaly, and severe pulmonary pathology with nodules and large areas of consolidated lung parenchyma were observed on abdominal ultrasound and thoracic radiographs, respectively. Fine needle aspirates of the enlarged mandibular lymph node showed malignant epithelial neoplastic cells. The horse was euthanized because of the poor prognosis and subsequently underwent postmortem examination. Macroscopic necropsy and histopathology revealed an adenocarcinoma of suspected pulmonary origin with involvement of eyes, heart, liver, kidneys, spleen, diaphragm, skeletal muscles, mandibular, pulmonary, and internal iliac lymph nodes. Metastatic adenocarcinoma should be considered as a differential diagnosis in horses with iris masses, multifocal chorioretinal infiltrates, and clinical signs that conform to a paraneoplastic syndrome

DOI: <https://doi.org/10.1111/j.1463-5224.2012.01042.x>

Posted at the Zurich Open Repository and Archive, University of Zurich

ZORA URL: <https://doi.org/10.5167/uzh-63426>

Journal Article

Accepted Version

Originally published at:

Matheis, Franziska L; Birkmann, Katharina; Ruetten, Maja; Pot, Simon A; Spiess, Bernhard M (2013). Ocular manifestations of a metastatic adenocarcinoma in a horse. *Veterinary Ophthalmology*, 16(3):214-218.

DOI: <https://doi.org/10.1111/j.1463-5224.2012.01042.x>

Ocular Manifestations of a Metastatic Adenocarcinoma in a Horse

FL Matheis, 1 K Birkmann, 1 M Ruetten, 2 SA Pot, 1 BM Spiess, 1

Equine Department, Vetsuisse Faculty, University of Zurich, Switzerland; 1 Institute of

Veterinary Pathology, Vetsuisse Faculty, University of Zurich, Switzerland.2

Address communications to:

Franziska L. Matheis

Equine Department

Section of Ophthalmology

Vetsuisse Faculty, University of Zurich

Winterthurerstrasse 260

CH-8057 Zurich

Switzerland

Tel.: +41 44 635 87 39

Fax: +41 44 635 89 40

E-mail: [fmatheis@vetclinics.uzh.ch](mailto:fmatheis@vetclinics.uzh.ch)

Running title: Ocular metastatic adenocarcinoma

## ABSTRACT

A 10-year-old German Warmblood gelding was referred to the Equine Department of the Vetsuisse Faculty, University of Zurich, Switzerland for an iris mass OD, lethargy, intermittent fever, and coughing. Ophthalmic examination revealed a 7 x 9mm raised, fleshy, whitish to pinkish, vascularized iris mass at the 2 o'clock position OD. Fundic examination showed multifocal round, brown to black, slightly raised lesions with indistinct margins and a surrounding hyperreflective zone OU. Physical examination revealed a temperature of 39.2°C, sinus tachycardia, preputial and ventral edema, and an enlarged right mandibular lymph node. Results of a complete blood count and plasma biochemical profile showed mild anemia, leukocytosis, and thrombocytopenia. Severe splenopathy, moderate splenomegaly and severe pulmonary pathology with nodules and large areas of consolidated lung parenchyma were observed on abdominal ultrasound and thoracic radiographs, respectively. Fine needle aspirates of the enlarged mandibular lymph node showed malignant epithelial neoplastic cells. The horse was euthanized because of the poor prognosis and subsequently underwent postmortem examination. Macroscopic necropsy and histopathology revealed an adenocarcinoma of suspected pulmonary origin with involvement of both eyes, heart, liver, kidneys, spleen, diaphragm, skeletal muscles, mandibular, pulmonary and internal iliac lymph nodes. Metastatic adenocarcinoma should be considered as a differential diagnosis in horses with iris masses, multifocal chorioretinal infiltrates, and clinical signs that conform to a paraneoplastic syndrome.

Key Words: eye, horse, neoplasia, adenocarcinoma, metastatic, paraneoplastic syndrome

## CASE REPORT

A 10-year-old German Warmblood gelding was referred to the Equine Department of the Vetsuisse Faculty, University of Zurich, Switzerland for an iris mass OD that had been observed one week prior to presentation, intermittent fever for the last 10 days and lethargy and coughing since 3 weeks. A complete ophthalmic examination was performed with slit lamp biomicroscopy (Kowa SL-15; Kowa Company Ltd, Tokyo, Japan) and indirect ophthalmoscopy (Omega 500; Heine, Ettenheim, Germany). The examination of the right eye revealed a positive menace response and dazzle reflex, whereas the pupillary light response was negative due to prior administration of topical atropine by the referring veterinarian. The anterior chamber showed a 1+ flare (grading scale for flare from 0-4+: 1+= mild, 2+=moderate, 3+=marked, 4+=severe). A 7 x 9 mm raised, fleshy, whitish to pinkish, vascularized iris mass at the 2 o'clock position almost touching the corneal endothelium was noted (Fig. 1). Fundic examination showed multifocal round, brown to black, slightly raised lesions with indistinct margins and a surrounding hyperreflective zone (Fig. 2). The lesions were approximately one third to two times the size of the optic nerve head. The optic nerve head was unremarkable. Intraocular pressure (IOP) measured by rebound tonometry (Tonovet ®; Tiolat, Espoo, Finland) was 11mmHg in the right eye. The left eye did not show any abnormalities in the anterior segment, but almost identical fundic lesions as described for the right eye were observed and the IOP was 13mmHg.

Ophthalmic examination findings were consistent with mild anterior uveitis, an iris mass in the right eye and chorioretinal infiltrates in both eyes. Differential diagnosis for the iris mass was primary or secondary neoplasia. Based on the patient history and coexisting clinical symptoms, differentials for the anterior uveitis and chorioretinal infiltrates included systemic infectious diseases caused by viruses (EHV-1 and 2, equine influenza, equine viral arteritis, Parainfluenza type 3), bacteria (*Leptospira* spp., *Brucella* spp., *Streptococcus* spp.,

76 *Rhodococcus equi*, *Borrelia burgdorferi*), parasites (*Onchocerca* spp., *Strongylus* spp.,  
77 *Toxoplasma gondii*), endotoxemia, septicemia or neoplasia.(1)

78 Physical examination revealed a rectal body temperature of 39.2°C, sinus tachycardia (64  
79 bpm), preputial and ventral edema, an enlarged right mandibular lymph node and slightly  
80 forced vesicular lung sounds. The remainder of the physical examination was unremarkable.  
81 Complete blood count and biochemistry showed mild anemia, leukocytosis and  
82 thrombocytopenia. Abnormal blood parameters are summarized in table 1. Fine needle  
83 aspirates from the enlarged right mandibular lymph node were conducted and submitted for  
84 cytologic evaluation. Malignant epithelial neoplastic cells were observed in the cytology  
85 smears.

86 Ultrasonographic examination of the abdomen revealed severe splenopathy due to multiple  
87 well-defined hypoechoic nodules and moderate splenomegaly. Thoracic radiographs showed  
88 severe lung pathology with multiple small nodules and large areas of consolidated lung  
89 parenchyma caudodorsally suggestive for a neoplastic disease.

90 Due to the findings consistent with a disseminated epithelial neoplasia and resulting poor  
91 prognosis, the horse was euthanized and underwent postmortem examination.

92 Gross pathologic findings included multiple disseminated white nodules of various sizes  
93 (from 1mm up to 5 cm) in all internal organs, diaphragm, and skeletal muscles. The nodules  
94 were firm elastic and the neoplasm was bulging over the cut surface. Histopathology of the  
95 anterior segment of the uvea showed a mild diffuse infiltrate of mainly lymphocytes and  
96 plasma cells representing an anterior uveitis. A cell-rich, infiltrating epithelial mass affected  
97 and replaced almost the whole iris (Fig. 3) and larger parts of the ciliary body (Fig. 4 A) of  
98 the right eye. Multifocal, slightly raised (approximately 1.5 mm) masses were observed in the  
99 choroid (Fig. 5A) of both eyes. Metastases were found in nearly all smaller vessels of the  
100 choroid, ciliary body and even retina. The neoplastic cells formed small acini and tubular

structures or small solid nests, which were divided by a fine fibrovascular stroma. The neoplastic cells showed a small amount of eosinophilic cytoplasm with clear cell borders and round nuclei, up to 7 $\mu$ m in diameter, with a vesicular chromatin pattern and often one distinct nucleolus (Fig. 4B). The mitotic rate was up to 15 mitotic figures per 10 HPFs but atypical mitotic figures were rarely observed. Emboli of tumor cells were visible in numerous small veins (Fig. 5B). Due to these findings the diagnosis of a metastatic adenocarcinoma was made. The primary origin of the adenocarcinoma could not be definitely identified, though in some histological sections of the choroid and other organs the neoplastic cells formed occasional cilia that aroused the suspicion of a bronchial origin of the neoplasm (Fig. 6). The chorioretinal lesions were most likely caused by hematogenous spread of neoplastic epithelial cells invading the choroidal vessels and small choroidal capillaries leading to retinal detachment and retinal degeneration surrounding and overlying the choroidal neoplastic infiltrates. The retinal detachment was characterized by a hyperplasia of the retinal pigment epithelium (tombstone formation). The degeneration consisted of loss of neurons and thinning of the inner plexiform layer. Identical infiltrates were found in the heart, liver, kidneys, spleen, lungs, diaphragm, skeletal muscles, mandibular, pulmonary and internal iliac lymph nodes.

## DISCUSSION

The most commonly reported ocular tumors in horses affect the adnexal structures of the eye. Squamous cell carcinoma is the most common tumor of the eye and adnexa in the horse.(2) Ocular tumors may be primary or secondary from metastatic disease or local invasion. Metastatic neoplasia from lymphoproliferative disorders (lymphosarcoma) is the most common systemic neoplasia affecting the equine eye and has been described to involve the ocular and/or periocular structures.(3-6) Multiple myeloma has been described to metastasize into the eye and induce uveitis, intraocular and scleral hemorrhage, retinal detachment, and

126 blindness in combination with signs of systemic illness.(4) There is one case report of  
127 metastasis of a thyroid carcinoma to the uveal tract of a horse with a therapy resistant  
128 uveitis.(7)

129 To the best of the author's knowledge, this is the first case report describing a metastatic  
130 adenocarcinoma in the anterior (right eye) and posterior uvea (both eyes) with widespread  
131 metastasis in every internal organ in a horse. In the cat, pulmonary adenocarcinoma with  
132 ocular involvement has been described.(8-12) Typical findings in these cases were wedge-  
133 shaped areas of chorioretinal degeneration, most prominent in the tapetal fundus due to  
134 thrombi or emboli to the chorioretinal arteries, infarction, and secondary tapetal and sensory  
135 retinal necrosis. Anterior uveitis (9-12) and an iridal mass (11) were also diagnosed. In the  
136 present case, fundic examination revealed multifocal round, brown to black, slightly raised  
137 lesions with indistinct margins and a surrounding hyperreflective zone in both eyes.

138 Histopathology showed that the lesions were most likely caused by hematogenous spread of  
139 neoplastic epithelial cells invading the choroidal vessels and small choroidal capillaries  
140 leading to retinal degeneration surrounding and overlying the choroidal neoplastic infiltrates.

141 The occurrence of metastatic lesions in the posterior segment of both eyes is probably the  
142 result of the rich blood supply to the posterior uvea. Anterior uveitis in the right eye was most  
143 likely due to the iridal mass with subsequent inflammation of the iris and infiltrative growing  
144 neoplastic cells in the ciliary body leading to a disruption of the blood-aqueous barrier.

145 Abnormal findings in the physical examination like fever, reported to be intermittent since 10  
146 days, ventral and preputial edema as well as abnormal findings in the blood work (anemia,  
147 leukocytosis, and thrombocytopenia) are clinical signs that can be part of a paraneoplastic  
148 syndrome. A paraneoplastic syndrome is defined as a disease or symptom that is a  
149 consequence of the presence of neoplasia, but is not due to the local presence of neoplastic  
150 cells.(13) Nonspecific intermittent or remittent fevers are the most commonly found

paraneoplastic syndrome, resulting from the excessive release of cytokines by the neoplastic cells. Anemia in cancer patients may occur as a result of chronic disease, autoimmune hemolytic, microangiopathic or aplastic anemia. Thrombocytopenia may have multiple causes in neoplastic disorders such as increased platelet consumption, sequestration in the spleen or a decreased production due to bone marrow involvement.(13)

The primary origin of the adenocarcinoma could not be definitely identified, though in some histological sections of the choroid and other organs ciliated neoplastic cells were occasionally seen. Because of the severe lung pathology, a primary pulmonary origin of this adenocarcinoma with widespread metastasis was therefore presumed.

Metastatic adenocarcinoma should be considered as a differential diagnosis in horses with iris masses, multifocal chorioretinal infiltrates, and clinical signs that conform to a paraneoplastic syndrome.



176 1. Gilger BC, Deeg C. Equine Recurrent Uveitis. In: *Equine Ophthalmology* 2nd edition (ed. Gilger BC).  
177 Elsevier Saunders: Maryland Heights, 2010; 317-349.

178 2. Brooks DE, Matthews AG. Equine Ophthalmology. In: *Veterinary Ophthalmology* 4th edition (ed.  
179 Gelatt KN). Blackwell Publishing: Ames, Iowa, 2007; 1165-1274.

180 3. Germann SE, Richter M, Schwarzwald CC, et al. Ocular and multicentric lymphoma in a young  
181 racehorse. *Veterinary Ophthalmology*. 2008; 11 Suppl 1: 51-56.

182 4. Lavach JD. Ocular manifestations of systemic diseases. *Veterinary Clinics of North America Equine*  
183 *Practice*. 1992; 8: 627-636.

184 5. Murphy CJ, Lavoie JP, Groff J, et al. Bilateral eyelid swelling attributable to lymphosarcoma in a  
185 horse. *Journal of the American Veterinary Medical Association*. 1989; 194: 939-942.

186 6. Rebhun WC, Del Piero F. Ocular lesions in horses with lymphosarcoma: 21 cases (1977-1997).  
187 *Journal of the American Veterinary Medical Association*. 1998; 212: 852-854.

188 7. Bradley AE, Pirie RS, MacIntyre N. Thyroid carcinoma with multiple metastases in a horse. *Equine*  
189 *Veterinary Education*. 2000; 12: 170-174.

190 8. Cassotis NJ, Dubielzig RR, Gilger BC, et al. Angioinvasive pulmonary carcinoma with posterior  
191 segment metastasis in four cats. *Veterinary Ophthalmology*. 1999; 2: 125-131.

192 9. Gionfriddo JR, Fix AS, Niyo Y, et al. Ocular manifestations of a metastatic pulmonary  
193 adenocarcinoma in a cat. *Journal of the American Veterinary Medical Association*. 1990; 197: 372-  
194 374.

195 10. Heider HJ, Loesenbeck G, Heider E, et al. Intraocular metastasis of bronchial carcinoma in a cat.  
196 *Tierärztliche Praxis*. 1997; 25: 271-274.

197 11. Murphy CJ, Canton DC, Bellhorn RW, et al. Disseminated adenocarcinoma with ocular  
198 involvement in a cat. *Journal of the American Veterinary Medical Association*. 1989; 195: 488-491.

199 12. Sandmeyer LS, Cosford K, Grahn BH. Metastatic carcinoma in a cat. *Canadian Veterinary Journal*.  
200 2009; 50: 95-96.

201 13. Axiak S, Johnson PJ. Paraneoplastic manifestations of cancer in horses. *Equine Veterinary*  
202 *Education*. 2011; in press.  
203  
204  
205  
206  
207  
208  
209  
210  
211  
212  
213  
214  
215  
216  
217  
218  
219  
220  
221  
222  
223  
224  
225

226 Table 1: Abnormal findings of complete blood count and biochemistry.

Blood parameter	Measured	Normal range <sup>1</sup>
Hematocrit (%)	25	30-42
Total protein (g/l)	77	60-70
White Blood Count (*10 <sup>3</sup> /μl)	11,2	4,7-8,2
Platelet count (*10 <sup>3</sup> /μl)	70	119-250
Blood urea nitrogen (mmol/l)	9	3.5-7
Alkaline phosphatase (U/l)	186	81-183
Glutamate dehydrogenase (U/l)	3.8	0.5-2.2
Aspartate aminotransferase (U/l)	497	229-393
Bilirubin (μmol/l)	109.6	17.4-35.2
Lactate dehydrogenase (U/l)	9122	369-822
Sodium (mmol/l)	138	139-147
Chloride (mmol/l)	90	102-110
Magnesium (mmol/l)	0.47	0.6-0.8
Phosphate (mmol/l)	1.7	0.7-1.3

<sup>1</sup>5% and 95% percentile

238 Figure 1: Clinical photograph of the right eye, showing the iris mass at initial presentation.



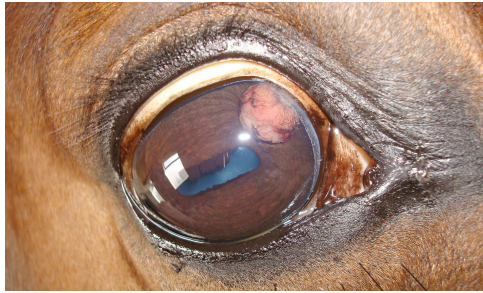

239

240 Figure 2: Fundus photograph of the right eye showing multifocal round, brown to black,  
241 slightly raised lesions with indistinct margins and a surrounding hyperreflective zone in the  
242 tapetal fundus.



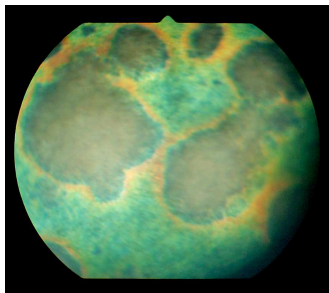

243

244 Figure 3: Hemisection of the right eye after formalin fixation showing the iris mass (arrow)  
245 and neoplastic chorioretinal infiltrates (asterisks) are easily identified. Neoplastic thickening  
246 of the choroid is obvious at the sectioned edge (arrowhead).



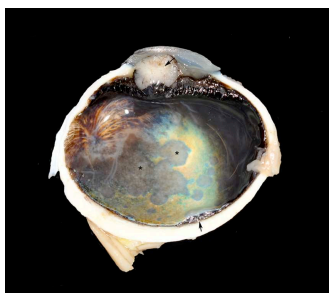

247

248 of the choroid is obvious at the sectioned edge (arrowhead).

249

250

251

Figure 4: Histological section (H&E) of the ciliary body. (A) Showing infiltrative growing epithelial neoplastic cells forming small acini and tubular structures (arrows) or small solid nests (asterisk), which are divided by a fine fibrovascular stroma (arrowheads). Scale bar = 200  $\mu$ m. (B) Higher magnification showing the neoplastic cells having a small amount of eosinophilic cytoplasm and round nuclei, up to 7 $\mu$ m in diameter, with a vesicular chromatin pattern and often one distinct nucleolus. The mitotic rate is moderate. Scale bar = 50  $\mu$ m.

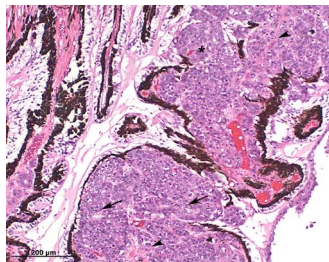

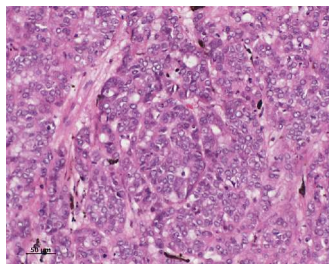

Figure 5: Histological section (H&E) of the choroid. (A) Emboli of neoplastic cells in medium-sized choroidal vessels (arrows) and neoplastic choroidal infiltrates (asterisk). Scale bar = 200  $\mu$ m. (B) Embolus of neoplastic cells in a small choroidal capillary (arrow). Scale bar = 50  $\mu$ m.





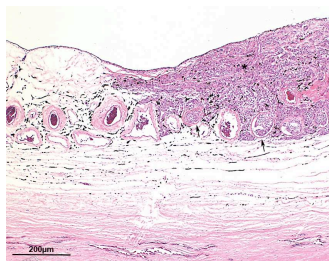

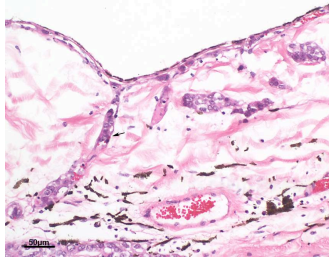

266

267

Figure 6: Histological section (H&E) of the choroid. Higher magnification of the neoplastic

268

cells in the choroid. Some neoplastic cells show cilia (arrows) on the apical cell borders

269

within a tubular lumen. Scale bar = 50µm.



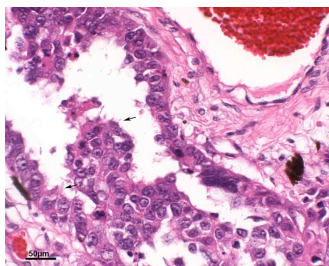

270

271