



**University of
Zurich**^{UZH}

**Zurich Open Repository and
Archive**

University of Zurich
University Library
Strickhofstrasse 39
CH-8057 Zurich
www.zora.uzh.ch

Year: 2012

Antiangiogenic treatment for multiple CNS hemangioblastomas

Riklin, C ; Seystahl, K ; Hofer, S ; Happold, C ; Winterhalder, R ; Weller, M

Abstract: Background: Hemangioblastomas represent rare benign tumors of the central nervous system. In the case of metastatic spread and limited surgical options, systemic treatment may be considered. However there is no standard of care beyond surgery. **Case Report:** We report the cases of 2 patients with progressive multilocular hemangioblastomas, who showed clinical benefit and radiological stabilization of tumor growth after treatment with bevacizumab, an antibody against the vascular endothelial growth factor. **Conclusion:** Our case reports suggest activity of bevacizumab in hemangioblastomas after failure of standard therapeutic options.

DOI: <https://doi.org/10.1159/000341075>

Posted at the Zurich Open Repository and Archive, University of Zurich

ZORA URL: <https://doi.org/10.5167/uzh-64667>

Journal Article

Published Version

Originally published at:

Riklin, C; Seystahl, K; Hofer, S; Happold, C; Winterhalder, R; Weller, M (2012). Antiangiogenic treatment for multiple CNS hemangioblastomas. *Onkologie*, 35(7-8):443-445.

DOI: <https://doi.org/10.1159/000341075>

Antiangiogenic Treatment for Multiple CNS Hemangioblastomas

Christian Riklin^a Katharina Seystahl^b Silvia Hofer^c
Caroline Happold^b Ralph Winterhalder^a Michael Weller^b

^aDivision of Medical Oncology, Cantonal Hospital of Lucerne,

^bDepartment of Neurology,

^cDepartment of Medical Oncology, University Hospital Zurich, Switzerland

Keywords

Hemangioblastoma · Bevacizumab · Von Hippel-Lindau syndrome · Antiangiogenesis

Summary

Background: Hemangioblastomas represent rare benign tumors of the central nervous system. In the case of metastatic spread and limited surgical options, systemic treatment may be considered. However there is no standard of care beyond surgery. **Case Report:** We report the cases of 2 patients with progressive multilocular hemangioblastomas, who showed clinical benefit and radiological stabilization of tumor growth after treatment with bevacizumab, an antibody against the vascular endothelial growth factor. **Conclusion:** Our case reports suggest activity of bevacizumab in hemangioblastomas after failure of standard therapeutic options.

Schlüsselwörter

Hämangioblastom · Bevacizumab · Von Hippel-Lindau-Syndrom · Antiangiogenese

Zusammenfassung

Hintergrund: Hämangioblastome sind seltene Tumoren des zentralen Nervensystems. Im Fall einer metastatischen Aussaat und bei begrenzten chirurgischen Möglichkeiten kann eine Systemtherapie in Betracht gezogen werden. Abgesehen von der Resektion gibt es jedoch aktuell keine Standardtherapie. **Fallbericht:** Wir berichten von 2 Patienten mit progredienten multiplen Hämangioblastomen, die unter einer Behandlung mit Bevacizumab, einem Antikörper gegen den vaskulären endothelialen Wachstumsfaktor, klinisch profitierten und bildgebend eine Stabilisierung der Erkrankung zeigten. **Schlussfolgerung:** Unsere Fallberichte zeigen eine mögliche Wirksamkeit von Bevacizumab bei Hämangioblastomen, wenn die Optionen der Standardtherapie ausgeschöpft sind.

Introduction

Hemangioblastomas are rare benign tumors of the central nervous system (CNS) accounting for about 2% of all intracranial tumors [1]. Surgical resection is the standard of care. However multiple cerebral hemangioblastomas may require systemic treatment. We report the cases of 2 patients with progressive multilocular hemangioblastoma, who were treated with the vascular endothelial growth factor (VEGF) antibody bevacizumab (Avastin®, Roche Pharma AG, Grenzach-Wyhlen, Germany). The experimental treatment was administered as a compassionate use of the drug after written

informed consent was obtained from the patient or, in case 1, from the patient's wife as the responsible representative.

Case Report

Case 1

A 53-year-old man was admitted in Lucerne in July 2010 with seizures, somnolence, and confusion. The clinical deterioration had developed over the course of 3 months. 12 years earlier he had been diagnosed with cerebellar hemangioblastoma which was completely resected. Magnetic resonance imaging (MRI) studies revealed multiple lesions in the brain, the brain stem, and the spine (fig. 1 A) with prominent perifocal edema

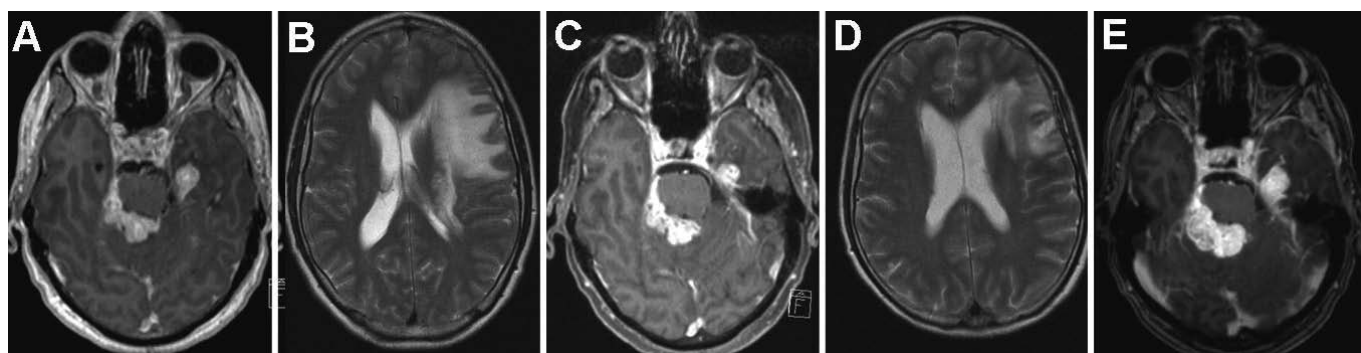

Fig. 1. Cranial magnetic resonance imaging (MRI) studies of patient 1 showing **A** contrast-enhancing lesions (7/2010) and **B** cerebral edema (7/2010), with **C** stable disease after a period of 6 months (1/2011) and **D** reduction of cerebral edema (1/2011). **E** Progression occurred after 9 months of treatment (4/2011) (Department of Diagnostic Radiology and Nuclear Medicine, Cantonal Hospital of Lucerne, Lucerne, Switzerland).

Fig. 2. Spinal and cranial magnetic resonance imaging (MRI) studies of patient 2 showing **A** mild leptomeningeal contrast-enhancing lesions (12/2009) which **B** progressed over a time period of 9 months (8/2010). **C** Further progression occurred after 4 additional months including 1 week of treatment with sunitinib (12/2010). **D** In contrast, contrast-enhancing lesions remained unchanged after 4 months of treatment with bevacizumab (5/2011) (MRI scans courtesy of the Radiology Institute Lindberg, Winterthur, Switzerland).



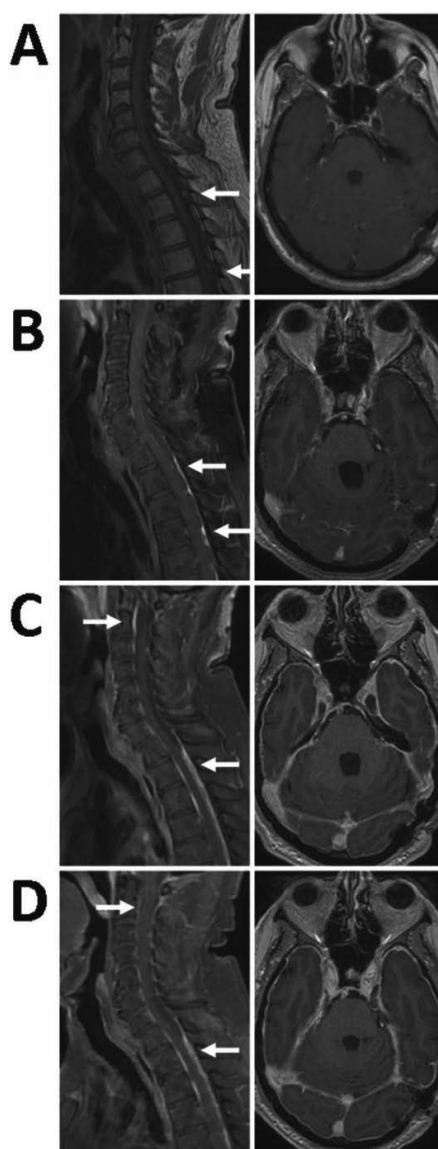

(fig. 1 B). A large frontotemporal biopsy confirmed recurrent hemangioblastoma WHO grade 1. A mutation of the von Hippel-Lindau (VHL) gene was ruled out. The patient received antiepileptic treatment with carbamazepine and intravenous dexamethasone (32 mg/day) over the course of 14 days without any improvement of his clinical condition. In the absence of evidence-based systemic therapy, we started antiangiogenic treatment with bevacizumab (10 mg/kg). 8 days after the first infusion, the patient's general condition greatly improved. Treatment was continued at 14-day intervals whereas dexamethasone was tapered off and finally stopped. MRI showed stable disease and reduction of the edema (figs. 1 C and D). After a rehabilitation program, the patient was discharged in October 2010. He has gained autonomy in activities of daily living with a Karnofsky performance score of 80% with occasional seizures. In conclusion, the clinical observation of the rapid decline before the start of bevacizumab and remarkable and prompt improvement of the patient's condition after the start of bevacizumab, together with a stable course of the disease hereafter, were suggestive of activity of bevacizumab. The durable reduction of edema despite withdrawal of steroids confirmed the activity of bevacizumab. In April 2011, however bevacizumab was stopped because of clinical and radiological progression (fig. 1 E). In July 2011, the patient is still alive but needs help with all activities of daily living.

Case 2

A 67-year-old man had a solitary left cerebellar capillary hemangioblastoma WHO grade 1 resected in August 1994. In July 2009, he developed a progressive gait disorder which led to the diagnosis of local tumor recurrence. He underwent repeat gross total resection in December 2009 in Zurich. No lesions suggestive of VHL disease were identified, and no germline mutations were found upon analysis of exons 1–3 of the VHL gene. Cerebrospinal fluid (CSF) protein was elevated, and spinal MRI showed multiple contrast-enhancing lesions; cranial MRI showed mild leptomeningeal contrast enhancement (fig. 2 A). The patient received no further treatment, and the spinal lesions progressed over months (fig. 2 B). Proof of multilocal disease along the spinal axis was obtained by biopsy of 1 spinal lesion in July 2010. The spinal manifestation of the disease was reflected by the clinical pattern of the mainly sensory gait disturbance involving pathological sensory evoked potentials, severe paresthesia, and positive Romberg's sign. The gait disorder further progressed, leading to severe disability with inability to walk a few meters

without support. Since surgery, radiation, and chemotherapy were not considered promising therapeutic options, sunitinib, a multi-targeted receptor tyrosine kinase inhibitor, was started in September 2010, based on the assumption that VEGF receptor signal transduction was required for tumor cell proliferation. After 1 week of sunitinib treatment (50 mg/day), the patient developed headaches and episodes of impaired consciousness caused by CSF flow obstruction triggered by hemorrhage observed in the lateral ventricles on computed tomography (CT) scan, and confirmed by lumbar puncture. Sunitinib was stopped since an association with the bleeding could not be excluded. A ventriculoperitoneal shunt was placed, and the patient recovered slowly over the course of several weeks. Still, the follow-up craniospinal MRI in December 2010 showed further progression of both intraspinal tumor manifestations and contrast enhancement of the cerebral leptomeninges (fig. 2 C). After resolution of the bleeding was confirmed by craniospinal MRI and CSF analysis, the patient was started on bevacizumab (10 mg/kg, every 2 weeks). His gait improved slowly, and almost no signs of ataxia were left by March 2011, after 4 applications of bevacizumab. The MRI was virtually unchanged at this time (data not shown). Bevacizumab was continued, and an MRI after 4 months of treatment with bevacizumab (5/2011) again showed stable disease (fig. 2 D). To date, the patient walks 4 km every day without any support; his Karnofsky performance status improved from 70 to 90%.

Discussion

Benign hemangioblastomas of the CNS may occur sporadically, but are mostly seen in association with VHL disease. Patients with VHL disease usually have less severe neurological symptoms and present at an earlier age than patients with sporadic lesions [2, 3]. Microsurgical resection is the treatment of choice. For unresectable symptomatic tumors, stereotactic radiosurgery may be an alternative approach with less durable local control [4]. Despite complete excision, de novo tumors can develop years after the initial diagnosis [5]. Hemangioblastomas develop from neoplastic stromal cells pro-

ducing VEGF [6–8]. By consequence, hemangioblastomas present histologically with a dense vascular network. Therefore, antiangiogenic treatment seems logical when complete microsurgical resection is impossible. Sunitinib is one of the most frequently used antiangiogenic agents and currently under investigation in a phase II study (ClinicalTrials.gov Identifier: NCT00589784). So far, no experience with intravenous bevacizumab has been published; however intravitreal bevacizumab has been described in patients with VHL-associated retinal hemangioblastomas [9, 10]. To date, 1 open phase 0 study is investigating bevacizumab in hemangioblastomas (ClinicalTrials.gov Identifier: NCT01015300). The 2 patients described here experienced an impressive and long-lasting clinical benefit. They demonstrated radiological stabilization of symptomatic multifocal hemangioblastomas in the brain and spine with bevacizumab. The failure to induce objective remission suggests that VEGF is not a survival factor for the tumor cells, whereas the induction of stable disease indicates that VEGF may be a growth factor in this disease. The clinical benefit is difficult to explain but may be caused by a reduction of perfusion and edema and possibly improved perfusion of adjacent brain parenchyma. Possible mechanisms are the known decreases in capillary density, microvascular flow, and blood vessel permeability in response to bevacizumab [11, 12]. We conclude that bevacizumab merits further investigation in this condition.

Disclosure Statement

M.W. has received research support and honoraria for advisory board participation and lecturing from Roche (Basel, Switzerland), the manufacturer of bevacizumab (Avastin®). None of the other authors declare any potential conflicts of interest.

References

- Choyke PL, Glenn GM, Walther MM, Patronas NJ, Linehan WM, Zbar B: Von hippel-lindau disease: genetic, clinical, and imaging features. *Radiology* 1995;194:629–642.
- Takai K, Taniguchi M, Takahashi H, Usui M, Saito N: Comparative analysis of spinal hemangioblastomas in sporadic disease and von Hippel-Lindau syndrome. *Neurol Med Chir (Tokyo)* 2010; 50:560–567.
- Richard S, Beigelman C, Gerber S, van Effenterre R, Gaudric A, Sahel M, Binaghi M, De Kersaint-Gilly A, Houtteville JP, Brunon JP, et al.: (Does hemangioblastoma exist outside von Hippel-Lindau disease?). *Neurochirurgie* 1994;40:145–154.
- Asthaigiri AR, Mehta GU, Zach L, Li X, Butman JA, Camphausen KA, Lonser RR: Prospective evaluation of radiosurgery for hemangioblastomas in von Hippel-Lindau disease. *Neuro-Oncology* 2010;12:80–86.
- Lonser RR, Glenn GM, Walther M, Chew EY, Libutti SK, Linehan WM, Oldfield EH: Von Hippel-Lindau disease. *Lancet* 2003;361:2059–2067.
- Krieg M, Marti HH, Plate KH: Coexpression of erythropoietin and vascular endothelial growth factor in nervous system tumors associated with von Hippel-Lindau tumor suppressor gene loss of function. *Blood* 1998;92:3388–3393.
- Wizigmann-Voos S, Breier G, Risau W, Plate KH: Up-regulation of vascular endothelial growth factor and its receptors in von Hippel-Lindau disease-associated and sporadic hemangioblastomas. *Cancer Res* 1995;55:1358–1364.
- Jenny B, Harrison JA, Baetens D, Tille JC, Burkhardt K, Mottaz H, Kiss JZ, Dietrich PY, De Tribolet N, Pizzolato GP, Pepper MS: Expression and localization of VEGF-c and VEGFR-3 in glioblastomas and haemangioblastomas. *J Pathol* 2006;209:34–43.
- De Klerk T, Steel D: Use of intravitreal bevacizumab in a patient with a von Hippel-Lindau-associated retinal haemangioblastoma of the optic nerve head: a case report. *J Med Case Rep* 2008;2: 182.
- Hrisomalos FN, Maturi RK, Pata V: Long-term use of intravitreal bevacizumab (avastin) for the treatment of von Hippel-Lindau associated retinal hemangioblastomas. *Open Ophthalmol J* 2010;4: 66–69.
- Steehns N, Rabelink TJ, op 't Roodt J, Batman E, Cluitmans FHM, Weijl NI, de Koning E, Gelderblom H: Reversibility of capillary density after discontinuation of bevacizumab treatment. *Ann Oncol* 2010;21:1100–1105.
- Keunen O, Johansson M, Oudin As, Sanzey M, Rahim SAA, Fack F, Thorsen F, Taxt T, Bartos M, Jirik R, Miletic H, Wang J, Stieber D, Stühr L, Moen I, Rygh CB, Bjerkvig R, Niclou SP: Anti-VEGF treatment reduces blood supply and increases tumor cell invasion in glioblastoma. *Proc Natl Acad Sci U S A* 2011;108:3749–3754.