



**University of
Zurich**^{UZH}

**Zurich Open Repository and
Archive**

University of Zurich
University Library
Strickhofstrasse 39
CH-8057 Zurich
www.zora.uzh.ch

Year: 2012

The chorea of McLeod syndrome: Progression to hypokinesia

Miranda, M ; Jung, H H ; Danek, A ; Walker, R H

DOI: <https://doi.org/10.1002/mds.25224>

Posted at the Zurich Open Repository and Archive, University of Zurich

ZORA URL: <https://doi.org/10.5167/uzh-67671>

Journal Article

Accepted Version

Originally published at:

Miranda, M; Jung, H H; Danek, A; Walker, R H (2012). The chorea of McLeod syndrome: Progression to hypokinesia. *Movement Disorders*, 27(13):1701-1702.

DOI: <https://doi.org/10.1002/mds.25224>

Video is part of Ms

Clinical Vignette

The chorea of McLeod syndrome: progression to hypokinesia

Marcelo Miranda¹, Hans H. Jung², Adrian Danek³, Ruth H. Walker⁴

¹Department of Neurology, Clinica Las Condes, Santiago, Chile;

²Department of Neurology, University Hospital Zurich, Switzerland;

³Neurologische Klinik, Ludwig-Maximilians-Universität, München, Germany;

⁴Department of Neurology, Veterans Affairs Medical Center, Bronx, NY, USA

⁴To whom correspondence should be addressed:

Ruth H. Walker, M.B., Ch.B., Ph.D.,

Department of Neurology (127),

130 W. Kingsbridge Road

James J. Peters Veterans Affairs Medical Center,

Bronx, NY 10468

Tel: 718-584-9000 x5915

Fax: 718-741-4708

email: ruth.walker@mssm.edu

Introduction

Before the identification of McLeod neuroacanthocytosis syndrome (MLS) and chorea-acanthocytosis (ChAc) as genetically distinct disorders, these two disorders, which have remarkable clinical similarities, were confusingly lumped together under the term “neuroacanthocytosis.” Genetic diagnosis has enabled us to identify features that initially appeared to be specific to each of the disorders. However, with increased availability of genetic and protein-based testing, it has become apparent that certain phenotypic features thought to be specific to one disorder may indeed be found in the other, such as feeding dystonia¹ and head drops.² Here we provide video documentation of a case of MLS that evolved from chorea to parkinsonism, a disease course that has not previously been reported on, and that is more typical of ChAc.³

MLS is an X-linked disorder with central nervous system (CNS) features similar to Huntington’s disease (HD).^{3,4} MLS is caused by mutations in the XK gene encoding for the XK protein, which presents the Kx blood-group antigen on red blood cells (RBCs).³⁻⁵ The CNS manifestations of MLS usually start in the fourth or fifth decades and comprise chorea, psychiatric symptoms, cognitive decline, and tonic-clonic seizures.³⁻⁵ Neuromuscular manifestations include axonal sensorimotor neuropathy, neurogenic muscle atrophy, and myopathy.³⁻⁵ Hepatosplenomegaly and cardiomyopathy are typical.³⁻⁵ Diagnosis of MLS is indicated by the HD-like features, additional neuromuscular manifestations, in particular, absent or diminished deep tendon reflexes, and the laboratory findings of elevated creatine kinase (CK) levels, RBC acanthocytosis, and the presence of the McLeod blood-group phenotype. Neuroradiological studies demonstrate progressive striatal atrophy.

Case report

The patient was a chemical engineer, the elder of two brothers affected with MLS, as previously described.⁶ He presented at age 56 and reported a 9-year history of a chorea associated with episodic major depression. He noted reduced ability to concentrate at work and diminished ability to control his emotions in everyday life. In addition, he showed obsessive-compulsive symptoms, such as checking and ordering in symmetry and exactness. Upon first neurological examination, he was alert and fully oriented. Cognitive testing demonstrated a mild impairment. He had generalized chorea, tic-like grimacing, shoulder shrugging, and sniffing (see Video, Segment 1, 2 years after presentation). Blood examination after dilution with heparinized isotonic

saline demonstrated 29% acanthocytes. Cerebral MRI showed marked caudate atrophy. Molecular genetic analysis of the XK gene demonstrated a 5-bp (base-pair) deletion in exon 2 of the XK gene (c. 938-942delCTCTA).⁶

After 8 years, he developed marked progressive parkinsonian features with a masked facies and reduced blinking, frontalis contraction similar to that observed in progressive supranuclear palsy, hypophonic and monotonous speech, rigidity, and generalized bradykinesia (see Video, Segment 2). The patient is wheelchair bound as the result of myopathy.⁷ He had not received dopamine (DA) D2-receptor blocking drugs. Parkinsonian symptoms responded only partially to levodopa in doses up to 1 g daily. 99mTc-TRODAT-1 single-photon emission computed tomography (SPECT) scan showed a marked decrease in putamen DA transporter binding, consistent with loss of nigrostriatal neurons (Fig. 1).

Discussion

Both MLS and ChAc may present with a variety of movement disorders in the same patient during the course of the disease. Hyperkinetic features may be attributed to loss of striatal projection neurons, presumably enkephalinergic neurons, which comprise the indirect pathway, as in early HD.⁸ Akinetic-rigid features may be the result of striatonigral degeneration, with loss of striatal projection neurons of the direct pathway, comparable to advanced HD, and, as suggested in this case, by a minimal response to L-dopa. As demonstrated by the SPECT data, loss of nigrostriatal dopaminergic neurons may also play a role. The neuropathology of MLS typically involves, predominantly, the caudate nucleus and putamen, but not the SN.⁹ It is more common for patients with ChAc to show a progression from a hyperkinetic syndrome with chorea and tics to parkinsonism and dystonia. Correspondingly, the neuropathology of ChAc is more extensive,¹⁰ involving the SN, globus pallidus, and thalamus, in addition to primarily affecting the caudate nucleus and putamen. Thus, even though, with genetic advances, MLS and ChAc have diverged from being covered by the umbrella term of neuroacanthocytosis, it may be that they are ultimately more similar and, possibly, may share a common underlying pathophysiology, with MLS being the result of the same process at the cellular level as ChAc, but with later onset.

Legends to the video

Segment 1. The patient presented with generalized chorea, shoulder shrugging, and sniffing. Segment 2. The patient now has a masked facies with reduced blinking, hypophonic and monotonous speech, and generalized bradykinesia.

Figure 1

99mTc-TRODAT-1 SPECT. The McLeod patient (A and B) shows marked loss of putaminal dopamine transporter binding in comparison to a normal subject (C).



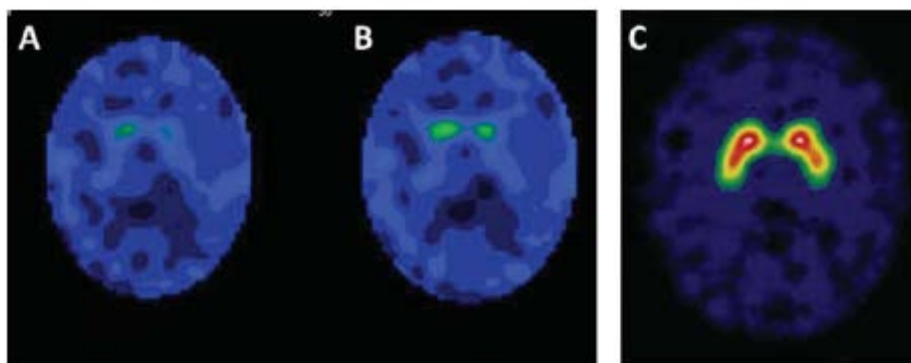

References

1. Gantenbein AR, Damon-Perriere N, Bohlender JE, et al. Feeding dystonia in McLeod syndrome. *Mov Disord* 2011;26: 2123–2126.
2. Chauveau M, Damon-Perriere N, Latxague C, et al. Head drops are also observed in McLeod syndrome. *Mov Disord* 2011;26: 1562–1563.
3. Danek A, Rubio JP, Rampoldi L, et al. McLeod neuroacanthocytosis: genotype and phenotype. *Ann Neurol* 2001;50:755–764.
4. Jung HH, Danek A, Walker RH, Frey BM, Gassner C. McLeod neuroacanthocytosis syndrome. In: Pagon RA, Bird TD, Dolan CR, Stephens K, Adam MP, eds. *GeneReviews at GeneTests* [online]. Seattle, WA: University of Washington Seattle; updated 2012 May 17.
5. Symmans WA, Shepherd CS, Marsh WL, Oyen R, Shohet SB, Linehan BJ. Hereditary acanthocytosis associated with the McLeod phenotype of the Kell blood group system. *Br J Haematol* 1979; 42:575–583.
6. Miranda M, Castiglioni C, Frey BM, Hergersberg M, Danek A, Jung HH. Phenotypic variability of a distinct deletion in McLeod syndrome. *Mov Disord* 2007;22:1358–1361.
7. Hewer E, Danek A, Schoser BG, et al. McLeod myopathy revisited: more neurogenic and less benign. *Brain* 2007;130:3285–3296.

8. Albin RL, Reiner A, Anderson KD, et al. Preferential loss of striato-external pallidal projection neurons in presymptomatic Huntington's disease. *Ann Neurol* 1992;31:425–430.
9. Geser F, Tolnay M, Jung HH. The neuropathology of McLeod syndrome. In: Walker RH, Saiki S, Danek A, eds. *Neuroacanthocytosis Syndromes II*. Berlin: Springer-Verlag; 2008:197–203.
10. Bader B, Arzberger T, Heinsen H, Dobson-Stone C, Kretschmar HA, Danek A. Neuropathology of chorea-acanthocytosis. In: Walker RH, Saiki S, Danek A. eds.