



**University of
Zurich^{UZH}**

**Zurich Open Repository and
Archive**

University of Zurich
University Library
Strickhofstrasse 39
CH-8057 Zurich
www.zora.uzh.ch

Year: 2012

Antibody 9D5 recognizes oligomeric pyroglutamate amyloid- in a fraction of amyloid- deposits in Alzheimer's disease without cross-reactivity with other protein aggregates

Venkataramani, Vivek ; Wirths, Oliver ; Budka, Herbert ; Härtig, Wolfgang ; Kovacs, Gabor G ; Bayer, Thomas A

Abstract: Recent evidence suggests that soluble oligomeric amyloid- (A) assemblies are critically involved in the pathogenesis of Alzheimer's disease (AD). We have generated a conformation-dependent monoclonal antibody (9D5) that selectively recognizes low-molecular weight A pE3 oligomers, and demonstrated its diagnostic and therapeutic potential. Here, we further characterize the specificity of this antibody by evaluating a spectrum of neurodegeneration-related protein deposits for cross-reactivity, and by comparing the staining pattern of 9D5 with a generic A antibody that targets a linear epitope (mAb NT244), and with another conformation-dependent A antibody that selectively labels amyloid fibrils of various molecular weights (pAb OC). The 9D5 antibody does not cross-react with other aggregated protein deposits in brains of progressive supranuclear palsy, corticobasal degeneration, argyrophilic grain disease, Pick's disease, Parkinson's disease, dementia with Lewy bodies, multiple system atrophy, frontotemporal lobar degeneration or amyotrophic lateral sclerosis with TDP-43 inclusions, Creutzfeldt-Jakob disease, and vessel changes in Binswanger encephalopathy, demonstrating the specificity of 9D5 for A deposits. While NT244 and OC showed a comparable plaque load, 9D5 detected only approximately 15% of the total A plaque load in the entorhinal cortex, the CA1 region, and the temporal neocortex. Our study further supports a possible therapeutic advantage of 9D5 by the highly specific recognition of an epitope found only in oligomeric assemblies of A pE3 of AD patients. Moreover, selective binding to only a pathogenetically relevant fraction of A deposits serves as rationale for passive immunization with 9D5-derivatives by limiting potential side effects of vaccination due to dissolution of existing amyloid deposits.

DOI: <https://doi.org/10.3233/JAD-2011-111379>

Posted at the Zurich Open Repository and Archive, University of Zurich

ZORA URL: <https://doi.org/10.5167/uzh-68500>

Journal Article

Accepted Version

Originally published at:

Venkataramani, Vivek; Wirths, Oliver; Budka, Herbert; Härtig, Wolfgang; Kovacs, Gabor G; Bayer, Thomas A (2012). Antibody 9D5 recognizes oligomeric pyroglutamate amyloid- in a fraction of amyloid- deposits in Alzheimer's disease without cross-reactivity with other protein aggregates. *Journal of Alzheimer's Disease*, 29(2):361-371.

DOI: <https://doi.org/10.3233/JAD-2011-111379>

Antibody 9D5 recognizes oligomeric pyroglutamate A β in a fraction of A β deposits in Alzheimer disease without cross-reactivity with other protein aggregates

Vivek Venkataramani¹, Oliver Wirths¹, Herbert Budka², Wolfgang Härtig³, Gabor G. Kovacs², Thomas A. Bayer¹

¹Division of Molecular Psychiatry, Georg-August-University, University Medicine Göttingen, Von-Siebold-Strasse 5, 37075 Göttingen, Germany;

²Institute of Neurology, Medical University of Vienna, AKH4J, A-1097 Vienna, Austria

³Paul Flechsig Institute for Brain Research, Faculty of Medicine, University of Leipzig, Leipzig, Germany

Word count title: 21

Word count abstract: 247

Word count text: 2833

Number of figures: 4

Number of tables: 1

Number of references: 45

Number of supplemental files: 1

Corresponding author:

Gabor G. Kovacs MD PhD

✉ Institute of Neurology, AKH 4J, Währinger Gürtel 18-20, A-1097 Vienna, Austria;

☎ Phone: +43-1-40400-5500; Fax +43-1-40400-5511;

Email: gabor.kovacs@meduniwien.ac.at

Abstract

Recent evidence suggest that soluble oligomeric A β assemblies are critically involved in the pathogenesis of Alzheimer disease (AD). We have generated a conformation-dependent monoclonal antibody (9D5) that selectively recognizes low-molecular weight A β_{pE3} oligomers, and demonstrated its diagnostic and therapeutic potential. Here, we further characterize the specificity of this antibody by evaluating a spectrum of neurodegeneration-related protein deposits for cross-reactivity, and by comparing the staining pattern of 9D5 with a generic A β antibody that targets a linear epitope (mAb NT244), and with another conformation-dependent A β antibody that selectively labels amyloid fibrils of various molecular weights (pAb OC). The 9D5 antibody does not cross-react with other aggregated protein deposits in brains of progressive supranuclear palsy, corticobasal degeneration, argyrophilic grain disease, Pick's disease, Parkinson disease, dementia with Lewy bodies, multiple system atrophy, frontotemporal lobar degeneration or amyotrophic lateral sclerosis with TDP-43 inclusions, Creutzfeldt-Jakob disease, and vessel changes in Binswanger encephalopathy, demonstrating the specificity of 9D5 for A β deposits. While NT244 and OC showed a comparable plaque load, 9D5 detected only approximately 15% of the total A β plaque load in the entorhinal cortex, the CA1 region and the temporal neocortex. Our study further supports a possible therapeutic advantage of 9D5 by the highly specific recognition of an epitope found only in oligomeric assemblies of A β_{pE3} of AD patients. Moreover, selective binding to only a pathogenetically relevant fraction of A β deposits serves as rationale for passive immunisation with 9D5-derivatives by limiting potential side effects of vaccination due to dissolution of existing amyloid deposits.

Key words: Alzheimer disease; amyloid; immunohistochemistry; conformation-dependent antibodies; oligomers; proteinopathy; pyroglutamate; neurodegenerative disease; N-truncated Abeta;

Introduction

Alzheimer disease (AD) represents a common progressive neurodegenerative disorder that is characterized neuropathologically by extracellular deposits composed of the amyloid- β (A β) protein and intracellular accumulation of phosphorylated tau protein [1]. Intra- or extracellular deposition of proteins is a feature of neurodegenerative diseases and serves as a molecular pathologic basis for classification as proteinopathies [2]. While immunoreactivity for A β or prion protein (PrP) is located predominantly extracellularly, proteins that deposit intracellularly include tau, α -synuclein, or TAR DNA Binding Protein 43 (TDP-43). Deposition of these proteins show considerable overlap [2]. Tauopathies include progressive supranuclear palsy (PSP), corticobasal degeneration (CBD), and argyrophilic grain disease (AGD), all predominated by the 4R isoform of the tau protein, and Pick's disease (PiD), a 3R tauopathy. Alpha-synucleinopathies comprise Parkinson's disease (PD), dementia with Lewy bodies (DLB), and multiple system atrophy (MSA). TDP-43 proteinopathies include a group of frontotemporal lobar degenerations (FTLD-TDP), as well as sporadic amyotrophic lateral sclerosis (ALS) cases, while the most frequent form of prion disease is sporadic Creutzfeldt-Jakob disease (CJD).

A β peptides deposit in form of amyloid plaques or as cerebral amyloid angiopathy (CAA). Morphologically, A β deposits can be categorized as diffuse plaques, subpial band-like, lake-like, or fleecy deposits, and classical cored as well as so called burned-out plaques [3], reflecting a maturation process from early prefibrillar deposits to plaques with amyloid tinctorial properties. In analogy to the continuous progression and anatomical distribution pattern of neurofibrillary tangles according to Braak and Braak stages [4], A β pathology also follows a chronological progression course and appears in distinct susceptible brain regions, including temporal neocortex, entorhinal cortex and CA1 region [5, 6]

Several reports have demonstrated that A β peptides may adopt different molecular assembly states, including soluble monomers and oligomers as well as fibrillar forms [7, 8]. The latter forms represent the end product of a progressive misfolding process lastly resulting in the formation of insoluble amyloid plaque [9, 10]. While extracellular plaques display only a minor degree of toxicity and cannot be correlated to the extent of neuronal and cognitive alterations [11], novel concepts propose the toxicity of A β -derived diffusible ligands (ADDLs) or soluble toxic oligomers [12, 13]. Indeed, studies in transgenic mice harboring a novel APP mutation (E693 Δ), causing preferentially A β oligomers without any development of extracellular fibrillar A β deposits have shown that intracellular oligomers correlate with extensive neuronal cell death, impaired synaptic plasticity and lead to severe cognitive

decline [14]. In the past, several different oligomeric assemblies and species of A β have been described *in vitro* and in AD brain specimen [15, 16]. However, it is currently not clear which toxic assemblies are most relevant in AD pathogenesis [17].

A β displays a variety of N- and C-terminal truncations even in the same plaques [18]. N-terminal truncations modulate aggregation kinetics and resistance towards proteolytic degradation. In addition to C-terminal variations such as A β_{1-40} and A β_{1-42} , several N-terminal truncated A β versions have been identified in AD brains. Saido et al. elucidated the predominant presence of A β_{pE3} (N-terminal truncated A β starting with pyroglutamate) in plaques of AD brains [19]. The formation of N-terminal pyroglutamate (pE) is catalyzed by glutamate cyclase (QC), an enzyme that was found significantly up-regulated in AD brains. Interestingly, selective overexpression of A β_{pE3-42} within neurons induced neurodegeneration and caused a severe neurological phenotype [20]. Furthermore, pharmacologic intervention *via* QC-inhibitors resulted in reduced A $\beta_{x-40/42}$ levels, decreased plaque formation and improved memory performance [21]. Taken together, these results implicate the potential of A β_{pE3-42} derivatives as valuable therapeutic and diagnostic target strategies in AD. In this regard, we recently generated a novel monoclonal antibody (9D5) that selectively detects oligomeric assemblies of A β_{pE3} [22]. In contrast to other A β antibodies, the conformation-specific antibody 9D5 is made against a neoepitope and selectively identifies structural determinants of soluble nonfibrillar oligomers.

Insoluble deposits and diffusible oligomers from various proteinopathies may share common structural epitopes [7]. Indeed, conformation-dependent antibodies may recognize a common neo-epitope resulting in a cross-reactive response to various aggregation-prone proteins [23, 24]. Thus, in the present study, we extend our previous findings and further characterize the antibody 9D5 using an immunohistochemical approach. We 1) analyse a cohort of neurodegenerative diseases to determine potential cross-reactivity of 9D5 with other proteins; and 2) characterize and quantify 9D5 immunoreactivity of A β accumulation in sporadic AD and age-matched non-demented brains in comparison with a generic A β antibody (mAb NT244) and another conformational specific polyclonal antibody (pAb OC) [24]. The current study demonstrates the lack of cross-reactivity of 9D5 to other neurodegeneration-related protein aggregates and recognizes only a small proportion of total A β plaque deposition.

Materials and methods

Case selection

We performed our study on cases characterized neuropathologically according to recently published protocols [25], including seven cases with AD-related pathology in addition to two AD cases with concomitant limbic TDP-43 deposits, and three cases each of DLB, PD, MSA, PSP, PiD, CBD, AGD, FTLD-TDP, ALS, sporadic CJD (including MM-1, MV-2 and VV-2 subtypes [26];), and a single patient with Binswanger disease. Demographic data and examined anatomical regions are summarized in Table 1. Cases were obtained from the archives of the Institute of Neurology, Medical University of Vienna (Vienna, Austria) in the frame of a study (“Molecular neuropathologic investigation of neurodegenerative diseases”) approved by the Ethical Committee of the Medical University of Vienna. In addition, we included ten aged-matched control (Co) patients obtained from the Netherlands Brain Bank (NBB, Amsterdam, Netherlands) and cortical frozen sections from an AD case by the University of Leipzig.

Immunohistochemistry

Formalin-fixed paraffin-embedded sections were used to detect amyloid- β (A β) deposits by immunohistochemistry (IHC) as described previously [27]. In brief, 4 μ m paraffin sections mounted on glass slides were deparaffinized in xylene and rehydrated in ethanol. After blocking of the endogenous peroxidase activity by 0.3% hydrogen peroxide in methanol, either (A) no pretreatment; or the following epitope retrieval methods were applied: (B) 60-min in a steamer in 0.01 M citrate buffer pH 6.0; (C) 60-min in a steamer in 0.01 M citrate buffer pH 6.0 followed by 3 min formic acid (98%) treatment, and (D) 1 hour incubation in 80% formic acid. Adjacent sections of AD brain samples including temporal and entorhinal cortex, and hippocampus were immunostained using the following anti-A β antibodies: antibody 9D5 that detects a conformational neoepitope (mouse monoclonal, 1:100, University Medicine Goettingen and Synaptic Systems [22]), the conformation-dependent antibody OC that recognizes fibrils and soluble fibrillar A β oligomers of various molecular weights (rabbit polyclonal, 1:1000, generous gift of C. Glabe [24]), and the commercially available antibody NT244 detecting generic A β (generated by immunizing with A β 1–16; mouse monoclonal, 1:1000, cat. no. #218211, Synaptic Systems). All primary antibodies were incubated overnight in a humidified chamber at 4°C. Sections were subsequently incubated with a horseradish peroxidase-conjugated polymer, which carries

antibodies to rabbit and mouse immunoglobulins (EnvisionTM+/HRP, Dako, Glostrup, Denmark), and signals were visualized with the highly sensitive 3,3'-diaminobenzidine plus (DAB+) (Dako). Counterstaining was carried out with hematoxylin. As negative control, the primary antibody was replaced with blocking solution. To further evaluate the specificity of antibody 9D5, we applied the following mouse monoclonal antibodies: anti-tau AT8 (pS202, 1:200, Pierce Biotechnology, Rockford, IL, USA), anti-phospho-TDP-43 (pS409/410, 1:2,000, Cosmo Bio, Tokyo, Japan), anti- α -synuclein (1:10,000, clone 4D6, Signet, Dedham, MA, USA), and anti-PrP (1:1,000, 12F10, Cayman Chemical, Ann Arbor, MI, USA).

Frozen tissue sections from the area 7 of an AD case were prepared and stained with 9D5 (1:100) after blocking of the endogenous peroxidase activity by 0.3% hydrogen peroxide in methanol followed by 10 min formic acid (98%) treatment and developed with streptavidin/biotinyl-peroxidase method using nickel-enhanced diaminobenzidine as chromogene.

Double immunofluorescence labeling and laser confocal microscopy

Double immunolabeling was performed using the monoclonal antibody 9D5 (1:100) and the rabbit polyclonal anti-A β ₄₀ antibody (1:200; Signet, Dedham, MA, USA detects the C-terminus of A β ₄₀ and does not cross-react with A β ₄₂ or APP) and pretreatment protocol C (see above). The fluorescence-labeled secondary antibodies were Alexa Fluor (AF) 555 donkey anti-mouse IgG (1:200; Molecular Probes, Inc., Eugene, OR, USA), and AF 488 goat anti-rabbit (1:200; Molecular Probes, Inc.). We evaluated the double fluorescence labeling with a Zeiss LSM 510 confocal laser microscope.

Morphometric assessment of A β deposits

Adjacent sections of 400x magnification were stained with the three A β antibodies (9D5, OC, and NT244) and subsequently photographed with an Olympus DP-50 camera. Extent of A β staining was evaluated in entorhinal cortex (EC), gyrus temporalis superior (GTS) and in the hippocampal region CA1. After maximal separation from background tissue, a fixed intensity threshold was applied to select brown-colored chromogen (DAB)-stained pixels in the same selected areas of each antibody. The images were then converted to black and white and quantitation of black pixels was performed using the Image J software (version 1.41o, National Institutes of Health). Quantitation of staining parameters were displayed as integrated optical density (arbitrary unit). In addition, we semiquantitatively evaluated different deposits (diffuse, cored plaques, primitive plaques, vascular deposits) in

subregions CA1, CA4, dentate gyrus, subiculum, entorhinal, and temporal cortices from the AD cases.

Statistical analysis

Statistical differences were calculated using one-way analysis of variance (ANOVA) followed by unpaired *t*-tests as indicated. All data are given as means \pm SEM. Significance levels of unpaired *t*-tests are given as follows: ****p* < 0.001; ***p* < 0.01; **p* < 0.05. All calculations were performed using GraphPad Prism version 5.00 (GraphPad Software, San Diego, CA, USA).

Results

Comparison of various epitope retrieval methods

The Envision[™]+ detection system used is a standardized and sensitive detection method [28]. In order to optimize the staining procedures, we performed comparative analysis of different antigen retrieval methods (see details in material and methods) and compared immunoreactivity of extracellular A β -plaques and CAA. 9D5 provided a strong and specific staining of A β deposits in vessels even without antigen retrieval (**Supplemental Fig. 1**). In terms of detecting extracellular A β deposits, the combined heat and FA antigen retrieval protocol (protocol "C") unequivocally demonstrated the highest staining intensity of certain A β plaques. For further specificity and comparative studies, we used this combined pretreatment (**Fig. 1**). In addition, we immunostained fresh-frozen tissue from a sporadic AD case: 9D5 antibody stains A β deposits only with formic acid pretreatment (**Supplemental Fig. 2**)

9D5 antibody presents no cross-reactivity with other aggregated protein deposits

The following pathological structures showed no immunoreactivity using 9D5 antibody (**Fig. 2**):

- 1) Phospho-Tau immunoreactive structures, including neurofibrillary tangles in AD and PSP, tufted astrocytes (PSP), astrocytic plaques (CBD) and oligodendroglial coiled bodies in PSP and CBD, dystrophic neurites in AD, Pick bodies in PiD, and grains in AGD.
- 2) α -Synuclein immunopositive Lewy bodies (brainstem and cortical) and Lewy neurites in PD and DLB, and glial cytoplasmic inclusions in MSA.

- 3) Phospho-TDP-43 immunoreactive neuronal cytoplasmic and neuritic deposits in FTLD-TDP, ALS, and AD with limbic TDP-43 deposits.
- 4) PrP immunopositive amyloid plaques, synaptic, plaque-like, and perineuronal deposits.

In addition, we did not observe any immunoreactivity associated with small vessel disease in Binswanger disease.

Antibody 9D5 immunostains only a fraction of A β deposits in AD brains

When evaluating different forms of A β deposits, we could document the maturation process of amyloid plaques with the antibody 9D5, starting from occasional intraneuronal cytoplasmic dots, seen only in the presubiculum and entorhinal cortex of the examined AD cases, through perineuronal deposition to granulo-fibrillar diffuse, primitive, and cored plaques (**Fig 3A, C, E**). However, the extent of visualized A β fibrils was much less in comparison with NT244 immunolabeling (**Fig. 3B, D, F**). This was further supported by double labeling with A β_{40} antibody (**Fig. 3G**). Thus, while antibody 9D5 immunolabeled all subtypes of A β deposits (**Figs. 3A, C, E and 4A**), morphometric evaluation of immunodeposits in three different anatomical regions demonstrated significantly less extent and intensity of immunoreactivity using the 9D5 antibody as compared to NT244 or OC antibodies (**Fig. 4B and C**). When evaluating regional differences in the distribution of immunolabeling of different deposits, we observed no striking differences (data not shown).

In control cases, using antibodies NT244 and OC we observed diffuse parenchymal deposits, occasional cored plaques, and vessel wall deposits in five, while in another five we did not observe any immunoreactivities. Intraneuronal immunoreactivity was not seen. All other deposits were immunolabeled as seen in AD cases: only a portion of diffuse granulofibrillar A β deposits were immunopositive with antibody 9D5 (see **Supplemental Fig. 3**).

Discussion

Like other amyloidogenic proteins, the A β protein can adopt a number of different molecular assembly states, from soluble monomers and oligomers to insoluble fibrillar structures [24]. There is increasing evidence that A β oligomers represent the primary neurotoxic species and are closely associated with key elements of AD pathogenesis, such as synaptic dysfunction and neuron loss. Since the first description of oligomers, several alternative forms have emerged as possible disease-causing agents [29]. However, A β

oligomers comprise a heterogenous group (e.g. dimers, A β *56 and globulomers) displaying different toxic activities and are formed under various conditions [30-32].

In our view, the current challenge of antibody-based AD therapy is the elimination or neutralisation of pathological intermediate oligomers, without depleting their monomeric or higher-ordered fibrillar forms. Antibodies targeting linear A β epitopes are less favorable due to their inability to distinguish between physiological (monomeric) and pathological (oligomeric) derivatives. Several conformation-dependent antibodies have been developed using different strategies. In addition, many oligomeric A β structures (and corresponding antibodies) have been reported so far, however, there is a lack of information whether these oligomers really exist in AD brain. O’Nuallain and Wetzel described conformation-dependent antibodies (W01 and W02) that preferentially bind insoluble, mature fibrils, rather than soluble oligomers and monomers [33]. Another group generated a panel of conformational polyclonal antibodies (including A11 and OC) that selectively recognize A β oligomers and fibrils without detecting monomeric variants [23, 24]. These antibodies react with fibrillogenic proteins from other proteinopathies. This intriguing cross-reactivity suggests the existence of common three-dimensional structures that are independent from the linear amino acid side chain information. In contrast, conformation-specific antibodies directed against ADDLs (A β ₁₋₄₂ oligomers) present no cross-reactivity with other amyloidogenic proteins and selectively bind A β oligomers and fibrils with little monomer binding [34, 35].

We followed a different approach based on the concept that N-terminally truncated A β species, in particular A β _{pE3-x}, represent an important element in the initiation of pathological cascades in AD [21]. It was recently shown that the presence of A β _{pE3-x} induces neurotoxicity *in vitro* and *in vivo* [20, 36]. Furthermore, it was demonstrated that monomers of these N-terminally truncated variants are more prone to aggregate and rapidly form intermediate oligomeric assemblies (accelerated up to 250-fold compared to unmodified A β), implicating A β _{pE3-x} as a putative seeding component [37]. In a first effort, we analysed the distribution of A β _{pE3-x} in mouse models, sporadic and familial AD cases. Therefore, we generated two monoclonal antibodies directed against the linear A β epitope starting with pyroglutamate (mAb 2-48 and mAb 1-57). Comparison of their immunoreactivities with a generic pan-A β antibody (4G8) demonstrated high abundance and equal amounts of plaques staining with 4G8 and 2-48 [38]. Given the increasing interest in A β _{pE3-x}, we integrated our previous research on N-terminally modified A β species into the oligomer concept and

developed the conformation-dependent monoclonal antibody 9D5 that selectively recognizes oligomeric assemblies of A β _{pE3-38} derivatives [39]. Size-exclusion chromatography followed by dot blot analysis revealed that 9D5 presents no cross-reactivity with A β ₁₋₄₂ variants (monomers to fibrils) and selectively detects a neoepitope generated by low-molecular weight A β _{pE3-x} oligomers (4-10mer), but not monomers and dimers [22].

In the current study, we further investigated the 9D5-specific staining properties of amyloid deposits in sporadic AD and age-matched control subjects. In line with other studies, formic acid remarkably enhanced A β immunostaining compared to other antigen retrieval methods, suggesting that the conformation recognized by 9D5 is also observed in fibril-dominated A β deposits [40, 41]. 9D5 immunolabeled only a fraction of the total A β immunoreactivity that was visualized by the generic antibody NT244 (recognizing a linear epitope) and the conformation-dependent antibody OC (binding to a conformational epitope). Morphological classification of 9D5 immunopositive structures revealed that apparently the whole spectrum of A β deposits can be detected. Oligomer-specific immunoreactivity was also associated within large cored and diffuse plaques. Nonetheless, 9D5-immunoreactivity only partially overlapped with A β ₄₀-specific labeling, implicating differences in the molecular protein composition of amyloid plaques. Small punctuate clusters within neurons and scattered labeling surrounding individual cells were also seen in AD brains. Such perineuronal immunoreactivity is similar to that seen with ADDL-generated oligomeric antibodies and has been attributed to oligomer attachment to synapses (synaptic-type deposits), occurring at an early stage in AD pathology or even preclinically [42, 43].

Since the initial description of conformational-specific antibodies, an interesting issue was that they cross-react with various other fibrillogenic, disease-associated proteins. Addressing this issue, the major finding of the current study is that we could exclude cross-reactivity with the most prevalent neurodegeneration-related amyloidogenic proteins. Furthermore, our study demonstrated that 9D5 detects only a minority of AD-related plaques in sporadic cases. To highlight its implication, it must be noted, that in human patients, the first active immunization trials using AN1792 were halted in phase 2, because of severe side effects (such as meningoencephalitis) and lack of clinical efficacy. Therefore passive immunization has become a valuable alternative [44, 45]. In this context, 9D5 represents a promising therapeutic strategy in the management of AD (see review [39]).

Acknowledgements:

The authors thank Rakez Kayed and Charles Glabe (Department of Molecular Biology and Biochemistry, University of California) for the polyclonal OC antiserum. We also thank Irene Leisser, Sabine Kaindl and Elisabeth Mitterer (Institute of Neurology, Medical University of Vienna) for excellent technical assistance. The authors report no conflict of interest.

References

- [1] Selkoe DJ (2001) Alzheimer's disease: genes, proteins, and therapy. *Physiol Rev* **81**, 741-766.
- [2] Kovacs GG, Botond G, Budka H (2010) Protein coding of neurodegenerative dementias: the neuropathological basis of biomarker diagnostics. *Acta Neuropathol* **119**, 389-408.
- [3] Duyckaerts C, Delatour B, Potier MC (2009) Classification and basic pathology of Alzheimer disease. *Acta Neuropathol* **118**, 5-36.
- [4] Braak H, Braak E (1991) Neuropathological staging of Alzheimer-related changes. *Acta Neuropathol* **82**, 239-259.
- [5] Thal DR, Rub U, Schultz C, Sassin I, Ghebremedhin E, Del Tredici K, Braak E, Braak H (2000) Sequence of Abeta-protein deposition in the human medial temporal lobe. *J Neuropathol Exp Neurol* **59**, 733-748.
- [6] Thal DR, Rub U, Orantes M, Braak H (2002) Phases of A beta-deposition in the human brain and its relevance for the development of AD. *Neurology* **58**, 1791-1800.
- [7] Haass C, Selkoe DJ (2007) Soluble protein oligomers in neurodegeneration: lessons from the Alzheimer's amyloid beta-peptide. *Nat Rev Mol Cell Biol* **8**, 101-112.
- [8] Walsh DM, Selkoe DJ (2007) A beta oligomers - a decade of discovery. *J Neurochem* **101**, 1172-1184.
- [9] Margittai M, Langen R (2008) Fibrils with parallel in-register structure constitute a major class of amyloid fibrils: molecular insights from electron paramagnetic resonance spectroscopy. *Q Rev Biophys* **41**, 265-297.
- [10] Skovronsky DM, Lee VM, Trojanowski JQ (2006) Neurodegenerative diseases: new concepts of pathogenesis and their therapeutic implications. *Annu Rev Pathol* **1**, 151-170.
- [11] De Strooper B (2010) Proteases and proteolysis in Alzheimer disease: a multifactorial view on the disease process. *Physiol Rev* **90**, 465-494.
- [12] Klein WL, Krafft GA, Finch CE (2001) Targeting small Abeta oligomers: the solution to an Alzheimer's disease conundrum? *Trends Neurosci* **24**, 219-224.
- [13] Selkoe DJ (2002) Alzheimer's disease is a synaptic failure. *Science* **298**, 789-791.
- [14] Tomiyama T, Matsuyama S, Iso H, Umeda T, Takuma H, Ohnishi K, Ishibashi K, Teraoka R, Sakama N, Yamashita T, Nishitsuji K, Ito K, Shimada H, Lambert MP, Klein WL, Mori H (2010) A mouse model of amyloid beta oligomers: their contribution to synaptic alteration, abnormal tau phosphorylation, glial activation, and neuronal loss in vivo. *J Neurosci* **30**, 4845-4856.
- [15] Chromy BA, Nowak RJ, Lambert MP, Viola KL, Chang L, Velasco PT, Jones BW, Fernandez SJ, Lacor PN, Horowitz P, Finch CE, Krafft GA, Klein WL (2003) Self-assembly of Abeta(1-42) into globular neurotoxins. *Biochemistry* **42**, 12749-12760.
- [16] Shankar GM, Li S, Mehta TH, Garcia-Munoz A, Shepardson NE, Smith I, Brett FM, Farrell MA, Rowan MJ, Lemere CA, Regan CM, Walsh DM, Sabatini BL, Selkoe DJ (2008) Amyloid-beta protein dimers isolated directly from Alzheimer's brains impair synaptic plasticity and memory. *Nat Med* **14**, 837-842.
- [17] Klein WL (2002) Abeta toxicity in Alzheimer's disease: globular oligomers (ADDLs) as new vaccine and drug targets. *Neurochem Int* **41**, 345-352.
- [18] Hartig W, Goldhammer S, Bauer U, Wegner F, Wirths O, Bayer TA, Grosche J (2010) Concomitant detection of beta-amyloid peptides with N-terminal truncation and different C-terminal endings in cortical plaques from cases with Alzheimer's disease, senile monkeys and triple transgenic mice. *J Chem Neuroanat* **40**, 82-92.

- [19] Saido TC, Iwatsubo T, Mann DM, Shimada H, Ihara Y, Kawashima S (1995) Dominant and differential deposition of distinct beta-amyloid peptide species, A beta N3(pE), in senile plaques. *Neuron* **14**, 457-466.
- [20] Wirths O, Breyhan H, Cynis H, Schilling S, Demuth HU, Bayer TA (2009) Intraneuronal pyroglutamate-Abeta 3-42 triggers neurodegeneration and lethal neurological deficits in a transgenic mouse model. *Acta Neuropathol* **118**, 487-496.
- [21] Schilling S, Zeitschel U, Hoffmann T, Heiser U, Francke M, Kehlen A, Holzer M, Hutter-Paier B, Prokesch M, Windisch M, Jagla W, Schlenzig D, Lindner C, Rudolph T, Reuter G, Cynis H, Montag D, Demuth HU, Rossner S (2008) Glutaminyl cyclase inhibition attenuates pyroglutamate A beta and Alzheimer's disease-like pathology. *Nat Med* **14**, 1106-1111.
- [22] Wirths O, Erck C, Martens H, Harmeier A, Geumann C, Jawhar S, Kumar S, Multhaup G, Walter J, Ingelsson M, Degerman-Gunnarsson M, Kalimo H, Huitinga I, Lannfelt L, Bayer TA (2010) Identification of low molecular weight pyroglutamate A{beta} oligomers in Alzheimer disease: a novel tool for therapy and diagnosis. *J Biol Chem* **285**, 41517-41524.
- [23] Kaye R, Head E, Thompson JL, McIntire TM, Milton SC, Cotman CW, Glabe CG (2003) Common structure of soluble amyloid oligomers implies common mechanism of pathogenesis. *Science* **300**, 486-489.
- [24] Kaye R, Head E, Sarsoza F, Saing T, Cotman CW, Necula M, Margol L, Wu J, Breydo L, Thompson JL, Rasool S, Gurlo T, Butler P, Glabe CG (2007) Fibril specific, conformation dependent antibodies recognize a generic epitope common to amyloid fibrils and fibrillar oligomers that is absent in prefibrillar oligomers. *Mol Neurodegener* **2**, 18.
- [25] Kovacs GG, Budka H (2010) Current concepts of neuropathological diagnostics in practice: neurodegenerative diseases. *Clin Neuropathol* **29**, 271-288.
- [26] Kovacs GG, Budka H (2009) Molecular pathology of human prion diseases. *Int J Mol Sci* **10**, 976-999.
- [27] Kovacs GG, Gelpi E, Lehotzky A, Hoftberger R, Erdei A, Budka H, Ovadi J (2007) The brain-specific protein TPPP/p25 in pathological protein deposits of neurodegenerative diseases. *Acta Neuropathol* **113**, 153-161.
- [28] Sabatini E, Bisgaard K, Ascani S, Poggi S, Piccioli M, Ceccarelli C, Pieri F, Fraternali-Orcioni G, Pileri SA (1998) The EnVision++ system: a new immunohistochemical method for diagnostics and research. Critical comparison with the APAAP, ChemMate, CSA, LABC, and SABC techniques. *J Clin Pathol* **51**, 506-511.
- [29] Lambert MP, Barlow AK, Chromy BA, Edwards C, Freed R, Liosatos M, Morgan TE, Rozovsky I, Trommer B, Viola KL, Wals P, Zhang C, Finch CE, Krafft GA, Klein WL (1998) Diffusible, nonfibrillar ligands derived from Abeta1-42 are potent central nervous system neurotoxins. *Proc Natl Acad Sci U S A* **95**, 6448-6453.
- [30] Kuo YM, Emmerling MR, Vigo-Pelfrey C, Kasunic TC, Kirkpatrick JB, Murdoch GH, Ball MJ, Roher AE (1996) Water-soluble Abeta (N-40, N-42) oligomers in normal and Alzheimer disease brains. *J Biol Chem* **271**, 4077-4081.
- [31] Barghorn S, Nimmrich V, Striebinger A, Krantz C, Keller P, Janson B, Bahr M, Schmidt M, Bitner RS, Harlan J, Barlow E, Ebert U, Hillen H (2005) Globular amyloid beta-peptide oligomer - a homogenous and stable neuropathological protein in Alzheimer's disease. *J Neurochem* **95**, 834-847.
- [32] Lesne S, Koh MT, Kotilinek L, Kaye R, Glabe CG, Yang A, Gallagher M, Ashe KH (2006) A specific amyloid-beta protein assembly in the brain impairs memory. *Nature* **440**, 352-357.

- [33] O'Nuallain B, Wetzel R (2002) Conformational Abs recognizing a generic amyloid fibril epitope. *Proc Natl Acad Sci U S A* **99**, 1485-1490.
- [34] Lambert MP, Viola KL, Chromy BA, Chang L, Morgan TE, Yu J, Venton DL, Krafft GA, Finch CE, Klein WL (2001) Vaccination with soluble Abeta oligomers generates toxicity-neutralizing antibodies. *J Neurochem* **79**, 595-605.
- [35] Lambert MP, Velasco PT, Viola KL, Klein WL (2009) Targeting generation of antibodies specific to conformational epitopes of amyloid beta-derived neurotoxins. *CNS Neurol Disord Drug Targets* **8**, 65-81.
- [36] Russo C, Violani E, Salis S, Venezia V, Dolcini V, Damonte G, Benatti U, D'Arrigo C, Patrone E, Carlo P, Schettini G (2002) Pyroglutamate-modified amyloid beta-peptides--AbetaN3(pE)--strongly affect cultured neuron and astrocyte survival. *J Neurochem* **82**, 1480-1489.
- [37] Schilling S, Lauber T, Schaupp M, Manhart S, Scheel E, Bohm G, Demuth HU (2006) On the seeding and oligomerization of pGlu-amyloid peptides (in vitro). *Biochemistry* **45**, 12393-12399.
- [38] Wirths O, Bethge T, Marcello A, Harmeier A, Jawhar S, Lucassen PJ, Multhaup G, Brody DL, Esparza T, Ingelsson M, Kalimo H, Lannfelt L, Bayer TA (2010) Pyroglutamate Abeta pathology in APP/PS1KI mice, sporadic and familial Alzheimer's disease cases. *J Neural Transm* **117**, 85-96.
- [39] Jawhar S, Wirths O, Bayer TA (2011) Pyroglutamate Abeta -- a hatchet man in Alzheimer disease. *J Biol Chem* **286**, 38825-38832.
- [40] Cummings BJ, Mason AJ, Kim RC, Sheu PC, Anderson AJ (2002) Optimization of techniques for the maximal detection and quantification of Alzheimer's-related neuropathology with digital imaging. *Neurobiol Aging* **23**, 161-170.
- [41] Yamashita S (2007) Heat-induced antigen retrieval: mechanisms and application to histochemistry. *Prog Histochem Cytochem* **41**, 141-200.
- [42] Lacor PN, Buniel MC, Chang L, Fernandez SJ, Gong Y, Viola KL, Lambert MP, Velasco PT, Bigio EH, Finch CE, Krafft GA, Klein WL (2004) Synaptic targeting by Alzheimer's-related amyloid beta oligomers. *J Neurosci* **24**, 10191-10200.
- [43] Takahashi RH, Almeida CG, Kearney PF, Yu F, Lin MT, Milner TA, Gouras GK (2004) Oligomerization of Alzheimer's beta-amyloid within processes and synapses of cultured neurons and brain. *J Neurosci* **24**, 3592-3599.
- [44] Solomon B, Frenkel D (2010) Immunotherapy for Alzheimer's disease. *Neuropharmacology* **59**, 303-309.
- [45] Boche D, Denham N, Holmes C, Nicoll JA (2010) Neuropathology after active Abeta42 immunotherapy: implications for Alzheimer's disease pathogenesis. *Acta Neuropathol* **120**, 369-384.

Table 1. Demographic data and examined anatomical regions of the cases involved in our study. Abbreviations: AD: Alzheimer disease, B&B: Braak and Braak stage, DLB: dementia with Lewy bodies, PD: Parkinson`s disease, MSA: multiple system atrophy, PSP: progressive supranuclear palsy, CBD: corticobasal degeneration, PiD: Pick`s disease, FTLD-TDP: frontotemporal lobar degeneration, ALS: amyotrophic lateralsclerosis, CJD: Creutzfeldt-Jakob disease, M: methionine, V: valine, Ent Cx: entorhinal cortex, Temp Cx: temporal cortex, SN: substantia nigra, Cbll: cerebellum.

No.	Case/Disease	Age	Sex	Examined regions
1	AD related changes (B&B III)	78	F	Hippocampus+Ent Cx+Temp Cx
2	AD related changes (B&B III)	84	M	Hippocampus+Ent Cx+Temp Cx
3	AD related changes (B&B V)	76	F	Hippocampus+Ent Cx+Temp Cx
4	AD related changes (B&B V)	81	M	Hippocampus+Ent Cx+Temp Cx
5	AD related changes (B&B V)	76	F	Hippocampus+Ent Cx+Temp Cx
6	AD related changes (B&B VI)	75	F	Hippocampus+Ent Cx+Temp Cx
7	AD related changes (B&B VI)	88	F	Hippocampus+Ent Cx+Temp Cx
8	AD related changes (B&B VI)+TDP	85	F	Hippocampus+Ent Cx+Temp Cx
9	AD related changes (B&B VI)+TDP	86	F	Hippocampus+Ent Cx+Temp Cx
10	Control-1	78	F	Hippocampus+Ent Cx+Temp Cx
11	Control-2	82	F	Hippocampus+Ent Cx+Temp Cx
12	Control-3	88	F	Hippocampus+Ent Cx+Temp Cx
13	Control-4	90	F	Hippocampus+Ent Cx+Temp Cx
14	Control-5	70	M	Hippocampus+Ent Cx+Temp Cx
15	Control-6	70	M	Hippocampus+Ent Cx+Temp Cx
16	Control-7	73	M	Hippocampus+Ent Cx+Temp Cx
17	DLB-1	78	M	Temporal Cx
18	DLB-2	82	M	Temporal Cx
19	DLB-3	81	F	Temporal Cx
20	PD-1	81	M	Mesencephalon (SN)
21	PD-2	62	M	Mesencephalon (SN)
22	PD-3	81	M	Mesencephalon (SN)
23	MSA-1	75	F	Pons
24	MSA-2	52	M	Pons
25	MSA-3	54	M	Pons
26	PSP-1	69	M	Basal Ganglia
27	PSP-2	63	M	Basal Ganglia
28	PSP-3	68	F	Basal Ganglia
29	CBD-1	70	M	Basal Ganglia
30	CBD-2	69	M	Basal Ganglia
31	CBD-3	67	M	Basal Ganglia
32	AGD-1	83	M	Hippocampus+Ent Cx+Temp Cx
33	AGD-2	85	F	Hippocampus+Ent Cx+Temp Cx
34	AGD-3	81	M	Hippocampus+Ent Cx+Temp Cx
35	PiD-1	63	F	Hippocampus+Ent Cx+Temp Cx
36	PiD-2	59	F	Hippocampus+Ent Cx+Temp Cx
37	PiD-3	70	F	Hippocampus+Ent Cx+Temp Cx
38	FTLD-TDP-1	66	M	Hippocampus+Ent Cx+Temp Cx
39	FTLD-TDP-2	55	F	Hippocampus+Ent Cx+Temp Cx
40	FTLD-TDP-3	62	F	Hippocampus+Ent Cx+Temp Cx
41	ALS-1	56	F	Spinal cord (cervical)
42	ALS-2	63	M	Spinal cord (cervical)
43	ALS-3	62	F	Spinal cord (cervical)
44	CJD MM-1	71	F	Hippocampus+Ent Cx+Temp Cx+Cbll
45	CJD MV-2	72	F	Hippocampus+Ent Cx+Temp Cx+Cbll
46	CJD VV-2	59	F	Hippocampus+Ent Cx+Temp Cx+Cbll
47	Binswanger disease	49	F	Basal Ganglia

Figure legends

Fig. 1. Immunostaining for 9D5: comparison of different antigen retrieval methods.

Compared to no pretreatment, 60-min steam heat pretreatment in citric acid buffer pH 6 failed to improve staining of β -amyloid deposits. However, 3-min formic acid (FA) pretreatment significantly increased staining intensity of extracellular A β plaques. Combined treatment of heat and FA further enhanced 9D5 immunoreactivity. Scale bars: A, 500 μ m; B, 200 μ m; C, 100 μ m.

Fig. 2. Representative images of various pathological structures in neurodegenerative diseases. These lack immunopositivity for the 9D5 antibody (second and fourth column from left). Phospho-Tau immunoreactive dystrophic neurites (asterisk), granulovacuolar degeneration (arrow), neurofibrillary tangles (arrowhead) in AD (A) and PSP with tufted astrocytes and globular tangles (B); Pick bodies in Pick's disease (C). α -Synuclein immunopositive brainstem (D; arrowhead indicates neuromelanin particles) and cortical (E; note the presence of A β deposits) Lewy bodies and Lewy neurites in PD and DLB, respectively; glial cytoplasmic inclusions in MSA (F). Phospho-TDP-43 immunoreactive neuronal cytoplasmic and neuritic deposits in an Alzheimer's disease case with limbic TDP pathology (G; note the presence of A β deposits). Pathological vessels in Binswanger encephalopathy (H). PrP immunopositive synaptic (I) and plaque (J) deposits in sporadic Creutzfeldt-Jakob disease. Scale bar in A represents 30 μ m for A-E, G and H, 50 μ m for F and J, and 80 μ m for I.

Fig. 3. Comparison of immunoreactivities using different antibodies.

Occasional intracytoplasmic dots are seen in small neurons of the entorhinal cortex using the 9D5 antibody (A), whereas much more perineuronal accumulation is detected by antibody NT244 (B). Similarly, granulofibrillar diffuse deposits (C, D) and the rim of cored plaques (E, F) are more extensively immunolabeled by NT-244 (D, F) than by 9D5 (C, E). Note the lack of intracytoplasmic staining in the neurons with prominent lipofuscin accumulation (C, indicated by arrowheads). Furthermore, combined immunolabeling of 9D5 and anti-A β ₁₋₄₀ produces not fully overlapping staining patterns (G). Scale bar in A represents 15 μ m for A-D and G, and 10 μ m for E, F.

Fig. 4. Immunostaining for 9D5 reveals cerebral amyloid angiopathy (CAA), subpial band-like, perivascular, fleecy, and focal deposits (**A**). Quantification of morphometric data of immunolabeled deposits in the CA1 subregion of the hippocampus, in the entorhinal (EC) and temporal cortex (GTS: Gyrus temporalis superior) using antibodies 9D5, NT244, and OC (**B**). *** $p < 0.001$; ** $p < 0.01$; * $p < 0.05$. Note the difference in the extent of immunostained deposits as represented by adjacent sections of the temporal cortex (**C**). Scale bar in **A** represents 20 μm for the left image, 10 μm for the three images on the right, and 30 μm for **C**. Asterisks in **C** indicate the same vessel.

No pretreatment



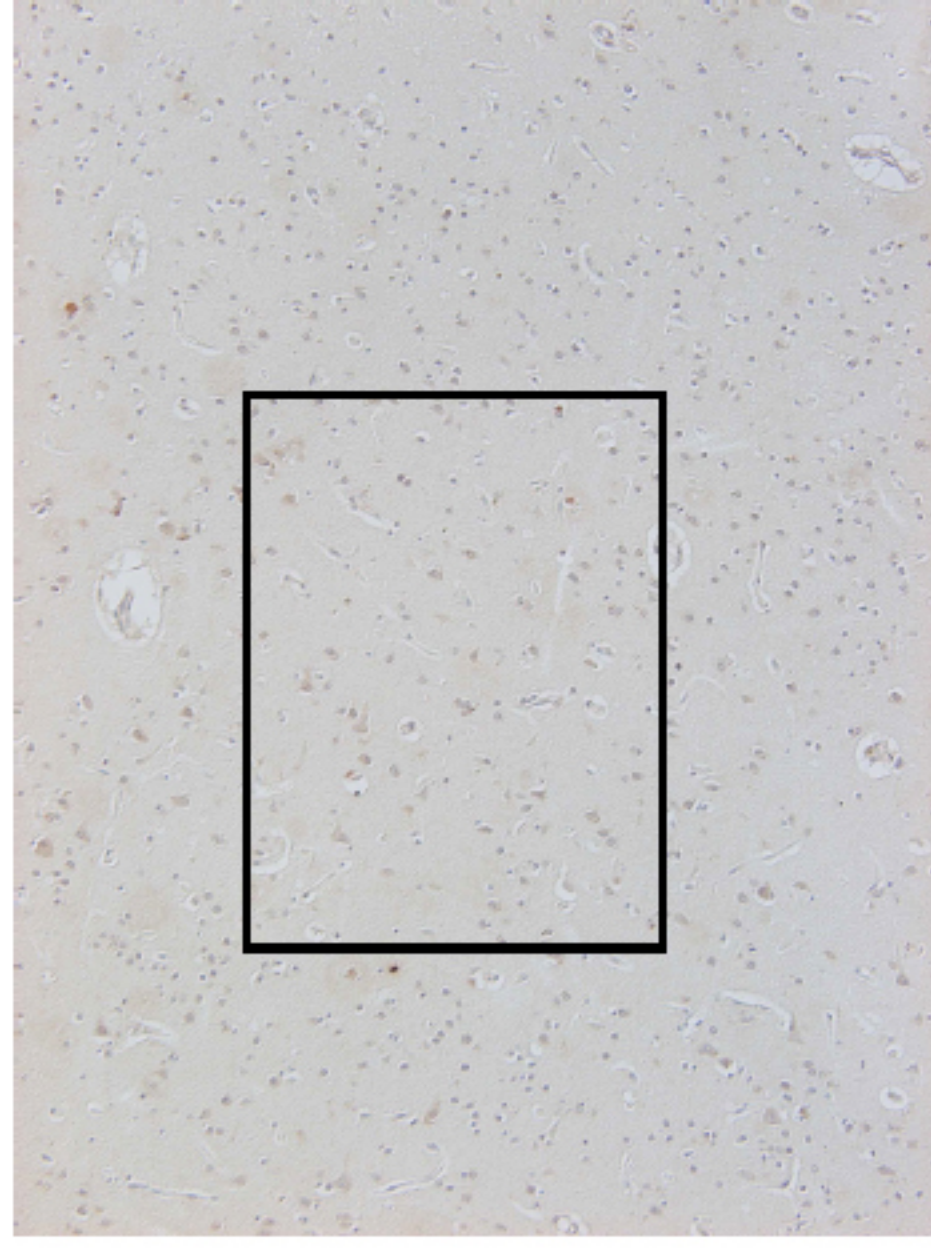

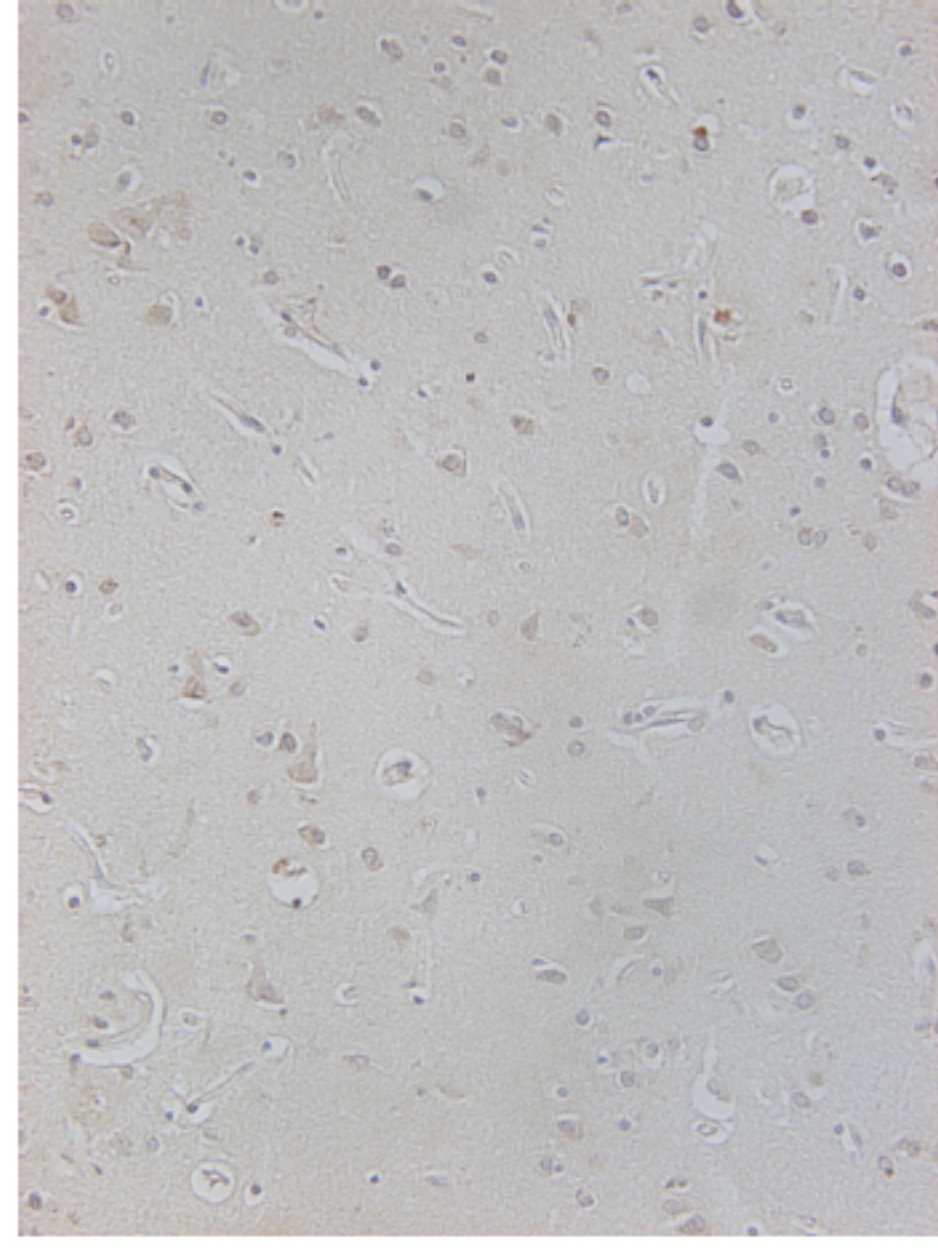

heat

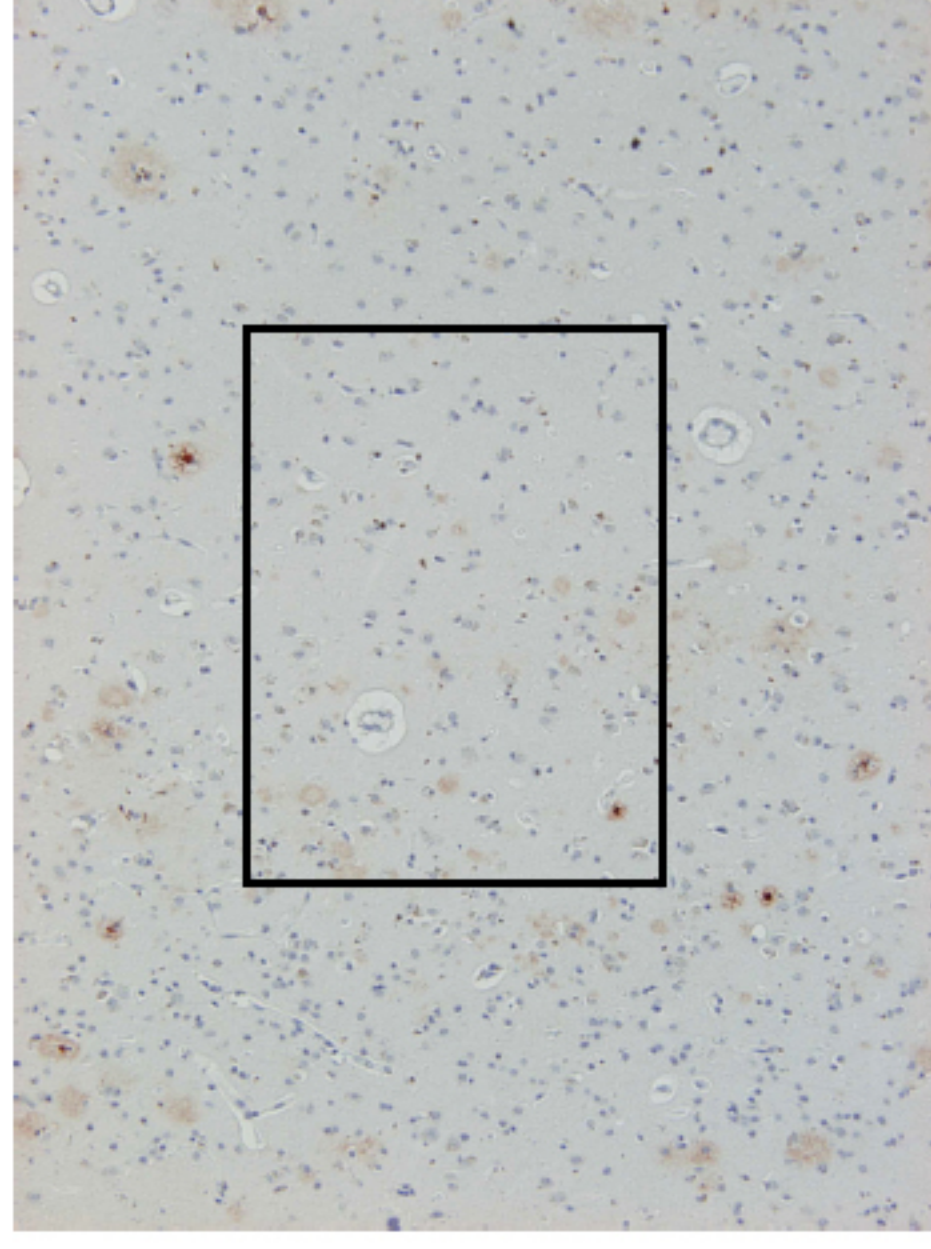

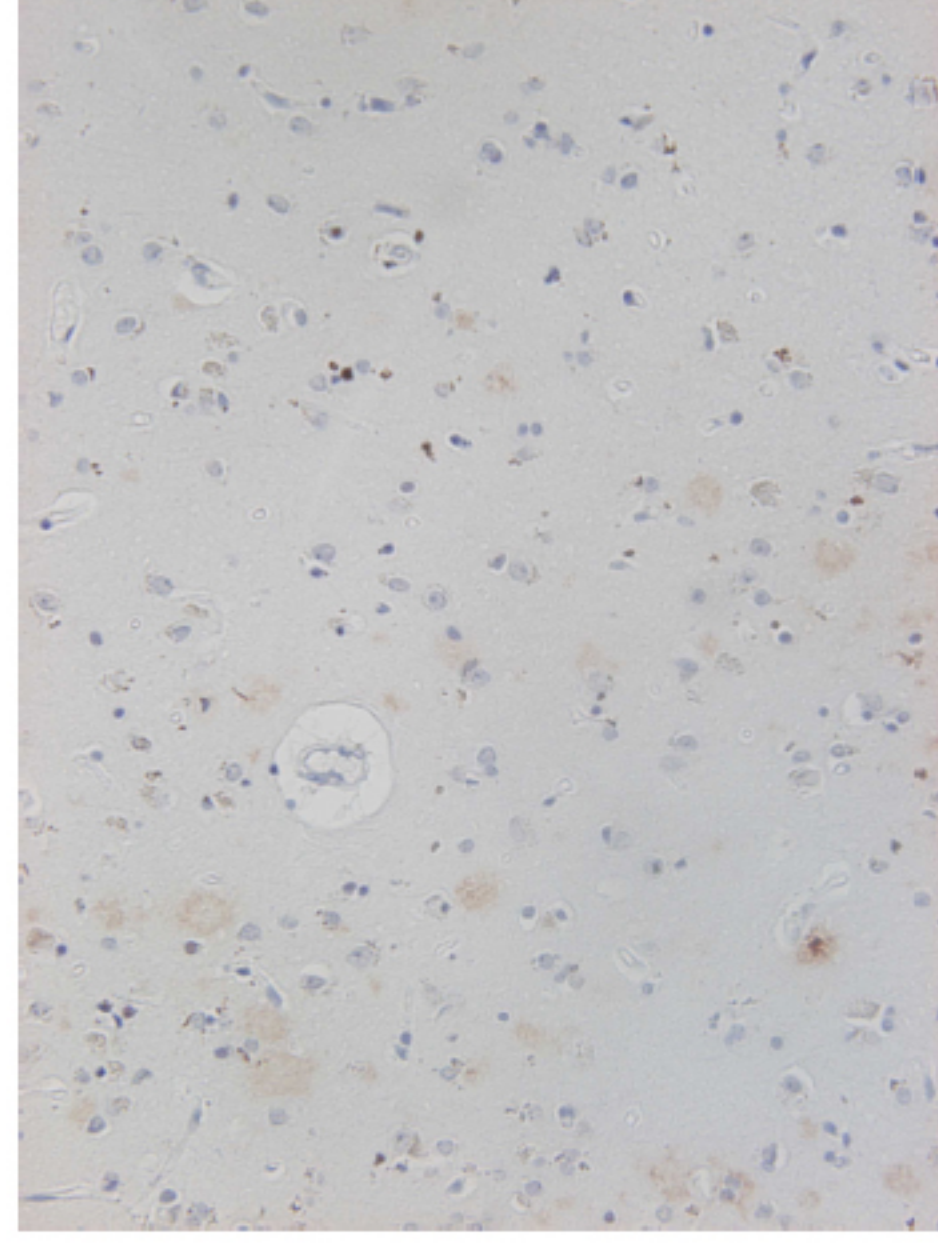

FA



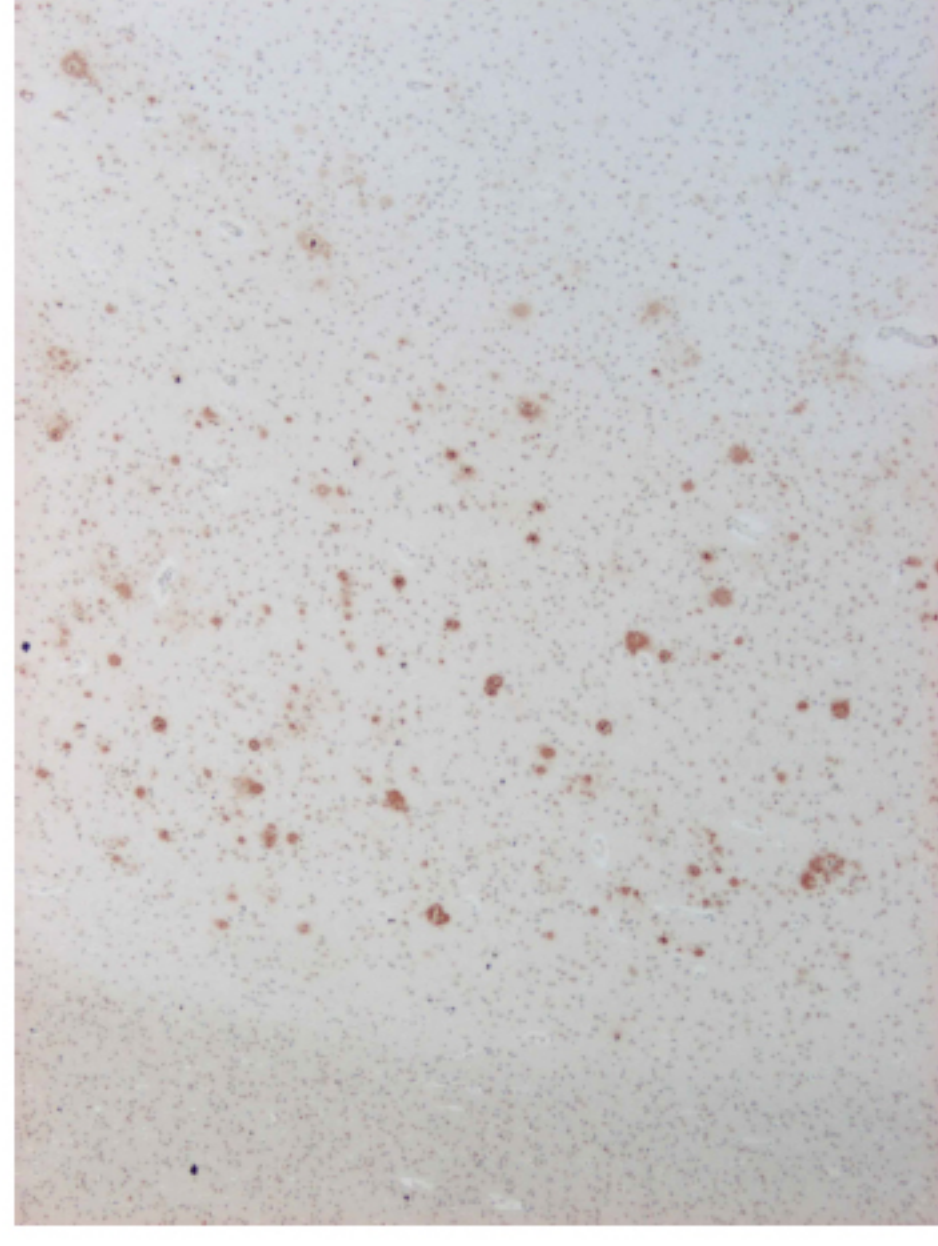

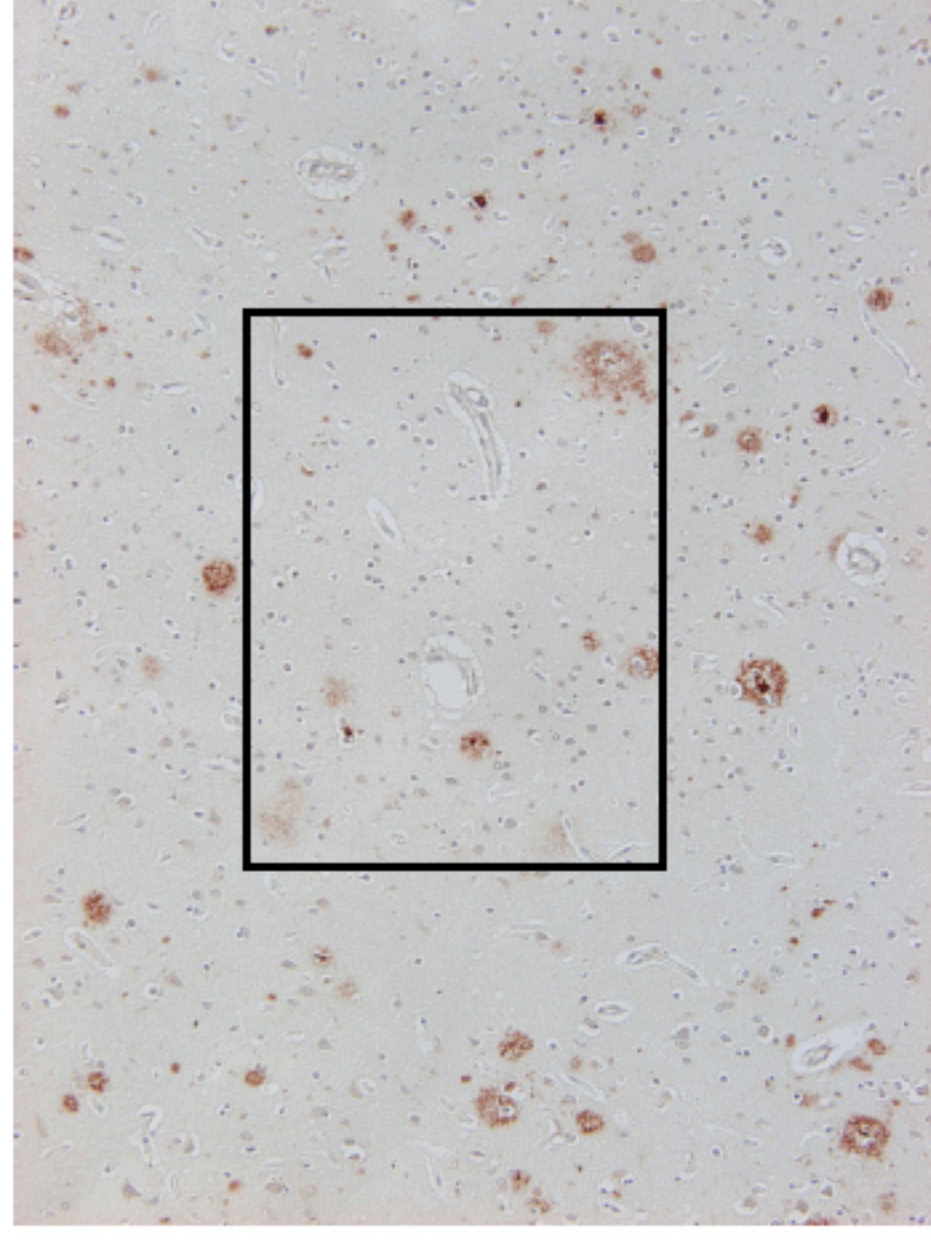

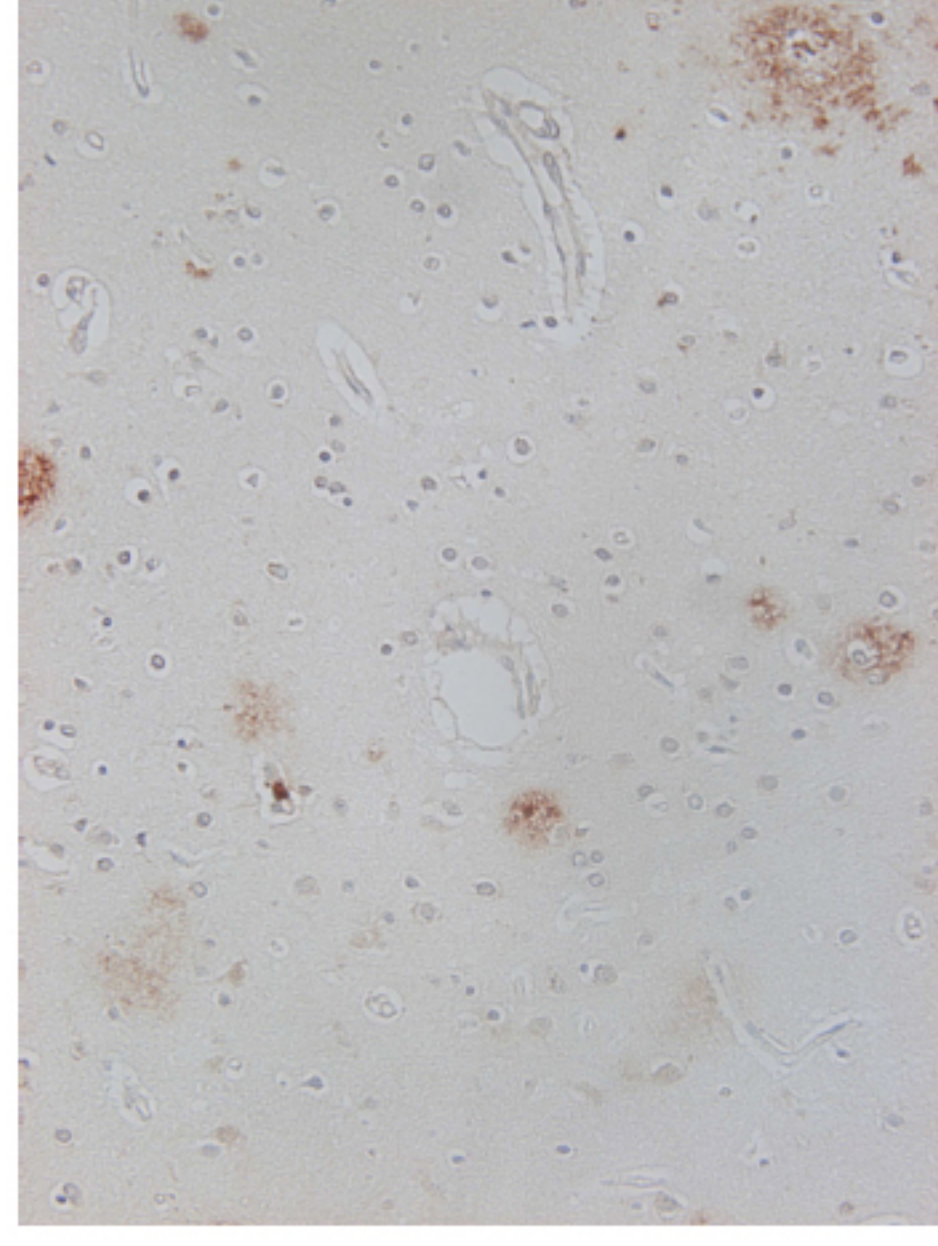

heat + FA





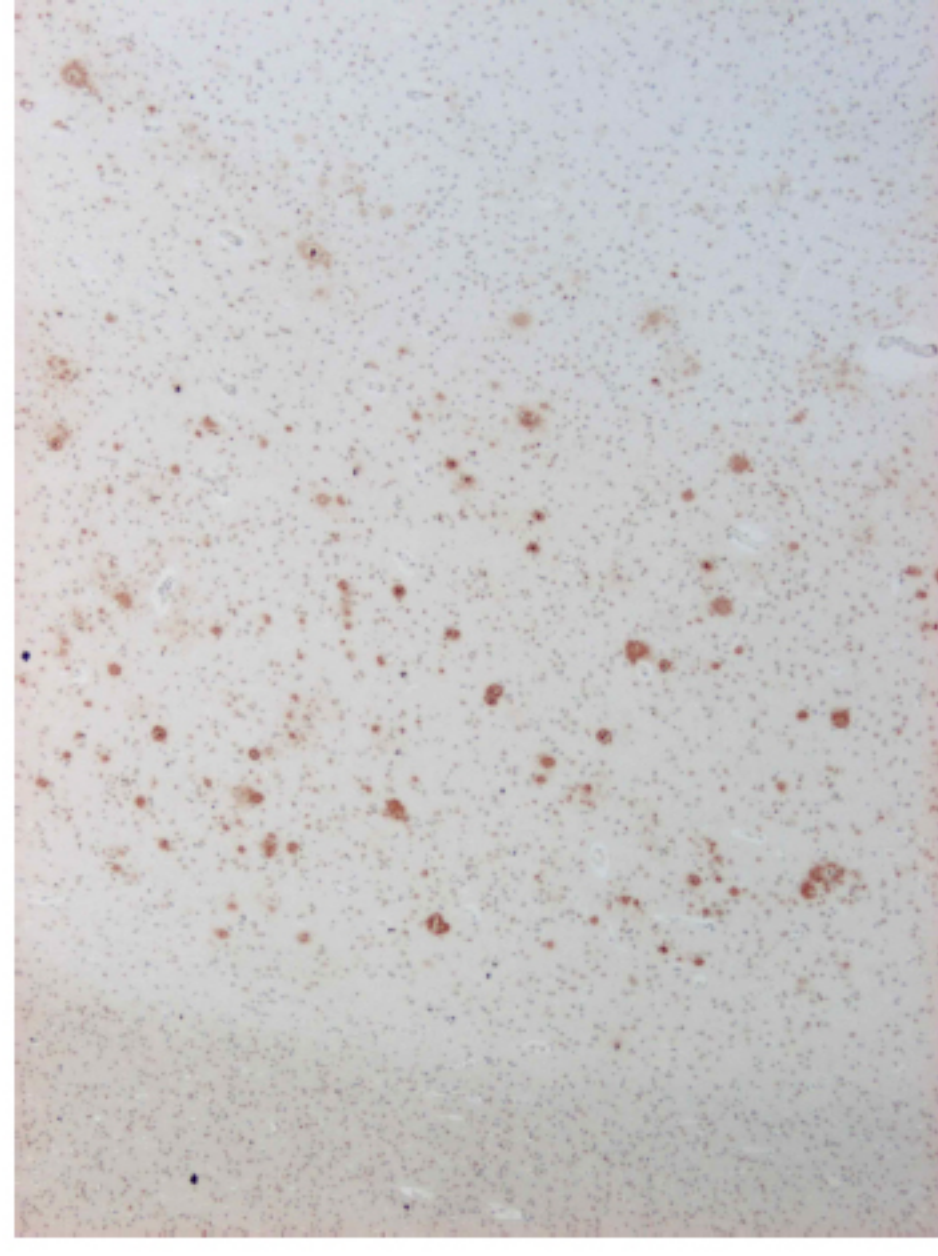

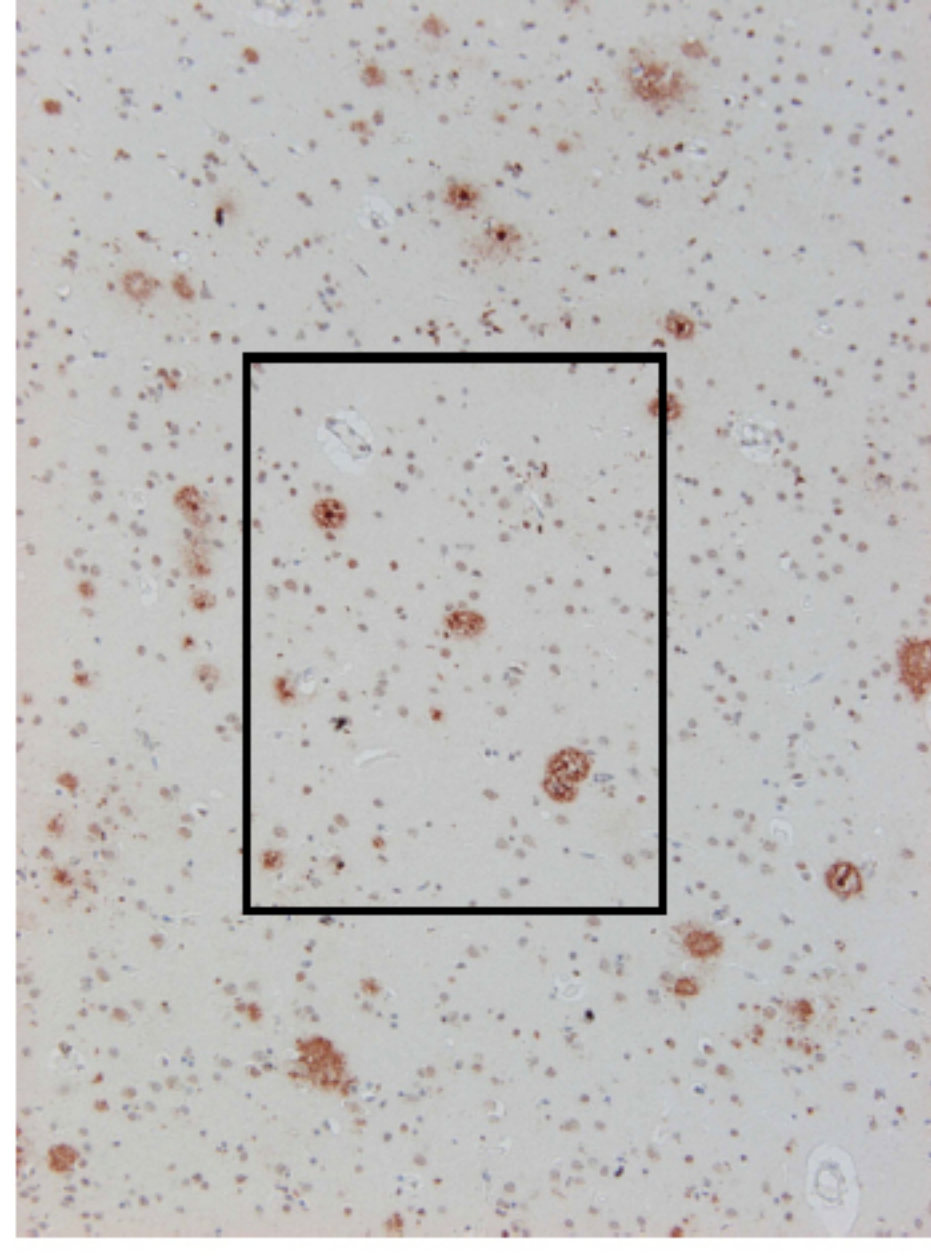

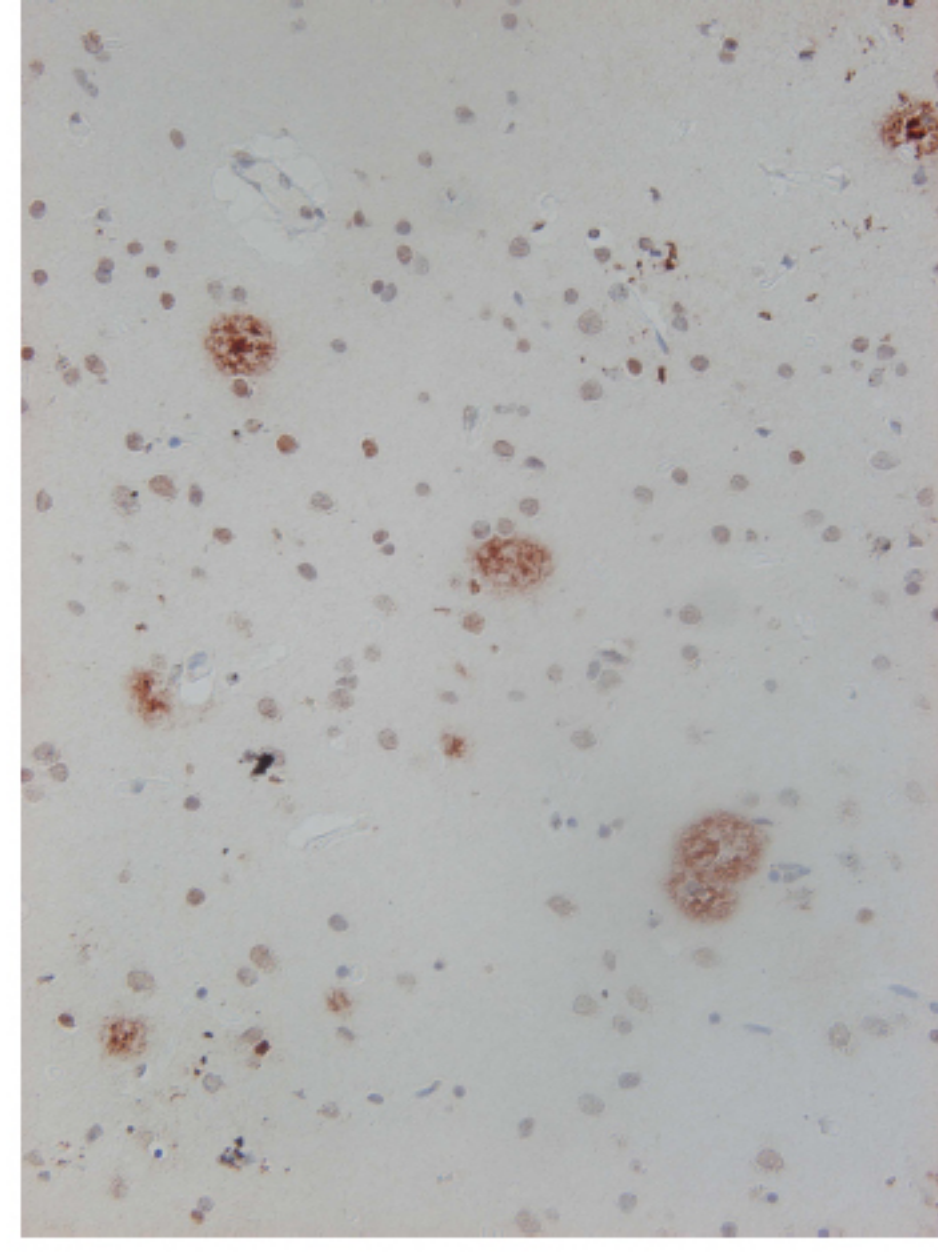

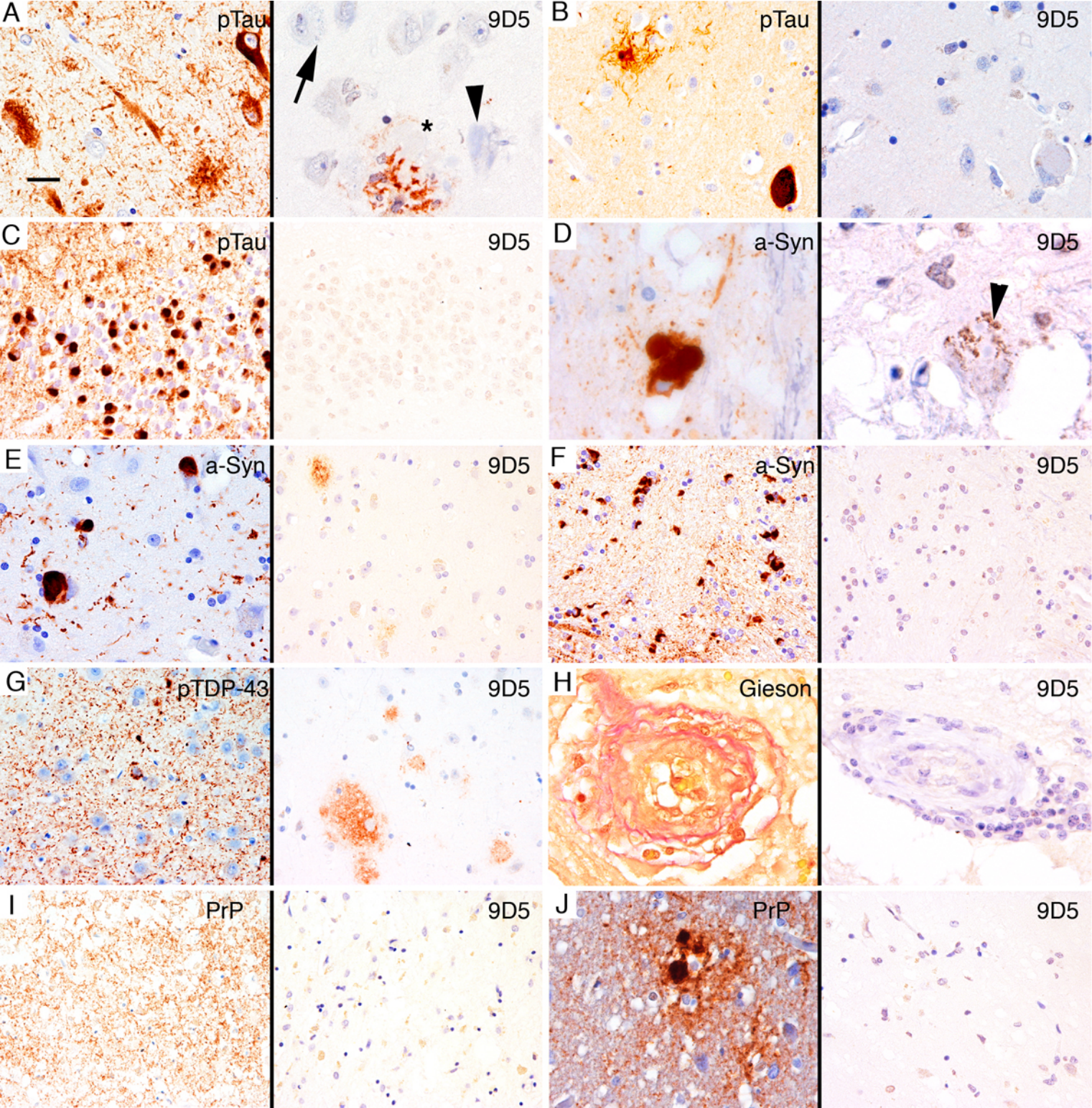

Antibody 9D5

Antibody NT244

