



**University of
Zurich^{UZH}**

**Zurich Open Repository and
Archive**

University of Zurich
Main Library
Strickhofstrasse 39
CH-8057 Zurich
www.zora.uzh.ch

Year: 2011

Clonality in sarcoidosis, granuloma annulare, and granulomatous mycosis fungoides

Pfaltz, Katrin ; Kerl, Katrin ; Palmedo, Gabriele ; Kutzner, Heinz ; Kempf, Werner

Abstract: The histological discrimination of granulomatous cutaneous T-cell lymphomas (CTCLs) from reactive granulomatous disorders such as sarcoidosis and granuloma annulare (GA) may be difficult due to overlapping histological features. We analyzed the T-cell receptor gene rearrangement in sarcoidosis and GA to investigate the value of the detection of clonal T cells as an adjunctive diagnostic marker in the differentiation between sarcoidosis and GA versus granulomatous CTCLs. Rearrangement of T-cell receptor genes was examined by the use of automated high-resolution polymerase chain reaction fragment analysis in 35 cases of sarcoidosis and 15 cases of GA and compared with a series of 19 cases of granulomatous CTCLs. A monoclonal T-cell population was found in none of the cases of sarcoidosis and in 2 of 15 cases of GA (13%). In granulomatous CTCLs, a neoplastic T-cell clone was detected in 94%. Presence of clonal T cells argues in favour of a granulomatous CTCL, while a polyclonal T-cell population makes the presence of a sarcoidosis or a GA more likely. The analysis of T-cell clonality is a useful diagnostic adjunct in the differentiation between sarcoidosis and GA from granulomatous CTCLs.

DOI: <https://doi.org/10.1097/DAD.0b013e318222f906>

Posted at the Zurich Open Repository and Archive, University of Zurich

ZORA URL: <https://doi.org/10.5167/uzh-68909>

Journal Article

Accepted Version

Originally published at:

Pfaltz, Katrin; Kerl, Katrin; Palmedo, Gabriele; Kutzner, Heinz; Kempf, Werner (2011). Clonality in sarcoidosis, granuloma annulare, and granulomatous mycosis fungoides. *American Journal of Dermatopathology*, 33(7):659-662.

DOI: <https://doi.org/10.1097/DAD.0b013e318222f906>

**Title: Granulomatous mycosis fungoides and granulomatous slack skin:
a multicenter study of the Cutaneous Lymphoma Histopathology Task
Force Group of the European Organization for Research and Treatment
of Cancer (EORTC)**

Authors: Werner Kempf (1), Sonja Ostheeren-Michaelis (1), Marco Paulli (2), Marco Lucioni (2), Janine Wechsler (3), Heike Audring (4), Assaf Chalid (4), Thomas Rüdiger (5), Rein Willemze (6), Chris JLM Meijer (7), Emilio Berti (8), Lorenzo Cerroni (9), Marco Santucci (10), Christian Hallermann (11), Mark Berneburg (12), Sergio Chimenti (13), Alistair Robson (14), Martà Marschalko (15), Dmitry V. Kazakov (1, 16), Tony Petrella (17), Sylvie Fraitag (18), Agnes Carlotti (19), Philippe Courville (17), Hubert Laeng (20), Robert Knobler (21), Philippa Golling (1), Reinhard Dummer (1), Günter Burg (1)

Affiliations:

(1) Dept. Dermatology, University Hospital, Zürich, Switzerland, (2) Dept. Pathology, University Pavia, Italy, (3) Dept. Pathology and Dermatology, Hôpital Henri Mondor, Creteil, France, (4) Dept. Dermatology, Charité, Berlin, Germany, (5) Luitpold Hospital, Würzburg, Germany, (6) Dept. Dermatology, Leiden University, Medical Center, Leiden, The Netherlands, (7) Dept. Pathology, Vrije Universiteit Medical Center, Amsterdam, The Netherlands, (8) Dept. Dermatology, University Milan-Bicocca, Milan, Italy, (9) Dept. Dermatology, Medical University of Graz, Austria, (10) Dept. Human Pathology and Oncology, University of Florence Medical School, Florence, Italy, (11) Hautklinik Linden, Hannover, Germany, (12) Dept. Dermatology,

University Hospital Tübingen, Germany, (13) Dept. Dermatology, University of Rome, Italy, (14) Skin Tumour Unit, St John's Institute of Dermatology, St Thomas' Hospital, London, England, (15) Semmelweis Medical School, Budapest / Hungary, (16) Sikl's Dept. Pathology, Charles University, Medical Faculty Hospital, Pilsen, Czech Republic, (17) Dept. Pathology, University Hospital, Dijon, France, (18) Necker- Enfants Malades Hopital, Paris, France, (19) Hopital Tarnier Cochin, Paris, France, (20) Dept. of Pathology, Cantonal Hospital, Aarau, Switzerland, (21) Dept. of Dermatology, Div. of Special and Environmental Dermatology, Vienna, Austria

Running title: Granulomatous lymphomas

Word count: 3'383 words

Key words: Cutaneous lymphoma, granulomatous, mycosis fungoides, granulomatous slack skin, histiocyte-rich

Corresponding author:

Werner Kempf, MD

Lecturer and consultant physician

Department of Dermatology

Lymphoma registry

University Hospital Zürich

Gloriastrasse 31

CH-8091 Zürich

Tel +41-44-255 25 50

Fax +41-44-255 44 03

e-mail kempf@derm.unizh.ch

Abbreviations:

GMF: Granulomatous mycosis fungoides

GSS: Granulomatous slack skin

CTCL: Cutaneous T-cell lymphoma

EORTC: European Organisation for Research and Treatment of Cancer

Abstract:

Background: Granulomatous cutaneous T-cell lymphomas (CTCL_s) are rare and represent a diagnostic challenge. Only limited data on the clinicopathological and prognostic features of granulomatous CTCL_s are available. We describe 19 patients with granulomatous CTCL_s to further characterize the clinicopathological, therapeutic and prognostic features.

Observations: The group included granulomatous mycosis fungoides (GMF; n=15) and granulomatous slack skin (GSS; n=4) defined according to WHO-EORTC classification for cutaneous lymphomas. GMF and GSS displayed overlapping histological features and differed only clinically by the development of bulky skin folds in GSS. Histologically, epidermotropism of lymphocytes was not a prominent feature and was absent in 9 of 19 (48%) cases. Stable or progressive disease was observed in the most patients despite various treatment modalities. Extracutaneous spread occurred in 5 of 19 (26%) patients. Second lymphoid neoplasms developed in 4 of 19 (21%) patients. Six of 19 (32%) patients died due to their disease. Disease-specific 5-year-survival rate in GMF was 66%.

Conclusions: GMF and GSS differ clinically, but can histologically not be discriminated. Development of hanging skin folds is restricted to the intertriginous body regions. Granulomatous CTCL_s show a therapy-resistant slowly progressive course. ~~Nevertheless, The~~ prognosis in GMF ~~appears~~ worse than in classic non-granulomatous MF.

Introduction

The occurrence of sarcoid-like granulomas is a well known phenomenon in malignant lymphoma and is most commonly observed in patients with Hodgkin's disease (HD)^{1,2}. In contrast, granulomatous features are rarely found in primary cutaneous lymphomas (CL) with approximately 2% of all CL displaying granulomatous features^{3,4}.

Granuloma formation was reported in a broad variety of primary CL^{5,6} such as Sézary syndrome⁷, primary cutaneous anaplastic large T-cell lymphoma⁸, subcutaneous panniculitis like T-cell lymphoma as well as in primary cutaneous B-cell lymphomas (CBCL)⁴.

Granulomatous MF is the most common form of granulomatous cutaneous T-cell lymphoma (CTCL_S). In contrast granulomatous slack skin (GSS) is a very rare form of CTCL_S and to date only approximately 50 cases have been reported in the literature^{9,10}. In the WHO-EORTC classification for cutaneous lymphomas, GSS is considered as a distinct subtype of mycosis fungoides (MF) with characteristic clinical and histological features^{11,12}.

So far, there are only a limited number of studies on granulomatous CTCL_S, particularly granulomatous MF (GMF). The clinicopathological features and the course of granulomatous CTCL_S are still poorly characterized. The granuloma formation can be very extensive so that the histologic diagnosis of lymphoma may be delayed and not rarely the findings are initially misdiagnosed as granulomatous dermatitis⁴. There is a controversy whether the presence of granulomas in CL correlates with a better prognosis^{5,13}. Thus, a multicenter study was conducted to analyze the clinical, histopathological, immunophenotypic and genotypic features of granulomatous reactions in CTCL_S, particularly GMF and GSS, as well as the course and prognosis of these granulomatous CTCL_S.

~~In this study, we demonstrate that GMF and GSS differ in regard to their clinical presentation, but show overlapping histological features. This finding has implications on the future classification of GSS. Our data demonstrate that GMF and GSS exhibit often a slowly progressive course with only limited response to a broad variety of therapeutic approaches.~~

~~Nevertheless, the prognosis of GMF is worse than in classic, non-granulomatous MF.~~

Methods

Patients and biopsies

Twenty-three skin biopsies from 23 well-documented patients from a total of 18 European Centers were submitted as „granulomatous cutaneous T-cell lymphoma“ by the members of the EORTC Cutaneous Lymphoma Histopathology Task Force (EORTC CLTF). Cases to be included and further analyzed had to show prominent granuloma formation or numerous histiocytic giant cells or a histiocyte-rich infiltrate defined by histiocytes accounting for >25% of the entire infiltrate. The following clinical data were recorded: sex, age at diagnosis, biopsy site, clinical manifestation including localization and distribution of skin lesions, TNM stage at diagnosis according to TNM classification of malignant tumors ¹⁴, age at first symptoms (if available) and age at first biopsy displaying granulomatous features, the results of staging investigations, treatment, response to treatment and outcome.

Inclusion criteria included H&E and immunohistochemical stainings of diagnostic quality, written detailed data or photographs of clinical presentation and informations on therapeutic interventions as well as follow-up on course and outcome.

All biopsy specimens were formalin-fixed and paraffin-embedded. Hematoxylin and eosin (HE) as well as stainings for elastic fibers were performed. Immunohistochemical stainings for lymphocytic (CD3, CD4, CD8, CD30) and histiocytic antigens (CD68) were visualized by Streptavidin-biotin or APAAP method according to standard protocols. Rearrangement of T-cell receptor gamma genes was assessed by PCR as previously described ^{15, 16}.

Statistical analysis was performed using SPSS version 15.0 (SPSS Chicago IL).

Results

According to the WHO-EORTC classification for cutaneous lymphomas^{11, 12}, 19 CTCLs cases could be identified and classified as GMF (n=15) or granulomatous slack skin (n=4). Two cases originally submitted as GSS were reclassified as granulomatous MF, since the skin lesions did not evolve to hanging skin folds during follow-up period. Four additional cases were classified as primary cutaneous peripheral T-cell lymphoma, unspecified (PTL, NOS) (n=4) which were excluded from further analysis since the presented study focused on GMF and GSS. In addition to the 23 CTCLs cases, secondary cutaneous involvement by systemic T-cell NHL (n=3) including nodal Lennert's lymphoma (as a variant of nodal peripheral T-cell lymphoma), angioimmunoblastic T-cell lymphoma and one case of nodal CD4+ T-cell NHL NOS had been submitted, but were excluded from this study due to their primary extracutaneous origin.

The clinical data, therapy and outcome are presented in Table 1. Table 2 displays the histopathological, immunophenotypical and genotypic features.

Group 1: Granulomatous mycosis fungoides (GMF)

Clinical features: This group consisted of 15 patients, 9 males and 6 females resulting in a male to female ratio of 1.5:1. Median age at diagnosis was 48 years of age with a broad range (20 to 72 years). In two patients, the disease had started in childhood before age of 10 years. All patients in this group exhibited patches and plaques (Fig. 1), some of them with atrophy of the skin, but lack of cutis laxa-like features (Fig. 1). In one patient, the disease was restricted to a solitary plaque representing unilesional MF. In 5 of 15 (33%) patients, skin lesions were hyperpigmented (Fig. 2). At the time of diagnosis, 13 of 15 (87%) were in stage I or II according to TNM staging system¹⁴. First symptoms of the disease had been reported to be present years or decades (median value: 11 years; range: 1-15 years) before diagnosis of GMF was established. Four patients had ~~experienced~~suffered from other types of lymphoid or

myeloid neoplasms before or after the occurrence of GMF: Two patients had suffered from nodal Hodgkin lymphoma (HL), nodular sclerosing type, 20 years before and 4 years after the occurrence of granulomatous MF. In the third patient nodal CD30-positive anaplastic large-cell lymphoma (ALCL) developed 4 years before the diagnosis of GMF and the fourth patient had myeloid leukemia in childhood 21 years before the diagnosis of GMF. In all four patients complete remission (CR) from ~~those second neoplasias~~ nodal non Hodgkin lymphomas or myeloid leukemia, respectively was observed.

Treatment of GMF was heterogeneous involving combined treatment with psoralen-UVA (PUVA) and interferon-alpha in 7 patients. Three patients received chemotherapy with CHOP regimen, whereas two patients were treated with monoagent chemotherapy. Radiation was applied in 7 of 15 patients. Other treatment modalities included topical corticosteroids, imiquimod, and systemic retinoids. Complete tumor regression was observed in only 3 of 15 (20%) patients, but recurrence occurred within a period of two years in ~~two one~~ patients. In both patients with complete remission, complete remission followed treatment with interferon-alpha. Progression of the disease was observed in 6 of 15 (40%) patients and extracutaneous spread was observed in 5 of 15 (33%) patients with involvement of lymph nodes, liver and bone marrow (Table 1). In 3 of 15 (20%) patients transformation into CD30+ large-cell ~~lymphoma phenotype~~ was observed. Six of 15 (40%) patients including the three patients with transformation into a CD30+ large-cell phenotype died due to lymphoma after a median follow-up of 5.3 years (median value; range 1-20 yrs) after diagnosis and 16 years (median value; range 2 to 54 years) after onset of the disease, i.e. the appearance of first symptoms. Disease-specific 5-year-survival rate in GMF was 66%.

Histological features: The infiltrate was diffuse (6/15; 40%), nodular (4/15; 27%) (Fig. 3) or perivascular or periadnexal (5/15; 33%) and extended throughout the entire dermis (8/15; 53%) and into the subcutis in 5 of these cases (33%). Epidermotropism of lymphocytes was a

prominent feature in only 4 of 15 (27%) and subtle with only a few lymphocytes in another 4 of 15 (27%) cases. In the remaining 7 /15 (47%) biopsies epidermotropism of lymphocytes could not be detected (Fig. 3). The lymphocytic ~~compartment~~ component of the infiltrate consisted of small lymphocytes without significant nuclear atypia in 4 of 15 (27%) cases, whereas small lymphocytes with cerebriform nuclei were found in 5 of 15 (33%). In 6/15 (40%) cases, tumor cells were small to medium-sized with pleomorphic nuclei and in one case large pleomorphic lymphocytes were intermingled with the predominant small to medium-sized tumor cells. Eosinophils were present and readily identifiable in 9 of 15 (60%) (Fig. 4). ~~Remarkably,~~ Clusters of plasma cells, which were not related to overlying ulceration, were observed in 2 (13%) of the biopsies. Granuloma formation with aggregations of histiocytes was found in 13 of 15 (87%) cases and multinucleated histiocytic giant cells were present in 8 of 15 (53%) biopsies (Fig. 4 and 5). In all cases with granuloma formation, there was a sarcoid-like pattern of granulomas (Fig. 4), whereas a granuloma annulare-like pattern could not be found in any of the biopsies. Granulomas were absent in two biopsies, but numerous multinucleated giant cells were scattered in a diffuse lymphocytic infiltrate in those two cases (Fig. 6 and 7). In 4 of 15 (27%) cases, infiltration of dermal or subcutaneous vessels by lymphocytes was found and in two of these 4 cases numerous multinucleated giant cells were observed around and within the walls of large veins in the subcutis (Fig. 8). Elastica staining was available in 12 cases. Loss of elastic fibers throughout the infiltrated areas was found in all 12 biopsies, but elastophagocytosis was only found in 1 of 12 (8%) biopsies.

Immunophenotype and Genotype:

The lymphocytes expressed a CD3+ CD4+ CD8- phenotype in 12 of 15 (80%) cases. One case showed expression of TIA-1 by CD4+ lymphocytes. Three of 15 (20%) cases exhibited a CD3+ CD4- CD8+ cytotoxic phenotype. Clonal rearrangement of TCR gamma genes was detected by PCR in 13 of 15 (87%) biopsies.

Group 2: Granulomatous slack skin (GSS)

Clinical features: The group included 2 males and 2 females. Median age at diagnosis was 46 years (range: 22 to 71 years). All four patients showed poikilodermatous patches and plaques in the intertriginous areas (axillae, groins) with the development of characteristic bulky skin folds (Fig. 9). In one patient with additional skin lesions on non-intertriginous areas of the trunk, only the lesions in the axillae and groins underwent cutis laxa-like changes, whereas skin lesions at other sites did not evolve in a similar way. All patients experienced an indolent slowly progressive course without extracutaneous spread and were alive with disease after a median follow-up of 17 years. One patient developed a second lymphoid neoplasia (CD30+ lymphoproliferative disorder of the skin) after the occurrence of GSS. Partial remission could be achieved in two patients by PUVA or topical carmustine. However, none of the other therapies including surgical excision, topical steroids, nitrogen mustard or systemic therapies such as IFN-alpha in combination with retinoids were effective and in none of the patients complete tumor regression was observed. All patients were alive after a median follow-up of 17 years (range 10 to 28 years) resulting in a 5-year-survival rate of 100%.

Histological features: Five biopsies of the 4 patients were available for histological evaluation. In 4 of 5 biopsies there was a diffuse lymphocytic infiltrate throughout the entire dermis and the upper parts of the subcutis were found with numerous scattered multinucleated giant cells displaying more than 10 nuclei per cell (Fig. 10 and 11). In addition, granuloma formation was identified in 2 of 4 cases. One biopsy exhibited a lichenoid infiltrate of small to medium-sized lymphocytes mostly in the upper and mid dermis with sarcoid-like granuloma and a few giant cells. This pattern was not related to initial disease manifestation, since this biopsy was performed from established lesions with hanging skin folds. Epidermotropism of lymphocytes was present in only one case, but absent or very subtle with only a few scattered

intarepidermal lymphocytes in the remaining three cases. The lymphocytes were small without nuclear atypia in two cases and small to medium-sized pleomorphic in the remaining two cases. Eosinophils could be found in all biopsies and mostly scattered plasma cells were present in 3 of 4 cases. In two cases, infiltration of large veins in the subcutis by multinucleated giant cells and lymphocytes was observed. Elastica staining revealed loss of elastic fibers in the infiltrated area in all cases. Elastophagocytosis was subtle and only found in 2 of 4 cases.

Immunophenotype and genotype:

In three of four patients, lymphocytes displayed a CD3⁺ CD4⁺ CD8⁻ phenotype. In contrast, one case showed a CD3⁺ CD4⁻ CD8⁺ phenotype. Monoclonal rearrangement of TCR gamma genes could be demonstrated by PCR in all cases. In addition, monoclonal rearrangement of T-cell receptor beta genes was demonstrated by Southern blot technique in one of the cases.

Comment

In our series GMF was the most common disorder accounting for 79% of the analyzed cases. Patients affected by GMF and GSS were at diagnosis in their 5th decade with a male predominance in the GMF. In both disorders, GMF and GSS, the disease extent and distribution of skin lesions at diagnosis corresponded to TNM stage Ia in the majority of patients (11 of 19; 58%) with the trunk representing the predilection site (Fig. 1). The clinical presentation of skin lesions in GMF was not indicative for the histologically detected granulomatous features (Fig. 1). GMF manifested with hyperpigmented skin lesions in a third of the patients (Fig. 2). Hyperpigmented MF had been reported as a common feature in CD8⁺ MF¹⁷, but none of the cases with hyperpigmented skin lesions in our series displayed a CD8⁺ cytotoxic T-cell phenotype.

271 PUVA and/or IFN-alpha as well as radiotherapy were the most commonly employed
 272 treatment modalities. Complete tumor regression could be achieved in only 3 of 15 (20%)
 273 patients with GMF. In half of the patients, the disease showed a slowly progressive course.
 274 Extracutaneous spread was observed in a third of GMF patients and was associated with
 275 transformation into CD30+ anaplastic large-cell lymphoma (ALCL) in 20% of the patients.
 276 Six of 15 (40%) patients with GMF including the three patients with large-cell transformation
 277 died due to the disease. The percentage of patients with unfavourable outcome is identical to
 278 the study by Chen et al. who reported death due to the disease in 40% of GMF patients¹³.
 279 Whereas the occurrence of granulomas in MF has been considered to be associated with a
 280 favorable prognosis by some authors^{6, 18}, other investigators could not confirm this
 281 observation¹⁹⁻²¹. These findings demonstrate that GMF is not associated with a better
 282 prognosis compared to classic, non-granulomatous MF. In fact, 5-year-survival of GMF
 283 (66%; ~~Figure 12~~) is worse than in classic MF and similar to folliculotropic MF^{22, 23}.
 284 In contrast, all patients with GSS were still alive after a median follow-up of 17 years despite
 285 GSS was therapy-resistant and CR could not be achieved in any of the patients. Recently,
 286 response of GSS to topical nitrogen mustard was observed in two patients²⁴, but definitive
 287 therapy of GSS has yet to be established. Extracutaneous spread is exceedingly rare in GSS
 288 and did not occur in our series of GSS patients.
 289 Patients suffering from GMF and GSS are known to be at risk for the development of second
 290 lymphoid neoplasias. In our series, 4 of 19 (21%) patients with GMF or GSS had experienced
 291 a second lymphoma before or after occurrence of granulomatous CTCL_S and an additional
 292 patient had had myeloid leukemia. This prevalence is lower than reported in the literature with
 293 48% of the GSS patients with second lymphoid neoplasia.^{10, 25, 26} These patients may be
 294 overrepresented in the literature due to the development of a second lymphoma and eventually
 295 misinterpretation of large-cell transformation as development of a second ALCL unrelated to
 296 GSS. Hodgkin lymphoma is the most common second neoplasia in patients with

granulomatous CTCL_s in the literature as well as in our series^{10, 25, 26}. The time interval between lymphoid neoplasias and GMF or GSS may be years or even decades as seen in one patient of our series who developed nodal Hodgkin lymphoma 20 years before onset of GMF. Thus, life-long observation of patients with GMF and GSS is required.

Histologically, a diffuse infiltrate of lymphocytes extending throughout the entire dermis and the subcutis was the most common growth pattern (Fig. 4). Granulomas were sarcoid-like in all biopsies (Fig. 6). Other patterns of granulomatous reactions such as granuloma annulare-like, palisaded or necrobiotic granuloma as reported in the literature²⁷⁻³⁰ were not found in our series. In 70% of the CTCL_s cases, the infiltrates contained histiocytic giant cells displaying 10 or more nuclei (Fig. 11). Remarkably, infiltration of the vessel walls of large veins by small lymphocytes and even by large multinucleated histiocytic giant cells was observed in a third of the cases (Fig. 8). This is ~~far~~ more common than reported in the literature^{4, 5}. ~~The lymphocytic compartment in GMF and GSS was composed of small lymphocytes, which showed nuclear atypia in half of the cases (Fig. 6). Medium-sized pleomorphic lymphocytes were admixed in almost half of GMF and GSS cases (Fig. 5).~~

Epidermotropism of lymphocytes was previously reported as a common finding in granulomatous CTCL_s and considered to be a useful histological feature for discrimination of granulomatous CTCL_s from reactive granulomatous disorders⁵. In our series, however, epidermotropism was absent in almost half of the cases limiting its value as a diagnostic marker in GMF and GSS. Although classic MF commonly displays epidermotropism, this histological feature is not a prerequisite for MF according to WHO-EORTC classification. Thus, lack of epidermotropism does not exclude the diagnosis of MF. In those cases, diagnosis of MF relies on the characteristic clinical presentation with patches and plaques.

Diagnosis in granulomatous CTCL_s is often delayed with a latency of years to decades after onset of first symptoms. Diagnosis is particularly challenging in cases with predominant granuloma formation in the absence of nuclear atypia or epidermotropism of tumor cells.

Detection of a neoplastic T-cell clone, which was present in nearly all cases may thus be a useful diagnostic adjunct in granulomatous CTCL^s.

The histological features of GSS have been reported as pathognom^{on}ic with a diffuse lymphocytic infiltrate harbouring numerous scattered multinucleated giant cells^{5, 31} (Fig. 6 and 7), but identical histological features can also be observed in GMF³². Remarkably, this pattern was in our series also found in two of the 15 GMF cases in our series (Fig. 6-7) and is therefore not pathognom^{on}ic for GSS. These observations demonstrate that GMF and GSS differ clinically but show overlapping histological findings and therefore can not be discriminated by histology alone. ~~In fact, It should be recalled that~~ both diseases ~~represent- merely are considered~~ variants of a single disease³³. It implies that GSS may be listed in future classifications for cutaneous lymphomas as another variant and not a subtype of MF. As emphasized by Scarabello and coworkers, diagnosis of GSS should rest on clinical grounds and be restricted to those patients presenting clinically with characteristic bulky skin lesions⁴.

The classic pathogenetic concept links the development of hanging skin folds in GSS to destruction of elastic fibers due to elastophagocytosis by histiocytic giant cells. However, loss of elastic fibers was found in all examined cases. The extent of loss of elastic fibers correlated with the extent of the granulomatous infiltrate, but was not restricted to GSS. Moreover, only skin lesions in skin folds such as the axillae and the groins underwent cutis laxa-like changes, whereas skin lesions present at other body sites did not evolve in a similar way. These observations suggest that development of hanging skin folds is ~~merely~~ a location-related phenomenon and not ~~solely the~~ result of the destruction of elastic fibers. Hypothetically, the continuous stretching of elastic fibers in the intertriginous body areas during physiological movements may facilitate the loss of their function when these regions become affected by lymphomatous infiltrates.

The pathogenetic mechanisms of granuloma formation in lymphoid neoplasms is poorly understood. Granulomatous reaction has been regarded by some authors as a local tissue response to the infiltrating malignant cells or their antigens ³⁴, but this hypothesis has been criticized by others based on the occurrence of granulomas in histologically lymphoma-free tissues ³⁵. In addition, treatment with IFN alpha or bexarotene ³⁶ may induce sarcoid-like reactions. However, granuloma formation in our series was not related to previous therapy.

~~In sarcoidosis, granuloma formation is preceded by a hyperactive T-helper 1 biased CD4+ T-cell response ³⁷. Recent data indicate that the absence or deficiency of CD1d-restricted natural killer T-cells could contribute to the persistent T-cell activity leading to granuloma formation ³⁸. On the other hand, granuloma formation was also found in GMF with tumor cells expressing both Th1 and Th2 chemokine receptors ³⁹. To our knowledge, the presence and functional status of this subset of T-cells has not been investigated in granulomatous forms of CLL.~~

Recently, genetic alterations with t(3;9)(q12;p24) have been reported in a case of GSS ³⁷ which may indicate genetic predisposition to granuloma formation. The pathogenetic processes underlying granuloma formation in granulomatous CTCLs remain to be elucidated.

References

1. Sacks EL, Donaldson SS, Gordon J, Dorfman RF. Epithelioid granulomas associated with Hodgkin's disease: clinical correlations in 55 previously untreated patients. *Cancer* 1978;41:562-7.
2. Kadin ME, Donaldson SS, Dorfman RF. Isolated granulomas in Hodgkin's disease. *N Engl J Med* 1970;283:859-61.
3. Shapiro PE, Pinto FJ. The histologic spectrum of mycosis fungoides/Sezary syndrome (cutaneous T-cell lymphoma). A review of 222 biopsies, including newly described patterns and the earliest pathologic changes. *Am J Surg Pathol* 1994;18:645-67.
4. Scarabello A, Leinweber B, Ardigo M et al. Cutaneous lymphomas with prominent granulomatous reaction: a potential pitfall in the histopathologic diagnosis of cutaneous T- and B-cell lymphomas. *Am J Surg Pathol* 2002;26:1259-68.
5. LeBoit PE, Zackheim HS, White CJ. Granulomatous variants of cutaneous T-cell lymphoma. The histopathology of granulomatous mycosis fungoides and granulomatous slack skin. *Am J Surg Pathol* 1988;12:83-95.
6. Ackerman AB, Flaxman BA. Granulomatous mycosis fungoides. *Br J Dermatol* 1970;82:397-401.
7. Carrozza PM, Kempf W, Kazakov DV, Dummer R, Burg G. A case of Sezary's syndrome associated with granulomatous lesions, myelodysplastic syndrome and transformation into CD30-positive large-cell pleomorphic lymphoma. *Br J Dermatol* 2002;147:582-6.
8. Boulier I, Cohen J, Kerdel FA. Cutaneous large-cell lymphoma histologically resembling sarcoidosis. *J Am Acad Dermatol* 1993.

- 388 9. Balus L, Manente L, Remotti D, Grammatico P, Bellocci M. Granulomatous
389 slack skin. Report of a case and review of the literature. *Am-J-Dermatopathol* 1996;18:199-
390 206 issn: 0193-1091.
- 391 10. Clarijs M, Poot F, Laka A, Pirard C, Bourlond A. Granulomatous slack skin:
392 treatment with extensive surgery and review of the literature. *Dermatology* 2003;206:393-7.
- 393 11. Willemze R, Jaffe ES, Burg G et al. WHO-EORTC classification for cutaneous
394 lymphomas. *Blood* 2005;105:3768-85.
- 395 12. Burg G, Jaffe ES, Kempf W et al. WHO/EORTC Classification of Cutaneous
396 Lymphomas. In: LeBoit P, Burg G, Weedon D, Sarasin A, eds. *WHO Books: Tumors of the*
397 *Skin*. Lyon: WHO IARC; 2005.
- 398 13. Chen KR, Tanaka M, Miyakawa S. Granulomatous mycosis fungoides with
399 small intestinal involvement and a fatal outcome. *Br J Dermatol* 1998;138:522-5.
- 400 14. UICC. TNM Classification of Malignant Tumors (ed sixth). New York: Wiley-
401 Liss; 2002.
- 402 15. Whittaker SJ, Smith NP, Jones RR, Luzzatto L. Analysis of beta, gamma, and
403 delta T-cell receptor genes in mycosis fungoides and Sezary syndrome. *Cancer*
404 1991;68:1572-82.
- 405 16. Wood GS, Tung RM, Haeffner AC et al. Detection of clonal T-cell receptor
406 gamma gene rearrangements in early mycosis fungoides/Sezary syndrome by polymerase
407 chain reaction and denaturing gradient gel electrophoresis (PCR/DGGE). *J Invest Dermatol*
408 1994;103:34-41.
- 409 17. Dummer R, Kamarashev J, Kempf W, Haffner AC, Hess-Schmid M, Burg G.
410 Junctional CD8+ cutaneous lymphomas with nonaggressive clinical behavior: a CD8+ variant
411 of mycosis fungoides? *Arch Dermatol* 2002;138:199-203.
- 412 18. Schwartz RA, Burgess GH, Holtermann OA. Mycosis fungoides associated
413 with florid sarcoid reactions. *J Surg Oncol* 1980;14:347-357.

- 414 19. Schewach MM, Azizi E, Semah D, Bubis JJ, Chaitchuk S. Cutaneous T-cell
415 lymphoma first presenting at the tumor stage. A clinicopathologic study. *Int J Dermatol*
416 1984;23:275-8.
- 417 20. Dabski K, Stoll HJ. Granulomatous reactions in mycosis fungoides. *J Surg*
418 *Oncol* 1987;34:217-29.
- 419 21. Papadavid E, Yu RC, Bunker C, Scoones D, Chu AC. Tumour progression in a
420 patient with granulomatous mycosis fungoides. *Br J Dermatol* 1996;134:740-3.
- 421 22. Willemze R, Kerl H, Sterry W et al. EORTC classification for primary
422 cutaneous lymphomas: a proposal from the Cutaneous Lymphoma Study Group of the
423 European Organization for Research and Treatment of Cancer. *Blood* 1997;90:354-71.
- 424 23. Kim YH, Liu HL, Mraz-Gernhard S, Varghese A, Hoppe RT. Long-term
425 outcome of 525 patients with mycosis fungoides and Sezary syndrome: clinical prognostic
426 factors and risk for disease progression. *Arch Dermatol* 2003;139:857-66.
- 427 24. Hultgren TL, Jones D, Duvic M. Topical nitrogen mustard for the treatment of
428 granulomatous slack skin. *Am J Clin Dermatol* 2007;8:51-4.
- 429 25. Noto G, Pravata G, Miceli S, Arico M. Granulomatous slack skin: report of a
430 case associated with Hodgkin's disease and a review of the literature. *Br J Dermatol*
431 1994;131:275-9.
- 432 26. van Haselen CW, Toonstra J, van der Putte SJ, van Dongen JJ, van Hees CL,
433 van Vloten WA. Granulomatous slack skin. Report of three patients with an updated review
434 of the literature. *Dermatology* 1998;196:382-91.
- 435 27. Barksdale SK, Perniciaro C, Halling KC, Strickler JG. Granuloma annulare in
436 patients with malignant lymphoma: clinicopathologic study of thirteen new cases. *J Am Acad*
437 *Dermatol* 1994;31:42-8.
- 438 28. Garrie SA, Hirsch P, Levan N. Granuloma annulare-like pattern in mycosis
439 fungoides. *Arch Dermatol* 1972;105:717-9.

29. Miyamoto T, Mihara M. Subcutaneous granuloma annulare with Hodgkin's disease. *J Dermatol* 1996;23:405-407.
30. Rongioletti F, Cerroni L, Massone C, Basso M, Ciambellotti A, Rebora A. Different histologic patterns of cutaneous granulomas in systemic lymphoma. *J Am Acad Dermatol* 2004;51:600-5.
31. LeBoit PE. Granulomatous slack skin. *Dermatol Clin* 1994;12:375-389.
32. Metzler G, Schlagenhauff B, Krober SM, Kaiserling E, Schaumburg-Lever G, Lischka G. Granulomatous mycosis fungoides: report of a case with some histopathologic features of granulomatous slack skin. *Am J Dermatopathol* 1999;21:156-60.
33. Topar G, Zelger B, Schmuth M, Romani N, Thaler J, Sepp N. Granulomatous slack skin: a distinct disorder or a variant of mycosis fungoides? *Acta Derm Venereol* 2001;81:42-4.
34. Kahn LB, Gordon W, Camp R. Florid sarcoid reaction associated with lymphoma of the skin. *Cancer* 1974;33:1117-22.
35. Anderson R, Geraint James D, Peters PM, Thomson AD. Local sarcoid-tissue reactions. *Lancet* 1962;I:1211-13.
36. Ruiz-de-Casas A, Carrizosa-Esquivel A, Herrera-Saval A, Rios-Martin JJ, Camacho F. Sezary syndrome associated with granulomatous lesions during treatment with bexarotene. *Br J Dermatol* 2006;154:372-4.
37. Ikonomou IM, Aamot HV, Heim S, Fossa A, Delabie J. Granulomatous slack skin with a translocation t(3;9)(q12;p24). *Am J Surg Pathol* 2007;31:803-6.

466 **Tables**

467 **Table 1:**

468 Clinical and therapeutic data of a series of 19 patients with granulomatous cutaneous T-cell
469 lymphomas.

470 *Legend:*

471 ALCL: anaplastic large cell lymphoma; ACR: alive with complete remission; AWD: alive
472 with disease; BM-TPL: bone marrow transplantation, Chth: chemotherapy; CR: complete
473 tumor regression; CS: topical corticosteroids; Distrib: Number of skin lesions; DOD: death
474 due to disease; Extr: extremities; GMF: granulomatous mycosis fungoides; GSS:
475 granulomatous slack skin; HL: Hodgkin lymphoma; HN2: nitrogen mustard; IFN: interferon-
476 alpha; Imiq: imiquimod; LPD: lymphoproliferative disorders; LN: lymph nodes; MC:
477 mechlorethamine; Mult: multiple; Nod: nodule(s); Pat: patches; Phago: phagocytosis; Pigm:
478 hyperpigmented; Plaq: plaques; PD: progressive disease; PR: partial tumor regression; Predn:
479 Prednison p.o; PUVA: psoralen-Ultraviolet A light therapy; Resp: response to treatment; Ret:
480 retinoids; RT: Radiation therapy; SD: stable disease; S: small; S-M: small to medium-sized;
481 Sol: solitary

483 **Table 2:**

484 Histological, immunophenotypic and genotypic data of a series of 19 patients with
485 granulomatous cutaneous T-cell lymphomas.

486 *Legend:*

487 Angio: angiocentric growth; El: Elastica-staining; Eos: eosinophilic granulocytes; M:
488 medium-sized; Perivasc: perivascular; Pleo: pleomorphic; TCR: T-cell receptor
489 rearrangement (+: monoclonal, -: polyclonal).

490

Figures

Fig. 1: Granulomatous mycosis fungoides: Erythematous patches and plaques. Note: Clinical features are not suggestive for granulomatous histology.

~~(left side) and atrophic skin lesions without bulky skin folds (right side).~~

Fig. 2: Granulomatous mycosis fungoides: Hyperpigmented patches in granulomatous MF.

Fig. 3: Granulomatous mycosis fungoides: Dense nodular lymphocytic infiltrates throughout the entire dermis. Note the grenz zone and the absence of epidermotropism. H&E, scanning magnification.

Fig. 4: Granulomatous mycosis fungoides: Infiltrate of small lymphocytes with granuloma formation (H&E, original magnification 40X) (left side). The lymphocytes exhibit nuclear atypia. Note admixed eosinophils (H&E, original magnification 200X) (right side).

Fig. 5: Granulomatous mycosis fungoides: Infiltrate with histiocytic multinucleated giant cells. H&E, original magnification 100X.

Fig. 6: Granulomatous mycosis fungoides: Diffuse lymphocytic infiltrate covering all dermal layers. H&E, scanning magnification.

Fig. 7: Granulomatous mycosis fungoides: Scattered multinucleated giant cells. Absence of granuloma formation (H&E, original magnification 20X). Note scattered multinucleated giant cells with phagocytosis of small lymphocytes (H&E, original magnification 100X) (inlay)

Fig. 8: Infiltration of large subcutaneous vein by the infiltrate containing multinucleated giant cells. H&E, original magnification 20X.

Fig. 9: Granulomatous slack skin: Bulky skin folds in the right axilla.

Fig. 10: Granulomatous slack skin: Dense lymphocytic infiltrate throughout the entire dermis. H&E, scanning magnification.

Fig. 11: Granulomatous slack skin: Numerous multinucleated giant cells, but lack of granuloma formation. H&E, original magnification 100X.

~~Figure 12: Survival curves in granulomatous mycosis fungoides and granulomatous slack skin.~~

531 **Authors contributions:**

532 Study concept and design: Kempf, Burg, Willemze

533 Acquisition of data: All authors.

534 Analysis and interpretation of data: Kempf, Ostheeren-Michaelis, Burg, Willemze

535 Drafting of the manuscript: Kempf

536 Critical revision of the manuscript for important intellectual content: All authors

537 Statistical analysis: Kempf, Golling

538 Study supervision: Kempf, Burg, Willemze, Cerroni

539

540 **Financial disclosure:** none

541 **Disclaimer:** All authors had full access to all of the data in the study and take responsibility

542 for the integrity of the data and the accuracy of the data analysis.

543 **Acknowledgment:** We thank Beatrix Mueller for the excellent technical assistance.

544

545

546

547

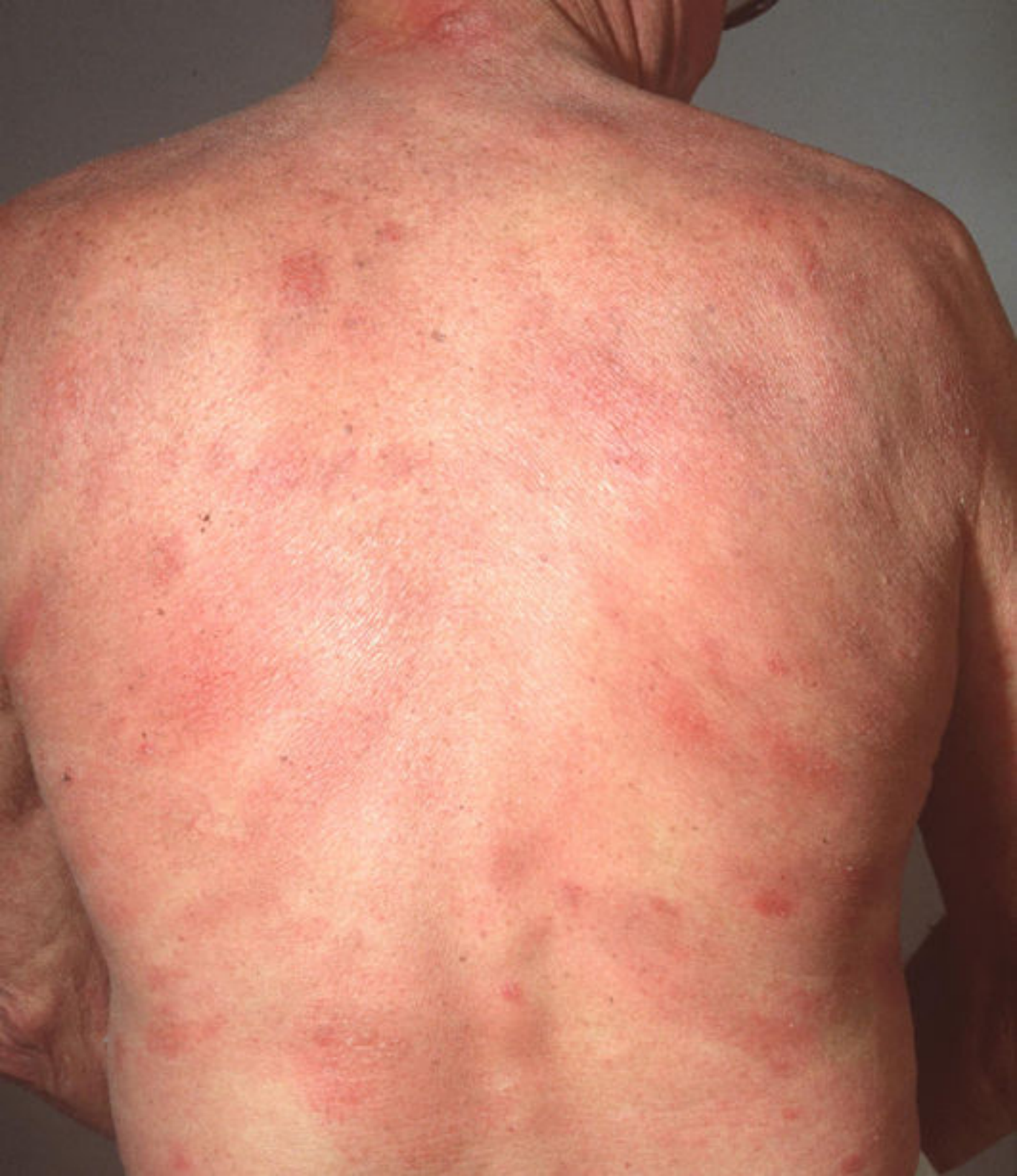

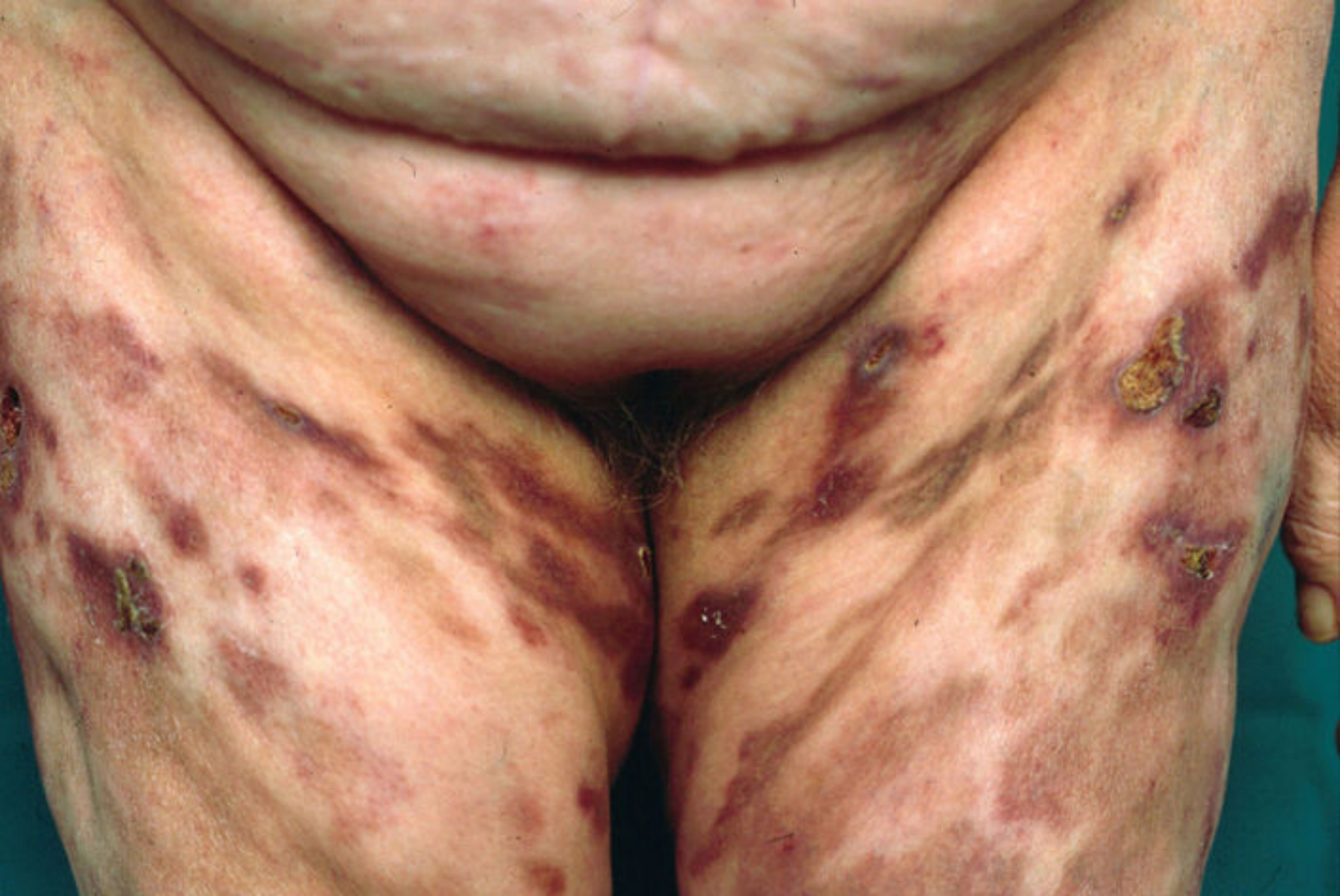

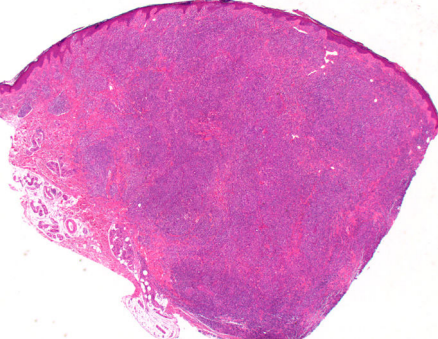

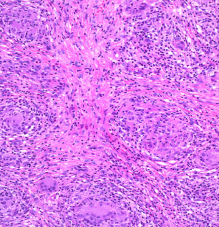

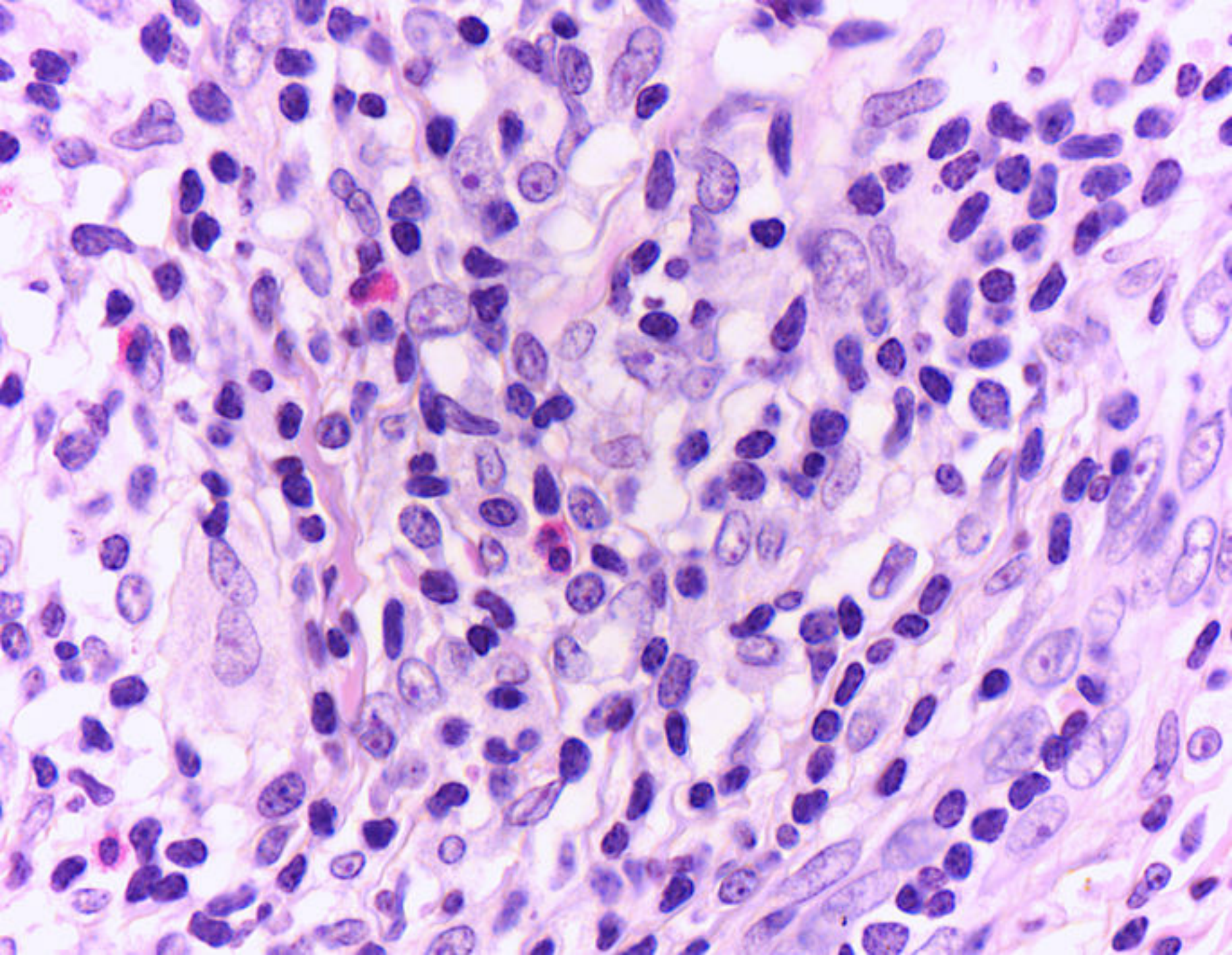

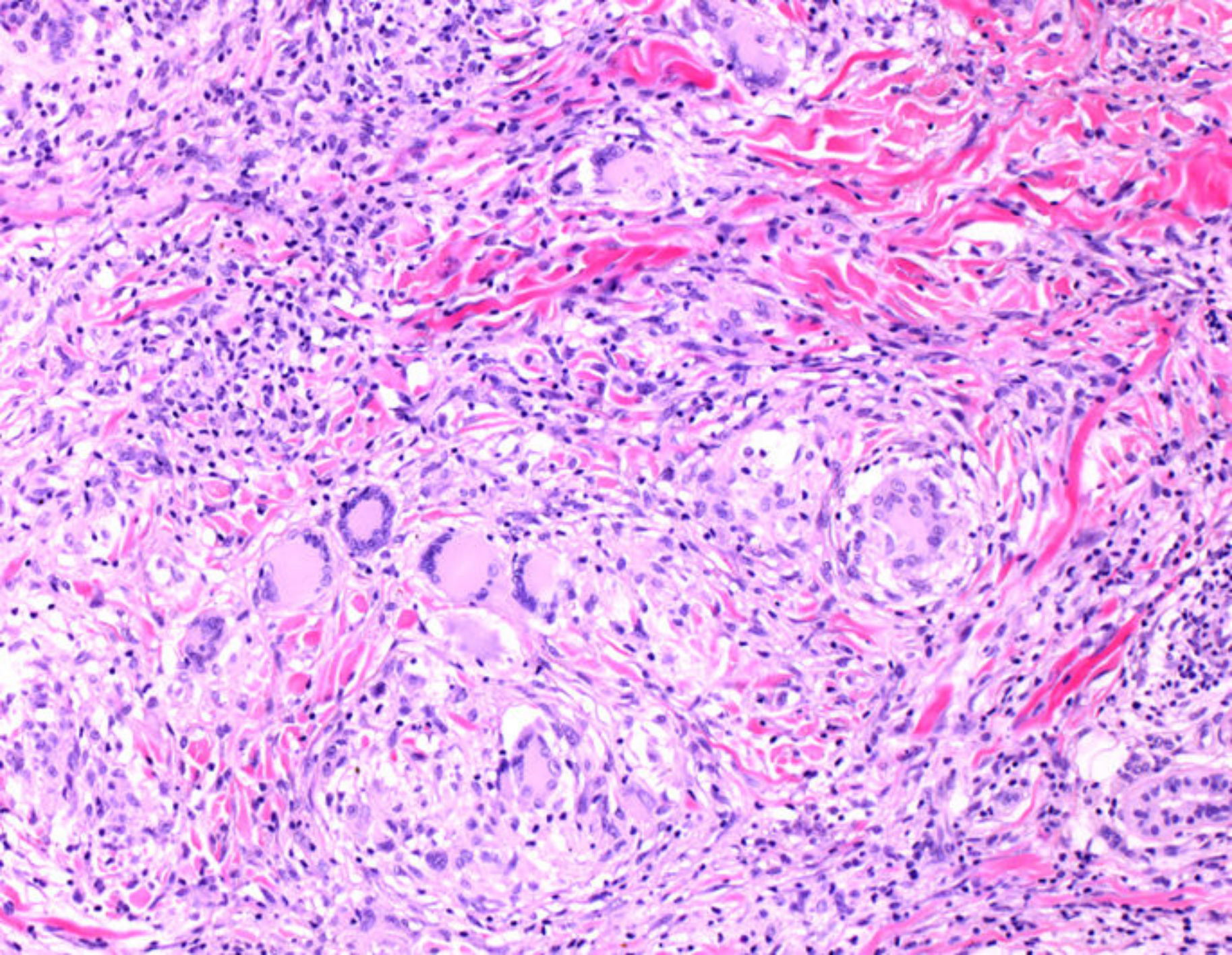

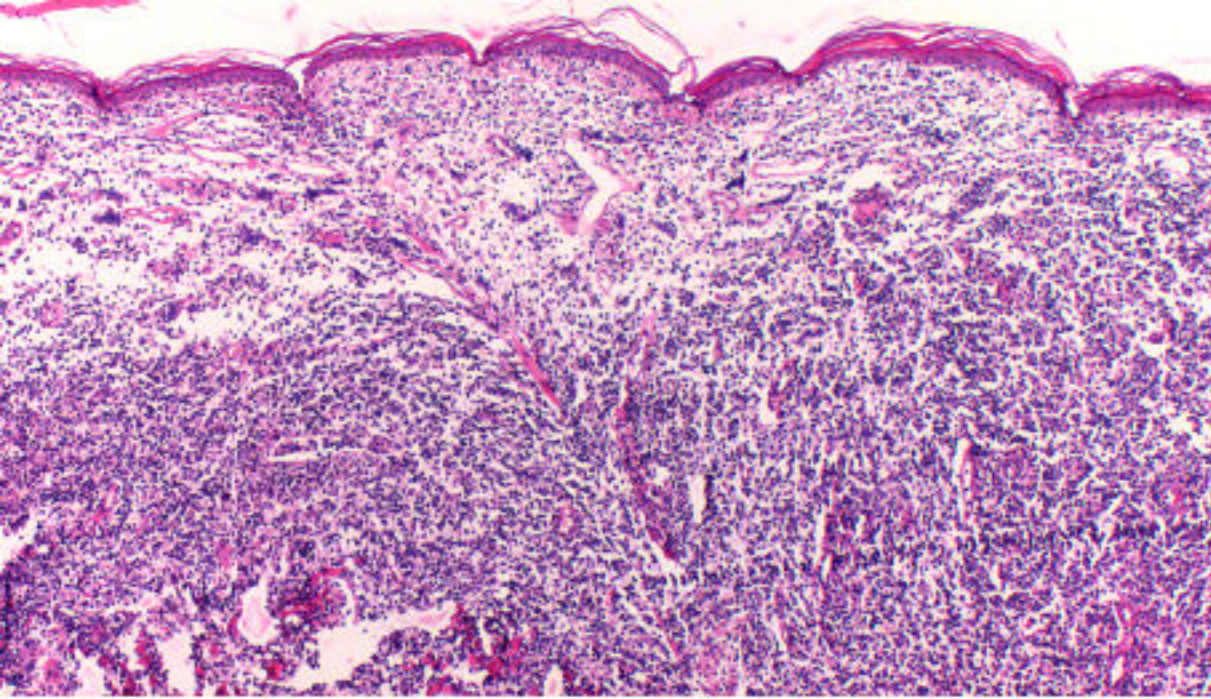

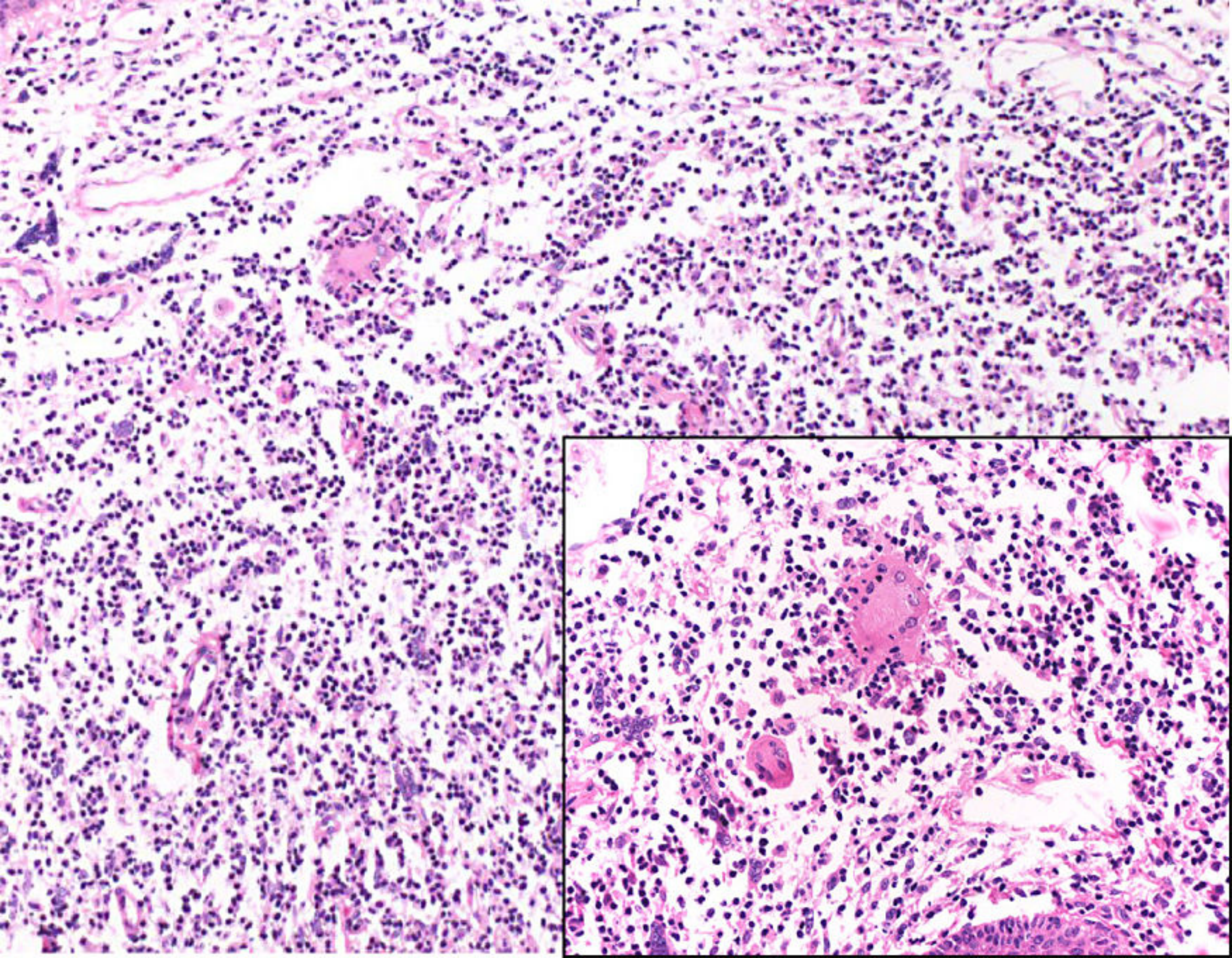

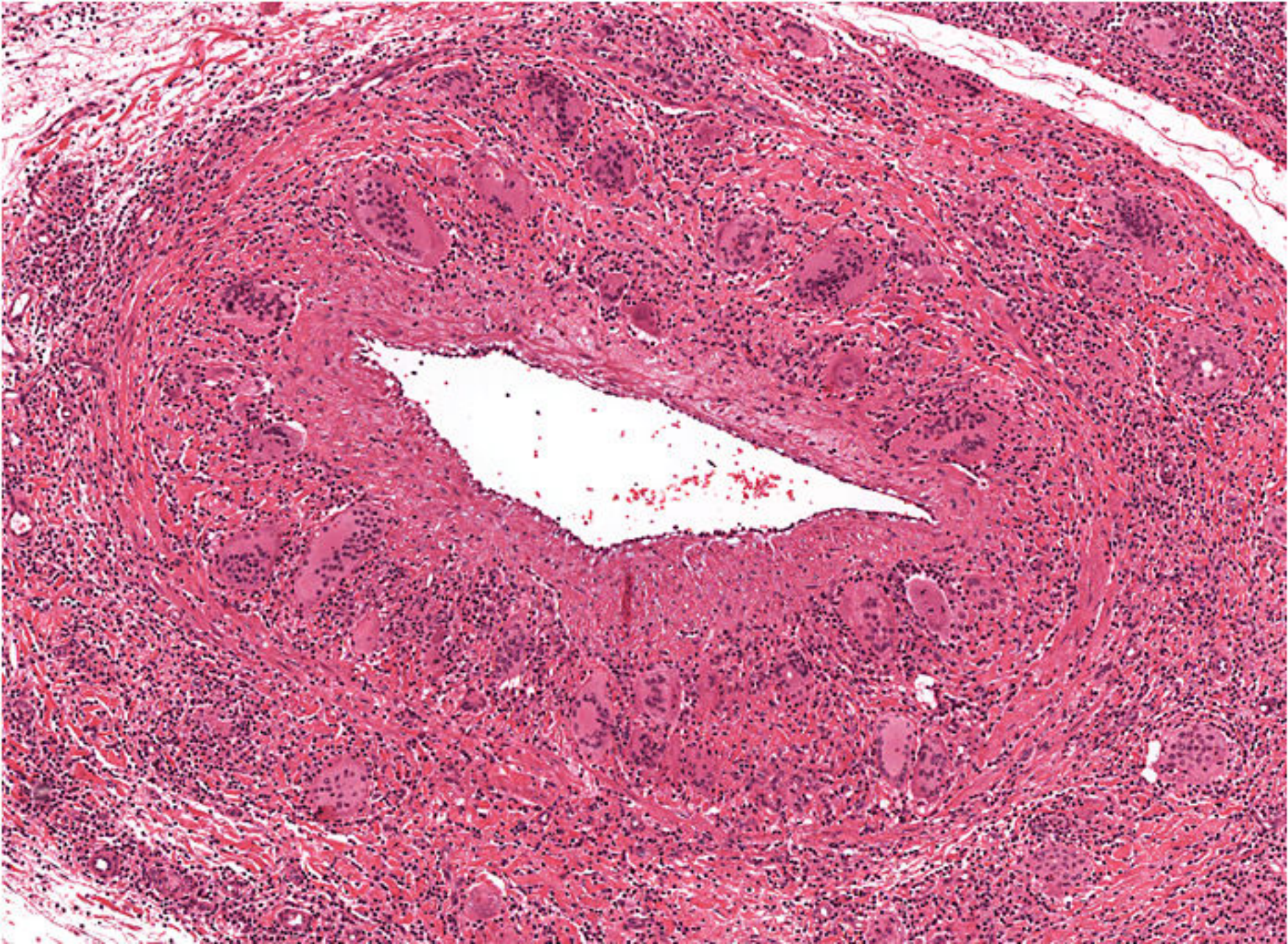

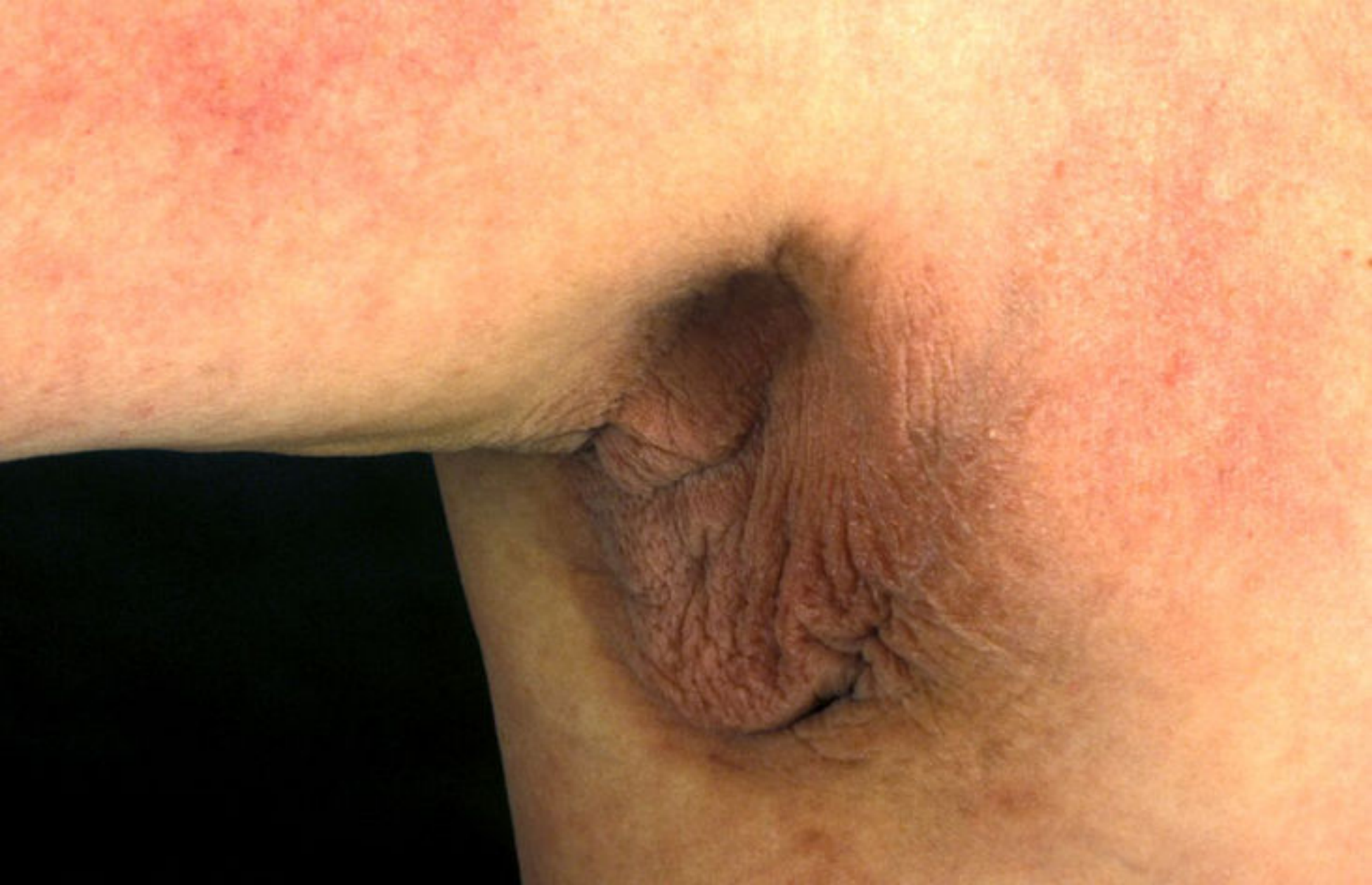

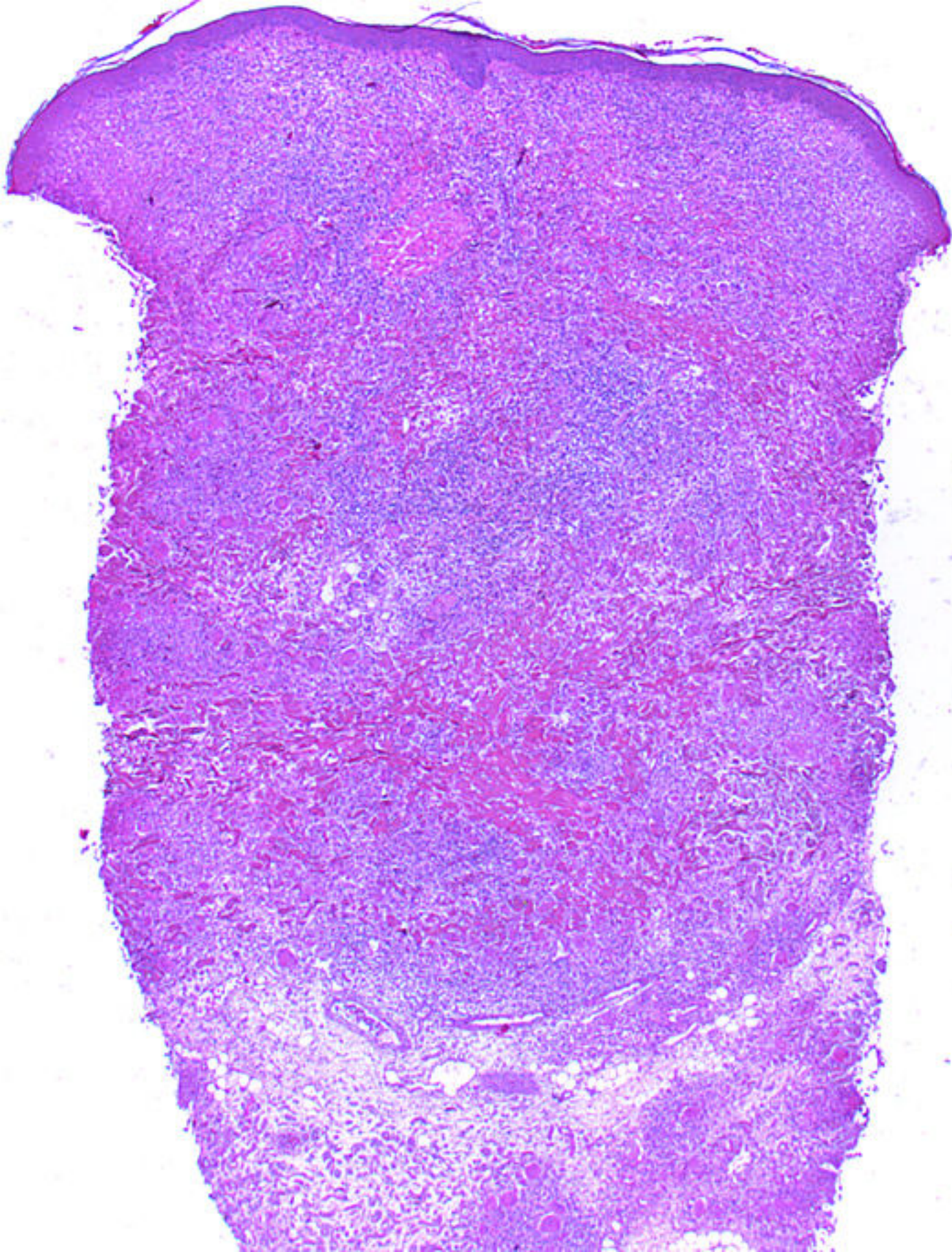

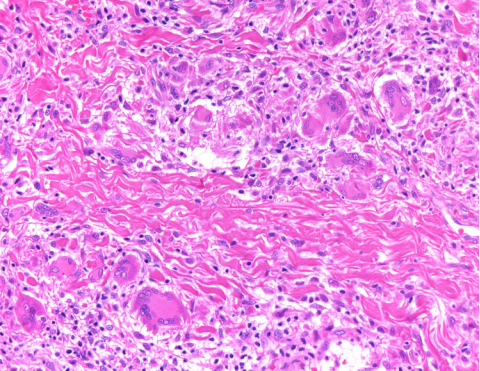

Case	Sex	Age	Diagnosis	Localization	Lesion type	Distrib	Stage	TNM	Therapy	Resp	Extracutaneous	2nd neoplasia	Outcome	Follow-up
		(years)	Gran MF								spread			(years)
1	F	51	GMF	Buttocks, Extr	Pap-Pat	mult	I b	T2N0M0	IFN, PUVA	PR			AWD	8
2	F	20	GMF	Face, Arm	Pat	mult	III	T4N0M0	IFN, Chth	SD	LN, spleen, ocular;		DOD	1
3	M	35	GMF	Groin	PlaQ	sol	I a	T1N0M0	CS, MC, RT; IFN	CR			ACR	20
4	F	81	GMF	Generalized	PlaQ (pigm)	mult	I b	T2N0M0	CS, MC	PR			AWD	6
5	M	39	GMF	Generalized	PlaQ Nod (pigm)	mult	II b	T3N0M0	RT, Chth	PR		HL	DOD	2
6	M	52	GMF	Generalized	Pat-PlaQ-Nod	mult	I b	T2N0M0	PUVA, RT	PD	BM, retroperitoneal LN, spleen		DOD	1
7	F	64	GMF	Trunk	Pat	mult	I a	T1N0M0	Imiq, IFN, PUVA, RT	CR	LN		ACR	6
8	F	61	GMF	Generalized	Pat-PlaQ (pigm)	mult	I a	T1N0M0	Chth	SD			AWD	1
9	M	57	GMF	Generalized	Pat-PlaQ	mult	IV a	T3N2M0	Chth	CR	LN		AWD	4
10	M	47	GMF	Trunk, legs	PlaQ	mult	II a	T1N1M0	Predn	PD		HL	AWD	5
11	M	30	GMF	Trunk	PlaQ (poikilodermatous)	mult	I a	T1N0M0	PUVA, IFN	PR			AWD	4
12	F	28	GMF	Trunk	Pat-PlaQ	mult	I a	T1N0M0	PUVA, RT, IFN	PD	LN, BM, liver	Myeloid leukemia	DOD	9
13	M	27	GMF	Trunk	PlaQ- Nod	mult	I a	T1N0M0	CS, PUVA, IFN, Ret	SD			AWD	7
14	M	72	GMF	Generalized	PlaQ-Nod	mult	I b	T2N0M0	PUVA, IFN, RT, Chth	PD			DOD	1
15	M	47	GMF	Legs	PlaQ-Nod (pigm)	mult	I a	T1N0M0	CS, IFN, Ret, RT	PD		Nodal CD30+ ALCL	DOD	5
			GSS											
16	M	55	GSS	Groin	Pat-PlaQ - hang	mult	I a	T1N0M0	PUVA, Ret, IFN	PR		Cutan CD30+ LPD	AWD	10
17	M	71	GSS	Axilla, groins	PlaQ - hang	mult	I a	T1N0M0	n.a.	n.a.			AWD	16
18	F	35	GSS	Trunk, groin, leg	Pat-PlaQ -hang	mult	I a	T1N0M0	Excision, CS, HN2, PUVA, IFN	PD			AWD	15
19	F	22	GSS	Trunk incl.axilla/groins	Pat-PlaQ -hang	mult	I a	T1N0M0	Excision, Carmustine	PR			AWD	28

Case	Diagnosis	Growth Pattern	Epidermo- tropism	Cell size	Granuloma	Giant cells	EI loss	Elasto- phago	Eos	Plasm	Angio	Phenotype	Genotype
	Gran MF												
1	GMF	diffuse	+	S-M pleo	+	++	++	+	+	-	+	CD3+ 4- 8+ 30- TIA1+	TCR+
2	GMF	diffuse	-	S-M pleo	+	+	n.a.	n.a.	-	-	-	CD3+ 4+	n.a.
3	GMF, unilesional	perivasc	+/- Lining- up	S	+	+ (few)	n.a.	n.a.	-	-	-	CD3+ 4+	TCR+
4	GMF	perivasc	-	S	-	+ (few)	n.a.	n.a.	-	-	-	n.a.	TCR+
5	GMF	perivasc/periadn	+	S-M pleo	+ (few)	+	+	-	+	-	-	CD3+ 4- 8- 30-/+ TIA1+/-	TCR+
6	GMF folliculotropic	perifoll/periadn	+	S	+	+	+	-	+	-	-	CD3+ 4+ 8- 30- TIA1-	TCR+
7	GMF	perivasc -nod	-	S-M -(L) pleo	+	-	+	-	+ (few)	+	-	CD3+ 4-- 8+ 30- TIA1+/-	TCR+
8	GMF	nodular	-	S-M pleo	+	-	++	-	-	-	-	CD3+ 4+ 30- TIA1+	TCR+
9	GMF	nodular	-/+	S	+	-	+	-	++	-	-	CD3+ 4+ 8- 30- TIA1-	TCR+
10	GMF	nodular	-	S	+	-	+	-	+	-	-	CD3+ CD8+	TCR-
11	GMF	diffuse	-	S	-	++	+++	-	-	-	+	CD3+ 4+ 8- 30- TIA1-	TCR+
12	GMF	diffuse	+	S-M pleo	+	-	+	-	+	-	+	CD3+ 4+ 8- 30- TIA1-	TCR+
13	GMF	diffuse	-/+	S	+	-	+	-	+	-	+	CD3+ 4+ 8- 30- TIA1-	TCR+
14	GMF	nodular	-/+	S	+	-	++	-	+	+	-	CD3+ 4+ 8- 30- TIA1-	TCR+
15	GMF	diffuse	-	S	+	+	+++	-	-	-	-	CD3+ 4+ 8- 30- TIA1-	TCR+
	GSS												
16	GSS	diffuse	-	S	-	+	++	-	+ (few)	+	+	CD3+ 4+ 8- 30- TIA1-	TCR+
17	GSS	diffuse	-	S	+	++	+	+	+ (few)	+	-	CD3+ 4- 8+ 30- TIA1- Granzyme B-	TCR+
18	GSS	diffuse	-	S-M pleo	-	++	+	+	+	-	-	CD3+ 4+ 8-	TCR+
19	GSS	diffuse	+	S-M pleo	-	++	++	-	+		+	CD3+ 4+ 5- 8-	TCR+