



**University of  
Zurich**<sup>UZH</sup>

**Zurich Open Repository and  
Archive**

University of Zurich  
University Library  
Strickhofstrasse 39  
CH-8057 Zurich  
[www.zora.uzh.ch](http://www.zora.uzh.ch)

---

Year: 2012

---

## **Diagnosis of cyst infection in patients with autosomal dominant polycystic kidney disease: attributes and limitations of the current modalities**

Jouret, François ; Lhommel, Renaud ; Devuyst, Olivier ; Annet, Laurence ; Pirson, Yves ; Hassoun, Ziad ; Kanaan, Nada

**Abstract:** Cyst infection is a diagnostic challenge in patients with autosomal dominant polycystic kidney disease (ADPKD) because of the lack of specific manifestations and limitations of conventional imaging procedures. Still, recent clinical observations and series have highlighted common criteria for this condition. Cyst infection is diagnosed if confirmed by cyst fluid analysis showing bacteria and neutrophils, and as a probable diagnosis if all four of the following criteria are concomitantly met: temperature of  $>38^{\circ}\text{C}$  for  $>3$  days, loin or liver tenderness, C-reactive protein plasma level of  $>5$  mg/dL and no evidence for intracystic bleeding on computed tomography (CT). In addition, the elevation of serum carbohydrate antigen 19-9 (CA19-9) has been proposed as a biomarker for hepatic cyst infection. Positron-emission tomography after intravenous injection of 18-fluorodeoxyglucose, combined with CT, proved superior to radiological imaging techniques for the identification and localization of kidney and liver pyocyst. This review summarizes the attributes and limitations of these recent clinical, biological and imaging advances in the diagnosis of cyst infection in patients with ADPKD.

DOI: <https://doi.org/10.1093/ndt/gfs352>

Posted at the Zurich Open Repository and Archive, University of Zurich

ZORA URL: <https://doi.org/10.5167/uzh-70615>

Journal Article

Accepted Version

Originally published at:

Jouret, François; Lhommel, Renaud; Devuyst, Olivier; Annet, Laurence; Pirson, Yves; Hassoun, Ziad; Kanaan, Nada (2012). Diagnosis of cyst infection in patients with autosomal dominant polycystic kidney disease: attributes and limitations of the current modalities. *Nephrology, Dialysis, Transplantation*, 27(10):3746-3751.

DOI: <https://doi.org/10.1093/ndt/gfs352>



This is the overview page

**Diagnosis of cyst infection in patients with autosomal  
dominant polycystic kidney disease: attributes and  
limitations of the current modalities**

Journal:	<i>Nephrology Dialysis Transplantation</i>
Manuscript ID:	NDT-01131-2012
Manuscript Type:	Full review (on invitation)
Date Submitted by the Author:	07-Jun-2012
Complete List of Authors:	jouret, francois; Yale Medical School, Cellular and Molecular Physiology Lhommel, Renaud; Cliniques universitaires Saint-Luc, Nuclear Medicine Devuyst, Olivier; Université catholique de Louvain, Division of Nephrology; Annet, Laurence; Cliniques universitaires Saint-Luc, Radiology Pirson, Yves; Université Catholique de Louvain, Bruxelles, Nephrology; Hassoun, Ziad; Cliniques Universitaires Saint Luc, Gastroenterology Kanaan, Nada; Cliniques Universitaires Saint Luc, nephrology;
Key Words:	cyst infection, ADPKD, PET/CT, CA19.9, imaging

Dear Prof C. Zoccali,

Please find enclosed the manuscript entitled “Diagnosis of cyst infection in patients with autosomal dominant polycystic kidney disease: attributes and limitations of the current modalities” that we submit for publication in NDT as a Review.

As mentioned to you by Prof. M. Jadoul by e-mail and during the NDT Board meeting, our team has a longstanding interest for ADPKD, and particularly for the management of cyst infection in patients with ADPKD. The diagnosis of cyst infection remains a clinical challenge because of the lack of specific symptoms and the limitations of conventional imaging procedures. Still, recent studies have highlighted the potential usefulness of novel biomarker and imaging techniques in the diagnostic approach of cyst infection. The present manuscript reviews the attributes and limitations of these.

On behalf of the authors\*, I thank you in advance for your time and concern.

Francois Jouret

\* Authors of the manuscript: R. Lhommel, O. Devuyst, Laurence Annet, Y. Pirson, Z. Hassoun and Nada Kanaan

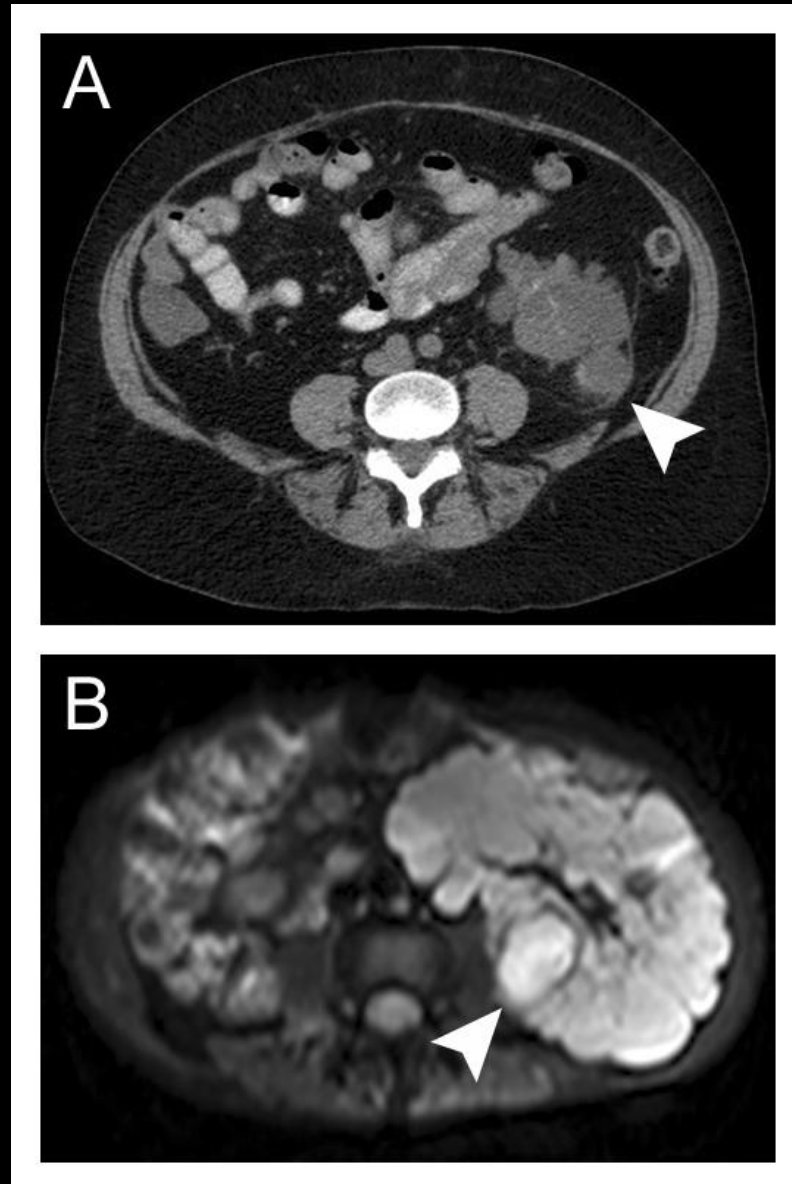

Figure 1

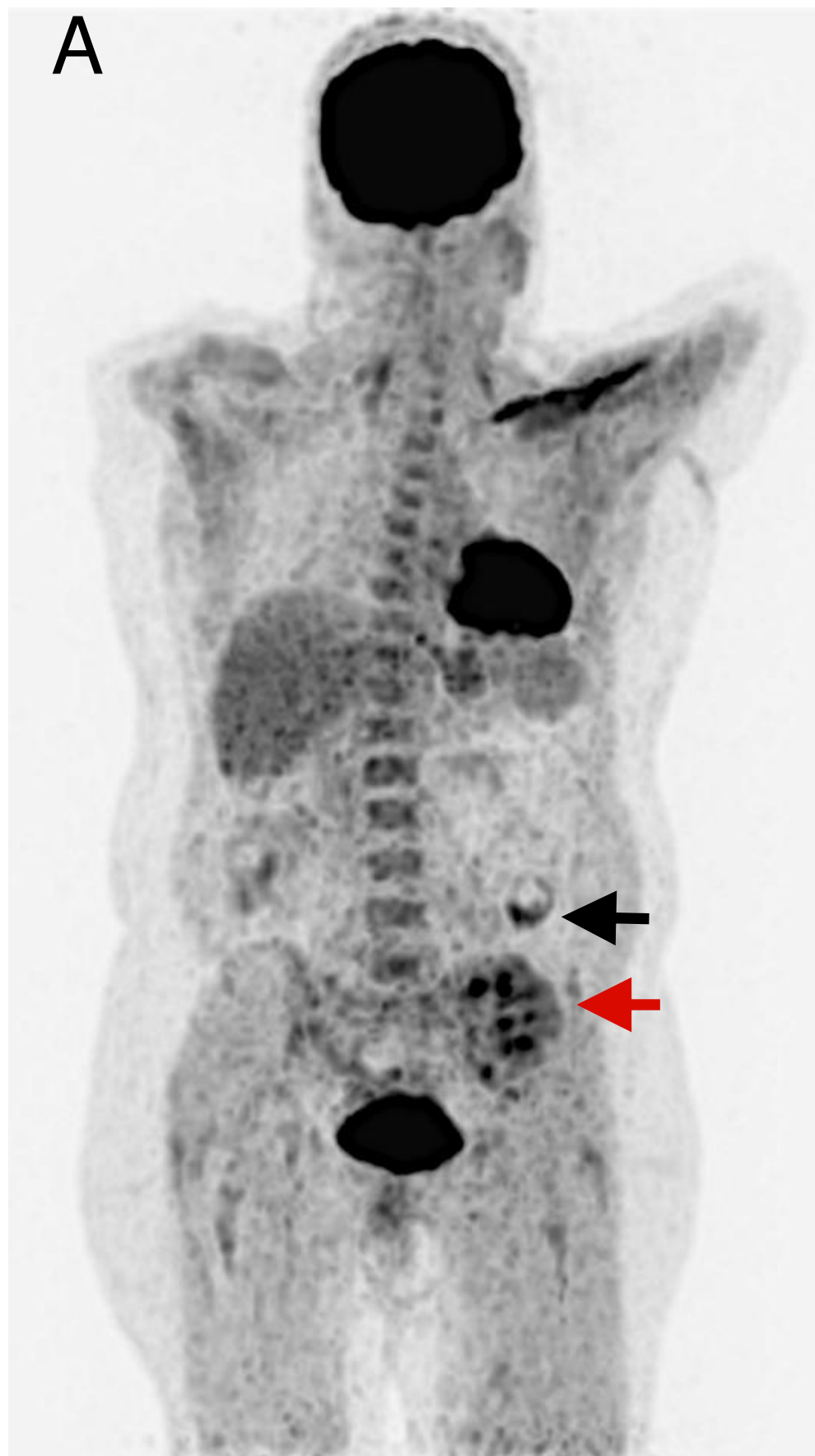

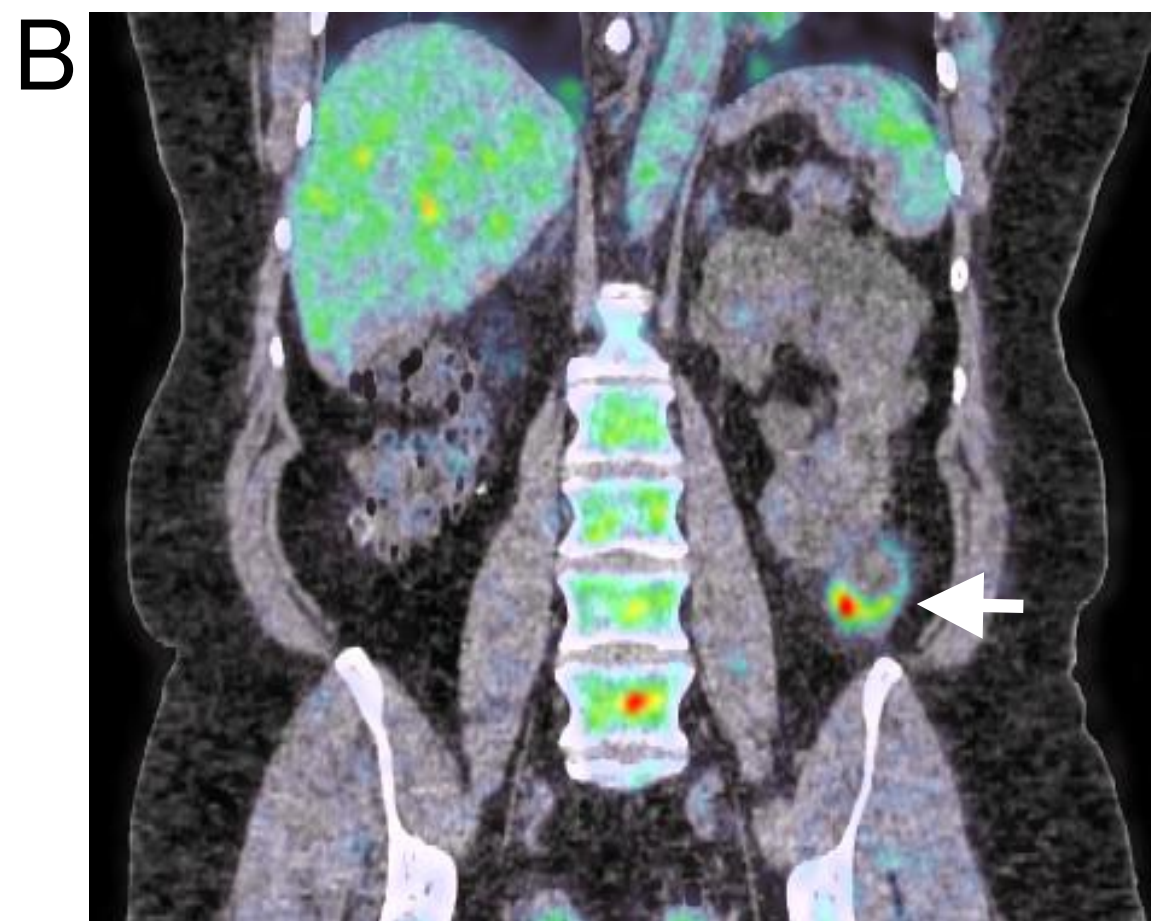

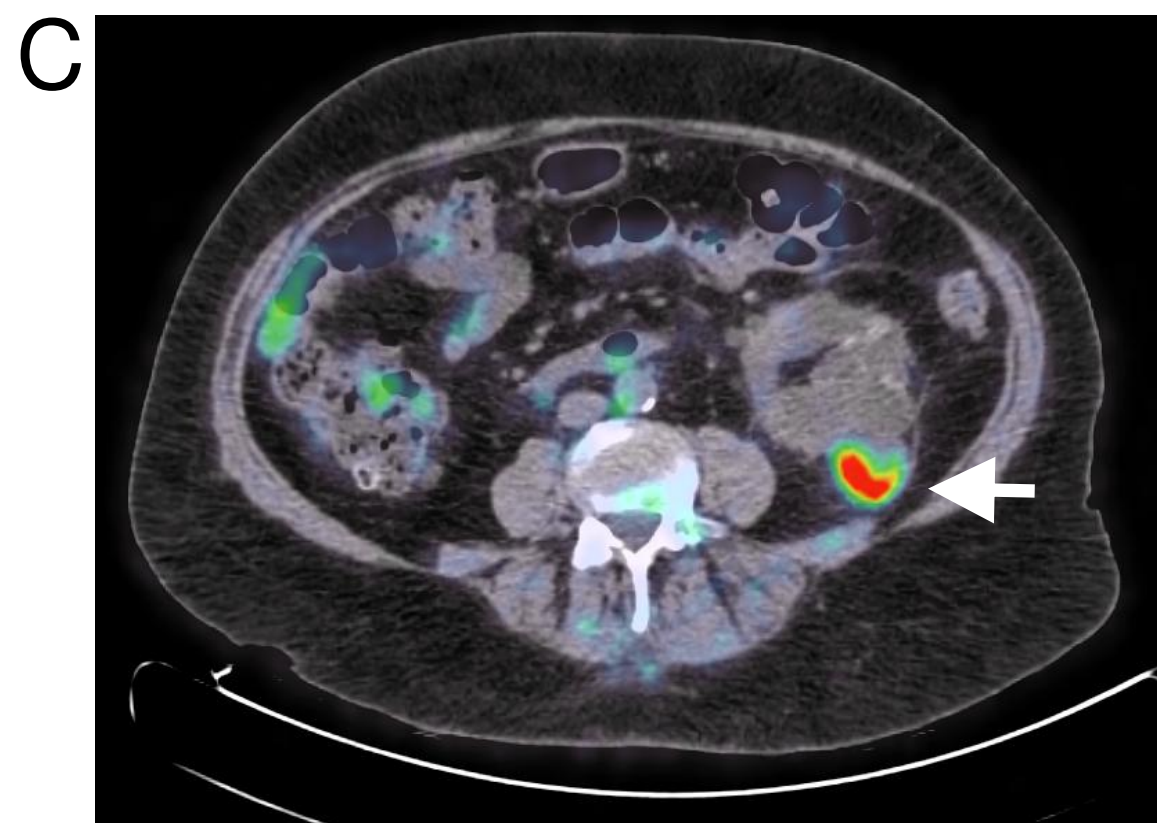

Figure 2

# Diagnosis of cyst infection in patients with autosomal dominant polycystic kidney disease: attributes and limitations of the current modalities

François Jouret (1, 6), Renaud Lhommel (2), Olivier Devuyst (1, 5), Laurence Annet (3), Yves Pirson (1), Ziad Hassoun (4) and Nada Kanaan (1)

Divisions of (1) Nephrology, (2) Nuclear Medicine (3) Radiology, and (4) Gastroenterology, Cliniques Universitaires Saint-Luc, Université catholique de Louvain, Brussels, Belgium; (5) UniversitätsSpital Zürich, University of Zurich, Zurich, Switzerland; (6) Department of Cellular and Molecular Physiology, Yale Medical School, New Haven, CT

## Correspondence:

Francois Jouret, MD, PhD  
Division of Nephrology  
Cliniques Universitaires Saint-Luc  
5, Avenue Hippocrate  
B-1200 Brussels  
Belgium  
Tel: +32.2.764.1850  
Fax: +32.2.764.1846  
e-mail: francois.jouret@uclouvain.be

**Keywords:** cyst infection; polycystic kidney disease; carbohydrate antigen 19-9; positron-emission computed tomography



**Abstract**

Cyst infection is a diagnostic challenge in patients with autosomal dominant polycystic kidney disease (ADPKD) because of the lack of specific manifestations and limitations of conventional imaging procedures. Still, recent clinical observations and series have highlighted common criteria for this condition. Cyst infection is regarded as definite if confirmed by cyst fluid analysis showing bacteria and neutrophils, and as probable if all 4 of the following features are concomitantly met: temperature of  $>38^{\circ}\text{C}$  for  $>3$  days, loin or liver tenderness, C-reactive protein plasma level of  $>5$  mg/dl, and no evidence for intracystic bleeding on computed tomography (CT). In addition, the elevation of serum carbohydrate antigen 19.9 (CA19.9) has been proposed as a biomarker for hepatic cyst infection. Positron-emission tomography (PET) after intravenous injection of 18-fluorodeoxyglucose ( $^{18}\text{FDG}$ ), combined with CT, proved superior to radiological imaging techniques for the identification and localization of kidney and liver pyocyst. The present review summarizes the attributes and limitations of these recent clinical, biological and imaging advances in the diagnosis of cyst infection in patients with ADPKD.

## Introduction

Autosomal dominant polycystic kidney disease (ADPKD) represents the most frequent inherited kidney disease<sup>1</sup>. It is characterized by the development of fluid-filled cysts in kidney and liver parenchyma, derived from various renal tubular segments and biliary ducts. Cyst growth causes organ enlargement leading to abdominal and/or loin discomfort. Liver cysts are not associated with hepatic dysfunction, whereas kidney cysts cause end-stage renal disease (ESRD) in more than 70% of ADPKD patients. In addition, cysts carry significant morbidity, including bleeding and infection.

Cyst infection represents a serious complication of ADPKD. Its incidence has been calculated as 0.01 episode/patient/year, according to an 11-year retrospective monocentric series<sup>2</sup>. Predisposing conditions include age, female gender, and recent instrumentation of the urinary tract. In the chronic haemodialysis population, the prevalence of renal infection is significantly higher in ADPKD patients than in controls, and appears even more important in patients with a history of pyocyst before initiation of dialysis<sup>3</sup>. In the renal transplant recipient (RTR) population, the prevalence of urinary tract infections in patients with ADPKD does not appear to be increased<sup>4</sup>. On the whole, cyst infection accounts for 15% of all causes of hospitalizations of ADPKD patients<sup>2,5</sup>. Pathogens usually include enteric flora, with *E. coli* being the most common agent. The retrograde route *via* the ureters or the biliary ducts is the presumed mechanism of cyst infection in kidney and liver, respectively. The identification of the causative germ is lacking in more than half of cases, similarly to the rate observed in the general population with severe sepsis. Sallee et al. reported that urine and blood cultures were respectively positive in 39% and 24% episodes of the largest series of 33 patients with 41 kidney (n=31) or liver (n=10) cyst infections<sup>2</sup>. Similarly, the bacterial agent could be identified in 53% of our series of 15 episodes of kidney (n=5) or liver (n=10) cyst infections<sup>5</sup>. Thus, although the identification of the infectious agent is essential for tailoring the antibiotic therapy, its poor yield limits its diagnostic usefulness. Furthermore, it does not reliably distinguish cystic from non-cystic infections.

The diagnosis of cyst infection is uneasy because of the various, most often non-specific, clinical manifestations and the limitations of conventional imaging techniques.



Proving cyst infection requires cyst fluid analysis. However, this is not always possible or indicated, so that diagnosis practically relies on a constellation of concurrent clinical, biological and radiological parameters. Sallee et al. proposed criteria commonly used in clinical routine on the basis of an 11-year retrospective series of pyocysts in ADPKD patients<sup>2</sup>:

- Cyst infection is definite when confirmed by cyst aspiration showing neutrophils and bacteria;
- Cyst infection is probable in the concurrent manifestation of 4 conditions: fever (temperature  $>38^{\circ}\text{C}$  for  $>3\text{d}$ ), abdominal tenderness in kidney or liver area, increased C-reactive protein levels (CRP,  $> 5 \text{ mg/dl}$ ), and the absence of CT argument for recent intra-cystic bleeding suggested by spontaneous intra-cystic density above 25 Hounsfield units.

None of these criteria kept alone is specific for cyst infection, except pus analysis. They do not allow to precisely locate the pyocyst, and cannot rule out a secondary infection complicating a cyst haemorrhage. In liver cyst infection, the combination of early percutaneous drainage and antimicrobial therapy proved more efficient than antibiotics alone<sup>6</sup>. Therefore, the identification of the pyocyst is important in patients presenting with suspected liver cyst infection. Furthermore, type and duration of antibiotic therapy vary according to the infectious site, the causative agent and the patient's medical history<sup>2</sup>. Nephrectomy or partial hepatectomy may be required because of persistent or recurrent cyst infection, *a fortiori* in waiting list candidates for kidney transplantation.

This review summarizes recent advances in cyst infection diagnosis. Elevated serum levels of the carbohydrate antigen 19-9 (CA19-9) may represent a novel biomarker for liver cyst infection. Positron-emission tomography (PET) after intravenous injection of 18-fluoro-deoxy-glucose ( $^{18}\text{FDG}$ ), coupled with computed tomography (CT), proved reliable not only in detecting but also locating kidney and liver pyocyst. Prospective trials are still required to (i) define the gold-standard of cyst infection, (ii) establish the sensitivity and specificity of the new diagnostic modalities, and (iii) propose a standardized approach for cyst infection in ADPKD patients.

### Serum levels of the carbohydrate antigen 19-9 (CA19-9) in liver cyst infection

Liver cysts represent the most common extra-renal manifestation in ADPKD, and are associated with significant morbidities. Recent observations using the biomarker of bilio-pancreatic malignancies, CA19-9, showed promising results in the diagnosis of liver cyst infection<sup>7</sup>.

CA19-9 is a 36-kDa glycolipid produced by bile duct cells. Its biosynthesis depends on the  $\alpha$ -1,4-fucosyltransferase pathway. This enzyme is lacking in rare Lewis blood group-negative individuals, who therefore show undetectable serum levels of CA19-9. By contrast, increased serum CA19-9 levels have been reported in non-malignant conditions, including biliary obstruction and benign hydronephrosis. High CA19-9 levels have also been measured in non-infected cyst fluid of patients with benign sporadic liver cysts or with polycystic liver disease (PCLD)<sup>8</sup>. The production of CA19-9 probably results from secretion by epithelial cells lining the cysts, as illustrated by immunohistochemistry<sup>7</sup>. Of note, epithelial cells lining renal cysts inconsistently express a low level of cytoplasmic CA19-9. Leakage from liver cysts and/or direct secretion into the circulation cause significantly higher steady-state serum CA19-9 levels in patients with ADPKD or PCLD than in controls<sup>7,8</sup>, which limits the use of standard upper values (<35 U/mL) in this population. The 90<sup>th</sup> percentile of serum CA19-9 levels in our series of 30 ADPKD patients was 106 U/mL<sup>7</sup>. Such elevation of CA19-9 levels is similar in patients with either ADPKD or PCLD, correlates with cyst fluid levels of CA19-9, and is not influenced by age or gender<sup>8</sup>.

Isolated reports showed that CA19-9 levels are further increased in serum and cyst fluid of patients with infected simple liver cysts. Similarly, serum CA19-9 levels increase in ADPKD patients during liver cyst infection and decrease with resolution of the infection. Moreover, extremely high CA19-9 levels (>100,000 U/mL) have been measured in infected cyst fluids<sup>7</sup>. These observations suggest that liver cyst infection induces CA19-9 secretion in cyst fluid and/or its release into the bloodstream, resulting in elevated serum CA19-9 levels. Such increase of serum CA19-9 levels may thus represent a helpful diagnostic marker of liver cyst infection. However, a CA19-9 cut-off level with acceptable specificity and sensitivity to make diagnosis of a liver cyst infection in

1  
2  
3  
4  
5  
6  
7  
8  
9  
10  
11  
12  
13  
14  
15  
16  
17  
18  
19  
20  
21  
22  
23  
24  
25  
26  
27  
28  
29  
30  
31  
32  
33  
34  
35  
36  
37  
38  
39  
40  
41  
42  
43  
44  
45  
46  
47  
48  
49  
50  
51  
52  
53  
54  
55  
56  
57  
58  
59  
60

ADPKD patients is currently lacking. Because of inter-individual variations, comparison to baseline levels in each ADPKD patient may be more useful to interpret elevated CA19-9 levels in case of suspected liver cyst infection.

For Peer Review

## CT and MRI in the diagnosis of kidney and liver cyst infection

Chronic parenchyma injury and cyst growth are associated with profound morphological disorganization of kidney and liver anatomy and with cyst heterogeneity. Consequently, conventional imaging procedures, like CT and MRI, frequently fail to confidently locate cyst infection. Wall thickening and heterogeneous content are usually suggestive of cyst infection<sup>9</sup> (**Figure 1, Panel A**). However, the presence of intra-cystic cellular debris, hyperintense on CT, shows a poor specificity to differentiate infected from non-infected cysts in ADPKD patients. In addition, contrast enhancement lining cyst walls can be caused by either inflammation or residual functional parenchyma. In the series of Sallee et al., CT and MRI showed contributive images in 18% and 40% of cyst infection cases, respectively, and yielded negative results in more than half of patients with a definite diagnosis of cyst infection<sup>2</sup>. In a prospective series of 10 consecutive patients with suspected cystic infection, the independent revision of CT images acquired during PET/CT was unable to locate any of the infected cysts<sup>10</sup>. This study included 6 patients with ADPKD and 4 patients with multiple kidney cysts.

An additional limitation of CT in ADPKD patients with chronic kidney disease (CKD) is the relative or absolute contra-indication for the use of intravenous radiological contrast medium. Administration of contrast agent was only achieved in 25% of cases reported by Piccoli et al.<sup>10</sup>. Similarly, in our series of 27 suspicions of abdominal infection, injection of contrast agent was performed in 30% of cases<sup>5</sup>. CT yielded contributive results in 5 cases, including 1 liver cyst infection, 1 kidney cyst infection, 1 diverticulitis and 2 intra-cystic bleedings. However, CT failed to detect the pyocyst in 85% of cases. Such limited information gained by CT after administration of contrast material does most often not outweigh its potential harm, which further questions its use in clinical routine.

The accuracy of MRI, with or without gadolinium injection, in cyst infection diagnosis remains largely unknown. Findings of infected cysts using T1- and T2-weighted MRI may mimic those of normal cysts. Intravenous injection of Gd<sup>3+</sup> before MRI is associated with a parietal enhancement highly suggestive of cyst infection<sup>6,11</sup>. However, the association between nephrogenic systemic fibrosis (NSF) and exposure to

Gd<sup>3+</sup>-based contrast agents has greatly affected the use of MRI in patients with CKD. Current recommendations advocate that a patient should be considered to be at risk for NSF with a glomerular filtration rate (GFR) of <30 mL/min/1.73 m<sup>2</sup>. Efforts have been done to develop both lower risk Gd<sup>3+</sup>-based contrast agents and the contribution of Gd<sup>3+</sup>-free MRI. Hence, diffusion-weighted MRI may help distinguish infected from non-complicated cysts in ADPKD patients on the basis of a decreased apparent diffusion coefficient value<sup>12</sup> (**Figure 1, Panel B**). These encouraging preliminary observations need further prospective investigations.

## Radiolabeled-leukocyte scintigraphy in the diagnosis of kidney and liver cyst infection

To complement radiological procedures in the work-up of infectious site localization, techniques using radiolabeled leukocytes have been developed. Particularly,  $^{111}\text{In}$ -leukocyte scanning allowed the identification of renal cyst infection in ADPKD patients in whom other noninvasive imaging procedures had failed<sup>13</sup>. In a retrospective series of liver cyst infections combining 5 cases from the Mayo Clinic institution and 9 case reports from the literature,  $^{111}\text{In}$ -leukocyte scans were positive in all 4 ADPKD patients in whom they were performed<sup>6</sup>.  $^{111}\text{In}$ -leukocyte scanning requires the handling of blood derivatives and the *ex temporane in vitro* labeling process, as well a 24-hour delay before imaging.  $^{111}\text{In}$  scintigraphy is characterized by poor spatial resolution, low sensitivity, high radiation activity, and significant inter-observer variability. Moreover, the use of  $^{111}\text{In}$ -leukocyte scanning in febrile RTR raises concerns because of unspecific accumulation of WBC in renal and pulmonary parenchymae<sup>14</sup>.

Hexamethylpropylene amine oxime (HMPAO) represents an alternative lipophilic chelator to efficiently label leukocytes with  $^{99\text{m}}\text{Tc}$  ( $^{99\text{m}}\text{Tc}$ ). Radiation characteristics of  $^{99\text{m}}\text{Tc}$ -HMPAO are more favorable for imaging than  $^{111}\text{In}$ , particularly for single photon emission computed tomography (SPECT). Furthermore, the dual modality technique combining CT with SPECT using radiolabeled WBC has been associated with a diagnostic yield of 85% of cases with abdominal infections<sup>15</sup>. The relevance of SPECT/CT in cyst infection diagnosis in ADPKD patients is currently unknown.



**<sup>18</sup>FDG PET/CT in the diagnosis of kidney and liver cyst infection**

In the general population, <sup>18</sup>FDG-PET/CT imaging represents a reliable tool for the detection of tissue infection on the basis of the high metabolic activity and increased uptake of the radiolabelled glucose analogue, <sup>18</sup>FDG, by inflammatory cells<sup>16</sup>. Importantly, <sup>18</sup>FDG is not nephro- or hepatotoxic, and has been successfully used in patients with renal function ranging from mildly reduced GFR to ESRD<sup>2,17</sup>. First, <sup>18</sup>FDG-PET alone proved helpful in identifying or excluding renal and hepatic cyst infection in case reports and two retrospective series<sup>2,11,18</sup>. To further improve the localization of infectious sites, PET was combined with CT to integrate metabolic data from PET with anatomical information from CT<sup>16</sup>. In our series, <sup>18</sup>FDG-PET/CT yielded positive results in 87% of cyst infection cases<sup>5</sup>. PET/CT was considered as positive for cyst infection when <sup>18</sup>FDG uptake was focally increased lining at least one cyst, in contrast with physiologic accumulation in parenchyma and at distance from pelvicalyceal excretion (**Figure 2**). PET/CT yielded 2 false-negative results in a diabetic RTR during the immediate post-transplantation period and in a 62-year-old non-diabetic woman with stage IV CKD. By contrast, 3 liver pyocysts could be percutaneously drained only after localization by PET/CT. The median delay between the onset of symptoms and PET/CT imaging was 9 days, and the mean maximal standardized uptake value (SUVmax) reached 5.1 +/- 1.7 g/ml. The measurement of SUVmax allows standardized quantification of the inflammatory process in addition to the visual evaluation<sup>17</sup>. Repeated measurements of SUVmax may help follow up the inflammatory process over time. Piccoli et al. reported on the clinical management of 10 patients with suspected cystic infection, which was tailored upon <sup>18</sup>FDG-PET/CT results<sup>10</sup>. PET/CT identified 5 kidney and 1 liver cyst infections. Mean SUVmax reached 8.4 +/- 5.4 g/ml on initial PET/CT images. The follow-up of 4 patients included a comparative PET/CT performed 3 to 6 weeks later, which showed a visual reduction of pathological <sup>18</sup>FDG uptake but no significant change of SUVmax. Three patients underwent a third PET/CT 7 to 9 weeks after the initial imaging, which disclosed no residual <sup>18</sup>FDG uptake. Of note, the normalization of serum CRP levels preceded PET/CT normalization. The clinical relevance of persistent altered PET/CT images in treated infectious diseases remains

unclear. Literature in oncology supports that the follow-up by  $^{18}\text{F}$ FDG-PET/CT of therapeutic responses to chemo- or radiotherapy varies from 3 to 12 weeks upon the type of cancer and administered therapy. However, the pathophysiology of infection is intrinsically different from neoplasia, and cyst infection is associated with the additional challenge of antibiotic diffusion into a chronically damaged organ and a cystic cavity. Consequently,  $^{18}\text{F}$ FDG-PET/CT probably represents the optimal tool for the detection and localization of pyocysts in ADPKD patients, but its role in the follow-up after antibiotic therapy remains uncertain.

PET/CT in ADPKD patients with suspected cyst infection offers the additional advantage to entirely scan the abdominal cavity, thereby occasionally identifying non-cystic inflammatory disorders and adjusting the therapy. In our series,  $^{18}\text{F}$ FDG-PET/CT identified distinct non-cystic infectious conditions, such as angiocholitis, small intestine diverticulitis associated with psoas abscess, right colon diverticulitis, prostatitis, kidney graft pyelonephritis, and infection of abdominal aorta aneurysm. PET/CT results significantly changed the management of 26% cases<sup>5</sup>. Moreover, PET/CT evidenced 2 kidney cyst infections although both patients did not meet all 4 of the standardized criteria<sup>6</sup>. In the series of Piccoli et al., PET/CT imaging excluded cyst infection in 4/10 cases, but collaterally detected abnormal  $^{18}\text{F}$ FDG uptake in a peripancreatic lymph node caused by mesenchymal neoplasia<sup>10</sup>.

The advantages of  $^{18}\text{F}$ FDG-PET/CT are rapid imaging, minimal labor intensity, high target-to-background ratio, high inter-observer agreement, and a simultaneous co-registration with low-dose CT without administration of contrast medium<sup>17</sup>. Limitations of PET/CT include its cost, restricted availability, and relative inability to reliably distinguish infectious from non-infectious inflammation or malignancy. The differentiation of  $^{18}\text{F}$ FDG accumulation in residual functional renal parenchyma *versus* that in inflammatory cells lining pyocysts remains debated<sup>16</sup>. The distinction between cyst infection and pyelonephritis may be uneasy. PET/CT pattern of pyelonephritis usually includes a diffuse  $^{18}\text{F}$ FDG uptake in an edematous cortex and loco-regional hypermetabolic adenopathies, which contrasts with the focally increased uptake of  $^{18}\text{F}$ FDG lining the pyocyst. Besides infectious processes,  $^{18}\text{F}$ FDG uptake can be increased in other conditions, like cancer. The actual risk of malignancy in ADPKD patients does not seem

to be increased<sup>19</sup>. Liver cystadenocarcinoma is very uncommon, and most kidney tumors show low-grade malignancy leading to low <sup>18</sup>FDG uptake. However, “false-positive” rate of <sup>18</sup>FDG-PET/CT in cyst infection diagnosis remains to be prospectively investigated. The relevance of alternative tracers, like <sup>18</sup>F-L-thymidine and <sup>124</sup>I-cG250, should be addressed in patients with kidney cyst infection. Finally, PET/CT has not been evaluated in intra-cystic bleeding, the main differential diagnosis of cyst infection in ADPKD patients. Accumulation of <sup>18</sup>FDG has been reported in the setting of extra-renal hematoma<sup>20</sup>. Thus, the specificity of <sup>18</sup>FDG-PET/CT for cyst infections remains to be assessed. Conversely, <sup>18</sup>FDG uptake may vary upon its diffusion into the lesion, the size of the lesion, and the degree of respiratory mobility of the organ under investigation<sup>17</sup>. Each of these conditions may be responsible for “false-negative” PET/CT. Therefore, the collaboration of clinicians with radiologists and physicians in nuclear medicine is essential to optimize the interpretation of PET/CT images in the clinical context of suspected cyst infection.

## Perspectives in the diagnostic approach for suspected kidney and liver cyst infection

The main diagnostic objectives in ADPKD patients presenting with suspected cyst infection are to (1) rule out non-cystic infections, (2) determine the location of pyocysts, (3) identify the causative germ, and (4) exclude concomitant conditions, like urinary tract obstruction. Practically, the diagnosis of cyst infection relies on the concurrent manifestation of common clinical, biological and radiological parameters summarized by Sallee et al.<sup>2</sup>. The identification of the infectious agent by blood and/or urine cultures is essential for tailoring the antibiotic therapy, but does not reliably distinguish cystic from non-cystic infections. Elevated serum CA19.9 levels have been associated with liver cyst infection, although a diagnostic cut-off level is still lacking<sup>24</sup>. The large inter-individual variations suggest that a comparative assessment to baseline CA19.9 levels in each ADPKD patient might be more useful. Finally, current literature highlights the limitations of conventional imaging techniques, like CT and MRI, and emphasizes the promising role of <sup>18</sup>FDG-PET/CT in the identification and localization of kidney and liver cyst infection in ADPKD patients. However, several questions need to be addressed regarding the sensibility and specificity of each clinical, biological and radiological sign of cyst infection, individually and in combination with each other. Clinical trials should focus on determining the most appropriate timing of biological and imaging investigations after the onset of symptoms. The cost-benefit ratio and eventual pattern of repeated tests after therapy initiation, like sequential measurements of serum CA19.9 levels or follow-up imaging by PET/CT, remain to be established. Particularly, the limited availability of PET imaging, as well as the ongoing budget restrictions in Health Care systems, may hamper the systematic use of <sup>18</sup>FDG-PET/CT in the diagnosis of cyst infection. In addition, the specificity of each diagnostic modality should be addressed in comparison to non-infectious cyst complications, like haemorrhage. Finally, innovative imaging techniques, like PET/MRI, are currently under clinical evaluation and may further improve our diagnostic strategy in ADPKD patients presenting with fever and abdominal pain.

1  
2  
3  
4  
5  
6  
7  
8  
9  
10  
11  
12  
13  
14  
15  
16  
17  
18  
19  
20  
21  
22  
23  
24  
25  
26  
27  
28  
29  
30  
31  
32  
33  
34  
35  
36  
37  
38  
39  
40  
41  
42  
43  
44  
45  
46  
47  
48  
49  
50  
51  
52  
53  
54  
55  
56  
57  
58  
59  
60

**Acknowledgments**

The authors thank all members of the Division of Nephrology of the UCL Academic Hospital Saint-Luc, Brussels, for their help in the management of patients with autosomal dominant polycystic kidney disease.

For Peer Review

## Legends

### **Figure 1. Representative computed tomography (CT) and magnetic resonance imaging (MRI) of cyst infection in patients with autosomal dominant polycystic kidney disease (ADPKD)**

**Panel A.** CT without intravenous administration of contrast agent shows a heterogeneous peripheral cyst of the lower pole of the left kidney surrounded by edematous adipose tissue and a thickened renal fascia (arrowhead), in a female renal transplant recipient with ADPKD presenting with fever, abdominal pain and increased plasma C-reactive protein levels. Blood culture grew *Escherichia coli*. Right nephrectomy had been performed before renal transplantation for recurrent cyst infections.

**Panel B.** Diffusion-weighted MRI shows a heterogeneous cyst with thick wall and hyperintense signal on diffusion ( $\beta$  value = 20 s/mm<sup>2</sup>) in the lower internal pole of the left kidney (arrowhead) in a male renal transplant recipient with ADPKD presenting with fever, left loin tenderness and increased plasma C-reactive protein. Blood and urine cultures grew *Escherichia coli*. Right nephrectomy had been performed at the time of renal transplantation.

### **Figure 2. Representative positron-emission tomography (PET) after intravenous injection of 18-fluoro-deoxy-glucose (<sup>18</sup>FDG), coupled with computed tomography (CT), of cyst infection in patients with autosomal dominant polycystic kidney disease (ADPKD)**

<sup>18</sup>FDG-PET imaging in maximal intensity projection mode (**Panel A**) and fused <sup>18</sup>FDG-PET/CT slices in coronal (**Panel B**) and transverse planes (**Panel C**) disclose a pathological accumulation of <sup>18</sup>FDG surrounding a cyst located at the lower pole of the native left kidney (white and black arrows) in a female renal transplant recipient with ADPKD presenting with fever, abdominal pain and increased plasma C-reactive protein levels. The maximal standardized uptake value (SUVmax) reaches 3.51 g/ml. SUVmax is calculated by drawing a region of interest around the hottest spot on PET images, and uses the formula: [Pixel value (Bq/ml) x patient weight (Kg)] / [injected dose (Bq) x 1000]



1  
2  
3  
4  
5  
6  
7  
8  
9  
10  
11  
12  
13  
14  
15  
16  
17  
18  
19  
20  
21  
22  
23  
24  
25  
26  
27  
28  
29  
30  
31  
32  
33  
34  
35  
36  
37  
38  
39  
40  
41  
42  
43  
44  
45  
46  
47  
48  
49  
50  
51  
52  
53  
54  
55  
56  
57  
58  
59  
60

(g/kg)]. Blood culture grew *Escherichia coli*. Right nephrectomy had been performed before renal transplantation for recurrent cyst infections. Note that physiological excretion of <sup>18</sup>FDG is observed in the kidney graft (red arrow).

For Peer Review

## References

1. Torres VE, Harris PC, Pirson Y. Autosomal dominant polycystic kidney disease Lancet 2007; 369: 1287-1301.
2. Sallée M, Rafat C, Zahar JR, et al. Cyst infections in patients with autosomal dominant polycystic kidney disease. Clin J Am Soc Nephrol 2009; 4: 1183-1189
3. Christophe JL, van Ypersele de Strihou C, Pirson Y. Complications of autosomal dominant polycystic kidney disease in 50 haemodialysed patients. A case-control study. The U.C.L. Collaborative Group. Nephrol Dial Transplant 1996; 11: 1271-1276
4. Jacquet A, Pallet N, Kessler M, et al. Outcomes of renal transplantation in patients with autosomal dominant polycystic kidney disease: a nationwide longitudinal study. Transpl Int 2011; 24: 582-587
5. Jouret F, Lhommel R, Beguin C, et al. Positron-emission computed tomography in cyst infection diagnosis in patients with autosomal dominant polycystic kidney disease. Clin J Am Soc Nephrol 2011; 6: 1644-1650
6. Telenti A, Torres VE, Gross JB Jr, Van Scoy RE, Brown ML, Hattery RR. Hepatic cyst infection in autosomal dominant polycystic kidney disease. Mayo Clin Proc 1990; 65: 933-942
7. Kanaan N, Goffin E, Pirson Y, Devuyst O, Hassoun Z. Carbohydrate Antigen 19-9 as a Diagnostic Marker for Hepatic Cyst Infection in Autosomal Dominant Polycystic Kidney Disease. Am J Kidney Dis 2010; 55: 916-922
8. Waanders E, van Keimpema L, Brouwer JT, et al. Carbohydrate antigen 19-9 is extremely elevated in polycystic liver disease. Liver Int 2009; 29: 1389-1395
9. Gupta S, Seith A, Dhiman RK, et al. CT of liver cysts in patients with autosomal dominant polycystic kidney disease. Acta Radiol 1999; 40: 444
10. Piccoli GB, Arena V, Consiglio V, et al.. Positron emission tomography in the diagnostic pathway for intracystic infection in ADPKD and "cystic" kidneys. a case series. BMC Nephrol 2011; 12: 48
11. Migali G, Annet L, Lonneux M, Devuyst O. Renal cyst infection in autosomal dominant polycystic kidney disease. Nephrol Dial Transplant 2008; 23: 404-405

12. Ichioka K, Saito R, Matsui Y, Terai A. Diffusion-weighted magnetic resonance imaging of infected renal cysts in a patient with polycystic kidney disease. *Urology* 2007; 70: 1219

13. Gilbert BR, Cerqueira MD, Eary JF, Simmons MC, Nabi HA, Nelp WB. Indium-111 white blood cell scan for infectious complications of polycystic renal disease. *J Nucl Med* 1985; 26: 1283-1286

14. Sebrechts C, Biberstein M, Klein JL, Witztum KF. Limitations of indium-111 leukocyte scanning in febrile renal transplant patients. *AJR* 1986; 146: 823-829

15. Mariani G, Bruselli L, Kuwert T, et al. A review on the clinical uses of SPECT/CT. *Eur J Nucl Med Mol Imaging* 2010; 37: 1959-1985

16. Keidar Z, Gurman-Balbir A, Gaitini D, Israel O. Fever of unknown origin: The role of 18F-FDG PET/CT. *J Nucl Med* 2008; 49: 1980-1985

17. Boellaard R, O'Doherty MJ, Weber WA, et al. FDG PET and PET/CT: EANM procedure guidelines for tumour PET imaging. *Eur J Nucl Med Mol Imaging* 2010; 37: 181-200

18. Bleeker-Rovers CP, de Sevaux RG, van Hamersvelt HW, Corstens FH, Oyen WJ. Diagnosis of renal and hepatic cyst infections by 18-F-fluorodeoxyglucose positron emission tomography in autosomal dominant polycystic kidney disease. *Am J Kidney Dis* 2003; 41: E18-E21

19. Bonsib SM. Renal cystic diseases and renal neoplasms: A mini-review. *Clin J Am Soc Nephrol* 2009 ; 4 : 1998-2007

20. Repko BM, Tulchinsky M. Increased F-18 FDG uptake in resolving atraumatic bilateral adrenal hemorrhage (hematoma) on PET/CT. *Clin Nucl Med* 2008; 33: 651-653