



**University of
Zurich**^{UZH}

**Zurich Open Repository and
Archive**

University of Zurich
University Library
Strickhofstrasse 39
CH-8057 Zurich
www.zora.uzh.ch

Year: 2013

Retroperitoneal teratoma with somatic malignant transformation: A papillary renal cell carcinoma in a testicular germ cell tumour metastasis following platinum-based chemotherapy

Zeh, Nina ; Wild, Peter J ; Bode, Peter K ; Kristiansen, Glen ; Moch, Holger ; Sulser, Tullio ;
Hermanns, Thomas

Abstract: **BACKGROUND:** Malignant transformation describes the phenomenon in which a somatic component of a germ cell teratoma undergoes malignant differentiation. A variety of different types of sarcoma and carcinoma, all non-germ cell, have been described as a result of malignant transformation. **CASE PRESENTATION:** A 33-year-old man presented with a left testicular mass and elevated tumour markers. Staging investigations revealed retroperitoneal lymphadenopathy with obstruction of the left ureter and distant metastases. Histopathology from the left radical orchiectomy showed a mixed germ cell tumour (Stage III, poor prognosis). The ureter was stented and four cycles of cisplatin, etoposide and bleomycin chemotherapy administered. After initial remission, the patient recurred four years later with a large retroperitoneal mass involving the renal vessels and the left ureter. Left retroperitoneal lymph node dissection with en-bloc resection of the left kidney was performed. Histopathology revealed a germ cell tumour metastasis consisting mainly of mature teratoma. Additionally, within the teratoma a papillary renal cell carcinoma was found. The diagnosis was supported by immunohistochemistry showing positivity for AMACR, CD10 and focal expression of RCC and CK7. There was no radiological or histopathological evidence of a primary renal cell cancer. **CONCLUSIONS:** To the best of our knowledge, malignant transformation into a papillary renal cell carcinoma has not been reported in a testicular germ cell tumour metastasis following platinum-based chemotherapy. This histological diagnosis might have implications for potential future therapies. In the case of disease recurrence, renal cell cancer as origin of the recurrent tumour has to be excluded because renal cell carcinoma metastases would not respond well to the classical germ cell tumour chemotherapy regimens.

DOI: <https://doi.org/10.1186/1471-2490-13-9>

Posted at the Zurich Open Repository and Archive, University of Zurich

ZORA URL: <https://doi.org/10.5167/uzh-75877>

Journal Article

Published Version



The following work is licensed under a Creative Commons: Attribution 2.0 Generic (CC BY 2.0) License.

Originally published at:

Zeh, Nina; Wild, Peter J; Bode, Peter K; Kristiansen, Glen; Moch, Holger; Sulser, Tullio; Hermanns, Thomas (2013). Retroperitoneal teratoma with somatic malignant transformation: A papillary renal cell

carcinoma in a testicular germ cell tumour metastasis following platinum-based chemotherapy. BMC Urology, 13:9.
DOI: <https://doi.org/10.1186/1471-2490-13-9>

CASE REPORT

Open Access

Retroperitoneal teratoma with somatic malignant transformation: A papillary renal cell carcinoma in a testicular germ cell tumour metastasis following platinum-based chemotherapy

Nina Zeh¹, Peter J Wild², Peter K Bode², Glen Kristiansen^{2,3}, Holger Moch², Tullio Sulser¹ and Thomas Hermanns^{1*}

Abstract

Background: Malignant transformation describes the phenomenon in which a somatic component of a germ cell teratoma undergoes malignant differentiation. A variety of different types of sarcoma and carcinoma, all non-germ cell, have been described as a result of malignant transformation.

Case presentation: A 33-year-old man presented with a left testicular mass and elevated tumour markers. Staging investigations revealed retroperitoneal lymphadenopathy with obstruction of the left ureter and distant metastases. Histopathology from the left radical orchiectomy showed a mixed germ cell tumour (Stage III, poor prognosis). The ureter was stented and four cycles of cisplatin, etoposide and bleomycin chemotherapy administered. After initial remission, the patient recurred four years later with a large retroperitoneal mass involving the renal vessels and the left ureter. Left retroperitoneal lymph node dissection with *en-bloc* resection of the left kidney was performed. Histopathology revealed a germ cell tumour metastasis consisting mainly of mature teratoma. Additionally, within the teratoma a papillary renal cell carcinoma was found. The diagnosis was supported by immunohistochemistry showing positivity for AMACR, CD10 and focal expression of RCC and CK7. There was no radiological or histopathological evidence of a primary renal cell cancer.

Conclusions: To the best of our knowledge, malignant transformation into a papillary renal cell carcinoma has not been reported in a testicular germ cell tumour metastasis following platinum-based chemotherapy. This histological diagnosis might have implications for potential future therapies. In the case of disease recurrence, renal cell cancer as origin of the recurrent tumour has to be excluded because renal cell carcinoma metastases would not respond well to the classical germ cell tumour chemotherapy regimens.

Keywords: Retroperitoneal teratoma, Malignant transformation, Germ cell tumour metastasis, Renal cell cancer

Background

Teratoma is a tumour of embryonic origin and belongs to the group of non-seminomatous germ cell tumours (GCT) [1]. Primarily, it occurs most often in the testis or ovary but may also appear in other body sites such as the central nervous system, mediastinum or retroperitoneum [2]. Non-seminomatous GCT can be pure teratoma but mixed forms with other non-seminomatous histologies occur more frequently. However, teratoma is often the

only component that remains histologically detectable in residual lesions after platinum-based chemotherapy for metastatic mixed non-seminomatous GCT.

Teratoma typically contains different types of tissue derived from all three germinal layers, the endoderm, mesoderm and ectoderm. It can be of cystic or solid appearance and depending on the degree of differentiation seen it is classified as mature or immature teratoma [1]. The immature form is characterised by somatic differentiated cells in an early 'embryonal' stage. A mature teratoma consists of fully differentiated somatic tissues such as cartilage, epidermis, nerve tissue, glands or even complex

* Correspondence: thomas.hermanns@usz.ch

¹Department of Urology, University Hospital Zürich, Zürich, Switzerland
Full list of author information is available at the end of the article

organs. Mature renal tissue has rarely been reported to be a part of mature teratoma [3].

Somatic malignant transformation (MT) refers to malignant de-differentiation of teratoma components [2]. It is a well-described phenomenon, characterized by differentiation of pluripotent teratoma cells into somatic tumour cells [2,4-7]. Usually MT occurs in adult patients with metastatic GCT disease and can arise either in the primary or metastatic site of the tumour [6]. Sarcoma is the most frequently described malignant histology but a variety of other tumour entities including enteric adenocarcinoma, primitive neuroectodermal tumour (PNET) and leukaemia have also been found [2,4-6]. To the best of our knowledge, MT into papillary renal cell cancer has never been reported in a testicular GCT metastasis following platinum-based chemotherapy.

Case presentation

A 33-year-old man presented with a left-sided, painless scrotal mass suspicious for testicular cancer. Scrotal ultrasound showed a 3 cm mass of heterogeneous echogenicity in the left testicle with irregular, poorly defined borders. Serum tumour markers were elevated with an alpha-fetoprotein (AFP) of 28135 µg/l, beta-human chorionic gonadotropin (β-HCG) of 19700 U/l and lactate dehydrogenase (LDH) of 4421 U/l. Staging thoraco-abdominal computed tomography (CT) showed bulky retroperitoneal lymphadenopathy, left hydronephrosis, metastases to both liver and lung, as well as mediastinal and supraclavicular lymphadenopathy.

The patient underwent left inguinal orchiectomy and routine biopsy of the contra-lateral testis in a secondary referral centre. A double-J stent was inserted into the left ureter.

Histo-pathological examination of the left testis revealed a mixed GCT consisting of two-thirds classical seminoma and one-third non-seminomatous tumour with embryonal carcinoma and yolk sac tumour components. In the adjacent parenchyma intra-tubular germ cell neoplasia was found. The right testis biopsy showed normal testicular tissue without intra-tubular germ cell neoplasia. The tumour stage was determined to be pT1 cN3 cM1b S3 (TNM; [7]) and clinical stage IIIC poor prognosis group (Lugano classification; [8]).

Subsequently, the patient was discharged to a community oncologist and treated with four cycles of cisplatin, etoposide and bleomycin chemotherapy. Five months after completing chemotherapy all serum tumour markers normalised. Regular follow-up thoraco-abdominal CTs showed residual retroperitoneal and supra-clavicular lymphadenopathy, along with sub-centimetre pulmonary and liver masses. As these post-chemotherapy lesions were small and did not show interval growth, surgical resection was not performed. Four and a half years after orchiectomy the patient was referred to our academic tertiary referral centre with a newly enlarging retroperitoneal mass. Fluorodeoxyglucose positron emission tomography (FDG-PET) had been performed at the community and this demonstrated a partially FDG-avid retroperitoneal mass infiltrating the left renal vessels, left ureter and abdominal aorta (Figure 1a-c). Tumour markers remained normal. The hepatic, pulmonary, mediastinal and supra-clavicular lesions were unchanged. Both kidneys appeared normal on abdominal CT and FDG-PET.

Left retroperitoneal lymphadenectomy with *en-bloc* resection of the left kidney and the infrarenal aorta was performed. An aorto-bi-iliacal graft was inserted.

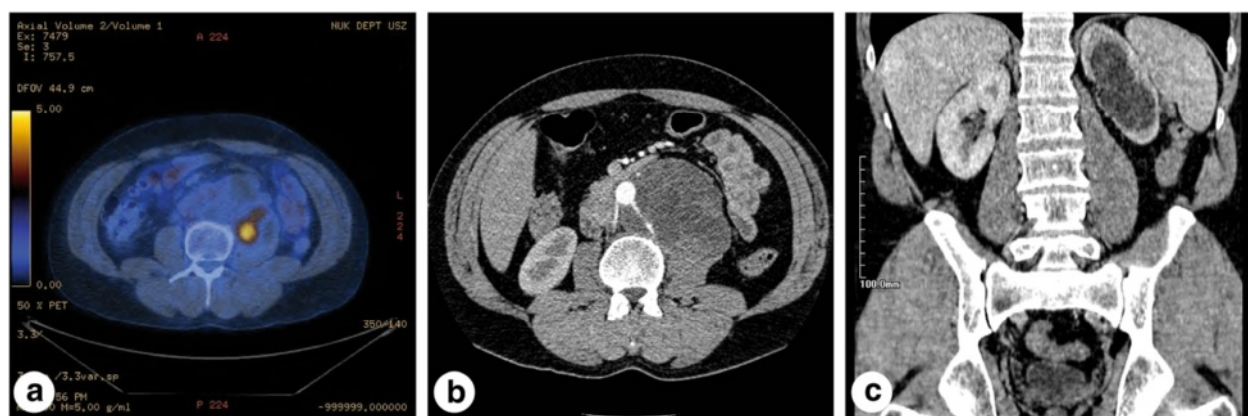

Figure 1 Pre-operative positron emission tomography showing a large retroperitoneal mass with a centrally located metabolic activity of 2.4 cm in diameter (a). Computed tomography (CT) with the large retroperitoneal mass and involvement of the renal vessels (b). A kidney tumour was detectable neither in the right nor in the left hydronephrotic kidney (c).

Histopathological findings

Histology of the *en-bloc* resected specimen revealed a retroperitoneal GCT metastasis with a maximum diameter of 12 cm. The metastasis consisted of mature cystic teratoma containing peripheral nerves, cartilage and respiratory, squamous and pigmented epithelium (Figure 2a and b).

Within the teratoma, a 2.5 cm lesion with the typical appearance of a papillary renal cell carcinoma was found. Areas of papillary and tubular histoarchitecture were seen (Figure 3a). The cell nuclei appeared to be pleomorphic containing fine-granular chromatin. The cytoplasm of these cells was eosinophilic (Figure 3b).

Immunohistochemistry showed strong positivity for alpha-methylacyl-CoA racemase (AMACR, Figure 3c), CD 10 (not shown), focal expression of renal cell carcinoma antigen (RCC; Figure 3d) and cytokeratin 7 (CK 7; not shown). Vimentin and AFP were negative (not shown). Histologically, no renal cell cancer was found in the removed left kidney.

Follow-up

No additional chemotherapy was administered after surgery. Currently, 2 years after retroperitoneal lymphadenectomy, the patient remains progression-free with stable disease showing no further tumour growth, metabolic PET-activity or tumour marker elevation.

Discussion

Somatic MT develops in 3-6% of chemotherapy-naïve patients with metastatic GCT containing teratomous components [4,9]. After platinum-based chemotherapy the incidence of MT increases up to 14% [4]. Histologically, various types of sarcoma and carcinoma have been identified in GCT with MT. The most commonly MTs reported are rhabdomyosarcoma, PNET and adenocarcinoma. Leiomyosarcoma, liposarcoma, chondrosarcoma, Non-Hodgkin's lymphoma and leukaemia are found less frequently [2,3,6]. Renal tumour differentiation is rare. Nephroblastoma (Wilms tumour) have been described [6] and there is a single report of MT into

papillary renal cell carcinoma in a primary retroperitoneal and chemotherapy-naïve GCT [10]. To the best of our knowledge, MT into papillary renal cell cancer within a testicular GCT metastasis following platinum-based chemotherapy has not been previously documented.

It is highly unlikely that the papillary renal cell cancer found was a metastasis originating from the kidneys. We believe the papillary renal cell carcinoma resulted from MT of the teratoma for several reasons. Firstly, the lesion was located within the teratoma. Secondly, both kidneys had normal appearance on multiple abdominal CTs and FDG-PET. Finally, there was no histological evidence of renal cell cancer in the left kidney that was removed *en bloc*. There was also no family history of papillary renal cell cancer. In cases with more clinical ambiguity, fluorescence in situ hybridisation (FISH) analysis for 12p amplification can be used to confirm the germ-cell origin of somatic-type tumours of uncertain histogenesis [11].

The characteristic morphology and the immunohistochemical profile confirmed the diagnosis of papillary renal cell cancer. Papillary renal cell cancer is differentiated from other subtypes of renal cell cancer by using CK7 and AMACR immunohistochemical markers [12]. Most papillary renal cell carcinomas are positive for CK7, whereas clear cell renal cell cancer shows either negative or only a focal or expression pattern [13]. A panel of immunohistochemical markers, including CD10, RCC, and vimentin, has been proposed for the identification of renal origin of a metastatic tumour [12,14]. Identification of the most common chromosomal aberrations in papillary renal cell cancer (trisomy of chromosome 7 and 17 as well as loss of Y chromosome [15]) were not necessary in our case due to convincing histological and immunohistochemical features.

The role of FDG-PET in evaluating residual masses after chemotherapy differs between seminomatous and non-seminomatous GCTs [16]. FDG-PET can discriminate between viable tumour and fibrosis or necrosis in post-chemotherapy residuals of seminomatous GCT [17,18]. Therefore, FDG-PET is recommended to decide

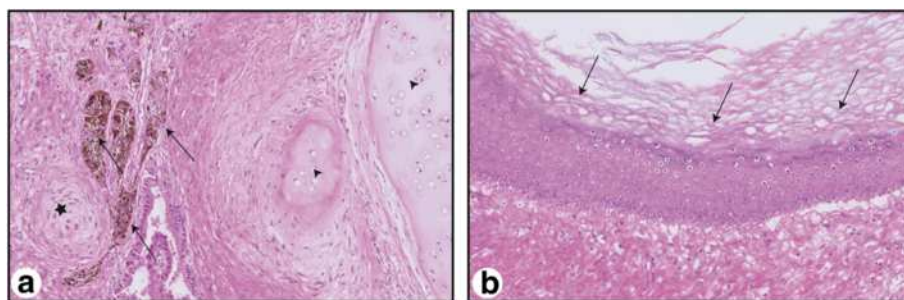

Figure 2 Hematoxylin and eosin (HE) staining of the mature teratoma containing pigmented epithelium (arrows a), cartilage (arrowhead a), peripheral nerves (asterisk a) as well as squamous epithelium (arrows b). Magnification: 100x.

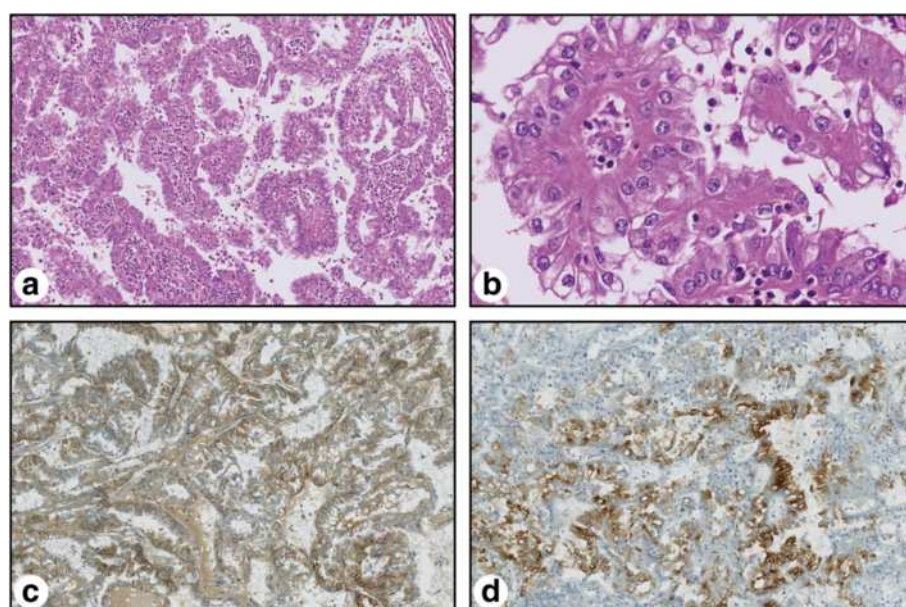

Figure 3 Overview (a) and detailed view (b) of the papillary renal cell carcinoma within the teratoma. The HE staining shows the typical papillary histoarchitecture with pleomorphic nuclei, fine-granular chromatin and eosinophilic cytoplasm (a, b). Immunohistochemistry (c, d) with positive immunoreactivity for alpha-methylacyl-CoA racemase (AMACR) (c) and focal positivity for renal cell carcinoma antigen (RCC) (d). Magnification: 100x (a,c,d), 400x (b).

whether surveillance or surgical therapy is the treatment of choice in patients with residuals > 3 cm [19]. However, in the setting of a non-seminoma post-chemotherapy mass FDG-PET is not recommended [19]. Although it can detect viable tumour in residual masses, it cannot discriminate mature teratoma from fibrosis or necrosis [20]. Therefore FDG-PET is not helpful to decide if surgical therapy is necessary or not in these patients.

In our case of non-seminomatous GCT, FDG-PET was performed contradictory to standard guidelines prior referral to our centre. Histo-pathological examination revealed that the FDG-avid lesion within the retroperitoneal teratoma represented the papillary renal cell cancer. It has been reported that FDG-PET may have a role in detecting metastasis of renal cancer. However this is usually in the setting of clear cell rather than papillary carcinoma [21].

Due to the wide spectrum and unpredictability of tumour types that occur in MT, the utility of FDG-PET in the setting of MT remains unknown and requires further investigation. Tissue diagnosis is still the gold standard in determining presence of viable malignancy and discriminating between GCT and other types of tumours.

The occurrence of MT is known to worsen the prognosis of GCT, particularly in metastatic disease [6,22-24]. One reason for this is that many of the tumours found after MT are highly aggressive (i.e. sarcoma, PNET) [25,26]. If MT remains undetected, a conventional platinum-based chemotherapy approach may fail in treating the new

tumour type developed. This may additionally delay diagnosis of MT and lead to worse outcome [27,28].

Complete surgical resection, if technically possible, should remain the gold standard of therapy as it will achieve the most reliable histopathologic diagnosis, and has been shown to improve the prognosis of patients with MT in metastatic GCT [2,3,6,27]. If MT is found, histological evaluation is mandatory for all synchronously or metachronously detected metastases. In advanced cases with documented spread of the transformed histologic subtype, systemic therapies targeted to the identified tumour type should be considered [6,9,27,29].

Conclusions

To the best of our knowledge, MT into papillary renal cell carcinoma has not been reported in the setting of metastatic testicular germ cell tumour following platinum-based chemotherapy. Our case highlights the importance of complete surgical resection and histological diagnosis of residual masses after chemotherapy of metastatic non-seminomatous GCTs to allow tailoring of potential subsequent therapies to the transformed tumour type.

Consent

Written informed consent was obtained from the patient for publication of this Case report and any accompanying images. A copy of the written consent is available for review by the Series Editor of this journal

Abbreviations

GCT: Germ cell tumour; MT: Malignant transformation; PNET: Primitive neuroectodermal tumour; AFP: Alpha-fetoprotein; β -HCG: Beta-human chorionic gonadotropin; LDH: Lactate dehydrogenase; CT: Computed tomography; FDG-PET: Fluorodeoxyglucose positron emission tomography; AMACR: Alpha-methylacyl-CoA racemase; RCC: Renal cell carcinoma antigen; CK7: Cytokeratin 7.

Competing interests

The authors declare that they have no competing interests.

Authors' contributions

NZ was responsible for acquisition of data, drafting of the manuscript and preparation of the figures. PJW and PKB were responsible for the histopathologic investigations and contributed to the pathological interpretation of data. GK and HM were responsible for the concept and interpretation of the pathological investigations and revised the manuscript for important intellectual content. TS operated the patient and also revised the manuscript for important intellectual content. TH was responsible for the concept, design, acquisition and interpretation of data and revision of the manuscript. All authors read and approved the final manuscript.

Acknowledgements

The authors thank Dr. Lih Ming Wong for his editorial assistance.

Author details

¹Department of Urology, University Hospital Zürich, Zürich, Switzerland.

²Institute of Surgical Pathology, University Hospital Zürich, Zürich, Switzerland.

³Institute of Pathology, University of Bonn, Bonn, Germany.

Received: 10 September 2012 Accepted: 8 February 2013

Published: 12 February 2013

References

- Eble JN, Sauter G, Epstein JI, Sesterhenn IA: *WHO histological classification of testis tumours, Pathology & Genetics, Tumours of the urinary system and male genital organs*. Lyon: IARC Press; 2004.
- Motzer RJ, Amsterdam A, Prieto V, Sheinfeld J, Murty VW, Mazumdar M, Bosl GJ, Chaganti RS, Reuter VE: **Teratoma with malignant transformation: diverse malignant histologies arising in men with germ cell tumors**. *J Urol* 1998, **159**:133–138.
- Jain D, Sharma MC, Sarkar C, Rishi A, Suri V, Garg A, Mahapatra AK: **Spinal teratoma with renal differentiation—a rare phenomenon: report of two patients**. *Clin Neurol Neurosurg* 2008, **110**:265–269.
- Comiter CV, Kibel AS, Richie JP, Nucci MR, Renshaw AA: **Prognostic features of teratomas with malignant transformation: a clinicopathological study of 21 cases**. *J Urol* 1998, **159**:859–863.
- Mohanty SK, Balani JP, Parwani AV: **Primitive neuroectodermal tumor arising in a testicular teratoma with retroperitoneal metastasis: report of an interesting case with review of literature**. *Urology* 2007, **70**(812):e817–e810.
- Necchi A, Colecchia M, Nicolai N, Piva L, Catanzaro M, Biasoni D, Torelli T, Stagni S, Paolini B, Milani A, Salvioni R: **Towards the definition of the best management and prognostic factors of teratoma with malignant transformation: a single-institution case series and new proposal**. *BJU Int* 2011, **107**:1088–1094.
- International Union Against Cancer (UICC): **TNM Classification of Malignant Tumours**. In. 7th edition Edited by Sobin LH, Gospodarowicz M, Wittekind C. Wiley: New York; 2009.
- International Germ Cell Cancer Collaborative Group: **International germ cell consensus classification: a prognostic factor-based staging system for metastatic germ cell cancers**. *J Clin Oncol* 1997, **15**:594–603.
- Korfel A, Fischer L, Foss HD, Koch HC, Thiel E: **Testicular germ cell tumor with rhabdomyosarcoma successfully treated by disease-adapted chemotherapy including high-dose chemotherapy: case report and review of the literature**. *Bone Marrow Transplant* 2001, **28**:787–789.
- Marusic Z, Zovak M, Hagenkord JM, Kash S, Koul MS, Sanger W, Gatalica Z, Kruslin B, Tomas D: **Papillary renal cell-like carcinoma in a retroperitoneal teratoma**. *Pathol Int* 2010, **60**:581–585.
- Kernik KM, Brunelli M, Ulbright TM, Eble JN, Martignoni G, Zhang S, Michael H, Cummings OW, Cheng L: **Fluorescence in situ hybridization analysis of**

- chromosome 12p in paraffin-embedded tissue is useful for establishing germ cell origin of metastatic tumors**. *Mod Pathol* 2004, **17**:1309–1313.
- Skinnider BF, Amin MB: **An immunohistochemical approach to the differential diagnosis of renal tumors**. *Semin Diagn Pathol* 2005, **22**:51–68.
- Mertz KD, Demichelis F, Sboner A, Hirsch MS, Dal Cin P, Struckmann K, Storz M, Scherrer S, Schmid DM, Strebel RT, et al: **Association of cytokeratin 7 and 19 expression with genomic stability and favorable prognosis in clear cell renal cell cancer**. *Int J Cancer* 2008, **123**:569–576.
- Ingold B, Wild PJ, Nocito A, Amin MB, Storz M, Heppner FL, Moch H: **Renal cell carcinoma marker reliably discriminates central nervous system haemangioblastoma from brain metastases of renal cell carcinoma**. *Histopathology* 2008, **52**:674–681.
- Dal Cin P: **Genetics in renal cell carcinoma**. *Curr Opin Urol* 2003, **13**:463–466.
- Rioja J, Rodriguez-Fraile M, Lima-Favaretto R, Rincon-Mayans A, Penuelas-Sanchez I, Zudaire-Bergera JJ, Parra RO: **Role of positron emission tomography in urological oncology**. *BJU Int* 2010, **106**:1578–1593.
- Becherer A, De Santis M, Karanikas G, Szabo M, Bokemeyer C, Dohmen BM, Pont J, Dudczak R, Ditttrich C, Kletter K: **FDG PET is superior to CT in the prediction of viable tumour in post-chemotherapy seminoma residuals**. *Eur J Radiol* 2005, **54**:284–288.
- De Santis M, Becherer A, Bokemeyer C, Stoiber F, Oechsle K, Sellner F, Lang A, Kletter K, Dohmen BM, Ditttrich C, Pont J: **2-18fluoro-deoxy-D-glucose positron emission tomography is a reliable predictor for viable tumor in postchemotherapy seminoma: an update of the prospective multicentric SEMPET trial**. *J Clin Oncol* 2004, **22**:1034–1039.
- Motzer RJ, Agarwal N, Beard C, Bolger GB, Boston B, Carducci MA, Choueiri TK, Figlin RA, Fishman M, Hancock SL, et al: **NCCN clinical practice guidelines in oncology: testicular cancer**. *J Natl Compr Canc Netw* 2009, **7**:672–693.
- De Santis M, Pont J: **The role of positron emission tomography in germ cell cancer**. *World J Urol* 2004, **22**:41–46.
- Sacco E, Pinto F, Totaro A, D'Addressi A, Racioppi M, Gulino G, Volpe A, Marangi F, D'Agostino D, Bassi P: **Imaging of renal cell carcinoma: state of the art and recent advances**. *Urol Int* 2011, **86**:125–139.
- Ahmed T, Bosl GJ, Hajdu SI: **Teratoma with malignant transformation in germ cell tumors in men**. *Cancer* 1985, **56**:860–863.
- Rebischung C, Cottu PH, Daban A, Terrier-Lacombe MJ, Theodore C, Bonvalot S, Vallancien G, Culine S: **Germ-cell tumours containing non germ-cell neoplasms: teratoma with malignant transformation**. *Urol Oncol* 2001, **6**:239–242. K F.
- Ulbright TM, Loehrer PJ, Roth LM, Einhorn LH, Williams SD, Clark SA: **The development of non-germ cell malignancies within germ cell tumors. A clinicopathologic study of 11 cases**. *Cancer* 1984, **54**:1824–1833.
- Ganjoo KN, Foster RS, Michael H, Donohue JP, Einhorn LH: **Germ cell tumor associated primitive neuroectodermal tumors**. *J Urol* 2001, **165**:1514–1516.
- Guo CC, Punar M, Contreras AL, Tu SM, Pisters L, Tamboli P, Czerniak B: **Testicular germ cell tumors with sarcomatous components: an analysis of 33 cases**. *Am J Surg Pathol* 2009, **33**:1173–1178.
- Donadio AC, Motzer RJ, Bajorin DF, Kantoff PW, Sheinfeld J, Houldsworth J, Chaganti RS, Bosl GJ: **Chemotherapy for teratoma with malignant transformation**. *J Clin Oncol* 2003, **21**:4285–4291.
- Spies PE, Pisters LL, Liu P, Pettaway CA, Kamat AM, Gomez JA, Tannir NM: **Malignant transformation of testicular teratoma: a chemoresistant phenotype**. *Urol Oncol* 2008, **26**:595–599.
- El Mesbahi O, Terrier-Lacombe MJ, Rebischung C, Theodore C, Vanel D, Fizazi K: **Chemotherapy in patients with teratoma with malignant transformation**. *Eur Urol* 2007, **51**:1306–1311.

doi:10.1186/1471-2490-13-9

Cite this article as: Zeh et al.: Retroperitoneal teratoma with somatic malignant transformation: A papillary renal cell carcinoma in a testicular germ cell tumour metastasis following platinum-based chemotherapy. *BMC Urology* 2013 **13**:9.