



Year: 2012

Cardiac outcomes in adults with supralvalvar aortic stenosis

Greutmann, Matthias ; Tobler, Daniel ; Sharma, Nakul Chander ; Vonder Muhll, Isabelle ; Mebus, Siegrun ; Kaemmerer, Harald ; Schuler, Pia K ; Deanfield, John E ; Beauchesne, Luc ; Salehian, Omid ; Hoffmann, Andreas ; Golovatyuk, Vasilisa ; Oechslin, Erwin N ; Silversides, Candice K

Abstract: AIMS: Supralvalvar aortic stenosis is a rare form of left ventricular outflow tract obstruction that is often progressive in childhood. Little data are available on outcomes in the adult population. Our aim was to define cardiac outcomes in adults with supralvalvar aortic stenosis. **METHODS AND RESULTS:** This is a multicentre retrospective study of cardiac outcomes in adults (18 years) with supralvalvar aortic stenosis. We examined: (i) adverse cardiac events (cardiovascular death, myocardial infarction, stroke, heart failure, sustained arrhythmias, and infective endocarditis) and (ii) the need for cardiac surgery in adulthood. One hundred and thirteen adults (median age at first visit 19 years; 55% with Williams-Beuren syndrome; 67% with surgical repair in childhood) were identified. Adults without Williams-Beuren syndrome had more severe supralvalvar aortic stenosis and more often associated left ventricular outflow tract obstructions ($P < 0.001$). In contrast, mitral valve regurgitation was more common in patients with Williams-Beuren syndrome. Eighty-five per cent of adults (96/113) had serial follow-up information (median follow-up 6.0 years). Of these patients, 13% (12/96) had an adverse cardiac event and 13% (12/96) had cardiac operations (7 valve repair or replacements, 4 supralvalvar aortic stenosis repairs, 1 other). Cardiac surgery was more common in adults without Williams-Beuren syndrome ($P = 0.007$). Progression of supralvalvar aortic stenosis during adulthood was rare. **CONCLUSION:** Adults with supralvalvar aortic stenosis remain at risk for cardiac complications and reoperations, while progression of supralvalvar aortic stenosis in adulthood is rare. Valve surgery is the most common indication for cardiac surgery in adulthood.

DOI: <https://doi.org/10.1093/eurheartj/ehs206>

Posted at the Zurich Open Repository and Archive, University of Zurich

ZORA URL: <https://doi.org/10.5167/uzh-75976>

Journal Article

Published Version

Originally published at:

Greutmann, Matthias; Tobler, Daniel; Sharma, Nakul Chander; Vonder Muhll, Isabelle; Mebus, Siegrun; Kaemmerer, Harald; Schuler, Pia K; Deanfield, John E; Beauchesne, Luc; Salehian, Omid; Hoffmann, Andreas; Golovatyuk, Vasilisa; Oechslin, Erwin N; Silversides, Candice K (2012). Cardiac outcomes in adults with supralvalvar aortic stenosis. *European Heart Journal*, 33(19):2442-2450.

DOI: <https://doi.org/10.1093/eurheartj/ehs206>

Cardiac outcomes in adults with supralvalvar aortic stenosis

Matthias Greutmann^{1,2*†}, Daniel Tobler^{2,3†}, Nakul Chander Sharma⁴, Isabelle Vonder Muhll⁴, Siegrun Mebus⁵, Harald Kaemmerer⁵, Pia K. Schuler⁶, John E. Deanfield⁹, Luc Beauchesne⁷, Omid Salehian⁸, Andreas Hoffmann³, Vasilisa Golovatyuk¹, Erwin N. Oechslin², and Candice K. Silversides²

¹Adult Congenital Heart Disease Program, University Hospital Zurich, Zurich, Switzerland; ²Toronto Congenital Cardiac Center for Adults, Peter Munk Cardiac Centre/Toronto General Hospital, University of Toronto, Toronto, Canada; ³Adult Congenital Heart Disease Clinic, University Hospital, Basel, Switzerland; ⁴Northern Alberta Adult Congenital Heart Clinic, University of Alberta Hospital, Edmonton, Canada; ⁵Department of Pediatric Cardiology and Congenital Heart Disease, Deutsches Herzzentrum München, Technische Universität München, Munich, Germany; ⁶Grown Up Congenital Heart Disease Unit, The Heart Hospital, London, UK; ⁷Ottawa Heart Institute Adult Congenital Heart Disease Clinic, University of Ottawa, Ottawa, Canada; ⁸McMaster University Adult Congenital Cardiac Clinic, McMaster University, Hamilton, Canada; and ⁹National Centre for Cardiovascular Disease Prevention and Outcomes, Institute of Cardiovascular Sciences, University College London, UK

Received 29 February 2012; revised 24 May 2012; accepted 19 June 2012; online publish-ahead-of-print 19 July 2012

This paper was guest edited by Prof. Helmut Baumgartner, University Hospital Muenster, Muenster, Germany

Aims

Supralvalvar aortic stenosis is a rare form of left ventricular outflow tract obstruction that is often progressive in childhood. Little data are available on outcomes in the adult population. Our aim was to define cardiac outcomes in adults with supralvalvar aortic stenosis.

Methods and results

This is a multicentre retrospective study of cardiac outcomes in adults (≥ 18 years) with supralvalvar aortic stenosis. We examined: (i) adverse cardiac events (cardiovascular death, myocardial infarction, stroke, heart failure, sustained arrhythmias, and infective endocarditis) and (ii) the need for cardiac surgery in adulthood. One hundred and thirteen adults (median age at first visit 19 years; 55% with Williams–Beuren syndrome; 67% with surgical repair in childhood) were identified. Adults without Williams–Beuren syndrome had more severe supralvalvar aortic stenosis and more often associated left ventricular outflow tract obstructions ($P < 0.001$). In contrast, mitral valve regurgitation was more common in patients with Williams–Beuren syndrome. Eighty-five per cent of adults (96/113) had serial follow-up information (median follow-up 6.0 years). Of these patients, 13% (12/96) had an adverse cardiac event and 13% (12/96) had cardiac operations (7 valve repair or replacements, 4 supralvalvar aortic stenosis repairs, 1 other). Cardiac surgery was more common in adults without Williams–Beuren syndrome ($P = 0.007$). Progression of supralvalvar aortic stenosis during adulthood was rare.

Conclusion

Adults with supralvalvar aortic stenosis remain at risk for cardiac complications and reoperations, while progression of supralvalvar aortic stenosis in adulthood is rare. Valve surgery is the most common indication for cardiac surgery in adulthood.

Keywords

Congenital heart disease • Supralvalvar aortic stenosis • Williams–Beuren syndrome

Introduction

Supralvalvar aortic stenosis is a rare form of left ventricular outflow tract obstruction. While it may be associated with the Williams–Beuren syndrome,¹ it can also occur as familial disease without features of Williams–Beuren syndrome, in conjunction with other

forms of obstructive left ventricular outflow tract lesions or as an isolated lesion. The supralvalvar lesion may involve the entire aortic root, the coronary arteries, and/or the aortic valve^{2,3} and in children it is felt to be a progressive disease,^{4–6} perhaps related to an inadequate growth of the supralvalvar aortic root and the sinotubular junction.⁴ Children with supralvalvar aortic

* Corresponding author. Tel: +41 44 255 3883, Fax: +41 44 255 8701, Email: matthias.greutmann@usz.ch

† These authors contributed equally to the study design, data interpretation, and manuscript preparation.

Published on behalf of the European Society of Cardiology. All rights reserved. © The Author 2012. For permissions please email: journals.permissions@oup.com

stenosis often have early intervention as the supralvalvar stenosis is known to be progressive.^{7–11} The clinical course beyond childhood, in the operated and unoperated adult, is not well studied.^{8,11,12} Therefore, the aim of this study was to examine late cardiovascular events in adults with supralvalvar aortic stenosis and to identify features associated with increased risk for late cardiovascular complications. The secondary objective was to investigate progression of the supralvalvar obstruction during adulthood.

Methods

Study design and study cohort

This was a multicentre retrospective study of unoperated and repaired adults (≥ 18 years of age) with a diagnosis of supralvalvar aortic stenosis. Adults with an outpatient visit at one of the participating tertiary adult congenital cardiac clinics were included. The following centres participated in the study: Toronto Congenital Cardiac Center for Adults, University Health Network, University of Toronto, Toronto, Canada; Northern Alberta Adult Congenital Heart Clinic, University of Alberta Hospital, Edmonton, Canada; McMaster University Adult Congenital Cardiac Clinic, McMaster University, Hamilton, Canada; Ottawa Heart Institute Adult Congenital Heart Disease Clinic, University of Ottawa, Canada; German Heart Centre Munich, Technical University Munich, Congenital Heart Disease Clinic, Munich, Germany; Grown Up Congenital Heart Disease Unit, The Heart Hospital, London, UK; Adult Congenital Heart Disease Clinic, University Hospital, Basel, Switzerland and Adult Congenital Heart Disease Program, University Hospital, Zurich, Switzerland. The study was approved by the institutional ethics boards.

The diagnosis of supralvalvar aortic stenosis was documented by cardiac catheterization, echocardiography, or magnetic resonance imaging. Supralvalvar aortic stenosis was classified as localized when it was limited to the sinotubular junction and the proximal ascending aorta. It was classified as diffuse when the narrowing was less circumscript and also involved the ascending aorta beyond the proximal portion extending to the aortic arch or the descending aorta. Classification was left to the discretion of the treating physician. Patients were excluded if an echocardiogram was not available as part of their initial assessment.

Outcomes of interest

When available, serial clinical and echocardiographic data after the initial presentation to the adult clinic were collected. The primary outcomes of interest were: (i) adverse cardiovascular events in adulthood and (ii) the need for cardiac surgery in adulthood. Adverse cardiovascular events were defined as cardiovascular death (specified as sudden or not sudden), sustained (>30 s) supraventricular or ventricular arrhythmias, acute coronary syndromes, cerebrovascular events, new onset heart failure, or infective endocarditis. Secondary outcomes included: (i) postoperative complications related to prior surgery of supralvalvar stenosis including aneurysms or pseudoaneurysms at the site of previous patch repair, (ii) echocardiographic evidence of recurrent stenosis at the supralvalvar level and (iii) progression of supralvalvar aortic stenosis in adulthood.

Data collection

Baseline clinical, electrocardiographic, and echocardiographic data were obtained by chart review. Baseline clinical variables at the first clinic visit included: age at first visit, gender, diagnosis of Williams–Beuren syndrome, details pertaining to other congenital cardiac

lesions specifically those associated with left ventricular outflow tract obstruction, type of supralvalvar aortic stenosis at diagnosis, history of systemic arterial hypertension, New York Heart Association functional class, medical therapy, and surgical and non-surgical interventions in childhood. Electrocardiographic characteristics included type of rhythm, the presence of bundle branch block, and QRS duration.

Echocardiographic variables included the supralvalvar aortic gradients, presence and severity of other left ventricular outflow tract lesions, nature and severity of concomitant valvular lesions, right ventricular outflow tract obstruction, and left ventricular systolic function. Residual supralvalvar aortic stenosis was defined as a peak systolic velocity >2 m/s (peak systolic gradient of >16 mmHg) at the sinotubular junction of the ascending aorta. Significant mitral valve disease was defined as moderate or severe regurgitation and/or stenosis (mean diastolic gradient of >5 mmHg). Significant aortic valve disease was defined as moderate or severe aortic regurgitation and/or stenosis (peak systolic velocity >3 m/s).¹³ To examine echocardiographic progression of the supralvalvar stenosis, we examined the supralvalvar gradient at three time points (when available); the last visit in childhood, the first visit in adulthood, and the last visit in adulthood. Progression of supralvalvar stenosis was defined as an increase in the peak systolic pressure gradient at the sinotubular junction of the ascending aorta of >10 mmHg during the serial echocardiograms in adulthood.

Statistical analysis

The statistical analysis was performed using SPSS Version 18 (SPSS, Inc., Chicago, IL, USA). Continuous variables are reported as either mean \pm SD or median or inter-quartile range (IQR) (25 and 75th percentiles) as appropriate. Kaplan–Meier plots were used to depict survival free from adverse cardiovascular events and cardiac surgery in adulthood and stratified according to the absence or presence of Williams–Beuren syndrome. A Cox proportional hazard model was used to identify determinants of adverse cardiac outcomes and the need for cardiac surgery in adulthood. Significance of changes in peak supralvalvar systolic gradients between the first clinic visit in adulthood and the last clinic visit were determined using the Wilcoxon signed-rank test. A *P*-value of <0.05 (two-sided) was considered to be significant.

Results

Baseline characteristics

A total of 113 patients with supralvalvar aortic stenosis were identified. Sixty-two patients (55%) with supralvalvar aortic stenosis had the Williams–Beuren syndrome. Other baseline characteristics are presented in *Tables 1* and *2*. Patients without Williams–Beuren syndrome more commonly had other left-sided outflow tract obstructive lesions [22/51 (43%) vs. 2/62 (3%), $P < 0.0001$] including aortic valve stenosis (14 patients), subvalvar aortic stenosis (6 patients), and coarctation of the aorta (12 patients). Only two patients (2%), both without Williams–Beuren syndrome, had a parachute mitral valve (Shone's complex, defined as the presence of multiple levels of left ventricular outflow tract obstruction and left ventricular inflow obstruction). Seventy-six patients (67%) had undergone surgical repair of supralvalvar aortic stenosis in childhood. The median age at operation was 7.1 years (IQR: 1.4–11.2). Of those 37 patients who had no operation for supralvalvar aortic stenosis in childhood, 32 (87%) had Williams–Beuren syndrome. Those who underwent surgical repair of supralvalvar aortic stenosis in childhood were more likely to have other left

Table 1 Clinical baseline characteristics of study patients

Characteristics	(n = 113), n (%)
Demographics	
Males	77 (68)
Age at first visit in adulthood (years)	19.2 (IQR: 18.5–21.3)
Williams–Beuren syndrome	62 (55)
Cardiac anatomy	
Diffuse form of supralvalvar aortic stenosis	16 (14)
Involvement of coronary arteries	4 (4)
Documented renal artery stenosis	8 (7)
Documented involvement of aortic branches other than renal arteries	4 (4)
Involvement of other levels of left ventricular outflow tract obstruction	24 (21)
Shone's complex	2 (2)
Surgical history	
Surgical repair of supralvalvar aortic stenosis in childhood	76 (67)
Age at repair (years)	7.5 (IQR: 1.7–11.4)
Additional procedures at the time of repair	30 (27)
More than one cardiac surgery during childhood	38 (34)
Reoperation for supralvalvar aortic stenosis in childhood	11 (10)
Reoperation for other cardiac lesions in childhood	19 (17)
Clinical findings at first visit in adulthood	
Arterial hypertension	29 (26)
New York Heart Association functional class ≥ 2	9 (8)
Cardiac medications	36 (33)
Beta-blockers	12 (11)
Calcium channel blocker	6 (5)
Angiotensin-converting enzyme (ACE) inhibitors	17 (15)
Angiotensin II receptor antagonists	1 (1)
Diuretics	6 (5)

ventricular outflow tract obstructions (29 vs. 5%, $P = 0.004$), were more likely to have moderate or severe aortic valve regurgitation at the first visit in adulthood (15 vs. 0%, $P = 0.015$) and were less likely to have residual supralvalvar aortic stenosis at the first visit in adulthood (36 vs. 65%, $P = 0.003$). A right bundle branch block at the first visit in adulthood was more common in patients with surgery for supralvalvar aortic stenosis in childhood (15 vs. 3%, $P = 0.057$).

Adults with Williams–Beuren syndrome were less likely to have additional left ventricular outflow tract obstruction (5 vs. 41%, $P < 0.001$). Those without the diagnosis of Williams–Beuren syndrome appeared to have more severe forms of supralvalvar aortic stenosis and more complex left-sided outflow tract disease. In childhood,

Table 2 Electrocardiographic and echocardiographic baseline characteristics at the first clinic visit in adulthood

Characteristics	(n = 113*), n (%)
Electrocardiography at first visit in adulthood	
Sinus rhythm at presentation in adulthood	111 (98)
Complete left bundle branch block	4 (4)
Complete right bundle branch block	12 (11)
Echocardiography at first visit in adulthood	
Native or residual supralvalvar aortic stenosis (peak gradient ≥ 16 mmHg)	51 (45)
Peak systolic gradient across supralvalvar aortic stenosis	27 (IQR: 20–45)
Supralvalvar aortic stenosis with peak gradient ≥ 50 mmHg	7 (6)
Aortic valve disease	
Bicuspid aortic valve	17 (15)
Aortic stenosis with peak systolic velocity > 3 m/s	11 (10)
More than mild aortic regurgitation	11 (10)
Subvalvar aortic stenosis	2 (2)
Coarctation of the aorta with peak systolic gradient ≥ 20 mmHg	12 (11)
Mitral valve disease	
Any mitral valve disease	18 (16)
Mitral valve prolapse	14 (12)
Mitral stenosis (mean gradient ≥ 5 mmHg)	3 (3)
More than mild mitral regurgitation	4 (4)
Right ventricular outflow tract obstruction	3 (3)
Left ventricular ejection fraction (%)*	64 ± 7
Left ventricular fractional shortening (%)	39 ± 8
Left ventricular muscle mass, indexed to body surface area (g/m ²)	93 ± 32

The left ventricular ejection fraction was reported to be normal in 110 patients (97%), numeric values were available in 72 patients (64%). Measurements of left ventricular fractional shortening were available in 93/113 patients (82%). Measurements of the left ventricular muscle mass index were available in 83/113 patients (73%).

they more commonly had undergone surgical repair of supralvalvar aortic stenosis (90 vs. 48%, $P < 0.001$) and more often had undergone multiple surgical procedures (57 vs. 15%, $P < 0.0001$). At the first assessment in the adult clinic, they were more likely to have aortic valve stenosis or regurgitation (33 vs. 3%, $P < 0.0001$) and more commonly had a complete right bundle branch block on their electrocardiogram (18 vs. 5%, $P = 0.028$). Presentation with a right bundle branch block on the electrocardiogram was more common in patients who had multiple cardiac operations in childhood (26 vs. 3%, $P < 0.0001$).

In contrast, mitral valve regurgitation was more common in adults with Williams–Beuren syndrome. Moderate or severe mitral valve regurgitation at the first assessment in the adult clinic was present in four patients (4%); all of whom had

Williams–Beuren syndrome. Significant mitral stenosis at the first presentation in the adult clinic was present in three patients. One of the adults with significant mitral stenosis had Williams–Beuren syndrome and mitral valve repair at the age of 17. The other two patients were non-syndromic and had dysplastic mitral valves. Three patients had mild right ventricular outflow tract obstruction (peak gradients of 33, 35, and 40 mmHg, respectively).

Adverse cardiovascular events in adults

Serial clinical follow-up information was available in 85% (96/113) of patients. Of those 17 patients who had only one clinic visit in adulthood, all had been seen for the first time in the adult clinic within the last 3 years and were scheduled for regular follow-up visits in the future. Sixteen patients had just transitioned from paediatric care and were <20 years old at the first visit in adulthood. Baseline characteristics of patients with clinical follow-up did not differ from patients without follow up.

The median follow-up duration was 6.0 years (IQR: 2.1–11.4, range 0.1–30.0) after the initial clinic presentation. The median age at the last follow-up was 27.3 years (range 18.2–57.9). For those patients who had surgical resection of supralvalar aortic

stenosis in childhood, the mean follow-up interval after surgery was 20.7 ± 8.4 years (maximum 42 years).

During the follow-up period, 12 patients (13%) experienced a total of 20 cardiovascular complications (Table 3). The two deaths were associated with heart failure in the setting of severe mitral regurgitation. Kaplan–Meier survival curves for late adverse cardiovascular events and reoperation are shown in Figure 1.

At the first clinic visit in adulthood, patients with cardiovascular complications had a higher left ventricular mass (124 ± 27 vs. 90 ± 31 g/m², $P = 0.003$) and lower left ventricular fractional shortening (30 ± 8 vs. $40 \pm 8\%$, $P = 0.001$) compared with those without complications, while left ventricular ejection fraction was not significantly different (61 ± 4 vs. $63 \pm 7\%$, $P = 0.42$).

For patients with new onset heart failure during the follow-up compared with those without, baseline left ventricular ejection fraction was not different (59 ± 3 vs. $63 \pm 7\%$, $P = 0.20$). Of the seven patients who developed clinical heart failure, three had moderate to severe mitral regurgitation, one had severe tricuspid regurgitation, one had severe aortic regurgitation, and one had severe supralvalar aortic stenosis. Three patients had an abnormal left ventricular ejection fraction, including one patient requiring support by a left ventricular assist device. In all patients with

Table 3 Cardiovascular outcomes during adulthood in patients with supralvalar aortic stenosis

	<i>n</i> = 96	Comments
Adverse cardiovascular events		
Any adverse cardiovascular event	20	Median age 28 years (range 19–51)
Cardiovascular death	2	Both deaths were secondary to heart failure
Arrhythmias	8	
Atrial flutter or atrial fibrillation	7	Two patients had paroxysmal atrial flutter/fibrillation in combination with sustained ventricular tachycardia
Sustained ventricular tachycardia	3	One patient had an aborted sudden cardiac death
New onset heart failure	7	
Ischaemic stroke	1	
Endocarditis	2	Two patients had aortic valve endocarditis
Cardiac surgery		
Any cardiac surgery	12	Median age 23 years (range 19–52)
Procedures for supralvalar aortic stenosis		
Intervention for restenosis after childhood surgery ^a	3	
Intervention for newly diagnosed severe supralvalar aortic stenosis	1	
Aortic valve procedures		
Prosthetic aortic valve replacement	2	
Konno procedure	1	
Bentall operation	1	
Combined aortic and mitral valve procedures		
Aortic valve and mitral valve replacement	1	
Procedures for right sided heart valves		
Tricuspid valve repair	1	
Percutaneous pulmonary valve replacement	1	
Other procedures		
Implantation of left ventricular assist device	1	

^aIncluding one patient who underwent percutaneous stenting of supralvalar aortic stenosis. Cardiovascular events and operations are not mutually exclusive.

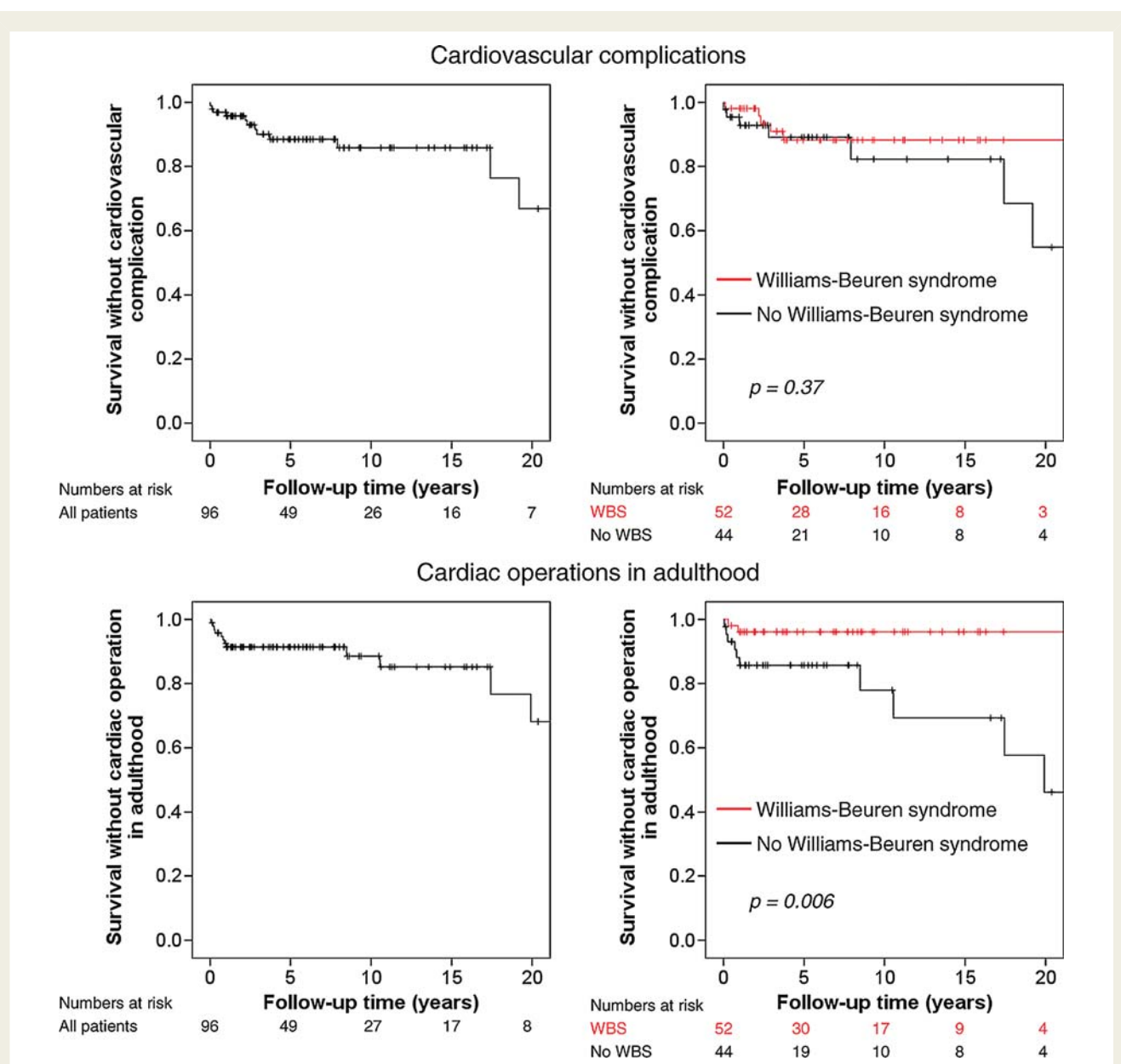

Figure 1 Survival free of cardiovascular complication and reoperation. Kaplan–Meier plots demonstrating survival free of cardiovascular complications and reoperation during the follow-up in adults stratified according in those with and without Williams–Beuren syndrome.

abnormal left ventricular ejection fraction, the coronary arteries were documented to be normal by angiography. Determinants of adverse cardiovascular events in adulthood are shown in Table 4.

Patients without Williams–Beuren syndrome who experienced an adverse cardiovascular event more often had additional levels of left ventricular outflow tract obstructions compared with those without an event but this did not reach statistical significance (20 vs. 0%, $P = 0.083$). The rate of reoperations was not different in patients without Williams–Beuren syndrome with or without additional levels of left ventricular outflow tract obstruction (20 vs. 19%, $P = 1.0$). Surgical repair of supralvalvar aortic stenosis in childhood was not associated with cardiovascular complications during the follow-up in adulthood (HR: 5.5, 95% CI: 0.7–42.9, $P = 0.10$).

During the follow-up six patients (6%) newly developed echocardiographic evidence of moderate or severe mitral regurgitation; 4/6 (67%) fulfilled diagnostic criteria for mitral valve prolapse. All of the patients with progressive mitral regurgitation had Williams–Beuren syndrome. This accounts for 12% of all patients with Williams–Beuren syndrome for which follow-up data were available. Two of these patients developed atrial fibrillation and one patient later died from heart failure.

Cardiac surgery in adults

Twelve patients (13%) underwent cardiac surgery during the follow-up period (Table 3). Of the 12 reoperations, 6 (50%) were related to aortic valve disease, including 1 patient with

Table 4 Determinants of adverse cardiovascular events during adulthood in patients with supralvalvar aortic stenosis

	Hazard ratio	95% Confidence interval	P-value
Anatomic variables			
Diffuse form of supralvalvar aortic stenosis	7.9	2.3–27.6	0.001
Involvement of aortic branches other than renal arteries	3.1	0.9–11.5	0.089
Clinical variables			
No diagnosis of Williams–Beuren syndrome	1.7	0.5–5.4	0.373
Reoperation for supralvalvar aortic stenosis in childhood	3.9	1.0–15.0	0.051
Multiple cardiac operations in childhood	6.1	1.6–22.6	0.007
NYHA functional class ≥ 2	9.5	2.5–35.5	0.001
Beta-blocker	4.0	1.0–15.7	0.044
ACE inhibitor	4.2	1.2–14.9	0.027
Electrocardiographic variables			
Right bundle branch block	7.3	2.0–25.8	0.002
Echocardiographic variables			
Any residual supralvalvar aortic stenosis at first clinic visit in adulthood	1.3	0.4–4.5	0.643
Peak systolic gradient of supralvalvar aortic stenosis >50 mmHg	1.2	0.2–9.7	0.842
Any haemodynamically significant mitral valve disease ^a	7.8	1.6–37.4	0.011
More than mild mitral regurgitation	7.8	1.0–62.8	0.053
Mitral stenosis	6.2	0.8–49.7	0.086
Left ventricular fractional shortening	0.872	0.802–0.948	0.001
Left ventricular ejection fraction	0.956	0.844–1.082	0.48
Left ventricular muscle mass index	1.028	1.010–1.046	0.002

^aMore than mild mitral regurgitation or mitral stenosis with mean diastolic pressure gradient >5 mmHg.

percutaneous pulmonary valve replacement after previous Ross procedure for aortic valve stenosis. Only two patients with reoperations had Williams–Beuren syndrome. Both underwent surgical repair of supralvalvar aortic stenosis (one native stenosis and one re-stenosis after surgical repair in childhood).

At their first clinic visit in the adult clinic, 51 patients (45%) had unrepaired or recurrent supralvalvar aortic stenosis, including 7 patients with a peak systolic gradient ≥ 50 mmHg. Four of the seven patients with significant gradients (≥ 50 mmHg) at the first visit to the adult clinic underwent cardiac repair soon after presentation, while the other three patients with significant supralvalvar aortic stenosis gradients are still under observation. Patients with cardiac surgery in adulthood had a higher left ventricular mass at the first clinic visit in adulthood compared with those without (117 ± 35 vs. 91 ± 31 g/m², $P = 0.019$), but left ventricular ejection fractions were not significantly different (65 ± 11 vs. $63 \pm 6\%$, $P = 0.43$). Determinants of the need for cardiac surgery in adulthood are shown in Table 5. In contrast to determinants for adverse cardiovascular events, neither mitral valve disease at the first clinic visit ($P = 0.739$) nor reoperation for supralvalvar aortic stenosis in childhood ($P = 1.000$) was associated with cardiovascular surgery during the follow-up in adulthood. As for cardiovascular complications, the left ventricular mass was a determinant for reoperations, but not fractional left ventricular shortening or left ventricular ejection fraction. Surgical repair of supralvalvar aortic stenosis in childhood was not a significant determinant of cardiac

operations during the follow-up in adulthood (HR: 5.2, 95% CI: 0.7–40.2, $P = 0.12$).

Other postoperative complications related to prior surgery of supralvalvar stenosis

There were no adults with pseudoaneurysms or aneurysms at the site of previous patch repair. At their first clinic visit in the adult clinic, three patients had an enlarged aortic root (maximum 4.5 cm) and one patient had a dilated proximal ascending aorta (4.7 cm) after a Ross operation. During the follow-up, three additional patients developed dilatation of the proximal ascending aorta (maximum diameter 4.6 cm); two in the setting of a bicuspid aortic valve.

Progression of supralvalvar aortic stenosis

Of 51 patients with supralvalvar aortic stenosis (native stenosis or re-stenosis) at the first clinic visit in the adult clinic, 4 underwent surgical repair shortly after presentation. Of the remaining 47 patients, serial echocardiograms were available in 75% of the patients ($n = 35$). Figure 2 shows the serial supralvalvar gradients over time. On average, the supralvalvar gradients changed little during the follow-up [median gradient at the first clinic visit in adulthood 28 mmHg (IQR: 21–47) vs. the median gradient at the last follow-up in the adult clinic 24 mmHg (IQR: 16–40),

Table 5 Determinants of cardiac surgery during adulthood in patients with supravalar aortic stenosis

	Hazards ratio	95% Confidence interval	P-value
Anatomic variables			
Diffuse form of supravalar aortic stenosis	3.5	0.9–13.5	0.075
Clinical variables			
No diagnosis of Williams–Beuren syndrome	6.4	1.4–29.6	0.017
Reoperation for supravalar aortic stenosis in childhood	1.0	0.1–7.7	1.0
Multiple cardiac operations in childhood	3.8	1.1–12.5	0.030
NYHA functional class ≥2	6.3	1.6–25.7	0.010
Electrocardiographic variables			
Right bundle branch block	5.1	1.5–16.9	0.008
Echocardiographic variables			
Peak systolic gradient of supravalar aortic stenosis >50 mmHg	5.2	1.4–19.8	0.015
More than mild aortic regurgitation	3.2	0.9–11.0	0.070
Any haemodynamically significant aortic valve disease ^a	2.8	0.8–9.1	0.097
Any significant mitral valve disease at first visit in adulthood	0.7	0.1–5.6	0.739
Left ventricular fractional shortening	0.956	0.881–1.036	0.269
Left ventricular ejection fraction	1.068	0.971–1.175	0.174
Left ventricular muscle mass index	1.019	1.003–1.035	0.018

^aAortic stenosis with peak systolic velocity > 3 m/s and/or more than mild aortic regurgitation.

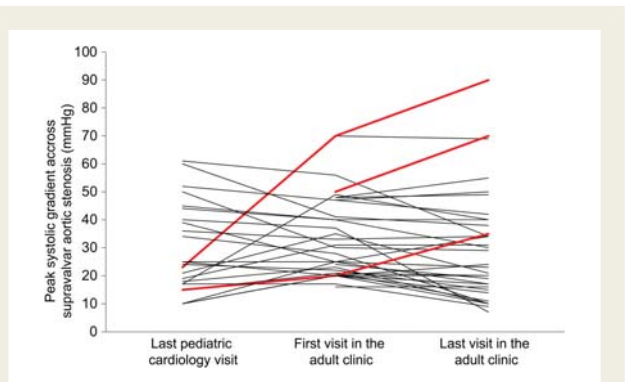

Figure 2 Serial peak systolic gradients at the supravalar aortic level. Systolic peak gradients at the supravalar aortic level at the last paediatric cardiology visit, first visit in the adult clinic, and last visit in the adult clinic: each line represents an individual patient with residual stenosis at the first clinic visit in the adult clinic. Red lines mark the three patients with an increase in systolic gradients >10 mmHg during the follow-up in adulthood.

$P = 0.046$]. Of those patients without residual supravalar aortic stenosis at the first clinic visit in the adult clinic, none had a significant increase in peak supravalar gradients on a serial echocardiographic follow-up. As illustrated in Figure 2, three patients (9%) had serial increases in the peak supravalar systolic gradient (increase from 20 to 35 mmHg, 50 to 70 mmHg and from 70 to 90 mmHg) over a follow-up period of 2.5, 13.7, and 7.0 years. All three patients remained asymptomatic and none experienced cardiovascular complications. The patient with a peak systolic

gradient of 90 mmHg at the last clinic visit declined surgical repair. The patient with an increase in the peak pressure gradient from 50 to 70 mmHg over a follow-up period of 13.7 years had serial cardiac magnetic resonance imaging at the last follow-up and 12 years earlier with morphologically unchanged findings and a minimal supravalar aortic diameter of 15 mmHg. No additional imaging was available in the two other patients.

Discussion

Patients with supravalar aortic stenosis presenting to adult congenital cardiac clinics represent a heterogeneous population. Although supravalar aortic stenosis can be associated with Williams–Beuren syndrome, almost half of all adults in our series had either an isolated form of supravalar aortic stenosis or supravalar aortic stenosis in conjunction with other left ventricular outflow tract obstructive lesions. The associated valvular cardiac lesions are common and are important determinants of long-term outcomes in the adult.

Adverse cardiovascular events

Adverse cardiovascular events occurred in >1/10 young adults (median age 28 years) with supravalar aortic stenosis, primarily due to arrhythmias (both atrial and ventricular) and heart failure. Similar to other surgically repaired congenital lesions, multiple operations, and subsequent scar tissue may act as a source of reentry circuits and increase the propensity towards arrhythmias.¹⁴ Supravalar aortic stenosis was not the primary determinant of late complications. In contrast to the manifestations reported in the paediatric series, mitral valve disease (regurgitation or stenosis) is

an important determinant of cardiac complications in the adult. Williams–Beuren syndrome is caused by 7q11.23 deletion and although this region contains a number of genes, the elastin gene is felt to be the gene responsible for the clinical findings.¹ The involvement of the mitral valve, particularly mitral valve prolapse or regurgitation, in a condition affecting elastin fibres is not surprising. Indeed, despite a relatively short-follow-up period, progressive mitral regurgitation was identified in a number of these patients.¹⁵ Our findings underscore the need to focus on concomitant valvar cardiac lesions, particular mitral valve lesions for optimal long-term care of these patients. Clinical and echocardiographic surveillance in adults with supralvalar aortic stenosis, even those without overt valvar heart disease, is important.

In children with supralvalar stenosis, acute coronary syndromes and sudden cardiac death are well-documented outcomes.¹⁶ In our series, one patient had an aborted sudden death which occurred in the setting of severe residual supralvalar aortic stenosis, with normal coronary arteries. No adults presented with acute coronary syndromes. In children, ostial coronary artery lesions are typically caused by the abnormal growth of the aortic root.² While coronary events might have been detected in a larger cohort of patients or during a longer follow-up period, it may be that the mechanism responsible for coronary artery obstruction in children is not present in the adult population. Nonetheless, as this population ages, acquired atherosclerotic coronary artery disease may become more important.¹⁷ Residual supralvalar aortic stenosis may accelerate coronary atherosclerosis as in these patients the offset of the coronary arteries is proximal to the anatomic narrowing and thus, even in patients without systemic hypertension, coronary arteries face an increased systolic pressure. Long-term cohort studies will be needed to better define late coronary outcomes in these patients.

Cardiac surgery

Cardiac surgery during adulthood was required in ~1/10 young adults (median age 23 years) in this study. Cardiac surgeries varied significantly; one-third of the adults required surgery for severe recurrent or native supralvalar aortic stenosis and the remainder required surgery for other indications, including left- and right-sided valve disease. Cardiac surgery was more common in patients without Williams–Beuren syndrome, likely because of a higher frequency of associated aortic valve lesions in these patients. In our cohort, the presence of complete right bundle branch block was also associated with cardiac operations during adulthood. We presume that this finding might be a reflection of more previous cardiac surgery in patients with right bundle branch block and although statistically significant it is less clinically meaningful. Not surprisingly, a high gradient across the ascending aorta was a strong predictor for cardiac surgery. Continued surveillance for concomitant valve disease, in any position, is important.

Progression of supralvalar aortic stenosis

Progression of supralvalar aortic stenosis may occur in the adult population, but it is less common than in children. In most adults, systolic gradients remain stable. This contrasts some studies in children with supralvalar aortic stenosis, in whom stenosis was progressive in up to 80%.⁴ Differences in the behaviour of

supralvalar obstruction in children and adults may be explained by the different nature of left ventricular outflow tract obstruction in these patients. Supralvalar narrowing is typically the consequence of differential growth of the aortic root during somatic growth and is not the result of degenerative tissue changes or progressive tissue ingrowth or hyperplasia.⁴ Therefore, it seems plausible that lesions are often progressive during childhood but remain stable, once growth of the aortic root is completed.

Limitations

This study inherits all limitations of a retrospective design. We could not ensure standardized clinical and genetic testing for Williams–Beuren syndrome. The diagnosis of this syndrome was obtained from available clinic reports and the screening process for Williams–Beuren syndrome in patients with supralvalar aortic stenosis may differ between sites. Information on more contemporary genetic testing was not performed or available.

There are also limitations with respect to echocardiography. Measurements of left ventricular ejection fraction, left ventricular fractional shortening, and left ventricular muscle mass index were not available in all patients. No established criteria and thresholds exist for the definition of supralvalar aortic stenosis and its progression by means of Doppler echocardiography. In fact, some groups defined the presence and progression as morphologic narrowing at the supralvalar level, without haemodynamic criteria.⁸ Because no specific criteria are available, the echocardiographic cut-offs used in this study are therefore arbitrary. Furthermore, echocardiographic Doppler gradients may over- or underestimate the severity of supralvalar aortic stenosis depending on many factors including the left ventricular systolic function and the nature of stenosis (tubular vs. discrete).

Our study population was relatively young and therefore, with ageing of this population, the frequency of complications and the need for operation may increase. Despite the multicentre efforts of this study, the number of identified patients with this diagnosis remains small. To better define outcomes and risk factors, prospective multicentre registries will be needed to identify predictors for long-term outcomes in patients with this rare cardiac condition.

Conclusions

Adults with supralvalar aortic stenosis remain at risk for cardiac complications in adulthood. Adverse cardiovascular events are associated with valve disease, particularly the mitral valve. Surgery may be needed in some adults with supralvalar aortic stenosis, but surgical interventions are more commonly required for valve lesions and not resection of recurrent supralvalar aortic stenosis.

Funding

P.K.S. has research grants from the European Society of Cardiology and the Swiss National Foundation.

Conflict of interest: none declared.

References

1. Ewart AK, Morris CA, Atkinson D, Jin W, Sternes K, Spallone P, Stock AD, Leppert M, Keating MT. Hemizyosity at the elastin locus in a developmental disorder, Williams syndrome. *Nat Genet* 1993;**5**:11–16.
2. Stamm C, Li J, Ho SY, Redington AN, Anderson RH. The aortic root in supravulvar aortic stenosis: The potential surgical relevance of morphologic findings. *J Thorac Cardiovasc Surg* 1997;**114**:16–24.
3. Thistlethwaite PA, Madani MM, Kriett JM, Milhoan K, Jamieson SW. Surgical management of congenital obstruction of the left main coronary artery with supravulvar aortic stenosis. *J Thorac Cardiovasc Surg* 2000;**120**:1040–1046.
4. Wren C, Oslizlok P, Bull C. Natural history of supravulvar aortic stenosis and pulmonary artery stenosis. *J Am Coll Cardiol* 1990;**15**:1625–1630.
5. Giddins NG, Finley JP, Nanton MA, Roy DL. The natural course of supravulvar aortic stenosis and peripheral pulmonary artery stenosis in Williams's syndrome. *Br Heart J* 1989;**62**:315–319.
6. Wessel A, Pankau R, Kececioglu D, Ruschewski W, Bursch JH. Three decades of follow-up of aortic and pulmonary vascular lesions in the Williams-Beuren syndrome. *Am J Med Genet* 1994;**52**:297–301.
7. van Son JA, Danielson GK, Puga FJ, Schaff HV, Rastogi A, Edwards WD, Feldt RH. Supravulvar aortic stenosis. Long-term results of surgical treatment. *J Thorac Cardiovasc Surg* 1994;**107**:103–114; discussion 114–105.
8. Hickey EJ, Jung G, Williams WG, Manlhiot C, Van Arsdell GS, Caldarone CA, Coles J, McCrindle BW. Congenital supravulvar aortic stenosis: Defining surgical and nonsurgical outcomes. *Ann Thorac Surg* 2008;**86**:1919–1927; discussion 1927.
9. Delius RE, Steinberg JB, L'Ecuyer T, Doty DB, Behrendt DM. Long-term follow-up of extended aortoplasty for supravulvar aortic stenosis. *J Thorac Cardiovasc Surg* 1995;**109**:155–162; discussion 162–153.
10. Scott DJ, Campbell DN, Clarke DR, Goldberg SP, Karlin DR, Mitchell MB. Twenty-year surgical experience with congenital supravulvar aortic stenosis. *Ann Thorac Surg* 2009;**87**:1501–1507; discussion 1507–1508.
11. Kitchiner D, Jackson M, Walsh K, Peart I, Arnold R. Prognosis of supravulvar aortic stenosis in 81 patients in liverpool (1960–1993). *Heart* 1996;**75**:396–402.
12. Collins RT II, Kaplan P, Somes GW, Rome JJ. Long-term outcomes of patients with cardiovascular abnormalities and Williams syndrome. *Am J Cardiol* 2010;**105**:874–878.
13. Bonow RO, Carabello BA, Chatterjee K, de Leon AC Jr., Faxon DP, Freed MD, Gaasch WH, Lytle BW, Nishimura RA, O'Gara PT, O'Rourke RA, Otto CM, Shah PM, Shanewise JS. 2008 focused update incorporated into the acc/aha 2006 guidelines for the management of patients with valvular heart disease: a report of the American college of cardiology/American heart association task force on practice guidelines (writing committee to revise the 1998 guidelines for the management of patients with valvular heart disease): endorsed by the Society of Cardiovascular Anesthesiologists, Society for Cardiovascular Angiography and Interventions, and Society of Thoracic Surgeons. *Circulation* 2008;**118**:e523–661.
14. Bouchardy J, Therrien J, Pilote L, Ionescu-Iltu R, Martucci G, Bottega N, Marelli AJ. Atrial arrhythmias in adults with congenital heart disease. *Circulation* 2009;**120**:1679–1686.
15. Nasuti JF, Zhang PJ, Feldman MD, Pasha T, Khurana JS, Gorman JH III, Gorman RC, Narula J, Narula N. Fibrillin and other matrix proteins in mitral valve prolapse syndrome. *Ann Thorac Surg* 2004;**77**:532–536.
16. Wessel A, Gravenhorst V, Buchhorn R, Gosch A, Partsch CJ, Pankau R. Risk of sudden death in the Williams-Beuren syndrome. *Am J Med Genet A* 2004;**127A**:234–237.
17. Yalonetsky S, Horlick EM, Osten MD, Benson LN, Oechslin EN, Silversides CK. Clinical characteristics of coronary artery disease in adults with congenital heart defects. *Int J Cardiol* 2011; doi: 10.1016/j.ijcard.2011.07.021. Published online ahead of print 30 July 2011.