



**University of
Zurich^{UZH}**

**Zurich Open Repository and
Archive**

University of Zurich
University Library
Strickhofstrasse 39
CH-8057 Zurich
www.zora.uzh.ch

Year: 2013

Bifocal extra- and intradural melanocytoma of the spine: case report and literature review

Foit, N A ; Neidert, M C ; Woernle, C M ; Rushing, Elisabeth J ; Krayenbühl, Niklaus

Abstract: **BACKGROUND:** Spinal melanocytoma is one of the most infrequent space-occupying lesions of the central nervous system. To the best of our knowledge, this is the first report of primary bifocal intradural melanocytoma of heterogenous pathological grade to date. **CASE DESCRIPTION:** We report the case of a 43-year old patient with primary bifocal melanocytoma, clinically and radiologically resembling benign schwannoma. The patient presented with myeloradiculopathy of the left C3 dermatome. Magnetic resonance imaging of the upper spine revealed two space-occupying lesions with paraspinal extension, initially diagnosed as neurofibroma. Definitive histopathological classification of both lesions was melanocytoma. Both tumours were only partially removed due to adherence to surrounding structures. The patient underwent stereotactic external beam irradiation (EBR). Follow-up at 1 year after surgery revealed no recurrence and the patient remained free of symptoms. The clinical, radiological and pathological features of this rare tumour entity are presented and the available literature is reviewed. **CONCLUSIONS:** Intradural melanocytoma, although exceedingly rare, requires a thorough work-up to exclude malignant melanoma. With only two previous reports of multifocal melanocytoma published in the literature, standard therapy has not yet been established and complete surgical removal remains the modality of choice. Patients should be closely monitored to detect local recurrence or malignant degeneration. EBR may be considered in cases where total excision is not achievable and reduces risk of local recurrences.

DOI: <https://doi.org/10.1007/s00586-013-2773-x>

Posted at the Zurich Open Repository and Archive, University of Zurich

ZORA URL: <https://doi.org/10.5167/uzh-77955>

Journal Article

Published Version

Originally published at:

Foit, N A ; Neidert, M C ; Woernle, C M ; Rushing, Elisabeth J ; Krayenbühl, Niklaus (2013). Bifocal extra- and intradural melanocytoma of the spine: case report and literature review. *European Spine Journal*, 22(Suppl 3):521-525.

DOI: <https://doi.org/10.1007/s00586-013-2773-x>

Bifocal extra- and intradural melanocytoma of the spine: case report and literature review

Niels A. Foit · Marian C. Neidert · Christoph M. Woernle ·
Elisabeth J. Rushing · Niklaus Krayenbühl

Received: 10 January 2013 / Accepted: 1 April 2013 / Published online: 13 April 2013
© Springer-Verlag Berlin Heidelberg 2013

Abstract

Background Spinal melanocytoma is one of the most infrequent space-occupying lesions of the central nervous system. To the best of our knowledge, this is the first report of primary bifocal intradural melanocytoma of heterogeneous pathological grade to date.

Case description We report the case of a 43-year old patient with primary bifocal melanocytoma, clinically and radiologically resembling benign schwannoma. The patient presented with myeloradiculopathy of the left C3 dermatome. Magnetic resonance imaging of the upper spine revealed two space-occupying lesions with paraspinal extension, initially diagnosed as neurofibroma. Definitive histopathological classification of both lesions was melanocytoma. Both tumours were only partially removed due to adherence to surrounding structures. The patient underwent stereotactic external beam irradiation (EBR). Follow-up at 1 year after surgery revealed no recurrence and the patient remained free of symptoms. The clinical, radiological and pathological features of this rare tumour entity are presented and the available literature is reviewed.

Conclusions Intradural melanocytoma, although exceedingly rare, requires a thorough work-up to exclude malignant melanoma. With only two previous reports of multifocal melanocytoma published in the literature, standard therapy has not yet been established and complete

surgical removal remains the modality of choice. Patients should be closely monitored to detect local recurrence or malignant degeneration. EBR may be considered in cases where total excision is not achievable and reduces risk of local recurrences.

Keywords Melanocytoma · Melanoma · Cervical spine · Tumour

Abbreviations

CNS	Central nervous system
MC	Melanocytoma
MRI	Magnetic resonance imaging
EBR	External beam irradiation
GTR	Gross total resection
CT	Computed tomography
HE	Haematoxylin–eosin

Introduction

Pigmented tumours are among the most infrequent space occupying lesions of the central nervous system (CNS). These neoplasms are mostly found in the posterior fossa [17], although other locations are recognized. One-third occurs in the superior spinal cord [6]. Melanocytomas (MC) are slow-growing tumours that cause symptoms like myeloradiculopathy by compression of adjacent structures [12]. Malignant progression with infiltrative growth and even metastatic seeding is not uncommon [8, 19, 22]. We report the case of a patient with bifocal MC, clinically and radiologically resembling benign schwannoma. To the best of our knowledge, this is the first report detailing two MC

N. A. Foit (✉) · M. C. Neidert · C. M. Woernle ·
N. Krayenbühl
Department of Neurosurgery, University Hospital Zurich,
Frauenklinikstrasse 1, 8032 Zurich, Switzerland
e-mail: niels.foit@gmx.de

E. J. Rushing
Department of Neuropathology, University Hospital Zurich,
Frauenklinikstrasse 10, 8032 Zurich, Switzerland

of different pathological grades in a single patient, and the third report of multifocal MC.

Case report

A 43-year-old non-smoker with no significant past medical history presented to a regional medical center in December 2010, with a 4-month history of left neck and shoulder pain and occasional paraesthesias of the left hand. He also complained of constant, left-sided cephalalgia radiating to the jaw. Spinal magnetic resonance imaging (MRI) revealed two space-occupying lesions in segments C2-3 and Th1-2, respectively (Fig. 1). Both tumours, which extended from the neural foramen into the dural cavity, demonstrated homogenous contrast-enhancement (Fig. 1c–e). The lesions were hyperintense on T1 (Fig. 1a) and hypointense on T2-weighted sequences (Fig. 1b), consistent with benign schwannoma.

T1–T2 decompression was performed, exposing a darkly pigmented tumour, extending from the neural foramen into the intradural compartment. The tumour was subtotally removed and classified as a melanotic schwannoma. The patient was then referred to our university hospital due to uncertain tumour grade and persistent symptoms.

Physical examination was significant for hypaesthesia in the left C3 dermatome, but was otherwise unremarkable. Dermatological and ophthalmological work-up failed to show evidence of cutaneous melanoma or Carney's syndrome. Left C2–C3 hemilaminectomy with open exploration of the neural foramen was performed. Intraoperatively, a bulky, paraspinal tumour was found, extending from the epidural space of the C2-neural foramen into the dural sac, dura and nerve rootlets (Fig. 2). Diffuse leptomeningeal hyperpigmentation and dural thickening were present. The tumour was adherent to adjacent structures and incorporated multiple nerve rootlets. The lack of a clear cleavage plane as well as profound bleeding rendered GTR unachievable and the tumour was debulked to the greatest possible extent. Frozen section examination of the obtained tissue samples identified a melanotic, blue-cell tumour. The operation was aborted at this time to reduce the risk of neurological deficits and due to uncertainty regarding the tumour entity as well as suspected meningeal seeding.

The patient experienced an uncomplicated postoperative recovery with significant pain reduction. To exclude metastatic seeding, cranial MRI and whole-body positron-emission computed tomography (CT) were performed, revealing no other lesions. The patient subsequently underwent stereotactic external beam irradiation (EBR) to both tumour locations. The target volumes consisted of residual tumour as visualized in MRI and planning CT

(cervical volume 1.79 cm³/thoracic volume 1.49 cm³). The cervical target volume was extended to include areas of meningeal gadolinium enhancement. A total dose of 14 Gray was applied to each location. Follow-up MRI 18 months after EBR demonstrated no evidence of tumour progression (Fig. 1f). Neurological examination was normal and the patient has remained free of symptoms.

Histopathology

The biopsy specimen from the cervical lesion consisted of small tumour fragments composed of variably pigmented, monomorphic spindle cells, organized into tight nests (Fig. 3a). The nuclei were small and oval-shaped with occasional grooves. Mitotic figures and necrosis were absent, with a very low proliferation index (Mib1 1 %). S100-protein staining was positive in both nuclei and cytoplasm. Immunohistochemical preparations demonstrated diffuse cytoplasmic labelling with Pan-melanoma, a highly sensitive melanoma cocktail (HMB-45, Melan-A and tyrosinase antibodies, Fig. 3b).

Samples from the thoracic tumour site displayed a nested growth pattern and were composed of tightly packed, spindle cells (Fig. 3c). Cells were variably pigmented and had oval to bean-shaped large nuclei with grooves. Occasionally, prominent nucleoli were seen. Similar to the previous specimen, the tumour cells immunolabeled with S100-protein and Pan-melanoma. The Mib1-index was low with a rate 3 %. Mitotic figures were not identified, but necrotic foci were seen (Fig. 3c). The lack of reticulin fibres between tumour cells excluded the initial diagnosis of pigmented Schwannoma (Fig. 3d). Due to the presence of necrosis the thoracic tumor was considered to represent an intermediate grade rather than low-grade MC as seen in the cervical tumour.

Both tumour samples were subsequently analysed for BRAF mutations, a proto-oncogene frequently found in melanoma [10]. Analysis was negative in both samples; however, the thoracic sample demonstrated beta-actin amplification in the t(12;22)-locus.

Discussion

Intradural MC is an exceedingly rare variant within the spectrum of melanocytic tumours of the CNS. Developing from leptomeningeal melanocytes, MC are considered to represent the benign variant in a continuum of pigmented CNS tumours, followed by intermediate grade MC, and malignant melanoma (MM) [1]. Cervical spinal cord involvement in MC is rare [17] and the majority of MC are found in the posterior fossa; however, other localizations

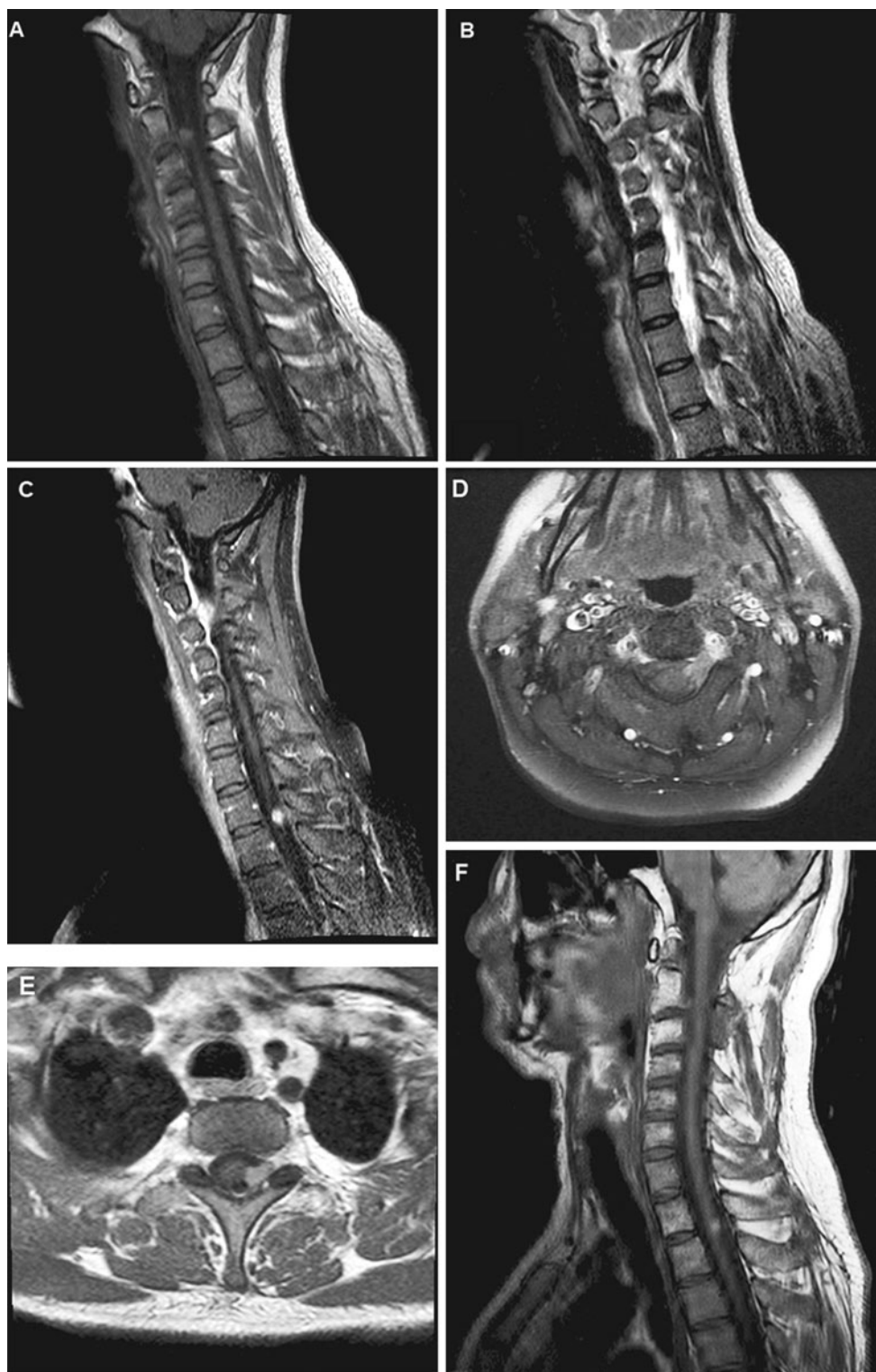

Fig. 1 Magnetic resonance imaging. Sagittal MRI of the cervical/upper thoracic spine reveals two intradural, extra-axial lesions, extending through the neuroforamen of C2-C3 (**a**, **b**, **d**) and T1-T2 (**a**, **b**, **e**). Both enhance homogenously after gadolinium administration

(**d**, **e**), the cervical lesion shows diffuse leptomeningeal enhancement (**c**). No progression is seen 12 months after initial surgery and external beam irradiation (**f**)

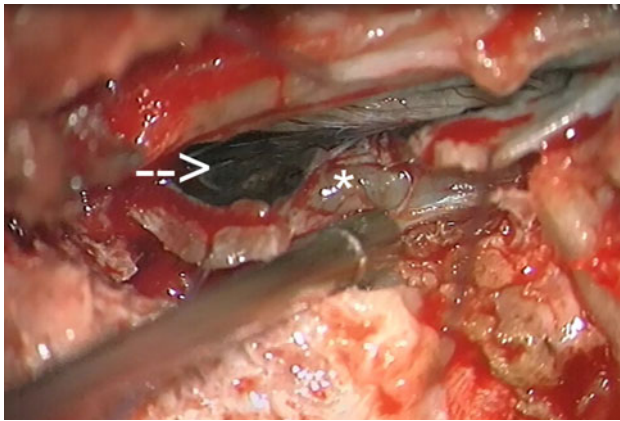

Fig. 2 Intraoperative photography. Intraoperative photographs demonstrating the cervical lesion in the C2-3 segment as an intradural mass (arrow) with extradural extension (asterisk). Note the diffuse meningeal hyperpigmentation overlying the tumour

are recognized [6, 7, 13, 16, 18]. Spinal MC are most often reported in the extramedullary space, with only 23 intradural lesions reported in the literature. Most cases are found in women in their fourth decade of life and are discovered after a long-standing history of progressive myeloradiculopathy [17].

It should be emphasized that distinguishing MC from melanoma can be especially challenging when sampling of the tumour is limited [23]. For the most part, low-grade MCs lack mitotic activity, cytologic atypia, necrosis and neural

parenchymal invasion [12]. The intermediate grade category was introduced for melanocytic tumours with bland cytologic features that manifest signs of malignancy [3]. The initial diagnosis of melanotic schwannoma was excluded by the lack of reticulin fibers surrounding individual tumour cells [2, 15]. MC feature variable degrees of melanisation, ranging from gray to charcoal-black tumours [8]. Immunohistochemical staining is positive for *HMB-45*, *Melan-A* and *S100*, consistent with a melanocytic origin. To differentiate this entity from other pigmented lesions such as melanotic meningioma and schwannoma, EMA and reticulin may be used, respectively. *B-Raf* mutation analysis may be helpful in identifying a proto-oncogenic driver mutation, often found in MM [10].

Intraoperatively, both tumours could not be dissected from the surrounding structures, raising suspicion of infiltrative growth. On microscopy, the thoracic biopsy revealed evidence of malignancy, especially necrosis (Fig. 3c). Accordingly, some authors consider infiltration and necrosis as de facto evidence of an intermediate grade MC [1, 5]. Since the cervical tumour lacked distinct anaplastic features, it was classified as *benign, low-grade* MC. Samples from the thoracic lesion revealed necrosis and a higher MIB-1. Coexistence of these features prompted the classification of this tumour as an *intermediate-grade* MC [1, 3, 19].

It remains controversial whether multifocal MC are due to meningeal seeding [7] or form a distinct variant as proposed

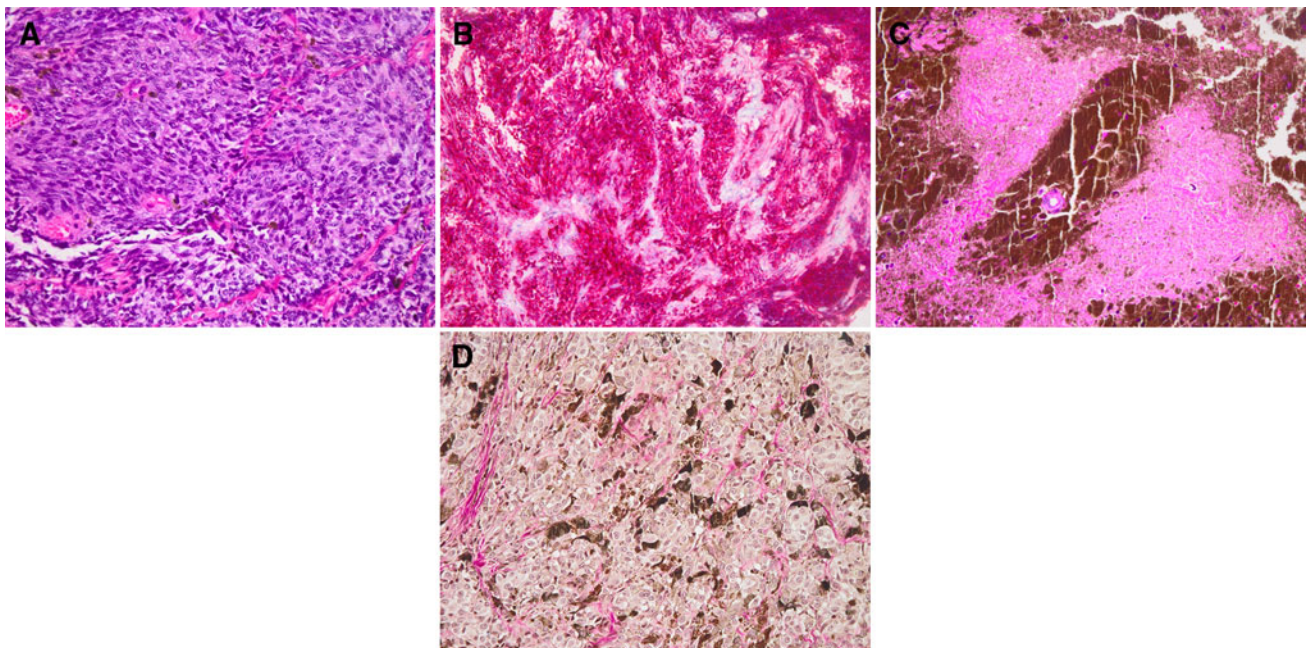

Fig. 3 Histopathology. Haematoxylin–eosin (HE) staining of the cervical lesion displays variably pigmented, tightly packed tumour cells in a nested growth pattern. Cells possess oval to bean-shaped nuclei, with occasional grooves (a). Pan-melanoma immuno-histochemistry preparation (b) demonstrates diffuse cytoplasmatic

labeling. HE-stained sections from the thoracic biopsy reveal monomorphic tumor cells surrounded by densely pigmented cells and extracellular melanin. Note the small focus of necrosis (c). Gomori reticulin stain fails to demonstrate reticulin fibers surrounding individual tumor cells (d)

by Ali et al. [1]. *Primary multifocal MC* are believed to be uniform in pathology [1]; however this was not the case in our patient. There is growing evidence in the literature that *benign* low-grade MC may degenerate into more aggressive entities [1], challenging the initial definition by Brat et al. [3]. It is therefore likely that our case resembles a primary multifocal MC of heterogeneous pathological grade, potentially in a very early stage of malignant transformation [19].

Diffuse leptomeningeal hyper-pigmentation and contrast-enhancement seen in the cervical tumour (Figs. 1c, 2a) may reflect melanocytic invasion, commonly seen in neurocutaneous melanosis [1]. This diagnosis was ruled out in our case due to absence of hydrocephalus and cutaneous lesions [12]. Leptomeningeal seeding is a tentative explanation of a bifocal manifestation, but only occurs late in the course of MC following malignant transformation [7, 21]. Given the short time course from onset of symptoms to histopathological diagnosis and lack of anaplastic features in the cervical lesion, metastatic seeding seems unlikely. A high-grade, seeding MC would be expected cranial to a metastasis. However, the intermediate-grade tumour was located in the thoracic spine, virtually excluding drop metastasis, favouring a primary multifocal origin.

At present, there is no established consensus regarding the radiological features of MC. In general, T1 iso- to hyperintensity and iso- to hypointensity on T2-weighted sequences are reported with homogeneous enhancement following gadolinium administration [2, 9, 18]. However, imaging characteristics are not specific due to varying degrees of melanisation and necrosis, which may affect the MRI signal [13]. Differential considerations include various spinal neoplasms like meningioma, schwannoma or melanoma [2, 12, 15, 23].

Neurosurgical management of MC ideally consists of gross total resection (GTR), which is associated with increased long-term survival and significantly lower recurrence rates [11, 12, 24]. However, GTR is limited when surrounding structures are infiltrated. In those cases, high-dose radiotherapy or radiosurgery are the therapeutic modalities of choice [4, 14, 20]. All patients require close follow-up with serial MRI and clinical examination as local recurrence rates are as high as 50 % [23].

Conflict of interest The authors report no conflict of interest concerning the materials or methods used in this study or findings specified in this paper.

References

- Ali Y, Rahme R, Moussa R, Abadjian G, Menassa-Moussa L, Samaha E (2009) Multifocal meningeal melanocytoma: a new pathological entity or the result of leptomeningeal seeding? *J Neurosurg* 111(3):488–491
- Azarpira N, Torabineghad S, Sepidbakht S, Rakei M, Bagheri MH (2009) Cytologic findings in pigmented melanotic schwannoma: a case report. *Acta Cytol* 53(1):113–115
- Brat DJ, Giannini C, Scheithauer BW, Burger PC (1999) Primary melanocytic neoplasms of the central nervous systems. *Am J Surg Pathol* 23(7):745–754
- Classen J, Hehr T, Paulus W, Plate K, Bamberg M (2002) Suprasellar melanocytoma: a case of primary radiotherapy and review of the literature. *J Neurooncol* 58(1):39–46
- El-Khashab M, Koral K, Bowers DC, Johnson-Welch S, Swift D, Nejat F (2009) Intermediate grade meningeal melanocytoma of cervical spine. *Child's Nerv Syst* 25:407–410
- Eskandari R, Schmidt MH (2010) Intramedullary spinal melanocytoma. *Rare Tumors* 2(2):e24
- Franken SPG, Setz-Pels W, Smink-Bol M et al (2009) Unusual case of bifocal leptomeningeal melanocytoma in the posterior fossa with seeding in the spinal canal. *Br J Radiol* 82(981):e182–e188
- Gempt J, Buchmann N, Grams AE et al (2010) Black brain: transformation of a melanocytoma with diffuse melanocytosis into a primary cerebral melanoma. *J Neurooncol* 102:323–328
- Goyal A, Sinha S, Singh AK, Tatke M, Kansal A (2003) Lumbar spinal meningeal melanocytoma of the L3 nerve root with paraspinous extension: a case report. *Spine* 28(7):E140–E142
- Hodis E, Watson IR, Kryukov GV et al (2012) A landscape of driver mutations in melanoma. *Cell* 150(2):251–263
- Horn EM, Nakaji P, Coons SW, Dickman CA (2008) Surgical treatment for intramedullary spinal cord melanocytomas. *JNS Spine* 9:48–54
- Jaiswal S, Tungria A, Srivastava A, Vij M, Jaiswal A, Behari S (2011) Primary melanocytic tumors of the central nervous system: a neuroradiological and clinicopathological study of five cases and brief review of literature. *Neurol India* 59:413
- Karikari IO, Powers CJ, Bagley CA, Cummings TJ, Radhakrishnan S, Friedman AH (2009) Primary intramedullary melanocytoma of the spinal cord. *Neurosurgery* 64:E777–E778
- Kurita H, Segawa H, Shin M et al (2000) Radiosurgery of meningeal melanocytoma. *J Neurooncol* 46(1):57–61
- Liubinas SV, Maartens N, Drummond KJ (2010) Primary melanocytic neoplasms of the central nervous system. *J Clin Neurosci* 17(10):1227–1232
- Merciadri P, Secci F, Sbaifi P, Zona G (2011) Multifocal meningeal melanocytoma of the conus medullaris. *Acta Neurochir* 153(11):2283–2285
- Muthappan M, Muthu T, Hussain Z, Lamont D, Balakrishnan V (2012) Cervical intramedullary melanocytoma: a case report and review of literature. *J Clin Neurosci* 19(10):1450–1453
- Painter TJ, Chaljub G, Sethi R, Singh H, Gelman B (2000) Intracranial and intraspinal meningeal melanocytosis. *AJNR Am J Neuroradiol* 21(7):1349–1353
- Perrini P, Caniglia M, Pieroni M, Castagna M, Parenti GF (2010) Malignant transformation of intramedullary melanocytoma. *Neurosurgery* 67:E867–E869
- Rades D, Schild SE (2005) Dose–response relationship for fractionated irradiation in the treatment of spinal meningeal melanocytomas: a review of the literature. *J Neurooncol* 77:311–314
- Roser F, Nakamura M, Brandis A, Hans V, Vorkapic P, Samii M (2004) Transition from meningeal melanocytoma to primary cerebral melanoma. *JNS* 101(3):528–531
- Scheithauer BW, Erdogan S, Rodriguez FJ et al (2009) Malignant peripheral nerve sheath tumors of cranial nerves and intracranial contents. *Am J Surg Pathol* 33:325–338
- Smith AB, Rushing EJ, Smirniotopoulos JG (2009) Pigmented lesions of the central nervous system: radiologic-pathologic correlation. *Radiographics* 29(5):1503–1524
- Turhan T, Oner K, Yurtseven T, Akalin T, Ovul I (2004) Spinal meningeal melanocytoma. Report of two cases and review of the literature. *J Neurosurg* 100(3 Suppl Spine):287–290