



Year: 2013

Protracted induction of parturition enhances placental maturation, but does not influence incidence of placental retention in cows

Hartmann, D ; Bollwein, H ; Honnens, A ; Niemann, H ; Rath, D ; Pfarrer, C

Abstract: As the etiopathology of retained placenta is still not resolved in cattle, we compared the effects of protracted induction of parturition (PIP) and conventional induction of parturition (SIP) on placental maturation and the occurrence of retained placenta. PIP was induced in 13 cows by administration of 1.3 mg dexamethasone im twice daily between Days 268 and 273 of gestation and 40 mg dexamethasone im on Day 274 of gestation. For SIP, 10 cows received a single injection of 40 mg dexamethasone on Day 274 of gestation. A third group (SPON, n = 11) served as a nontreated control group. Within 2 hours after birth, two placentomes were extracted from the uterus and used for assessment of placental maturation by histology and immunohistochemistry. Incidence of retained placenta was lower ($P < 0.05$) in group SPON (9%) compared with groups PIP (54%) and SIP (70%). Staining with Masson's trichrome and pan-cytokeratin indicated a higher degree of atrophy and flatness of the maternal crypt epithelium in cows with physiological release of fetal membranes (REL) compared with retained placentae (RET). Staining with anti-caspase-3 ratified the observations as more apoptotic cells were detected in groups SPON and PIP compared with group SIP; however, data were not statistically significant. Additionally, the expressions of the potent vasodilators endothelial nitric oxide synthase (eNOS) and inducible nitric oxide synthase (iNOS) were evaluated. Both eNOS and iNOS were only expressed in chorionic tissue. Endothelin-1 (ET-1), a major vasoconstrictor, showed positive staining in maternal crypt epithelium and in chorionic epithelium. No differences were found for iNOS and eNOS and ET-1, neither among the experimental groups nor between RET and REL cows. These findings indicate that a PIP results in increased placental maturation, but does not influence the incidence of placental retention in cows. The expression of vasoactive substances does not seem to be related to the placental separation process.

DOI: <https://doi.org/10.1016/j.theriogenology.2013.04.010>

Posted at the Zurich Open Repository and Archive, University of Zurich

ZORA URL: <https://doi.org/10.5167/uzh-88837>

Journal Article

Accepted Version

Originally published at:

Hartmann, D; Bollwein, H; Honnens, A; Niemann, H; Rath, D; Pfarrer, C (2013). Protracted induction of parturition enhances placental maturation, but does not influence incidence of placental retention in cows. *Theriogenology*, 80(3):185-192.

DOI: <https://doi.org/10.1016/j.theriogenology.2013.04.010>

Title: Protracted induction of parturition enhances placental maturation, but does not influence incidence of placental retention in cows

Short Title: Effects of a protracted induction of parturition in cattle

Autors: D. Hartmann ^a, H. Bollwein ^{a,d}, Ä. Honnens ^a, H. Niemann^b, D. Rath^b, C. Pfarrer ^c

^aClinic for Cattle, University of Veterinary Medicine, Hanover, Germany

^bInstitute of Farm Animal Genetics, Friedrich-Loeffler-Institute, Mariensee, Germany

^cDepartment of Anatomy, University of Veterinary Medicine, Hanover, Germany

^dPresent address: Clinic of Reproductive Medicine, University of Zurich, Switzerland

Correspondence to: Desiree Hartmann

Clinic for Cattle

Bischofsholer Damm 15

30171 Hannover, Germany

Phone: +49 511 856 7280

Fax: +49 511 856 7693

desiree.hartmann @tiho-hannover.de

Abstract

As the etiopathology of retained placenta is still not resolved in cattle, we compared the effects of protracted and conventional induction of parturition on placental maturation and the occurrence of retained placenta. Protracted induction of parturition (PIP) was induced in 13 cows by administration of 1.3 mg dexamethasone i.m. twice daily between Days 268 and 273 of gestation, and 40 mg dexamethasone i.m. on Day 274 of gestation. For conventional induction of parturition (SIP), 10 cows received a single injection of 40 mg dexamethasone on Day 274 of gestation. A third group (SPON, n = 11) served as a non treated control group. Within two hours after birth, two placentomes were extracted from the uterus and used for assessment of placental maturation by histology and immunohistochemistry. Incidence of retained placenta was lower ($P < 0.05$) in group SPON (9 %) compared to group PIP (54 %) and SIP (70 %). Staining with Masson-trichrome and pan-cytokeratin indicated a higher degree of atrophy and flatness of the maternal crypt epithelium in cows with physiological release of fetal membranes (REL) compared to cows with retained placentae (RET). Staining with anti-caspase-3 ratified the observations as more apoptotic cells were detected in group SPON and PIP compared with group SIP, however data were not statistically significant. Additionally, the expressions of the potent vasodilators endothelial (eNOS) and inducible (iNOS) nitric oxide synthase were evaluated. Both, eNOS and iNOS, were only expressed in chorionic tissue. Endothelin-1 (ET-1) a major vasoconstrictor showed a positive staining in maternal crypt epithelium as well as in chorionic epithelium. No differences were found for iNOS and eNOS as well as ET-1 neither among the experimental groups nor between RET and REL cows. These findings indicate that a protracted induction of parturition results in increased placental maturation, but does not influence the incidence of placental retention in cows.

The expression of vasoactive substances does not seem to be related to the placental separation process.

Keywords: placental retention; placental maturation, induction of parturition, dexamethasone; cattle

1. Introduction

Retention of fetal membranes is still a common problem in dairy cattle which negatively affects for fertility [1-6]. Approximately five to ten per cent of dairy cows suffer from placental retention [2,4]. If induction of parturition is indicated for medical reasons, the incidence of retained placenta increases even further to 80 - 95 per cent [4,5]. Medical reasons for termination of pregnancy are for example a prolonged pregnancy, Hydrallantois/-amnion, mummification, expected high birth weights in calves produced by in vitro maturation and in vitro fertilization [7] or too early, unwanted occupation of young cattle. Additionally it has been shown that stagnation in parturition was the main reason for stillbirth in cows besides specific dystocia, such as malposition and uterine torsion. One method to reduce this problem is to terminate labor via hormonal induction of parturition for a better supervision in calving animals, especially when difficulties are expected.

Although there are many studies concerning retained placentae in cows, the etiology and pathogenesis of this problem are not fully understood. Many factors have been implicated in the development of placental retention, all of them leading to/involving an incomplete placental maturation [8,9]. The maturation of the bovine placenta is usually completed three to five days before parturition [8]. Histologically, it is characterised by flattening of the maternal crypt epithelium and a decrease in height and number of these cells [8,10].

Furthermore, an increase in the number of apoptotic cells in maternal and fetal epithelial tissues is found during the maturation process [3,8,9,11].

Additionally, placental separation might be facilitated during the series of dilation and contractions of the uterus close to term. The constantly changing uterine pressure leads to alternating ischemic and hyperaemic conditions within the placentomes which could result in an impaired fetomaternal adherence [12]. Nitric oxide (NO), which is synthesized from L-arginine by NO synthases (NOS), is a potent vasodilator in placental tissue [13]. Previous studies have shown that NO plays an active role in regulating placental function including reducing the vascular tone during human [14] and ovine [15] pregnancy. Close to term NO-production was found to decrease in humans effectively promoting contractions resulting in labor [16]. There are three isoforms of NOS: neuronal NOS (nNOS), inducible NOS (iNOS) and endothelial NOS (eNOS) [17]. It has been shown that iNOS and eNOS are expressed in the placenta of many species [18,19]. Endothelins are the counterparts to the vasodilatation system and belong to a family of vasoconstrictor peptides, mainly produced by endothelial cells of mammalian species [20]. Especially Endothelin-1 (ET-1) has been shown to be involved in the regulation of uterine and placental perfusion [21] and in the stimulation of the uterine contraction during labor and delivery in rats [22]. The role of these vasoactive substances in reference to placental separation has not been studied until now.

Glucocorticoids have been identified to play a central role in the placental maturation process [23,24]. As fetal cortisol levels gradually increase in the course of pregnancy, placental maturation seems to require exposure to elevated cortisol levels prior to calving [23]. Conventional methods of induction of parturition, involving a single application of corticosteroids in the attempt to mimic the natural endocrine events, result in an incomplete placental maturation and therefore in a high incidence of retained placentae [25-28]. Several attempts to modify the induction schedule had no significant effect on placental

maturation [26,29-31]. The first promising results in relation to reduction of the incidence of retained placentae came from New Zealand [32]. These authors demonstrated that a pretreatment with long-acting corticosteroids had a positive effect on placental release. However, the laws in the European Union prohibit the exogenous application of long-acting corticosteroids in food animals. As an alternative, the injection of low dosages of short-acting corticosteroids for several days followed by a single application of a high dosage of this hormone has been proposed [33].

In the present study a conventional (single high dose of glucocorticoids) and a protracted (repeated applications of low doses of glucocorticoids followed by a single high dose of glucocorticoids) induction of parturition were compared to determine whether or not repeated applications of low dosages of short-acting corticosteroids for several days result in an improved placental maturation and therefore in a reduced incidence of retained placentae in cows, in which induction of parturition is indicated. Placental maturation was determined histologically and by immunohistochemistry utilizing markers for epithelial cells and apoptosis. The potential involvement of vasoactive substances on placental maturation was assessed by immunohistochemistry for vasodilators and vasoconstrictors.

2. Materials and Methods

2.1 Experimental Design

Twenty-four Holstein Friesian, eight German Black Pied, one German Fleckvieh and one Red Holstein cow were used in this study between June 2007 and December 2008. Cows were 3.2 ± 1.2 years old (range, 2 to 8), with a parity of 1.7 ± 1.0 (range, 1 to 5). Twelve days before their expected calving date, cows were brought into stables with deep-straw bedding and fed a mixed ration (corn, grass silage, ground corn, vitamins and minerals),

with *ad libitum* access to water. All cows were controlled every 4 h for signs of an imminent parturition. If cows did not deliver the fetus within 2 h after the first visible signs of labor, the position and size of the fetus was examined by transvaginal manual exploration of the birth canal. If indicated due to the obstetric findings, assistance of parturition was provided.

These 34 animals with known breeding dates (Day 0 = day of insemination) were randomly selected for a protracted induction of parturition (PIP, n = 13) and a conventional induction of parturition (SIP, n = 10), while the remaining 11 cows served as the non treated controls (SPON). On Day 268 of gestation, group PIP received 1.3 mg dexamethasone (Dexamethason®, cp-pharma, Burgdorf, Germany) i.m. twice a day for six days. On Day 274, 40 mg dexamethasone i.m. was administered. Group SIP received only a single injection of 40 mg dexamethasone i.m. on Day 274 of gestation. The control group calved spontaneously without any treatments. All injections were administered by the same person (DH) and with minimal stress for the high pregnant animal.

Within two hours after birth, two placentomes were extracted from the uterus and used for assessment of placental maturation by histology and immunohistochemistry.

The end point variables recorded were the date of parturition, interval from calving to placental release and incidence of placental retention. Cows that expelled the placenta within the first 12 hours were defined as cows with released placentae (REL). Cows that had not expelled their placenta within the first 12 hours after calving were defined as cows with a retained placenta (RET) and were treated every 24 hours with 1.0 mg Ceftiofur per kg body weight s.c. (Excenel® RTU, Pfizer AG, Zürich, Swiss) for five days. In the following days time of separation of the placenta in RET cows was monitored and recorded.

Treatment of the cows and removal of placentomes after birth was approved by the local independent authority ensuring animal welfare (LAVES Az: 33.9-42502-04-07/1394).

2.2 Tissue sampling and fixation

Within two hours after birth two placentomes were collected per vaginam by an elongated effeminator designed by Reisinger, modified by Richter (Company Hauptner, Solingen, Germany). The collected placentomes were cut into radial slices, which were further cut into small pieces of about 1.0 x 1.0 x 0.5 cm. The specimens were immersed in 4 % neutral phosphate-buffered formaldehyde solution according to Lillie [34] for 24 hours and afterwards embedded in Paraplast Plus ® (Shandon, Pittsburgh, PA, USA) using a tissue embedding machine (Tissue-Tek III, from Shandon, Pittsburgh, PA, USA).

2.3. Histology and Immunohistochemistry

For histology, two sections with a thickness of about 5 µm were produced from a total of 26 cows (CON, n = 8; SIP, n = 8; PIP, n = 10) and stained with Masson's trichrome.

For immunohistochemical examinations paraffin sections were dried at 37 °C overnight, deparaffinized in xylene and rehydrated in a series of graded alcohols at room temperature.

All incubation steps were performed in a moist chamber and all dilutions were carried out with PBS (0.1 M, pH 7.2). After quenching the activity of endogenous peroxidase with 4 % H₂O₂ in 80 % alcohol for 30 min the sections were rinsed and incubated with normal goat serum for 20 min at room temperature in order to block non specific binding sites. After removal of the blocking serum the slides were incubated with the primary antibody at 4 °C overnight.

For visualisation of the immunostaining, the sections were incubated with EnVision rabbit (Dako REAL EnVision Detection System, Glostrup, Denmark) at room temperature for 45 min, rinsed with PBS (3 x 5 min) and stained with diaminobenzidine (DAB) chromogenic

substrate (Dako REAL EnVision Detection System, Glostrup, Denmark). Finally, the sections were rinsed in PBS and tap water and counterstained with hematoxylin for 30 seconds.

For Cytokeratin detection a Pan-Cytokeratin antibody, consisting of clones AE1 and AE3 (Bioprime, DNA Labeling System, Gibco BRL Grand Island, NY, USA, CK102) were used as primary antibody in a dilution of 1:100 to identify maternal crypt epithelium and chorionic epithelium respectively. AE1 and AE3 are murine IgG1 antibodies elicited against human epithelial keratins.

Apoptotic cells were identified by a rabbit polyclonal antibody in a dilution of 1:50 against Caspase 3, elicited against recombinant full length of human protein (Abcam, Cambridge, MA, USA, ab4051).

To localise inducible nitric oxide synthase (iNOS) a polyclonal rabbit antibody against the N-terminus of murine iNOS in a dilution of 1:500 (Millipore, Billerica, MA, USA, 06-573) was used. Endothelial nitric oxide synthase (eNOS) was localised by a rabbit anti-bovine eNOS IgG antibody in a dilution of 1:2000 (Alpha diagnostic, San Antonio, TX, USA, ENOS 32-A).

The vasoconstrictor Endothelin-1 (ET-1) was detected in placental tissue, using a primary polyclonal rabbit antibody in a dilution of 1:300 (Biologo, Kronshagen, Germany, EDN001).

Negative controls were set up with the antibody diluent instead of the primary antibodies.

2.4. Light Microscopy

Massons's trichrome stained sections and all immunohistochemistry stainings were evaluated using an Olympus light microscope BX51 equipped with Olympus DP72 Digital Camera (Olympus Europa GmbH, Hamburg, Germany). Based on this examination they

were assigned into three classes according to Schoon [35]: mature placenta, immature placenta and a hybrid form with mature and immature parts in one section. The classification was done by one person (D. H.) who was blinded to the experimental groups. For Caspase-3 in each section (n = 52) the immunopositive brown staining of 12 defined fields of view was quantified for particle size (200x magnification), using analySIS® Soft Imaging System 3.2 (Build 635, Olympus Europa GmbH, Hamburg, Germany).

2.5. Statistical Analysis

Statistical analysis for immunopositive brown staining of Caspase-3 was carried out using SAS® computer program (SAS Inst. Inc., Version 9.1, Cary, NC). Means \pm SD were calculated for all measurements (PROC MEANS). For comparison between the experimental groups PIP, SIP and SPON and between RET and REL data were subjected to Student's *t* - test. Classification of placental maturity (mature, immature and hybrid) was compared between groups PIP, SIP and SPON and between RET and REL using Chi-square distribution. Differences were considered statistically significant when P values were \leq 0.05.

3. Results

3.1. Clinical findings

Cows of group SPON showed a gestation length of 282 ± 4.1 days (range 278 to 289 days, n = 11). Animals of group SIP had a gestation length of 276 ± 0.4 days (range 276 to 277 days; n = 10) and calved 30 to 70 (46.2 ± 6.9) hours after the injection of 40 mg dexamethasone. Cows of group PIP showed a gestation length of 275 ± 0.95 days (range

272 to 276 days, n = 13). Out of these, nine cows calved between 24 and 36 (27.9 ± 4.8) hours after the last injection of 40 mg dexamethasone. Three cows calved before the last injection of 40 mg dexamethasone was given between Day 272 and 274 and one cow calved on Day 276.

Obstetrical assistance was required in two cows of groups SPON, SIP, and PIP, respectively. Four cows (SPON: 1, SIP: 2, PIP: 1) needed traction force of one person and one cow (SPON) needed traction force of two people. In one cow (PIP), the position of the calf with the head tucked back had to be corrected.

One out of 11 cows in group SPON (9 %), seven out of 10 (70 %) in group SIP and seven out of 13 cows (54 %) in group PIP had retained placentae. Incidence of retained placenta was significantly lower in group SPON compared with group PIP and SIP ($P < 0.05$). No differences ($P > 0.05$) were found between group PIP and SIP. Separation of the placenta in RET cows occurred 3 to 8 days after parturition. All cows with RET showed a metritis of grade I as defined by Sheldon et al. [36]. Effects of breed could not be determined, because the number of animals of some breeds was too small.

In group SPON two calves died, one during the calving process because of prolonged and difficult labor (traction force of two people for more than 30 minutes) and one was already dead, when the cow was examined to check the presentation of the calf in the birth canal. In groups SIP and PIP no calf died, but two and one, respectively, needed nursing assistance.

3.2. Placental Histology (Masson's Trichrome staining)

Eighteen of 49 analyzable sections were assigned to/identified as a mature placenta form, with obvious signs of loosening of the fetomaternal adherence. In addition, most of the maternal crypt epithelium appeared flattened or was partly inconsistent (Fig.1 A). In 18 of

49 sections, the placentae were clearly immature as the cotyledonary villous trophoblast cells were in intimate contact with an intact maternal caruncular epithelium (Fig.1 B). Thirteen of 49 sections had a hybrid placenta form, where both forms appeared together. Decoding of the assigned histologic sections revealed that most of the sections (68 %) from animals of group SPON were classified into the mature form, whereas most of the SIP cows had an immature placental structure (71 %). Cows of group PIP predominantly had a hybrid form (42 %) (Fig. 3). Sixty-seven percent of cows with RET had an immature placenta, eight percent a mature placenta and 25 % showed a hybrid form. In REL cows, 66 % had a mature placenta, 21 % an immature and 14 % a hybrid placenta form ($P < 0.05$).

3.3. Height of Maternal Epithelium (Pan-Cytokeratin Immunohistochemistry)

In tissue sections the intensity of the immunopositive brown staining differed between the chorionic and the maternal crypt epithelium, thus a clear identification of the maternal epithelium was possible (Fig.1 C and D). The assignment to mature and immature placentae completely coincided with the classification of the Masson trichrome sections. Sections, which were classified as mature in Masson trichrome staining, showed an almost flat and broad maternal crypt epithelium with partly atrophic areas (Fig. 1 C). Cows with an immature placenta showed an almost cuboidal maternal epithelium (Fig. 1 D).

3.4. Apoptosis (Caspase-3 Immunohistochemistry)

In tissue sections Caspase-3 positive cells were found in the fetal and the maternal compartment and showed a brown staining which was mostly localised to the cytoplasm (Fig.1 E and F). In sections, which were classified as mature in Masson's trichrome,

microscopically a greater number of apoptotic cells was detected (Fig.1 E), whereas cows with an immature placenta showed only a few apoptotic areas (Fig.1 F). This revealed that cows of the control group had a slight drift to higher numbers of apoptotic cells ($2.31 \pm 0.45 \%$) compared to the conventional induction group ($1.68 \pm 1.13 \%$), whereas cows with a protracted induction of birth showed numbers between the controls and the conventional induction group ($1.93 \pm 0.67 \%$).

However, the differences were not statistically significant, neither between experimental groups nor between REL and RET cows.

3.5. iNOS and eNOS in placental tissue

Positive staining for iNOS and eNOS was detected in all three groups, but exclusively in fetal placental tissue (Fig. 2 A and B). No positive staining was present in maternal crypt epithelium and maternal stroma cells. Endothelial cells of blood vessels were also positive for eNOS, whereas they were negative for iNOS. No microscopic differences in staining intensity were found between the experimental groups and RET and REL cows.

3.6. Endothelin-1 (ET-1) in placental tissue

In tissue sections a positive staining for ET-1 was found in maternal crypt epithelium as well as in chorionic epithelium (Fig. 2 C). Among the experimental groups and between RET and REL cows, ET-1 immunoreactions were observed in the same cell populations and showed the same staining intensity.

4. Discussion

308

309 For the first time we have shown that a protracted induction of parturition leads to an
310 accelerated placental maturation if short-acting corticosteroids are administered twice daily
311 over a period of six days.

312 Parturition is normally induced by the release of cortisol from the fetus in the last month of
313 gestation, particularly in the last week [37,38]. Cortisol stimulates the enzyme 17 \pm -
314 hydroxylase in the fetal membranes to catalyze the conversion of progesterone to estrogens
315 [39,40]. It is recognized that the magnitude of the prepartum surge in estrogens greatly
316 influences the placental maturation process [41]. Conventional induction of parturition by
317 dexamethasone injection is thought to mimic the physiological mechanisms by which the
318 fetus induces parturition. But a single dose of dexamethasone seems to have no positive
319 effect on the incidence of retained placentae in cows [42,43]. To obtain an improved
320 placental separation fractionate doses of corticosteroids over three days followed by an
321 injection of prostaglandin have been tested [28]. This treatment resulted in a more
322 predictable calving time and therefore in a better supervision of the calving animals, but
323 had no positive effect on placental separation. However, previous studies determined a
324 minimum pretreatment time of five days with corticosteroids to obtain a positive effect on
325 the separation process [23,27,30,38,44]. In the present study a pretreatment time of six
326 days were chosen. The results showed that 54 % of the group with protracted induction of
327 parturition had a retained placenta compared to the group with conventional induction of
328 birth with 70 % of retained fetal membranes, however data were not significant.

329 The cost of repeated treatments with low doses of corticosteroids for six days followed by
330 one single treatment with a high dose of this hormone is approximately €120. In
331 comparison the economic cost of a single case of metritis, which occurs in many cases
332 after dystocia has been calculated to be about €292 [45].

The delivery of the placenta post partum is a physiological process, involving the loss of fetomaternal adherence [46]. This loss of adherence occurs only after the placentome has undergone a process of maturation, which is initiated several weeks before parturition and not completed until the last days before term [8].

In the present study, the degree of bovine placental maturation, assessed by general histology and immunohistochemistry for pan-cytokeratin and caspase-3, was obvious by separation of fetal and maternal tissues, flattening and disappearance of maternal crypt epithelium, and abundance of apoptosis. Masson's trichrome staining showed that most of the SPON cows had a mature placenta with a flattened and discontinuous maternal crypt epithelium. This observation concurred to most of REL cows. In contrast most of the animals of group SIP showed an incomplete maturation what in turn concurred to most of RET cows. Cows of group PIP moved in between and showed predominantly a hybrid form between a mature and an immature placenta. These observations were confirmed by an immunohistochemical staining with Pan-Cytokeratin, which not only stained epithelial cells, but allowed also a clear differentiation between maternal crypt epithelium and chorionic epithelium. Maternal and fetal epithelial cells differed clearly in their staining intensity permitting an assessment of the cell height. It has been suggested before that the maturation process involves the flattening of the maternal crypt epithelium and a decrease in the number of maternal epithelial cells [8,47].

In the present study the extent of apoptosis between the experimental groups was evaluated semiquantitatively in caspase-3 immunohistochemically stained sections. No differences between REL and RET cows were found. Animals of Group SPON had a marginal increased occurrence of apoptotic cells compared to Group PIP. Fewest apoptotic cell areas were found in cows of Group SIP. However data are not significant.

Normal pre-term maturation of the bovine placenta has also been associated with apoptosis within the maternal crypt as well as in the chorionic epithelium [3,9,10,48]. However earlier studies are partly contradictory in the occurrence of apoptotic and necrotic cells in placental tissues. Some studies found that placental necrosis was not directly related to normal placental separation of the fetal membranes from the maternal caruncle [3,48]. Others detected an increase in the number of apoptotic cells in maternal and fetal epithelium immediately after the expulsion of the fetus and correlated these observation with the placental maturation process [10]. In contrast, Boos et al. [9] found more apoptotic cells in animals retaining their fetal membranes than in cows with placental release.

Another cause of fetal membrane retention is assumed to be the maintenance of blood pressure within the chorionic villi. Contractions of the myometrial smooth muscle layers lead to alternating hyperaemic and ischaemic conditions within the fetal villi [12]. Thus the constantly changing uterine pressure after maturation impairs the feto-maternal junction and seems to be of great importance for separation of the bovine placenta [6]. To elucidate the additional potential impact of vasoactive substances we examined the presence of a vasoconstrictor as well as vasodilators by means of immunohistochemistry.

In the present study antibodies against iNOS and eNOS were used to detect NO production in the bovine placenta in the last days of pregnancy. We found that iNOS and eNOS are expressed in all bovine placental tissue sections. But differences were found neither in the exhibition of iNOS and iNOS among the experimental groups nor between REL and RET cows. As expected eNOS staining was observed in the endothelium of all blood vessels, whereas iNOS was not expressed. Surprisingly, unlike in sheep where iNOS was localized in intercotyledonary chorioallantoic membrane and intercaruncular maternal endometrium and eNOS was present in cotyledons and caruncles of the placentome as well as in

intercotyledonary and intercaruncular placental tissue [49], positive staining for iNOS and eNOS was only detected in fetal placental tissue. This finding implicates that the fetal chorionic tissue of the bovine placenta has a more active part in placental vasodilatation than previously thought.

In the present study the localization of ET-1 peptide in bovine placentomes was described for the first time. ET-1 was found in maternal crypt epithelium as well as in chorionic epithelium. Like for iNOS and eNOS no differences in the expression of ET-1 were found between the experimental groups or between REL and RET cows. Therefore ET-1 and NOS could not be correlated with placental maturation and placental retention, which is in accordance with previous studies [50,51]. In bovine caruncles and cotyledons ET-1 mRNA is expressed during the entire pregnancy [50]. However the authors found no correlation between ET-1 protein expression in placental tissues and placental retention.

The finding that vasoconstrictive ET-1 and vasodilatory iNOS and eNOS did not differ between the groups examined is supported by results of parallel uterine blood flow studies, which showed no differences in blood flow volume and resistance index in the last days before parturition (Hartmann et al., unpublished data).

In conclusion a protracted induction of parturition with repeated applications of low dosages of dexamethasone over six days as a pretreatment for a conventional induction treatment might mimic the physiological mechanisms by which the fetus induces parturition in cattle. This leads to a better cellular placental maturation, although it does not influence incidence of retained placenta.

Acknowledgements

410 The authors wish to thank H.-G. Sander and his team in Mariensee for the help in handling
411 and observation of the cows. Further thanks to M. Gähle and D. Walter from the
412 Department of Anatomy and B. Buck and V. Herder from the Institute of Pathology for the
413 excellent technical assistance.

414

415

416

References

- [1] Peters A R, Laven R A. Treatment of bovine retained placenta and its effects. *Vet Rec* 1996;139:535-9
- [2] McNaughton A P, Murray R D. Structure and function of the bovine fetomaternal unit in relation to the causes of retained fetal membranes. *Vet Rec* 2009;165:615-22
- [3] Williams W F, Margolis M J, Manspeaker J, Douglass L W, Davidson J P. Peripartum changes in the bovine placenta related to fetal membrane retention. *Theriogenology* 1987;28:213-23
- [4] Pelissier C L. Dairy cattle breeding problems and their consequences. *Theriogenology* 1976;6:575-83
- [5] Grunert E, Schultz L C, Ahlers D. Retained placenta problems with induced labour in cattle. *Ann Rech Vet* 1976;7:135-8
- [6] Laven R A, Peters A R. Bovine retained placenta: aetiology, pathogenesis and economic loss. *Vet Rec* 1996;139:465-71
- [7] Behboodi E, Anderson G B, BonDurant R H, Cargill S L, Kreuscher B R, et al. Birth of large calves that developed from in vitro-derived bovine embryos. *Theriogenology* 1995;44:227-32
- [8] Woicke J, Schoon H A, Heuwieser W, Schulz L C, Grunert E. [Morphological and functional aspects of placental maturing mechanisms in the cow. 1. Light microscopic findings]. *Zentralbl Veterinarmed A* 1986;33:660-7
- [9] Boos A, Janssen V, Mulling C. Proliferation and apoptosis in bovine placentomes during pregnancy and around induced and spontaneous parturition as well as in cows retaining the fetal membranes. *Reproduction* 2003;126:469-80
- [10] Bjorkman N H. Light and electron microscopic studies on cellular alterations in the normal bovine placentome. *Anat Rec* 1969;163:17-29

443 [11] Bjorkman N. Morphological and histochemical studies on the bovine placenta. *Acta*
444 *Anat (Basel)* 1954;22:1-91

445 [12] Grunert E. Etiology and pathogenesis of retained bovine placenta, In: D.A. Morrow
446 (Editor), *Current Therapy in Theriogenology* WB Saunders, Philadelphia 1986;2:237-42

447 [13] Sladek S M, Magness R R, Conrad K P. Nitric oxide and pregnancy. *Am J Physiol*
448 1997;272:R441-63

449 [14] Moncada S, Palmer R M, Higgs E A. Nitric oxide: physiology, pathophysiology,
450 and pharmacology. *Pharmacol Rev* 1991;43:109-42

451 [15] Rosenfeld C R, Cox B E, Roy T, Magness R R. Nitric oxide contributes to
452 estrogen-induced vasodilation of the ovine uterine circulation. *J Clin Invest* 1996;98:2158-
453 66

454 [16] Maul H, Longo M, Saade G R, Garfield R E. Nitric oxide and its role during
455 pregnancy: from ovulation to delivery. *Curr Pharm Des* 2003;9:359-80

456 [17] Alderton W K, Cooper C E, Knowles R G. Nitric oxide synthases: structure,
457 function and inhibition. *Biochem J* 2001;357:593-615

458 [18] Zarlingo T J, Eis A L, Brockman D E, Kossenjans W, Myatt L. Comparative
459 localization of endothelial and inducible nitric oxide synthase isoforms in haemochorial
460 and epitheliochorial placentae. *Placenta* 1997;18:511-20

461 [19] Myatt L, Brockman D E, Eis A L, Pollock J S. Immunohistochemical localization
462 of nitric oxide synthase in the human placenta. *Placenta* 1993;14:487-95

463 [20] Yanagisawa M, Kurihara H, Kimura S, Goto K, Masaki T. A novel peptide
464 vasoconstrictor, endothelin, is produced by vascular endothelium and modulates smooth
465 muscle Ca²⁺ channels. *J Hypertens Suppl* 1988;6:S188-91

466 [21] Thaete L G, Dewey E R, Neerhof M G. Endothelin and the regulation of uterine
467 and placental perfusion in hypoxia-induced fetal growth restriction. *J Soc Gynecol Investig*
468 2004;11:16-21

- 469 [22] McGovern P G, Goldsmith L T, Schmidt C L, Von Hagen S, Linden M, et al.
470 Effects of endothelin and relaxin on rat uterine segment contractility. *Biol Reprod*
471 1992;46:680-5
- 472 [23] Bo G A, Fernandez M, Barth A D, Mapletoft R J. Reduced incidence of retained
473 placenta with induction of parturition in the cow. *Theriogenology* 1992;38:45-61
- 474 [24] Boos A, Kohtes J, Stelljes A, Zerbe H, Thole H H. Immunohistochemical
475 assessment of progesterone, oestrogen and glucocorticoid receptors in bovine placentomes
476 during pregnancy, induced parturition, and after birth with or without retention of fetal
477 membranes. *J Reprod Fertil* 2000;120:351-60
- 478 [25] Schulz J, Eulenberger K, Sell F. Possibilities of influencing the course of
479 parturition in cattle. *Wiss Z Karl-Marx-Univ Leipz* 1990;39:293-8
- 480 [26] Beardsley G L, Muller L D, Owens M J, Ludens F C, Tucker W L. Initiation of
481 parturition in dairy cows with dexamethasone. I. Cow response and performance. *J Dairy*
482 *Sci* 1974;57:1061-6
- 483 [27] Welch R A, Crawford J E, Duganzich D M. Induced parturition with
484 corticosteroids: a comparison of four treatments. *N Z Vet J* 1977;25:111-4
- 485 [28] Wilhelm J, Kalbe P, Eulenberger K, Schulz J. Possibilities and limitations of
486 induction of parturition in cattle. *Mh Vet-Med* 1989;44:92-5
- 487 [29] Barth A D, Adams W M, Manns J C, Rawlings N C. Induction of parturition in
488 beef cattle using estrogens in conjunction with dexamethasone. *Can Vet J* 1978;19:175-80
- 489 [30] Claydon R K. Induction of parturition in cattle during the later stages of pregnancy:
490 a comparison of three treatments. *Vet Rec* 1984;114:113-4
- 491 [31] Diskin M G, Box P G, Sreenan J M. Induction of parturition in cows using
492 betamethasone. *Vet Rec* 1982;110:268-71
- 493 [32] Welch R A, Newling P, Anderson D. Induction of parturition in cattle with
494 corticosteroids: an analysis of field trials. *N Z Vet J* 1973;21:103-8

495 [33] Zerbe H, Bendix Z. Neonatal asphyxia in calves: diagnosis, therapy and
496 prophylaxis. Tierärztliche Praxis Großtiere 2008;Heft 3 163-9

497 [34] Lillie R D, Fullmer H M. Histopathologic technic and practical histochemistry. The
498 Blakiston Company, New York 1976;

499 [35] Schoon H-A. Lungen- und Plazentareifung beim Rind in der Endphase der
500 Gravidität. Habilitation Thesis, School of Veterinary Medicine Hannover 1989;

501 [36] Sheldon I M, Cronin J, Goetze L, Donofrio G, Schuberth H J. Defining postpartum
502 uterine disease and the mechanisms of infection and immunity in the female reproductive
503 tract in cattle. Biol Reprod 2009;81:1025-32

504 [37] Garverick H A, Day B N, Mather E C, Gomez L, Thompson G B. Use of estrogen
505 with dexamethasone for inducing parturition in beef cattle. J Anim Sci 1974;38:584-90

506 [38] Hunter J T, Fairclough R J, Peterson A J, Welch R A. Foetal and maternal
507 hormonal changes preceding normal bovine parturition. Acta Endocrinol (Copenh)
508 1977;84:653-62

509 [39] Kindahl H, Kornmatitsuk B, Gustafsson H. The cow in endocrine focus before and
510 after calving. Reprod Domest Anim 2004;39:217-21

511 [40] McDiarmid. Induction of parturition in cattle using corticosteroid: a review. Anim
512 Breed Abstr 1983;51:403-19

513 [41] Grunert E, Ahlers D, Heuwieser W. The role of endogenous estrogens in the
514 maturation process of the bovine placenta. Theriogenology 1989;31:1081-91

515 [42] LaVoie V A, Moody E L. Estrogen pre-treatment of corticoid induced parturition in
516 cattle. J Anim Sci 1973;37:770-5

517 [43] Schmitt D, Garverick H A, Mather E C, Sikes J D, Day B N, et al. Induction of
518 parturition in dairy cattle with dexamethasone and estradiol benzoate. J Anim Sci
519 1975;40:261-8

520 [44] Davis D L, Kesler D J, Jenkins A L, Garverick H A, Massey J W, et al. Induction of
521 parturition in cattle with long and short acting corticoids and estradiol benzoate. J Anim
522 Sci 1979;49:560-6

523 [45] Drillich M, Beetz O, Pfutzner A, Sabin M, Sabin H J, et al. Evaluation of a
524 systemic antibiotic treatment of toxic puerperal metritis in dairy cows. J Dairy Sci
525 2001;84:2010-7

526 [46] Bjorkman N, Sollen P. Morphology of the bovine placenta at normal delivery. Acta
527 vet scand 1960;1:347 - 62

528 [47] Holm L W, Salvatore C, Zeek-Minning P. The Histology of the Postterm Bovine
529 Placenta. Am J Obstet Gynecol 1964;88:479-89

530 [48] Al-Sadi H I, Majeed A F, Ridha A M. Histopathology of retained bovine fetal
531 membranes. Theriogenology 1994;42:273-8

532 [49] Zheng J, Li Y, Weiss A R, Bird I M, Magness R R. Expression of endothelial and
533 inducible nitric oxide synthases and nitric oxide production in ovine placental and uterine
534 tissues during late pregnancy. Placenta 2000;21:516-24

535 [50] Takagi M, Yamamoto D, Ogawa S, Otoi T, Ohtani M, et al. Messenger RNA
536 expression of angiotensin-converting enzyme, endothelin, cyclooxygenase-2 and
537 prostaglandin synthases in bovine placentomes during gestation and the postpartum period.
538 Vet J 2008;177:398-404

539 [51] Takagi M, Fujimoto S, Ohtani M, Miyamoto A, Wijagunawardane M P, et al.
540 Bovine retained placenta: hormonal concentrations in fetal and maternal placenta. Placenta
541 2002;23:429-37

542

543

List of figures

Figure 1: Illustration of mature (REL) and immature (RET) bovine placentomes.

A, B Masson trichrome staining in mature (A) and immature (B) placental formation. **A** Asterisks (*) illustrate the loosening of the feto-maternal adherence. **B** In immature placentae the fetal and maternal part are tightly adhered to each other. **C, D** Immunohistochemical staining with Pan-Cytokeratin. **C** The maternal crypt epithelium appears flattened or is partly inconsistent (arrows). **D** Illustration of an almost cuboidal maternal crypt epithelium in RET cows (arrowheads). **E, F** Immunohistochemical staining with Caspase-3 evidenced a greater number of immunopositive brown staining cells in mature (**E**) and only scattered positive cells in immature (**F**) placental tissue sections. **fe**: fetal chorionic epithelium, **me**: maternal crypt epithelium. Bars 100 µm.

Figure 2: Formation of nitric oxide synthase (NOS) and Endothelin-1 (ET-1) in bovine placentomes. **A, B** Immunohistochemistry staining with eNOS (**A**) and iNOS (**B**) showed a clear appearance of positive staining only in fetal chorionic tissue. **C** Positive staining for ET-1 is present in fetal chorionic tissue as well as in maternal crypt epithelium in bovine placental tissue. **D** Negative immunohistochemistry control. **fe**: fetal chorionic epithelium, **me**: maternal crypt epithelium. **A-C** Bars 50µm, **D** Bars 100µm.

Figure 3: Classification of placental formation in the experimental groups at delivery: control (SPON, n = 8), conventional induction of parturition (SIP, n = 8) and protracted induction of parturition (PIP, n = 10).

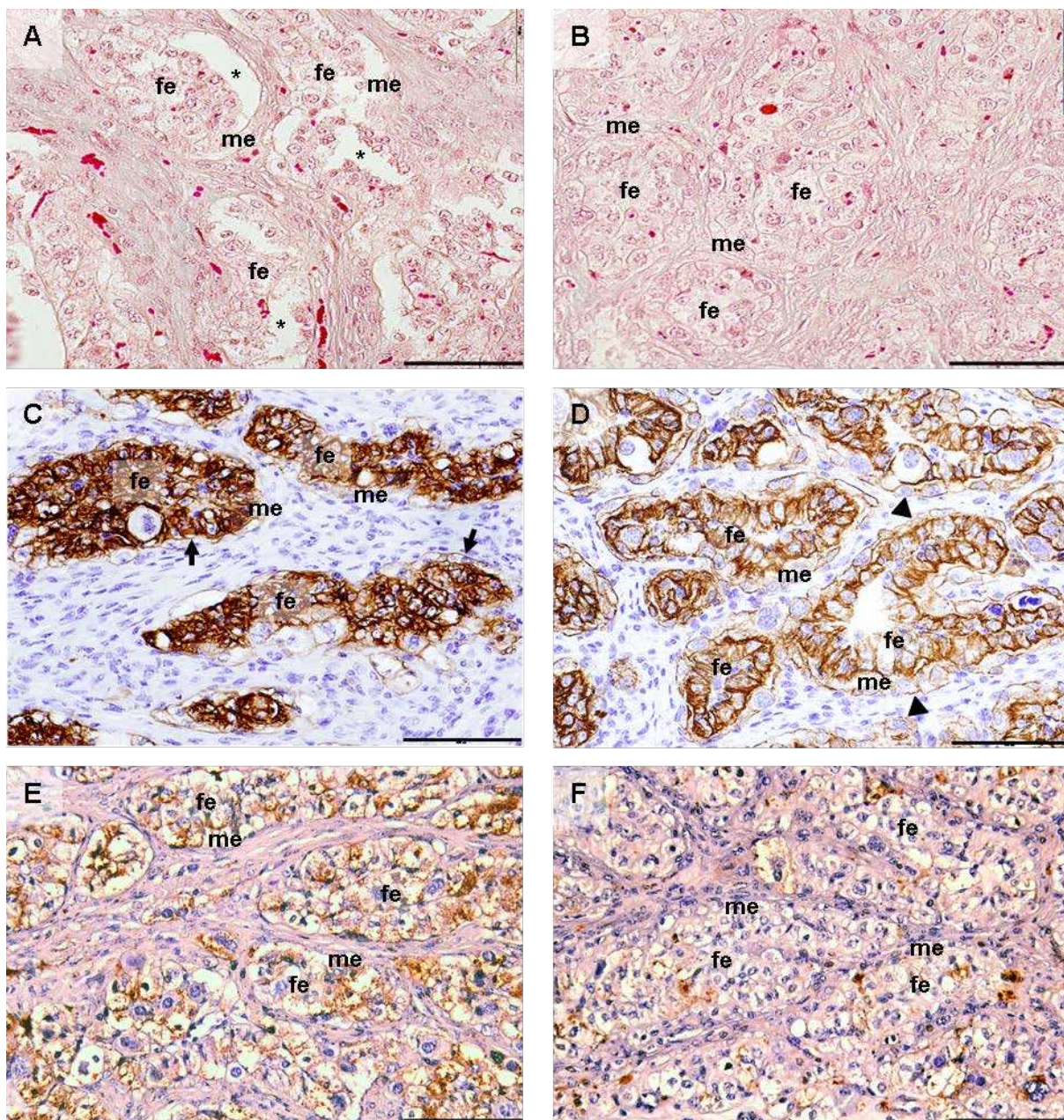

Figure 1

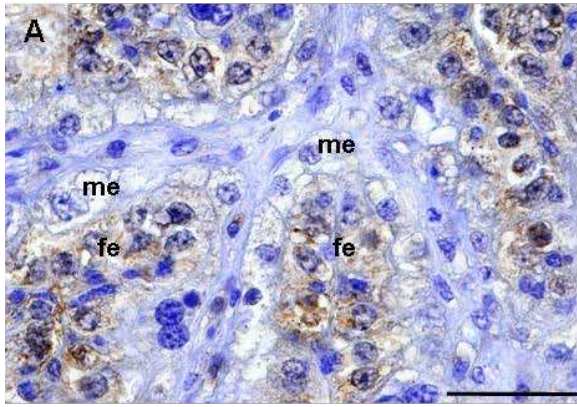

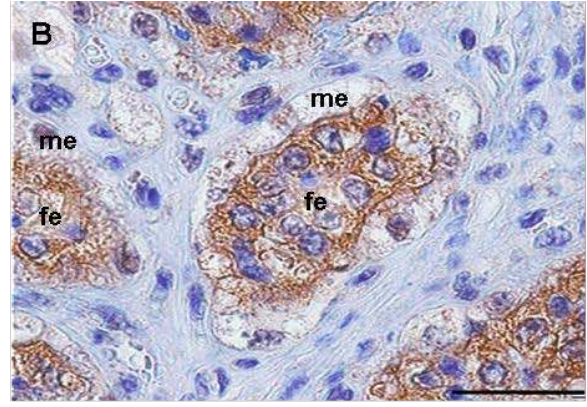

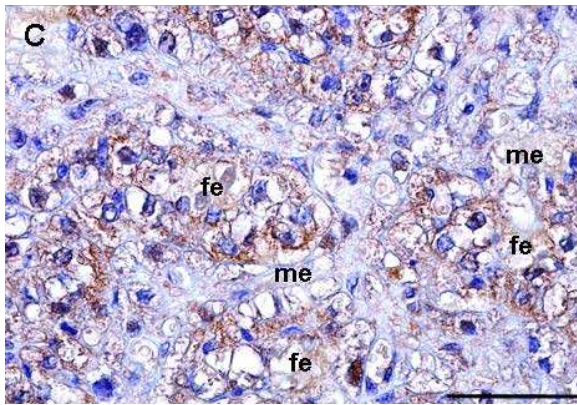

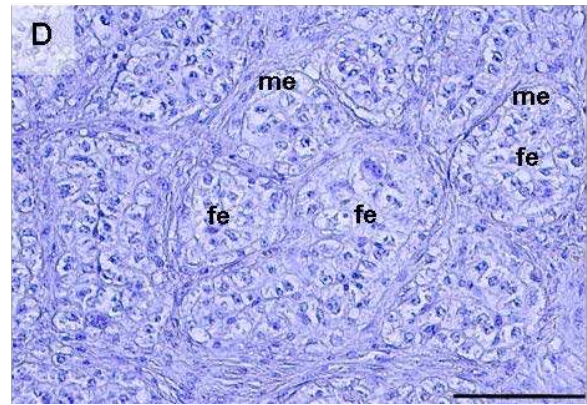

Figure 2

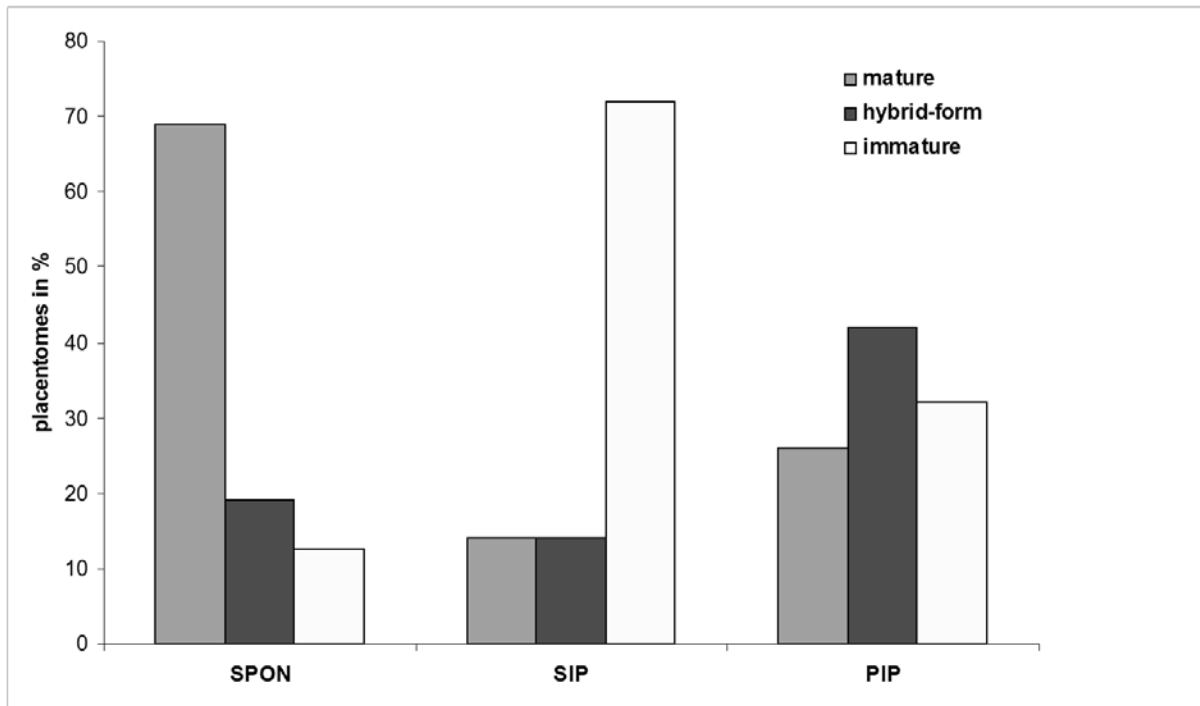

Figure 3